

Syddansk Universitet

Henoch-Schönlein Purpura

Hetland , Liv Eline; Susrud, Kjærsti Sørensen; Lindahl, Kim Hein; Bygum, Anette

Published in:
Acta Dermato-Venereologica

DOI:
[10.2340/00015555-2733](https://doi.org/10.2340/00015555-2733)

Publication date:
2017

Document version
Publisher's PDF, also known as Version of record

Document license
CC BY-NC

Citation for pulished version (APA):
Hetland, L. E., Susrud, K. S., Lindahl, K. H., & Bygum, A. (2017). Henoch-Schönlein Purpura: A Literature Review. Acta Dermato-Venereologica. DOI: 10.2340/00015555-2733

General rights

Copyright and moral rights for the publications made accessible in the public portal are retained by the authors and/or other copyright owners and it is a condition of accessing publications that users recognise and abide by the legal requirements associated with these rights.

- Users may download and print one copy of any publication from the public portal for the purpose of private study or research.
- You may not further distribute the material or use it for any profit-making activity or commercial gain
- You may freely distribute the URL identifying the publication in the public portal ?

Take down policy

If you believe that this document breaches copyright please contact us providing details, and we will remove access to the work immediately and investigate your claim.

Henoch-Schönlein Purpura: A Literature Review

Liv Eline HETLAND¹, Kjærsti Sørensen SUSRUD¹, Kim Hein LINDAHL² and Anette BYGUM³

¹Faculty of Health Sciences, University of Southern Denmark, ²Department of Pathology, Odense University Hospital, and ³Department of Dermatology and Allergy Centre, Odense University Hospital, Odense, Denmark

Henoch-Schönlein purpura is the most common childhood vasculitis, but may also affect adults. This article reviews the literature since 2011 on advances in diagnosis, clinical disease manifestations, pathophysiology and treatment of Henoch-Schönlein purpura. The clinical manifestations are thought to arise from IgA depositions in blood vessel walls in the affected organs, mostly skin, gastrointestinal tract, joints and kidneys. Corticosteroids may be effective in rapid resolution of renal manifestations and treating joint and abdominal pain, but they are not proven effective for treating organ manifestations and complications, such as glomerulonephritis, bowel infarction or intussusception. Mycophenolate mofetil or cyclosporine A may be better treatment choices in case of renal involvement. Other immunosuppressive and immunomodulating drugs, such as rituximab and dapsone, are promising, but larger studies are needed to confirm these findings. Cancer screening should be considered in older males diagnosed with Henoch-Schönlein purpura.

Key words: Henoch-Schönlein purpura; vasculitis; immunoglobulin A; corticosteroids.

Accepted Jun 22, 2017; Epub ahead of print Jun 27, 2017

Acta Derm Venereol 2017; 97: xx-xx.

Corr: Liv Eline Hetland, Faculty of Health Sciences, University of Southern Denmark, Henriettevej 36, DK-5000 Odense, Denmark. E-mail: liveline-hetland@gmail.com

Henoch-Schönlein purpura (HSP) is the most common childhood vasculitis, affecting 10–20 children per 100,000 per year. More than 90% of patients are under 10 years of age, with a mean age of 6 years (1, 2). HSP is a leukocytoclastic vasculitis involving small vessels (3). Its clinical presentation includes cutaneous palpable purpura, joint pain, renal involvement, colicky abdominal pain and gastrointestinal bleeding. Most cases of HSP occur in autumn and winter. Proposed triggers include upper respiratory tract infections, medications, vaccinations, and malignancies (4, 5). The pathophysiology behind HSP is not yet completely understood. HSP is generally self-limiting and harmless, but concomitant nephritis may cause severe complications. The proportion of patients having renal involvement varies between 20% and 80% in the literature (6). The estimated incidence of nephrotic or nephritic syndrome is ~7% of all HSP cases, and 1% of patients develop end-stage renal failure (7, 8). HSP nephritis (HSPN) usually occurs within 1–2 months after the onset of HSP.

The diagnosis of HSP is criteria-based. The European League Against Rheumatism (EULAR), the Paediatric Rheumatology International Trials Organization (PRINTO) and the Paediatric Rheumatology European Society (PRES) published a revised set of criteria in 2010, with high sensitivity and specificity (9).

The severity and organ involvement of the disease dictates the treatment. In general, treatment for HSP without renal involvement is symptomatic. HSPN is commonly treated with corticosteroids or other immunosuppressive and modulating drugs. Existing studies are inconclusive regarding drug of choice.

METHODS

A systematic search of the literature was performed in PubMed and Embase databases. The MeSH term in the PubMed database was “Henoch Schönlein purpura”, limited to the title, for articles published between 2011 and 2016. This search yielded 508 articles. In the Embase database, the keywords were “henoch”, “henoch schönlein purpura”, “purpura” and “schönlein”. The same limitations applied. This search yielded 1,503 articles. The number of articles chosen for further reading was 300. The references in the articles selected for this review were investigated further.

DIAGNOSIS

HSP diagnosis is based on clinical criteria. The revised criteria developed by EULAR/PRINTO/PRES were published in 2010, and are the gold standard for the diagnosis of HSP (Table I). The sensitivity is 100% and specificity 87%, when applied to children (9). One study reviewed these criteria to assess applicability to adults, and found a diagnostic sensitivity of 99.2% and specificity

Table I. Diagnostic criteria for Henoch-Schönlein purpura (HSP), as developed by EULAR/PRINTO/PRES

Criterion	Description
Mandatory criterion	Purpura or petechiae with lower limb predominance
Minimum 1 out of 4 criteria	1. Diffuse abdominal pain with acute onset 2. Histopathology showing leukocytoclastic vasculitis or proliferative glomerulonephritis, with predominant immunoglobulin A (IgA) deposits 3. Arthritis or arthralgia of acute onset 4. Renal involvement in the form of proteinuria or haematuria

EULAR/PRINTO/PRES: the European League Against Rheumatism, the Paediatric Rheumatology International Trials Organization and the Paediatric Rheumatology European Society (8, 9).

city of 86%, supporting its use for all patients with HSP (10). There are currently no specific biomarkers useful for diagnosis of HSP. Some biomarkers can show activity and prognosis of the disease, but none have proven clinically useful (11–13).

Skin biopsies are the gold standard for diagnosing any cutaneous vasculitis. IgA-predominant vascular deposits are characteristic for HSP, but not sufficient for the diagnosis of HSP, as these deposits can be found in other vasculitic syndromes, erythema nodosum and venous stasis-related conditions (14).

HISTOPATHOLOGY

The histological features of HSP involving the skin are those of a leukocytoclastic vasculitis primarily affecting the small superficial vessels. The vessel walls are infiltrated by neutrophil granulocytes, which partly degenerate and form nuclear dust (leukocytoclasia), located amongst extravasated erythrocytes (purpura) in the surrounding dermis. The vessel walls are thickened and might be necrotic due to exudation of neutrophils and variable amounts of fibrin. On direct immunofluorescence IgA and, eventually, complement C3 can be seen deposited in the vessel walls (**Fig. 1**). The process is dynamic and not all of these features might be seen in a single biopsy. Positive histology is one of the non-mandatory criteria in the diagnostic criteria developed by EULAR/PRINTO/PRES (9). Several authors argue that skin biopsies are not indicated unless the diagnostic criteria based on clinical presentation are not met, or if the presentation is atypical or incomplete (15–17). An abstract included in the annual American College

of Rheumatology/Association of Rheumatology Health Professionals (ACR/ARHP) meeting in 2016, describes leukocytoclastic vasculitis in 205 of 216 (92%) adult patients with HSP (18). Direct immunofluorescence revealed IgA deposition in dermal blood vessels in 174/216 (81%) patients. One study analysed patients diagnosed with HSP and concomitant histological diagnosis of cutaneous leukocytoclastic vasculitis. They found IgA positivity associated with HSP with a sensitivity of 81% and a specificity of 83% (19).

CLINICAL MANIFESTATIONS

The classic tetrad of HSP includes palpable purpura, joint pain, gastrointestinal complaints, and renal involvement (**Fig. 2**). These clinical manifestations may develop over the course of days to weeks. The order of presentation may vary. The initial presentation is usually with purpura and joint pain (20). In a review of 150 children with HSP, all patients had palpable purpura (21). Seventy-four percent of patients had joint involvement. Renal and gastrointestinal involvement was seen in 54% and 51% of patients, respectively. A survey from 2016 analysed clinical symptoms in 260 adults with HSP (18). At diagnosis, 100% of patients presented with purpura. Joint involvement, glomerulonephritis and gastrointestinal involvement were found in 62%, 70% and 53% of patients, respectively. One study compared symptoms in 75 adults vs. 208 children with HSP (22). Children had joint involvement and abdominal pain more often than adults. There were more adult cases with lower extremity oedema and hypertension. Less common clinical manifestations of HSP include cerebral vasculitis, testicular haemorrhage and interstitial pulmonary haemorrhage (23).

Skin manifestations

The rash often begins with petechiae and palpable purpura. Occasionally, erythematous macular or urticarial wheals may also appear. The lesions may merge and evolve into ecchymoses, petechiae and palpable purpura, and could also turn into bullous or necrotic lesions (8, 20). Gravity-dependent areas and pressure points may favour the localization of rashes. The rash is especially common on the lower extremities and buttocks. The reason for this phenomenon is unclear, but some researchers have suggested that gravity causes immune complexes to deposit and incite inflammation in dependent areas (24). Up to one-third of patients experience trunk and upper extremity involvement (25). When the haemorrhagic skin lesions disappear, hemosiderin deposits will discolour the skin for weeks (26).

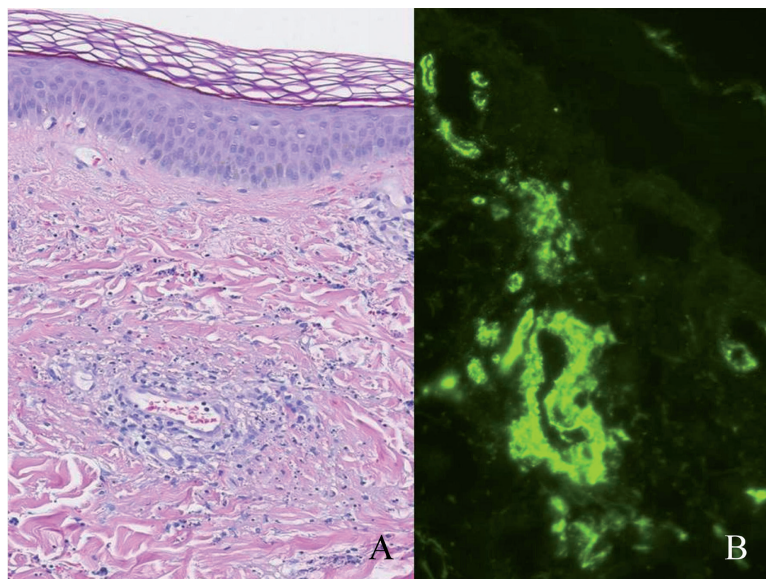

Fig. 1. (A) Punch biopsy from skin showing neutrophils accentuated around and in superficial vessel walls. There are extravagated erythrocytes, leukocytoclasia and focal exudation of fibrin (haematoxylin-eosin stain $\times 150$). (B) Positive IgA immunofluorescence ($\times 200$) in a patient with Henoch-Schönlein vasculitis.



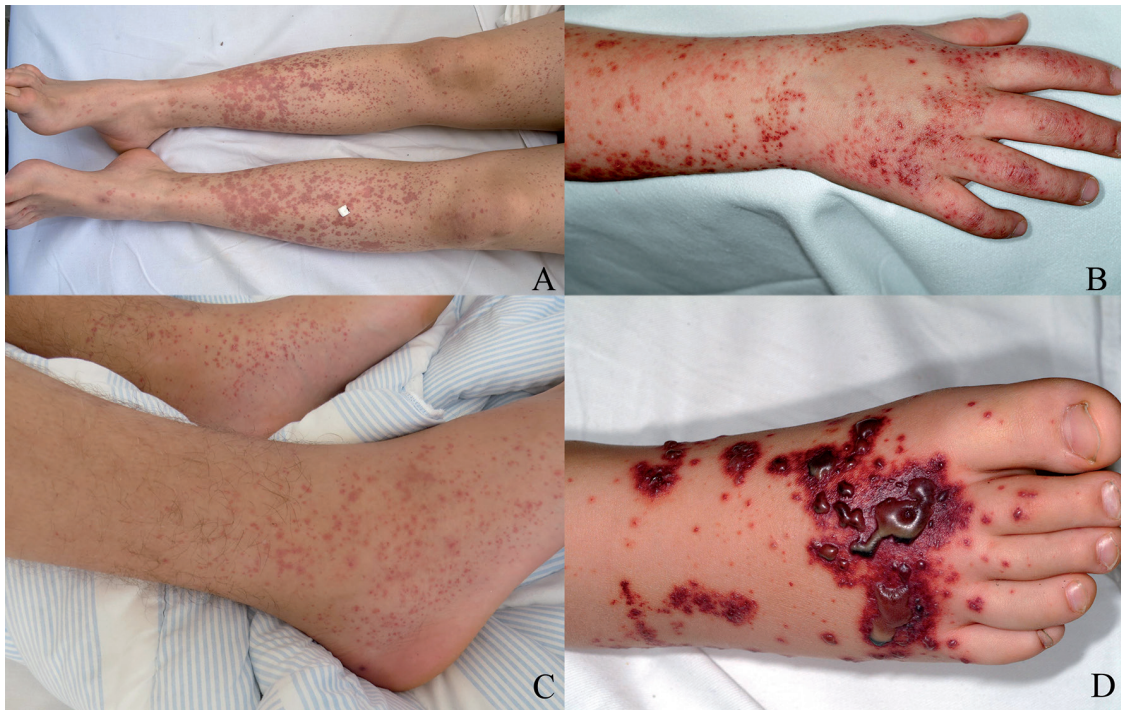

Fig. 2. (A and B) **Classical skin lesions of Henoch-Schönlein purpura**, with palpable purpura on the extremities. (C) Arthritis and purpura on the lower extremity. (D) Bullous and necrotic lesions of the lower extremities in a patient with complicated Henoch-Schönlein purpura.

Joint manifestations

Fifteen percent of patients with HSP present arthritis as the initial symptom (21). Temporary, non-destructive polyarthralgias involving the knees and ankles are usually seen. Hands and feet may also be affected. The affected joints are painful, swollen and have reduced function (27). Arthralgia or arthritis involving only a few joints occurs in approximately 75% of children with HSP (23).

Gastrointestinal involvement

In 10–40% of patients, gastrointestinal manifestations may precede the onset of skin purpura (11). The main explanation of these symptoms is immune complex deposition in the intestinal vessel walls. A prospective trial performed by Jauhola et al. (27) included 221 patients with HSP less than 16 years of age. Abdominal pain was found in 57% of these patients. Melaena and haematemesis were present in 18 and 2 of these patients, respectively. The article emphasized measurement of serum albumin levels in all patients with HSP, as hypoalbuminaemia in the absence of proteinuria can indicate intestinal involvement and protein loss, also in patients without abdominal symptoms. A recent study on children showed that faecal calprotectin might also be a reliable marker for gastrointestinal involvement in HSP (28). In severe cases, gastrointestinal symptoms may mimic an acute surgical abdomen. Complications of abdominal involvement include perforations, intussusception and

bowel infarctions. This can lead to death if surgical intervention is not initiated in time (29).

Renal involvement (Henoch-Schönlein purpura nephritis)

In 20–55% of children with HSP, renal symptoms usually follow the onset of rash within 1–3 months (23). HSPN develops when the renal parenchyma is affected and HSPN is the leading cause of morbidity from this disease (30). Manifestations range from microscopic haematuria and mild proteinuria to nephrotic and nephritic syndrome and renal failure. Hypertension may develop at the onset or during recovery of HSP. The most common finding is isolated microscopic haematuria that usually develops within 4 weeks after onset of the disease. Most HSPN cases are mild, and the chances of recovery are good (8). Children with no renal symptoms during the first 6 months after the onset of HSP are not likely to develop long-term renal damage (31).

Central nervous system involvement

Although rare, HSP can have neurological manifestations. Clinical presentation appears from 2–4 weeks into the course of HSP (32). Most frequent symptoms are headaches, seizures and more non-specific changes in the central nervous system (CNS), which entail emotional instability, irritability, dizziness and behavioural changes. Other rare complications include ataxia, intracranial haemorrhage, mononeuropathy, and acute motor sensory axonal neuropathy.

AETIOLOGY AND PATHOGENESIS

Upper respiratory tract infections precede a majority of HSP cases and multiple case studies propose a correlation between practically all respiratory pathogens and HSP. Streptococcus strains and Parainfluenza virus are the most commonly associated pathogens, and in children Human Parvovirus B19 is a frequent viral trigger (23, 33, 34). The interaction between leukocytes and vascular endothelial cells contributes to the pathogenesis of HSP. Endothelial damage, perivascular leukocytic infiltrates, chemokines and cytokines are important factors in this process (35, 36). Vascular deposition of IgA1-containing immune complexes plays a pathogenic role (37). Complement activation, cellular damaging and IgA deposition suggest that HSP is an IgA-mediated dysregulated immune response to an antigen (4). Through binding and activation of complement factors, IgA cross-reacts with endothelial cells and damages the cells. Advances in technology have allowed updated data on the function of the human immune system and what happens when it fails. In HSP, the dysregulated immune response may result in inflammation and vasculitis without a granulomatous reaction (26). Several antibodies, cytokines, chemokines, receptors, and transmembrane proteins have been found to be involved. Amongst these are cytokines, such as tumour necrosis factor alpha (TNF-alpha), interleukin (IL)-6, and IL-8 (38). Studies showed that Toll-like receptors TLR-2 and TLR-4 were upregulated in children with HSP. These proteins are mainly expressed, regulated and produced by cells of the immune system, including macrophages and lymphocytes. They may also arise from non-immune cells, such as epidermal cells, fibroblasts, kidney podocytes and mesangial cells (39, 40). One study stated that plasma levels of IgA anti-beta2-glycoprotein I antibodies are increased in childhood HSP (41). They are thought to have a strong association with heavy proteinuria and joint manifestations.

GENETICS

Genetic predisposition may contribute to the development of HSP. An Israeli study demonstrated that 10% of patients with HSP were homozygous for mutations of the gene encoding MEFV (the gene defective in familial Mediterranean fever), and additionally 17% had heterozygous defects (42). In comparison, in a randomly selected cohort in the general Israeli population, only 1–2% carried 2 mutant alleles. MEFV encodes the protein pyrin/marennosin, which regulates caspase-1-activation and IL-1B production. Human leukocyte antigen haplotypes may also play a role in susceptibility to HSP. A study on children with HSP showed an increased risk for the development of HSP in children carrying human leukocyte antigen A2, A11 and B35 antigens, and a reduced risk in the carriers of HLA A1, B49 and B50 antigens (43).

TREATMENT

The treatment strategies for HSP remain controversial. The general agreement is to base therapy on the presence or absence of renal involvement. Without renal involvement, the treatment is purely symptomatic. Pain medication, rehydration therapy and surgery for intussusception are examples of this. In case of skin necrosis with ulceration, wound therapy may also be necessary. Compression therapy may be used when oedema of the lower legs occurs. There is still no consensus on treatment of HSP nephritis and other severe complications.

Corticosteroids

There is disagreement between researchers and clinicians whether to use corticosteroids. Over the last 6 years there have been some studies that can help clarify the applicability of corticosteroids. In 2013, Dudley et al. (44) conducted a double-blinded, randomized, placebo-controlled trial of corticosteroids in 352 children with recent-onset HSP and no or minor renal involvement. Prednisolone was administered for 2 weeks, and the conclusion was, that treatment with corticosteroids demonstrated no benefit over placebo in reducing the risk of proteinuria 12 months after the onset of HSP. In addition, the trial did not determine how patients with more severe renal involvement during the course of the disease should be treated. Earlier studies, performed in 2004 and 2006, including an 8-year follow-up, showed the same results, with no long-term benefit (45, 46). Renal manifestations, such as haematuria and proteinuria, were not prevented after 28 days of corticosteroid treatment, but were resolved faster compared with patients receiving placebo. At 6-month follow-up, 61% of patients had resolved renal manifestations compared with 34% of placebo patients. This study showed the greatest efficacy in patients over 6 years of age presenting with mild renal manifestations at inclusion, and suggests the potential use of corticosteroids in mild cases in order to alter the course of renal involvement. The studies also found statistically significant results regarding treatment of extra-renal symptoms. Abdominal and joint pain were reported less frequently in patients receiving corticosteroid treatment vs. placebo. There was no difference between the groups with regard to skin manifestations.

An updated Cochrane review from 2015 aimed to clarify the different treatment options for kidney involvement in patients with HSP, compared with placebo or other treatments (47). Five randomized controlled trials formed the basis for this review, and none of the studies presented evidence for the benefit of corticosteroid treatment for renal involvement. A randomized controlled trial compared methylprednisolone and cyclosporine A as treatments for HSPN (45). Twenty-four children with nephrotic-range proteinuria or crescentic HSPN in kidney biopsies were included.

Eleven patients were treated with cyclosporine A, and all achieved resolution of proteinuria within 3 months. Of the 13 patients receiving methylprednisolone, 6 did not achieve resolution of proteinuria, and were treated with cyclosporine A as an alternative. Five of these patients responded to cyclosporine A. Biopsy outcomes after 2 years were the same in the 2 treatment groups, but cyclosporine A showed faster regression of proteinuria and a higher frequency of response.

Other immunosuppressive and immunomodulatory treatment

In one study, 12 children with steroid-resistant nephrotic-range proteinuria received mycophenolate mofetil and all responded to the treatment with no relapses occurring (48). One systematic review of 10 RCTs involving 426 patients aimed to assess the safety and efficacy of mycophenolate mofetil for HSPN vs. other immunosuppressive therapies (49). The conclusion was that the efficacy of mycophenolate mofetil was better than cyclophosphamide after 12 months. Cyclophosphamide and prednisone caused more side-effects than mycophenolate mofetil.

Dapsone is a drug known for its anti-inflammatory and immunomodulatory effects. It has been prescribed in a few individual cases. One patient presented chronic skin lesions of the legs, which disappeared within 24 h after initiating dapsone, and the patient remained asymptomatic with a lower dose as maintenance therapy (50). In 3 other cases, dapsone was initiated as treatment for chronic, recurrent, persisting purpuric skin lesions. The outcome was complete healing in all cases (51).

Rituximab is an anti-CD20 antibody, functioning as a B-cell inhibitor. The efficacy of this drug on HSP has been observed in several case studies over recent years. One case report described a patient with severe skin lesions and moderate kidney involvement, who after 2 doses of rituximab showed complete remission (52). Another case study presented a patient with relapsing HSP, who was unresponsive to corticosteroid treatment and only mildly responsive to cyclophosphamide, who after 5 courses of rituximab experienced complete remission of HSP (53). A patient with end-stage renal disease and corticosteroid-dependent HSP likewise had complete remission after 2 infusions of rituximab (54).

A Cochrane Review regarding treatment of kidney disease in HSP assessed 2 studies in which the efficacy of cyclophosphamide was evaluated (47). One of the studies included 56 children with significant HSP-associated kidney disease who received either cyclophosphamide or supportive treatment (55). There was no significant difference in the risk of persistent kidney disease of any severity during follow-up between the 2 treatment groups. The other study compared cyclophosphamide plus corticosteroids vs. corticosteroid monotherapy in 54 adults with severe HSP. Adding

cyclophosphamide provided no benefit compared with corticosteroids alone.

Miscellaneous

Anticoagulants, such as warfarin, dipyridamole and acetylsalicylic acid (ASA), have been used alongside immunosuppressive agents, supported by the possible role of fibrin deposition in glomerular crescent formation (40). One study proposed heparin as prevention for HSP-related kidney disease (47). The use of anticoagulants is generally not well documented and may cause serious side-effects. As such, their use is not justified. Plasmapheresis has been proposed to remove circulating IgA1 and IgA1-complexes, which are responsible for organ manifestations. Several case reports relate the dramatic improvement of extra-renal symptoms after plasma exchange (40). However, the general consensus about plasmapheresis is, that it seems effective as an adjuvant therapy in a multi-faceted treatment regimen, but larger randomized controlled trials are needed to conclude this (56). Tonsillectomy has been proposed as a treatment and prophylaxis based on several case reports, as HSP is often triggered by an upper respiratory tract infection (57). However, a suggested link between chronic tonsillitis and HSP has not yet been proven.

HENOCH-SCHÖNLEIN PURPURA AND CANCER

Vasculitis is associated with cancer with an incidence of ~2–5%, and the majority of cases are related to haematological malignancies. The onset of vasculitis may appear before, during or after the cancer diagnosis (5, 58). HSP is more commonly associated with solid tumours than with haematological malignancies. The gastrointestinal tract, respiratory organs and urinary tract are the most affected organs (29, 58–60). These patients are mostly male, approximately 60 years of age, and screening for cancer in this subgroup could be indicated in the case of unexplained development of HSP, especially if the rash spreads to the trunk and upper extremities (58, 60).

CONCLUSION

The presentation and diagnostic criteria of HSP are well described in the literature. In recent years, there has been great progress in research, leading to a better, but still not complete, understanding of the pathogenesis. The majority of cases are preceded by an upper respiratory infection, and patients show vascular depositions of IgA immune complexes in several organ systems, which lead to the disease manifestations. Screening for cancer should be considered in adult patients, especially in males approximately 60 years of age who have HSP with no preceding infection. Treatment includes symptomatic, and eventually immunosuppressive and immunomodula-

ting, agents, e.g. mycophenolate mofetil or cyclosporine A in the case of renal involvement. We recommend that immunosuppressants and immunomodulators are restricted to chronic, persistent, recurrent or complicated cases. Future multicentre studies in children and adults should determine whether corticosteroids are indicated, and assess other possible steroid-sparing drugs, such as rituximab or dapsone in individual organ manifestations. From a clinical point of view, an evidence-based treatment algorithm for HSP based on disease manifestations is needed.

The authors declare no conflicts of interest.

REFERENCES

- Chen O, Zhu XB, Ren P, Wang YB, Sun RP, Wei DE. Henoch Schonlein purpura in children: clinical analysis of 120 cases. *Afr Health Sci* 2013; 13: 94–99.
- He X, Yu C, Zhao P, Ding Y, Liang X, Zhao Y, et al. The genetics of Henoch-Schonlein purpura: a systematic review and meta-analysis. *Rheumatol Int* 2013; 33: 1387–1395.
- Yang YH, Tsai JJ, Chang CJ, Chuang YH, Hsu HY, Chiang BL. The interaction between circulating complement proteins and cutaneous microvascular endothelial cells in the development of childhood Henoch-Schonlein purpura. *PLoS One* 2015; 10: e0120411.
- Sohagia AB, Gunturu SG, Tong TR, Hertan HI. Henoch-schonlein purpura – a case report and review of the literature. *Gastroenterol Res Pract* 2010; 2010: 597648.
- Greer JMJ. Vasculitis associated with malignancy. Experience with 13 patients and literature review. *Medicine* 1988; 67: 220–230.
- Kawasaki Y, Suyama K, Hashimoto K, Hosoya M. Methylprednisolone pulse plus mizoribine in children with Henoch-Schoenlein purpura nephritis. *Clin Rheumatol* 2011; 30: 529–535.
- Bluman J, Goldman RD. Henoch-Schonlein purpura in children: limited benefit of corticosteroids. *Can Fam Physician* 2014; 60: 1007–1010.
- Chen J-Y, Mao J-H. Henoch-Schönlein purpura nephritis in children: incidence, pathogenesis and management. *World J Pediatr* 2015; 11: 29–34.
- Ozen S, Pistorio A, Iusan SM, Bakaloglu A, Herlin T, Brik R, et al. EULAR/PRINTO/PRES criteria for Henoch-Schonlein purpura, childhood polyarteritis nodosa, childhood Wegener granulomatosis and childhood Takayasu arteritis: Ankara 2008. Part II: Final classification criteria. *Ann Rheum Dis* 2010; 69: 798–806.
- Hočevar A, Rotar Z, Jurčić V, Pižem J, Čučnik S, Vizjak A, et al. IgA vasculitis in adults: the performance of the EULAR/PRINTO/PRES classification criteria in adults. *Arthritis Res Ther* 2016; 18: 58.
- Hong J, Yang HR. Laboratory markers indicating gastrointestinal involvement of Henoch-Schonlein purpura in children. *Pediatr Gastroenterol Hepatol Nutr* 2015; 18: 39–47.
- Hoeger PH. Prognostic parameters in Henoch-Schonlein purpura. *Br J Dermatol* 2015; 172: 1191–1192.
- Yang Y-H, Yu H-H, Chiang B-L. The diagnosis and classification of Henoch-Schönlein purpura: an updated review. *Autoimmunity Reviews* 2014; 13: 355–358.
- Carlson J. Cutaneous vasculitis update: small vessel neutrophilic vasculitis syndrome. *Am J Dermatopathol* 2006; 28: 486.
- Raymond MS, Spinks J. Bullous Henoch Schonlein purpura. *Arch Dis Child* 2012; 97: 617.
- Murgu A, Mihaila D, Cozma L, Chiforeanu AM. Indications and limitations of histopathological skin investigation of Henoch-Schonlein purpura in children. *Rom J Morphol Embryol* 2012; 53: 769–773.
- Ghrahani R, Ledika MA, Sapartini G, Setiabudiawan B. Age of onset as a risk factor of renal involvement in Henoch-Schönlein purpura. *Asia Pac Allergy* 2014; 4: 42–47.
- Audemard V. Characteristics and management of IgA vasculitis (Henoch-Schönlein purpura) in adults: data from the 260 patients included in the Igavas survey. *Arthritis Rheumatol* 2016. [cited 2017 Feb 14]. Available from: <http://acrabstracts.org/abstract/characteristics-and-management-of-iga-vasculitis-henoch-schonlein-purpura-in-adults-data-from-the-260-patients-included-in-the-igavas-survey/>.
- Linskey KR, Kroshinsky D, Mihm MC, Jr, Hoang MP. Immunoglobulin-A-associated small-vessel vasculitis: a 10-year experience at the Massachusetts General Hospital. *J Am Acad Dermatol* 2012; 66: 813–822.
- Landeche MF, Ros NF, Alegre F, Idoate MA, Lucena JF. Henoch-Schonlein purpura associated with celiac disease. *J Am Acad Dermatol* 2011; 64: e120–121.
- Trapani S, Micheli A, Grisolia F, Resti M, Chiappini E, Falcini F, et al. Henoch Schonlein purpura in childhood: epidemiological and clinical analysis of 150 cases over a 5-year period and review of literature. *Semin Arthritis Rheum* 2005; 35: 143–153.
- Lu S, Liu D, Xiao J, Yuan W, Wang X, Zhang X, et al. Comparison between adults and children with Henoch-Schönlein purpura nephritis. *Pediatr Nephrol* 2015; 30: 791–796.
- Trnka P. Henoch-Schonlein purpura in children. *J Paediatr Child Health* 2013; 49: 995–1003.
- Kamath N, Rao S. Henoch-Schonlein purpura: an update. *Indian J Rheumatol* 2012; 7: 92–98.
- Einhorn J, Levis JT. Dermatologic diagnosis: leukocytoclastic vasculitis. *Perm J* 2015; 19: 77–78.
- Palit A, Inamadar AC. Childhood cutaneous vasculitis: a comprehensive appraisal. *Indian J Dermatol* 2009; 54: 110–117.
- Jauhola O, Ronkainen J, Koskimies O, Ala-Houhala M, Arikoski P, Holta T, et al. Clinical course of extrarenal symptoms in Henoch-Schonlein purpura: a 6-month prospective study. *Arch Dis Child* 2010; 95: 871–876.
- Kanik A, Baran M, Ince FD, Cebeci O, Bozkurt M, Cavusoglu D, et al. Faecal calprotectin levels in children with Henoch-Schonlein purpura: is this a new marker for gastrointestinal involvement? *Eur J Gastroenterol Hepatol* 2015; 27: 254–258.
- Menon P, Singh S, Ahuja N, Winter TA. Gastrointestinal manifestations of Henoch-Schoenlein purpura. *Dig Dis Sci* 2013; 58: 42–45.
- Tian M, Liu C. Heparin calcium treated Henoch-Schonlein purpura nephritis in children through inhibiting hyperfibrinolysis. *Ren Fail* 2015; 37: 1100–1104.
- Narchi H. Risk of long term renal impairment and duration of follow up recommended for Henoch-Schonlein purpura with normal or minimal urinary findings: a systematic review. *Arch Dis Child* 2005; 90: 916–920.
- Liu A, Zhang H. Detection of antiphospholipid antibody in children with Henoch-Schonlein purpura and central nervous system involvement. *Pediatr Neurol* 2012; 47: 167–170.
- Weiss PF, Klink AJ, Luan X, Feudtner C. Temporal association of Streptococcus, Staphylococcus, and parainfluenza pediatric hospitalizations and hospitalized cases of Henoch-Schonlein purpura. *J Rheumatol* 2010; 37: 2587–2594.
- Rigante D, Castellazzi L, Bosco A, Esposito S. Is there a crossroad between infections, genetics, and Henoch-Schonlein purpura? *Autoimmun Rev* 2013; 12: 1016–1021.
- Dursun I, Dusunsal R, Poyrazoglu HM, Gunduz Z, Patoroglu T, Ulger H, et al. Circulating endothelial microparticles in children with Henoch-Schonlein purpura; preliminary results. *Rheumatol Int* 2011; 31: 1595–1600.
- Chen T, Guo ZP, Li MM, Li JY, Jiao XY, Zhang YH, et al. Tumour necrosis factor-like weak inducer of apoptosis (TWEAK), an important mediator of endothelial inflammation, is associated with the pathogenesis of Henoch-Schonlein purpura. *Clin Exp Immunol* 2011; 166: 64–71.
- Inoue CN, Matsutani S, Ishidoya M, Homma R, Chiba Y, Nagasaka T. Periodontal and ENT therapy in the treatment of pediatric Henoch-Schonlein purpura and IgA nephropathy. *Adv Otorhinolaryngol* 2011; 72: 53–56.
- Jen HY, Chuang YH, Lin SC, Chiang BL, Yang YH. Increased

- serum interleukin-17 and peripheral Th17 cells in children with acute Henoch-Schönlein purpura. *Pediatr Allergy Immunol* 2011; 22: 862–868.
39. Chang H, Zhang QY, Lin Y, Cheng N, Zhang SQ. Correlation of TLR2 and TLR4 expressions in peripheral blood mononuclear cells to Th1- and Th2-type immune responses in children with Henoch-Schönlein purpura. *Int J Clin Exp Med* 2015; 8: 13532–13539.
 40. Davin JC. Henoch-Schönlein purpura nephritis: pathophysiology, treatment, and future strategy. *Clin J Am Soc Nephrol* 2011; 6: 679–689.
 41. Yang YH, Chang CJ, Chuang YH, Hsu HY, Yu HH, Lee JH, et al. Identification and characterization of IgA antibodies against beta2-glycoprotein I in childhood Henoch-Schönlein purpura. *Br J Dermatol* 2012; 167: 874–881.
 42. Gershoni-Baruch R, Broza Y, Brik R. Prevalence and significance of mutations in the familial Mediterranean fever gene in Henoch-Schönlein purpura. *J Pediatr* 2003; 143: 658–661.
 43. Peru H, Soylemezoglu O, Gonen S, Cetinyurek A, Bakkaoglu SA, Buyan N, et al. HLA class I associations in Henoch Schönlein purpura: increased and decreased frequencies. *Clin Rheumatol* 2008; 27: 5–10.
 44. Dudley J, Smith G, Llewelyn-Edwards A, Bayliss K, Pike K, Tizard J. Randomised, double-blind, placebo-controlled trial to determine whether steroids reduce the incidence and severity of nephropathy in Henoch-Schönlein purpura (HSP). *Arch Dis Child* 2013; 98: 756–763.
 45. Jauhola O, Ronkainen J, Autio-Harmainen H, Koskimies O, Ala-Houhala M, Arikoski P, et al. Cyclosporine A vs. methylprednisolone for Henoch-Schönlein nephritis: a randomized trial. *Pediatr Nephrol* 2011; 26: 2159–2166.
 46. Ronkainen JJ. Early prednisone therapy in Henoch-Schönlein purpura: a randomized, double-blind, placebo-controlled trial. *J Pediatr* 2006; 149: 241–247.
 47. Hahn D, Hodson EM, Willis NS, Craig JC. Interventions for preventing and treating kidney disease in Henoch-Schönlein purpura (HSP). *Cochrane Database Syst Rev* 2015; Cd005128.
 48. Du Y, Hou L, Zhao C, Han M, Wu Y. Treatment of children with Henoch-Schönlein purpura nephritis with mycophenolate mofetil. *Pediatr Nephrol* 2012; 27: 765–771.
 49. Xiong J-C, Tian M. Efficacy and safety of mycophenolate mofetil for Henoch-Schönlein purpura nephritis: a systematic review. *Chin J Evidence-Based Med* 2014; 14: 184–190.
 50. Bech AP, Reichert LJ, Cohen Tervaert JW. Dapsone for the treatment of chronic IgA vasculitis (Henoch-Schönlein). *Neth J Med* 2013; 71: 220–221.
 51. Mazille N, Lipsker D, Fischbach M. Traitement par la dapsone des formes cutanées chroniques du purpura rhumatoïde: à propos de 3 cas. *Arch Pediatr* 2011; 18: 1201–1204.
 52. Pillebout E, Rocha F, Fardet L, Rybojad M, Verine J, Glotz D. Successful outcome using rituximab as the only immunomodulation in Henoch-Schönlein purpura: case report. *Nephrol Dial Transplant* 2011; 26: 2044–2046.
 53. Bellan M, Pirisi M, Sainaghi PP. Long-term remission of corticosteroid- and cyclophosphamide-resistant Henoch-Schönlein purpura with rituximab. *Scand J Rheumatol* 2015 Aug 27. [Epub ahead of print].
 54. Pindi Sala T, Michot JM, Snanoudj R, Dollat M, Esteve E, Marie B, et al. Successful outcome of a corticoid-dependent Henoch-Schönlein purpura adult with rituximab. *Case Rep Med* 2014; 2014: 619218.
 55. Pillebout E, Alberti C, Guillemin L, Ouslimani A, Thervet E; CESAR study group. Addition of cyclophosphamide to steroids provides no benefit compared with steroids alone in treating adult patients with severe Henoch Schönlein purpura. *Kidney Int* 2010; 78: 495–502.
 56. Kawasaki Y, Ono A, Ohara S, Suzuki Y, Suyama K, Suzuki J, et al. Henoch-Schönlein purpura nephritis in childhood: pathogenesis, prognostic factors and treatment. *Fukushima J Med Sci* 2013; 59: 15–26.
 57. Yan M, Wang Z, Niu N, Zhao J, Peng J. Relationship between chronic tonsillitis and Henoch-Schönlein purpura. *Int J Clin Exp Med* 2015; 8: 14060–14064.
 58. Zurada MJM. Henoch-Schönlein purpura associated with malignancy in adults. *J Am Acad Dermatol* 2006; 55: S65–S70.
 59. Dalpiaz A, Schwamb R, Miao Y, Gonka J, Walzter W, Khan SA. Urological manifestations of Henoch-Schönlein purpura: a review. *Curr Urol* 2015; 8: 66–73.
 60. Podjasek JO, Wetter DA, Pittelkow MR, Wada DA. Henoch-Schönlein purpura associated with solid-organ malignancies: three case reports and a literature review. *Acta Derm Venereol* 2012; 92: 388–392.