

# THE CHOLINESTERASE-POSITIVE PAPILLARY NERVE END-ORGAN IN THE SKIN OF SUBHUMAN PRIMATES\*

H. MACHIDA, M.D.,† L. GIACOMETTI, PH.D. AND F. ALLEGRA, M.D.‡

TABLE I

*The subhuman primates studied*

<i>Prosimians</i>	<i>Ateles geoffroyi</i> (golden spider monkey)
<i>Tupaioids</i>	<i>Lagothrix lagotricha</i> (woolly monkey)
<i>Tupaia glis</i> (tree shrew)	<i>Alouatta caraya</i> (howler monkey)
<i>Lemuroids</i>	
<i>Lemur macaco</i> (black lemur)	
<i>Lemur mongoz</i> (mongoose lemur)	
<i>Lemur catta</i> (ring-tailed lemur)	
<i>Lemur fulvus</i> (fulvus lemur)	
<i>Lorisoids</i>	<i>Old World Monkeys</i>
<i>Loris tardigradus</i> (slender loris)	<i>Cercopithecoids</i>
<i>Nycticebus coucang</i> (slow loris)	<i>Macaca irus</i> (crab-eating macaque)
<i>Arctocebus calabarensis</i> (angwantibo)	<i>Macaca nemestrina</i> (pig-tail macaque)
<i>Perodicticus potto</i> (potto)	<i>Macaca speciosa</i> (stump-tail macaque)
<i>Galago demidovii</i> (pigmy bushbaby)	<i>Macaca fuscata</i> (Japanese macaque)
<i>Galago senegalensis</i> (lesser bushbaby)	<i>Macaca mulatta</i> (rhesus monkey)
<i>Galago crassicaudatus</i> (great bushbaby)	<i>Macaca silenus</i> (lion-tailed macaque)
<i>Tarsioids</i>	<i>Papio anubis</i> (anubis baboon)
<i>Tarsius syrichta</i> (Philippine tarsier)	<i>Papio cynocephalus</i> (yellow baboon)
	<i>Mandrillus sphinx</i> (mandrill)
<i>New World Monkeys</i>	<i>Cynopithecus niger</i> (Celebes ape)
<i>Haploids</i>	<i>Cercopithecus neglectus</i> (DeBrazza's guenon)
<i>Tamarinus nigricollis</i> (black-collared tamarin)	<i>Cercopithecus aethiops</i> (green monkey)
<i>Tamarinus midas</i> (red-handed tamarin)	<i>Cercopithecus mitis</i> (Sykes' monkey)
<i>Oedipomidas oedipus</i> (cottontop pinche)	<i>Cercopithecus mona</i> (Mona monkey)
<i>Oedipomidas spixi</i> (Spixi' pinche)	<i>Erythrocebus patas</i> (patas monkey)
<i>Pithecoids</i>	<i>Cercocebus fuliginosus</i> (sooty mangabey)
<i>Aotus trivirgatus</i> (owl monkey)	<i>Cercocebus atys</i> (white-crowned mangabey)
<i>Cacajao rubicuncus</i> (red uakari)	<i>Coloboids</i>
<i>Pithecia monachus</i> (silvered sakiwink)	<i>Presbytis pyrrus</i> (lutong)
<i>Saimiri sciurea</i> (squirrel monkey)	<i>Presbytis entellus</i> (Hanuman langur)
<i>Ceboids</i>	
<i>Cebus capucinus</i> (white-throated capuchin)	<i>Apes</i>
<i>Cebus apella</i> (black-capped capuchin)	<i>Simioids</i>
	<i>Hylobates hooleck</i> (white-browed gibbon)
	<i>Pongo pygmaeus</i> (orangutan)
	<i>Pan satyrus</i> (chimpanzee)
	<i>Gorilla gorilla</i> (gorilla)

The study of cutaneous nerve endings has engaged the attention of numerous investigators for more than 200 years (1). Here are some of the end-organs described: the Vater-Pacini corpuscle (2), tactile disks (3), the hair follicle nerve end-organ (4), Krause's end-

bulbs (5), genital corpuscles (6), mucocutaneous end-organs (7, 8), Meissner's corpuscles (9), Herbst's corpuscle (10), Golgi-Mazzoni

Received for publication June 8, 1966.

\* From the Department of Cutaneous Biology, Oregon Regional Primate Research Center, Beaverton, Oregon.

† Permanent address: H. Machida, M.D., Department of Anatomy, School of Medicine, Keio University, Tokyo, Japan.

‡ Permanent address: F. Allegra, M.D., Clinica Dermatologica Università di Parma, Italia.

Publication No. 220 from the Oregon Regional Primate Research Center. Supported in part by funds from Public Health Service Grant No. AM 08445 and by funds from Revlon Research Center, Inc., New York.

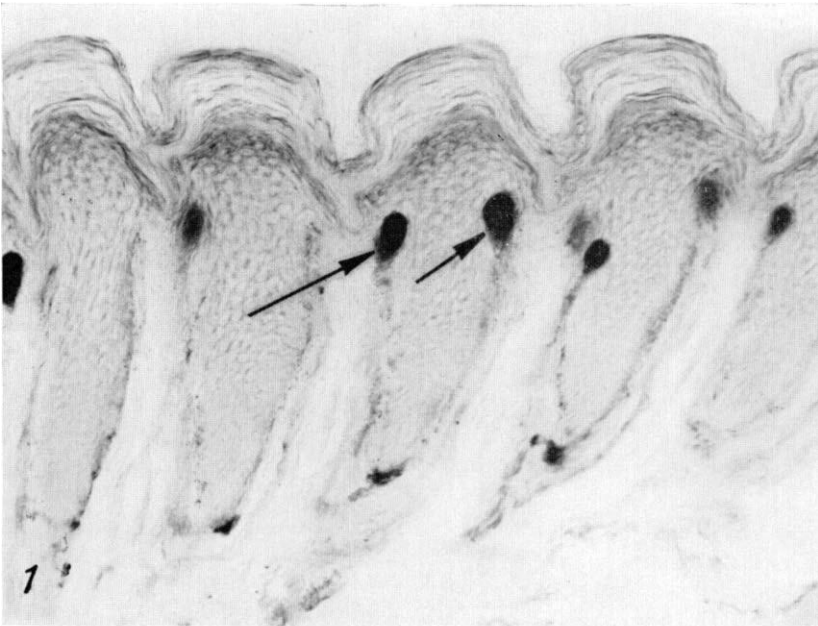

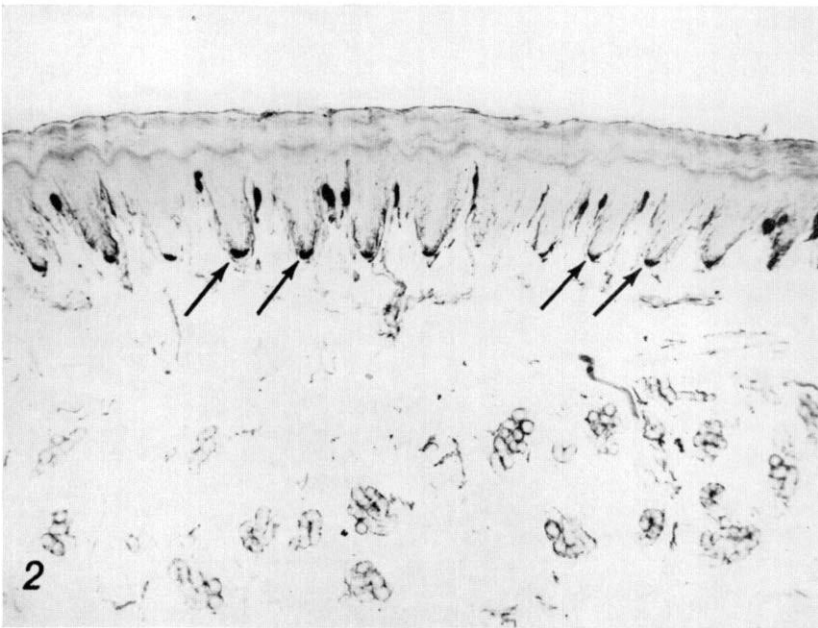

FIG. 1. Section from the fingerball of Philippine tarsier showing butyrylcholinesterase-rich papillary nerve end-organs at the base of the epidermal ridges which receive nerve fibers from the Meissner-like corpuscles (arrows). ca.  $\times 190$ .

FIG. 2. Frozen section from the fingerball of white-crowned mangabey showing Meissner corpuscles and papillary nerve end-organs only at the base of intermediate ridges (arrows). In the lower half the eccrine sweat glands are surrounded by nerve fibers which contain butyrylcholinesterase. ca.  $\times 25$ .



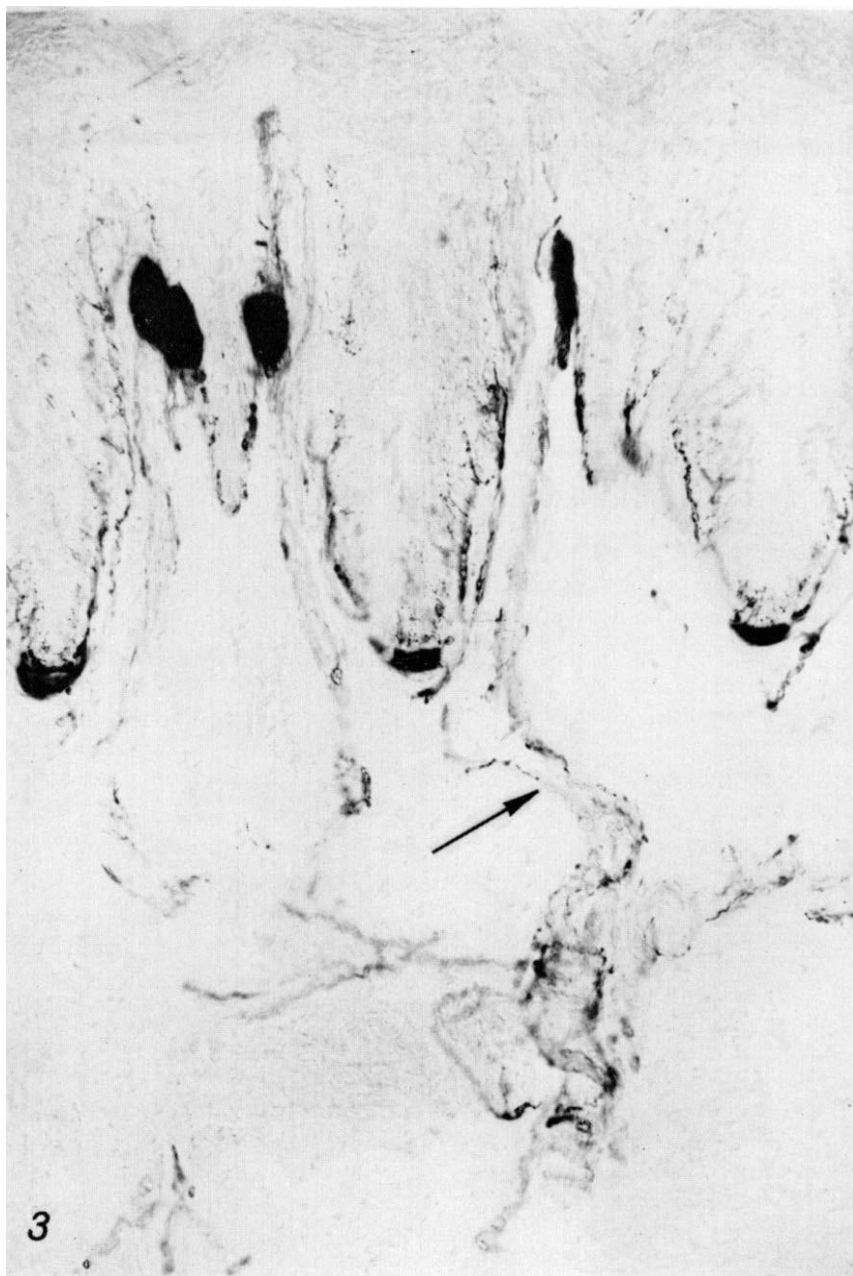

FIG. 3. Cross-section from the fingerball of white-crowned mangabey showing both Meissner corpuscles and flattened papillary nerve end-organs. Cholinesterase-reactive nerve fibers which emerge from these papillary nerve end-organs join with those coming from the Meissner corpuscles to form large myelinated nerve fibers (arrow). ca.  $\times 200$ .

bodies (11, 12), Ruffini bodies (13), and others.

To this partial listing we add the *papillary nerve end-organ*, a structure rich in choline-

terase, localized at the base of the epidermal ridges in the friction surfaces of the white-crowned mangabey (*Cercocebus atys*) (14), stump-tail macaque (*Macaca speciosa*) (15),

TABLE II  
Comparison of this end-organ and Meissner's corpuscle

	Meissner's corpuscle	This end-organ
Presence in the animals	All species studied	5 species
Location	In the dermal papilla	At the base of epidermal ridges
Form	Circular or oval	Flat
Size	Larger	Smaller
Number of nerve fibers to each corpuscle	9 (after Winkelmann, 1960)	1
Structure of nerve fibers in the corpuscle	Coil, spiral or loop	Linear
Function	Touch sensation	Touch sensation

Philippine tarsier (*Tarsius syrichta*) (16), squirrel monkey (*Saimiri sciurea*) and silvered sakiwinki (*Pithecia monachus*).

#### MATERIALS AND METHODS

Skin samples from the friction surfaces of the pes and manus of 49 species of primates were collected fresh (Table I). The specimens were fixed in 10% chilled neutral formalin and treated for acetyl- and butyrylcholinesterase (17) and with the silver impregnation of Winkelmann and Schmit (18).

#### RESULTS

Five of the 49 species of primates studied—the mangabey (*Cercocebus atys*), stump-tail macaque (*Macaca speciosa*), tarsier (*Tarsius syrichta*), squirrel monkey (*Saimiri sciurea*), and silvered sakiwinki (*Pithecia monachus*)—have butyrylcholinesterase-rich nerve end-organs at the base of the epidermal ridges in the fingerball. Unlike Meissner corpuscles, which are nestled in the dermal papillae between the epidermal ridges, these flattened, small nerve end-organs are arranged regularly at the base of the epidermal ridges. In four of the five species the nerve end-organs are present only at the base of some of the ridges (Fig. 1); only in the mangabey are they present in every ridge (Fig. 2).

The cholinesterase-reactive nerve fibers which emerge from these end-organs join with those coming from the Meissner corpuscles to form large myelinated nerve fibers (Fig. 3). Only one silver-impregnated nerve fiber can be seen issuing from each end-organ, in contrast with the Meissner corpuscles from which issue several afferent nerve fibers (19). Other comparisons of this end-organ with Meissner's corpuscle are tabulated in Table II.

#### DISCUSSION AND SUMMARY

At the base of the epidermal ridges in the friction surface of human hands and feet are flattened hederiform terminations, or Merkel's disks (20), that somewhat resemble the end-organs described herein. Only 5 of the 49 species of primates studied have the small, flat, cholinesterase-rich nerve end-organs at the base of the epidermal ridges in friction surfaces. Although it is not possible to be sure of its function, this end-organ, together with Meissner's corpuscle, may be associated with tactile sensibility.

#### REFERENCES

1. Woollard, H. H.: Anatomy of peripheral sensation. Brit. Med. J., 2: 861, 1936.
2. Pacini, F.: *Nuovi organi scoperti nel corpo umano*. Pistoja, Cino, 59 pp., 1840.
3. Merkel, F.: *Ueber die Endigungen der sensiblen Nerven in der Haut der Wirbelthiere*, 214 pp., Rostock, H. Schmidt, 1880.
4. Gegenbaur, C.: Untersuchungen ueber die Tasthaare einiger Saeugetiere, Z. Wiss. Zool., 3: 13, 1851.
5. Krause, W.: Ueber Nervenendigungen. Z. rat. Med., 5: 28, 1859.
6. Krause, W.: Ueber Nervenendigung in den Geschlechtsorganen. Z. rat. Med., 28: 86, 1866.
7. Krause, W.: On the termination of nerves in the conjunctiva. J. Anat., 1: 346, 1867.
8. Krause, W.: Die Nervenendigung innerhalb der terminalen Koerperchen. Arch. f. Mikr. Anat. u. Phys., 6: 440, 1889.
9. Wagner, R., and Meissner, G.: Ueber das Vorhandensein bisher unbekannter eigen-thuemlicher Tastkoerperchen (Corpuscula tactus) in den Gefuehlswaerzchen der menschlichen Haut, und ueber die Endausbreitung sensativer Nerven. Nachr. Ges. wissensch. Goettingen., 2: 17, 1852.
10. Herbst, G.: *Die pacinischen Koerper und ihre Bedeutung: Ein Beitrag zur Kenntniss der Nervenprimitivfasern*. 144 pp. Goettingen, Vanderhoeck u. Ruprecht, 1848.
11. Golgi, C.: Della terminazione dei nerve nei

- tendini e di un nuovo apparato nervoso terminale muscolotendineo. Milano, Soc. Ital., Atti., 21: 464, 1878.
12. Mazzoni, V.: Osservazioni microscopiche sopra i cosiddetti corpuscoli terminali dei tendini dell'uomo e sopra alcune particolari piastre nervose superficiali che si trovano nei medesimi tendini. Bologna Accad. Sc., Mem., 1: 401, 1890.
13. Ruffini, A.: Di un nuovo organo nervoso terminale e sulla presenza dei corpuscoli di Golgi-Mazzoni nel connettivo sottocutaneo dei polpastrelli delle dita dell'uomo. Att. d. R. Accad. d. Lincei. Cl. di sc. fis., matemat. e nat., Roma, 1893, 4 s. vii, 7: 398, 1891.
14. Machida, H., Perkins, E., Montagna, W., and Giacometti, L.: The skin of primates. XXVII. The skin of the white-crowned mangabey (*Cercocebus atys*). Amer. J. Phys. Anthropol., 23: 165, 1965.
15. Montagna, W., Machida, H. and Perkins, E.: The skin of primates. XXVIII. The stump-tail macaque (*Macaca speciosa*). Amer. J. Phys. Anthropol., 24: 71, 1966.
16. Montagna, W. and Machida, H.: The skin of primates. XXXII. The Philippine tarsier (*Tarsius syrichta*). Amer. J. Phys. Anthropol., 25: 71-83, 1966.
17. Montagna, W. and Ellis, R. A.: Histology and cytochemistry of human skin. XII. Cholinesterase in the hair follicles of the scalp. J. Invest. Derm., 29: 151, 1957.
18. Winkelmann, R. K. and Schmit, R. W.: A simple silver method for nerve axoplasm. Staff Mtg. Mayo Clin., 32: 217, 1957.
19. Winkelmann, R. K.: *Nerve Endings in Normal and Pathologic Skin*. Springfield, Illinois, Charles C Thomas, 1960.
20. Miller, M. R., Ralston, H. J. and Kasahara, M.: The pattern of cutaneous innervation of the human hand, foot and breast. In *Advances in Biology of Skin, Vol. I, Cutaneous Innervation*, Montagna, W. (Ed.), Chap. I, New York, Pergamon Press, 1959.