

- Ito S, Wakamatsu K: An improved modification of permanganate oxidation that gives constant yield of pyrrole-2,3,5-tricarboxylic acid. *Pigment Cell Res* 7:141–144, 1994
- Palmer JS, Duffy DL, Box NF, *et al*: Melanocortin-1 receptor polymorphisms and risk of melanoma: Is the association explained solely by pigmentation phenotype? *Am J Hum Genet* 66:176–186, 2000
- Sambrook J, Fritsch EF, Maniatis T (eds). *Molecular Cloning: A Laboratory Manual*, 2nd edn. Cold Spring Harbor, NY: Cold Spring Harbor Laboratory, 1989

- Schiöth HB, Phillips SR, Rudzish R, Birch-Machin MA, Wikberg JES, Rees JL: Loss of function mutations of the human melanocortin 1 receptor are common and are associated with red hair. *Biochem Biophys Res Commun* 260:488–491, 1999
- Valverde P, Healy E, Jackson I, Rees JL, Thody AJ: Variants of the melanocyte-stimulating hormone receptor gene are associated with red hair and fair skin in humans. *Nat Genet* 11:328–330, 1995
- Wakamatsu K, Ito S, Rees JL: Usefulness of 4-Amino-3-hydroxyphenylalanine as a specific marker of pheomelanin. *Pigment Cell Res* 15:225–232, 2002

## LETTERS TO THE EDITOR

## Confocal Microscopy of the Skin in the Diagnosis of X-Linked Alport Syndrome

To the Editor:

Alport syndrome is an inherited disorder of type IV collagen, the major collagenous constituent of basement membranes (Timpl and Brown, 1996). The hallmark of the disease is persistent microscopic hematuria, often associated with proteinuria, progressive renal failure, ocular abnormalities, and high-tone sensorineural hearing loss (Kashtan, 1998). The majority (about 85%) of Alport kindred show X-linked dominant inheritance, which is caused by mutations in the COL4A5 gene located in the Xq22 region that encodes for the  $\alpha 5(\text{IV})$  chain of type IV collagen (Mochizuki *et al*, 1994; Renieri *et al*, 1996). Mutations of the COL4A5 gene result in the loss of  $\alpha 5(\text{IV})$  chain in basement membranes (Yoshioka *et al*, 1994); in general, absence of  $\alpha 5(\text{IV})$  expression in a male patient, or a mosaic distribution in a female, is diagnostic of X-linked Alport syndrome (Grunfeld, 2000).

$\alpha 5(\text{IV})$  is present in normal glomerular basement membrane (GBM) and also in the normal epidermal basement membrane (EBM) (Peissel *et al*, 1995); its absence results in typical ultrastructural lesions of the GBM, virtually diagnostic of the disease, whereas no morphologic abnormalities have been observed in the EBM (Kashtan *et al*, 1986; Nakanishi *et al*, 1994).

Immunohistochemical study of the skin, however, is at present considered the procedure of choice in evaluating a patient with microhematuria who is suspected of having X-linked Alport syndrome, being much less invasive than renal biopsy. Absence of  $\alpha 5(\text{IV})$  in the EBM, observed in nearly 80% of hemizygotes, or a segmental pattern in heterozygotes, is diagnostic of the syndrome (Kashtan, 1998; Kashtan, 1999; Pirson, 1999; Grunfeld, 2000).

Unfortunately, in most published series a number of patients exist in whom COL4A5 mutations are associated with a positive, linear staining (Kashtan and Michael, 1996; Kashtan, 1998; 1999).

Immunohistochemical demonstration of  $\alpha 5(\text{IV})$  expression is currently achieved by the standard indirect immunofluorescence method, a simple and highly specific technique. Yet, standard fluorescence microscopy has a somewhat low resolving power, depending upon the use of relatively thick (4–6  $\mu\text{m}$ ) tissue sections.

The aim of this study was to verify whether the use of alternative microscopy techniques for immunofluorescence could prevent the occurrence of “false negative” results. This was achieved

by confocal laser scanning microscopy (CLSM), which produces high-resolution images of thick biologic samples (Paddock, 1999).

We selected from a total of 45 probands with proven X-linked Alport syndrome those cases in which routine immunofluorescence for  $\alpha 5(\text{IV})$  revealed a positive, linear, and continuous staining pattern. Eight symptomatic patients were studied (four males and four females); clinical and molecular data are summarized in **Table I**. The diagnosis was based on the identification of a mutation on the COL4A5 gene and/or on the presence of the typical ultrastructural lesions of the GBM in renal biopsies performed on the patient or on an affected relative. Two patients (#1 and #4) had a negative family history, but showed a COL4A5 mutation and a typical ultrastructural appearance of the GBM. In patient #2 a COL4A5 mutation was not identified but a typical family history was present (her child displayed a negative  $\alpha 5(\text{IV})$  staining along the GBM). All male patients but one (#8) had proteinuria; conversely, proteinuria was present only in one female patient (#3). Renal function was normal in all patients. Mild neurosensorial deafness and a lens opacity was present in patient #6. Our work was performed with full approval of our institution and all experiments were conducted in compliance with the Helsinki Principles for laboratory work with human tissue.

Punch (3 mm) skin biopsies were performed at the axillary fold in six patients, and in three patients skin tissue was obtained during percutaneous renal biopsy. Mean age at biopsy was 23.2 y (range 6–45 y). Informed consent was obtained from all patients and/or their parents.

Unfixed skin samples were embedded in OCT, snap frozen in liquid-nitrogen-cooled isopentane, and stored at  $-80^{\circ}\text{C}$  until used. Ten samples of normal skin were obtained as controls at surgery from patients with malignant tumors (squamous cell carcinoma or melanoma). Immunohistochemistry was performed using monoclonal antibodies against  $\alpha 1(\text{IV})$  and  $\alpha 5(\text{IV})$  chains (Weislab, Lund, Sweden). Sections of all patients and controls were independently examined by two observers with a Nikon microscope equipped with epifluorescence illumination optics. The same sections were subsequently examined with a Sarastro 2000 confocal laser scanning microscope by a third investigator, without knowledge of the specimen category (patients *versus* controls).

Results of conventional fluorescence microscopy confirmed in all cases of Alport syndrome the presence of a linear, uninterrupted signal for  $\alpha 5(\text{IV})$ . Confocal microscopy, performed on the same specimens, revealed that the pattern of distribution of  $\alpha 5(\text{IV})$  was indeed abnormal, with the three-dimensional reconstruction of the EBM appearing as a discontinuous sheet. The disrupted pattern varied from focal interruptions (i.e., small to medium sized areas of negative staining, mostly linear in shape, irregularly distributed along the whole length of the examined EBM) to a coarsely granular distribution of the fluorescent dye (i.e., large, irregularly shaped areas of negative staining surrounded by rims or spots of positive staining) (see **Table II** and

Manuscript received July 15, 2002; revised January 28, 2003; accepted for publication February 6, 2003

Reprint requests to: Andrea Onetti Muda, M.D., Dipartimento di Medicina Sperimentale e Patologia, Università La Sapienza, Viale Regina Elena, 324 (Policlinico) I-00161 Roma, Italy; Email: [andrea.onettimuda@uniroma1.it](mailto:andrea.onettimuda@uniroma1.it)

Abbreviations: CLSM, confocal laser scanning microscopy; EBM, epidermal basement membrane; GBM, glomerular basement membrane.

**Table I. Clinical and molecular data**

Patient	Sex	Age at biopsy (y)	Family history	Microscopic hematuria	Hearing loss	Ocular lesions	Mutation Name	Exon	Reference
1	F	20	—	+	—	—	p.P456.P458del	21	Renieri <i>et al</i> , 1996
2	F	45	+	+	—	—	None		
3	F	36	+	+	—	—	p.G1214X	41	
4	F	21	—	+	—	—	c.4363_4364ins4	45	Massella <i>et al</i> , 1994
5	M	13	+	+	—	—	p.G325R	17	
6	M	23	+	+	+	+	c.IVS14 + 2T>C	4 (IVS)	
7	M	25	+	+	—	—	c.IVS14 + 2T>C	4 (IVS)	
8	M	6	+	+	—	—	p.P212del	11	

**Table II.  $\alpha 5$ (IV) chain distribution along the EBM**

Patient	Standard fluorescence microscopy	Confocal microscopy and three-dimensional reconstruction
1	Diffuse, homogeneous	Focal interruptions, small size, mostly linear, along the EBM
2	Diffuse, homogeneous	Focal interruptions, small size, irregular shape, along the EBM
3	Diffuse, homogeneous	Innumerable interruptions, very small size, irregular shape, along the EBM
4	Diffuse, homogeneous	Focal interruptions, small to medium size, mostly linear, along the EBM
5	Diffuse, with slight reduction of intensity at downward projections of rete ridges	Several interruptions, small to medium size, irregular shape, along the EBM
6	Diffuse, with slight reduction of intensity at downward projections of rete ridges	Coarsely granular signal, with large interruptions, along the EBM
7	Diffuse, homogeneous	Several interruptions, mainly of large size, irregular shape, along the EBM
8	Diffuse, homogeneous	Focal interruptions, small size, irregular shape, along the EBM



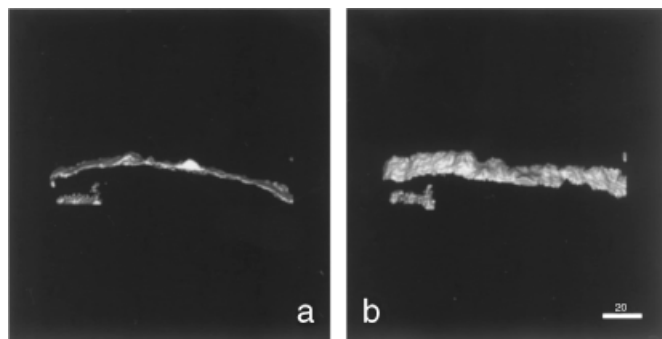

**Figure 2. Normal human skin.** Cryostat section immunostained for  $\alpha 5$ (IV) chain; indirect immunofluorescence using fluorescein isothiocyanate conjugated secondary antibody. (a), (b) Three-dimensional reconstruction of 30 consecutive optical sections; the reconstructed image is observed in front view (a) or has been partially rotated, showing the specimen from the top (b). Signal distribution along the dermo-epidermal junction is homogeneous, with no interruptions. Bar: 20  $\mu$ m.

Use of confocal microscopy allowed us to demonstrate that the apparent linearity of the fluorescent signal along the EBM was the result of an artifact; in a two-dimensional view, a negative spot that is positioned along the optical path of a positive signal will be prevented from being visible, conferring on the specimen an overall appearance of continuity. Three-dimensional reconstruction of the EBM, followed by rotation along its axis, made observation from different angles possible, thus revealing the hidden features of the region of interest. The sensitivity of immunofluorescence study of skin biopsies is greatly improved, and the number of false negative results is virtually eliminated.

An intriguing point of our study is the finding of a segmental distribution pattern in affected male patients, and a convincing explanation is not available. Faint staining for  $\alpha 5$ (IV) chain has

been described in male patients with COL4A5 mutations, however (Nakanishi *et al*, 1994; Naito *et al*, 1996), and the possibility exists that the use of a more accurate detection system like CLSM may reveal small areas of improper formation/incorporation of the triple helix.

The approach currently recommended to confirm a suspected diagnosis of Alport syndrome calls for the study of  $\alpha 5$ (IV) skin expression, followed, if not diagnostic, by kidney biopsy (Kashtan, 1999). Our data indicate that CLSM examination of the same tissue fragment could reveal a segmental diagnostic pattern, therefore postponing, or even preventing, a more invasive diagnostic procedure, and should be considered before kidney biopsy.

Andrea Onetti Muda, Laura Massella,\* Konstantinos Giannakakis, Alessandra Renieri,† Gianfranco Rizzoni,\* and Tullio Faraggiana  
Dipartimento di Medicina Sperimentale e Patologia, Università La Sapienza, Roma; \*Ospedale Bambino Gesù – IRCCS, Roma; †Genetica Medica, Università di Siena, Siena, Italy

## REFERENCES

- Belmont JW: Genetic control of X inactivation and processes leading to X-inactivation skewing. *Am J Hum Genet* 58:1101–1108, 1996
- Grunfeld JP: Contemporary diagnostic approach in Alport's syndrome. *Ren Fail* 22:759–763, 2000
- Guo C, Van Damme B, Vanrenterghem Y, Devriendt K, Cassiman JJ, Marynen P: Severe Alport phenotype in a woman with two missense mutations in the same COL4A5 gene and preponderant inactivation of the X chromosome carrying the normal allele. *J Clin Invest* 95:1832–1837, 1995
- Jais JP, Knebelmann B, Giatras I, *et al*: X-linked Alport syndrome: Natural history in 195 families and genotype-phenotype correlations in males. *J Am Soc Nephrol* 11:649–657, 2000
- Kashtan CE: Alport syndrome and thin glomerular basement membrane disease. *J Am Soc Nephrol* 9:1736–50, 1998
- Kashtan CE: Alport syndrome: Is diagnosis only skin-deep? *Kidney Int* 55:1575–1576, 1999

- Kashtan CE, Michael AF: Alport syndrome. *Kidney Int* 50:1445–1463, 1996
- Kashtan CE, Fish AJ, Kleppel M, Yoshioka K, Michael AF: Nephritogenic antigen determinants in epidermal and renal basement membranes of kindreds with Alport-type familial nephritis. *J Clin Invest* 78:1035–1042, 1986
- Massella L, Rizzoni G, Blasis R, *et al*: De-novo COL4A5 gene mutations in Alport's syndrome. *Nephrol Dial Transplant* 9:1408–1411, 1994
- Mochizuki T, Lemmink HH, Mariyama M, *et al*: Identification of mutations in the  $\alpha 3(\text{IV})$  and  $\alpha 4(\text{IV})$  collagen genes in autosomal recessive Alport syndrome. *Nat Genet* 8:77–81, 1994
- Naito I, Kawai S, Nomura S, Sado Y, Osawa G, and the Japanese Alport Network: Relationship between COL4A5 gene mutation and distribution of type IV collagen in male X-linked Alport syndrome. *Kidney Int* 50:304–311, 1996
- Nakanishi K, Yoshikawa N, Iijima K, *et al*: Immunohistochemical study of  $\alpha 1$ – $\alpha 5$  chains of type IV collagen in hereditary nephritis. *Kidney Int* 46:1413–1421, 1994
- Paddock SW: Confocal laser scanning microscopy. *Biotechniques* 27:992–1002, 1999
- Peissel B, Geng L, Kalluri R, *et al*: Comparative distribution of the  $\alpha 1(\text{IV})$ ,  $\alpha 5(\text{IV})$ , and  $\alpha 6(\text{IV})$  collagen chains in normal human adult and fetal tissues and in kidneys from X-linked Alport syndrome patients. *J Clin Invest* 96:1948–1957, 1995
- Pirson Y: Making the diagnosis of Alport's syndrome. *Kidney Int* 56:760–775, 1999
- Renieri A, Bruttini M, Galli L, *et al*: X-linked Alport syndrome: An SSCP-based mutation survey over all 51 exons of the COL4A5 gene. *Am J Hum Genet* 58:1192–1204, 1996
- Timpl R, Brown JC: Supramolecular assembly of basement membranes. *Bioessays* 18:123–132, 1996
- Yoshioka K, Hino S, Takemura T, *et al*: Type IV collagen  $\alpha 5$  chain. Normal distribution and abnormalities in X-linked Alport syndrome revealed by monoclonal antibody. *Am J Pathol* 144:986–996, 1994

## High Seroprevalence of Anti-*Mycoplasma Fermentans* Antibodies in Patients with Malignant Aphthosis

To the Editor:

Mycoplasmas are wall-less bacteria causing infections of mucosal tissue. Many mycoplasmas are commensals, others, such as *Mycoplasma (M) fermentans*, are associated with rheumatoid arthritis and other joint disorders (Schaefferbeke *et al*, 1996). Most, if not all, mycoplasmas contain macrophage activating components. Studies on a macrophage activator from mycoplasmas, comparable in activity with the lipopolysaccharide of gram-negative bacteria, led to the identification of macrophage-activating lipopeptide (MALP)-2 from *M. fermentans*. MALP-2 is a small lipopeptide originating from MALP-404, a 40 kDa large lipoprotein (Calcutt *et al*, 1999). MALP-2 and other mycoplasmal lipoproteins have an unusual N-terminus. It consists of a cysteine bearing a dihydroxypropyl group in thioether linkage. Both hydroxy groups are esterified with long chain fatty acids, whereas the amino group is free. This distinguishes mycoplasmal lipoproteins from those in walled bacteria. Mycoplasmal lipoproteins are exceptionally good antigens, because they have a built-in adjuvant site in the form of the lipid-substituted N-terminus. Thus, MALP-404 is an immunodominant determinant in *M. fermentans*. MALP-404 is expressed by most *M. fermentans* strains, including those isolated from the joints of patients with reactive arthritis (Mühlrad, unpublished).

Like other bacterial proteins, MALP-404 contains the peptide motif -G-----F, which can be presented by HLA-B51 (Falk *et al*, 1995). This transplantation antigen is associated with malignant aphthosis (Sakane *et al*, 1999). Malignant aphthosis (Adamantiades-Behçet's disease) is a chronic, multisystemic inflammatory disorder, which is clinically characterized by relapsing oral aphthous and genital ulcers, ocular, and vascular lesions. The disease may affect small and large vessels in almost all organs. Malignant aphthosis is a universal rare disorder with varying prevalence, occurring endemically in the Eastern Mediterranean area and in Central and East Asia, with a peak onset in the third decade of life (Zouboulis, 1999). A microbial infection has been implicated in the development of the disease to explain the strong inflammatory reactions observed (Zouboulis and May, in press), the activation of monocytes and macrophages, and the induction of proinflammatory cytokines and chemokines detected (Zouboulis *et al*, 2000; Alpsoy *et al*, 2003). Recently, several reports demonstrated that crude fractions of lipoproteins derived from different mycoplasma

strains showed macrophage-stimulatory activities by inducing the production of proinflammatory cytokines. For all these reasons, we investigated the presence of antibodies against MALP-404 in the sera of patients with malignant aphthosis and examined a possible correlation of *M. fermentans* infection with the disease in an ethic committee-approved case-control study.

The 22 patients [(10 female, 12 male; median age 37 y; originating from Germany (n = 3), Turkey (n = 12), and other countries (n = 7)] and 14 gender-, age-, and land of origin-matched healthy controls [(seven female, seven male; median age 36 y; originating from Germany (n = 4), Turkey (n = 7), and other countries (n = 3)] were recruited after providing written consent. Patients fulfilled the criteria of the International Study Group for Behçet's Disease (1990). The presence of the MALP-404 antigen was detected in the serum of the subjects examined by the western blot method. Demographic and background characteristics were displayed using summary statistics. The primary and secondary variables were evaluated using  $\chi^2$  tests. For all comparisons, a significance level of 0.05 was applied.

From the 22 patients with malignant aphthosis, seven (32%) were MALP-404-positive; among them three patients (14%) with



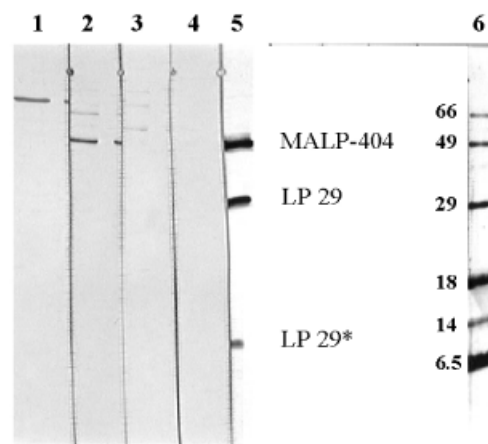

**Figure 1. Western blot of selected sera from patients with malignant aphthosis (Adamantiades-Behçet's disease).** Mycoplasma lipoprotein antigens were enriched by cold octyl glucoside extraction of a *M. fermentans* strain isolated from the knee joint of a rheumatoid arthritis patient. The antigen mixture was separated on sodium dodecyl sulfate-polyacrylamide gel electrophoresis and electroblotted to a PVDF membrane. Lanes 1 to 4: sera from patients with malignant aphthosis; lane 5: monoclonal antibodies against the indicated lipoproteins (positive control); lane 6: molecular weight markers. Note typical positive reaction to MALP-404 in lane 2, and strong reaction with an unidentified *M. fermentans* antigen in lane 1.

Manuscript received October 2, 2002; revised October 17, 2002; accepted for publication January 23, 2003

Address correspondence and reprint requests to: Prof. Dr. Christos C. Zouboulis, Department of Dermatology, University Medical Center Benjamin Franklin, The Free University of Berlin, Fabeckstrasse 60-62, 14195 Berlin, Germany. Email: zouboulis@medizin.fu-berlin.de

Abbreviations: M, mycoplasma; MALP, macrophage-activating lipopeptide.