## IMAGES IN CARDIOLOGY

# A Giant Crystal Ball in the Heart

Issam Abouliatim, MD, Erwan Flecher, MD, Olivier Fouquet, MD, Alain Leguerrier, MD

Rennes, France



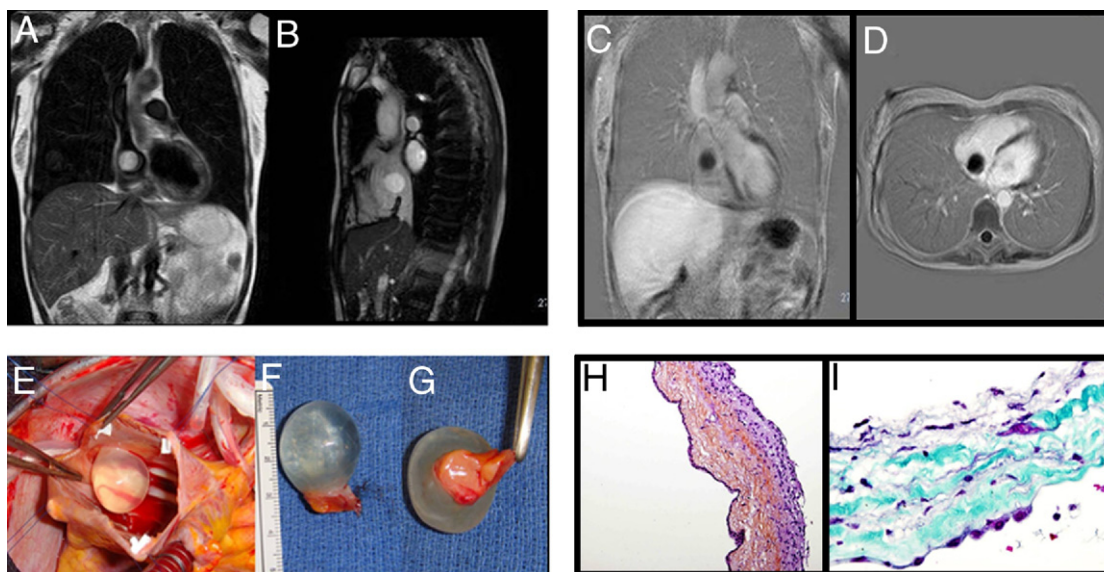

From the Department of  
Cardiothoracic and Vascular  
Surgery, Pontchaillou  
Hospital, Rennes, France.  
Manuscript received  
September 25, 2009;  
accepted October 8, 2009.

**A** 43-year-old woman with a prior history of isolated cutaneous erythematosus lupus treated by chloroquine alone was admitted for dyspnea. A computed tomography scan revealed an unexpected intracardiac mass. Cardiological examination, electrocardiogram, and chest X-ray revealed no data of interest. Transesophageal echocardiography indicated the cystic and mobile nature of the lesion, which was found attached to the free wall of the right atrium close to the inferior vena cava. Cardiac magnetic resonance imaging revealed a well-delimited  $26 \times 27$  mm round image, with a spontaneous isointense signal in T1 and hyperintense signal in T2 (**A to D**); after administration of contrast no peripheral or central enhanced signal was revealed. A completely transparent cyst with homogenous characteristics was fully excised under cardiopulmonary bypass (**E to I**, [Online Videos 1](#) and [2](#)). Bacteriological analysis was negative, and histological examination confirmed the diagnosis of an endocardial cyst of the right atrium (**E to I**). The post-operative course was uneventful.