

Coronary Endothelial Dysfunction Distal to Stent of First-Generation Drug-Eluting Stents

Yoshiaki Mitsutake, MD,* Takafumi Ueno, MD, PhD,* Shinji Yokoyama, MD, PhD,* Ken-ichiro Sasaki, MD, PhD,* Yusuke Sugi, MD, PhD,* Yasuyuki Toyama, MD,* Hiroshi Koiwaya, MD,* Masanori Ohtsuka, MD,* Takaharu Nakayoshi, MD,* Naoki Itaya, MD,* Hidetoshi Chibana, MD,* Tatsuyuki Kakuma, PhD,† Tsutomu Imaizumi, MD, PhD*

Kurume, Japan

Objectives This study sought to evaluate the relationship between coronary endothelial function and neointimal coverage after drug-eluting stent (DES) implantation.

Background The mechanisms of endothelial dysfunction after DES implantation remain to be fully elucidated. We hypothesized that poor neointimal coverage after DES implantation may be associated with endothelial dysfunction distal to the stent site.

Methods Sixty-six stable angina patients treated with a first-generation DES were enrolled. At 9-month follow-up, coronary endothelial function was evaluated with intracoronary infusion of incremental doses of acetylcholine (10^{-8} , 10^{-7} , and 10^{-6} mol/l) and nitroglycerin (200 μ g). Vascular responses at the segments proximal and distal to the stent site were angiographically and quantitatively measured. At the same time, the degree of neointimal coverage was evaluated using coronary angiography and classified into 4 grades: 0 (no coverage) to 3 (full coverage).

Results We divided the subjects into poor-coverage (grades 0 to 1, $n = 33$) and good-coverage (grades 2 to 3, $n = 33$) groups. Acetylcholine induced dose-dependent coronary vasoconstrictions in both groups. At the segment distal to the stent, the magnitude of vasoconstriction to acetylcholine in the poor-coverage group was significantly greater than in the good-coverage group ($p < 0.001$), whereas vasomotor responses proximal to the stent and vasodilation by nitroglycerine were similar between the 2 groups.

Conclusions Coronary endothelial dysfunction distal to the stent was associated with poor neointimal coverage after DES implantation. (J Am Coll Cardiol Intv 2012;5:966–73) © 2012 by the American College of Cardiology Foundation

From the *Division of Cardiovascular Medicine, Department of Internal Medicine, Kurume University School of Medicine, Kurume, Japan; and the †Biostatistics Center, Kurume University School of Medicine, Kurume, Japan. All authors have reported that they have no relationships relevant to the contents of this paper to disclose.

Manuscript received November 28, 2011; revised manuscript received May 24, 2012, accepted June 21, 2012.

The penetration of drug-eluting stents (DES), compared with bare-metal stents (BMS), has significantly reduced in-stent restenosis and target lesion revascularization after percutaneous coronary intervention (1,2). Despite these benefits, there is no evidence that DES improve mortality rates when compared with BMS use (1,2). Furthermore, the concerns of late stent thrombosis (LST) and very late stent thrombosis (VLST) after DES implantation have arisen (3,4). Although the incidences of LST and VLST are low, they occur steadily at a constant rate of 0.4% to 0.6% per year up to 3 years after first-generation DES implantation (sirolimus-eluting stents [SES] and paclitaxel-eluting stents [PES]) (5,6) and may be life threatening. The mechanisms of LST and VLST have not been fully elucidated. Several factors may be involved, such as patient-related issues, lesion characteristics, and procedural-related variables, as well as cessation of dual antiplatelet therapy (7). Previous histopathological studies have suggested that poor re-endothelialization may be associated with LST and VLST after DES implantation (8,9). Recently, several clinical studies have revealed coronary endothelial dysfunction at segments adjacent to the first-generation DES implanted site (10–12). Endothelial dysfunction is a well-known factor for thrombosis. Thus, poor re-endothelialization at the stent site and endothelial dysfunction adjacent to the stent site may work together to produce LST and VLST. In this context, we previously reported in the canine model of acute coronary syndrome that endothelium function was impaired distal to the thrombotic site of coronary arteries (13). However, as far as we know, there have been no clinical studies available in which poor re-endothelialization and adjacent endothelial function were investigated simultaneously in humans *in vivo*.

To evaluate the magnitude of endothelialization in human coronary arteries has been challenging. Imaging modalities such as intravascular ultrasound or coronary angiography are unsatisfactory. In this regard, coronary angiography has been used to visually evaluate and inspect the macroscopic pathology at the stent site. Several coronary angiographic observational data revealed poor neointimal coverage and thrombus formation at the first-generation DES implanted site (14–16). However, endothelial function was not examined in these studies and therefore the association of neointimal coverage with endothelial function has been unknown.

Accordingly, the objective of this study was to clarify the relationship between neointimal coverage and coronary endothelial function in patients treated with first-generation DES.

Methods

Study protocol. From January 2009 to June 2010, 66 patients diagnosed as having stable angina and treated with a

single DES for a *de novo* lesion were enrolled in this study. SES (Cypher, Cordis Corporation, Miami Lakes, Florida) were implanted in 40 patients, and PES (Taxus, Boston Scientific Corporation, Natick, Massachusetts) were implanted in 26 patients. All stents were implanted using standard percutaneous coronary intervention techniques. Follow-up coronary angiography, coronary endothelial function evaluation, and coronary angiography were performed 9 months after percutaneous coronary intervention. The following subjects were excluded from this study: acute and old myocardial infarction; clinical or angiographic history of coronary vasospasm; previous coronary bypass graft surgery; left main coronary artery lesion; bifurcation lesion requiring 2 stents; chronic total occlusions; in-stent restenosis lesion; angiographic in-stent restenosis by follow-up angiography; symptomatic congestive heart failure; severe left ventricular dysfunction (ejection fraction <30%); and severe valvular heart disease. This study was approved by the institutional review board of Kurume University, and all patients provided written informed consent.

Medication regimen. All patients received aspirin (100 mg/day) and clopidogrel (75 mg/day) during the follow-up period. Statin and renin-angiotensin system inhibitor, including angiotensin-converting enzyme inhibitor and angiotensin receptor blocker were administered daily to all patients. These drugs may have salutary effects on coronary endothelial function (17–19).

Evaluation of coronary endothelial function. Coronary endothelial function was estimated by measuring coronary vasomotion in response to acetylcholine (ACh) at 9-month follow-up. All vasoactive medications, including calcium channel blockers, long-acting nitrates, angiotensin-converting enzyme inhibitors, angiotensin receptor blockers, and beta-blockers, were discontinued at least 48 h before the test. After baseline angiography, endothelium-dependent vasomotor response was evaluated by intracoronary infusion of incremental doses of ACh at 10^{-8} , 10^{-7} , and 10^{-6} mol/l for 2 min. At least 3 min was allowed between each infusion. If clinically needed, a temporary pacemaker was inserted through the femoral vein. Subsequently, endothelium-independent vasomotor response was tested after an intracoronary bolus infusion of nitroglycerin (NTG) (200 μ g). Angiography was repeated every 30 s for 2 min after each drug infusion. The maximal vasomotor responses to ACh and NTG infusion were determined by quantitative coronary angiography with a

Abbreviations and Acronyms

ACh	= acetylcholine
BMS	= bare-metal stent(s)
DES	= drug-eluting stent(s)
LST	= late stent thrombosis
NTG	= nitroglycerin
PES	= paclitaxel-eluting stent(s)
rs	= Spearman rank correlation coefficient
SES	= sirolimus-eluting stent(s)
VLST	= very late stent thrombosis



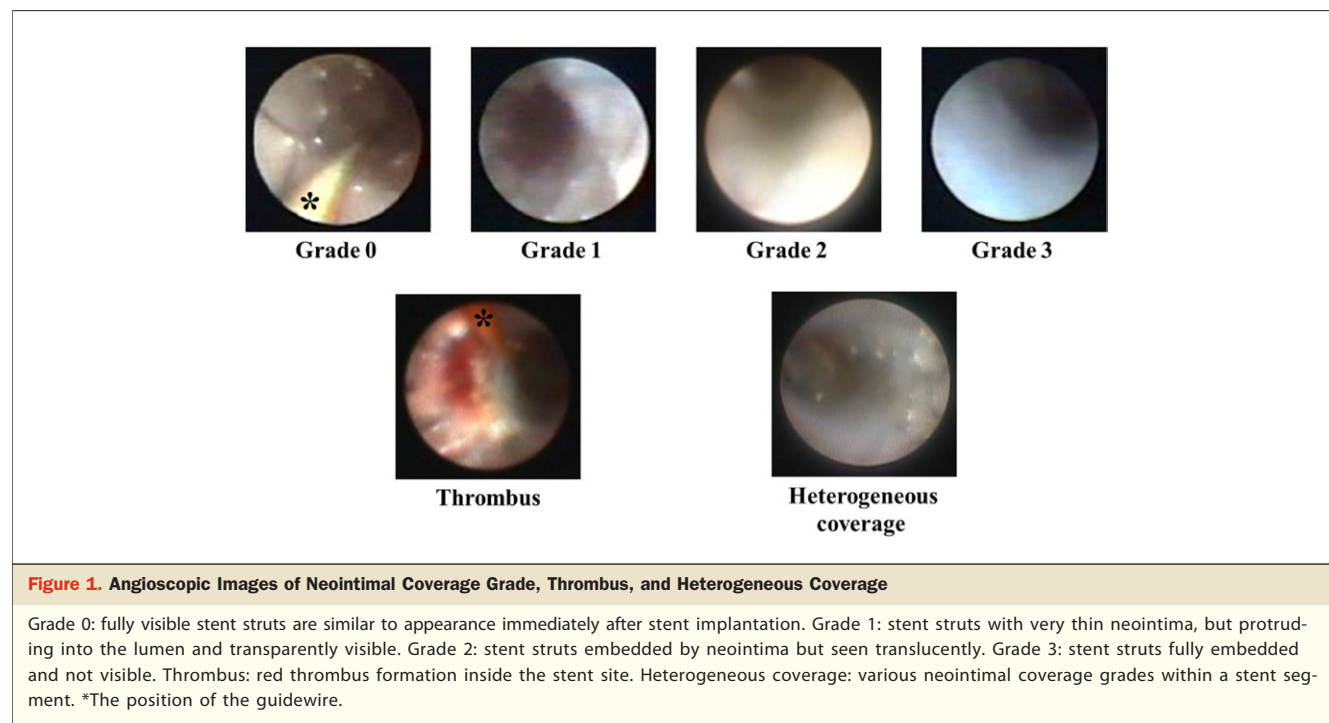

CAAS II system (Pie Medical BV, Maastricht, the Netherlands). Quantitative coronary angiography measurements were performed by an independent blinded reviewer. Two segments, 5 to 15 mm proximal and distal to the stent, were analyzed. Additionally, as a reference, we evaluated an angiographically normal segment in another vessel. If the stent was in the right coronary artery, an angiographically normal segment as far away as possible from the stent was analyzed as the reference. The same segments were identified by anatomic landmarks and assessed at each measurement. Changes in the vessel diameter in response to Ach and NTG infusion were calculated as the percentage of changes versus the baseline coronary diameter.

Angioscopic procedures and evaluation. Angioscopy was performed after assessment of endothelial function. We used a balloon occlusion type of coronary angioscopy (VecmovaNEO, FiberTech, Tokyo, Japan). Details about the procedure and specifications for these devices have been described elsewhere (20). Briefly, the angioscopic fiber was placed distal to the stent and was manually pulled back from distal to proximal segment of the stent under careful angioscopic and angiographic guidance. When the field of view was flushed clear of blood with lactated Ringer’s solution, inflation of the occlusion balloon was constantly maintained. Each angioscopic image acquisition took from 15 to 25 s, and all sequences were recorded on digital video disks for subsequent offline analysis. Angioscopic images were evaluated with a focus on the following: 1) the dominant degree of neointimal coverage over the stent; 2) existence of thrombus inside the stent; and 3) presence of heterogeneous

neointimal coverage in the entire stent (Fig. 1). The degree of neointimal coverage over the stent was classified into 4 grades as previously described (14–16): grade 0, fully visible stent struts similar to immediately after stent implantation; grade 1, stent struts with very thin neointimal coverage, but protruded into the lumen and transparently visible; grade 2, stent struts embedded by neointima, but seen translucently; and grade 3, stent struts fully embedded and not visible by angioscopy. If various grades were seen in the stent, we judged this as heterogeneous coverage, and the dominant pattern in the entire stent was used as the grade of the stent. Thrombus inside the stent was defined on the basis of the criteria adopted by the European Working Group on Coronary Angioscopy (21). The angioscopic analysis was performed offline by 2 independent observers (Observers 1 and 2), who were blinded to patient and stent information and to the result of endothelial function evaluation. If there was a disagreement between the 2 observers, a third observer was recruited to resolve the conflict.

Statistical analysis. Statistical analysis was performed using the SPSS (version 11.0, SPSS Inc., Chicago, Illinois). All continuous data are given as mean \pm SD or median (interquartile range), according to their normal or not normal distribution. Before statistical analysis, normalcy and homogeneity of the variances were tested using Kolmogorov-Smirnov test and Levene test. Categorical variables are presented as number or percentage. To analyze the association between the neointimal coverage and the vascular response to Ach, we performed Spearman rank

Table 1. Baseline Patient, Lesion, and Procedural Characteristics

	Poor-Coverage Group (n = 33)	Good-Coverage Group (n = 33)	p Values
Age, yrs	69.4 ± 8.4	69.0 ± 9.6	0.86
Men	25 (75.8)	22 (66.7)	0.59
Body mass index, kg/m ²	24.0 ± 4.3	24.0 ± 3.5	0.95
Systolic blood pressure, mm Hg	136.9 ± 10.8	133.0 ± 7.8	0.10
Diastolic blood pressure, mm Hg	68.2 ± 9.0	66.9 ± 13.1	0.64
Hypertension	22 (66.7)	26 (78.8)	0.41
LDL cholesterol, mg/dl	121.6 ± 31.0	111.2 ± 33.5	0.19
HDL cholesterol, mg/dl	52.1 ± 10.6	47.0 ± 11.3	0.06
Dyslipidemia	16 (48.5)	17 (51.5)	1.00
Hemoglobin A1c, %	6.2 ± 0.8	6.0 ± 0.8	0.48
Diabetes mellitus	18 (54.5)	14 (42.4)	0.46
Smoking	15 (45.5)	11 (33.3)	0.45
Family history of CAD	5 (15.2)	2 (6.1)	0.43
CKD, eGFR <60 ml/min/1.73 m ²	7 (21.2)	7 (21.2)	1.00
Left ventricular ejection fraction, %	66.0 ± 6.9	65.2 ± 8.2	0.68
Medications			
Statin	19 (57.6)	18 (54.6)	1.00
Antidiabetic drug	13 (39.4)	13 (39.4)	1.00
ACEI or ARB	20 (60.6)	17 (51.5)	0.62
Calcium-channel blocker	18 (54.6)	13 (39.4)	0.32
Beta-blocker	13 (39.4)	12 (36.4)	1.00
Pre-diameter stenosis, %	76.0 ± 14.0	79.6 ± 10.2	0.24
AHA/ACC type B2 or C	20 (60.6)	19 (57.6)	1.00
Stent deployment pressure, atm	12.8 ± 3.1	12.6 ± 3.7	0.86
Stent diameter, mm	3.1 ± 0.3	3.0 ± 0.4	0.87
Stent length, mm	25.8 ± 6.5	23.7 ± 6.0	0.18
Sirolimus-eluting stent	21 (63.6)	19 (57.6)	0.80
Coronary artery lesion			
Left anterior descending	8 (24.2)	5 (15.2)	0.38
Left circumflex	20 (60.6)	17 (51.5)	0.47
Right	5 (15.2)	11 (33.3)	0.15

Values are mean ± SD or n (%).

ACC = American College of Cardiology; ACEI = angiotensin-converting enzyme inhibitor; AHA = American Heart Association; ARB = angiotensin receptor blocker; CAD = coronary artery disease; CKD = chronic kidney disease; eGFR = estimated glomerular filtration rate; HDL = high-density lipoprotein; LDL = low-density lipoprotein.

correlation test. Comparisons within groups on percentage of changes in vessel diameter were performed by analysis of variance for repeated measurements. For intergroup comparisons, unpaired t test or Mann-Whitney *U* test was applied in continuous variables, and chi-square test or Fisher exact test was used in categorical variables. The group and location differences on percentage of changes in vessel diameter were tested by 2-way analysis of variance for repeated measurements. To identify factors that were independently associated with endothelial dysfunction, linear regression analyses were used. Including only variables with a *p* < 0.05 on simple linear regression test, forward stepwise multivariate regression analysis was performed. A 2-tailed *p* value <0.05 was considered statistically significant.

Results

The degree of vasoconstriction to 10^{-8} , 10^{-7} , and 10^{-6} mol/l Ach at the distal segment to the stent had a significant correlation with the grade of neointimal coverage, respectively (Ach 10^{-8} , Spearman rank correlation coefficient [*rs*] = 0.24, *p* = 0.04; Ach 10^{-7} , *rs* = 0.37, *p* < 0.01; and Ach 10^{-6} , *rs* = 0.29, *p* = 0.01), but not at the proximal segment to the stent. For further evaluation, we divided our subjects into the 2 groups according to the grade of neointimal coverage as previously described (14). There were 33 patients in the good-coverage group (grades 2 to 3) and 33 in the poor-coverage group (grades 0 to 1). The baseline patient, lesion, and procedural characteristics were similar in the 2 groups (Table 1). Follow-up data are listed in Table 2.

Table 2. Patient Characteristics at Follow-Up

	Poor-Coverage Group (n = 33)	Good-Coverage Group (n = 33)	p Values
Systolic blood pressure, mm Hg	122.7 ± 11.3	122.2 ± 8.6	0.85
Diastolic blood pressure, mm Hg	67.4 ± 7.3	68.8 ± 8.1	0.47
LDL cholesterol, mg/dl	82.3 ± 23.9	89.9 ± 23.2	0.19
HDL cholesterol, mg/dl	53.8 ± 11.4	49.5 ± 12.0	0.14
Hemoglobin A1c, %	6.0 ± 0.5	6.2 ± 1.0	0.34
Medications			
Statin	33 (100)	33 (100)	1.00
Antidiabetic drug	13 (39.4)	16 (48.5)	0.62
ACEI or ARB	33 (100)	33 (100)	1.00
Calcium-channel blocker	17 (51.5)	15 (45.5)	0.81
Beta-blocker	18 (54.6)	15 (45.5)	0.62
Aspirin + clopidogrel	33 (100)	33 (100)	1.00

Values are mean ± SD or n (%).
Abbreviations as in Table 1.

Because the data of in-stent late loss did not show normality and homogeneity of variance, we have reported medians (interquartile range) of in-stent late loss and performed Mann-Whitney *U* test for comparison. There was a trend toward greater in-stent late loss in the good-coverage group than in the poor-coverage group, but it was not statistically significant ($p = 0.07$) (Table 3). In addition, no adverse cardiac events occurred during the follow-up period, and no patients showed in-stent restenosis on follow-up angiography.

Coronary endothelial function. In both groups, Ach induced dose-dependent vasoconstrictions significantly at the segments both proximal ($p < 0.01$) and distal ($p < 0.01$) to the stent. Vasoconstrictions to Ach were significantly greater at the segment distal to the stent than at the one proximal to the stent in both groups ($p < 0.01$). At the segment proximal to the stent, coronary vasomotor responses to Ach were similar between the 2 groups ($p = 0.50$) (Fig. 2). In

contrast, vasoconstrictions to Ach distal to the stent in the poor-coverage group were significantly greater than in the good-coverage group ($p < 0.001$) (Fig. 2). Endothelium-independent vasodilation to NTG distal to the stent was similar between the 2 groups (Fig. 2). Comparing SES and PES, coronary vasomotor responses to Ach and NTG were similar at the segments both proximal and distal to the stent (proximal: $p = 0.97$; distal: $p = 0.47$).

Angioscopic findings. The distribution of dominant neointimal coverage grading is shown in Table 3. Thrombus and heterogeneous coverage were more frequently observed in the poor-coverage group than in the good-coverage group (Table 3). Comparing SES and PES, PES showed a higher incidence of thrombus and heterogeneous coverage than SES did (thrombus: 57.7% [15 of 26] vs. 22.5% [9 of 40], $p < 0.01$; heterogeneous coverage: 53.9% [14 of 26] vs. 12.5% [5 of 40], $p < 0.01$, PES vs. SES, respectively).

Table 3. Angiographic and Angioscopic Findings at Follow-Up

	Poor-Coverage Group (n = 33)	Good-Coverage Group (n = 33)	p Values
In-stent late loss, mm	0.10 (0–0.38)	0.40 (0.03–0.60)	0.07
Grade of neointimal coverage (SES/PES)			
0	9 (7/2)	—	—
1	24 (14/10)	—	—
2	—	17 (12/5)	—
3	—	16 (7/9)	—
In-stent thrombus, %	20 (60.6)	4 (12.1)	<0.001
SES/PES	9/11	0/4	—
Heterogeneous coverage, %	14 (42.4)	5 (15.2)	0.03
SES/PES	5/9	0/5	—

Values are median (interquartile range), n, or n (%).
PES = paclitaxel-eluting stent(s); SES = sirolimus-eluting stent(s).

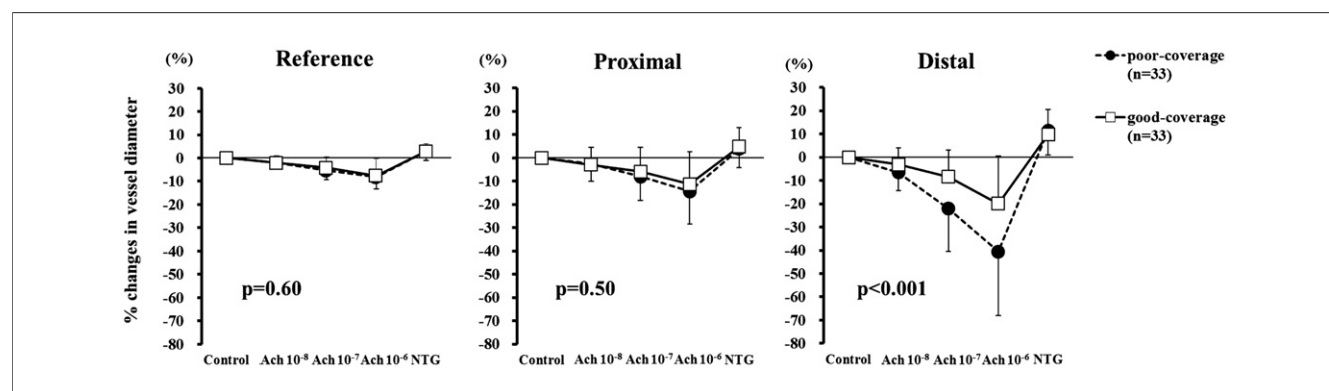

Figure 2. Changes in Vessel Diameter in Response to Ach and NTG Infusion

Expressed as percentage of changes versus the baseline diameter. The p values indicate difference between the poor-coverage group and the good-coverage group. Ach = acetylcholine; NTG = nitroglycerin.

Independent factors of endothelial dysfunction distal to the stent after first-generation DES implantation. A linear regression analysis was performed to determine the factors of vasomotor response to Ach (10^{-6} mol/l) distal to the stent. Type of stent (SES or PES), existence of heterogeneous neointimal coverage, and patient and lesion variables were not associated with the vasomotion to Ach distal to the stent. The presence of intrastent thrombus, poor coverage (grade 0 or 1) or good coverage (grade 2 or 3), and the grade of neointimal coverage (grades 0 to 3) were significantly associated with the magnitude of vasoconstriction to Ach (10^{-6} mol/l) distal to the stent in a simple linear regression ($p < 0.001$, $p = 0.001$, and $p = 0.01$, respectively). In a stepwise multivariate regression analysis, the presence of intrastent thrombus and the poor coverage or good coverage were determined as the independent factors of endothelial dysfunction distal to the stent after first-generation DES implantation ($p < 0.001$ and $p = 0.04$, respectively) (Table 4).

Discussion

The present study demonstrated that coronary vasoconstriction in response to Ach at the segment distal to the stent site was significantly greater in the group with poor neointimal coverage estimated by coronary angiography than that in the group with good neointimal coverage at 9-month follow-up

after first-generation DES implantation. In this study, in-stent thrombus formation and heterogeneous neointimal coverage were more frequently observed in the poor-coverage group than in the good-coverage group. Our findings suggest that coronary endothelial function distal to the stent could be deteriorated by the impaired arterial healing at the stent after DES implantation.

Coronary endothelium-dependent vasomotor response after DES implantation. In the present study, vasomotor response to Ach distal to the stent was significantly different between the poor-coverage group and the good-coverage group. The questions are raised whether this difference has been affected by the systemic factors or the stent type. In these respects, first, the difference in vasomotor responses was not due to the atherosclerotic risk factors, medications, lesion characteristics, and procedural-related factors, because they were similar in the 2 groups at both baseline and follow-up. Second, this vasomotor response distal to the DES site was not caused by systemic vascular response, because vasoconstrictive responses to Ach were similar between the 2 groups and vasodilation by NTG were similar between the 2 groups at the reference segment. Third, vasomotor responses to Ach or NTG were similar between SES and PES. Therefore, vasoconstriction to Ach distal to the stent could be related to a local-regional response regardless of the stent type.

Table 4. Independent Factors of Endothelial Dysfunction Distal to the Stent* After First-Generation DES Implantation

	Simple Regression		Stepwise Multivariate Regression		
	r	p Values	Beta Coefficient	p Values	Adjusted R ²
Presence of thrombus	−0.42	<0.001	−0.42	<0.001	0.23
Poor-coverage group/ good-coverage group†	0.41	0.001	0.27	0.04	

*Vascular motion in response to acetylcholine (10^{-6} mol/l) at segment distal to drug-eluting stent (DES). †Poor coverage = grade 0 or 1; good coverage = grade 2 or 3.

Under healthy endothelial conditions, Ach causes vasodilation by inducing the release of nitric oxide. By contrast, if endothelial dysfunction exists, paradoxical vasoconstrictive response to Ach is observed because of a disturbed nitric oxide release and vasoconstriction of the vascular smooth muscle (22). In the present study, the vasoconstriction to Ach distal to the stent was more intense in the poor-coverage group than in the good-coverage group, whereas the vasodilator response to NTG was similar between the 2 groups, which indicated functional impairment of the endothelium and preserved vascular smooth muscle dilator function. In the previous studies, although coronary vasoconstriction to Ach was observed in both SES and PES, endothelium-dependent vasomotion in BMS was preserved at 6 to 9 months after stenting (10–12). A possible explanation for this difference may be that re-endothelialization is nearly completed after BMS implantation (23), but not after DES implantation (8,9). Accordingly, endothelium-dependent vasoconstriction distal to the stent may be associated with the incomplete re-endothelialization and/or endothelial dysfunction at the stented site after SES and PES implantation.

Arterial healing and re-endothelialization after DES implantation.

Delayed arterial healing is a well-known phenomenon after SES and PES implantation in the previous pathological or imaging-modality studies (8,9,14–16). In this study, coronary angiography revealed the individual variation of arterial healing within SES or PES. Most notably, the prevalence of thrombus was more frequent in the poor-coverage group than in the good-coverage group, because it has been reported that not only the lack of neointimal coverage in stent struts correlates with thrombus formation (24), but also that the presence of uncovered struts without re-endothelialization is the most powerful predictor of thrombus formation (9). Detection of poor neointimal coverage and/or thrombus formation by coronary angiography in this study could indicate the existence of impaired re-endothelialization, although it may be difficult to confirm the impaired re-endothelialization in clinical settings. Thus, there could be differences in terms of in-stent re-endothelialization between the poor-coverage group and the good-coverage group.

Re-endothelialization at the stent site and endothelium-dependent vasomotor response distal to the stent. The underlying mechanisms of impaired endothelium-dependent vasomotor response distal to the DES site have not been well recognized. Our data demonstrate that the severities of endothelium-dependent vasoconstriction distal to the stent were associated with the impaired arterial healing, such as poor neointimal coverage and thrombus formation at the stent site, whereas endothelium-dependent vasomotion proximal to the stent was comparable in all subjects. Possible mechanisms for impaired endothelial function distal to the stent are considered as follows. First,

the antiproliferative drugs may have locally diffused through vaso vasorum to the nonstented distal segments, leading to impaired endothelial function distal to the stent after DES implantation (25). Second, we have previously demonstrated in the canine model of acute coronary syndromes that the adhesive interaction between activated platelets and leukocytes plays an important role in endothelial injuries of the coronary artery distal to the thrombotic site. Namely, the lack of full endothelialization of the DES site would predispose thrombus formation at the stent site. The thrombi formed at the stent site release several vasoactive substances that are shed into the distal site of the stent and would impair the distal endothelial function as we demonstrated in the canine model (13,26). Although the pathophysiology at the DES site was different from that at the artificially created stenosis in our previous canine model of acute coronary syndromes, the common pathophysiological findings between them may be localized inflammatory reactions at the culprit site. Thus, several cytotoxic substances released from the DES site might be responsible for impaired endothelial function distal to the stent.

Study limitations. First, this study was a relatively small, nonrandomized single-center study. Second, our study ended at 9 months after DES implantation, thus our results refer to this specific point. Moreover, it remains unknown whether endothelial dysfunction associated with DES would persist beyond 9 months. Finally, the clinical outcome of our results in the long term remains unknown. To overcome the previously mentioned limitations, a prospective, randomized multicenter, long-term follow-up study will be required.

Clinical implication. It is important to detect coronary endothelial dysfunction in patients with coronary artery disease, because coronary endothelial dysfunction has been indicated as an independent predictor of atherosclerotic disease progression and cardiovascular event rates (27). Furthermore, the previous histopathological study documented that the occurrence and existence of uncovered struts complicated by a dysfunctional endothelium remain the primary cause of LST or VLST in DES (8,9). The present study is a first report to reveal the relationship between delayed arterial healing and coronary endothelial function within the first-generation DES.

Conclusions

This study demonstrates that coronary endothelial dysfunction distal to the stent is associated with poor neointimal coverage at the stent site at 9 months after first-generation DES implantation.

Acknowledgments

The authors gratefully acknowledge the technical assistance of Miss Eiko Ogura and the staff in the cardiac catheterization laboratory in Kurume University Hospital.

Reprint requests and correspondence: Dr. Takafumi Ueno, Division of Cardiovascular Medicine, Department of Internal Medicine, Kurume University School of Medicine, 67 Asahi-machi, Kurume 830–0011, Japan. E-mail: takueno@med.kurume-u.ac.jp.

REFERENCES

1. Stone GW, Moses JW, Ellis SG, et al. Safety and efficacy of sirolimus- and paclitaxel-eluting coronary stents. *N Engl J Med* 2007;356:998–1008.
2. Stetter C, Wandel S, Allemann S, et al. Outcomes associated with drug-eluting and bare-metal stents: a collaborative network meta-analysis. *Lancet* 2007;370:937–48.
3. McFadden EP, Stabile E, Regar E, et al. Late thrombosis in drug-eluting coronary stents after discontinuation of antiplatelet therapy. *Lancet* 2004;364:1519–21.
4. Ong AT, McFadden EP, Regar E, de Jaegere PP, van Domburg RT, Serruys PW. Late Angiographic Stent Thrombosis (LAST) events with drug-eluting stents. *J Am Coll Cardiol* 2005;45:2088–92.
5. Daemen J, Wenaweser P, Tsuchida K, et al. Early and late coronary stent thrombosis of sirolimus-eluting and paclitaxel-eluting stents in routine clinical practice: data from a large two-institutional cohort study. *Lancet* 2007;369:667–78.
6. Wenaweser P, Daemen J, Zwahlen M, et al. Incidence and correlates of drug-eluting stent thrombosis in routine clinical practice: 4-year results from a large 2-institutional cohort study. *J Am Coll Cardiol* 2008;52:1134–40.
7. Iakovou I, Schmidt T, Bonizzoni E, et al. Incidence, predictors, and outcome of thrombosis after successful implantation of drug-eluting stents. *JAMA* 2005;293:2126–30.
8. Joner M, Finn AV, Farb A, et al. Pathology of drug-eluting stents in humans: delayed healing and late thrombotic risk. *J Am Coll Cardiol* 2006;48:193–202.
9. Finn AV, Joner M, Nakazawa G, et al. Pathological correlates of late drug-eluting stent thrombosis: strut coverage as a marker of endothelialization. *Circulation* 2007;115:2435–41.
10. Hofma SH, van der Giessen WJ, van Dalen BM, et al. Indication of long-term endothelial dysfunction after sirolimus-eluting stent implantation. *Eur Heart J* 2006;27:166–70.
11. Shin DI, Kim PJ, Seung KB, et al. Drug-eluting stent implantation could be associated with long-term coronary endothelial dysfunction. *Int Heart J* 2007;48:553–67.
12. Kim JW, Suh SY, Choi CU, et al. Six-month comparison of coronary endothelial dysfunction associated with sirolimus-eluting stent versus paclitaxel-eluting stent. *J Am Coll Cardiol Interv* 2008;1:65–71.
13. Eguchi H, Ikeda H, Murohara T, et al. Endothelial injuries of coronary arteries distal to thrombotic sites: role of adhesive interaction between endothelial P-selectin and leukocyte sialyl LewisX. *Circ Res* 1999;84:525–35.
14. Kotani J, Awata M, Nanto S, et al. Incomplete neointimal coverage of sirolimus-eluting stents: angioscopic findings. *J Am Coll Cardiol* 2006;47:2108–11.
15. Awata M, Kotani J, Uematsu M, et al. Serial angioscopic evidence of incomplete neointimal coverage after sirolimus-eluting stent implantation: comparison with bare-metal stents. *Circulation* 2007;116:910–6.
16. Awata M, Nanto S, Uematsu M, et al. Heterogeneous arterial healing in patients following paclitaxel-eluting stent implantation: comparison with sirolimus-eluting stents. *J Am Coll Cardiol Interv* 2009;2:453–8.
17. Egashira K, Hirooka Y, Kai H, et al. Reduction in serum cholesterol with pravastatin improves endothelium-dependent coronary vasomotion in patients with hypercholesterolemia. *Circulation* 1994;89:2519–24.
18. Mancini GB, Henry GC, Macaya C, et al. Angiotensin-converting enzyme inhibition with quinapril improves endothelial vasomotor dysfunction in patients with coronary artery disease. The TREND (Trial on Reversing ENdothelial Dysfunction) study. *Circulation* 1996;94:258–65.
19. Naya M, Tsukamoto T, Morita K, et al. Olmesartan, but not amlodipine, improves endothelium-dependent coronary dilation in hypertensive patients. *J Am Coll Cardiol* 2007;50:1144–9.
20. Sakai S, Mizuno K, Yokoyama S, et al. Morphologic changes in infarct-related plaque after coronary stent placement: a serial angiography study. *J Am Coll Cardiol* 2003;42:1558–65.
21. den Heijer P, Foley DP, Hillege HL, et al. The “Ermenonville” classification of observations at coronary angiography: evaluation of intra- and inter-observer agreement: European Working Group on Coronary Angiography. *Eur Heart J* 1994;15:815–22.
22. Anderson TJ. Assessment and treatment of endothelial dysfunction in humans. *J Am Coll Cardiol* 1999;34:631–8.
23. Grewe PH, Deneke T, Machraoui A, Barmeyer J, Müller KM. Acute and chronic tissue response to coronary stent implantation: pathologic findings in human specimen. *J Am Coll Cardiol* 2000;35:157–63.
24. Farb A, Burke AP, Kolodgie FD, Virmani R. Pathological mechanisms of fatal late coronary stent thrombosis in humans. *Circulation* 2003;108:1701–6.
25. Sahler LG, Davis D, Saad WE, Patel NC, Lee DE, Waldeman DL. Comparison of vasa vasorum after intravascular stent placement with sirolimus drug-eluting and bare metal stents. *J Med Imaging Radiat Oncol* 2008;52:570–5.
26. Ikeda H, Koga Y, Oda T, et al. Free oxygen radicals contribute to platelet aggregation and cyclic flow variations in stenosed and endothelium-injured canine coronary arteries. *J Am Coll Cardiol* 1994;24:1749–56.
27. Schächinger V, Britten MB, Zeiher AM. Prognostic impact of coronary vasodilator dysfunction on adverse long-term outcome of coronary heart disease. *Circulation* 2000;101:1899–906.

Key Words: angiography ■ drug-eluting stent ■ endothelial function ■ neointima.