



Asociación Colombiana de Infectología

www.elsevier.es/infectio



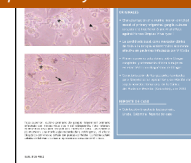

CASE REPORT

Lepromatous leprosy and human immunodeficiency virus co-infection associated with phenomenon of Lucio versus immune reconstitution inflammatory syndrome



Héctor Alejandro Serrano-Coll^a, Juan Camilo Beltrán-Alzate^a, Sonia Milena Buitrago^b, Nora Cardona-Castro^{a,*}

^a Instituto Colombiano de Medicina Tropical – Universidad CES, Cra 43^a # 52 Sur 99, Medellín, Colombia

^b Empresa Social del Estado Jose Cayetano Vásquez, Cra. 5 # 26-02 Av. Santander, Puerto Boyacá, Colombia

Received 19 August 2015; accepted 27 October 2015

Available online 4 February 2016

KEYWORDS

Leprosy;
Lucio's phenomenon;
Immune reconstitution inflammatory syndrome (IRIS);
Human immunodeficiency virus (HIV);
Highly active antiretroviral therapy (HAART);
Mycobacterium leprae;
Mycobacterium lepromatosis

Abstract Diffuse lepromatous leprosy (DLL) is a severe clinical outcome of lepromatous leprosy (LL). The aetiological cause is believed to be different from *Mycobacterium leprae*. A new species, *Mycobacterium lepromatosis*, was identified from a group of Mexican patients with DLL, and severe leprosy reactional state type 3 (Lucio's phenomenon). However, a total sequencing of its genome is necessary to prove the existence of this new species. This is a report on a non-typical Colombian case of leprosy – HIV coinfection, associated with an immune reconstitution inflammatory syndrome clinically compatible with a leprosy reaction type 3 or Lucio's phenomenon.

© 2016 ACIN. Published by Elsevier España, S.L.U. This is an open access article under the CC BY-NC-ND license (<http://creativecommons.org/licenses/by-nc-nd/4.0/>).

* Corresponding author.

E-mail address: ncardona@ces.edu.co (N. Cardona-Castro).

<http://dx.doi.org/10.1016/j.infect.2015.10.011>

0123-9392/© 2016 ACIN. Published by Elsevier España, S.L.U. This is an open access article under the CC BY-NC-ND license (<http://creativecommons.org/licenses/by-nc-nd/4.0/>).

PALABRAS CLAVE

Lepra;
Fenómeno de Lucio;
Síndrome de
reconstitución
inmunológica (SRI);
Virus de
Inmunodeficiencia
Humana (VIH);
Terapia
antirretroviral de
gran actividad
(HAART);
*Mycobacterium
leprae*;
*Mycobacterium
lepromatosis*

Lepra lepromatosa y coinfección con el virus de la inmunodeficiencia humana asociada a fenómeno de Lucio versus síndrome inflamatorio de reconstitución inmune

Resumen La lepra difusa (LLD) es una variedad de la lepra lepromatosa (LL), frecuente en México. El agente etiológico se cree que es diferente a *Mycobacterium leprae* y se considera una especie nueva denominada *Mycobacterium lepromatosis*, hecho que no se ha comprobado. El reporte de este caso se realiza para dar a conocer el cuadro clínico atípico que presentó una paciente colombiana con coinfección VIH-LL variedad difusa (LLD), asociado a síndrome de reconstitución inmunológica, compatible clínicamente con una leproreacción tipo 3 o fenómeno de Lucio.

© 2016 ACIN. Publicado por Elsevier España, S.L.U. Este es un artículo Open Access bajo la licencia CC BY-NC-ND (<http://creativecommons.org/licenses/by-nc-nd/4.0/>).

Introduction

Diffuse lepromatous leprosy (DLL) is a severe clinical outcome of lepromatous leprosy. A new species, *Mycobacterium lepromatosis*, was identified from a group of Mexican patients with DLL, and severe leprosy reactional state type 3 (phenomenon of Lucio), however total sequence of its genome is necessary to probe the existence of this new species.¹

The phenomenon of Lucio was described for Lucio and Alvarado in 1852 and it was redefined by Latapí in 1948, until now this reactional outcome is object of debate for clinicians and scientists due to its confuse pathogenesis. Clinically, the immune hypersensitivity triggered by bacterial antigens is associated with constitutional symptoms, necrotizing vasculitis, sepsis, and in some cases death.²⁻⁴

In addition, the advent of human immunodeficiency virus (HIV) and routine use of highly effective antiretroviral therapy (HAART) in patients with Hansen's disease may relate to other events as immune reconstitution inflammatory syndrome (IRIS), which may occur in 40% of patients with HIV and HAART.^{5,6} This syndrome characterizes by a paradoxical inflammatory condition because of immune restoration generated by antiretrovirals. In patients with HIV-leprosy, IRIS has been generally associated with inflammatory processes such leprosy-reactions type1, in contrast current clinical case shows a leprosy reaction type 3 or phenomenon of Lucio.^{3,4,7,8}

Case description

Colombian female patient, 37 years old, on July 2013 consulted by one month of recurrent febrile episodes and multiple skin ulcers in lower limbs since one year ago. On physical examination patient has signs as pinna oedema, loss of the bilateral external third of eyebrows, chronic indurated lesions in abdomen, pigmented scarring lesions in lower limbs that patient refers as an episode of ulcers

during the pregnancy in 2006. Patient relates that since 3 years ago, her skin began to become smooth and shiny, associated with occasional nosebleeds, headache and tenderness infiltration in hands and feet. In addition, patient has skin ulcers with burning pain associated with local oedema and serous-hematic and purulent discharge. Patient refers weight loss of 4 kg in 6 months. She relates that seven days ago her spouse died by AIDS. Patient was hospitalized with study diagnosis of ecthyma gangrenosum, vasculitis by HIV, anaemia, sepsis, and leprosy.

Laboratory exams: haemoglobin 6,9; red cells morphology microcytic hypochromic, leukocytes 3.300, 70% neutrophils, platelets 230.000. Functional hepatic tests in normal ranges. Skin biopsy reported bacillary index (BI)=3 plus. Patient diagnosed as DLL and Lucio's phenomenon. Multidrug therapy (MDT-MB) initiated with dapsone+rifampicin+clofazimine. HIV viral load was 480.474 copies/ml; CD4/CD8=0.8%, total CD4T lymphocytes (helper): 170 cells/ μ l, total CD8T cells (cytotoxic suppressor): 202 cells/ μ l; CD3T lymphocyte subpopulations: 377 cells/ μ l). Besides MDT, patient received abacavir/lamivudine plus lopinavir/ritonavir.

After three weeks of treatment for HIV and leprosy, the patient consulted for fever associated with multiple bullous lesions with reticular pattern in upper limbs and proximal third of the lower extremities. In addition, lesions ulcerated are evident with erythematous, dirty background, serum-hematic secretion, some with necrotic aspect, and signs of inflammation and infection. Also, refers numbness and paresthesias in the hands and feet (Figs. 1 and 2).

Physical examination reported a malnourished patient, in poor general conditions, bilateral infiltration in auricular lobes, thinning of the nasal septum, and some skin oedematous lesions in abdomen. Simplified neurological examination showed thickening and pain on palpation of the auricular, ulnar, median, radial, posterior tibial, and common fibular nerves, with anaesthesia in glove and sock pattern (hands and feet), also mild resorption of the distal phalanx of the fifth finger of left hand. The rest of the physical exam described a patient with well cardiopulmonary



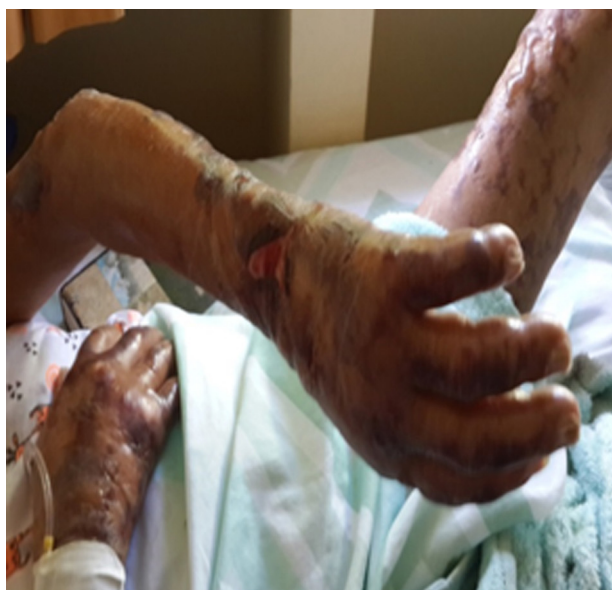

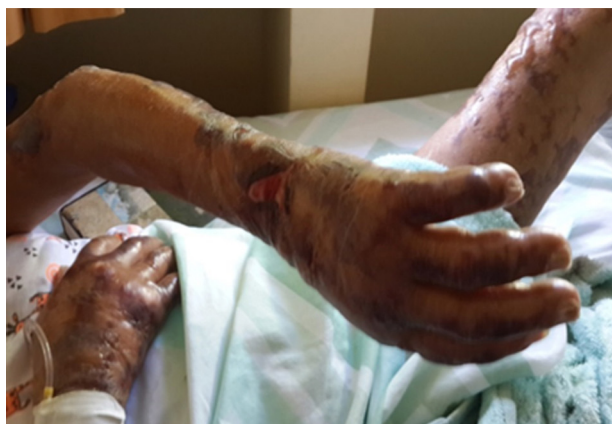

Figures 1 and 2 Bullous lesions and phlyctenules of erythematous borders, irregulars, compatible with necrotizing vasculitis (Lucio's phenomenon).

conditions, no evidence of masses or organ enlargement in abdomen.

Complementary tests included serology for detection of IgM antibodies to phenolic glycolipid 1 (PGL-1), exhibited high positive titers. Furthermore, DNA extracted from skin biopsy tested by Sanger sequencing technique was performed in Professor Stewart Cole's laboratory (Global Health Institute, Ecole Polytechnique Fédérale de Lausanne, Switzerland); ruling out the infection caused by *M. lepromatosis*. Results reported *M. leprae* European genotype 3-I as the cause of DLL.

After two months of hospitalization and medical management with antiretrovirals, MDT-MB, trimethoprim sulfamethoxazole 160/800 mg and rifampin 600 mg per day, the patient was discharged due to favourable clinical evolution, showing healing of skin lesions in upper and lower limbs (Fig. 3), and improvement of HIV viral load.

The patient did not receive treatment with thalidomide and/or steroids as it is recommended for some authors,⁶ the patient received 600 mg/day of rifampicin as the only measure to treat Lucio reaction.⁹



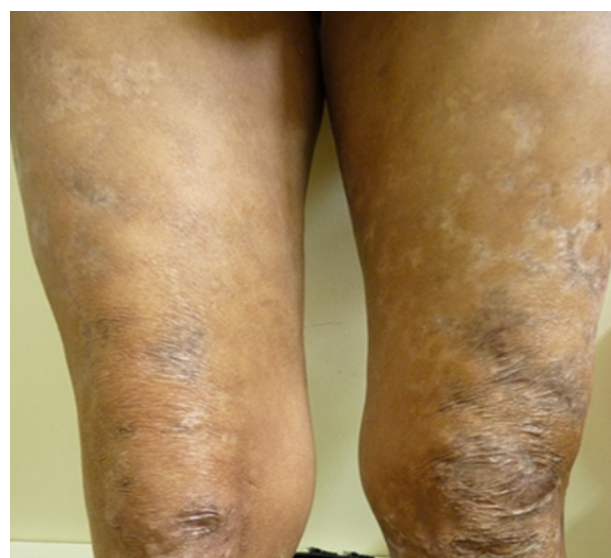

Figure 3 Scars of lesions in lower limbs after treatment.

Discussion

This case reports an atypical type 3 reaction in a LL-HIV coinfection after HAART. Patient had a diagnosis of phenomenon of Lucio based in clinical symptoms (cutaneous blisters, bullae, skin sloughing and necrotizing vasculitis involving upper and lower limb areas),^{10,11} and she was treated for Lucio reaction with rifampicin 600 mg per day. However, it is noteworthy that IRIS in patients with Hansen's disease is often associated to reaction type 1, usually within the first six months after initiation of HAART, or in patients with advanced stages of HIV can occur in an earlier time.⁶⁻⁸

Another non-typical case was reported in India by Arakkal et al.¹² in which described a patient with HIV and IRIS, associated with erythema nodosum leprosum (ENL), which allowed unmask silent lepromatous infection after four weeks of starting HAART. In addition, Cusini et al.¹³ described a case of a Brazilian man living in Switzerland infected with HIV and manifestations of ENL and LL after starting HAART, which was classified as a rare form of IRIS. Therefore, different states reactional to LR1 as ENL or Lucio phenomenon could be generated as a result of IRIS expression in patients with HIV co-infection leprosy, shortly after starting HAART.^{12,13}

The pathophysiological mechanisms responsible for IRIS are known incompletely. This syndrome is believed to be the result of immune reconstitution unbalanced way of effector and regulatory T cells in patients receiving antiretroviral therapy. Immune reconstitution during HAART generates the expression of regulatory T cells that may be defective in its function and in number, thus inhibiting their ability to suppress the expression of pro-inflammatory cytokines, which would be responsible for the appearance of focal and systemic signs and symptoms of inflammation.^{14,15}

One deduction that arises for this atypical clinical case is that due to the high bacillary load, added to an improvement in immune response caused by HAART allowed the formation of immune complexes (IC). These IC deposited in the walls of capillaries and arterioles triggering the migration

of phagocytic and inflammatory cells thereby causing clinical symptoms of necrotizing vasculitis that could resemble a phenomenon of Lucio. The atypical clinical manifestations described after starting HAART could be explained by the activation of TH1 response, which generates increased activity of macrophages, activation of complement and generation of inflammatory cytokines (IL6, IL10, IL22). This response of immune hypersensitivity type 3, allowed the emergence of ulcerative lesions resulting from thrombosis in the deep and superficial vessels, which generated the sloughing of large areas of skin, associated with vesicles, blisters and bullae.^{2-4,8,10}

M. lepromatosis has been postulated as the causal agent of DLL and phenomenon of Lucio,¹ however, although it was suspected that *M. lepromatosis* was causing this clinical case, it was ruled out, confirming *M. leprae*.

Therefore, this shows how far we know about clinical and immunological aspects of leprosy,¹¹ which arises the need for further research to understand and visualize the complexity of these phenomena of immune hypersensitivity affecting patients with Hansen's disease, limiting their quality of life or sometimes leading them to death by our lack of knowledge of these special cases.

Ethical disclosures

Protection of human and animal subjects. The authors declare that no experiments were performed on humans or animals for this investigation.

Confidentiality of data. The authors declare that no patient data appears in this article.

Right to privacy and informed consent. The authors declare that no data that enables identification of the patient appears in this article.

Funding

Colciencias Grant code: 325656933516.

Conflict of interest

The authors have no conflict of interest to declare.

References

1. Han XY, Jessurun J. Severe leprosy reactions due to *Mycobacterium lepromatosis*. *Am J Med Sci*. 2013;345(1):65-9, <http://dx.doi.org/10.1097/MAJ.0b013e31826af5fb>
2. Helmer KA, Fleishfresser I, Kucharski-Esmanhoto LD, Neto JF, Santamaria JR. Fenômeno de Lúcio (eritema necrosante) na gestação. *Ann Bras Dermatol*. 2004;79:205-10.
3. Ranugha P, Chandrashekar L, Kumari R, Thappa DM, Badhe B. Is it Lucio phenomenon or necrotic erythema nodosum leprosum? *Indian J Dermatol*. 2013;58(2):160, <http://dx.doi.org/10.4103/0019-5154.108087>
4. Kamath S, Vaccaro SA, Rea TH, Ochoa MT. Recognizing and managing the immunologic reactions in leprosy. *J Am Acad Dermatol*. 2014;71(4):795-803, <http://dx.doi.org/10.1016/j.jaad.2014.03.034>
5. Bussone G, Charlier C, Bille E, Caux F, Lévy A, Viard J-P, et al. Unmasking leprosy: an unusual immune reconstitution inflammatory syndrome in a patient infected with human immunodeficiency virus. *Am J Trop Med Hyg*. 2010;83(1):13-4.
6. Talhari C, de Lima LC, Araujo JR, Chrusciak A, Talhari S. Immune reconstitution inflammatory syndrome or upgrading Type 1 reaction? Report of two AIDS patients presenting a shifting from borderline lepromatous leprosy to borderline tuberculoid leprosy. *Lepr Rev*. 2008;79:429-35.
7. Bhat R, Pinto M, Dandakeri S, Kambil S. Ulcerating type 1 lepra reaction mimicking lazarine leprosy: an unusual presentation of immune reconstitution inflammatory syndrome in an HIV-infected patient. *Int J STD AIDS*. 2013;24(12):992-4.
8. Chang CC, Sheikh V, Sereti I. Immune reconstitution disorders in patients with HIV infection: from pathogenesis to prevention and treatment. *Curr HIV/AIDS Rep*. 2014.
9. López A. Fenómeno de Lucio. *Rev Asoc Co-lomb Dermatol*. 1993;2:80-1.
10. Misra DP, Parida JR, Chowdhury AC, Pani KC, Kumari N, Krishnani N, Agarwal V. Lepa reaction with Lucio phenomenon mimicking cutaneous vasculitis. *Case Rep Immunol*. 2014;2014:641989, <http://dx.doi.org/10.1155/2014/641989>
11. Nunzie E, Ortega Cabrera LV, Macanchi Moncayo FM, Ortega Espinosa PF, Clapasson A, Massone C. Lucio leprosy with Lucio's phenomenon, digital gangrene and anticardiolipin antibodies. *Lepr Rev*. 2014;85(3):194-200.
12. Arakkal GK, Damarla SV, Chanda GM. Immune reconstitution inflammatory syndrome unmasking erythema nodosum leprosum: a rare case report. *Indian J Dermatol*. 2015;60(February (1)):106.
13. Cusini A, Günthard HF, Weber R, Huber M, Kamarashev J, Bertisch B, et al. Lepromatous leprosy with erythema nodosum leprosum as immune reconstitution inflammatory syndrome in an HIV-1 infected patient after initiation of antiretroviral therapy. *BMJ Case Rep*. 2009;2009.
14. Walker NF, Scriven J, Meintjes G, Wilkinson RJ. Immune reconstitution inflammatory syndrome in HIV-infected patients. *HIV AIDS (Auckl)*. 2015;7:49-64.
15. Sharma SK, Soneja M. HIV & immune reconstitution inflammatory syndrome (IRIS). *Indian J Med Res*. 2011;134(December (6)):866-77.