

9p21 deletion in pcLBCL, leg type

- Jagtap P, Soriano FG, Virag L, Liaudet L, Mabley J, Szabo E *et al.* (2002) Novel phenanthridinone inhibitors of poly(ADP-ribose) synthetase: potent cytoprotective and anti-shock agents. *Crit Care Med* 30:1071–82
- Jagtap P, Szabo C (2005) Poly(ADP-ribose) polymerase and the therapeutic effects of its inhibitors. *Nat Rev Drug Discov* 4:421–40
- Kehe K, Raithel K, Kreppel H, Jochum M, Worek F, Thiermann H (2008) Inhibition of poly(ADP-ribose) polymerase (PARP) influences the mode of sulfur mustard (SM)-induced cell death in HaCaT cells. *Arch Toxicol* 82: 461–70
- Lamar JM, Iyer V, Dipersio CM (2008) Integrin alpha3beta1 potentiates TGFbeta-mediated induction of MMP-9 in immortalized keratinocytes. *J Invest Dermatol* 128:575–86
- Le NT, Xue M, Castelnoble LA, Jackson CJ (2007) The dual personalities of matrix metalloproteinases in inflammation. *Front Biosci* 12: 1475–87
- Li H, Liang J, Castrillon DH, DePinho RA, Olson EN, Liu ZP (2007) FoxO4 regulates tumor necrosis factor alpha-directed smooth muscle cell migration by activating matrix metalloproteinase 9 gene transcription. *Mol Cell Biol* 27:2676–86
- Matsuzaki T, Amakawa K, Yamaguchi K, Ishizaka A, Terashima T, Matsumaru A *et al.* (2006) Effects of diesel exhaust particles on human neutrophil activation. *Exp Lung Res* 32: 427–39
- Okayama Y (2005) Oxidative stress in allergic and inflammatory skin diseases. *Curr Drug Targets Inflamm Allergy* 4:517–9
- Pacher P, Liaudet L, Bai P, Mabley JG, Kaminski PM, Virag L *et al.* (2003) Potent metalloporphyrin peroxynitrite decomposition catalyst protects against the development of doxorubicin-induced cardiac dysfunction. *Circulation* 107:896–904
- Pacher P, Liaudet L, Bai P, Virag L, Mabley JG, Hasko G *et al.* (2002) Activation of poly(ADP-ribose) polymerase contributes to development of doxorubicin-induced heart failure. *J Pharmacol Exp Ther* 300:862–7
- Pacher P, Szabo C (2005) Role of poly(ADP-ribose) polymerase-1 activation in the pathogenesis of diabetic complications: endothelial dysfunction, as a common underlying theme. *Antioxid Redox Signal* 7: 1568–80
- Ross R, Gillitzer C, Kleinz R, Schwing J, Kleinert H, Forstermann U *et al.* (1998) Involvement of NO in contact hypersensitivity. *Int Immunol* 10:61–9
- Rowe A, Farrell AM, Bunker CB (1997) Constitutive endothelial and inducible nitric oxide synthase in inflammatory dermatoses. *Br J Dermatol* 136:18–23
- Schreiber V, Dantzer F, Ame JC, de Murcia G (2006) Poly(ADP-ribose): novel functions for an old molecule. *Nat Rev Mol Cell Biol* 7:517–28
- Shall S, De Murcia G (2000) Poly(ADP-ribose) polymerase-1: what have we learned from the deficient mouse model? *Mutat Res* 460:1–15
- Soriano FG, Virag L, Szabo C (2001) Diabetic endothelial dysfunction: role of reactive oxygen and nitrogen species production and poly(ADP-ribose) polymerase activation. *J Mol Med* 79:437–48
- Szabo E, Virag L, Bakondi E, Gyure L, Hasko G, Bai P *et al.* (2001) Peroxynitrite production, DNA breakage, and poly(ADP-ribose) polymerase activation in a mouse model of oxazolone-induced contact hypersensitivity. *J Invest Dermatol* 117:74–80
- Trouba KJ, Hamadeh HK, Amin RP, Germolec DR (2002) Oxidative stress and its role in skin disease. *Antioxid Redox Signal* 4: 665–73
- Virag L, Bai P, Bak I, Pacher P, Mabley JG, Liaudet L *et al.* (2004) Effects of poly(ADP-ribose) polymerase inhibition on inflammatory cell migration in a murine model of asthma. *Med Sci Monit* 10:BR77–83
- Virag L, Szabo C (2002) The therapeutic potential of poly(ADP-ribose) polymerase inhibitors. *Pharmacol Rev* 54:375–429
- Virag L, Szabo E, Bakondi E, Bai P, Gergely P, Hunyadi J *et al.* (2002) Nitric oxide-peroxynitrite-poly(ADP-ribose) polymerase pathway in the skin. *Exp Dermatol* 11:189–202
- Zingarelli B, Salzman AL, Szabo C (1998) Genetic disruption of poly(ADP-ribose) synthetase inhibits the expression of P-selectin and intercellular adhesion molecule-1 in myocardial ischemia/reperfusion injury. *Circ Res* 83:85–94
- Zozulya AL, Reinke E, Baiu DC, Karman J, Sandor M, Fabry Z (2007) Dendritic cell transmigration through brain microvessel endothelium is regulated by MIP-1alpha chemokine and matrix metalloproteinases. *J Immunol* 178:520–9

9p21 Deletion in Primary Cutaneous Large B-Cell Lymphoma, Leg Type, May Escape Detection by Standard FISH Assays

Journal of Investigative Dermatology (2009) **129**, 238–240; doi:10.1038/jid.2008.224; published online 14 August 2008

TO THE EDITOR

Primary cutaneous large B-cell lymphoma, leg type is a neoplastic proliferation of large, atypical B-lymphocytes, typically presenting with rapidly growing, reddish-brown plaques and tumors on the lower legs (Cerroni *et al.*, 2005; Willemze *et al.*, 2005). The 5-year survival rate is around 50% (Willemze *et al.*, 2005). The main adverse prognostic factors include advanced age, presence of multiple skin lesions, and

location on the leg (Kodama *et al.*, 2005; Grange *et al.*, 2007). Recently, deletion at chromosome region 9p21 has been associated with a poor prognosis, predicting a 5-year survival rate of 27% as compared to 100% in cases without deletion (Senff *et al.*, 2007). Among different techniques for the identification of the 9p21 deletion, such as multiplex ligation-dependent probe amplification or array-based comparative genomic hybridization (CGH), interphase fluores-

cence *in situ* hybridization (FISH) employing commercially available probes (Vysis) has evolved as standard method (Wiesner *et al.*, 2005; Dijkman *et al.*, 2006; Senff *et al.*, 2007). The assessment of clinical, histopathological, and molecular genetic features in each patient with primary cutaneous large B-cell lymphoma, leg type, is crucial for individualized management decisions, which may range from local radiotherapy to aggressive systemic chemotherapy.

Here we show that determination of 9p21 deletions may require more sophisticated approaches than the aforementioned

Abbreviations: BAC, bacterial artificial chromosome; CGH, comparative genomic hybridization; FISH, fluorescence *in situ* hybridization

tioned standard FISH assay. The study was approved by the institutional ethical review board and was conducted according to the Declaration of Helsinki Principles, and patient consent was obtained. An 84-year-old male patient presented with a 3-month history of reddish, rapidly growing, grouped tumors on the left lower leg (Figure 1a). Histopathology revealed morphologic and phenotypic features of large B-cell lymphoma, leg type (Figure 1b). No systemic involvement was found after complete staging investigations and a diagnosis of primary cutaneous large B-cell lymphoma, leg type was made. FISH did not show a 9p21 deletion (Figure 2a),

but despite the presumed good prognosis the disease was progressive with onset of new lesions. To define genomic aberrations more precisely, we used array-based CGH, which is a powerful technique allowing genome-wide analysis of chromosomal changes at a high resolution in a single experiment (Zielinski *et al.*, 2005). In addition to other genomic changes, array-based CGH identified, in contrast to the standard FISH, a 100 kb sized deletion at 9p21 (Figure 2b).

To further analyze these discrepant results, we compared size and exact physical location of the commercial probe and the bacterial artificial

chromosome (BAC) clone RP11-149I2, which was deleted according to array-CGH. The comparison revealed that the commercial probe actually includes the deleted region. However, as the commercial probe is significantly larger than the bacterial artificial chromosome clone, it also covers large areas outside of the deleted region and therefore hybridization of this probe does not result in a detectable reduction of the FISH signal (Figure 2a and c). We next repeated FISH using bacterial artificial chromosome clone RP11-149I2 from the 9p21 region, which confirmed that this region was indeed deleted (Figure 2d).

On the basis of the progressive clinical course and on the confirmed 9p21 deletion a systemic anthracycline-based chemotherapy in combination with rituximab was started, instead of the initially performed radiotherapy. Radiotherapy was selected as first treatment choice, because of the patient's advanced age and his poor health. The skin lesions disappeared completely under chemotherapy.

This case shows that standard FISH analysis using commercially available probes may not be sufficient to detect small but prognostically important 9p21 deletions. Other region-specific approaches, such as multiplex ligation-dependent probe amplification or tiling-

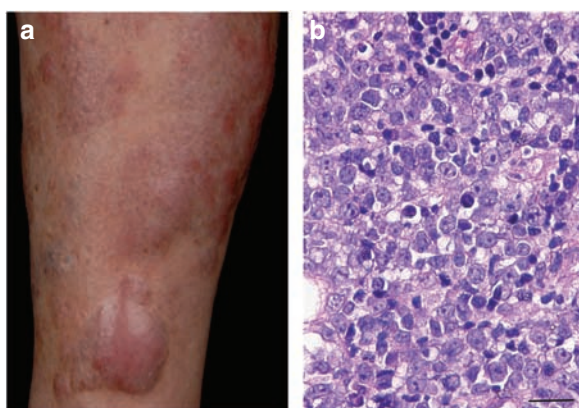

Figure 1. Clinical and histological picture. (a) Reddish, grouped plaques and tumors on the left lower leg. (b) Dense, diffuse infiltrate of large, atypical lymphocytes with predominant round cell morphology (immunoblasts; bar = 20 μ m).

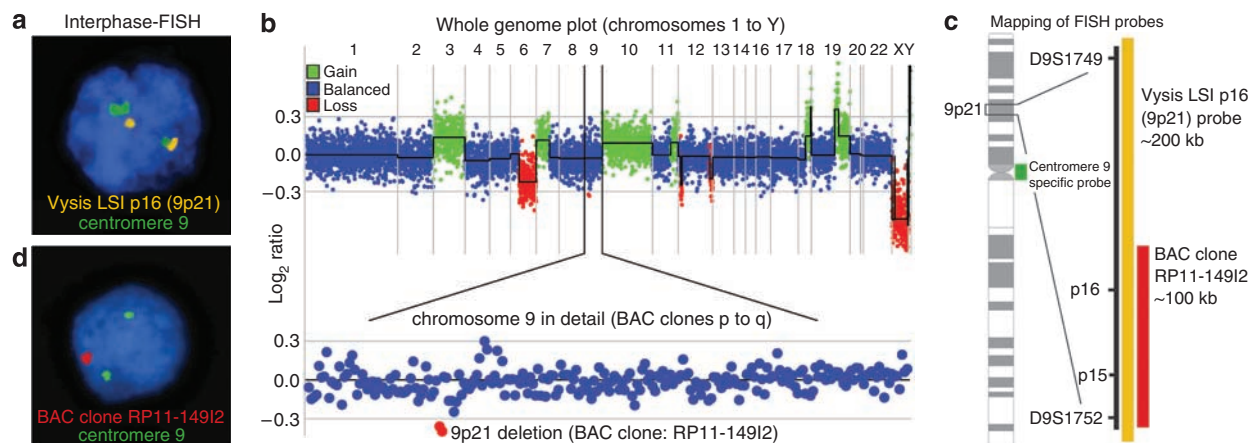

Figure 2. Molecular genetic results. (a) Interphase-FISH using the Vysis LSI p16 (9p21) probe (yellow signal) and a centromere 9 control probe (green signal), shows two signals of each probe suggesting no 9p21 deletion. (b) Array-based CGH shows gains on chromosome 3, 7, 10, 11, 18, and 19 as well as losses on 6, 9 and 12. The two red overlapping dots on chromosome 9 represent both the BAC clone RP11-149I2, which was printed in duplicate on our array. The two representations of this particular BAC clone were assigned slightly different mapping information so that the results for each spot become visible. For each spot an almost identical \log_2 ratio was measured demonstrating the accuracy and reproducibility of array-CGH for this region. (c) Size and mapping of the commercial Vysis LSI p16 (9p21) probe and the clone RP11-149I2 on chromosome region 9p21. (d) FISH using the BAC clone RP11-149I2 detects the 9p21 deletion. The two green control probes confirm two chromosomes 9; one red signal indicates the 9p21 deletion.

path arrays, may have a superior resolution and may evolve to important alternatives to FISH. Genome-wide, high-resolution analyses—as applied here—yield additional information as compared to region-specific approaches and have therefore the potential to identify additional genomic regions of prognostic relevance. This case demonstrates that all molecular genetic results should be considered critically under the light of the clinical picture.

CONFLICT OF INTEREST

The authors state no conflict of interest.

ACKNOWLEDGMENTS

We thank Peter Lichter, Bernhard Radlwimmer, and Grischa Toedt from the Deutsches Krebsforschungszentrum, Heidelberg, Germany, for providing BAC microarrays and Ruthild Weber, Institute of Human Genetics, University of Bonn, Germany, for providing the BAC clone. This study was supported by the Jubilaeumsfonds of the Oesterreichische Nationalbank Grant No. 12480. Anna C. Obenaus is funded by the PhD-Program Molecular Medicine of the Medical University of Graz.

Thomas Wiesner¹, Anna C. Obenaus², Jochen B. Geigl², Eva-Maria Vallant², Michael R. Speicher², Regina Fink-Puches¹, Helmut Kerl¹ and Lorenzo Cerroni¹

¹Department of Dermatology, Medical University of Graz, Graz, Austria and ²Institute of Human Genetics, Medical University of Graz, Graz, Austria
E-mail: lorenzo.cerroni@meduni-graz.at

REFERENCES

- Cerroni L, Gatter H, Kerl H (2005) Large B-cell lymphoma, leg type. In: *An illustrated Guide to Skin Lymphoma*. (Cerroni L, Gatter H, Kerl H, eds), Oxford: Blackwell Publishing, 112–6
- Dijkman R, Tensen CP, Jordanova ES, Knijnenburg J, Hoefnagel JJ, Mulder AA *et al.* (2006) Array-based comparative genomic hybridization analysis reveals recurrent chromosomal alterations and prognostic parameters in primary cutaneous large B-cell lymphoma. *J Clin Oncol* 24:296–305
- Grange F, Beylot-Barry M, Courville P, Maubec E, Bagot M, Vergier B *et al.* (2007) Primary cutaneous diffuse large B-cell lymphoma, leg type. clinicopathologic features and prognostic analysis in 60 cases. *Arch Dermatol* 143:1144–50
- Kodama K, Massone C, Chott A, Metzger D, Kerl H, Cerroni L (2005) Primary cutaneous large B-cell lymphomas: clinicopathologic features, classification, and prognostic factors in a large series of patients. *Blood* 106:2491–7
- Senff NJ, Zoutman WH, Vermeer MH, Van der Velden PA, Willemze R, Tensen CP (2007) Fine-mapping chromosomal loss at 9p21: correlation with prognosis in primary cutaneous large B-cell lymphoma leg type. *J Invest Dermatol* 127:S92
- Wiesner T, Streubel B, Huber D, Kerl H, Chott A, Cerroni L (2005) Genetic aberrations in primary cutaneous large B-cell lymphoma: a fluorescence *in situ* hybridization study of 25 cases. *Am J Surg Pathol* 29:666–73
- Willemze R, Jaffe ES, Burg G, Cerroni L, Berti E, Swerdlow SH *et al.* (2005) WHO-EORTC classification for cutaneous lymphomas. *Blood* 105:3768–75
- Zielinski B, Gratiat S, Toedt G, Mendrzyk F, Stange DE, Radlwimmer B *et al.* (2005) Detection of chromosomal imbalances in retinoblastoma by matrix-based comparative genomic hybridization. *Genes Chromosomes Cancer* 43:294–301

IL-31 Receptor Alpha Expression in Epidermal Keratinocytes Is Modulated by Cell Differentiation and Interferon Gamma

Journal of Investigative Dermatology (2009) 129, 240–243; doi:10.1038/jid.2008.183; published online 26 June 2008

TO THE EDITOR

Recently, IL-31 has been identified as a short-chain 4-helix bundle cytokine that is expressed by activated CD4+ T cells, preferentially by T cells skewed toward a T helper type 2 TH2-type phenotype (Dillon *et al.*, 2004). IL-31 signals through a heteromeric receptor complex composed of the IL-31 receptor alpha (IL-31R α) and the oncostatin M receptor beta (Dillon *et al.*, 2004). The IL-31R α was originally identified as gp130-like monocyte receptor (Ghilardi *et al.*, 2002) and gp130-like receptor (Diveu *et al.*, 2003, Dreuw *et al.*, 2004) and shows 28% homology to gp130, the

common signaling receptor subunit of the family of IL-6-type cytokines.

Expressions of IL-31R α and oncostatin M receptor beta mRNA have been shown to be induced in activated monocytes, whereas tissues of the skin, testis, thymus, and trachea, as well as intestinal epithelial cells and dorsal root ganglia express mRNA for both receptors constitutively (Dillon *et al.*, 2004; Bando *et al.*, 2006; Sonkoly *et al.*, 2006; Dambacher *et al.*, 2007). Engagement of the receptor complex resulted in activation of Jak2, and to a minor extent of Jak1, as well as STAT1, STAT3, STAT5, and MAPK and PI3K

signaling pathways in glioblastoma and melanoma tumor cells and lung epithelial cells (Diveu *et al.*, 2004; Chattopadhyay *et al.*, 2007, Dambacher *et al.*, 2007).

So far, biological functions of this previously unknown cytokine were mainly analyzed in skin diseases such as atopic dermatitis (AD) or allergic contact dermatitis, in which increased expression rates of IL-31 were detected (Neis *et al.*, 2006, Bilsborough *et al.*, 2006, Sonkoly *et al.*, 2006). *In vivo*, Staphylococcal superantigen strongly induced IL-31 expression in PBMCs obtained from patients with AD (Sonkoly *et al.*, 2006). In psoriatic plaques, expression of IL-31 was absent, confirming an involvement of IL-31 in TH2-

Abbreviations: AD, atopic dermatitis; IL-31R α , IL-31 receptor alpha; NHEK, normal human epidermal keratinocyte; TH2, T helper type 2