Contents lists available at [ScienceDirect](http://www.sciencedirect.com)

Clinical Trials and Regulatory Science in Cardiology

journal homepage: <http://www.elsevier.com/locate/ctrsc> **A case of spontaneous and simultaneous dissections of both common iliac arteries in a young patient** ☆☆☆**Keywords:**

Iliac artery aneurysms

Iliac artery dissections

Young patient

A 25-year-old man was admitted to the emergency department with a complaint of sudden left- and right-sided lower abdominal pains. An abdominal ultrasound (US) was performed for differential diagnosis. The US revealed aneurysms of both common iliac arteries. He was introduced to our department. A contrast media-enhanced computed tomography (CT) was performed for detailed diagnosis. The enhanced CT revealed the deviation of the intimas of both common iliac arteries and the right external iliac arteries (Fig. 1). Both of the common iliac arteries were spindle-shaped and expanded (Fig. 2); the maximum diameters were 22 mm in the right and 23 mm in the left common iliac arteries. There were pseudo-lumens in the left external and internal iliac arteries. The cause of the lower abdominal pains on both sides was diagnosed as simultaneous spontaneous dissections of both common iliac arteries. A whole-body screening that included the carotid, vertebral, visceral, subclavian, and renal arteries and abdominal aorta was performed; all of these vessels were found to be intact, he was diagnosed with solitary iliac aneurysms (SIAs). He was subsequently hospitalized in the cardiovascular surgery department of another hospital and required bed rest. After 7 days of rest, a follow-up enhanced CT revealed that neither iliac artery had worsened. He was administered an angiotensin receptor blocker and discharged home, and an elective vascular replacement surgery was planned.

SIAs are an uncommon disease, and the subjective symptoms are poor due to the location deep in the pelvic cavity. Hence, early detection is very difficult. The reported recommendations favour elective repair for aneurysms that measure more than 35 mm in healthy patients [1]. Spontaneous iliac artery dissection is also very rare. The causes include atherosclerosis, fibromuscular dysplasia (FMD), Ehlers-Danlos syndrome, Marfan syndrome, pregnancy, trauma and primary dissection (i.e., unknown cause) [2,3]. We suspected that the cause in this case was a primary dissection, because the patient did not have any risk of atherosclerosis or any indications of the abovementioned diseases. His serum anti-nuclear antibody (ANA), anti-ribonucleoprotein (RNP) antibody, anti-Smith (Sm) antibody, PR3- anti-neutrophil cytoplasmic antibody (ANCA), MPO-ANCA and immunocomplex C1q levels were all normal. To the best of our knowledge, the youngest case that has been reported

occurred in a 29-year-old woman [4], and simultaneous dissection of both common iliac arteries has not been reported.

In this study, we described the first case of simultaneous dissections of aneurysms in both of the common iliac arteries.



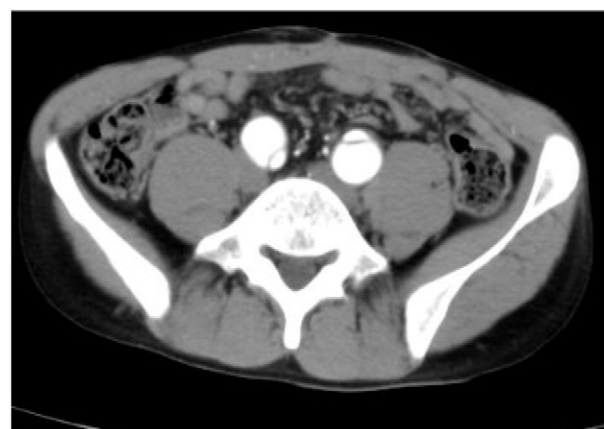

Fig. 1. Preoperative computed tomography scan showing both of the common iliac arteries aneurysms, which measured 22 mm.

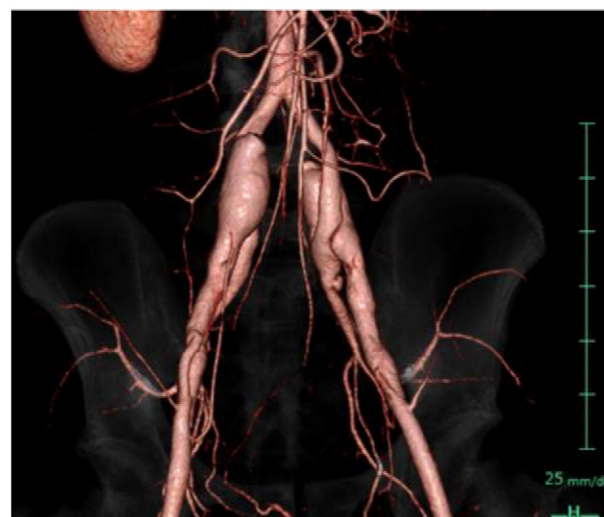

Fig. 2. Preoperative 3-dimensional enhanced computed tomography.

☆ Funding sources: None.

☆☆ Potential conflict of interest: None.

References

- [1] Santilli SM, Wernsing SE, Lee ES. Expansion rates and outcomes for iliac artery aneurysms. *J Vasc Surg* 2000;31:114–21.
- [2] Honjo O, Yamada Y, Kuroko Y, Kushida Y, Une D, Hioki K. Spontaneous dissection and rupture of common iliac artery in a patient with fibromuscular dysplasia: a case report and review of the literature on iliac artery dissections secondary to fibromuscular dysplasia. *J Vasc Surg* 2004;40:1032–6.
- [3] Declémy S, Kreitmann P, Popoff G, Diaz F. Spontaneous dissecting aneurysm of the common iliac artery. *Ann Vasc Surg* 1991;5:549–51.
- [4] Thevenet A, Latil JL, Albat B. Fibromuscular disease of the external iliac artery. *Ann Vasc Surg* 1992;6:199–204.

Daisuke Sueta
Seiji Hokimoto*

*Department of Cardiovascular Medicine, Kumamoto University Graduate
School of Medical Sciences, Kumamoto, Japan*

*Corresponding author at: Department of Cardiovascular Medicine,
Kumamoto University Graduate School of Medical Sciences, 1-1-1
Honjo, Kumamoto 860-8556, Japan.
E-mail address: shokimot@kumamoto-u.ac.jp (S. Hokimoto).

Ryo Hirayama
Ryusuke Suzuki

*Department of Cardiovascular Surgery, Japanese Red Cross Kumamoto
Hospital, Kumamoto, Japan*

Hisao Ogawa

*Department of Cardiovascular Medicine, Kumamoto University Graduate
School of Medical Sciences, Kumamoto, Japan*

26 August 2015