REVISTA DE
GASTROENTEROLOGÍA
DE MÉXICO

www.elsevier.es/rgmx



SCIENTIFIC LETTERS

Papillary adenoma of the common bile duct: infrequent pathology, novel endoscopic resolution, rare complication. A case report[☆]



Adenoma papilar de colédoco: patología infrecuente, resolución endoscópica novedosa, complicación rara. Reporte de un caso

The presence of papillary adenomatous polypoid lesions in the common bile duct is rare and the cases reported in the literature are associated with bile duct cysts.^{1,2} Because both entities are considered premalignant conditions, they should be resected. Surgical resolution is the usual option and there are few reports on endoscopic management.¹ In addition, subcapsular hematoma of the liver and laceration of Glisson's capsule are uncommon complications of endoscopic retrograde cholangiopancreatography (ERCP).^{3–6} We present herein the case of distal bile duct adenoma not associated with biliary tract cysts, resolved through endoscopic polypectomy and complicated by subcapsular hematoma of the liver and Glisson's capsule laceration.

A 78-year-old man had a past history of chronic auricular fibrillation and mitral valve replacement and was under treatment with an anticoagulant (acenocoumarol). He was seen in medical consultation due to nonpainful jaundice of 3-week progression and laboratory tests with a pattern of cholestasis. Abdominal ultrasound showed dilation of the proximal bile duct with an endoluminal image in the distal bile duct. Cholangiography revealed a negative image at the level of the distal bile duct (Fig. 1). Sphincterotomy was performed and a balloon extractor exteriorized a 12 mm pedunculated lesion with a Kudo III mucosal pattern (consistent with adenoma) that was then biopsied. The decision was made to place a 10 Fr plastic biliary stent to

ensure drainage and define the therapeutic conduct. The pathologic anatomy study reported papillary adenoma with low-grade dysplasia. The patient progressed with improved cholestasis.

Due to the abovementioned comorbidities, endoscopic treatment was performed. The anticoagulation medication was suspended.

During the procedure, the biliary tract was cannulated with a hydrophilic guidewire. Proximal migration of the plastic stent was observed and it was removed with a Dormia basket. The polypoid lesion was exteriorized with the balloon extractor, the pedicle was snared with an Endoloop® (Boston Scientific, Massachusetts, USA), and polypectomy was carried out with a diathermal loop (coagulation current) (Fig. 1).

One hour after the endoscopy the patient complained of chills, abdominal pain in the right upper quadrant, and progressively intensifying ipsilateral shoulder pain. The patient then progressed to hypotension, hemodynamic instability, and a hematocrit value that decreased by 11 points. An abdominal computed axial tomography scan revealed hemoperitoneum and subcapsular hematoma of the liver (Fig. 2). Surgical intervention confirmed the tomographic findings, as well as laceration of Glisson's capsule with diffuse bleeding. Hemostasis was achieved through the liver packing technique. The patient was admitted to the Intensive Care Unit. He responded satisfactorily and was released 10 days later.

The pathologic anatomy study of the resected biliary tract tumor reported papillary adenoma with low-grade dysplasia and a lesion-free pedicle.

The patient had no disease recurrence or cholestasis during the 12-month control period after the resection.

Benign neoplasias of the biliary tract are rare and represent 6% of all tumors. They are classified as adenomas, papillomas, myoblastomas, adenomyomas, fibromas, leiomyomas, neurinomas, and hamartomas. In a review of 84 cases, 48% were papillomas and 46% were adenomas.⁷ In another report of 30 cases, 86% were adenomas or papillomas.⁸ The differential diagnosis must be made with choledocholithiasis, cholangiocarcinoma, ampulloma, and tumor of the pancreas. First-line treatment of this entity is surgical, given its association with biliary tract cysts and the premalignant condition of both. Pancreaticoduodenectomy is the surgical technique reported in the majority of cases. There are few reports on endoscopic resolution in the

[☆] Please cite this article as: Curvale C, Guidi M, Málaga I, Hwang HJ, Matanó R. Adenoma papilar de colédoco: patología infrecuente, resolución endoscópica novedosa, complicación rara. Reporte de un caso. Revista de Gastroenterología de México. 2016;82: 109–111.

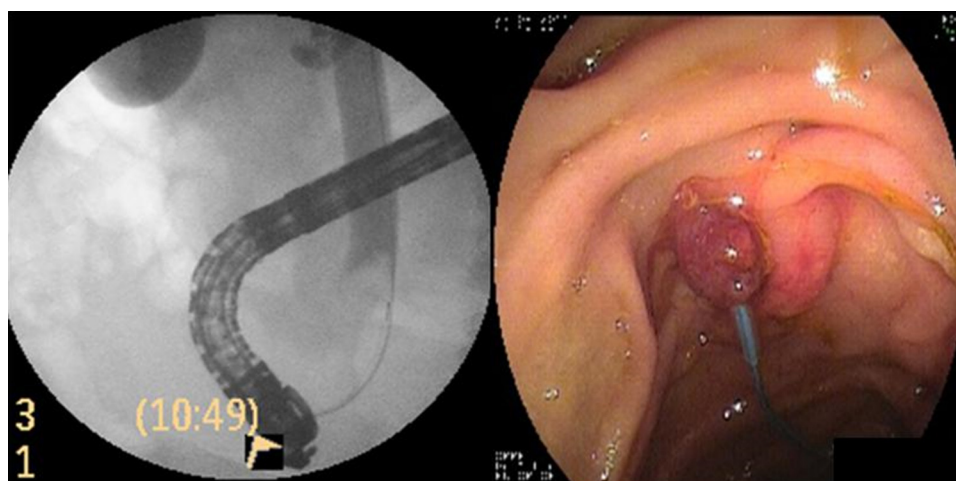

Figure 1 Cholangiography: obstructive endoluminal image in the distal third of the common bile duct. Endoscopy: Endoloop® placement in the pedicle of the lesion.

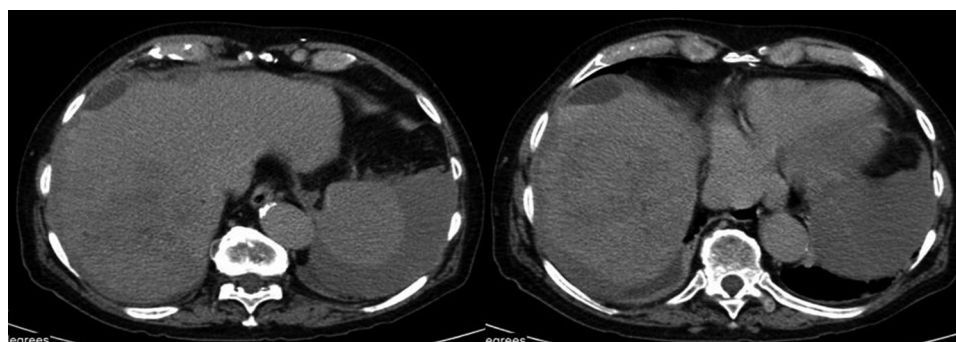

Figure 2 Abdominal computed axial tomography scan: subcapsular hematoma and hemoperitoneum.

medical literature.^{9,10} Endoscopic treatment of our patient was chosen due to the lack of association with biliary tract cyst and the multiple comorbidities.

We believe that surgery should continue to be the first-line management if the patient's general medical condition allows it. Endoscopic management could be an option in those few patients in whom the absence of bile duct cyst has been confirmed through previous imaging studies.

Subcapsular hematoma of the liver is a rare complication of endoscopic cholangiography and hepatic laceration is even rarer. Certain authors state that the cause of subcapsular hematoma is the accidental puncture of the intrahepatic biliary tract with the guidewire.³⁻⁶ In our case, we used the guidewire during cannulation, but we also carried out the extraction procedure of the proximally migrated stent with a Dormia basket. We believe that these maneuvers could have caused the trauma to the liver parenchyma and Glisson's capsule. The patient had been receiving anticoagulation treatment, but it was correctly interrupted and the coagulation value was normal at the time of the endoscopy. The majority of patients progress favorably with general measures, antibiotic therapy, and strict hemodynamic control. Only some patients require surgery, percutaneous drainage, or arterial embolization. We decided upon the surgical approach for our patient, given the hemodynamic instability and the laceration of the hepatic capsule.

These types of complications should be suspected in patients that complain of abdominal pain, right shoulder pain, and hemodynamic instability after ERCP.

Financial disclosure

No financial support was received in relation to this article.

Conflict of interest

The authors declare that there is no conflict of interest.

References

1. Park J, Moon J, Kim H, et al. Wire-guided endoscopic snare resection of a choledochocoele-associated villous adenoma. *Endoscopy*. 2009;41 Suppl. 2:E78-9.
2. Karaahmet F, Coban S, Basar O, et al. A case of early bile duct cancer arising from villous adenoma in choledochal cyst. *Endoscopy*. 2014;46:E113.
3. Bhati C, Inston N, Wigmore S. Subcapsular intrahepatic hematoma: An unusual complication of ERCP. *Endoscopy*. 2007;39 Suppl 1:E150.
4. Petit-Laurent F, Scalone O, Penigaud M, et al. Subcapsular hepatic hematoma after endoscopic retrograde

- cholangiopancreatography: Case report and literature review. *Gastroenterol Clin Biol.* 2007;31:750–2.
5. De La Serna-Higuera C, Fuentes Coronel A, Rodríguez Gómez S, et al. Subcapsular hepatic hematoma secondary to the use of hydrophilic guidewires during endoscopic retrograde cholangiopancreatography. *Gastroenterol Hepatol.* 2008;31:266–7.
 6. Cárdenas A, Crespo G, Balderrama D, et al. Subcapsular liver hematoma after endoscopic retrograde cholangiopancreatography in a liver transplant recipient. *Ann Hepatol.* 2008;7:386–8.
 7. Burhans R, Myers R. Benign neoplasms of the extrahepatic biliary ducts. *Am Surg.* 1971;37:161–6.
 8. Chu P. Benign tumors of extrahepatic biliary ducts. *Arch Path.* 1950;50:84.
 9. Ohike N, Kim G, Tajiri T, et al. Intra-ampullary papillary-tubular neoplasm (IAPN): Characterization of tumoral intraepithelial neoplasia occurring within the ampulla: A clinicopathologic analysis of 82 cases. *Am J Surg Pathol.* 2010;34:1731–48.
 10. Sotona O, Cecka F, Neoral C, et al. Papillary adenoma of the extrahepatic biliary tract—a rare cause of obstructive jaundice. *Acta Gastroenterol Belg.* 2010;73:270–3.
- C. Curvale*, M. Guidi, I. Málaga, H.J. Hwang, R. Matanó
Gastroenterology Service, Hospital de Alta Complejidad en Red "El Cruce"-Néstor Carlos Kirchner, Buenos Aires, Argentina
- *Corresponding author. Boulogne Sur Mer 478 – Piso 7mo Dpto 24 – CABA, Argentina. Phone: +54 – 11 – 48644645.
 E-mail address: cecicurvale@hotmail.com (C. Curvale).

Human fasciolosis diagnosed in the acute phase: A first clinical report in Mexico[☆]



Fasciolosis humana diagnosticada en fase aguda. Primer reporte clínico en México

Fasciolosis is a zoonosis caused by *Fasciola hepatica* that affects sheep, cattle, and occasionally, humans. In the latter, 2 phases are distinguished: the acute phase and the chronic phase.¹

Figure 1 one illustrates the sequential biologic cycle.²

Acute phase symptomatology is fever of 38°C, important eosinophilia, abdominal skin rash, and pain in the right hypochondrium. Diagnostic methods in this phase are a complete blood count that shows blood eosinophilia and anti-*Fasciola hepatica* antibodies. Stool exams in this phase are negative.³

The chronic phase is characterized by adult *Fasciola* in the biliary tract, causing diarrhea that can be steatorrheic, fever, pain in the right hypochondrium, and weight loss. Eosinophilia can be mild or absent and eggs are found in fecal material.^{4,5}

We present herein the clinical case of a 34-year-old man, resident of Puebla, Mexico, that stated during the medical interview that he had eaten fish with some type of green topping one week before symptom onset, which was characterized by a skin rash on his face, neck and chest, flatulence with borborygmi, and liquid stools with no blood (3 in 24 h).

The patient then presented with fever of 38°C, headache, myalgia, pain in the right hypochondrium that radiated to the ipsilateral lumbar region, and weight loss of 4 kg in 3 weeks.

The Widal test was negative, but due to the clinical suspicion of typhoid fever, he was given 3 g daily of ampicillin for 10 days with no improvement.

Because of the lack of treatment response, the patient sought medical attention at the Clinical Parasitology Service of the Faculty of Medicine of the BUAP. New laboratory tests reported: complete blood count: erythrocytes 4.9 mm³, hemoglobin 14.5 g/dL, hematocrit 45%, MCV 91 fL, MCHC 32 g/dL. Leukocytes 9.15 thousand/ μ L, with differential count of: lymphocytes 2.19 thousand/ μ L neutrophils 2.56 thousand/ μ L, eosinophils 4.11, thousand/ μ L basophils 0.18 thousand/ μ L, and monocytes 0.09 thousand/ μ L.

Because of the high percentage of eosinophils, complete blood count was repeated 8 days later with the following results: erythrocytes 5.0 mm³, hemoglobin 14.7 g/dL, hematocrit 46%, leukocytes 10.87 thousand/ μ L, lymphocytes 1.63 thousand/ μ L, neutrophils 2.82 μ L, eosinophils 6.19 thousand/ μ L, basophils 0.0 thousand/ μ L, and monocytes 0.21 thousand/ μ L.

The stool exams were performed using the sedimentation technique. Six samples were negative and Enterotest[®] (Beal Capsule) was negative for cysts, trophozoites, and parasitic eggs.

Counterimmunoelectrophoresis (CIE) was carried out to search for anti-*Fasciola hepatica* antibodies (fig. 2).

The patient was treated with 1 mg/kg of weight of intramuscular dehydroemetine for 10 days with total symptom remission.

The present case corresponds to acute (or invasive) phase fasciolosis and is the first of its kind to be reported in Mexico. In Peru, where fasciolosis is endemic, a review carried out from 1963 to 2005 reported a total of 1,701 cases, only 11% of which were diagnosed in the invasive phase and 89% were diagnosed with full-blown disease, corroborating the difficulty of diagnosis in the acute phase.⁶ As illustrated by the present report, due to its polymorphic symptomatology, physicians do not usually consider this pathology in the differential diagnosis and patients undergo numerous studies and treatments before being correctly diagnosed.⁷

An important datum is a history of watercress ingestion, which has been identified in national studies in up to 49% of the cases; this history was not obtained or was not reported in 23 and 28% of the cases, respectively. Our patient stated that he was not familiar with watercress, but he did say he had eaten a vegetable topping before clinical symptom

[☆] Please cite this article as: Cruz y López OR, Gómez de la Vega E, Cárdenas-Perea ME, Gutiérrez-Dávila A, Tamariz-Cruz OJ. Fasciolosis humana diagnosticada en fase aguda. Primer reporte clínico en México. *Revista de Gastroenterología de México.* 2016;82:111–113.