Egyptian Society of Ear, Nose, Throat and Allied Sciences
Egyptian Journal of Ear, Nose, Throat and Allied Sciences

www.ejentas.com



CASE REPORT

Nasopharyngeal carcinoma presenting as a peritonsillar abscess



Moncef Sellami ^{*}, Souha Kallel, Mohamed Masmoudi, Ilhem Charfeddine, Malek Mnejja, Abdelmonem Ghorbel

Habib Bourguiba Hospital, Department of Otorhinolaryngology, Head and Neck Surgery, Tunisia

Received 16 July 2014; accepted 5 October 2014

Available online 19 October 2014

KEYWORDS

Peritonsillar abscess;
 Nasopharyngeal neoplasms;
 Child

Abstract Nasopharyngeal cancers account for 1–5% of all childhood cancers. Its symptoms can often be deceptive and confusing. Peritonsillar abscess is generally seen as a complication of acute tonsillitis in young subjects. It may, however, in rare cases reveal a malignant pharyngeal tumor.

We report a rare case of undifferentiated carcinoma revealed by a peritonsillar abscess in a child.

© 2014 Egyptian Society of Ear, Nose, Throat and Allied Sciences. Production and hosting by Elsevier B.V. All rights reserved.

1. Introduction

The nasopharyngeal cancer (NC) in a child is a rare entity posing a diagnostic challenge and therapeutic dilemma.¹ The presenting symptoms of this cancer can often be confusing until the tumor reaches a relatively advanced stage.

Thus, infection coexistent with NC can complicate the clinical presentation and may lead to delayed diagnosis.^{2,3}

We report a rare case of a nasopharyngeal carcinoma revealed by a peritonsillar abscess in a child. The study is intended to alert physicians to the possibility of malignancy in the case of peritonsillar abscess occurring in a child.

2. Case report

An 8-year-old boy was presented with a two-week history of sore throat, fever and associated painful right neck swelling.

Oropharyngeal examination revealed inferior medial displacement of the right tonsil, with deviation and edema of the uvula. All oropharyngeal mucosa were congestive with swelling of the soft palate (Fig. 1).

Cervical examination found two 3 cm superior right jugular-carotid mass that were firm, mobile and painless. Nasal endoscopy showed an aspect of adenoid vegetations.

The diagnosis of peritonsillar abscess was made when the puncture of the peritonsillar tissue produced about 3 ml of foul pus.

The child was hospitalized and intravenous antibiotic therapy was started.

The evolution was marked by the worsening of symptoms. After 24 h imaging (CT and MRI) was performed and showed tumoral pharyngeal process measuring 8 cm from the skull base to C5 associated to necrosed retropharyngeal lymph nodes (Figs. 2–4).

The patient quickly developed a tight trismus associated with a fever, torticollis and inspiratory dyspnea. Tracheostomy and multiple biopsies from oropharyngeal bulge were performed under general anesthesia.

^{*} Corresponding author.

Peer review under responsibility of Egyptian Society of Ear, Nose, Throat and Allied Sciences.

<http://dx.doi.org/10.1016/j.ejenta.2014.10.002>

2090-0740 © 2014 Egyptian Society of Ear, Nose, Throat and Allied Sciences. Production and hosting by Elsevier B.V. All rights reserved.

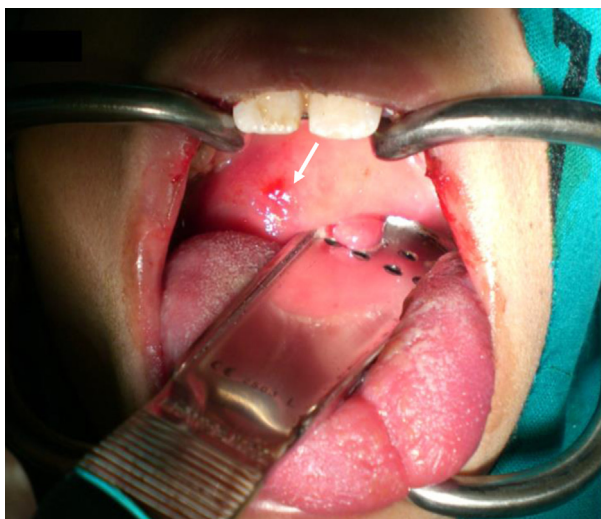

Figure 1 Oropharyngeal examination reveals medial displacement of the tonsil with edema and right swelling of the soft palate (arrow).

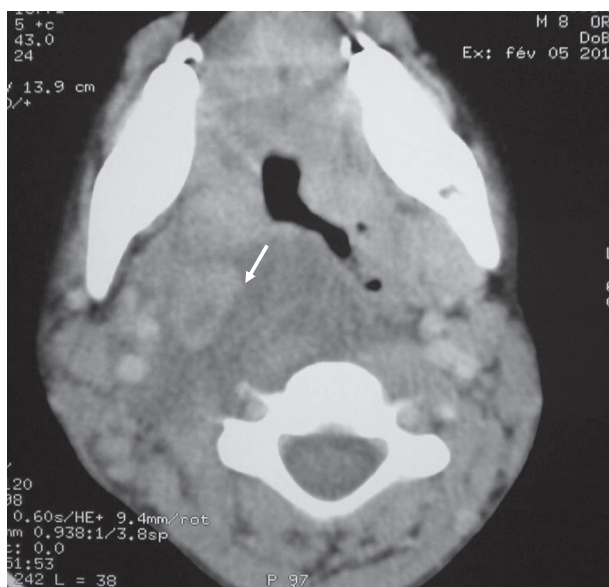

Figure 2 CT scan of the oropharynx in axial view demonstrating a heterogeneous oropharyngeal tumor (arrow).

The histological examination with immunohistochemistry confirmed the diagnosis of undifferentiated carcinoma. He was treated by induction chemotherapy followed by concurrent chemoradiotherapy with a good response (Fig. 5). No recurrence was observed after 18 months of follow-up.

3. Discussion

Nasopharyngeal cancer is an endemic tumor that is common in the southern parts of China, Southeast Asia and the Mediterranean basin.⁴ Age distribution for this type of cancer is bimodal in North Africa with an early peak of incidence at 10–20 years and second at 40–60 years.⁴



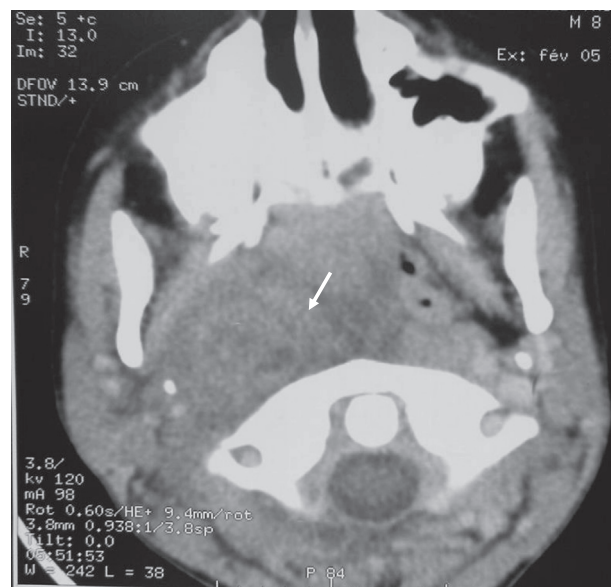

Figure 3 CT scan of the nasopharynx in axial view showing tumor invading the parapharyngeal space (arrow).

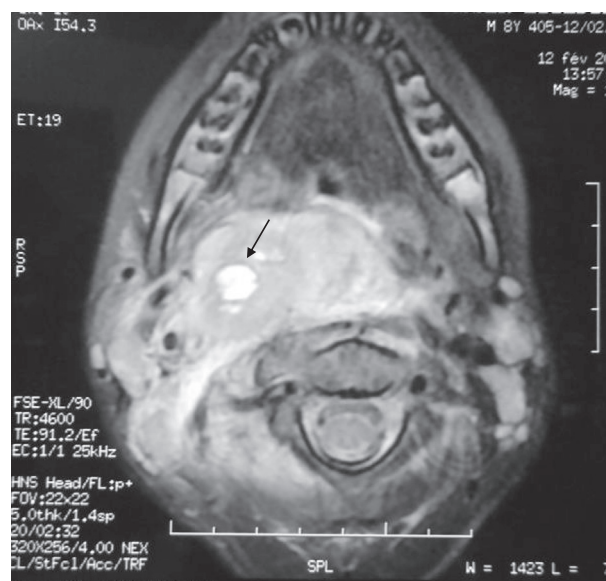

Figure 4 T2-weighted MRI showing tumoral pharyngeal process associated to necrotic retropharyngeal lymph nodes (arrow).

Great variations exist between racial and geographical groups, nasopharyngeal carcinoma constitutes 1–5% of all cancers, but 20–50% of all primary nasopharyngeal malignant tumors in children.⁴

Undifferentiated NC is the most frequent histological type in childhood. It is typically associated with a more advanced locoregional stage and with more frequent distant metastases than in the adult. Nevertheless, the 5 year disease-free survival like the adult varies from 30% to 60%.⁵

Abscesses may form in the malignancy of the nasopharynx secondary to necrosis and cavitation of the primary tumor or lymph nodes.⁶



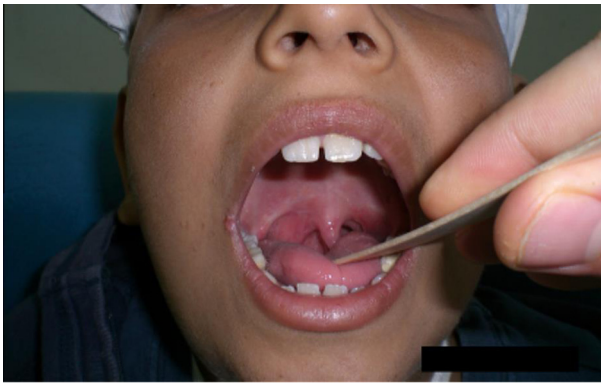

Figure 5 Oropharyngeal examination showed regression of the tumor.

Chen and Lee described a case of nasopharyngeal carcinoma with the initial manifestation of an intracranial abscess without symptoms suggestive of the primary nasopharyngeal carcinoma for which diagnosis was not made until the third admission.³ Pak reported two rare cases of nasopharyngeal carcinoma presenting as retropharyngeal abscess causing a delay in the cancer diagnosis.²

In our patient the retropharyngeal lymph nodes were already involved by tumor which then became infected with subsequent abscess formation mimicking a peritonsillar abscess.

The peritonsillar abscess is a common complication of acute tonsillitis in which physical examination find medial displacement of the tonsil with edema and displacement of the uvula.⁶ Needle aspiration remains the gold standard for the diagnosis and treatment of peritonsillar abscess.^{7,8}

When diagnosing a peritonsillar abscess in a child the possibility of alternative diagnoses, including malignancy, must be considered, especially when the clinical presentation is atypical.⁹

CT scan can be used if the diagnosis of a peritonsillar abscess is uncertain, a full clinical examination cannot take place (severe trismus, agitation), a deep neck space infection or complication is suspected, or the patient does not respond to the therapy satisfactorily.¹⁰ Friedman recommends CT scans for children younger than 5 years of age with a suspected peritonsillar abscess due to the physical limitations of small oropharynx.¹¹

4. Conclusion

Whereas pediatric nasopharyngeal cancer is rare, peritonsillar abscess is a common deep space head and neck infection in

children. The clinical presentation of the pediatric NC can often be deceptive and confusing. Peritonsillar abscess is a deep suppuration commonly found in the cervico-facial region most frequent in adolescents and young adults. In a child the possibility of alternative diagnoses, including malignancy, must be considered, especially when presenting with an atypical clinical presentation.

Source of financial support or finding

No financial disclosure.

Conflict of interest

None declared.

References

1. Afqir S, Ismaili N, Alaoui K, et al. Nasopharyngeal carcinoma in adolescents: a retrospective review of 42 patients. *Eur Arch Otorhinolaryngol.* 2009;266:1767–1773.
2. Pak MW, Chan KL, Van Hasselt CA. Retropharyngeal abscess. A rare presentation of nasopharyngeal carcinoma. *J Laryngol Otol.* 1999;113:70–72.
3. Chen JF, Lee ST. Nasopharyngeal carcinoma presenting as an intracranial abscess. *Surg Neurol.* 1998;49:553–557.
4. Ayan I, Kaytan E, Ayan N. Childhood nasopharyngeal carcinoma: from biology to treatment. *Lancet Oncol.* 2003;4:13–21.
5. Daoud J, Toumi N, Bouaziz M, et al. Nasopharyngeal carcinoma in childhood and adolescence: analysis of a series of 32 patients treated with combined chemotherapy and radiotherapy. *Eur J Cancer.* 2003;39:2349–2354.
6. Holmes SB, Vora K, Hardee PS. Squamous cell carcinoma presenting as a peritonsillar abscess. *Br J Oral Maxillofac Surg.* 2001;39:46–48.
7. Ulualp SO, Koral K, Margraf L, Deskin R. Management of intratonsillar abscess in children. *Pediatr Int.* 2013;55:455–460.
8. Steyer TE. Peritonsillar abscess: diagnosis and treatment. *Am Fam Physician.* 2002;65:93–96.
9. Bouayed K, Bousfiha AA, Madani A, Zafad S, Harif M, Benckroun S. Unilateral tonsillar enlargement in children: thinking about lymphoma. *Arch Pediatr.* 2006;13:1460–1461.
10. Capps EF, Kinsella JJ, Gupta M, Bhatki AM, Opatowsky MJ. Emergency imaging assessment of acute, nontraumatic conditions of the head and neck. *Radiographics.* 2010;30:1335–1352.
11. Friedman NR, Mitchell RB, Pereira KD, Younis RT, Lazar RH. Peritonsillar abscess in early childhood. Presentation and management. *Arch Otolaryngol Head Neck Surg.* 1997;123:630–632.