

Evaluation of Transforming Growth Factor β and Type I Procollagen Gene Expression in Fibrotic Skin Diseases by In Situ Hybridization

Juha Peltonen, M.D., Ph.D., Leena Kähäri, M.D., Sirkku Jaakkola, M.D., Veli-Matti Kähäri, M.D., Ph.D., John Varga, M.D., Jouni Uitto, M.D., Ph.D., and Sergio A. Jimenez, M.D.

Departments of Medicine (SAJ, LK, JV), Dermatology (JP, V-MK, SJ, JU), and Biochemistry and Molecular Biology (SAJ, JU), Jefferson Medical College, and the Jefferson Institute of Molecular Medicine, Thomas Jefferson University, Philadelphia, Pennsylvania, U.S.A.

Full thickness biopsies of affected skin and fascia from one patient with diffuse fasciitis and eosinophilia (DF), two patients with generalized morphea (GM), and five patients with progressive systemic sclerosis (PSS) of recent onset were examined for the expression of transforming growth factor β_1 (TGF β_1) and type I procollagen genes by in situ hybridization with human sequence-specific cDNA. An increased number of fibroblasts showing clearly detectable expression of pro $\alpha 1(I)$ collagen gene was found in all fibrotic lesions when compared with unaffected skin from the patient with DF and

skin from two normal individuals examined in parallel. Expression of the TGF β_1 gene was noted in a fibroblast subpopulation of the affected tissues from the patients with DF and GM. In contrast, the TGF β_1 gene was not expressed at a detectable level in affected skin from the five patients with PSS. The results suggest that TGF β_1 may play a role in the development of skin fibrosis in cases of DF and GM. However, from these studies, we cannot implicate TGF β_1 in the pathogenesis of skin fibrosis in PSS. *J Invest Dermatol* 94:365-371, 1990

Several cutaneous diseases are characterized by excessive and frequently progressive fibrosis of the dermis and subcutaneous tissues. Prominent among these disorders are progressive systemic sclerosis (PSS) and generalized morphea (GM), as well as the recently described syndrome of diffuse fasciitis with eosinophilia (DF), also known as Shulman's syndrome [1-3]. The hallmark of the pathologic alterations in these disorders is the excessive deposition of collagen and other

connective tissue macromolecules in the dermis and/or the subcutaneous and fascial structures, often accompanied by variable degrees of chronic inflammatory cell infiltrates. The proximity of fibroblasts and chronic inflammatory cells in tissues undergoing active fibrogenesis has suggested that cytokines or other diffusible products of the inflammatory cells may play an important role in the development of the excessive fibrosis observed in these diseases [4].

Transforming growth factor β_1 (TGF β_1), a cytokine produced by many neoplastic cells and by most normal cells, including macrophages and lymphocytes [5], has been implicated as a possible mediator that may play a role in the pathogenesis of various fibrotic diseases [6]. TGF β_1 is a potent chemotactic agent for monocytes and fibroblasts [7,8]. In addition, TGF β_1 causes marked stimulation of collagen and fibronectin production by fibroblasts in vitro [9,10] and accelerates wound healing in experimental animals [11,12]. Studies on cultured fibroblasts have shown that the effects of TGF β_1 are accompanied by elevated steady-state levels of collagen and fibronectin mRNA [13-15], which persist even after removal of TGF β_1 from the culture medium [14]. It appears, therefore, that TGF β_1 can cause a prolonged stimulation of fibroblast connective tissue biosynthesis and may, thus, play a significant role in the development of fibrosis.

The purpose of this study was to identify and localize the cells expressing TGF β_1 and type I procollagen genes in samples of affected tissues from patients with PSS, GM, and DF employing in situ hybridizations with human sequence-specific cDNA. We found that fibroblasts in the affected skin from patients with these three diseases displayed elevated expression of pro $\alpha 1(I)$ collagen gene compared to normal skin. In situ hybridizations with a human TGF β_1 cDNA showed clearly detectable levels of TGF β_1 mRNA in the affected dermis and fascia of patients with GM and DF. However, the skin samples from the five PSS patients examined simultaneously failed to show detectable dermal expression of the TGF β_1 gene. These results suggest that there may be differences in the

Manuscript received July 24, 1989; accepted for publication October 17, 1989.

Supported in part by NIH grants AR 19101, GM 28833, and AR 35297 and by grants from the Arthritis Foundation and The Scleroderma Society, Inc.

Dr. Varga is recipient of a Clinical Investigator Award (K08 AR 01817) from the NIH.

Dr. Peltonen is recipient of a Young Investigator Award from the National Neurofibromatosis Foundation.

Dr. V-M Kähäri is supported by a Fellowship from the Dermatology Foundation.

Reprint requests to: Sergio A. Jimenez, M.D., Room M-26 Jefferson Alumni Hall, Thomas Jefferson University, 1020 Locust Street, Philadelphia, PA 19107.

Abbreviations:

- cDNA: complementary deoxyribonucleic acid
- DF: diffuse fasciitis and eosinophilia; Shulman's syndrome
- DNA: deoxyribonucleic acid
- EDTA: ethylenediaminetetraacetic acid
- GM: generalized morphea
- mRNA: messenger ribonucleic acid
- PSS: progressive systemic sclerosis; systemic sclerosis
- ScL-70: scleroderma 70 antibodies
- TGF β_1 : transforming growth factor β_1

pathogenetic mechanisms responsible for the overproduction of collagen in PSS and the two other cutaneous fibrotic disorders studied here.

MATERIALS AND METHODS

Patients Five patients with PSS of recent onset (less than 12 months) and rapid progression of skin sclerosis as described recently [16], were studied. All patients fulfilled the American Rheumatism Association criteria for diagnosis of PSS at the time of skin biopsy [17]. Two patients with GM with lesions of recent onset and one patient with the classic features of Shulman's syndrome, including peripheral blood eosinophilia, were also studied. Normal skin tissue was obtained from the unaffected forearm of the patient with DF and from two normal individuals.

The clinical features of the cases studied are described in Table I. None of the patients were receiving corticosteroids, immunosuppressive agents, or other therapy known to affect collagen metabolism at the time the biopsies were obtained. Antinuclear antibodies were demonstrated by immunofluorescence in the sera of the five PSS and the two GM cases in titers ranging from 1:160 to 1:2,560. Antitopoisomerase I (Scl-70) antibodies were present only in two PSS cases (cases 4 and 5). Anticentromere antibodies were absent in all cases. No antinuclear antibodies were detected in the patient with DF.

In Situ Hybridization Full-thickness excisional skin biopsies from the dorsal forearm of the PSS patients and the two normal individuals, from the involved skin of the GM and DF patients, and from the uninvolved contralateral area of the DF patient were obtained as described previously [18]. Five- μ m-thick cryosections were cut from snap-frozen biopsy samples and fixed immediately with fresh 4% paraformaldehyde in phosphate-buffered saline for 20 min. The samples were then pre-treated as described previously [19]. Immediately before hybridizations, the samples were heated at 90°C for 5 min, and cooled rapidly on ice and were hybridized for 16 h at 42°C in a solution containing 0.1 μ g/ml ³²P-labeled cDNA probe, 50% formamide, 10 mM dithiothreitol, 1 mg/ml bovine serum albumin, 0.6 M NaCl, 10% (wt/vol) dextran sulphate, 200 μ g/ml denatured and sheared salmon sperm DNA, 0.5 mM EDTA, 0.02% (wt/vol) ficoll, 0.02% (wt/vol) polyvinyl pyrrolidone, and 10 mM Tris-HCl, pH 7.4. After the hybridization, the samples were washed as described [19], the final stringency being $0.2 \times$ SSC at 42°C.

The [³²P]cDNA-mRNA hybrids were detected by immersing the samples into Kodak NTB-3 autoradiography emulsion (Eastman Kodak, Rochester, NY) diluted with an equal volume of 0.6 M ammonium acetate, and exposing them in a desiccant-containing box for 5 d at 4°C. The samples were developed with Kodak D-19 developer, stained with hematoxylin, and dehydrated with ethanol.

cDNA Probes The following human sequence-specific cDNA were utilized in this study: for type I collagen, a 1.8-kb pro α 1(I)collagen cDNA (Hf 677) [20]; for type II collagen, a 525-bp pro α 1(II)collagen cDNA (pHCAR1) [21]; for TGF β ₁, a 1.9-kb cDNA [22], kindly supplied by Dr. R. Derynck (Genentech, South San Francisco, CA).

RESULTS

Histologic Features All skin biopsies were examined after staining with hematoxylin-eosin and Masson's trichrome blue. The samples from all PSS patients uniformly displayed increased dermal thickness with accumulation of thick bundles of collagen extending into the adipose tissue and encasing eccrine sweat glands and hair follicles. Fibroblasts were found scattered throughout the dermis but were more abundant in the papillary dermis and near the dermis-adipose tissue interface. Isolated foci of inflammatory cells were observed, particularly in areas surrounding skin appendages and in the deeper zones of the dermis. Most of the inflammatory cells were small lymphocytes, but macrophage/monocytes and plasma cells were also present. Trichrome blue staining of the tissues demonstrated extensive accumulation of collagen extending

from the papillary dermis to the superficial layers of the adipose tissue.

In the biopsy of affected skin and fascia from the patient with DF, the epidermis and the papillary dermis appeared normal. Abundant thick collagen fibers were seen near the adipose tissue and extending into the fascia. The fascia was markedly thickened and displayed accumulation of collagen and the presence of an intense inflammatory cell infiltrate consisting of mononuclear cells and few eosinophils. The inflammatory cells were distributed diffusely throughout the fascia and the lower layers of the dermis. Moderate perivascular infiltrates without vessel wall necrosis were also present.

The skin biopsies of the two GM cases had a histologic appearance similar to that of DF, including extensive accumulation of connective tissue in the fascia, the adipose tissue, and the deeper layers of the dermis. In one of the cases, the fibrotic replacement was very pronounced and involved the entire thickness of the dermis. In both cases marked inflammatory cell infiltrates in the fascia and the adipose tissue, extending along fibrous tracts into the papillary dermis were present. However, in contrast to the findings in DF tissues, no eosinophils were present. The non-affected skin of the patient with DF showed entirely normal histologic architecture.

Expression of the Pro α 1(I)Collagen Gene When tissues from the five patients with PSS, the two patients with GM, and the affected skin from the patient with DF were examined by *in situ* hybridization with a human pro α 1(I)collagen cDNA, numerous fibroblasts containing radiolabeled cDNA-mRNA hybrids were demonstrated in all cases (Figs 1–3). The distribution of fibroblasts displaying positive hybridization with the pro α 1(I)collagen cDNA was not uniform, however, since many unlabeled fibroblasts were present throughout the tissue and occasionally in close proximity to fibroblasts with strongly positive hybridization signals (Figs 1–3).

The topographic distribution of fibroblasts displaying a positive hybridization with the pro α 1(I)collagen cDNA was different between the skin samples from PSS patients and those from patients with GM or DF. In the biopsies from patients with PSS, elevated expression of type I collagen was observed in fibroblasts scattered diffusely throughout the dermis, although they were more abundant in the sub-epidermal layers and in the deep dermis immediately adjacent to the adipose tissue (Fig 1A–C). In contrast, in the patient with DF, most of the labeled fibroblasts were localized in the fascia and in the adipose tissue, although some were present along the tracts of fibrous tissue extending into the lower part of the dermis (Figs 2C and 3A). Only a few cells with positive hybridization signal could be demonstrated in the sub-epidermal regions (Fig 2A). The samples obtained from the patients with GM displayed a pattern similar to that observed in DF with most of the fibroblasts showing clearly detectable expression of the pro α 1(I)collagen gene being localized in the adipose tissue, the fascia and the lower dermis (not shown). We did not detect a preferential accumulation of fibroblasts with positive hybridization signals in perivascular regions or inflammatory foci in any of the samples examined. To confirm the specificity of the hybridization, parallel *in situ* hybridizations were carried out with the cartilage-specific pro α 1(II)collagen cDNA. As expected from the absence of type II procollagen transcripts in non-cartilaginous tissues [23], all samples failed to show autoradiographic grains above those in the background. The samples of normal skin and the sample from non-affected skin from the patient with DF examined in parallel contained only few fibroblasts expressing detectable levels of the pro α 1(I)collagen gene.

Expression of the TGF β Gene In order to examine if the expression of the pro α 1(I)collagen gene was accompanied by detectable levels of TGF β ₁ transcripts, we performed *in situ* hybridization utilizing a cDNA for human TGF β ₁. Despite extensive and careful search, none of the samples from the patients with PSS displayed detectable hybridization in the dermis or adipose tissue (Fig 1D). The same specimens showed autoradiographic grains in epidermal cells (Fig 1D). The significance of this finding, however, remains uncertain, because it may represent either expression of TGF β ₁ transcripts by epidermal cells, or non-specific binding of the probe

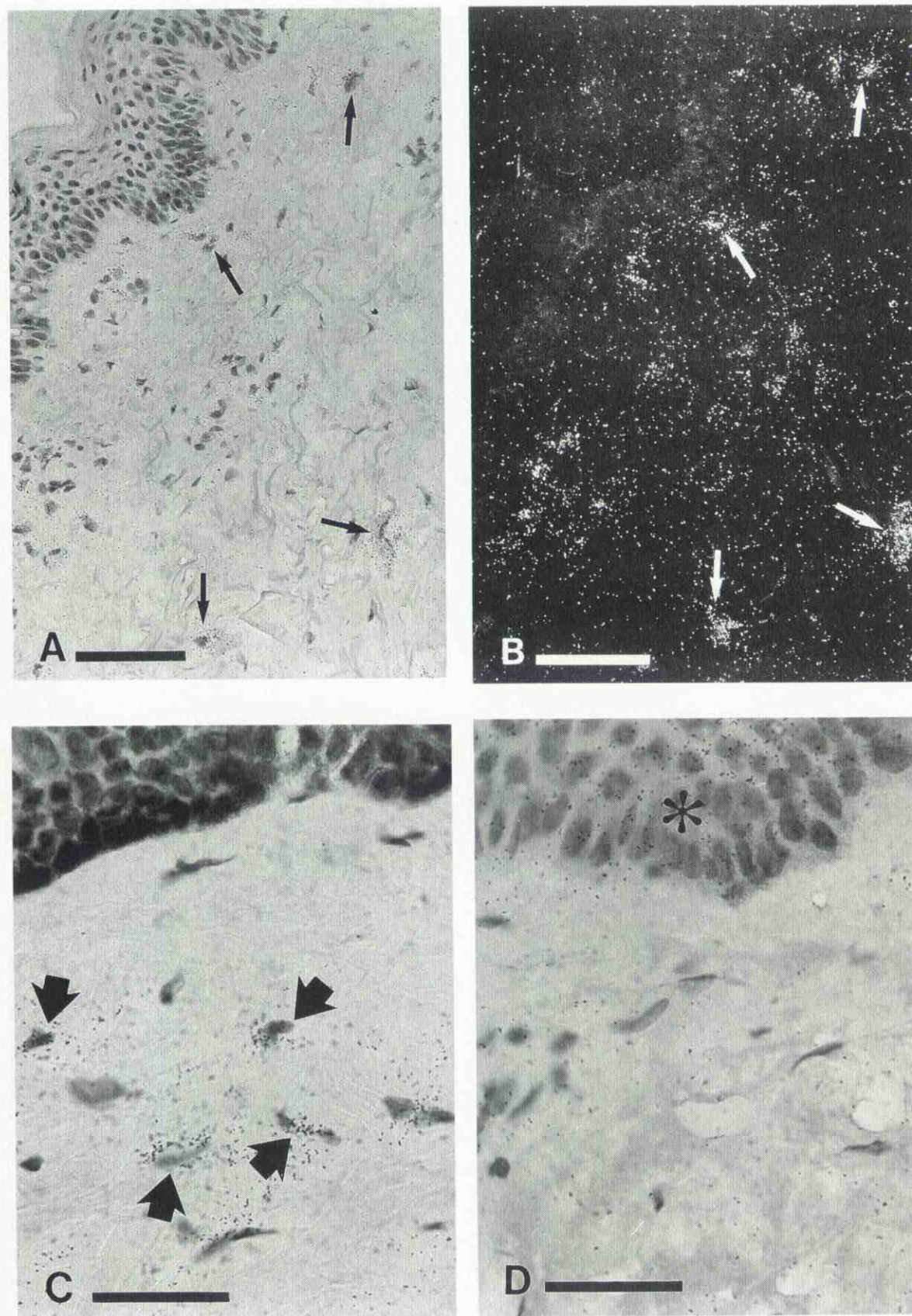

Figure 1. In situ hybridization of PSS skin samples with type I procollagen cDNA (A–C), or with TGF β_1 cDNA (D). The specific activity of the pro $\alpha 1(I)$ collagen cDNA was 7.5×10^8 cpm/ μ g and the specific activity of the TGF β_1 cDNA was 1.15×10^9 cpm/ μ g. The length of exposure was 5 d. Note the presence of autoradiographic grains representative of [32 P]cDNA/mRNA hybrids on scattered fibroblasts (arrows: A, bright field; B, dark field). Higher magnification (C) reveals the cytoplasmic location of these grains. Most of the grains are detected in the immediate proximity of cell nuclei which are visualized with hematoxylin counterstain. 32 P-labeled TGF β_1 cDNA/mRNA hybrids are detected in epidermis (asterisk), but not in dermal fibroblasts (D). Bar: 100 μ m in A and B; 50 μ m in C and D.

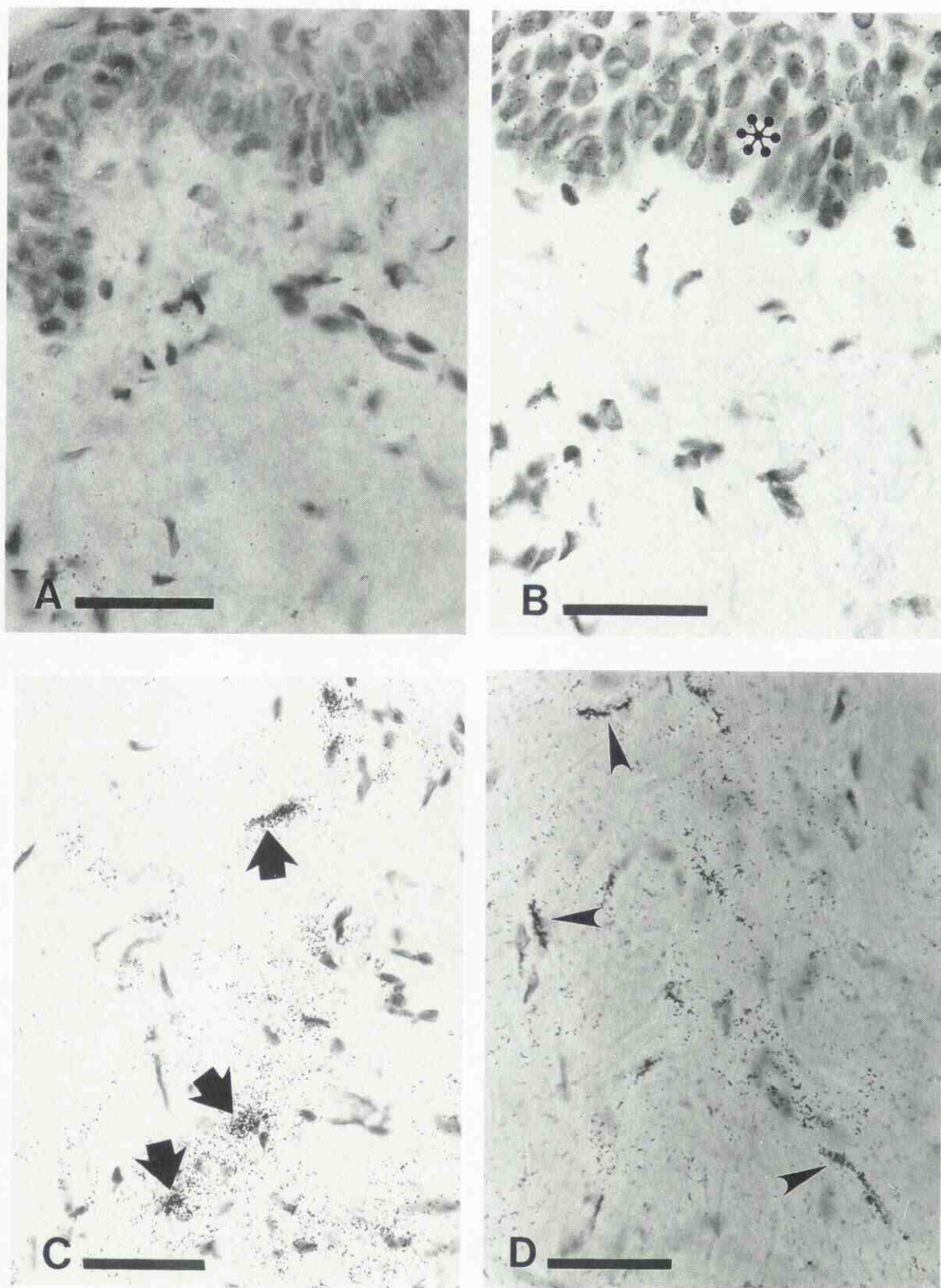

Figure 2. In situ hybridization of DF skin samples with a cDNA for pro α 1(I) collagen (A and C), or with a TGF β ₁ cDNA (B and D). The specific activities of the cDNA and the length of exposure were the same as in Fig 1. The presence of pro α 1(I) collagen mRNA is demonstrated preferentially in cells scattered in the deep dermis (C, arrows). TGF β ₁ mRNA is demonstrated in cells on the same lesional locations as type I procollagen mRNA (D, arrowheads). Papillary dermis is relatively free from type I procollagen mRNA (A) or TGF β ₁ mRNA transcripts (B). Note moderate hybridization signals with TGF β ₁ cDNA in the epidermis (asterisk) (B). Bar: 50 μ m.



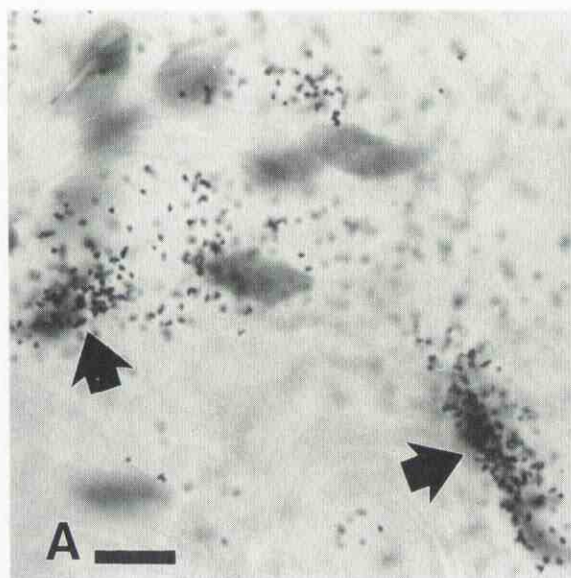

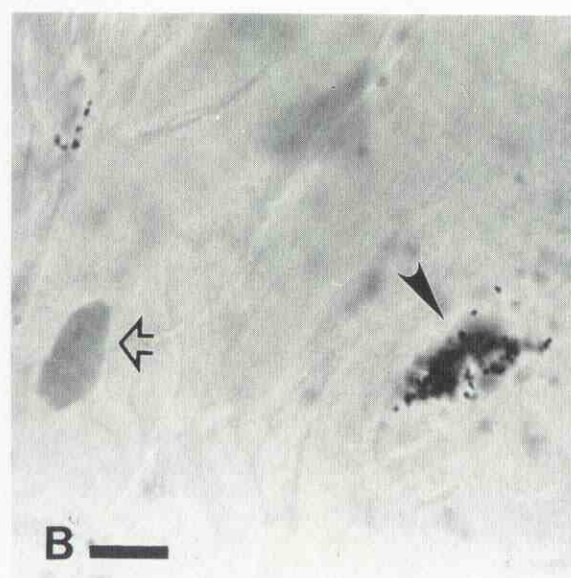

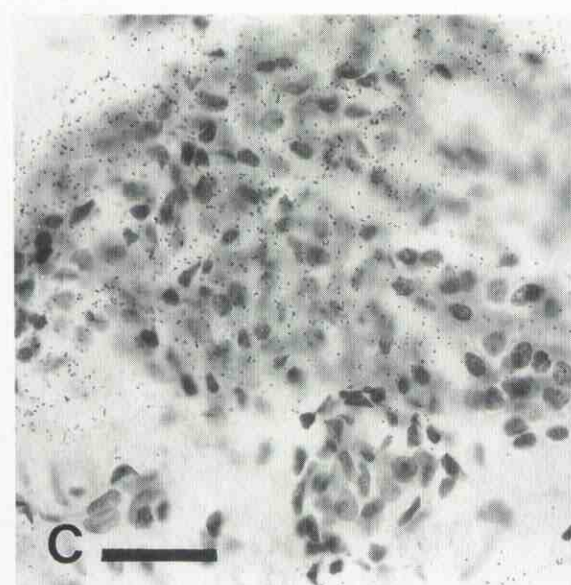

to epidermal cell layer components. In striking contrast to the PSS samples, affected skin from the patient with DF demonstrated numerous cells displaying intense hybridization signals with the TGF β_1 cDNA (Figs 2D and 3B). A careful analysis of their appearance revealed that, in addition to mononuclear cells (Fig 3C), many fibroblasts were clearly positive for the TGF β_1 signals (Figs 2D and 3B) and were particularly abundant in the deep dermis and at the interface between the fascia and the adipose tissue. There was no preferential accumulation of TGF β_1 -positive cells in perivascular areas, although a larger number of cells with positive hybridization were found in areas of intense inflammation. The hybridization observed in the tissues from the two patients with GM was similar to that of the patient with DF demonstrating numerous mononuclear cells and fibroblasts yielding positive TGF β_1 hybridization (not shown) with similar topographic distribution to that of cells showing positive signals for pro $\alpha 1$ (I)collagen mRNA. The non-affected skin from the patient with DF and the two normal skin samples examined in parallel displayed the presence of autoradiographic grains only in epidermal cells (not shown).

DISCUSSION

The results described here demonstrate increased type I procollagen mRNA levels in affected skin of patients with PSS, DF, and GM compared to normal skin when examined by *in situ* hybridization with a human sequence-specific pro $\alpha 1$ (I)collagen cDNA. These results are in agreement with previous findings of increased expression of collagen genes as demonstrated by *in situ* hybridization of affected tissues from patients with PSS [24] and GM [25]. Furthermore, in agreement with these studies [24,25], we found that the distribution of fibroblasts yielding positive hybridization signals in the dermis was not homogeneous. In fact, only a sub-population was clearly positive for expression of type I procollagen mRNA while numerous fibroblasts, often in close proximity to the ones displaying elevated levels of type I procollagen mRNA, were negative.

A striking finding in our study was the intense *in situ* hybridization demonstrated in DF and GM tissues utilizing the human TGF β_1 cDNA (Figs 2D and 3B,C). In addition to lymphocytes, numerous cells with the fusiform and elongated shape characteristic of fibroblasts displayed large numbers of autoradiographic grains overlaying their cytoplasm (Fig 3), indicating the *in situ* production of TGF β_1 by fibroblasts. This observation lends support to previous studies [26] that demonstrated TGF β_1 production in cultured fibroblasts following their exposure to TGF β *in vitro*.

In contrast to the findings with DF and GM tissues, we failed to detect positive TGF β_1 hybridization in the dermis or adipose tissue in any of the samples from patients with PSS despite extensive and careful search. Three alternative possibilities can be proposed to explain these findings. The first is that TGF β_1 is not involved in the overproduction of type I procollagen in PSS, but, instead, intrinsic abnormalities in the regulation of fibroblast collagen gene expression or their stimulation by other TGF β species or by factors distinct from TGF β_1 are responsible. The second possibility is that TGF β_1 may have initiated the fibrotic process and caused a permanent or persistent alteration in fibroblast biosynthetic activity, but at the time the biopsies were obtained, its expression was no longer detectable in the affected dermis. We should point out, however, that the skin biopsies from the patients with PSS were obtained within 12 months of the onset of clinically apparent skin involvement. Furthermore, the clinical evaluation of these patients indicated that all

Figure 3. *In situ* hybridization of deep lesional dermis from the patient with DF. The specific activities of the cDNA and the length of exposure were the same as in Fig 1. High magnification reveals the presence of pro $\alpha 1$ (I) collagen (A; arrows) and TGF β_1 (B; arrowhead) mRNA in association with a subpopulation of fibroblasts. Note one adjacent fibroblast (B; open arrow) without hybridization signals for TGF β_1 mRNA. TGF β_1 mRNA was also detected in mononuclear infiltrates in the lesional area (C). Bar: 10 μ m in A and B; 50 μ m in C.

Table I. Clinical Characteristics of Patients Studied

Patients	Age (years)	Sex	Skin involvement		System involvement					
			Duration (months)	Progression ^a	Raynaud's phenomenon	Musculoskeletal ^b	Gastrointestinal ^c	Pulmonary ^d	Cardiac ^e	Renal/ neurologic ^f
Progressive systemic sclerosis										
1.	49	M	9	19	+	+	+	+	—	+
2.	40	F	4	20	+	—	+	—	—	—
3.	39	M	5	42	+	+	+	—	—	—
4.	35	F	5	43	+	+	—	—	—	—
5.	41	F	11	50	+	—	+	—	+	+
Fasciitis with eosinophilia										
1.	34	F	5	4	—	—	—	—	—	—
Generalized morphea										
1.	35	F	2	4	—	—	—	—	—	—
2.	30	F	3	10	—	—	—	—	—	—

^a Increase in extent of skin sclerosis (% of body surface affected) during 6 months preceding skin biopsy.

^b Arthritis and/or flexion contractures, tendon friction rubs, myopathy, and distal phalangeal resorption.

^c Esophageal dysmotility, and/or radiologic evidence of gastric and small and large intestine alterations.

^d >30% decrease in DLCO, and/or restrictive changes and/or radiologic evidence of bibasilar pulmonary fibrosis.

^e Pericarditis, and/or congestive heart failure, arrhythmias and conduction defects.

^f Malignant hypertension and/or a >30% decrease in creatinine clearance.

had rapidly evolving disease (see Table I). Under these circumstances, it would have been expected that cellular and molecular components responsible for the ongoing fibrotic process would be present in the affected tissues. It is possible, however, that by the time dermal fibrosis became clinically apparent, the disease was already well advanced and the very earliest changes may have eluded detection. The third alternative is that, although the TGF β_1 cDNA employed in these studies would equally detect transcripts for latent or activated TGF β_1 , the absence of hybridization signals in PSS tissues does not exclude the possibility that previously synthesized TGF β_1 protein either in a latent or active form may be present in PSS tissues. In marked contrast to the negative findings for the expression of TGF β_1 mRNA in samples from PSS patients, we could readily detect transcripts for this growth factor in affected tissues of patients with DF and GM. These findings suggest the possibility that the pathogenetic mechanisms involved in the fibrotic skin lesions of PSS may be different from those in DF and GM. However, further studies will be necessary to determine precisely the role that TGF β_1 or other closely related molecules may play in the initiation or progression of the excessive connective tissue accumulation which is the hallmark of these fibrotic diseases.

We acknowledge the expert technical assistance of Dequilla Connor and Mary-Lou Gregory, and the assistance of Meredith Billman in the preparation of this manuscript.

REFERENCES

- Medsgar TA Jr: Systemic sclerosis (scleroderma), localized scleroderma, eosinophilic fasciitis and calcinosis. In: Arthritis and Allied Conditions. McCarty DJ (eds.) Lea and Febiger, Philadelphia, pp 1118–1165, 1989
- Jablonska S, Rodnan GP: Localized forms of scleroderma. Clin Rheum Dis 5:215–241, 1979
- Shulman LE: Diffuse fasciitis with eosinophilia: a new syndrome. Arthritis Rheum 29:S205–S215, 1977
- Freundlich B, Bomalaski JS, Neilson E, Jimenez SA: Regulation of fibroblast proliferation and collagen synthesis by cytokines. Immun Today 7:303–307, 1986
- Kehrl JH, Wakefield LM, Roberts AB, Jakowlew SB, Alvarez-Mon M, Derynck R, Sporn MB, Fauci AS: Production of transforming growth factor beta by human T lymphocytes and its potential role in the regulation of T cell growth. J Exp Med 163:1037–1050, 1986
- Sporn MB, Roberts AB, Wakefield LM, deCrombrughe B: Some recent advances in the chemistry and biology of transforming growth factor- β . J Cell Biol 105:1039–1045, 1987
- Wahl SM, Hunt DA, Wakefield LM, McCartney-Francis N, Wahl LM, Roberts AB, Sporn MB: Transforming growth factor β (TGF β) induces monocyte chemotaxis and growth factor production. Proc Natl Acad Sci USA 84:5788–5792, 1987
- Postlethwaite AE, Keski-Oja J, Moses HL, Kang AH: Stimulation of the chemotactic migration of human fibroblasts by transforming growth factor β . J Exp Med 165:251–256, 1987
- Ignatz R, Massague J: Transforming growth factor- β stimulates the expression of fibronectin and collagen and their incorporation into the extracellular matrix. J Biol Chem 261:4337–4345, 1986
- Varga J, Jimenez SA: Stimulation of normal human fibroblast collagen production and processing by transforming growth factor- β . Biochem Biophys Res Commun 138:974–980, 1986
- Roberts AB, Sporn MB, Assoian RK, Smith JM, Roche NS, Wakefield LM, Heine UI, Liotta LA, Falanga V, Kehrl JH, Fauci AS: Transforming growth factor type-beta: rapid induction of fibrosis and angiogenesis in vivo and stimulation of collagen formation in vitro. Proc Natl Acad Sci USA 83:4167–4171, 1986
- Sporn MB, Roberts AB, Shull JH, Smith JM, Ward JM: Polypeptide transforming growth factors isolated from bovine sources and used for wound healing in vivo. Science (Washington, D.C.) 219:1329–1331, 1983
- Raghow R, Postlethwaite AE, Keski-Oja J, Moses HL, Kang AH: Transforming growth factor- β increases steady-state levels of type I procollagen and fibronectin messenger RNAs posttranscriptionally in cultured human dermal fibroblasts. J Clin Invest 79:1285–1288, 1987
- Varga J, Rosenbloom J, Jimenez SA: Transforming growth factor β (TGF β) causes a persistent increase in steady-state amount of type I and type III collagen and fibronectin mRNAs in normal human dermal fibroblasts. Biochem J 247:597–604, 1987
- Ignatz RA, Endo T, Massague J: Regulation of fibronectin and type I collagen mRNA levels by transforming growth factor β . J Biol Chem 262:6443–6446, 1987
- Lally EV, Jimenez SA, Kaplan SR: Progressive systemic sclerosis: Mode of presentation, rapidly progressive disease course and mortality based on an analysis of 91 patients. Semin Arthritis Rheum 18:1–14, 1988
- Masi AT, Rodnan GP, Medsgar TA Jr, et al: Preliminary criteria for the classification of systemic sclerosis (scleroderma). Arthritis Rheum 23:581–590, 1980
- Jimenez SA, Yankowski RI, Frontino PM: Biosynthetic heterogeneity of sclerodermatous skin in organ cultures. J Mol Med 2:423–430, 1977
- Peltonen J, Jaakkola S, Lebowitz M, Renvall S, Risteli L, Virtanen I, Uitto J: Cellular differentiation and expression of matrix genes in type I neurofibromatosis. Lab Invest 59:760–771, 1988
- Chu M-L, Myers JC, Bernard MP, Ding JF, Ramirez F: Cloning and

- characterization of five overlapping cDNAs specific for the human pro $\alpha 1(I)$ collagen chain. *Nucleic Acids Res* 10:5925-5934, 1982
21. Elima K, Mäkelä JK, Vuorio T, Kauppinen S, Knowles J, Vuorio E: Construction and identification of a cDNA clone for human type II procollagen mRNA. *Biochem J* 229:183-188, 1985
 22. Derynck R, Jarret JA, Chen EY, Eaton DH, Bell JR, Assoian RK, Roberts AB, Sporn MB, Goeddel DV: Human transforming growth factor- β cDNA sequence and expression in tumor cell lines. *Nature (London)* 316:701-705, 1985
 23. Sandberg M, Vuorio E: Localization of type I, II and III collagen mRNAs in developing human skeletal tissues by in situ hybridization. *J Cell Biol* 104:1077-1084, 1987
 24. Scharffetter K, Lankat-Buttgereit B, Krieg T: Localization of collagen mRNA in normal and scleroderma skin by in situ hybridization. *Eur J Clin Invest* 18:9-17, 1988
 25. Kähäri V-M, Sandberg M, Kalimo H, Vuorio T, Vuorio E: Identification of fibroblasts responsible for increased collagen production in localized scleroderma by in situ hybridization. *J Invest Dermatol* 90:664-670, 1988
 26. van Obberghen-Schilling E, Roche NS, Flanders KC, Sporn MB, Roberts AB: Transforming growth factor β_1 positively regulates its own expression in normal and transformed cells. *J Biol Chem* 263:7741-7746, 1988