



Cairo University

Journal of the Egyptian National Cancer Institute

www.elsevier.com/locate/jnci
www.sciencedirect.com

Full Length Article

Role of FDG-PET scan in the management of pediatric mature B cell non-Hodgkin's lymphoma. CCHE experience



Hany Abdel Rahman^{a,*}, Mohamed Sedky^b, Asmaa Hamoda^a, Tarek Raafat^c,
Ayda Youssef^c, Walid Omar^d, Omneya Hassanein^e, Emad Moussa^f

^a Department of Pediatric Oncology, National Cancer Institute and Children Cancer Hospital, Egypt

^b Department of Pediatrics, National Research Centre and Children Cancer Hospital, Egypt

^c Department of Radiodiagnosis, National Cancer Institute and Children Cancer Hospital, Egypt

^d Department of Nuclear Medicine, National Cancer Institute and Children Cancer Hospital, Egypt

^e Department of Clinical Research, Children Cancer Hospital, Egypt

^f Department of Medical Oncology, Menoufiah University and Children Cancer Hospital, Egypt

Received 26 November 2015; revised 26 March 2016; accepted 30 March 2016

Available online 25 April 2016

KEYWORDS

Mature B cell;
PET scan;
CCHE;
Pediatric NHL

Abstract *Aim of work:* To evaluate the sensitivity (Se), specificity (Sp), and predictive values (PV) of PET scan during management of pediatric mature B cell non-Hodgkin's lymphoma (NHL) in comparison with conventional computed tomography (CT) scan.

Patients and methods: A retrospective study enrolled on pediatric NHL patients at Children Cancer Hospital Egypt (CCHE) during the period from July 2007 to the end of June 2013.

Results: For 115 pediatric patients diagnosed with mature B cell NHL, 152 PET and 152 CT scans were done simultaneously. Median age was 5.7 years. They were 85 males (74%) and 30 females (26%). One hundred twenty six scans (82.9%) were done for 100 (87%) Burkitt lymphoma (BL) patients, while 26 scans (17.1%) were done for 15 (13.0%) patients with diffuse large B cell NHL (DLBC). Nineteen examination (12.5%) were done before starting chemotherapy (group 1), 107 (70.3%) at time of evaluation (group 2), and 26 (17.1%) during follow up (group C). Overall sensitivity was 91.6% for PET and 70.0% for conventional CT ($p = 0.02$). Specificity was 84.1% for PET and 58.9% for CT ($p < 0.001$). Positive predictive value (PPV) for PET was 50%, while was 22% for CT scan ($p < 0.001$). Negative predictive value (NPV) for PET was 98%, and 92% for CT ($p = 0.01$).

* Corresponding author at: Departments of Pediatric Oncology, National Cancer Institute, Cairo University and Children Cancer Hospital Egypt. Tel.: +20 1001201919.

E-mail addresses: hanyrahman@hotmail.com, hany.abdelrahman@57357.com (H. Abdel Rahman).

Peer review under responsibility of The National Cancer Institute, Cairo University.

<http://dx.doi.org/10.1016/j.jnci.2016.03.003>

1110-0362 © 2016 National Cancer Institute, Cairo University. Production and hosting by Elsevier B.V.

This is an open access article under the CC BY-NC-ND license (<http://creativecommons.org/licenses/by-nc-nd/4.0/>).

Conclusion: PET scan is significantly more sensitive than conventional CT in the management of aggressive pediatric mature B cell NHL. PET negativity is an excellent indicator of tumor response.
 © 2016 National Cancer Institute, Cairo University. Production and hosting by Elsevier B.V. This is an open access article under the CC BY-NC-ND license (<http://creativecommons.org/licenses/by-nc-nd/4.0/>).

Introduction

Pediatric mature B-cell non-Hodgkin lymphomas (NHL) are highly aggressive malignant tumors. Over the past 25 years, multidisciplinary pediatric cooperative group collaborations have reported 99% overall survival rate in low risk patients, 90% in intermediate-risk, and a 70% to 80% in children with high risk [1–3].

Evaluation of residual masses in cases of incomplete remission is one of the major difficulties during treatment. Moreover, pathologic documentation may hold unnecessary risks [4–7].

¹⁸F-fluorodeoxyglucose (FDG)-positron emission tomography (PET) is a noninvasive, 3-dimensional imaging modality that has become widely used in the management of adults with malignant lymphomas. Current applications may include pre-treatment staging, restaging, monitoring of therapy effect, and follow up (FU) [8–10]. However, only a few experiences have been reported in children with mature B cell NHL [11–13], with unsettled utility for response assessment [14–15].

The aim of the current study is to evaluate the sensitivity (Se), specificity (Sp), and predictive values (PV) of PET scan compared to conventional CT scan. In addition, we wanted to test the reliability of such a non invasive tool during management of pediatric mature B cell NHL, and its impact on the decision whether or not a biopsy should be taken.

Patients and methods

It is a retrospective study enrolled on newly diagnosed pediatric NHL patients treated at the Children Cancer Hospital Egypt (CCHE) during the period from July 2007 to the end of June 2013. Inclusion criteria were PET – in addition to conventional CT scan – done at any stage of the treatment. Blind revision of all PET and CT scans was specifically done for this study.

This study included 115 patients for whom 152 PET scan – in addition to conventional CT scan – was done at any stage of the treatment. All patients were treated and assessed according to the LMB 96 treatment protocol [16]. Staging was performed according to Murphy's classification [17]. Tumor resection and/or biopsy outside CCHE were not an exclusion criterion. Initial evaluation included clinical, and laboratory diagnostic workup. Written informed consent was obtained from each patient's parents. The local ethics committee approved this study. The end point used for final evaluation is the final clinical outcome at the end of the follow up period. Patients were followed up till 01/03/2014.

Conventional imaging

Tumor assessment was done using computed tomography (CT) with contrast (Sensation 16, Siemens; Light Speed VCT, GE Medical Systems). In cases with head and neck

involvement or suspected meningeal infiltration, MRI was performed. All CT images were evaluated based on 1999 international workshop criteria (IWC) [5]. Radiological films were evaluated by two experienced pediatric radiologists blinded to the PET results specifically for the aim of the study. CT scan was used for initial evaluation, during treatment evaluation and follow up.

¹⁸FDG-PET procedure

The use of standardized uptake values (SUVs) of the radiolabeled tracer 2-deoxy-2-[¹⁸F]fluoro-D-glucose (FDG) has a specific role in assessing patient response to therapy since increased accumulation of FDG relative to normal tissue is a useful marker [18]. Measuring methods of the rate of accumulation by [kBq/ml] reflects the relative tissue uptake of FDG. So the standardized uptake value (SUV) is commonly used as a relative measure of FDG uptake [19]. Whole-body ¹⁸FDG-PET was acquired on a Discovery LS PET/CT imaging system (GE Medical Systems) 60–80 min after intravenous injection of 5–7 MBq/kg of ¹⁸FDG or on a mCT Biograph imaging system (Siemens) after intravenous injection of 3 MBq/kg of ¹⁸FDG. Children fasted at least 4 h before ¹⁸FDG injection and blood glucose was controlled prior to the injection. Images were reconstructed by OSEM iterative reconstruction algorithm (ordered-subset expectation maximization) with and without attenuation correction. All ¹⁸FDG-PET images were retrospectively reviewed on a dedicated workstation (Positroscope; Keosys, France). ¹⁸FDG-PET was interpreted visually by at least two nuclear medicine physicians with expertise in lymphoma imaging using the five-point scale (Deauville criteria), as recently recommended by Lugano's recommendations in lymphoma [4].

¹⁸FDG-PET analysis

In addition to the standard procedures, whole-body ¹⁸FDG-PET was done for those patients. According to timing of the PET exam, patients were divided into 3 groups: *group 1*: PET done before starting chemotherapy, *group 2*: PET done to evaluate chemotherapy response according to treatment protocol (after 3 and 4 courses of chemotherapy for intermediate risk and high risk groups respectively), and *group 3*: PET done during follow up (FU) period (Fig. 1).

Statistical methods

The diagnostic performance of PET scan was estimated by calculating its sensitivity (Se), specificity (Sp), positive predictive value (PPV), and negative predictive value (NPV) in relation to that of conventional radiology. Results were classified as true positive or negative, and false positive or negative supported by the status of the disease.

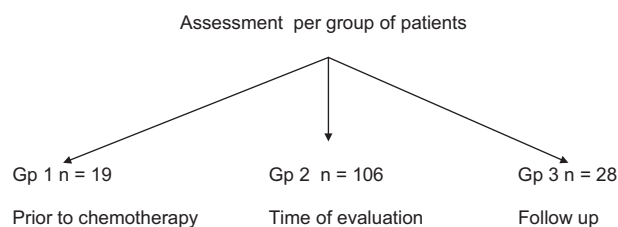

Figure 1 Patient grouping according to time of PET examination. Group 1: examination done prior to start of chemotherapy. Group 2: PET done at the time of evaluation according to the treatment protocol to assess tumor response to chemotherapy. Group 3: PET done after the end of chemotherapy as to document relapse.

Sample size calculation

Paired-sample specificity analysis

A sample size of 152 achieves 86% power to detect a difference of 0.27 between two diagnostic tests whose specificities are 0.85 and 0.58 [20]. This procedure uses a two-sided McNemar test with a significance level of 0.05000 [21]. The prevalence of disease in the population is 0.25. The proportion of discordant pairs is 0.32 [20,22–25].

Paired-sample sensitivity analysis

A sample size of 152 achieves 82% power to detect a difference of 0.26 between two diagnostic tests whose sensitivities are 0.89 and 0.63 [20]. This procedure uses a two-sided McNemar test with a significance level of 0.05 [21]. The prevalence of disease in the population is 0.25. The proportion of discordant pairs is 0.32 [20,22–25].

The lesions found on FDG-PET/CT and CT scans were compared. The concordance rate is defined as the number of lesions seen by both modalities divided by the number of lesions seen by at least one of the modalities. McNemar's test which is based on identifying the non-concordant lesions was used to compare the two modalities. All reported *p* values are based on this test.

Results

This study included 115 mature B cell NHL patients who underwent 152 scan during the period from 7/7/2007 to 31/12/2013. Median duration of follow up was 42 months, and ranged from 2 to 74 months.

Median age was 5.7 years (range 1–18 years). They were 85 males (74%) and 30 females (26%). One hundred Burkitt lymphoma patients (87%) underwent 126 PET scans (83.0%), while fifteen patients (13%) had diffuse large B cell (DLBL), and did 26 PET (17.0%).

In group 1; 19 PET scans (16.5%) were done before starting chemotherapy. Sixteen (84.2%) post surgical resection of intestinal mass (stage II disease), while the rest 3/19 (15.8%) as initial work up. For 8/19 (42%), PET confirmed the absence of residual disease, and patients were treated as low risk (LR).

In 8/19 (42%), PET detected post operative residual tumor mass, and patients were upgraded to intermediate risk group.

In group 2; 107 PET (69.2%) were done at the time of re-evaluation of chemotherapy response. PET and CT were concordant in 67/107 (62.6%), and discordant in 40/107 (37.4%) of cases respectively. In discordant cases, PET was true negative in 35/40 cases (87.5%), false positive in 3/40 cases (7.5%), and true positive in 2/38 case (5%), with no false negative results.

In group 3, 26 PET (18.3%) were done during follow up. PET and CT were concordant in 20/26 (77%) of the cases, and discordant in 6/26 (23%). PET was true negative in 3/6 cases (50%), false positive in 2 cases (33%), true positive in one case (17%), and no false negative.

Overall, sensitivity was 89.4% for PET, and 63.1% for CT ($p = 0.02$). Specificity was 84.9% for PET, and 58.6% for CT ($p < 0.001$). PPV for PET was 45.9%, while was 17.9% for CT scan ($p < 0.001$). NPV for PET was 98.2%, while was 91.7% for CT ($p = 0.01$).

In BL, sensitivity was 91.6% for PET, and 66.6% for CT ($p = 0.08$). Specificity was 85.8% for PET, while was 58.4% for CT ($p < 0.001$). PPV and NPV were 40.7% and 98.9%, for PET, while were 14.5% and 94.2% for CT scan ($p < 0.001$, and 0.05 respectively).

In DLBC, sensitivity was 85.7% for PET while was 57.1% for CT ($p = 0.15$). Specificity was 80.0% for PET, while was 60.0% for CT ($p < 0.20$). PPV and NPV for PET were 60.0%, and 94.1% respectively, while were 33.3% and 80.0% for CT scan ($p < 0.07$, and 0.10) respectively (Table 1).

Discussion

This retrospective study was conducted in the Children Cancer Hospital Egypt. The main objective was to determine the role, and impact of ^{18}F FDG-PET done during the course of chemotherapy and FU period on the physician decision to go for pathological documentation. Mature B cell NHL tends to relapse very early (within the first 6 months after end of treatment) [16]. The median duration of FU was 42 months (range 2–74 months). Our cutoff value was the patient final clinical outcome.

Assessment of response to chemotherapy with CT scans alone has its drawbacks. It lacks functional information and detection of lesions is poor contrast with the surrounding tissue [25]. As previously mentioned by many authors, the presence of residual mass by CT scan at time of evaluation during the course of chemotherapy poses many difficulties. Surgical or radiological documentation of viable tissue is sometimes difficult, invasive, and may pose unnecessary risks [4–7]. Functional imaging with PET scanning, explained by the superadded role of biological assessment through measuring the FDG uptake by the viable lymphomatous tissue, may help to resolve this dilemma [26]. Studies have proven its accuracy staging, restaging and as a prognostic indicator for the treatment outcome [27–30]. In the current study, PET done before stating chemotherapy excluded the presence of residual disease in 7% of the patients, and lead to their restratification as LR. They were all alive in CR by the end of the study. Meanwhile another 7% were upgraded to IR group as they had PET evidence of residual disease. The use of FDG-PET/CT resulted

Table 1 Sensitivity, specificity, PPV, NPV and confidence interval of the studied patients.

Results	All scans (<i>n</i> = 152)			BL (<i>n</i> = 126)			DLBC (<i>n</i> = 26)		
	PET	CT	<i>p</i>	PET	CT	<i>p</i>	PET	CT	<i>p</i>
Sensitivity	89.5% (75.7%–99%)	63.2% (41.5–84.8)	0.0253	91.7% (76–100)	66.7% (40–93.3)	0.083	85.7% (59.8–100)	57.1% (20.5–93.8)	0.157
Specificity	84.9% (78.9–91%)	58.6% (50.3–67)	< 0.001	85.8% (79.4–92.3)	58.4% (49.3–67.5)	< 0.001	80.0% (62.5–97.5)	60.0% (38.3–81.5)	0.205
PPV	45.9% (29.9–62%)	17.9% (8.7–27.1)	< 0.001	40.7% (22.2–59.3)	14.5% (5.2–23.9)	< 0.001	60.0% (29.6–90.4)	33.3% (6.7–60)	0.075
NPV	98.3% (95.9–99.9%)	91.7% (85.9–97.6)	0.011	98.9% (97–100%)	94.3% (88.8–99.7)	0.054	94.1% (82.9–100)	80.0% (59.8–100)	0.101

BL: Burkitt lymphoma, CI: confidence interval, DLBC: diffuse large B cell, NPV: negative predictive value, PPV: positive predictive value.

in upstaging 31% of patients with NHL in comparison to CT [31].

In group 2 and 3 patients (those who had PET at time of evaluation, or during FU), PET was very good negative test despite the presence of a radiologically evident residual mass. PET and CT were discordant in 37.4% and 23% in group 2 and 3 patients respectively, but only 11.3% of the patient did a biopsy. In the current study, biopsy was positive only patients were both tools were positive. In our study, PET has a statistically significant higher sensitivity, specificity, and more importantly, nearly no false negative results.

PPV for PET was 40.7%, compared to 14.5% for CT scan ($p < 0.001$), indicating a considerable number of false positive results when using conventional CT. This could be explained by the presence of non viable fibrotic residue falsely taken as a positive test. We could depend with confidence on PET in confirming true negative results.

CT scan has a relatively high sensitivity and specificity for pretreatment staging of lymphoma. The high frequency of residual masses present in cases with initially bulky disease affects its specificity for post-treatment evaluation [32–35]. PET CT is not recommended in routine follow up after complete remission. It has a low PPV due to post therapeutic inflammation taken denoting high false positivity rather than true relapse [4]. Our study weakness is being a retrospective one, were different radiological assessment, and at different stages of disease. Further data on the significance of a PET CT at presentation, and time of evaluation in children with NHL is needed to better assess its role as a reliable tool for evaluation of response.

Conclusion and recommendations

PET scan is significantly more sensitive than conventional CT in the management of aggressive pediatric mature B cell NHL. It remains a good negative test. Further prospective study is needed to assess the reliability of such a tool in mature B cell lymphoma subtypes.

Conflict of interest

None declared.

References

- [1] Atra A, Imeson JD, Hobson R, Gerrard M, Hann IM, Eden OB, et al. Improved outcome in children with advanced stage B-cell non-Hodgkin's lymphoma (B-NHL): results of the United Kingdom children's cancer study group (UKCCSG) 9002 protocol. *Br J Cancer* 2000;82(8):1396–402.
- [2] Cairo MS, Sposto M, Hoover-Regan M, Meadows AT, Anderson JR, Siegel SE, et al. Childhood and adolescent large-cell lymphoma (LCL): a review of the children's cancer group experience. *Am J Hematol* 2003;72:53–63.
- [3] Cairo MS, Sposto R, Perkins SL, Meadows AT, Hoover-Regan ML, Anderson JR, et al. Burkitt's and Burkitt-like lymphoma in children and adolescents: a review of the children's cancer group experience. *Br J Haematol* 2003;120(4):660–70.
- [4] Cheson BD, Fisher RI, Barrington SF, Cavalli F, Schwartz LH, Zucca E, et al. Recommendations for initial evaluation, staging, and response assessment of Hodgkin and non-Hodgkin lymphoma: the Lugano classification. *J Clin Oncol* 2014;32:3059–67.
- [5] Barrington SF, Mikhaeel NG, Kostakoglu L, Meignan M, Hutchings M, Müller SP, et al. Role of imaging in the staging and response assessment of lymphoma: consensus of the international conference on malignant lymphomas imaging working group. *J Clin Oncol* 2014;32:3048–58.
- [6] Itti E, Lin C, Dupuis J, Paone G, Capacchione D, Rahmouni A, et al. Prognostic value of interim 18F-FDG PET in patients with diffuse large B-cell lymphoma: SUV-based assessment at 4 cycles of chemotherapy. *J Nucl Med* 2009;50:527–33.
- [7] Patte C, Auferin A, Gerrard M, Michon J, Pinkerton R, Sposto R, et al. Results of the randomized international FAB/LMB96 trial for intermediate risk B-cell non-Hodgkin lymphoma in children and adolescents: it is possible to reduce treatment for the early responding patients. *Blood* 2007;109(7):2773–80.
- [8] Hernandez-Pampaloni M, Takalkar A, Yu JQ, Zhuang H, Alavi A. F-18 FDG-PET imaging and correlation with CT in staging and follow-up of pediatric lymphomas. *Pediatr Radiol* 2006;36(6):524–31.
- [9] Riad R, Omar W, Kotb M, Hafez M, Sidhom I, Zamzam M, et al. Role of PET/CT in malignant pediatric lymphoma. *Eur J Nucl Med Mol Imaging* 2010;37:319–29.
- [10] Nakatani K, Nakamoto Y, Watanabe K, Saga T, Higashi T, Togashi K. Roles and limitations of FDG PET in pediatric non-Hodgkin lymphoma. *Clin Nucl Med* 2012;7:656–62.
- [11] Sioka C. The utility of FDG PET in diagnosis and follow-up of lymphoma in childhood. *Eur J Pediatr* 2013;172:733–8.
- [12] Furth C, Steffen IG, Erdrich AS, Hundsdoerfer P, Ruf J, Henze G, et al. Explorative analyses on the value of interim PET for

- prediction of response in pediatric and adolescent non-Hodgkin lymphoma patients. *EJNMMI Res.* 2013;3:71.
- [13] London K, Cross S, Onikul E, Dalla-Pozza L, Howman-Giles R. 18F-FDG PET/CT in paediatric lymphoma: comparison with conventional imaging. *Eur J Nucl Med Mol Imaging* 2011;38:274–84.
 - [14] Lopci E, Burnelli R, Ambrosini V, Nanni C, Castellucci P, Biassoni L, et al. (18)F-FDG PET in pediatric lymphomas: a comparison with conventional imaging. *Cancer Biother Radiopharm* 2008;23:681–90.
 - [15] Bakhshi S, Radhakrishnan V, Sharma P, Kumar R, Thulkar S, Vishnubhatla S, et al. Pediatric non lymphoblastic non-Hodgkin lymphoma: baseline, interim, and posttreatment PET/CT versus contrast-enhanced CT for evaluation – a prospective study. *Radiology* 2012;262:956–68.
 - [16] Cairo MS, Sposto R, Gerrard M, Auperin A, Goldman SC, Harrison L, et al. Advanced stage, increased lactate dehydrogenase, and primary Site, but not adolescent age (15 years), are associated with an increased risk of treatment failure in children and adolescents with mature B-Cell non-Hodgkin's lymphoma: results of the FAB LMB 96 study. *J Clin Oncol* 2012;30(4):387–93.
 - [17] Murphy SB. Classification, staging and results of treatment of childhood non-Hodgkin's lymphoma: dissimilarities from lymphoma in adults. *Semin Oncol* 1980;7:332–9.
 - [18] Kelloff GJ, Hoffman JM, Johnson B, Scher HI, Siegel BA, Cheng EY, et al. Progress and promise of FDG-PET imaging for cancer patient management and oncologic drug development. *Clin Cancer Res* 2005;11(8):2785–808.
 - [19] Thie JA. Understanding the standardized uptake value, its methods, and implications for usage. *J Nucl Med* 2004;45:1431–4.
 - [20] Zhou XH, Obuchowski NA, McClish DK. Statistical methods in diagnostic medicine. New York: Wiley-Interscience; 2002.
 - [21] Gerrard M, Waxman IM, Sposto R, Auperin A, Perkins SL, Goldman S, et al. Outcome and pathologic classification of children and adolescents with mediastinal large B-cell lymphoma treated with FAB/LMB96 mature B-NHL therapy. *Blood* 2013;121(2):278–85.
 - [22] Moog F, Bangerter M, Diederichs CG, Guhlmann A, Merkle E, Frickhofen N, et al. Extranodal malignant lymphoma: detection with FDG PET versus CT. *Radiology* 1998;206(2):475–81 [Internet].
 - [23] Li J, Fine J. On sample size for sensitivity and specificity in prospective diagnostic accuracy studies. *Stat Med* 2004;23:2537–50.
 - [24] Schork M, Williams G. Number of observations required for the comparison of two correlated proportions. *Commun Stat Simul Comput* 1980;B9(4):349–57.
 - [25] Kwee TC, Kwee RM, Nievelstein RA. Imaging in staging of malignant lymphoma: a systematic review. *Blood* 2008;111:504–16.
 - [26] Karantanisa D, Durskia JM, Lowea VJ, Nathana MA, Mullana BP, Georgioub E, et al. 18F-FDG PET and PET/CT in Burkitt's lymphoma. *Eur J Radiol* 2010;75:e68–73.
 - [27] Stumpe KD, Urbinelli M, Steinert HC, Glanzmann C, Buck A, von Schulthess GK. Whole-body positron emission tomography using fluorodeoxyglucose for staging of lymphoma: effectiveness and comparison with computed tomography. *Eur J Nucl Med* 1998;25:721–8.
 - [28] Moog F, Kotzerke J, Reske SN. FDG PET can replace bone scintigraphy in primary staging of malignant lymphoma. *J Nucl Med* 1999;40:1407–13.
 - [29] Juweid ME, Stroobants S, Hoekstra OS, Mottaghy FM, Dietlein M, Ali Guermazi A, et al. Use of positron emission tomography for response assessment of lymphoma: consensus of the imaging subcommittee of international harmonization project in lymphoma. *J Clin Oncol* 2007;25:571–8.
 - [30] Freudenberg LS, Antoch G, Schütt P, Beyer T, Jentzen W, Müller SP, et al. FDG-PET/CT in re-staging of patients with lymphoma. *Eur J Nucl Med Mol Imaging* 2004;31(3):325–9.
 - [31] Wafaie A, Kassem H, Kotb M, Zeitoun R, Ismail S. Evaluation of the efficiency of FDG PET/CT in detection and characterization of skeletal metastases. *Egypt J Radiol Nucl Med* 2014;45:181–90.
 - [32] Schoder H, Noy A, Gonen Weng L, Green D, Erdi YE, et al. Intensity of 18 fluorodeoxyglucose uptake in positron emission tomography distinguishes between indolent and aggressive non-Hodgkin's lymphoma. *J Clin Oncol* 2005;23(21):4643–51.
 - [33] Seam P, Juweid ME, Cheson BD. The role of FDG-PET scans in patients with lymphoma. *Blood* 2007;110(10):3507–16.
 - [34] Newman JS, Francis IR, Kaminski MS, Wahl RL. Imaging of lymphoma with PET with 2-[F-18]-fluoro-2-deoxy-D-glucose: correlation with CT. *Radiology* 1994;190(1):111–6.
 - [35] Surbone A, Longo DL, DeVita Jr VT, Ihde DC, Duffey PL, Jaffe ES, et al. Residual abdominal masses in aggressive non-Hodgkin's lymphoma after combination chemotherapy: significance and management. *J Clin Oncol* 1988;6:1832–7.