



Contents lists available at ScienceDirect

Journal of Acute Disease

journal homepage: www.jadweb.org

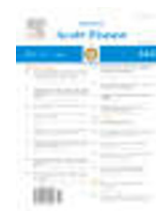

Document heading doi:

Clostridium difficile bacteremia and meningitis as a complication of prolonged cephalosporin therapy in a case of staphylococcal pyogenic arthritis

Abhrajit Ganguly^{1*}, Saibal Das², Jayanta Kumar Dey³, Somnath Mondal⁴¹Department of Pediatrics Medicine, N.R.S. Medical College and Hospital, Kolkata 700 014, India²General Emergency, N.R.S. Medical College and Hospital, Kolkata 700 014, India³Department of Ophthalmology, N.R.S. Medical College and Hospital, Kolkata 700 014, India⁴ADR Monitoring Center, Indian Pharmacy Council (IPC), Ghaziabad Drug Control General of India

ARTICLE INFO

Article history:

Received 28 February 2012

Received in revised form 31 March 2012

Accepted 5 April 2012

Available online 20 November 2012

Keywords:

Bacteremia

Meningitis

Cephalosporin

Pyogenic arthritis

ABSTRACT

With increasing incidence of *Clostridium difficile* (*C. difficile*) associated diarrhea and pseudomembranous colitis, several extra-intestinal manifestations of the organism have been unmasked which include-bacteremia, brain abscess, pericarditis etc. We report a rare and interesting case of *C. difficile* bacteremia and subsequent meningitis in a 10 year old child. The child was immune competent, which further raises the question about the virulent possibilities of the organism and its implications in the near future. The condition resulted from a prolonged treatment with intravenous (I.V.) cefotaxime for staphylococcal pyogenic arthritis. The child recovered from the septic arthritis but on the 7th day post-admission developed features of bacteremia. The child was later treated with intravenous metronidazole and vancomycin and he was discharged on the 21st day post-admission. No recurrence of symptoms was noted.

1. Introduction

Clostridium difficile (*C. difficile*) induced diarrhea is a common nosocomial infection and occurs due to altered bowel flora with long term use of virtually all known antibiotics particularly ampicillin, amoxicillin, clindamycin and cephalosporins[1,2,6]. *C. difficile* causes pseudomembranous colitis, the classical picture of which is diarrhea with blood and mucus, accompanied by fever, cramps, abdominal pain, nausea, and vomiting[1]. The intra-abdominal complications of this bacteria include dehydration, renal failure, bowel perforation, toxic megacolon and even death. Important independent predictors of serious adverse events include severe

leucocytosis and rise in the serum creatinine level over 50% above baseline, and these patients need intensive care and surgical consultations[5]. The severity of the disease may increase in patients with cystic fibrosis, malignancy, chronic obstructive pulmonary disease, renal failure, immunosuppressive and in patients taking antiperistaltic medications[7]. Rarely extra intestinal complications from *Clostridium difficile* infection may occur which include brain abscess, chronic osteomyelitis, lung abscess, bacteremia etc[1,8]. However, *C. difficile* bacteremia and subsequent meningitis has never been reported.

2. Case report

A 10 year old boy (body weight 32 kg) was admitted in the pediatric ward with pain in the right hip for the last 3 d. The pain was sudden in onset and he had low grade fever (100 °F–102 °F) for the same duration. No past history of

*Corresponding author: Abhrajit Ganguly, House Physician, Department of Pediatrics Medicine, N.R.S. Medical College and Hospital, Kolkata 700 014. 7, Bireswar Chatterjee Street (Chaital Para Road), P.O. Bally, District-Howrah, Pin: 711 201, India.
Tel: +91339831207463
E-mail: abhrajit2000@yahoo.com

any joint disease or any similar illness was found. No other joint was involved. His immunizations were up to date.

On examination, there was redness and tenderness over the affected area, but no obvious swelling was noted. All the movements in the affected joint were restricted. Vital signs were: temperature, 102 °F; respiratory rate, 22/min; and heart rate, 108/min.

Routine blood examination showed: hemoglobin, 14.2 g/dL (normal 13.3–16.2 g/dL); total WBC count, 14 000/ μ L (normal 4 000–11 000/ μ L) with 78% neutrophil (normal 40%–70%); platelet count, 260 000/ μ L (normal 150 000–400 000/ μ L); erythrocyte sedimentation rate (ESR), 12 mm after 1st hour (normal 0–15 mm). A joint fluid aspiration was done which yielded a cloudy fluid and culture of the fluid was positive for *Staphylococcus aureus* (*S. aureus*), susceptible to cefotaxime.

The patient was started on intravenous (I.V.) cefotaxime (50 mg/kg every 6 h) for 7 d, along with I.V. fluids and oral ibuprofen (10 mg/kg every 6 h). After 5 d of treatment, the patient became afebrile, the pain significantly decreased and the redness disappeared along with improvement of the range of movement of the hip joint.

However, on the 7th day of treatment the patient became febrile again with the temperature of 100 °F; heart rate, 110/min; respiratory rate, 22/min; blood pressure, 110/70 mmHg. He also complained of vague epigastric discomfort, nausea and he vomited once. The fever was continuous in nature but was not associated with chill or rigor. He had no other gastrointestinal symptoms. On examination, the child had a toxic look; mild epigastric tenderness was noted with no obvious organomegaly. There was no redness, swelling or tenderness in the previously affected joint and the range of movement was near normal. The remainder of the abdominal physical examination findings was unremarkable.

Routine blood examination showed hemoglobin, 14 g/dL; total WBC count, 16 000/ μ L with 76% neutrophil; platelet count, 220 000/ μ L; ESR, 40 mm after 1st hour; C-reactive protein, 35.2 mg/L (immunoturbidimetric method, normal <6 mg/L). Serum glucose, electrolytes and liver function test were within normal limits. A routine urine examination and chest X-ray was normal. Blood and urine were sent for culture. A stool examination was not done.

Cefotaxime was suspended and the patient was started on I.V. ceftriaxone (60 mg/kg/d every 12 h) along with I.V. fluids and oral paracetamol (60 mg/kg/d every 6 h). While awaiting culture results, the patient developed high fever (103 °F), headache and photophobia on the 8th day post-admission. On examination, neck rigidity was found and

both Kernig's and Brudzinski's sign were positive. Apart from this no neurological abnormalities were noted. Cardiopulmonary examination was unremarkable and no dyspnea or cyanosis was found. Remainder of the examination findings was unremarkable.

A CT scan of brain was done and was normal. The first set of urine and blood culture were negative after 48 h. On the 9th day post-admission, a lumbar puncture (L.P.) was done and cerebrospinal fluid (CSF) was sent for routine examination and culture; 2 sets of new specimen of blood (blood drawn from right and left cephalic veins) were sent for both aerobic and anaerobic culture. During this time, the fever, headache, photophobia and neck stiffness persisted but the epigastric tenderness had subsided.

The CSF opening pressure on lying posture was 25 cmH₂O (normal 10–18 cmH₂O). The routine examination of CSF showed a cloudy fluid with cell count, 1 200/mm³ (normal 0–5/mm³); neutrophil, 88% (normal nil); protein, 102 mg/dL (normal 15–50 mg/dL); glucose, 25 mg/dL (normal 40–70 mg/dL). The gram stain and polymerase chain reaction (PCR) for *Mycobacterium tuberculosis* (*M. tuberculosis*) were negative.

A provisional diagnosis of bacterial meningitis was made. The patient was started on steroid (Dexamethasone 15 mg/kg every 6 h). All the other drug treatments were continued.

On the 11th hospital day the anaerobic culture for blood (BacT/Alert FN culture media; Biomerieux, Kolkata, India) came positive (in both sets of blood specimen) for an anaerobic gram positive rod. The colonies were brownish in color and had characteristic horse-manure like odour. The diagnosis of *Clostridium difficile* bacteremia was confirmed by detection of the organism by the VITEK ANI card (Biomerieux, Kolkata, India). Detection of Toxin A from the colonies was done by a commercial ELISA method. Sensitivity to antibiotics revealed susceptibility to metronidazole and vancomycin and resistance to ceftriaxone. The CSF culture was found to be negative for any bacterial growth. A repeat L.P. was done and a new CSF specimen was sent for both aerobic and anaerobic culture.

Consequently, I.V. ceftriaxone was suspended and the patient was started on I.V. vancomycin (60 mg/kg/d every 6 h) and I.V. metronidazole (20 mg/kg/d every 6 h). The condition of the child markedly improved from 2nd day onwards of starting definitive treatment. The headache, neck stiffness disappeared by the 2nd day and he became afebrile by the 3rd day of starting I.V. vancomycin and metronidazole.

3. Discussion

The diagnosis of *C. difficile* meningitis was made on the 13th day post-admission when the CSF anaerobic culture (BacT/Alert FNCulture media; Biomerieux, Kolkata, India) was found to be positive for a gram positive rod. The colonies had a similar characteristic to the ones found on blood culture and presence of *C. difficile* was confirmed by the VITEK ANI card (Biomerieux, Kolkata, India). Toxin A was detected from the strain by the ELISA method.

C. difficile induced diarrhea is a common nosocomial infection and occurs due to altered bowel flora with long term use of virtually all known antibiotics particularly ampicillin, amoxicillin, clindamycin and cephalosporins^[1,2]. *C. difficile* causes pseudomembranous colitis, the classical picture of which is diarrhea with blood and mucus, accompanied by fever, cramps, abdominal pain, nausea, and vomiting^[1]. However, in our case these typical symptoms were notably absent.

Rarely, extra intestinal complications from *C. difficile* infection may occur, which include brain abscess, chronic osteomyelitis, lung abscess, bacteremia, pericarditis etc^[1,3,4] and the extra intestinal manifestations are usually preceded by disturbance in gut micro-flora^[3]. This patient was not under any concomitant medications (other than cephalosporins), not immunocompromised and had no known risk factors that might result in severe complications from *C. difficile* infection^[5].

In our case the probable mechanism of this meningitis is as follows:

Prolonged antibiotic therapy (using cephalosporins) → Disturbance in gut micro-flora → *C. difficile* colonization → Bacteremia → Hematogenous spread → Meningitis.

Though the first blood culture (9th day post-admission) was negative, the suspicion of a bacteremia could not be excluded because of the typical presentation of the patient. Furthermore, even though the stereotypical presentation of a *C. difficile* associated diarrhea was not found, it was still considered as the differential diagnosis due to the fact that this child had a history of prolonged antibiotic usage; sudden onset of fever and epigastric pain on the 7th hospital day after the initial symptoms due to septic arthritis subsided. From the routine examination of CSF the chance of viral or tubercular meningitis was excluded. A stool examination and culture was not done as the bowel movements were normal.

A chance of contamination of the blood samples sent for culture cannot be disregarded but it is unlikely as 2 sets of sample were sent and each were drawn from different sites

and at different point of time. The result of the CSF culture matches the finding from the blood but, as a repeat L.P. & CSF culture was not done the chance of contamination still remains. But, it is still unlikely as the features of both meningitis and bacteremia improved rapidly upon treatment with I.V. vancomycin. The treatment with vancomycin and metronidazole was continued for 10 d and the child was discharged on the 21st day post-admission. Routine follow up was done and no recurrence of symptoms was noted.

Though a few cases of bacteremia have been reported^[4], *C. difficile* has never been reported as a causative agent for meningitis in children. *C. difficile* induced bacteremia and anaerobic meningitis is undoubtedly a very rare extra-intestinal manifestation of the organism.

Conflict of interest statement

This is an honest original work. Ethical guidelines have been followed. There are neither financial interests nor any conflict of interests from the part of the contributing authors. No funding was received for this work.

References

- [1] Fisher MC. *Clostridium difficile*-associated diarrhea. In: Behrman RE, Kliegman RM, Jenson HB, eds. *Nelson Textbook of Pediatrics*. 17th ed. Philadelphia: Elsevier Science; 2003, p. 953–954.
- [2] Mylonakis E, Ryan ET, Calderwood SB. *Clostridium difficile*-associated diarrhea: A Review. *Arch Intern Med* 2001; **161**(4): 525–533.
- [3] Libby DB, Bearman G. Bacteremia due to *Clostridium difficile*-review of the literature. *Int J Infect Dis* 2009; **13**(5): e305–e309.
- [4] Lee N-Y, Huang Y-T, Hsueh P-R, Ko W-C. *Clostridium difficile* bacteremia, Taiwan. *Emerging Infect Dis* 2010; **16**(8): 1204–1210.
- [5] Gujja D, Friedenberg FK. Predictors of serious complications due to *Clostridium difficile* infection. *Aliment Pharmacol Ther* 2009; **29**(6): 635–642.
- [6] Bartlett JG. Antibiotic-associated diarrhea. *Clin Infectious Dis* 1992; **15**(4): 573–581.
- [7] Rubin MS, Bodenstein LE, Kent KC. Severe *Clostridium difficile* colitis. *Dis Colon Rectum* 1995; **38**(4): 350–354.
- [8] García-Lechuz JM, Hernangómez S, Juan RS, Peláez T, Alcalá L, Bouza E. Extra-intestinal infections caused by *Clostridium difficile*. *Clin Microbiol Infection* 2001; **7**(8): 453–457.