



CMR in the Assessment of Cardiac Masses



Primary Malignant Tumors

Antonio Esposito, MD, Francesco De Cobelli, MD, Gabriele Ironi, MD, Paolo Marra, MD, Tamara Canu, RT, Renata Mellone, MD, Alessandro Del Maschio, MD

CARDIAC MAGNETIC RESONANCE (CMR) PLAYS AN IMPORTANT ROLE IN THE ASSESSMENT OF CARDIAC tumors, because it combines high contrast and spatial resolution with a panoramic view of the heart and surrounding structures and an unmatched ability to characterize tissues. So, CMR assessment is frequently recommended to patients with cardiac masses to confirm the lesion, orient the diagnosis toward the benign or malignant nature, and guide the subsequent patient management.

Following the Imaging Vignette about benign primary cardiac tumors (1), here is presented a selection of images to underline the peculiar CMR features of the most frequent primary cardiac malignancies (Figures 1 to 3) and pseudo-masses (Figure 4).

Concerning the topography, morphology, and signal intensity, the features suggesting malignant nature are: invasion of extracardiac structures, involvement of >1 cardiac chamber, involvement of the right side of the heart, tissue inhomogeneity, poor definition of borders, >5 cm diameter, and presence of pericardial or pleural effusion.

To confirm the diagnosis of malignancy and to better characterize its nature, the acquisition of a perfusion study during contrast agent injection is recommended (Figures 1 and 3). Qualitative assessment of enhancement may help in the mass characterization, and moreover, semiquantitative analysis of enhancement curves provides additional criteria for the evaluation of tumor aggressiveness and for identification of cardiac malignancy (2).

On the other side, when thrombotic lesions are suspected, the acquisition of late gadolinium enhancement images with the specific choice of long inversion times (such as 600 ms), matching the null point of "avascular tissue," leads to a homogeneous hypointense appearance of thrombi clearly distinguishable from the surrounding myocardium (3) (Figure 4).

To help with the differential diagnosis of malignancies from benign tumors and pseudo-masses and to provide some skills for a further cardiac mass characterization, we composed a table that sums up the main imaging features of the masses most commonly found in the heart (Table 1).

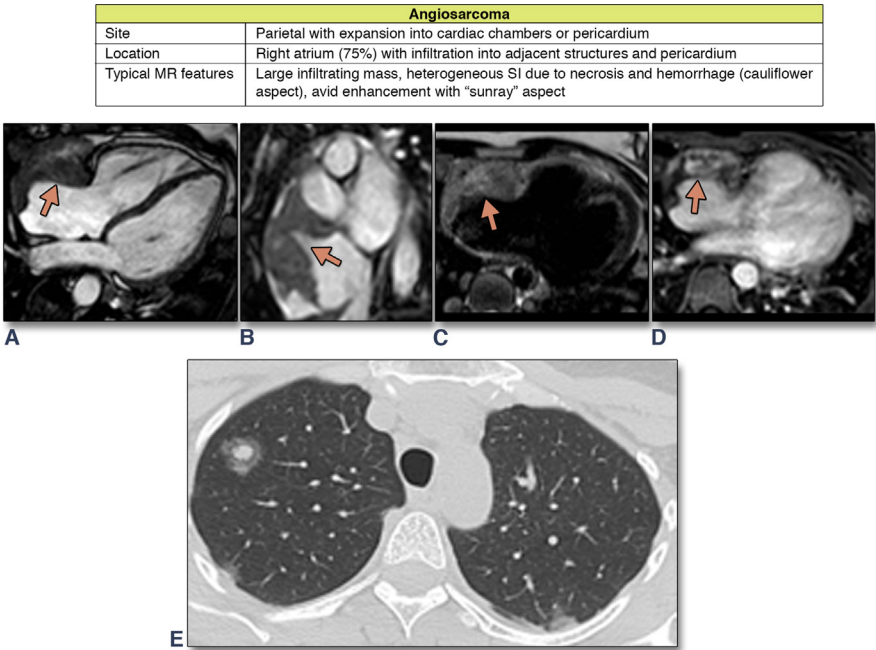

FIGURE 1 A Primary Large Angiosarcoma of the Right Atrium With Metastatic Spread to the Lung

On long-axis 4-chamber (A) and parasagittal (B) steady-state free precession (SSFP) sequences, the lesion (arrow) appears as a stiff mass with an infiltrative behavior, involving the anterior wall of the right atrium, the pericardium, and the right ventricle. On 4-chamber T2-weighted image (C), the mass (arrow) presented heterogeneous high signal intensity (SI) (cauliflower aspect). At the perfusion study (D), a rapid and heterogeneous enhancement with a "sunray" aspect (arrow), indicative of intense tumor angiogenesis, was evident. These magnetic resonance (MR) characteristics indicate the malignant nature and may suggest the diagnosis of angiosarcoma, the most frequent primary malignancy of the heart. A staging computed tomography (E) demonstrated several hyperdense nodules surrounded by a ground-glass halo suggestive of perinodular alveolar hemorrhage; this aspect is typical of very highly-vascularized metastasis. Biopsy performed on lung metastasis confirmed the diagnosis of angiosarcoma.



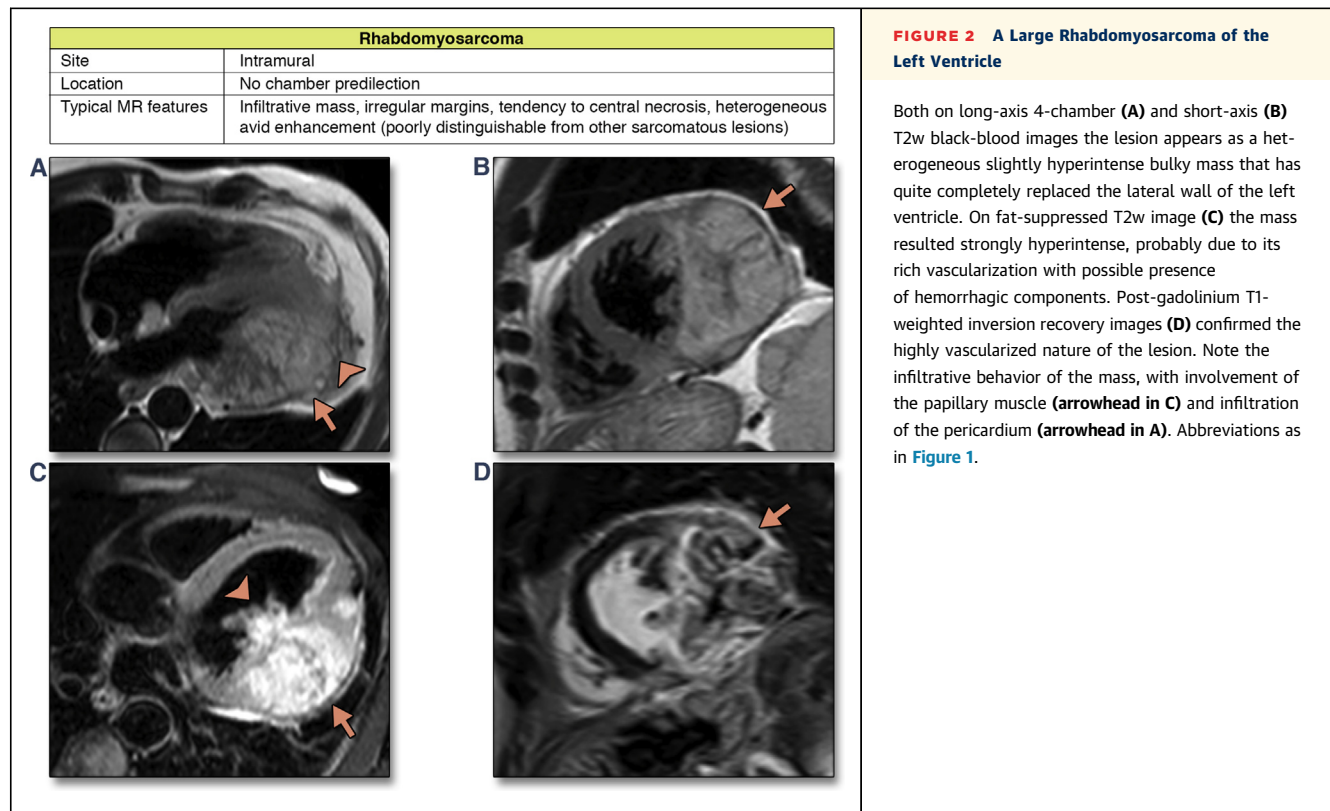

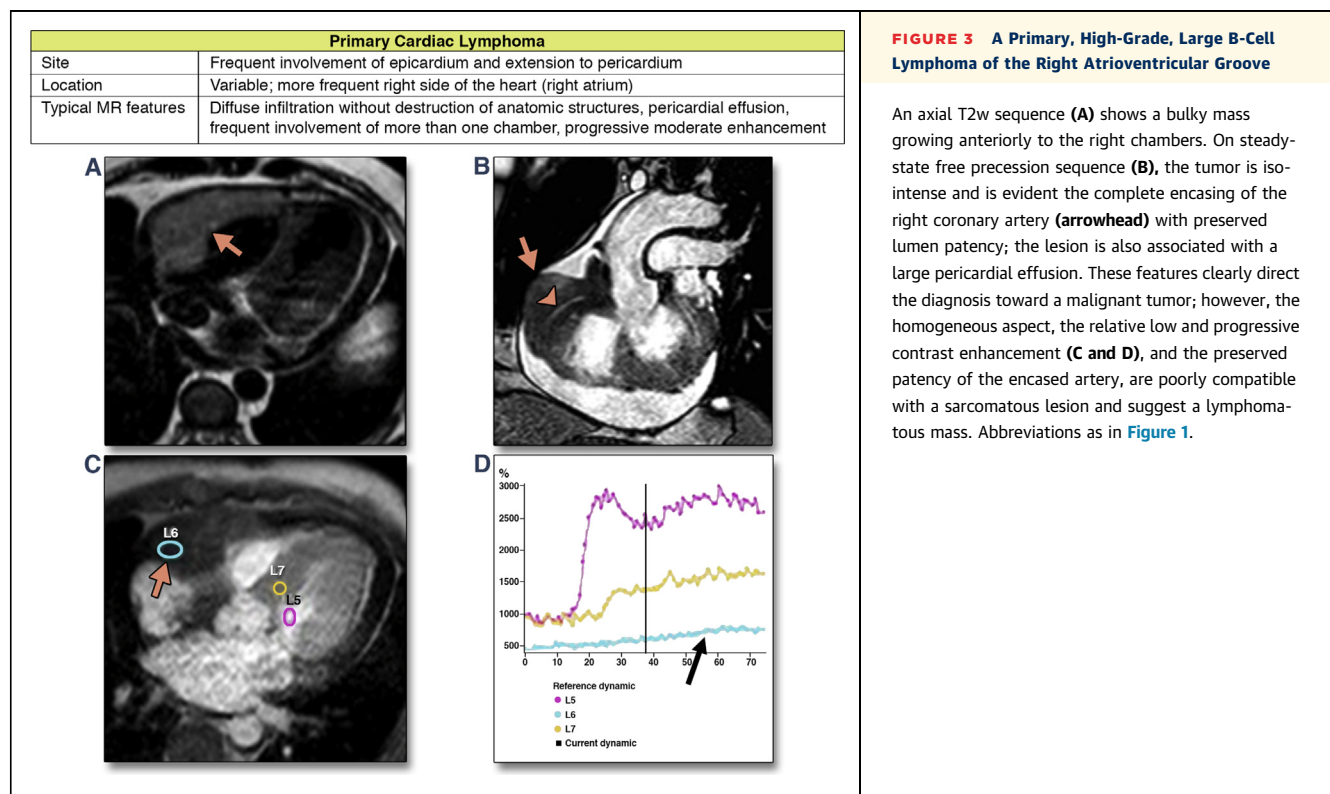

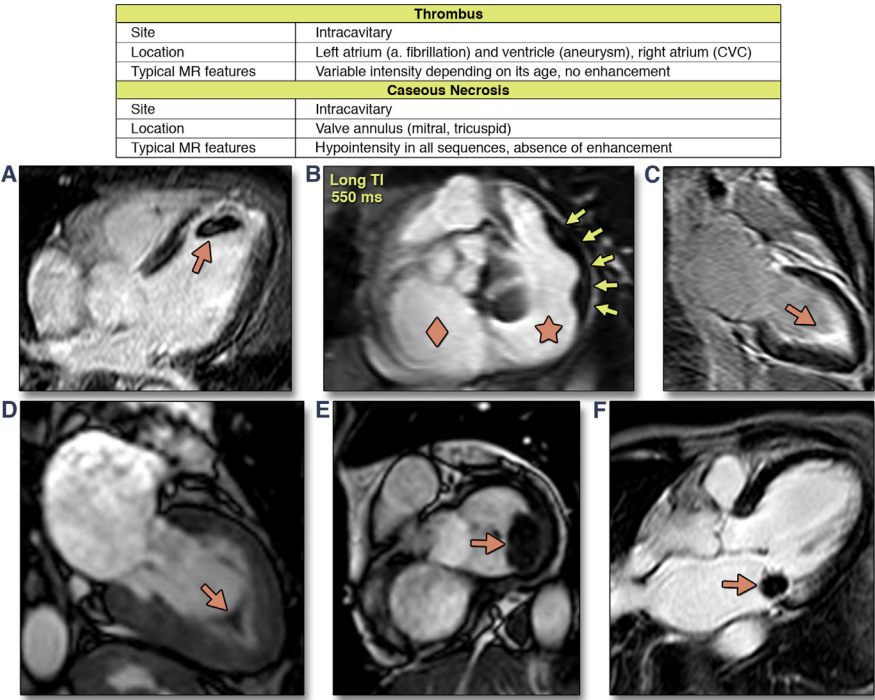

FIGURE 4 Pseudo-Masses Potentially Mimicking Cardiac Tumors

Late-enhancement imaging acquired on a long-axis plane (**A**) shows an intracavitary hypointense mass adhered to the apical septum, which is thinned and characterized by a subendocardial infarct scar. The mass is compatible with an intracavitary thrombus on an akinetic wall. **Panel B** shows a case of thin thrombotic apposition to the lateral wall of an enlarged left atrium (**star** indicates left atrium; **rhombus** indicates right atrium). Due to its thinness, the thrombus is not easily detectable on most MR sequences, whereas the acquisition of IR images with long inversion times (about 600 ms) allows the correct delineation of the homogeneously “black” thrombotic apposition (**arrows**) on hyperintense myocardium. *Löeffler endocarditis* is a specific disease frequently associated with ventricular thrombosis not related to kinetic defects. Vertical long-axis late-enhanced image (**C**) demonstrates a typical case of apical obliteration due to a strongly thickened and enhanced endocardium. This appearance definitely rules out the presence of a cardiac mass, suggested by echocardiography (not shown), and undoubtedly identifies a case of *Löeffler endocarditis*, a restrictive cardiomyopathy due to a fibrotic response of the endocardium to a systemic hypereosinophilic syndrome. In many patients, an apical thrombosis may complicate *Löeffler endocarditis*, as in the case represented in **panel D** (image extracted from a post-gadolinium injection steady-state free precession cine sequence). The well-defined mass depicted in **panels E and F** has all of the typical features of a *caseous granuloma of the mitral annulus*; the strong hypointensity of this benign lesion in all sequences (balanced steady-state free precession in **E**; Inversion-recovery T1-weighted in **F**) is pathognomonic and is consistent with the presence of calcium and with its avascular nature. The location is an absolute characteristic, with a variable extension along the mitral annulus (**E**). CVC = centra venous catheter; other abbreviations as in [Figures 1 and 2](#).

REPRINT REQUESTS AND CORRESPONDENCE: Dr. Antonio Esposito, Department of Radiology and Experimental Imaging Center, San Raffaele Scientific Institute, Vita-Salute San Raffaele University, Via Olgettina 60, 20132 Milan, Italy. E-mail: esposito.antonio@univr.it.

REFERENCES

1. Esposito A, De Cobelli F, Ironi G, et al. CMR in assessment of cardiac masses: primary benign tumors. *J Am Coll Cardiol Img* 2014;7:733-6.
2. Bauner KU, Sourbron S, Picciolo M, et al. MR first pass perfusion of benign and malignant cardiac tumors significant differences and diagnostic accuracy. *Eur Radiol* 2012;22:73-82.
3. Weinsaft JW, Kim HW, Shah DJ, et al. Detection of left ventricular thrombus by delayed-enhancement cardiovascular magnetic resonance prevalence and markers in patients with systolic dysfunction. *J Am Coll Cardiol* 2008; 52:148-57.