

Extracellular Binding Sites of IgA Anti-Jejunal Antibodies on Normal Small Bowel Detected by Indirect Immunoelectronmicroscopy

Sarolta Kárpáti, Wilhelm Stolz, Michael Meurer, Thomas Krieg, and Otto Braun-Falco

Dermatology Department of Children's Hospital Heim Pál (SK), Budapest, Hungary; and Dermatological Clinic of Ludwig-Maximilians University Munich (SK, WS, MM, TK, OB-F), Munich, West Germany

Patients with dermatitis herpetiformis (DH) have IgA deposition in the papillary dermis and in the lamina propria of the small bowel. In addition, most of DH patients' sera contain IgA class anti-reticulin antibodies, anti-endomysium antibodies (EMA), and anti-jejunal antibodies (JAB) during times of gluten intake. In previous studies, JAB and EMA seemed to be identical and related to the group of anti-reticulin antibodies.

In the present study, pre-embedding en bloc immunoelectronmicroscopic methods were applied for analysis of the ultrastructural binding sites of JAB on monkey and rabbit small bowels. These substrates were incubated with sera from DH patients strongly positive for JAB. Simultaneous investigations with the PAP technique and with 5 nm gold-labeled protein A or second antibodies visualized the bound IgA identically: it was associated with collagen fibrils underlying

the epithelial and cryptal basement membranes and with collagen fibrils around capillaries. Staining was also detected along the endomysial collagen fibrils of smooth muscle layers, around elastica and smooth muscle cells of blood vessel walls, and along collagen fibrils near smooth muscle cells in the lamina propria. Neither the peroxidase product nor gold deposition was detected directly on the fibers, but was associated with amorphous material surrounding collagen fibers of different diameters. The distribution of JAB-stained structures corresponded to the localization of reticulin network of the small bowel.

Our data indicate that JAB recognize an antigen or antigens associated with an amorphous component of the reticulin-collagen structure of jejunum and may have identical binding sites, as anti-reticulin antibodies and EMA. *J Invest Dermatol* 96:228-233, 1991

Dermatitis herpetiformis (DH) is a pruritic blistering disease of the skin with a characteristic immunohistologic marker, a unique granular deposition of IgA in the tips of dermal papillae. The many immunologic findings in DH have given rise to the view that it is an immunologic disorder [1].

Most patients with DH suffer from a gluten-sensitive enteropathy (GSE), which is characterized by villous atrophy of the small bowel mucosa. This atrophy is caused by gluten intake, but is usually less severe than that of celiac disease (CD). Although circulating IgA antibodies against skin structures have not been found, the sera of most DH patients contain antibodies that are also characteristic of CD patients, including IgA anti-reticulin antibodies [2]. "Reticulin or reticular fibers," or "reticulin," show distinctive

staining characteristics: they are strongly PAS (periodic acid Schiff) positive and argyrophilic, meaning they can be detected by silver impregnation (Gömöri staining) [3]. Sera of most untreated DH patients also contain IgA anti-endomysium antibodies (EMA) and anti-jejunal (JAB) antibodies [4,5], which can be detected on monkey esophagus and human small bowel, respectively. JAB and EMA were found to be very similar in immunofluorescence (IF) studies [7] and were related to the anti-reticulin antibodies. JAB were present in about 70% of untreated DH patients, disappeared with gluten-free diets (GFD), and reappeared after gluten challenge [5,6]. Even though the presence of JAB and EMA depend upon gluten (gliadin) intake, they are different from anti-gliadin antibodies [7].

Recently, by direct IF, specific IgA staining was seen in jejunal

Manuscript received December 28, 1989; accepted for publication September 5, 1990.

This work was supported by the Alexander von Humboldt-Foundation Bonn, FRG.

Presented in part at the 16th Annual Meeting of the Society for Cutaneous Ultrastructure Research (SCUR), Köln, FRG, June, 1989.

Reprint requests to: Dr. S. Kárpáti, Dermatological Clinic of Ludwig-Maximilians University, 8000 Munich, 2, Frauenlobstrasse 9-11, FRG.

Abbreviations:

BM: basement membrane
BSA: bovine serum albumin
CD: celiac disease
DAB: diaminobenzidine

DH: dermatitis herpetiformis
EM: electronmicroscopy
EMA: anti-endomysium antibodies
FITC: fluorescein isothiocyanate
GFD: gluten-free diet
GSE: gluten-sensitive enteropathy
IEM: immunoelectronmicroscopy
IF: immunofluorescence
JAB: anti-jejunal antibodies
PAP: peroxidase-antiperoxidase
PAS: periodic acid Schiff
PB: phosphate buffer
PBS: phosphate-buffered saline

biopsy samples of 12 DH and two CD patients taken during times of gluten ingestion [8]. This unique IgA deposition in the diseased jejunum correlated with the presence of serum JAB. The binding of circulating JAB on normal human jejunum and the deposition of IgA in the biopsy samples of diseased jejunum gave similar staining patterns in IF studies.

In this work, immunoelectronmicroscopy (IEM) was applied for analysis of the binding sites of JAB within monkey and rabbit jejunum. Although IEM studies have investigated the distribution of IgA in the skin and oral mucosa of DH patients [9–14], the binding sites of circulating IgA antibodies, such as EMA, JAB, or anti-reticulon antibodies, have not been previously studied.

MATERIALS AND METHODS

Sera of DH and Control Patients For indirect IF and IEM, sera of two untreated children with DH, characterized by the typical rash and granular IgA deposition in the dermal papillae, were used. Both had severe jejunal atrophy on small bowel biopsy and JAB in the blood. JAB-negative sera from two children with bowel disease but without CD and DH, who had no villous atrophy on intestinal biopsies, were used as negative control sera. In addition, the serum of a normal child without JAB was also used as a control.

Sera were stored at -35°C until used for the present study.

Gömöri Staining Silver staining was carried out on cryostat sections of substrate tissues as described previously [3].

IF Studies The upper parts of the small bowels of a white house rabbit and a monkey were removed, washed in ice-cold PBS (0.01 M, pH 7.4) for 20 min, embedded in OCT (Lab Tek Ames Co, IN), quick frozen in liquid nitrogen, and stored at -70°C until sectioned. Indirect IF examination for JAB was carried out on 4- μm cryostat sections with DH and control sera and with fluorescein isothiocyanate (FITC)-labeled goat anti-human IgA (F/P molar ratio 2.8, diluted 1:40) (ATAB, FRG) as the second antibody [5].

Preembedding Indirect En Bloc Immunoelectronmicroscopy (IEM)

Gold Labeling for Detection of JAB on Unfixed Monkey Tissue: The method described by Sakai et al [15] was modified as follows: small pieces of the small bowel were washed in ice-cold 0.01 M PBS (pH 7.4) containing 1% bovine serum albumin (BSA) and 20 mM NaN_3 , sliced into 0.5–1-mm-thick sections and incubated overnight at 4°C with DH or control sera diluted in 1:20 in PBS. After washing in PBS for 2 h, tissue samples were incubated for 2 h with rabbit anti-human IgA (DAKO, Glostrup, Belgium) diluted 1:15 in PBS. After washing in PBS for 2 h, tissue samples were exposed for 2 h to a 5-nm protein-A gold complex (Janssen Life Science Products, Belgium), diluted 1:10 in 1% BSA-TRIS-HCl buffer (TRIS 20 mM, NaN_3 20 mM, pH 7.6). After washing, the tissue was postfixed in Karnovsky [16] and 1% OsO_4 solution and was embedded in Epon 812 (SERVA, FRG).

Peroxidase-Antiperoxidase (PAP) Labeling for Detection of JAB on Unfixed Monkey Tissue: All steps were done as described above, except that the sections were incubated with rabbit antihuman IgA (DAKO, Denmark), diluted 1:15, for 2 h, with swine anti-rabbit immunoglobulins (DAKO), diluted 1:15, for 2 h with PAP-rabbit complex (DAKO), diluted 1:20, for 1 h, and with diaminobenzidine (DAB) (SERVA), as described previously [17].

Gold Labeling for Detection of JAB on Prefixed Rabbit Tissue: The method by Horvath and Palkovits [18] was adapted as follows: small pieces of jejunum were washed in PB (0.1 M, pH 7.4), fixed in 4% paraformaldehyde and 0.1% glutaraldehyde in PB for 2 h at room temperature, washed, cut into 0.5–1-mm-thick strips, rinsed in a graded series of 10, 20, and 30% sucrose in normal saline (0.9%), and quick frozen in liquid nitrogen. The samples were then incubated at 4°C for 48 h with patient or control sera diluted 1:20 in PBS (0.01 M, pH 7.4). After washing in PBS, the tissue strips were incubated with a mouse monoclonal antibody to human IgA

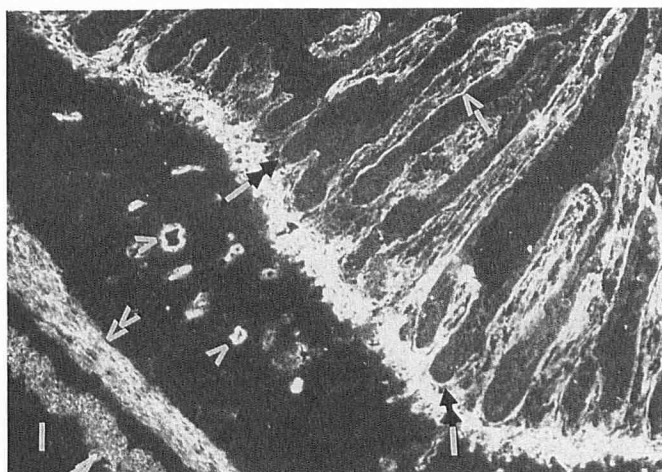

Figure 1. Indirect IF detection of binding of IgA from a DH serum to rabbit jejunum. The binding appears as tubular fluorescence underlying the villous (arrow) and cryptal (arrow with arrowhead) BM, as a network-like staining in the lamina propria, as staining along the muscularis mucosae, as staining around blood vessels of the submucosa (arrowhead), and as staining along the endomysium of the smooth muscle layers (double arrowheads) (magnification $\times 114$).

(Zymed Laboratories, USA) diluted 1:10 in PBS, and then with 5-nm gold-conjugated goat anti-mouse IgG (Janssen Life Sciences, Belgium), diluted 1:15 in TRIS-HCl buffer (see above) at room temperature. Incubation and washing times for all of these steps were 2 h. The samples were postfixed in Karnovsky solution and 1% OsO_4 and then embedded in Epon, as described above.

For electronmicroscopy (EM), 60–90-nm sections were cut on an Ultracut ultramicrotome (Reichert Scientific Instruments) and mounted on uncoated and formvar-coated copper grids. Grids were stained with 2% uranyl-acetate for 30 min and with Reynold's lead citrate [19] for 8 min and examined on a Philips transmission electronmicroscope (model 300), operated at 80 kV.



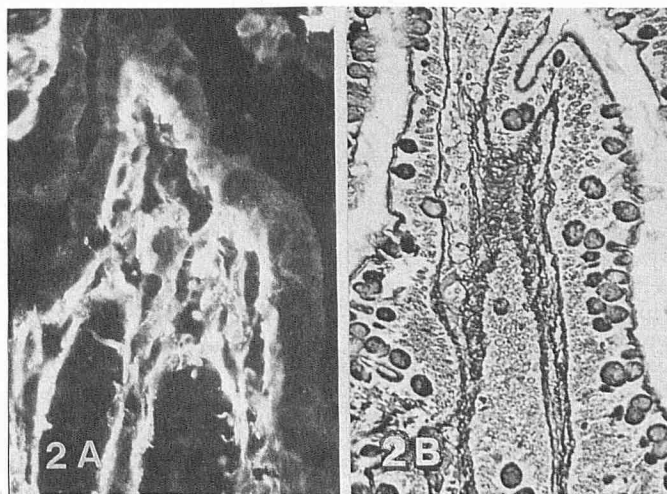

RESULTS

Indirect IF Studies Incubation of cryostat sections of monkey and rabbit jejunal tissue with DH sera resulted in detection of JAB in identical locations on the two substrates [5] (Fig 1). JAB binding was detected as a band-like or "pearl-like" fluorescence underlying the epithelial and cryptal basement membranes (BM), and as a halo-like, interdigitating fluorescence in the cryptal lamina propria (Fig 2A). In addition, fibrillary staining was also noted within and around the blood vessel walls of the submucosa, as well as along the sarcolemma of the smooth muscle layer (Fig 1, 2A). The binding of the IgA JAB from the two DH sera was identical on both substrates, and the JAB titers ranged between 1:320–1:640. With control sera, no JAB were detected. The sites of JAB binding on jejunum were similar to those of argyrophilic fibers identified by Gömöri staining (Fig 2B).

Pre-Embedding Indirect Immunoelectronmicroscopic Studies Results obtained on unfixed and prefixed jejunum with gold-labeled protein-A or second antibodies and with the PAP technique were similar. However, gold labeling yielded a more detailed morphology of the labeled elements. Gold particles and the peroxidase reaction product, marking the binding sites of the IgA, were found to be located near collagen fibers and fibrils of different diameters. The sites of deposition were associated with grains of amorphous material surrounding the collagen fibers at regular intervals (Fig 3). In addition, gold and DAB deposition along the very fine fibrillary structures between collagen fibers was also observed (Fig 3). When several sections taken from different sites of the jejunum were compared, deposition of gold particles and the peroxidase product, indicating JAB binding, showed the following distribution: (a) along collagen fibrils underlying the epithelial and cryptal BM (Fig 4A); (b) along collagen fibrils around the capillaries underlying the epithelial and cryptal BM, as well as around lymphatics of lamina propria (Fig 4C,D); (c) adjacent to collagen fibrils around smooth muscle cells and fibroblasts of the villous and cryptal lamina propria; (d) along endomysial collagen fibrils of the smooth muscle layer (Fig 4B); and (e) along collagen fibrils between the lamina elastica and the smooth muscle cells of blood vessels.

Control Experiments In experiments that employed JAB-negative human sera and the PAP technique, we only saw the product intracellularly within endothelial cells, monocytes, and fibroblasts, but not at the extracellular locations seen with DH sera. Similar control experiments with gold-conjugated protein-A or second antibodies were negative or showed faint, irregularly scattered binding of gold particles (Fig 5A,B).

The results of the present study, obtained by three different ultrastructural methods, were uniform and clearly demonstrate the extracellular binding sites of IgA JAB.

DISCUSSION

The present study demonstrates the ultrastructural binding sites of IgA JAB from DH sera. To diminish the possible errors from non-specific staining along collagen fibers, we simultaneously applied three different indirect IEM techniques, along with the appropriate controls.

JAB could be detected along collagen fibrils underlying the epithelial and cryptal BM, along pericapillary fibrils in the villous and cryptal lamina propria, and along collagen fibrils adjacent to smooth muscle cells and fibroblasts. Binding of IgA JAB along collagen fibrils was also detected in blood vessel walls and in the endomysium of the smooth muscle layer.

The binding sites of JAB by IF were found to be similar to the distribution of the jejunal "reticulin" fibers, which stain strongly with a silver stain (Fig 2). The reticular network of intestinal mucosa consists of fine nets of collagen fibers within the lamina propria supported by a spongy framework of interconnecting flattened fibroblasts. This network surrounds the epithelial and cryptal basal lamina, as well as the underlying capillaries [20].

The argyrophilia of reticulin, as well as the strong PAS reactivity, are thought to be due to the high carbohydrate content of the fibers or to the proteoglycan content of the interfibrillar matrix [21,22].

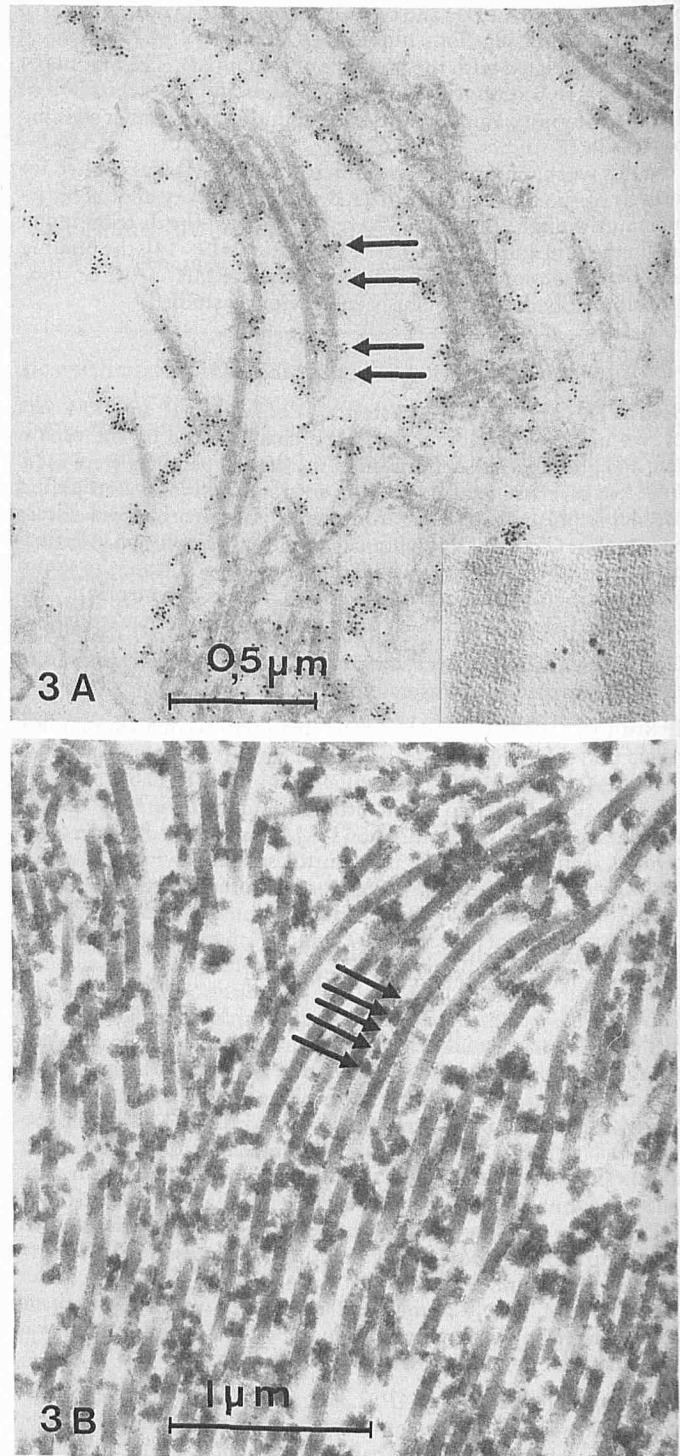

Figure 3. A, Indirect IEM deposition of gold particles, marking the sites of IgA binding along a collagenous structure of the villous lamina propria of the unfixed monkey jejunum (magnification $\times 43,700$); B, peroxidase product, detected by indirect IEM, marking the binding of IgA from a DH serum along collagen (reticulin?) fibers of the unfixed monkey jejunum (magnification $\times 26,410$).

Pras and Glynn [23] isolated an argyrophilic non-collagenous protein from the reticulin tissue of parenchymal and lymphatic organs. The argyrophilia of granulation tissue, which has reticulin different from that in parenchymal tissues, is probably due to proteoglycans [24].

Collagen type III and fibronectin form loose networks in paren-

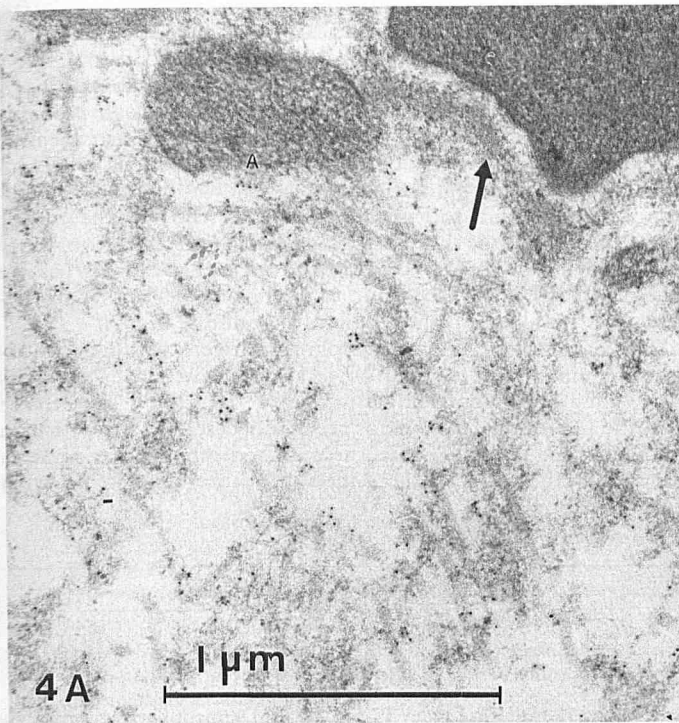

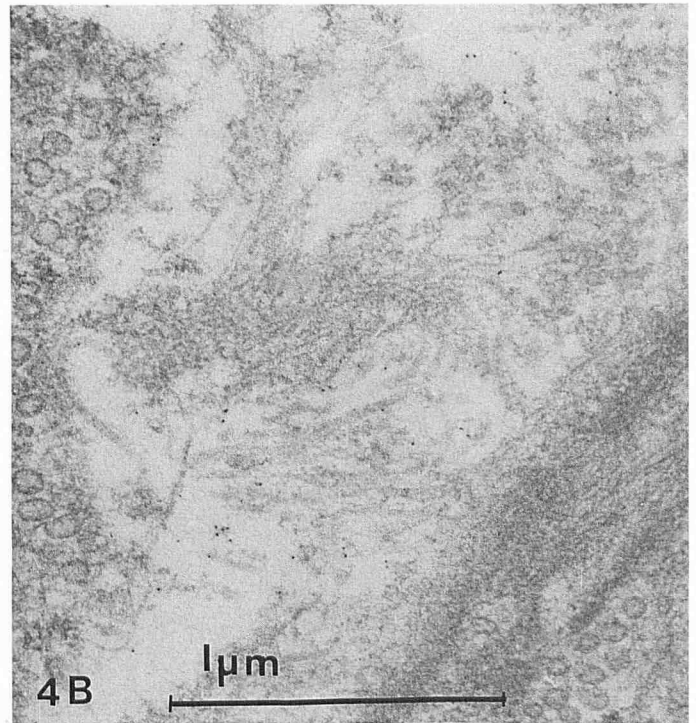

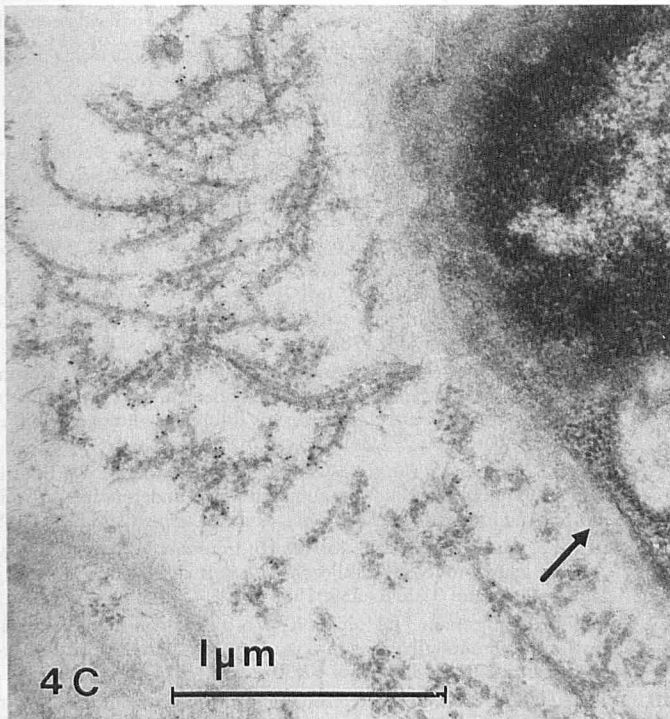

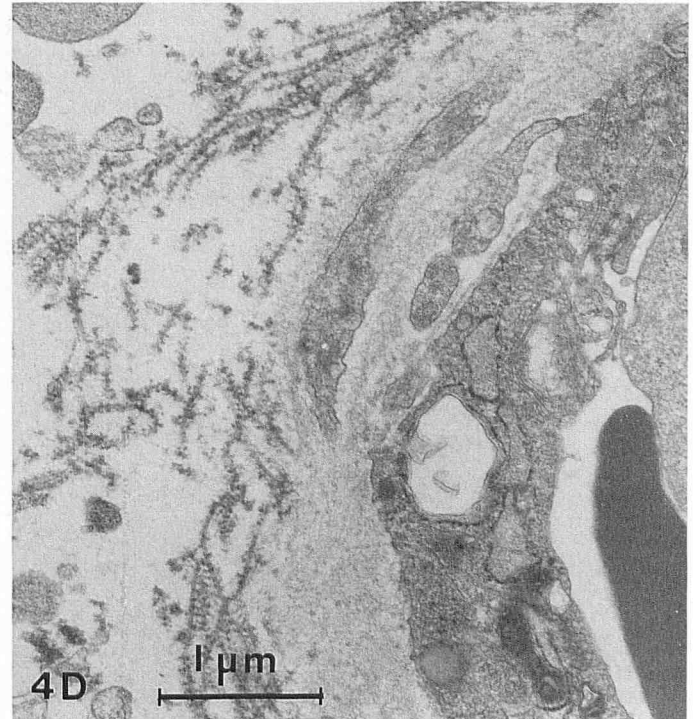

Figure 4. A, Gold-labeled antibody deposition, marking the binding of IgA from a DH serum, along collagen fibrils underlying the epithelial BM (arrow) of prefixed rabbit jejunum (magnification $\times 43,605$); B, gold particles, marking the binding of IgA from a DH serum, along endomysial collagen fibrils between smooth muscle cells of fixed rabbit jejunum (magnification $\times 43,700$); C, gold particle deposition, marking the binding of IgA from a DH serum, along pericapillary collagen fibrils of unfixed monkey jejunum (arrow to BM) (magnification $\times 35,720$); D, peroxidase product, marking binding of IgA from a DH serum, along pericapillary collagen fibrils of unfixed monkey jejunum (magnification $\times 21,185$).

chymal organs and blood vessels and are distributed similarly to reticulin fibers [25–27]. Because of the co-localization and the presence of copolymers of collagen I and III within the same fibers [28–31], it is impossible to distinguish them ultrastructurally.

“Reticulin” may, in fact, correspond to a group of different fibrillar and amorphous substances: collagen I fibers, collagen III fibers, fibronectin, or one or more non-collagenous proteins and proteogly-

cans [25,26,32]. Antibodies to reticulin may react with distinct conformations of these individual components or with distinct antigenic sites located on one or more of these components. The present study demonstrates that JAB recognize an antigen or antigens within an amorphous component associated with collagen (reticulin?) fibers of different diameters.

Antibodies against a 90-kD reticulin glycoprotein, isolated by

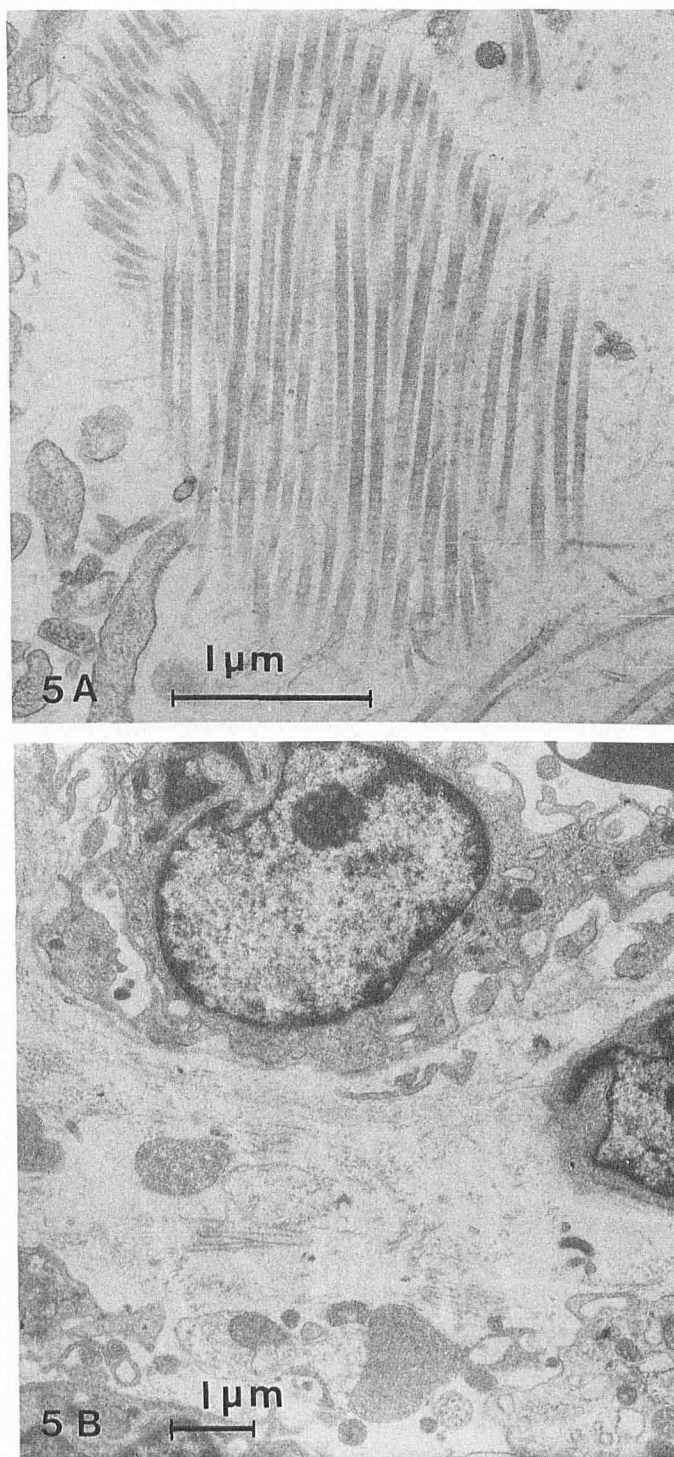

Figure 5. A, Absence of gold particles on unfixed monkey jejunum after indirect IEM with a control serum (magnification $\times 26,410$); B, no peroxidase product along pericapillary collagen fibers on unfixed monkey jejunum after indirect IEM with a control serum (magnification $\times 10,735$).

Maury and Teppo [33], can also be detected in DH and CD, but seem to be different from anti-reticulin antibodies [34].

In contrast to other serologic markers in DH and CD, JAB were shown to be directed against the target organ of the gluten sensitivity, the small bowel. The pattern of IgA deposition within the lamina propria of CD and DH patients with active GSE is very similar to the binding pattern of JAB on normal jejunum [8]. The binding sites of JAB may correspond to the sites of the first ultra-

structural changes in the villous connective tissue detected after gluten challenge in patients with GSE [35]. Simultaneous IF studies revealed the reappearance of IgA deposition at this site [36].

In DH patients, the presence of JAB correlated with small bowel disease but not with the activity of skin disease [5]. JAB are probably induced in association with the immunologically mediated jejunal damage caused by ingestion of wheat protein by patients with gluten sensitivity. Most of these patients have bowel disease only without skin disease (CD patients). Only patients who have the specific IgA deposition in the skin have the associated skin disease we recognize as DH. Binding of JAB or EMA to the papillary dermis has not been detected. These facts point to the involvement of factors besides IgA JAB in the pathogenesis of skin disease in DH.

Our data indicate that JAB recognize antigens within an amorphous component of the small bowel associated with collagen fibers and with a distribution similar to that of "reticulin". We believe that the JAB may be the same as previously described anti-reticulin antibodies and EMA. Whether these antibodies might play a role in amplifying the gluten-induced intestinal damage in patients with DH is unknown.

We are greatly indebted to Mrs. I. Pfab for skillful technical assistance.

REFERENCES

1. Katz SI, Hall RP, Lawley TJ, Strober W: Dermatitis herpetiformis: the skin and the gut. *Ann Intern Med* 93:857-874, 1980
2. Rizetto M, Doniach D: Types of "reticulin" antibodies detected in human sera by immunofluorescence. *J Clin Pathol* 26:841-851, 1973
3. Gömöri G: A new histochemical test for glycogen and mucin. *Am J Clin Pathol* 16:177-179, 1946
4. Chorzelski TP, Sulej J, Tchorzewska H, Jablonska S, Beutner EH, Kumar V: IgA class endomysium antibodies in dermatitis herpetiformis and coeliac disease. In: Beutner EH, Nisengard RJ, Albin B (eds.). *Defined Immunofluorescence and Related Immunocytochemical Methods*. New York, Ann NY Acad Sci 420, 1983, pp 325-334
5. Kárpáti S, Török E, Kosnai I: IgA class antibody against human jejunum in sera of children with dermatitis herpetiformis. *J Invest Dermatol* 87:703-706, 1986
6. Leonard JN, Chorzelski TP, Beutner EH, Sulej J, Griffiths CE, Kumar VJ, Fry L: IgA antiendomysial antibody detection in the serum of patients with dermatitis herpetiformis following gluten challenge. *Arch Dermatol Res* 277:349-351, 1985
7. Kárpáti S, Meurer M, Bürgin-Wolff A, Korponay I, Stolz W, Braun-Falco O: Jejunal and endomysium antibodies in dermatitis herpetiformis and in coeliac disease (abstr). *J Invest Dermatol* 93:301, 1989
8. Kárpáti S, Kosnai I, Török E, Kovács JB: Immunoglobulin A deposition in jejunal mucosa of children with dermatitis herpetiformis. *J Invest Dermatol* 91:336-339, 1988
9. Stingl G, Hönigsmann H, Holubar K, Wolff K: Ultrastructural localization of immunoglobulins in skin of patients with dermatitis herpetiformis. *J Invest Dermatol* 67:507-512, 1976
10. Yaoita H, Katz SI: Immunoelectron microscopic localization of IgA in the skin of patients with dermatitis herpetiformis. *J Invest Dermatol* 67:502-506, 1976
11. Yaoita H: Identification of IgA binding structures in skin of patients with dermatitis herpetiformis. *J Invest Dermatol* 71:213-216, 1978
12. Pehamberger H, Konrad K, Holubar K: Juvenile dermatitis herpetiformis: an immunoelectron microscopic study. *Br J Dermatol* 101:271-277, 1979
13. Masu S, Tanita Y, Igarashi M, Seiji M: Immunoelectron microscopic examination of IgA deposition in dermatitis herpetiformis. *Tokohu J Exp Med* 140:301-310, 1983
14. Rantala I, Hietanen J, Soidinmaki H, Reunala T: Immunoelectron microscopic findings in oral mucosa of patients with dermatitis herpetiformis and linear IgA disease. *Scand J Dent Res* 93:243-248, 1985

15. Sakai LY, Keene DR, Morris NP, Burgeson RE: Type VII collagen is a major structural component of anchoring fibrils. *J Cell Biol* 103:1577-1586, 1986
16. Karnovsky MJ: A formaldehyde-glutaraldehyde fixative of high osmolality for use in electron microscopy (abstr). *J Cell Biol* 27:137a, 1965
17. Wolff H, Maciejewski H, Scherer R, Braun-Falco O: Immunoelectronmicroscopic examination of early lesions in histamine induced immune complex vasculitis. *Br J Dermatol* 99:13-24, 1978
18. Horvath S, Palkovits M: Synaptic interconnectings among growth hormone-releasing hormone (GHRH)-containing neurons in the arcuate nucleus of the rat hypothalamus. *Neuroendocrinology* 48:471-476, 1988
19. Reynolds ES: The use of lead citrate at high Ph as an electron-opaque stain in electron microscopy. *J Cell Biol* 17:208-212, 1963
20. Takahashi-Iwagana H, Fujita T: Lamina propria of intestinal mucosa as a typical reticular tissue. A scanning electron-microscopic study of the rat jejunum. *Cell Tissue Res* 242:57-66, 1985
21. Velician C, Velician D: Studies on the reticulin network of human liver. *Virchows Arch (Cell Pathol)* 1:297-316, 1968
22. Snodgrass MJ: Ultrastructural distinction between reticular and collagenous fibres with an ammonical silver stain. *Anat Rec* 187:191-205, 1977
23. Pras M, Glynn LE: Isolation of a non-collagenous reticulin component and its primary characterization. *Br J Exp Pathol* 54:449-456, 1973
24. Pras M, Johnson GD, Holborow EJ, Glynn LE: Antigenic properties of a non-collagenous reticulin component of normal connective tissue. *Immunology* 27:469-478, 1974
25. Stenman S, Vaheri A: Distribution of a major connective tissue protein, fibronectin in normal human tissues. *J Exp Med* 147:1054-1064, 1978
26. Unsworth DJ, Scott DL, Almond TJ, Beard HK, Holborow EJ, Walton KW: Studies on reticulin I. Serological and immunohistological investigation of the occurrence of collagen type III, fibronectin and the non-collagenous glycoprotein of Pras and Glynn in reticulin. *Br J Exp Pathol* 63:154-166, 1982
27. Fleischmajer R, Gay S, Perlsh JS, Cesarinni JP: Immunoelectron microscopy of the type III collagen in normal and scleroderma skin. *J Invest Dermatol* 75:189-191, 1980
28. Henkel W, Glanville RW: Covalent crosslinking between molecules of type I and type III collagen. The involvement of the N-terminal, nonhelical regions of intermolecular crosslinks. *Eur J Biochem* 122:205-213, 1982
29. Keene DR, Sakai LY, Bachinger HP, Burgeson RE: Type III collagen can be present on banded collagen fibrils regardless of fibril diameter. *J Cell Biol* 105: 2393-2502, 1987
30. Fleischmajer R, Timpl R, Tuderman L, Rausger L, Wuestner M, Perlsh JS, Graves PN: Ultrastructural identification of extension polypeptides of type I and III collagens in human skin. *Proc Natl Acad Sci USA* 78:7360-7364, 1981
31. Miller EJ: The structure of fibril forming collagens. *Ann NY Acad Sci* 460:1-13, 1985
32. Wolman M, Kasten FH: Polarized light microscopy in the study of the molecular structure of collagen and reticulin. *Histochemistry* 85:41-49, 1986
33. Maury CP, Teppo AM: Demonstration of tissue 90 kD glycoprotein as antigen in circulating IgG immune complexes in dermatitis herpetiformis and coeliac disease. *Lancet* II, 892-984, 1984
34. Teppo AM, Maeki M, Haellstroem O, Maury CP: Antibodies to 90 kD glycoprotein in childhood and adolescent celiac disease: relationship to reticulin antibodies. *J Pediatr Gastroenterol Nutr* 6:908-914, 1987
35. Shiner M: Ultrastructural changes suggestive of immune reactions in the jejunal mucosa of coeliac children following gluten challenge. *Gut* 14:1-12, 1973
36. Shiner M, Ballard J: Mucosal, secretory IgA and secretory piece in adult coeliac disease. *Gut* 14:778-783, 1973