



# CIRUGÍA y CIRUJANOS

Órgano de difusión científica de la Academia Mexicana de Cirugía  
Fundada en 1933

[www.amc.org.mx](http://www.amc.org.mx) [www.elsevier.es/circir](http://www.elsevier.es/circir)



## CLINICAL CASE

### Metastatic collision tumour: A case report<sup>☆</sup>



Oscar Zenón Rosas-Guerra<sup>\*</sup>, Jorge Alfonso Pérez-Castro y Vázquez,  
Gumaro Hugolino Andrade-López, Fernando Vera-Rodríguez,  
Heriberto Garza-de la Llave

*Servicio de Cirugía General, Hospital Ángeles Metropolitano, Grupo Ángeles Servicios de Salud, México D.F., México*

Received 30 September 2013; accepted 6 May 2014

#### KEYWORDS

Collision tumour;  
Carcinoma;  
Tumour mixed  
mesodermic

#### Abstract

**Background:** Collision tumours are extremely rare. They are defined by the presence of two tumours of different histological origin in the same organ.

**Clinical case:** A 71-year-old female with history of a carcinoid tumour removed 20 years ago without any recurrence. The patient was admitted with intestinal occlusion symptoms secondary to a right flank abdominal tumour. An exploratory laparotomy was performed, removing the tumour and applying optimal debulking.

The histopathological study reported bilateral ovary adenocarcinoma, as well as metastatic collision tumour of two histological types: well differentiated adenocarcinoma and a mixed malignant mesodermic Mullerian tumour.

The patient was treated with adjuvant chemotherapy with poor results (death in 24 months).

**Conclusions:** The presence of collision tumours is extremely rare. There are no statistics or specific treatment reported. Diagnosis is made with histopathology. At the moment, no similar cases have been reported.

© 2015 Academia Mexicana de Cirugía A.C. Published by Masson Doyma México S.A. This is an open access article under the CC BY-NC-ND license (<http://creativecommons.org/licenses/by-nc-nd/4.0/>).

<sup>☆</sup> Please cite this article as: Rosas-Guerra OZ, Pérez-Castro y Vázquez JA, Andrade-López GH, Vera-Rodríguez F, Garza-de la Llave H. Tumor metastático de colisión. Informe de un caso. Cir Cir. 2015;83:238–42.

<sup>\*</sup> Corresponding author at: Calle 13 número 9, Col. Valentín Gómez Farías, Del. Venustiano Carranza, C.P. 15010, México D.F., México. Tel.: +52 01 771 7187206.

E-mail address: [quiromanofilia@gmail.com](mailto:quiromanofilia@gmail.com) (O.Z. Rosas-Guerra).

**PALABRAS CLAVE**

Tumor de colisión;  
Carcinoma;  
Tumor mixto  
mesodérmico

**Tumor metastásico de colisión. Informe de un caso****Resumen**

**Antecedentes:** Los tumores de colisión son raros, se definen como la presencia de 2 tumores de diferente estirpe histológica en el mismo órgano o sitio.

**Caso clínico:** Se presenta el caso de una paciente femenina de 71 años, con antecedente de tumor carcinoide resecado hace 20 años, sin recidiva. La paciente presenta cuadro de oclusión intestinal secundario a tumor en flanco derecho del abdomen. Se le realiza laparotomía exploradora con resección del tumor, y citorreducción óptima. En el estudio histopatológico se encuentra adenocarcinoma de ovario bilateral, así como tumor de colisión en metástasis, el cual presenta 2 estirpes histológicas: adenocarcinoma bien diferenciado y tumor mixto maligno mülleriano mesodérmico. La paciente es enviada para quimioterapia adyuvante, presentando mala evolución. Murió a los 24 meses.

**Conclusiones:** La presencia de tumores de colisión es extremadamente rara, en la literatura no hay estadísticas ni tratamiento específico. Su diagnóstico es histopatológico. No se ha reportado ningún caso similar en la literatura médica.

© 2015 Academia Mexicana de Cirugía A.C. Publicado por Masson Doyma México S.A. Este es un artículo Open Access bajo la licencia CC BY-NC-ND (<http://creativecommons.org/licenses/by-nc-nd/4.0/>).

**Background**

Collision tumours are highly rare neoplasias; there are few series and case reports on them in the English literature. The presence of several primary neoplasias in the same individual is a frequent occurrence; they can be synchronous (within a 6-month interval) or metachronous (within an interval longer than 6 months). However, the presence of two histological lineages in the same organ or place is called a collision tumour. Histologically, both populations collide without there being transition areas between them. They have been described as occurring in several places: the cardia, cervix, bladder, liver, lung, thyroids and biliary ducts. Most of them are carcinomas and sarcomas collisions or lymphomas collisions, and more infrequently, carcinomas collisions.<sup>1</sup> There are several theories, such as the simultaneous proliferation of two different cell lines, a common origin from a pluripotent precursor cell that would differentiate into two components, or the casual development of two non-related tumours. Genetic predisposition, old age, exposure to environmental carcinogens, previous treatments with radiotherapy or chemotherapy and immunosuppression, among others, are all factors that increase the risk of developing these tumours.

The *purpose* of this study is to show the first case of a collision tumour in a metastasis in Mexico, and possibly the first case report in the English language medical literature.

**Clinical case**

The case is a 71-year-old patient who has a history of intestinal surgery due to a carcinoid tumour in her small intestine more than 20 years ago; she denies having additional medical history of relevance.

She was admitted in February 2012, with symptoms of intermittent partial bowel obstruction, with significant

abdominal bloating, constipation, nausea and vomiting, and volume augmentation in right flank, non-mobile. An abdominal ultrasound was performed, which only showed an anechoic lesion in the left lobe of her liver. The abdominal computerised axial tomography showed the presence of free fluid, a hepatic cyst that had already been detected by the sonography, and a tumour that compressed the colon in her right flank; all these data are an indication of carcinomatosis (Fig. 1). Laboratory data were within normal ranges.

The patient did not show any improvement from the obstruction symptoms despite medical treatment, so an exploratory laparotomy was performed, through which 3 l serohaematic ascites, omental, mesentery and pelvic viscera implantations were found, with no evidence of primary; a 12 cm × 8 cm tumour was seen in the right parietocolic gutter with encephaloid aspect, papillary, with good cleavage plane, which could be removed. Cytoreductive surgery was performed, which included Piver 1 total hysterectomy and a bilateral salpingo-oophorectomy with optimum removal (R0).

Patient was taken to the surgical inpatient unit; she showed good progress. She was discharged in 72 h, with adequately tolerated oral route. She was sent to Medical Oncology for adjuvancy in March, 2012. Treatment with carboplatin and paclitaxel was initiated. The patient was asymptomatic at her one-year follow-up. However, disease recurrence occurred at month 18, with ascites, abdominal pain, weight loss and symptoms of partial bowel obstruction. Patient decided not to continue with any treatment and died 24 months after the diagnosis.

**Histopathology.** There is a neoplastic lesion that corresponds to a well-differentiated adenocarcinoma on the surface of both ovaries. It forms a solid nodule in the right ovary and in the left ovary, over its serosa, and there are many Psammoma bodies. There is metastasis in the omental and in the abdominal wall, in which there is a lesion formed by papillary structures of very variable size with two



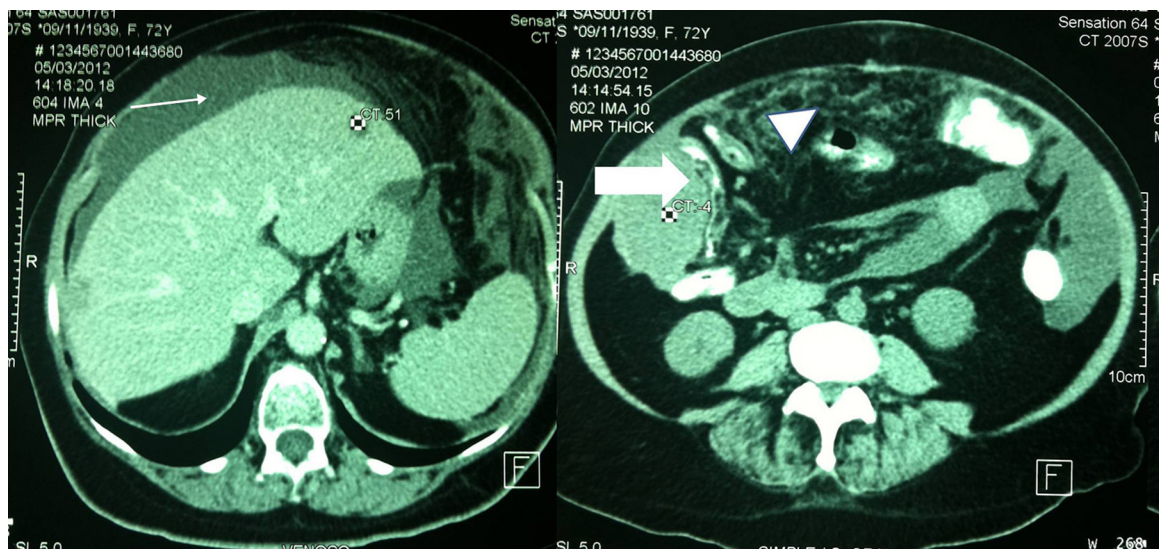

**Figure 1** Abdominal tomography that shows ascites (thin arrow), as well as a tumour in the right flank, that compresses the right colon (thick arrow), these data are an indication of carcinomatosis (arrow head).



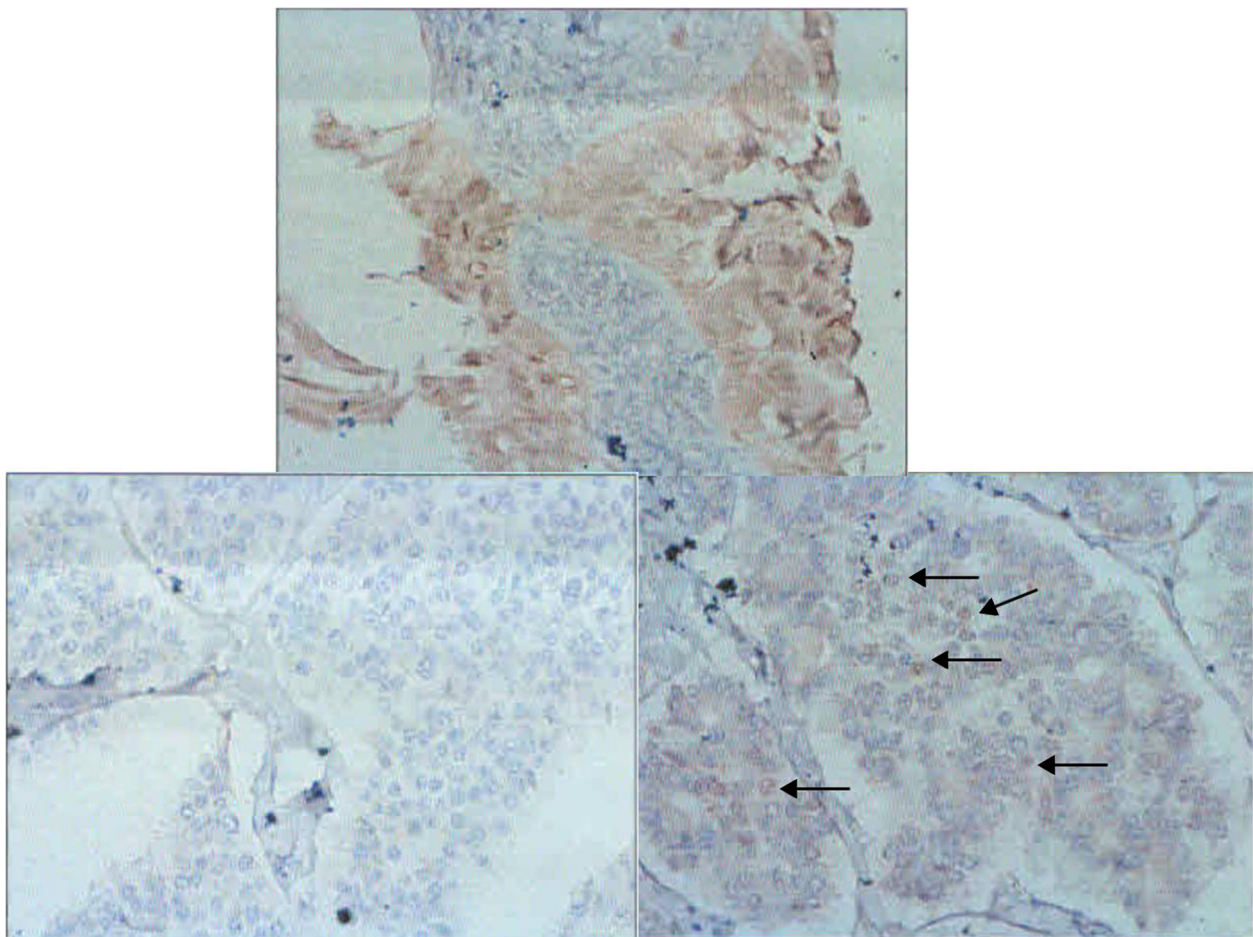

**Figure 2** Immunohistochemistry. The use of this technique is shown in the ovarian tumour (upper image), as well as in the adenocarcinoma area of the metastasis (lower left) with negative receptors, and the positive receptors to oestrogens in the sarcomatous area of the metastasis.



types of differentiation; one of them is epithelial and covers the surface of the papillary areas, the epithelium is stratified in many places and it has cells with hyperchromatic and somewhat pleomorphic nuclei with frequent mitotic figures and non-vacuolated eosinophilic cytoplasm. The second component corresponds to a sarcomatosis, with a compact arrangement of cells, scarce cytoplasm with ill-defined borders and occasionally with uninucleate or multinucleate giant cells. There are areas of desmoplastic fibrous stroma and of aponeurotic tissue from the abdominal wall.

The immunohistochemistry analysis shows p53 and WT1 markers that are positive in both components; p16 is only positive in the sarcomatous component. The endometrial origin rests on the CD10, CA-125 and oestrogen receptor positivity. The sarcomatous component is desmin and S-100 positive, and WT1, p16 and CD10 negative.<sup>2,3</sup> Oestrogen receptors in the well-differentiated adenocarcinoma part were negative, and in the malignant mixed mesodermal (müllerian) tumour, that were positive (Fig. 2). The ovaries presented a well-differentiated adenocarcinoma.

We came to a diagnosis of collision tumour in the abdominal wall metastasis, which was formed by a well-differentiated adenocarcinoma component and a malignant mixed mesodermal (müllerian) tumour component.

## Discussion

The physical examination, the findings in imaging and research studies do not confirm the existence of collision tumours, the latest being histopathological incidents.<sup>4</sup> There have been few reports about collision tumours in Mexico, with only some skin cases.<sup>5–7</sup>

The combination of a carcinoma and a mixed mesodermal tumour is infrequent.<sup>8</sup> Until now, there has been no report in medical literature of a case similar to the one presented. Most of the collision tumours are described under gynaecological disorders. Table 1 shows some collision tumours with their histological location and lineage.

The combination of tumours in one organ or place can be divided into two clinical-pathological groups: collision tumour or compound tumour. In the first one, the histologically different tissues juxtapose with healthy stroma between them. In the compound tumour, the different components intermingle to form one tumour mass.<sup>9</sup>

Some theories about collision tumours regard them as a proliferation of two different cell lines, or as having a common origin in a totipotential cell, which differentiates into two different cell lines.<sup>10</sup> A third theory involves the sarcomatous conversion of an epithelial tumour. Lastly, it

**Table 1** Reported collision tumours.

Author	Age	Gender	Location	Type of collision
Peng and Schwarz <sup>4</sup>	52	M	Duodenum	Adenocarcinoma + neuroendocrine carcinoma
Jimenez Hernandez et al. <sup>5</sup>	33	F	Skin	Solid basal cell carcinoma + melanocytic nevus
Martinez Muñoz et al. <sup>6</sup>	65	F	Skin	Keratoacanthoma + seborrheic keratitis
Quiñones Venegas et al. <sup>7</sup>	83	F	Skin	Pigmented basal cell carcinoma + seborrheic keratosis
Quiñones Venegas et al. <sup>7</sup>	55	M	Skin	Pigmented basal cell carcinoma + seborrheic keratosis
Quiñones Venegas et al. <sup>7</sup>	37	F	Skin	Benign melanocytic lesion + seborrheic keratosis
Allen et al. <sup>8</sup>	63	F	Ovarian	Epithelial serous adenofibroma + sarcoma with rhabdomyoblastic differentiation
Jang et al. <sup>9</sup>	70	F	Uterus	Papillary serous carcinoma + endometrioid carcinoma + mixed müllerian tumour
Brahmania et al. <sup>10</sup>	64	F	Colon	Granulosa tumour + adenocarcinoma
Ferrando Marco et al. <sup>11</sup>	64	M	Duodenum-head of pancreas	Duodenal carcinoid + adenocarcinoma
Williams et al. <sup>12</sup>	58	M	Ampulla of Vater	Carcinoid tumour + adenocarcinoma
Varikatt et al. <sup>13</sup>	37	F	Ampulla of Vater	Somatostatinoma + neurofibroma
Hirono et al. <sup>14</sup>	75	M	Ampulla of Vater-common bile duct	Adenocarcinoma + cholangiocarcinoma
Patwardhan and Gadgil <sup>15</sup>	55	F	Uterus	Adenocarcinoma + leiomyosarcoma
Lifschitz-Mercer et al. <sup>16</sup>	69	F	Uterus	Well-differentiated adenocarcinoma + high-grade stromal sarcoma
Sreenan and Hart <sup>17</sup>	67	F	Uterus	Endometrial adenocarcinoma + homologous sarcoma
Sreenan and Hart <sup>17</sup>	72	F	Uterus	Serous carcinoma + heterologous sarcoma
Gaertner et al. <sup>18</sup>	49	F	Uterus	Endometrioid adenocarcinoma + rhabdomyosarcoma
Lam et al. <sup>19</sup>	85	F	Uterus	Endometrioid adenocarcinoma + high-grade endometrial sarcoma
Lam et al. <sup>19</sup>	47	F	Uterus	Endometrioid adenocarcinoma + high-grade endometrial sarcoma
Takahashi and Inoue <sup>20</sup>	68	F	Uterus	Hepatoid carcinoma + carcinosarcoma
Shaco et al. <sup>21</sup>	79	F	Uterus	Papillary serous carcinoma + small-cell carcinoma
This study	71	F	Peritoneal metastasis	Adenocarcinoma + mixed müllerian tumour

F: female; M: male.

is important to differentiate it from a tumour that metastasises in another one. Mixed müllerian tumours are aggressive neoplasias; extragonadal presence is infrequent. In a case presentation, Kurshumliu et al.<sup>3</sup> refer to only 30 published cases in medical literature, the majority of which involved postmenopausal women. A theory proposed by the same authors is that the origin is in an endometriotic area.

The origin of this tumour can probably be explained as an ovarian primary tumour metastasis (adenocarcinoma component) and the sarcomatous degeneration of some endometriotic area in the wall; both tumours collided in the same neoplasia.

In general, mixed tumours have a bad prognosis and a postoperative survival of 14 months, although in our case the survival was of 24 months (12 months free of tumour).

Treatment for these tumours is performed by implementing a combination of therapies, treating each tumour as if it were the only one. This case was treated with surgery to solve the obstruction symptoms, and then it was decided to initiate chemotherapy with carboplatin and paclitaxel (since it is a useful method in epithelial ovarian tumours, as well as in uterine sarcomas).

## Conclusion

Collision tumours are infrequent neoplasias; there are few reports about them in medical literature. Their prognosis is unknown, since there are no previous similar cases. It is possible that long-term survival is similar to that for mixed peritoneal müllerian tumours.

The treatment adapted to this case was surgery with optimal cytoreduction, as well as adjuvancy.

## Conflict of interests

The authors declare that there are no conflicts of interest.

## References

1. Murthaiah P, Truskinovsky AM, Shah S, Dudek AZ. Collision tumor versus multiphenotypic differentiation: a case of carcinoma with features of colonic and lung primary tumors. *Anticancer Res.* 2009;29:1495–7.
2. D'Angelo E, Prat J. Uterine sarcomas: a review. *Gynecol Oncol.* 2010;116:131–9.
3. Kurshumliu F, Rung-Hansen H, Skovlund VR, Gashi-Luci L, Horn T. Primary malignant mixed müllerian tumor of the peritoneum a case report with review of the literature. *World J Surg Oncol.* 2011;9:17–20.
4. Peng L, Schwarz RE. Collision tumor in form of primary adenocarcinoma and neuroendocrine carcinoma of the duodenum. *Rare Tumors.* 2012;4:64–6.
5. Jiménez Hernández F, Ramos Garibay A, Sánchez Sánchez DL. Tumor de colisión, presentación de un caso. *Rev Cent Dermatol Pascua.* 2002;11:105–7.
6. Martínez Muñoz JÁ, Ramos Garibay A, Rodríguez Acar M. Tumor de colisión: queratoacantoma y queratosis seborreica. *Dermatol Rev Mex.* 2008;52:134–7.
7. Quiñones Venegas R, González R, Carlos Ortega B, Solís Ledesma G. Utilidad de la dermatoscopia en el reconocimiento del tumor de colisión. *Dermatol Rev Mex.* 2012;56:217–20.
8. Allen C, Stephens M, Williams J. Combined high grade sarcoma and serous ovarian neoplasm. *J Clin Pathol.* 1992;45:263–4.
9. Jang KS, Lee WM, Kim YJ, Cho SH. Collision of three histologically distinct endometrial cancers of the uterus. *J Korean Med Sci.* 2012;27:89–92.
10. Brahmania M, Kanthan CS, Kanthan R. Collision tumor of the colon – colonic adenocarcinoma and ovarian granulosa cell tumor. *World J Surg Oncol.* 2007;5:118.
11. Ferrando Marco J, Pallas Regueira A, Moro Valdezate D, Fernández Martínez C. Tumor de colisión perianampular. *Rev Esp Enferm Dig.* 2007;99:235–8.
12. Williams IM, Williams NW, Stock D, Foster ME. Collision tumor of the ampulla of Vater: carcinoid and adenocarcinoma. *HPB Surg.* 1997;10:241–4.
13. Varikatt W, Yong JLC, Killingsworth MC. Somatostatinoma: collision with neurofibroma and ultrastructural features. *Histol Histopathol.* 2006;21:1171–80.
14. Hirono S, Tani M, Terasawa H, Kawai M, Ina S, Uchiyama K, et al. A collision tumor composed of cancers of the bile duct and ampulla of Vater – immunohistochemical analysis of a rare entity of double cancer. *Hepatogastroenterology.* 2008;55:861–4.
15. Patwardhan JR, Gadgil RK. Collision tumour of the uterus. *Indian J Cancer.* 1969;6:194–7.
16. Lifschitz-Mercer B, Czernobilsky B, Dgani R, Dallenbach-Hellweg G, Moll R, Franke WW. Immunocytochemical study of an endometrial diffuse clear cell stromal sarcoma and other endometrial stromal sarcomas. *Cancer.* 1987;59:1494–9.
17. Sreenan JJ, Hart WR. Carcinosarcomas of the female genital tract. A pathologic study of 29 metastatic tumors: further evidence for the dominant role of the epithelial component and the conversion theory of histogenesis. *Am J Surg Pathol.* 1995;19:666–74.
18. Gaertner EM, Farley JH, Taylor RR, Silver SA. Collision of uterine rhabdoid tumor and endometrioid adenocarcinoma: a case report and review of the literature. *Int J Gynecol Pathol.* 1999;18:396–401.
19. Lam KY, Khoo US, Cheung A. Collision of endometrioid carcinoma and stromal sarcoma of the uterus: a report of two cases. *Int J Gynecol Pathol.* 1999;18:77–81.
20. Takahashi Y, Inoue T. Hepatoid carcinoma of the uterus that collided with carcinosarcoma. *Pathol Int.* 2003;53:323–6.
21. Shaco LR, Manor E, Piura B, Ariel I. An unusual composite endometrial tumor combining papillary serous carcinoma and small cell carcinoma. *Am J Surg Pathol.* 2004;28:1103–6.