

ORIGINAL ARTICLE

Nuclear expression of thioredoxin-1 in the invasion front is associated with outcome in patients with gallbladder carcinoma

Motoaki Nagano¹, Kinta Hatakeyama², Masahiro Kai¹, Hajime Nakamura³, Junji Yodoi³, Yujiro Asada² & Kazuo Chijiwa¹¹Department of Surgical Oncology and Regulation of Organ Function, ²Department of First Pathology, Miyazaki University School of Medicine, Miyazaki, and³Department of Biological Responses, Institute for Virus Research, Kyoto University, Kyoto, Japan

Abstract

Background: Multifunctional redox protein human thioredoxin (TRX-1) is reduced by thioredoxin reductase (TRX-R). The aim of the present study was to examine the distribution of TRX-1 and TRX-R expressions in gallbladder carcinoma (GBC) to clarify their usefulness as prognostic factors after surgical resection.

Methods: Immunohistochemical staining for TRX-1 and TRX-R was performed in GBC tissue from 38 patients who underwent surgical resection, and TRX-1/TRX-R localization in relation to outcome was examined.

Results: TRX-1 protein levels were significantly higher in GBC samples than in cholecystolithiasis samples ($P = 0.0174$). TRX-1 expression was observed in 100% (38/38) of tumour samples and in the nucleus in 76% (29/38), with nuclear expression in the invasion front observed in 45% (13/29). TRX-R expression was only detected in the cytoplasm of cancer cells and in the invasion front in 28 samples. In all of the samples, the depth of tumour invasion, lymph node metastasis, surgical margin, curability and nuclear expression of TRX-1 in the invasion front were significant prognostic factors by univariate analysis. In 27 selected patients who underwent curative resection, both TRX-1 nuclear expression and TRX-R cytoplasmic expression in the invasion front was a significantly prognostic factor.

Conclusion: TRX-1 nuclear expression in the GBC invasion front is a significant prognostic marker. Patients with both TRX-1 nuclear expression and TRX-R cytoplasmic expression in the tumour invasion front should be observed carefully even if after curative resection.

Received 30 January 2012; accepted 12 April 2012

Correspondence

Kazuo Chijiwa, Department of Surgical Oncology and Regulation of Organ Function, Miyazaki University School of Medicine, 5200 Kihara, Kiyotake, Miyazaki 889-1692, Japan. Tel: +81 985 85 2905. Fax: +81 985 85 2808. E-mail: kazuochi@med.miyazaki-u.ac.jp

Introduction

Gallbladder carcinoma (GBC) is the most frequently occurring of the biliary cancers.^{1,2} Resection in numerous cases is impossible because there are few symptoms, and early diagnosis remains difficult in spite of recent progress in several diagnostic modalities.^{2,3} It is generally accepted that the outcome of surgery for GBC is strongly determined by the depth of tumour invasion (T), lymph node metastasis (N) and stage.³⁻⁷ In addition to these factors, it is important to clarify the independent molecular biological markers influencing the prognosis of GBC invading the subserosal layer or deeper because prognosis of early GBC restricted to the mucosa or proper muscle layer is comparatively good.

The cellular redox state is a important mediator of various metabolic, signalling and transcriptional processes in cells, and a fine balance between reducing and oxidizing conditions is essential for the normal function and survival of cells.^{8,9} Accumulating evidence indicates that the cellular redox status is involved substantially in growth promotion and drug resistance of cancer cells.^{10,11} Moreover, redox mechanisms play a key role in regulating the resistance of cancer cells to apoptosis and angiogenesis.¹²⁻¹⁵ Thioredoxin (TRX) is a multifunctional redox protein found in both prokaryotic and eukaryotic cells. Human thioredoxin (TRX-1) is a low-molecular-weight (12 kDa) protein with 27% amino acid identity to *Escherichia coli* TRX. TRX was originally studied because of its ability to act as a reducing co-factor for ribonucleotide reductase, the first unique step in DNA synthesis

Table 1 Clinicopathological characteristics in patients with GBC

Variable	
Patient background	
Gender M : F	17 : 21
Median age (range)	68.5 (40–89)
Tumour factors	
Histological type	
Pap/tub1/tub2/tub3/other	9/5/12/9/3
Tumour invasion	
pT2/ pT3/ pT4	17/3/18
Lymph node metastasis	
Negative/positive	17/21
Stage	
II/III/IVa/IVb	11/7/8/12
Operative factor	
Surgical margin	
Negative / positive	31/7
Final curability	
fCurA / B / C	14/13/11

GBC, gallbladder cancer.

Table 2 Classification systems for staging, curability by the JSBS

Final stage					
	H(–), P(–), M(–)				H(+), P(+), M(+)
	pN ₀	pN ₁	pN ₂	pN ₃	
pT ₁	I	II	III	IVa	IVb
pT ₂	II	III	III	IVa	
pT ₃	III	III	IVa	IVb	
pT ₄	IVa	IVa	IVb	IVb	
Final curability					
pN-D			Surgical margin		
Final curability A, B	pN ≤ D	And	Negative		
Final curability C	pN > D	And/or	Positive		

JSBS, Japanese Society of Biliary Surgery; H, liver metastasis; P, metastasis to the peritoneum; M, distant metastasis other than peritoneal and/or liver metastases; pN, histological lymph node metastasis; D, lymph node dissection; surgical margin, microscopic surgical margin.

in *E. coli*.¹⁶ The oxidized TRX is reduced by an NADPH-dependent thioredoxin reductase (TRX-R), and the reduced TRX is a very effective protein disulphide reductase. TRX-Rs are the only enzymes known that can reduce the active site of TRX. TRX-1 was subsequently shown to exert redox control over a number of transcription factors including NF-κB, AP-1 and p53, and indirectly through the nuclear redox protein Redox factor-1.¹⁷ TRX modulates the binding of these transcription factors to DNA and thus regulates gene transcription.

TRX expression is induced by various kinds of oxidative stresses including viral infection, mitogens, X-ray and UV irradiation,

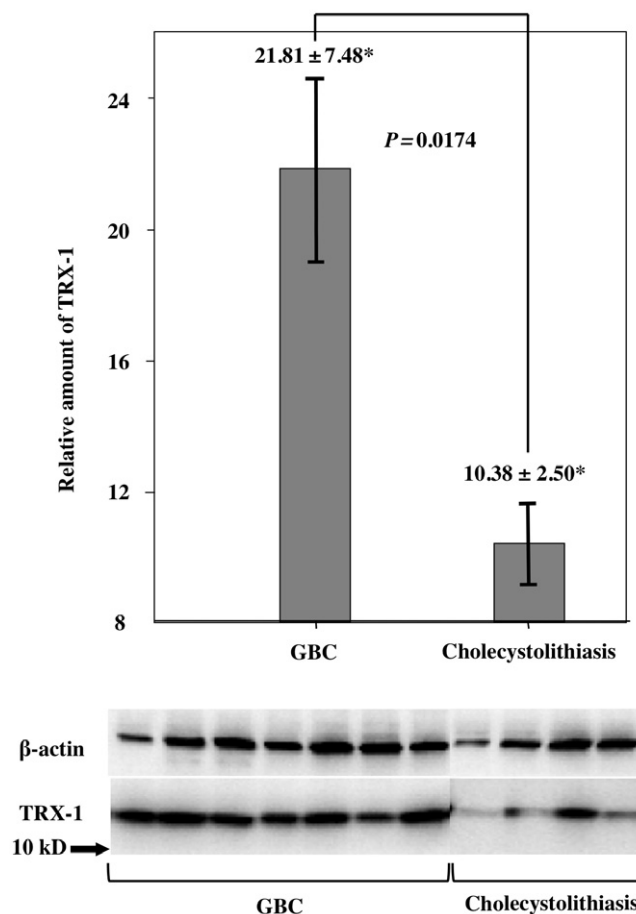

Figure 1 Western blot analysis for TRX-1 protein in tissue samples of advanced gallbladder carcinoma (GBC) and cholecystolithiasis. Note the clear bands made by the same antibody used for immunohistochemical analysis. Quantitative analysis indicated that TRX-1 protein level increased significantly by about 2.1-fold in the tissue of GBC compared with that of cholecystolithiasis ($P < 0.05$). *Means \pm standard deviation of the mean

hydrogen peroxide and post-ischaemic reperfusion.⁸ Regulation of the intracellular redox environment is critical for activation and proliferation of tumour cells.¹⁸ Both the overexpression of TRX-1 in various human malignant tumours and the association of TRX-1 with growth stimulation, anti-apoptosis and angiogenesis have been reported previously.^{19,20} Retrospective analyses in colorectal carcinoma and non-small cell lung carcinoma have shown that TRX-1 overexpression may be an independent prognostic factor of poor survival.^{21–23}

In the present study, to clarify the role of TRX-1 expression in GBC, we examined both the relation between TRX-1 and TRX-R expression by immunohistochemical analysis and the prognosis of patients with GBC.

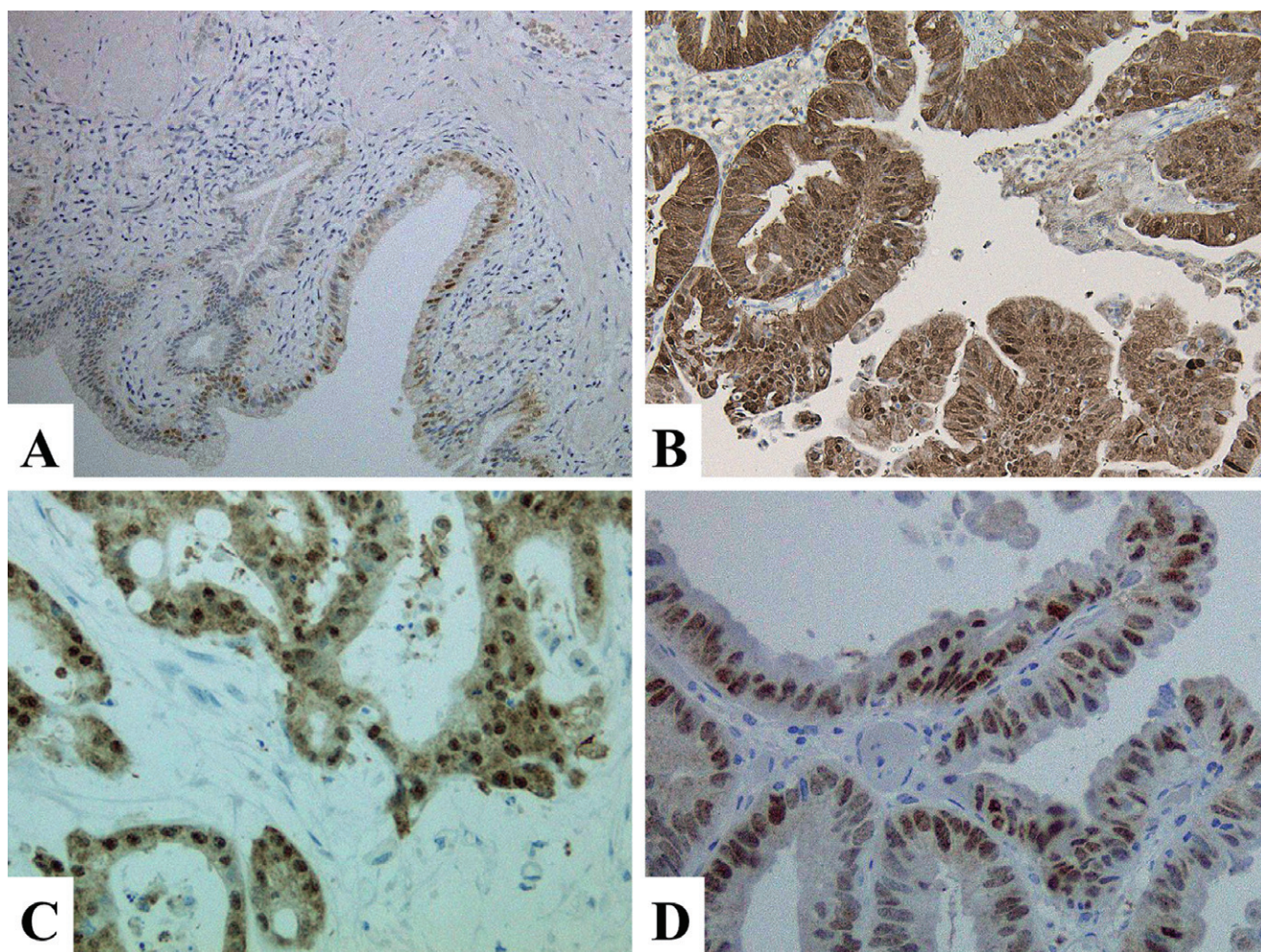

Figure 2 Immunohistochemical staining for TRX-1 in advanced gallbladder carcinoma (GBC) and cholecystolithiasis. (a) TRX-1 expression is revealed by immunohistochemical staining in the cytoplasm of mucosal epithelial cells of cholecystolithiasis. (b) All samples of advanced GBC showed cytoplasmic expression of TRX-1 in the tumour centre. (c) TRX-1 nuclear expression is confirmed in the invasion front of advanced GBC. (d) TRX-1 nuclear expression is confirmed in the tumour centre of advanced GBC

Patients and methods

Patients

Thirty-eight patients with GBC except for pT1 cancer restricted to the mucosa or muscle layer who had undergone surgical resection from 1990 to 2006 at Miyazaki University Hospital were enrolled in this study. The patients included 17 men and 21 women with a median age of 68.5 years (range 40 to 89) (Table 1). The end point was the evaluation of disease-specific survival after the date of surgery. The median follow-up time was 34.6 months (range 3.9–109). Pathological findings of T, N, M, stage and final curability were classified based on the Japanese Society of Biliary Surgery classification system²⁴ (Table 2).

The depth of primary tumour invasion (pT) was classified into the following four groups as: pT1, tumours restricted to the mucosa or muscle layer; pT2, tumours invading the perimuscular connective tissue; pT3, tumours perforating the serosa and/or

slightly invading the liver and the hepatoduodenal ligament; and pT4, tumours extending more than 5 mm into the liver parenchyma and/or invading the left margin of the hepatoduodenal ligament, and/or invading the portal veins or hepatic arteries. Lymph node metastasis (pN) was classified as: pN0, no regional lymph node metastasis; pN1, metastasis in the cystic duct and/or pericholedochal node; pN2, metastasis in the hepatoduodenal ligament except pN1, posterosuperior pancreas head, along the common hepatic artery; and pN3, metastasis in the peripancreatic, celiac, superior mesenteric and paraaortic lymph nodes. Final curability (fCur) was classified according to the final histopathological diagnosis. A curative resection was defined as a complete removal of the cancer cells with negative histological margins without the presence of any residual tumour.

All tissue samples were fixed with 10% formalin for immunohistochemical investigation and Western blot analysis. Fifteen

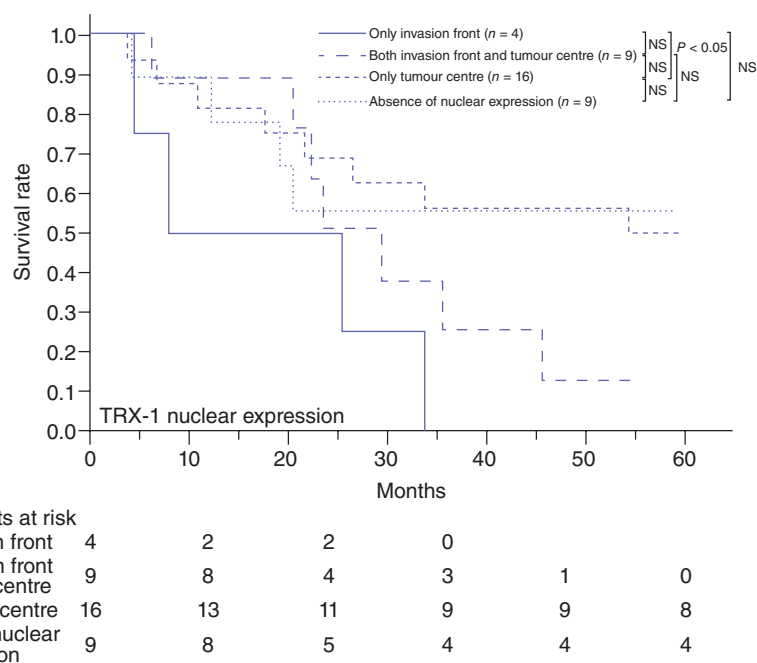

Figure 3 Survival curves of the four groups of patients with advanced gallbladder carcinoma (GBC) after surgical resection according to the presence or absence of TRX-1 nuclear expression and location are shown. There is a significant difference in survival between the patients with TRX-1 nuclear expression only in the invasion front and the patients with TRX-1 nuclear expression only in the tumour centre ($P < 0.05$)

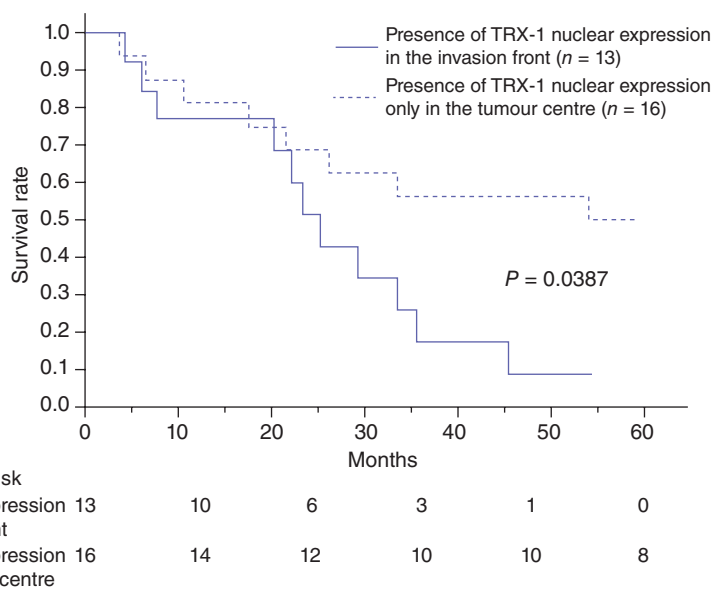

Figure 4 Survival curves of the patients with advanced gallbladder carcinoma (GBC) after surgical resection according to the location of TRX-1 nuclear expression of GBC are shown. The post-operative survival rate of the patients with TRX-1 nuclear expression in the invasion front of GBC ($n = 13$) was significantly worse than that of the patients with TRX-1 nuclear expression only in the tumour centre ($n = 16$) ($P = 0.0387$)

samples from patients with cholecystolithiasis who had undergone a cholecystectomy were used as normal controls.

The present study was conducted according to the ethical principles stated in the latest version of the Helsinki Declaration and the applicable guidelines for good clinical practice. The experimental design in this study was approved by the ethics committee of Miyazaki University Hospital, article no. 763.

Western blot analysis of TRX-1

Western blot analysis was performed as previously described.²⁵ Tissues taken from GBC and cholecystolithiasis specimens were homogenized in protein lysis buffer. After centrifugation of the crude homogenate, protein concentration was measured. Samples containing 10 µg of protein were applied/lane to gel, and the gel was electrophoresed. Proteins were transferred electrophoretically onto membranes. The blotted membranes were incubated with monoclonal antibodies against human TRX-1 (Redox Bio Science, Kyoto, Japan) (1 : 2500) for 16 h at 4°C. The membranes were incubated with anti-mouse secondary antibody conjugated to mouse peroxidase for 1 h at room temperature. ECL Plus was used to detect the proteins, and the luminol excitation was imaged. β-Actin expression was detected with the same membranes after stripping them of bound antibodies. Detection and imaging were performed as described for TRX-1.^{26,27}

Immunohistochemical analysis for TRX-1 and TRX-R

Formalin-fixed paraffin-embedded tumour sections were mounted on glass slides, dewaxed with xylene and then transferred to alcohol. To enhance immunoreactivity of TRX-1, we retrieved antigens by autoclaving at 121 °C for 12 min in citrate buffer (pH = 6.0). The primary antibodies used were TRX-1 monoclonal antibody (Redox Bio Science, Kyoto, Japan; dilution 1 : 500).^{21,22} The appearance of TRX-1 was confirmed with the dyed specimen, and the expression pattern was determined. TRX-R expression was analysed similarly with TRX-R 2 polyclonal antibody.²⁶

Statistical analysis

The difference in clinicopathological factors between patients with and without TRX-1 nuclear expression was examined using Fisher's exact test. Survival rates were calculated by the Kaplan-Meier method, and statistical differences were examined by the log-rank test. Probability values of <0.05 were considered statistically significant. Analyses were performed with JMP for Macintosh (SAS Institute, Cary, NC, USA).

Results

Western blot analysis for TRX-1

The specificity of TRX-1 antibody in GBC was determined by Western blot analysis. A clear single TRX-1 protein band was shown at the molecular weight of approximately 12 kDa, and

Table 3 Clinicopathological factors of patients with and without TRX-1 nuclear expression in the invasion front

Variable	No. of patients	TRX-1 nuclear expression in the invasion front		P-value
		Absence	Presence	
Gender				0.897
M	13	7	6	
F	16	9	7	
Age (years)				0.5335
<65	13	8	5	
≥65	16	8	8	
Histological type (pap+tub1 vs. tub2,3)				0.3754
pap	8	5	3	
tub1	4	3	1	
tub2	10	4	6	
tub3	6	4	2	
Tumour invasion (pT2 vs. pT3, 4)				0.5335
pT2	13	8	5	
pT3	3	1	2	
pT4	13	7	6	
Lymph node metastasis				0.6381
Negative	12	6	6	
Positive	17	10	7	
Stage (Stage II vs. III, IV)				0.2373
II	8	3	5	
III	6	5	1	
Iva	5	5	0	
IVb	10	3	7	
Final curability				0.4364
fCurA, B	20	12	8	
fCurC	9	4	5	

TRX, thioredoxin.

TRX-1 protein levels of GBC samples were significantly higher than those of samples of cholecystolithiasis ($P = 0.0174$) (Fig. 1).

Immunohistochemical analysis for TRX-1

TRX-1 was detected in 8 of 15 samples of cholecystolithiasis (53% positivity rate), with staining located mainly in the cytoplasm of mucosal epithelial cells (Fig. 2a). In contrast, TRX-1 expression was confirmed in all samples of GBC (100% positivity rate). TRX-1 expression in the cytoplasm of the cancer cells was

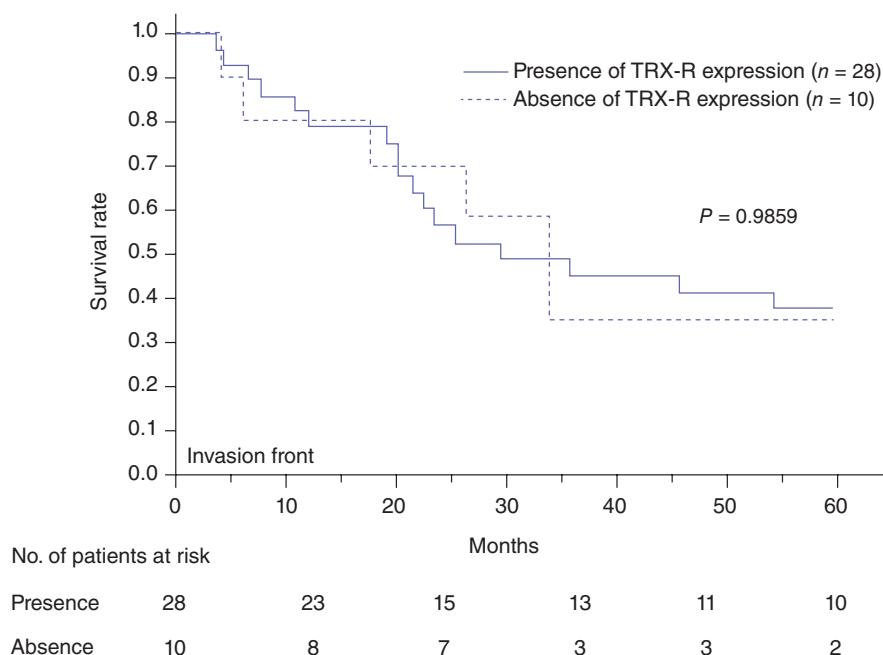

Figure 5 Survival curves of the patients with advanced gallbladder carcinoma (GBC) after surgical resection according to the presence or absence of TRX-R expression in the invasion front of GBC are shown. There was no significant difference in post-operative survival rates between the patients with and without the presence of TRX-R expression

observed in all samples (Fig. 2b). TRX-1 nuclear expression was confirmed in 29 of the 38 samples of GBC (76%), not in the entire tumour but in a part of the tumour. The invasion front was defined as the deepest cancerous lesion infiltrated. TRX-1 nuclear expression only in the invasion front of the tumour was confirmed in four samples (Fig. 2c), in both the invasion front and the tumour centre in 9 samples, and only in the tumour centre in 16 samples (Fig. 2d). Thus, TRX-1 nuclear expression in the invasion front was observed in 13 of the 29 samples.

Relation between the localization of TRX-1 nuclear expression and outcome

There were no statistically significant differences in clinicopathological characteristics between the patients with TRX-1 nuclear expression only in the invasion front ($n=4$) and those with TRX-1 nuclear expression in both the invasion front and tumour centre ($n=9$). Prognosis of these 13 patients with TRX-1 nuclear expression in the invasion front was poor, and none of these patients survived for more than 5 years (Fig. 3). Patient outcome was significantly poorer ($P=0.0387$) in patients with TRX-1 nuclear expression observed in the invasion front ($n=13$) than in patients with TRX-1 nuclear expression observed only in the tumour centre ($n=16$) (Fig. 4). Differences in clinicopathological factors and curability (presence or absence of the residual tumour) are shown in Table 3. There were no statistically significant differences between the two groups.

TRX-R expression

TRX-R expression in GBC was confirmed in 36 of the 38 samples. TRX-R was expressed in the cytoplasm of the cancer cells, whereas its nuclear expression was not observed. TRX-R cytoplasmic expression was confirmed only in the invasion front in four samples, in both the invasion front and the tumour centre in 24 samples and only in the tumour centre in 8 samples. Thus, TRX-R cytoplasmic expression in the invasion front was confirmed in 28 of the 38 samples. No significant difference in post-operative survival rate was observed between patients with and without TRX-R expression in the invasion front ($P=0.986$) (Fig. 5).

Prognostic factors of GBC

Clinicopathological characteristics of GBC that can predict a poor prognosis were identified (Table 4). Univariate analysis showed that depth of tumour invasion, lymph node metastasis, surgical margin and curability were all significant prognostic factors. Similarly, the presence of TRX-1 nuclear expression in the invasion front was also a significant prognostic factor by univariate analysis.

As curability as an operative factor was a significant prognostic factor, prognostic factors in selected 27 patients who underwent curative resection (fCurA, B) were examined. Post-operative survival was significantly worse in the patients with the presence of both TRX-1 nuclear expression and TRX-R cytoplasmic expression in the invasion front than in those without this expression

Table 4 Clinicopathological factors influencing post-operative survival in patients with GBC

Variable	No. of patients	3-year survival rate (%)	5-year survival rate (%)	P-value
Patient background				
Gender				
M	17	35	29	0.4888
F	21	48	43	
Age (years)				
<65	14	29	29	0.5182
≥65	24	53	43	
Tumour factors				
Histological type				
pap, tub1	14	55	47	0.0787
tub2, tub3	21	31	26	
Tumour invasion				
pT2	17	69	63	0.0050
pT3, pT4	21	26	16	
Lymph node metastasis				
Negative	17	63	56	0.0248
Positive	21	26	21	
Stage (Stage II vs. III–IV)				
II	11	70	60	0.0616
III	7	57	57	
Iva	8	45	45	
IVb	12	8	0	
TRX-1 nuclear expression in the invasion front				
Absence	25	55	51	0.0391
Presence	13	17	0	
TRX-R cytoplasmic expression in the invasion front				
Negative	10	35	35	0.9859
Positive	28	45	37	
TRX-1 nuclear and TRX-R cytoplasmic expression in the invasion front				
Absence	28	53	49	0.0257
Presence	10	11	0	
Operative factor				
Surgical margin				
Negative	31	49	46	0.0362
Positive	7	14	0	
Final curability				
fCurA, B	27	57	53	0.0013
fCurC	11	9	0	

GBC, gallbladder cancer; TRX, thioredoxin; TRX-R, thioredoxin reductase; surgical margin, microscopic surgical margin.

Table 5 Clinicopathological factors influencing post-operative survival in patients with GBC after curative resection

Variable	No. of patients	3-year survival rate (%)	5-year survival rate (%)	P-value
Patient background				
Gender				
M	9	61	61	0.5827
F	18	55	50	
Age (years)				
<65	10	40	40	0.3546
≥65	17	70	63	
Tumour factors				
Histological type				
pap, tub1	10	80	69	0.1322
tub2, tub3	15	36	36	
Tumour invasion				
pT2	17	69	63	0.1650
pT3, pT4	10	36	36	
Lymph node metastasis				
Negative	15	72	65	0.1432
Positive	12	39	39	
Stage (Stage II vs III-IV)				
II	11	70	60	0.3974
III	7	57	57	
Iva	6	62	62	
IVb	3	0	0	
TRX-1 nuclear expression in the invasion front				
Absence	19	68	68	0.0465
Presence	8	29	0	
TRX-R cytoplasmic expression in the invasion front				
Negative	7	51	51	0.7938
Positive	20	58	53	
TRX-1 nuclear and TRX-R cytoplasmic expression in the invasion front				
Absence	21	66	66	0.0117
Presence	6	21	0	

GBC, gallbladder cancer; TRX, thioredoxin; TRX-R, thioredoxin reductase.

($P < 0.012$, Table 5). There were no statistically significant differences in several clinicopathological factors including the depth of tumour, lymph node metastasis and stage between these two groups (data not shown). The presence of TRX-1 nuclear expression in the invasion front significantly worsened the outcome (Table 5).

Discussion

Recently, several reports have been published concerning factors predictive of poor prognosis in GBC, such as p53 and COX-2.^{28,29} It is important to predict the post-operative prognosis of GBC so that the appropriate patients can be recommended for combined adjuvant therapy. The results of the present study suggest that nuclear expression of TRX-1 in the tumour invasion front may be a significant prognostic marker of survival in patients with GBC.

In the present study, we first analysed the mode and localization of TRX-1 expression in GBC. Previous studies have reported the overexpression of TRX-1 in various malignant tumours such as malignant melanoma and lung and breast carcinoma.^{26,27,30–33} Yoon *et al.* also reported TRX overexpression in cholangiocarcinoma by Western blot analysis.³⁴ The present study indicated that TRX-1 was overexpressed in all of the cases of GBC.

TRX-1 expression was detected in the cytoplasm in all GBC samples, whereas nuclear expression was confirmed in 76% of samples. The extent of TRX-1 nuclear expression differed depending on its location in the tumour, whether in the invasion front of the tumour, in the tumour tissues, or in both. In previous studies, it was reported that TRX-1 mainly appears in the cytoplasm, and its expression was also seen in the nuclei of colorectal and lung carcinomas.^{21–23} In breast cancer, cytoplasmic staining for TRX-1 has been reported to vary between 48% and 67%, and nuclear staining varies between 59% and 63%.^{33,35}

In the present study, TRX-1 nuclear expression in the invasion front was a significant prognostic factor in GBC. In the cytoplasm, TRX-1 works as an antioxidant and a reducing cofactor, whereas in the nucleus, it regulates transcription factors, and this is probably the most important role of TRX-1. TRX activity has also been detected in the extracellular space, and it stimulates cell growth by sensitizing the cell itself.¹⁸ TRX-1 has also been shown to translocate into the nuclei of normal endothelial and tumour cells, and treatments with H₂O₂, hypoxia, nitric oxide, ionizing radiation and anticancer drugs such as cisplatin, for example, further increase this translocation.^{36–40} It has been suggested that the translocation of TRX-1 into the nucleus strongly correlates with p53 expression and a poor prognosis in breast cancer.³³ Moreover, it was reported that TRX-1 expression relates to poor prognosis of lung cancer and liver metastasis from colorectal cancer.^{22,23}

In the present study, it was shown that the prognosis of the patients with the presence of TRX-1 nuclear expression in the invasion front was significantly worse compared with its absence. Jung *et al.* reported that the oncogene β -catenin is found in the nuclear compartment of tumour cells in the invasion front of

well-differentiated colorectal adenocarcinomas.⁴¹ Under these conditions, β -catenin can function as a transcription factor and thus activate target genes. One of these target genes, cyclin D₁, is known to reduce tumour cell proliferation. It is suggested that translocation of TRX-1 in the invasion front into the nucleus invests high infiltration and/or metastatic capability to the cancer cell. However, the details of the mechanisms of TRX-1 nuclear expression associated with poor prognosis require further study.

Prognosis of GBC remains poor even in patients after curative surgical resection. In the present study, the presence of both TRX-1 nuclear expression and TRX-R cytoplasmic expression in the invasion front was a prognostic factor for survival after curative resection. TRX-1 nuclear expression in the invasion front may be a useful prognostic marker of GBC. In addition, we propose that patients with both TRX-1 nuclear expression and TRX-R cytoplasmic expression in the invasion front of the tumour should be treated with adjuvant therapy even if after curative resection. Recently, it was reported that cisplatin plus gemcitabine is an appropriate option for the treatment of patients with advanced biliary cancer.⁴²

More extensive studies will be required to determine whether TRX-1 nuclear expression can be used reliably as a prognostic marker for GBC. TRX-1 inhibitors are being developed as anti-cancer agents to stimulate spontaneous and drug-induced apoptosis and to inhibit tumour growth.^{43–46} Therefore, in patients with GBC in which TRX-1 is overexpressed, TRX-1 inhibitors may be a promising treatment for GBC.

Conclusions

TRX-1 nuclear expression in the tumour invasion front of patients with GBC may be a useful prognostic marker for survival. We propose that patients with both TRX-1 nuclear expression and TRX-R cytoplasmic expression in the invasion front of the tumour should be observed carefully even if after curative surgical resection. Additional studies including a larger number of patients need to be done to confirm the clinical significance of thioredoxin.

Acknowledgements

Statistical analysis in this study was supported by Dr Kuroda, Department of Public Health, Faculty of Medicine, University of Miyazaki, Miyazaki, Japan.

A part of this study was supported by Grants-in-Aid (No. 17591417, no. 20591635, no. 20590344, no. 20390101) from the Ministry of Education, Culture, Sports, Science and Technology, Japan.

Conflicts of interest

None declared.

References

1. Kai M, Chijiwa K, Ohuchida J, Nagano M, Hiyoshi M, Kondo K. (2007) A curative resection improves the postoperative survival rate even in patients with advanced gallbladder carcinoma. *J Gastrointest Surg* 11:1025–1132.

2. Miyakawa S, Ishihara S, Horiguchi A, Takada T, Miyazaki M, Nakagawa T. (2009) Biliary tract cancer treatment: 5,584 results from the Biliary Tract Cancer Statistics Registry from 1998 to 2004 in Japan. *J Hepatobiliary Pancreat Surg* 16:1–7.
3. Kokudo N, Makuuchi M, Natori T, Sakamoto Y, Yamamoto J, Seki M *et al.* (2003) Strategies for surgical treatment of gallbladder carcinoma based on information available before resection. *Arch Surg* 138:741–150.
4. Butte J, Matsuo K, Gonen M, D'Angelica M, Waugh E, Allen P *et al.* (2011) Gallbladder cancer: differences in presentation, surgical treatment, and survival in patients treated at centers in three countries. *J Am Coll Surg* 212:50–61.
5. Wang SJ, Lemieux A, Kalpathy-Cramer J, Ord CB, Walker GV, Fuller CD *et al.* (2011) Nomogram for predicting the benefit of adjuvant chemoradiotherapy for resected gallbladder cancer. *J Clin Oncol* 29:4627–4632.
6. Chijiwa K, Nakano K, Ueda J, Noshiro H, Nagai E, Yamaguchi K *et al.* (2001) Surgical treatment of patients with T2 gallbladder carcinoma invading the subserosal layer. *J Am Coll Surg* 192:600–607.
7. Chijiwa K, Kai M, Nagano M, Hiyoshi M, Ohuchida J, Kondo K. (2007) Outcome of radical surgery for stage IV gallbladder carcinoma. *J Hepatobiliary Pancreat Surg* 14:345–350.
8. Nakamura H, Nakamura K, Yodoi J. (1997) Redox regulation of cellular activation. *Annu Rev Immunol* 15:351–369.
9. Berndt C, Lillig CH, Holmgren A. (2007) Thiol-based mechanisms of the thioredoxin and glutaredoxin systems: implications for diseases in the cardiovascular system. *Am J Physiol Heart Circ Physiol* 292:1227–1236.
10. Kawahara N, Tanaka T, Yokomizo A, Nanri H, Ono M, Wada M *et al.* (1996) Enhanced coexpression of thioredoxin and high mobility group 1 genes in human hepatocellular carcinoma and the possible association with decreased sensitivity to cisplatin. *Cancer Res* 56:5330–5333.
11. Sasada T, Iwata S, Sato N, Kitaoka Y, Hirota K, Nakamura K *et al.* (1996) Redox control of resistance to cis-diamminedichloroplatinum (II) (CDDP): protective effect of human thioredoxin against CDDP-induced cytotoxicity. *J Clin Invest* 97:2268–2276.
12. Arnér ES, Holmgren A. (2006) The thioredoxin system in cancer. *Semin Cancer Biol* 16:420–426.
13. Voehringer DW. (1999) BCL-2 and glutathione: alterations in cellular redox state that regulate apoptosis sensitivity. *Free Radic Biol Med* 27:945–950.
14. Zhang P, Liu B, Kang SW, Seo MS, Rhee SG, Obeid LM. (1997) Thioredoxin peroxidase is a novel inhibitor of apoptosis with a mechanism distinct from that of Bcl-2. *J Biol Chem* 272:30615–30618.
15. Maulik N, Das DK. (2002) Redox signaling in vascular angiogenesis. *Free Radic Biol Med* 33:1047–1060.
16. Holmgren A. (1985) Thioredoxin. *Annu Rev Biochem* 54:237–271.
17. Hirota K, Matsui M, Iwata S, Nishiyama A, Mori K, Yodoi J. (1997) AP-1 transcriptional activity is regulated by a direct association between thioredoxin and Ref-1. *Proc Natl Acad Sci U S A* 94:3633–3638.
18. Gasdaska JR, Berggren M, Powis G. (1995) Cell growth stimulation by the redox protein thioredoxin occurs by a novel helper mechanism. *Cell Growth Differ* 6:1643–1650.
19. Lincoln DT, Ali Emadi EM, Tonissen KF, Clarke FM. (2003) The thioredoxin- thioredoxin reductase system: over-expression in human cancer. *Anticancer Res* 23:2425–2433.
20. Welsh SJ, Bellamy WT, Briehl MM, Powis G. (2002) The redox protein thioredoxin-1 (Trx-1) increases hypoxia-inducible factor 1 α protein expression: Trx-1 overexpression results in increased vascular endothelial growth factor production and enhanced tumor angiogenesis. *Cancer Res* 62:5089–5095.
21. Raffel J, Bhattacharyya AK, Gallegos A, Cui H, Einspahr JG, Alberts DS *et al.* (2003) Increased expression of thioredoxin-1 in human colorectal cancer is associated with decreased patient survival. *J Lab Clin Med* 142:46–51.
22. Noike T, Miwa S, Soeda J, Kobayashi A, Miyagawa S. (2008) Increased expression of thioredoxin-1, vascular endothelial growth factor, and redox factor-1 is associated with poor prognosis in patients with liver metastasis from colorectal cancer. *Hum Pathol* 39:201–208.
23. Kakolyris S, Giatromanolaki A, Koukourakis M, Powis G, Souglakos J, Sivridis E *et al.* (2001) Thioredoxin expression is associated with lymph node status and prognosis in early operable non-small cell lung cancer. *Clin Cancer Res* 7:3087–3091.
24. Japanese Society of Biliary Surgery. (2003) *General Rules for Surgical and Pathological Studies on Cancer of the Biliary Tract*, 5th edn. Tokyo: Kanehara.
25. Burnette WN. (1981) 'Western blotting': electrophoretic transfer of proteins from sodium dodecyl sulfate – polyacrylamide gels to unmodified nitrocellulose and radiographic detection with antibody and radioiodinated protein A. *Anal Biochem* 112:195–203.
26. Soini Y, Kahlos K, N��p��nkangas U, Kaarteenaho-Wiik RK, S��ily M, Koistinen P *et al.* (2001) Widespread expression of thioredoxin and thioredoxin reductase in non-small cell lung carcinoma. *Clin Cancer Res* 7:1750–1757.
27. Kim HJ, Chae HZ, Kim YJ, Kim YH, Hwang TS, Park EM *et al.* (2003) Preferential elevation of Prx I and Trx expression in lung cancer cells following hypoxia and in human lung cancer tissues. *Cell Biol Toxicol* 19:285–298.
28. Chang HJ, Yoo BC, Kim SW, Lee BL, Kim WH. (2007) Significance of PML and p53 protein as molecular prognostic markers of gallbladder carcinomas. *Pathol Oncol Res* 13:326–335.
29. Kawamoto T, Shoda J, Asano T, Ueda T, Furukawa M, Koike N *et al.* (2002) Expression of cyclooxygenase-2 in the subserosal layer correlates with postsurgical prognosis of pathological tumor stage 2 carcinoma of the gallbladder. *Int J Cancer* 98:427–434.
30. Powis G, Mustacich D, Coon A. (2000) The role of the redox protein thioredoxin in cell growth and cancer. *Free Radic Biol Med* 29:312–322.
31. Gasdaska PY, Oblong JE, Cotgreave IA, Powis G. (1994) The predicted amino acid sequence of human thioredoxin is identical to that of the autocrine growth factor human adult T-cell derived factor (ADF): thioredoxin mRNA is elevated in some tumors. *Biochim Biophys Acta* 1218:292–296.
32. Kim SJ, Miyoshi Y, Taguchi T, Tamaki Y, Nakamura H, Yodoi J *et al.* (2005) High thioredoxin expression is associated with resistance to docetaxel in primary breast cancer. *Clin Cancer Res* 11:8425–8430.
33. Turunen N, Karihtala P, Mantyniemi A, Sormunen R, Holmgren A, Kinnula VL *et al.* (2004) Thioredoxin is associated with proliferation, P53 expression and negative estrogen and progesterone receptor status in breast carcinoma. *APMIS* 112:123–132.
34. Yoon BI, Kim YH, Yi JY, Kang MS, Jang JJ, Joo KH *et al.* (2010) Expression of thioredoxin during progression of hamster and human cholangiocarcinoma. *Cancer Sci* 101:281–288.
35. Ueno M, Matsutani Y, Nakamura H, Masutani H, Yagi M, Yamashiro H *et al.* (2000) Possible association of thioredoxin and p53 in breast cancer. *Immunol Lett* 75:15–20.
36. Schroeder P, Popp R, Wiegand B, Altschmied J, Haendeler J. (2007) Nuclear redox-signaling is essential for apoptosis inhibition in endothelial

- cells—important role for nuclear thioredoxin-1. *Arterioscler Thromb Vasc Biol* 27:2325–2331.
37. Arai RJ, Masutani H, Yodoi J, Debbas V, Laurindo FR, Stern A *et al.* (2006) Nitric oxide induces thioredoxin-1 nuclear translocation: possible association with the p21Ras survival pathway. *Biochem Biophys Res Commun* 348:1254–1260.
 38. Wei SJ, Botero A, Hirota K, Bradbury CM, Markovina S, Laszlo A *et al.* (2000) Thioredoxin nuclear translocation and interaction with redox factor-1 activates the activator protein-1 transcription factor in response to ionizing radiation. *Cancer Res* 60:6688–6695.
 39. Karimpour S, Lou J, Lin LL, Rene LM, Lagunas L, Ma X *et al.* (1999) Thioredoxin reductase regulates AP-1 activity as well as thioredoxin nuclear localization via active cysteines in response to ionizing radiation. *Oncogene* 21:6317–6327.
 40. Ueno M, Masutani H, Arai RJ, Yamauchi A, Hirota K, Sakai T *et al.* (1999) Thioredoxin-dependent redox regulation of p53-mediated p21 activation. *J Biol Chem* 274:35809–35815.
 41. Jung A, Schrauder M, Oswald U, Knoll C, Sellberg P, Palmqvist R *et al.* (2001) The invasion front of human colorectal adenocarcinomas shows co-localization of nuclear β -catenin, cyclin D1, and p16INK4A and is a region of low proliferation. *Am J Pathol* 159:1613–1617.
 42. Valle J, Wasan H, Palmer DH, Cunningham D, Anthoney A, Maraveyas A *et al.* (2010) ABC-02 Trial Investigators. Cisplatin plus gemcitabine versus gemcitabine for biliary tract cancer. *N Engl J Med* 362:1273–1281.
 43. Tonissen KF, Di Trapani G. (2009) Thioredoxin system inhibitors as mediators of apoptosis for cancer therapy. *Mol Nutr Food Res* 53:87–103.
 44. Sun Y, Rigas B. (2008) The thioredoxin system mediates redox-induced cell death in human colon cancer cells: implications for the mechanism of action of anticancer agents. *Cancer Res* 68:8269–8277.
 45. Ramanathan RK, Kirkpatrick DL, Belani CP, Friedland D, Green SB, Chow HH *et al.* (2007) A Phase I pharmacokinetic and pharmacodynamic study of PX-12, a novel inhibitor of thioredoxin-1, in patients with advanced solid tumors. *Clin Cancer Res* 13:2109–2114.
 46. Ramanathan RK, Abbruzzese J, Dragovich T, Kirkpatrick L, Guillen JM, Baker AF *et al.* (2011) A randomized phase II study of PX-12, an inhibitor of thioredoxin in patients with advanced cancer of the pancreas following progression after a gemcitabine-containing combination. *Cancer Chemother Pharmacol* 67:503–509.