



CASE REPORT

Intrauterine femoral fracture diagnosed at birth Maternal abdominal trauma versus non-accidental injury

J.A. Alonso*, D.M. Wright, D.H. Sochart

*Department of Orthopaedics and Trauma Surgery, North Manchester General Hospital,
12 Maple Croft, Leeds LS12 5RU, UK*

Accepted 6 March 2005

Introduction

Long bone fractures occurring intra-utero in an otherwise normal fetus are extremely rare. They heal without complications, but if undiagnosed at birth they can have most serious consequences, as they can be misdiagnosed as part of a non-accidental injury.

A non-accidental injury will be suspected if callus formation in a long bone is incidentally found in a non-walking baby, particularly if the guardians did not seek medical attention previously.⁵

Case report

A 31-year-old lady in the 36th week of an uncomplicated pregnancy was involved in a low speed (less than 30 mph) frontal collision whilst driving her car. She was wearing a seat belt, but she suffered a direct impact onto her abdomen with the steering wheel, after which, she attended the Accident and Emergency Department. She sustained no external

injuries, her blood pressure was 130/60 mm Hg, pulse was regular at 80 beats/min (bpm), respiratory rate was normal at 20 per min, normal capillary refill at less than 2 s and 15/15 Glasgow coma scale. She was referred to the antenatal ward, where a cardiotocogram showed a normal fetal heart rate of 145 bpm, with accelerations but no decelerations. Uterine activity was not felt. She was reassured and discharged home the same day.

Four weeks later she had a baby girl following a normal, atraumatic vaginal delivery. A deep, hard mass was felt on the baby's right thigh at birth. No abnormal movement on the right thigh was present, and the baby did not show signs of distress on examination. The rest of the clinical examination was normal.

X-rays of the right femur showed an almost united fracture of the shaft with abundant callus formation, in an otherwise normal femur (Fig. 1).

Discussion

Intrauterine fetal fractures have previously been reported.^{1–4,6,7} These fractures can present in isolation,^{3,7} be part of a syndromic presentation² or cause intrauterine death.⁸ Although fractures in

* Corresponding author. Tel.: +44 113 26 38 268;
mobile: +798 12 12 899.
E-mail address: antonio@alonso.co.uk (J.A. Alonso).



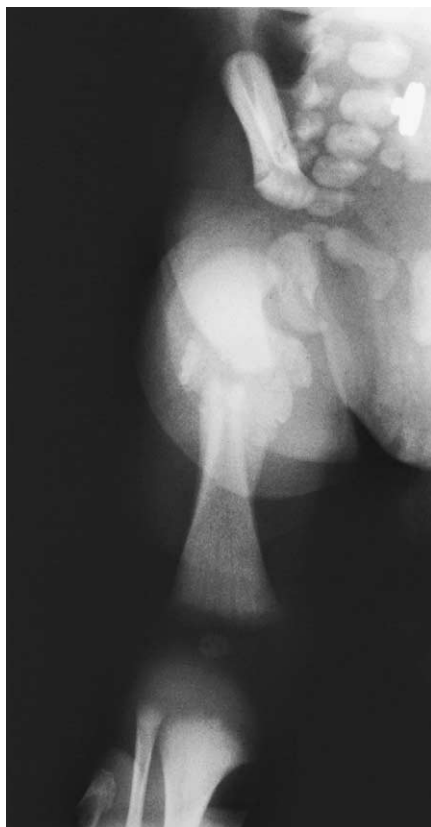

Figure 1 Plain radiograph of right femur at birth showing callus formation.

utero can be diagnosed prenatally,¹ the diagnosis is commonly made after birth. The case presented highlights the limitations of a routine cardiotocogram to exclude foetal injury following maternal

trauma. The differential diagnosis of long bone fracture found at birth or soon after includes, intrauterine fracture, birth trauma, pseudoarthrosis, osteogenesis imperfecta and non-accidental injury. Given the medical and medico-legal implications of these diagnoses, we suggest that a fetal ultrasound scan should be considered as well as a cardiotocogram, in order to exclude fetal damage after maternal abdominal trauma.

References

1. Bucholz R, Mauldin D. Prenatal diagnosis of intrauterine fetal fracture. A case report. *J Bone Joint Surg* 1978;60:712–3.
2. Dennis NR, Fairhurst J, Moore IE. Lethal syndrome of slender bones, intrauterine fractures, characteristics facial appearance, and cataracts, resembling Hallerman–Streiff syndrome in two sibs. *Am J Med Genet* 1995;59(4):517–20.
3. Freedman M, Gamble J, Lewis C. Intrauterine fracture simulating a unilateral clavicular pseudoarthrosis. *J Can Assoc Radiol* 1982;33(1):37–8.
4. Hartl R, Ko K. In utero skull fracture: case report. *J Trauma* 1996;41(3):549–52.
5. King J, Diefendorf D, Apthorp J, Negrete VF, Carlson M. Analysis of 429 fractures in 189 battered children. *J Pediatr Orthop* 1988;8:585–9.
6. Nakahara T, Sakoda K, Uozumi T, Ogorochi T, Ueda K, Ueda M, et al. Intrauterine depressed skull fracture. A report of two cases. *Paediatr Neurosci* 1989;15(93):121–4.
7. Senanayake H, Anandakumar C, Chandu de Silva MV. Mid-trimester fracture of femur in a normal fetus. *J Obstet Gynaecol* 2003;29(3):186–8.
8. Stafford PA, Biddinger PW, Zumwalt RE. Lethal intrauterine fetal trauma. *Am J Gynecol* 1988;159(2):485–9.