



ELSEVIER

Contents lists available at ScienceDirect

Journal of Cardiology Cases

journal homepage: www.elsevier.com/locate/jccase

Case Report

Pneumococcal endocarditis complicating meningitis and arthritis in a previously healthy woman: A case report



Taiji Okada (MD)^{a,*}, Hiroyuki Yoshitomi (MD)^b, Yuji Harada (MD)^c, Shimpei Ito (MD)^a, Taku Nakamura (MD)^a, Tomoko Adachi (MD)^a, Ryuma Nakashima (MD)^a, Takashi Sugamori (MD, PhD)^a, Akihiro Endo (MD, PhD)^a, Nobuyuki Takahashi (MD, PhD, FJCC)^a, Kazuaki Tanabe (MD, PhD, FJCC)^a

^a Division of Cardiology, Shimane University Faculty of Medicine, Shimane-ken, Japan

^b Clinical Laboratory Department, Shimane University Faculty of Medicine, Shimane-ken, Japan

^c Pathology, Shimane University Faculty of Medicine, Shimane-ken, Japan

ARTICLE INFO

Article history:

Received 16 September 2014

Received in revised form 28 October 2014

Accepted 18 November 2014

Keywords:

Pneumococcal endocarditis

Infective endocarditis

Streptococcus pneumoniae

Invasive pneumococcal infections

Meningitis

ABSTRACT

Streptococcus pneumoniae is the most common cause of community-acquired bacterial meningitis in adults. Pneumococcal endocarditis coexisting with meningitis is rare, especially in healthy individuals. A 66-year-old woman was admitted with pneumococcal bacteremia, meningitis, and arthritis. She was in good condition before admission. Because of typical presentation of bacterial meningitis characteristics and normal echocardiographic findings, the patient was administered antibiotics for meningitis and arthritis. On hospitalization day 59, she developed a fever, and echocardiography showed severe aortic regurgitation, perforation, and vegetation of the aortic valve. She was diagnosed with pneumococcal endocarditis and underwent aortic valve replacement surgery. In general, invasive pneumococcal infections occur in debilitated middle-aged men with predisposing factors such as chronic alcoholism, chronic obstructive pulmonary disease, and immunosuppressive conditions. In this case, regardless of the appropriate treatment and no risk of invasive pneumococcal infections, infective endocarditis occurred.

<Learning objective: This case suggested that invasive pneumococcal infections progressing to infective endocarditis can occur in healthy individuals and underscore the importance of careful observation in patients with pneumococcal meningitis, in particular, in the case of blood culture positive patients.>

© 2014 Japanese College of Cardiology. Published by Elsevier Ltd. All rights reserved.

Introduction

Streptococcus pneumoniae is a rare cause of infective endocarditis (IE) in the post-antibiotic era, accounting for <1% of all cases in native valves [1]. Middle-aged men are at a high risk of invasive pneumococcal infections such as pneumococcal endocarditis, and predisposing factors include chronic alcoholism, congestive heart failure, current smoking, chronic obstructive pulmonary disease, immunosuppressive conditions, asplenia, and ear or sinus infection [1,2]. Pneumococcal endocarditis often runs a fulminant

course and is associated with rapid valvular destruction and/or systemic embolism. Therefore, early diagnosis and appropriate treatment are important to reduce the incidence of complications. We present a case of invasive pneumococcal infection in a previously healthy woman that was complicated by progression to aortic valve destruction despite adequate antibiotic therapy.

Case report

A 66-year-old woman with no pre-existing conditions presented to the orthopedic department of our hospital with a 4-day history of right knee pain. In the waiting room, she suddenly became confused and could not communicate. She was referred to a neurologist and was admitted with a diagnosis of bacterial meningitis based on cerebrospinal fluid (CSF) findings (white blood

* Corresponding author at: Division of Cardiology, Shimane University Faculty of Medicine, 89-1 Enya-cho, Izumo-shi, Shimane-ken 693-8501, Japan. Tel.: +81 853 23 2111; fax: +81 853 20 2201.

E-mail address: okada@med.shimane-u.ac.jp (T. Okada).

cell (WBC) $1214 \mu\text{L}^{-1}$, granulocytes $1211 \mu\text{L}^{-1}$, glucose below lower limit of detection and protein 558 mg/dL).

On examination, her body temperature was 35.8°C , blood pressure was 110/60 (77) mmHg, heart rate was 84 beats/min, and percutaneous oxygen saturation was 98% (room air). Physical findings were not consistent with meningitis and IE. Blood test results showed that the WBC count was $8.27 \times 10^3 \mu\text{L}^{-1}$, the red blood cell (RBC) count was $4.02 \times 10^6 \mu\text{L}^{-1}$, the platelet count was $176 \times 10^3 \mu\text{L}^{-1}$, and C-reactive protein (CRP) level was 38.9 mg/dL. Pneumococcal urine antigen test results were negative. She was treated with meropenem (2 g three times a day) and vancomycin (0.5 g three times a day) by intravenous drip infusion. Transthoracic echocardiography (TTE) performed on day 2 showed no signs of valve disease and vegetation. On day 4, the patient underwent arthroscopic right knee debridement. The right knee joint fluid culture, two sets of blood cultures and CSF culture on admission grew penicillin-intermediate-sensitive *S. pneumoniae* (minimum inhibitory concentration, 0.5 $\mu\text{g}/\text{mL}$). Based on the results of drug susceptibility assays, vancomycin was discontinued on day 5. The CSF findings were improved (WBC $98 \mu\text{L}^{-1}$, granulocytes $18 \mu\text{L}^{-1}$, glucose 52 mg/dL, protein 75 mg/dL); CSF culture and two sets of blood cultures were negative on day 6. On day 18, the patient developed a low-grade fever, rash, and eosinophilia, and drug fever was suspected. Meropenem was exchanged for ceftriaxone (2 g twice a day), which was administered until day 21.

Two days after cessation of antibiotic therapy, the patient developed a fever (temperature 39.1°C) and lower back pain. She was suspected to have sacroiliac arthritis based on the findings of magnetic resonance imaging (MRI) and was treated with levofloxacin (500 mg once a day oral). The two sets of blood cultures were sterile at this time. She was immediately given an antipyretic and the lower back pain improved. But a high inflammatory response persisted (CRP 7.09 mg/dL).

On day 59, a grade 3/6 to-and-fro murmur was heard at the aortic valve area and the patient was referred to a cardiologist. The results of TTE and transesophageal echocardiography indicated perforation of the noncoronary cusp of the aortic valve and vegetation measuring 4 mm in length. Severe aortic regurgitation was detected (Fig. 1). There was no evidence of an aortic-root abscess, and the aortic root was not dilated. Left ventricular end-diastolic dimension was 61 mm and end-systolic dimension was 40 mm. Estimated systolic pulmonary arterial pressure was 59 mmHg. On examination, body temperature was 36.0°C , blood pressure was 91/41 (55) mmHg, heart rate was 75 beats/min, and percutaneous oxygen saturation was 97% (room air). No subjective symptoms of heart failure or embolic signs were observed.

Chest radiography showed an enlarged cardiac silhouette and congestion. Blood test results showed that the WBC count was $7.21 \times 10^3 \mu\text{L}^{-1}$ (granulocytes $3.55 \times 10^3 \mu\text{L}^{-1}$, lymphocytes $2.56 \times 10^3 \mu\text{L}^{-1}$), the RBC count was $2.88 \times 10^6 \mu\text{L}^{-1}$, the platelet count was $257 \times 10^3 \mu\text{L}^{-1}$, CRP level was 4.92 mg/dL, B-type natriuretic peptide 579 pg/mL, no immune abnormalities (IgG 1272 mg/dL, IgA 109 mg/dL, IgM 101 mg/dL, C3 118 mg/dL, C4 22.3 mg/dL, CH50 52.0) and no human immunodeficiency virus infection. The two sets of blood cultures were negative at this time, too. Brain MRI and magnetic resonance angiography showed no evidence of stroke or intracranial or carotid artery aneurysms. She was diagnosed with pneumococcal endocarditis, and ceftriaxone (2 g once a day) treatment was resumed by intravenous drip infusion. Because of decompensated heart failure resulting from aortic valve destruction, she underwent aortic valve replacement surgery 4 days after diagnosis of IE (Fig. 2). Intraoperative findings revealed perforation of the noncoronary cusp and vegetation. Histopathological findings showed inflammatory cell infiltration in the noncoronary cusp, although bacterial cells were not detected (Fig. 3).

She was administered ceftriaxone (2 g twice a day) for 14 days after surgery. (Total antibiotic administration period was 8 weeks after confirming the blood cultures negative.) Her postoperative course was uneventful, there was no recurrence of infection after cessation of antibiotic therapy, and she was discharged 30 days after surgery.

Discussion

S. pneumoniae is a Gram-positive coccus with a global presentation. Invasive pneumococcal infections are defined as infections confirmed by the isolation of *S. pneumoniae* from a normally sterile site such as blood, CSF, and articular cavities. Bacteremia may cause secondary complications such as arthritis, meningitis, and endocarditis. *S. pneumoniae* is the most common cause of community-acquired pneumonia and bacterial meningitis in adults. However, it is not a common cause of IE in the post-antibiotic era [1,3–5]. In a prospective, multicenter, international, observational study of hospitalized patients with *S. pneumoniae* bacteremia, only five of 844 (0.6%) patients developed endocarditis [6].

Bacterial meningitis and IE are rarely found as coexisting conditions. Bacterial meningitis is present in approximately 1–7% of all IE patients [3] and IE is identified in 2% of bacterial meningitis patients [4]. However, the mortality rate associated with the coexistence of meningitis and endocarditis is high (29–63%) [4,7]. The most common causative pathogens in patients with both

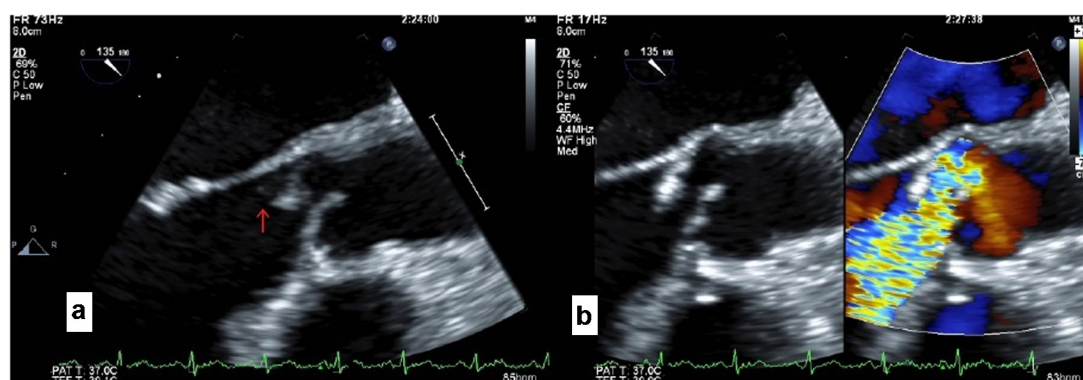

Fig. 1. Transesophageal echocardiography. (a) Mid-esophageal long-axis view showing vegetation (arrow) of the noncoronary cusp. (b) Mid-esophageal long-axis color Doppler compares views showing perforation of the noncoronary cusp and severe aortic regurgitation.



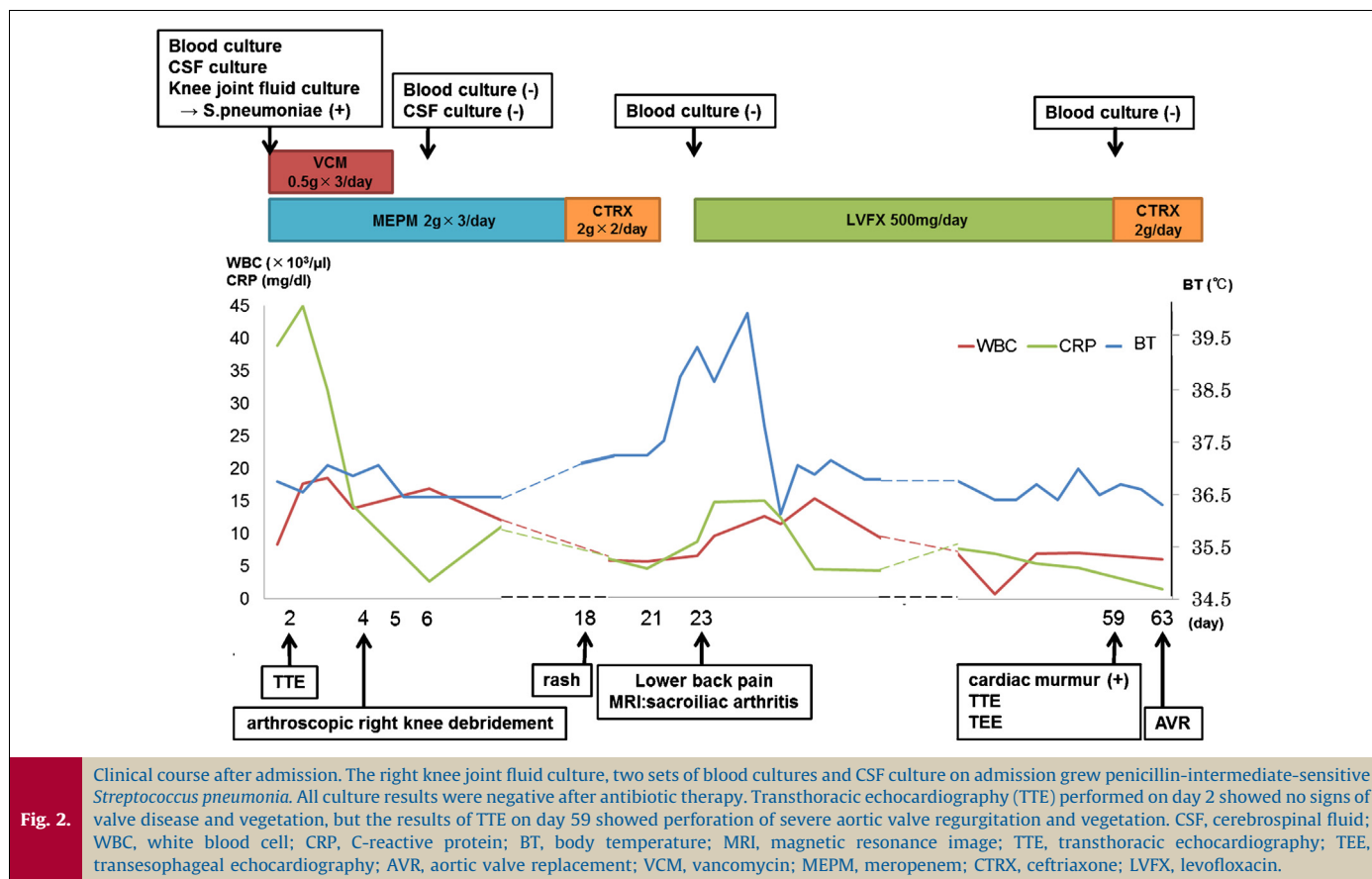

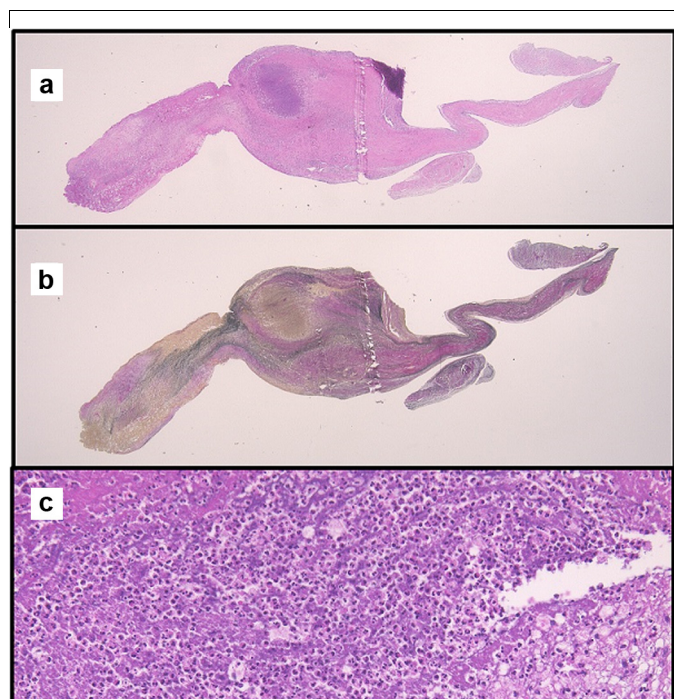

IE and bacterial meningitis are *S. pneumoniae* and *Staphylococcus aureus* [4]. A previous study showed that endocarditis caused by *S. aureus* is commonly the primary infection focus, and pneumococcal endocarditis is a complication of meningitis [8]. Pneumococcal meningitis often presents with the typical clinical and CSF characteristics of bacterial meningitis; therefore, pneumococcal endocarditis is generally detected after development of complications [4].

Despite adequate antibiotic therapy, the progression of pneumococcal endocarditis is usually acute and aggressive, with a high rate of local and systemic complications such as embolic stroke and heart failure [5]. Infection may occur in a morphologically and functionally normal valve, and the native aortic valve is the most frequent localization of vegetation and destruction [2,5]. The recommended antibiotic treatment duration is 10–14 days in patients with meningitis and 14 days in patients with arthritis. However, the duration of antibiotic treatment in patients complicated with endocarditis is 4–6 weeks [9], and patients with heart failure, uncontrolled infection, or those at risk of embolic events may require cardiac surgery.

Most invasive pneumococcal infections occur in debilitated middle-aged men with predisposing factors such as chronic alcoholism, congestive heart failure, current smoking, chronic obstructive pulmonary disease, immunosuppressive conditions, and ear or sinus infection [1,2].

Our case had not been evaluated for IE based on the modified Duke criteria [10] before examination by a cardiologist. Therefore, the timing of aortic valve destruction and vegetation development is not known. The fact that the left ventricle was dilated when IE was diagnosed suggests that severe aortic regurgitation developed early in the course of pneumococcal infection. The findings of the present study indicate that invasive pneumococcal infections progressing to IE can develop in healthy individuals and

underscore the importance of careful observation in patients with pneumococcal meningitis, especially in the case of blood culture positive patients.

Conflict of interest

The authors state that they have no conflict of interest.

References

- [1] Aronin SI, Mukherjee SK, West JC, Cooney EL. Review of pneumococcal endocarditis in adults in the penicillin era. *Clin Infect Dis* 1998;26: 165–71.
- [2] Gentile JH, Sparo MD, Mercapide ME, Luna CM. Adult bacteremic pneumococcal pneumonia acquired in the community. A prospective study on 101 patients. *Medicina (B Aires)* 2003;63:9–14.
- [3] Heiro M, Nikoskelainen J, Engblom E, Kotolainen E, Marttila R, Kotilainen P. Neurologic manifestations of infective endocarditis: a 17-year experience in a teaching hospital in Finland. *Arch Intern Med* 2000;160:2781–7.
- [4] Lucas MJ, Brouwer MC, van der Ende A, van de Beek D. Endocarditis in adults with bacterial meningitis. *Circulation* 2013;127:2056–62.
- [5] Murdoch DR, Corey GR, Hoen B, Miro JM, Fowler Jr VG, Bayer AS, Karchmer AW, Olaison L, Pappas PA, Moreillon P, Chambers ST, Chu VH, Falco V, Holland DL, Jones P, et al. Clinical presentation, etiology, and outcome of infective endocarditis in the 21st century: the International Collaboration on Endocarditis – Prospective Cohort Study. *Arch Intern Med* 2009;169:463–73.
- [6] Kan B, Ries J, Normark BH, Chang FY, Feldman C, Ko WC, Rello J, Snyderman DR, Yu VL, Ortgvist A. Endocarditis and pericarditis complicating pneumococcal bacteremia, with special reference to the adhesive abilities of pneumococci: results from prospective study. *Clin Microbiol Infect* 2006;12:338–44.
- [7] Angstwurm K, Halle E, Wetzel K, Schultze J, Schielke E, Weber JR. Isolated bacterial meningitis as the key syndrome of infective endocarditis. *Infection* 2004;32:47–50.
- [8] Brouwer MC, Keizerweerd GD, De Gans J, Spanjaard L, Van De Beek D. Community acquired *Staphylococcus aureus* meningitis in adults. *Scand J Infect Dis* 2009;41:375–7.
- [9] van de Beek D, Brouwer MC, Thwaites GE, Tunkel AR. Advances in treatment of bacterial meningitis. *Lancet* 2012;380:1693–702.
- [10] Li JS, Sexton DJ, Mick N, Nettles R, Fowler Jr VG, Ryan T, Bashore T, Corey GR. Proposed modifications to the Duke criteria for the diagnosis of infective endocarditis. *Clin Infect Dis* 2000;30:633–8.