

Contents lists available at [ScienceDirect](http://www.elsevier.com/locate/TJEM)

Turkish Journal of Emergency Medicine

journal homepage: <http://www.elsevier.com/locate/TJEM>

A case of primary mediastinal Ewing's sarcoma/ primitive neuroectodermal tumor presenting with chest pain

Ural Koc ^{a,*}, Erkan Duman ^b^a Erzincan University, Mengucek Gazi Training and Research Hospital, Radiology Department, Erzincan, Turkey^b Suleyman Demirel University, Faculty of Medicine, Emergency Medicine Department, Isparta, Turkey

ARTICLE INFO

Article history:

Received 3 August 2016

Received in revised form

11 October 2016

Accepted 17 November 2016

Available online xxx

A 63-year-old man presented to the emergency department with acute onset chest pain that began 3 h before arrival, without dyspnea, dysphagia. Cardiac injury markers were normal. An electrocardiogram (ECG) demonstrated normal sinus rhythm. Laboratory results revealed a troponin-T level of 0,012 nanogram/mililiter (ng/mL) (range 0–0,014 ng/mL). He had a history of coronary bypass surgery. His imaging study was done via posterior-anterior chest radiography and CT angiography (Fig. 1A–D).

Diagnosis: primary mediastinal Ewing's sarcoma/primitive neuroectodermal tumor

Chest radiograph showed mediastinal enlargement at left-sided hemithorax and lining of operation material (Fig. 1A, long

arrow shows mediastinal enlargement, arrowheads shows operation materials). Prompt computed tomography (CT) was ordered to rule out aortic dissection and aortic aneurysm. CT of the chest revealed a mediastinal mass which contained vascular structures, calcification. On the other hand, left internal mammary artery (LIMA) graft was pushed by the mass to the left side (Fig. 1B, arrowheads shows LIMA graft and operation materials; Fig. 1C and D, small arrow shows vascular structures and calcification). Histopathologic examination showed small round blue cell tumoral infiltration and immunohistochemical analysis revealed positive staining for CD56, CD 99 and high Ki-67 proliferation index. Based on these findings, primary mediastinal Ewing's sarcoma/primitive neuroectodermal tumor (PNET/ES) was diagnosed. PNET/ES arising from mediastinum is very rare [1,2]. In our case, initially we triple ruled out emergency conditions such as myocardial infarction, aortic dissection, aortic aneurysm. A mass arising from mediastinum was diagnosed after cross sectional imaging. We suggested that the mass caused the acute onset chest pain due to pushing the LIMA graft. It may cause blood flow deterioration from LIMA graft to cardiac vessel. After a thoracic surgery consultation via imaging findings, the tumor was considered unresectable and treatment with chemotherapy was planned. In case of finding a mass located anterior mediastinum thymoma, posterior mediastinum neurogenic tumor should be considered as a first line diagnosis [2,3]. Although sarcomas of mediastinum are rare, thought as a differential diagnosis [1–3].

* Corresponding author.

E-mail addresses: dr_uralkoc@hotmail.com (U. Koc), E7duman@hotmail.com (E. Duman).

Peer review under responsibility of The Emergency Medicine Association of Turkey.

<http://dx.doi.org/10.1016/j.tjem.2016.11.002>

2452-2473/Copyright © 2016 The Emergency Medicine Association of Turkey. Production and hosting by Elsevier B.V. on behalf of the Owner. This is an open access article under the CC BY-NC-ND license (<http://creativecommons.org/licenses/by-nc-nd/4.0/>).

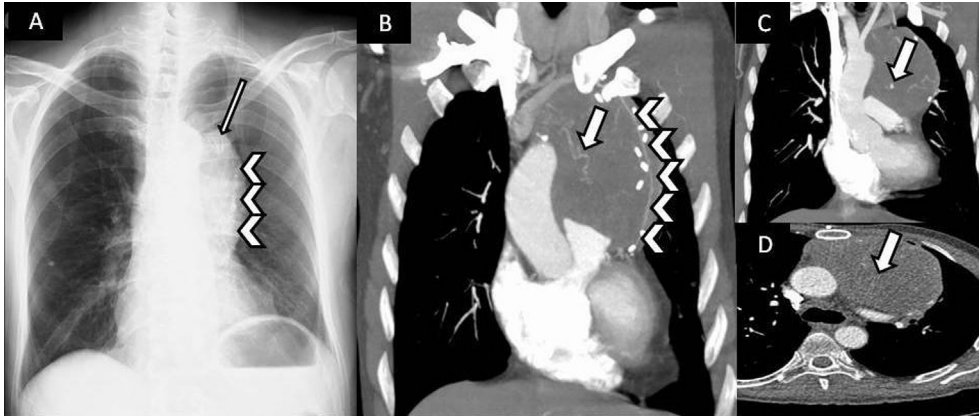

Fig. 1. Chest radiograph showed mediastinal enlargement at left-sided hemithorax and lining of operation material (Fig. 1A, long arrow shows mediastinal enlargement, arrowheads shows operation materials). CT of the chest revealed a mediastinal mass which contained vascular structures, calcification. On the other hand, left internal mammary artery (LIMA) graft was pushed by the mass to the left side (Fig. 1B, arrowheads shows LIMA graft and operation materials; Fig. 1C and D, small arrow shows vascular structures and calcification).

Conflict of interest

No conflict of interest was declared by the authors.

Financial disclosure

The authors declared that this study has received no financial support.

References

- [1]. Gladish GW, Sabloff BM, Munden RF, Truong MT, Erasmus JJ, Chasen MH. Primary thoracic sarcomas. *Radiographics*. 2002;22:621–637.
- [2]. Cakir O, Topal U, Bayram AS, Tolunay S. Sarcomas: rare primary malignant tumors of the thorax. *Diagn Interv Radiol*. 2005;11:23–27.
- [3]. Suárez JA, Rodríguez GC, Montero MC, H.H Vereá. Pulmonary ewing sarcoma/ primitive neuroectodermal tumor: a case report and review of the literature. *Arch Bronconeumol*. 2010;46(1):44–46.