

Contents lists available at [SciVerse ScienceDirect](http://SciVerse.Sciencedirect.com)

Gynecology and Minimally Invasive Therapy

journal homepage: www.e-gmit.com

Case report

Peripheral primitive neuroectodermal tumor of the ovary with torsion

Ben-Shian Huang^{a,b,c,k}, Huann-Cheng Horng^{a,c,k}, Chiung-Ru Lai^{d,e}, Wen-Hsun Chang^{f,g},
Wen-Hsiang Su^h, Ming-Shyen Yen^{a,c}, Peng-Hui Wang^{a,b,c,i,j,*}

^a Department of Obstetrics and Gynecology, National Yang-Ming University, Taipei, Taiwan

^b Department of Obstetrics and Gynecology, National Yang-Ming University Hospital, Ilan, Taiwan

^c Department of Obstetrics and Gynecology, Taipei Veterans General Hospital, Taipei, Taiwan

^d Department of Pathology, Taipei Veterans General Hospital, Taipei, Taiwan

^e Department of Pathology, National Yang-Ming University, School of Medicine, Taipei, Taiwan

^f Department of Nursing, Taipei Veterans General Hospital, Taipei, Taiwan

^g Institute of Hospital and Health Care Administration, National Yang-Ming University, Taipei, Taiwan

^h Department of Obstetrics and Gynecology, Da Chien General Hospital, Miaoli, Taiwan

ⁱ Immunology Center, Taipei Veterans General Hospital, Taipei, Taiwan

^j Infection and Immunity Research Center, National Yang-Ming University, Taipei, Taiwan

ARTICLE INFO

Article history:

Received 18 April 2012

Received in revised form

24 January 2013

Accepted 6 February 2013

Available online 26 March 2013

Keywords:

Fertility-sparing surgery

Monophasic teratoma

Ovary

Primary peripheral neuroectodermal tumor

ABSTRACT

Peripheral primitive neuroectodermal tumors (pPNETs) of the ovary are rare monophasic teratomas, and fewer than 100 cases have been reported in the literature. pPNETs mainly involve young women during their reproductive age, therefore, accurate diagnosis followed by multimodal treatment should be taken into consideration for fertility preservation. We report a patient with stage IA pPNET of the ovary presenting with acute abdominal pain secondary to torsion that was successfully managed by fertility-sparing surgery and six courses of combination chemotherapy with vincristine, Adriamycin, and cyclophosphamide. She has had a disease-free survival of >3 years. This brief review demonstrates the clinical course of pPNET and summarizes the literature to show that clinical stage at the time of diagnosis is the most important prognostic factor and that the vast majority of recurrences are observed within 10 years.

Copyright © 2013, The Asia-Pacific Association for Gynecologic Endoscopy and Minimally Invasive Therapy. Published by Elsevier Taiwan LLC. All rights reserved.

Clinical presentation

A 28-year-old woman, G0P0, presented with sudden onset of lower abdominal pain. Prior to this, neither family history nor other medical or surgical illnesses were remarkable. Past menstruation history was regular. Physical examination revealed an acutely ill-looking woman with a palpable firm and smooth-surfaced mass without rebounding pain or muscle guarding. Further physical examination showed a normal female pattern, without other positive findings, except the those mentioned above. Computed tomography (CT) demonstrated a 12-cm complex mass at the left adnexa (Fig. 1). The tumor markers, including cancer antigen (CA) 125, CA 19-9, and α -fetoprotein, were all within normal limits.

Exploratory laparotomy showed torsion of the left ovarian tumor (Fig. 2). Left salpingo-oophorectomy was performed, and immediate frozen pathology favored a diagnosis of granulosa cell tumor, based on the presence of small round cells with prominent necrosis (Figs. 3 and 4). Fertility-preserving staging surgery then followed, and included appendectomy, left pelvic lymph node dissection, partial omentectomy, and peritoneal washing cytology. The patient recovered well and was discharged from the hospital on post-operative day 7.

Diagnosis and management

Immunohistochemistry was reactive for CD-99 (the glycoprotein cluster of differentiation molecule 99 (MIC2)), Friend leukemia virus integration (FLI)-1 and glial fibrillary acidic protein, and lacking for Melan A, α -inhibin, calretinin, cytokeratin, epithelial membrane antigen (EMA), synaptophysin, chromogranin, myogenic regulatory factor 1 (myoD1), vimentin, and desmin (Fig. 5). The final pathology was peripheral primitive

* Corresponding author. Department of Obstetrics and Gynecology, Taipei Veterans General Hospital, Taipei, Taiwan.

E-mail addresses: phwang@vghtpe.gov.tw, phwang@ym.edu.tw (P.-H. Wang).

^k These authors contributed equally to this work.

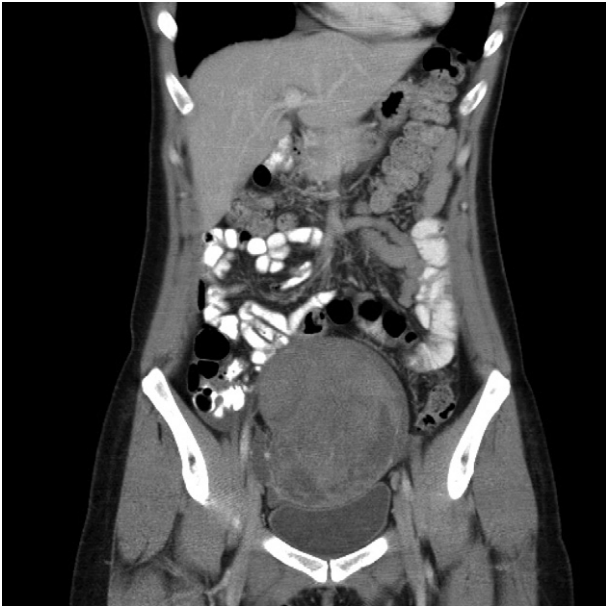

Fig. 1. Pelvic computed tomography revealed a round-shaped heterogeneous mass, with a solid and cystic multilobulated pattern, about 8.4 cm × 11.2 cm × 12.7 cm, in the midline anterior pelvis, favoring a left ovarian tumor.

neuroectodermal tumor (pPNET) of the left ovary. Extraskelatal Ewing sarcoma (ES) gene translocation was positive using the Vysis EWS Dual Color Break Apart Probe: 30-190059 (Vysis, Downer's Grove, IL, USA).

Bone marrow examination showed a normal 46,XX karyotype and there was no evidence of tumor involvement. The patient received six courses of combination chemotherapy, including vincristine, Adriamycin, and cyclophosphamide as adjuvant therapy, without further radiotherapy. In the last follow-up at 3 years post-operative, a series of examinations, including bone scan and positron emission tomography/CT, showed the patient was free of tumor.

Discussion

pPNET, classified as part of the Ewing family of tumors (EFTs), are a group of highly malignant tumors composed of small round



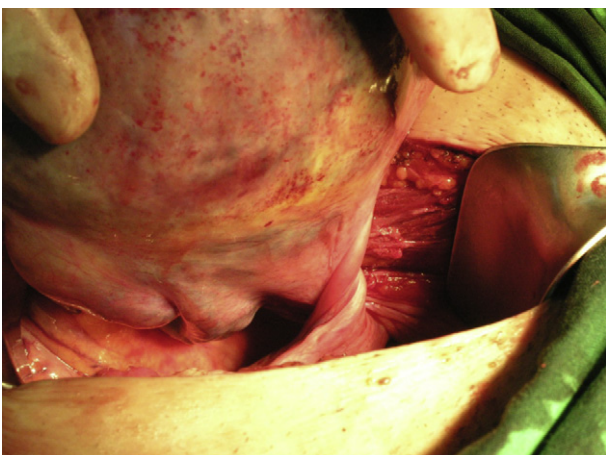

Fig. 2. Left ovarian tumor with torsion was noted during the operation.

cells of neuroectodermal origin that affect soft tissue and bone, for the most part.¹ The EFTs present a spectrum of neoplastic diseases, which include undifferentiated ES, atypical poorly differentiated ES, Askin tumor, and pPNET.^{2,3} Although there are differences in tumor characteristics and clinical manifestations of EFTs, they are known to share the same reciprocal balance translocations, t(11,22)(q24;q12), which fuse the 5' portion of the EWSR1 gene on chromosome 22 to the 3' portion of the FLI-1 gene on chromosome 11 in 85–90% of cases.^{4,5} The EFTs often arose from the long bones of the extremities and pelvis, and 20–30% of patients have a soft tissue origin.⁶

pPNET of the ovary is extremely rare, and is not considered a common differential diagnosis of an ovarian tumor with torsion. Preoperative CT imaging and magnetic resonance imaging are nonspecific and variable.⁷ With regard to the clinicopathological features of the reported cases of pPNET of the ovary, all the patients were young (13–29 years, mean: 23.5 years) (Table 1).^{8–12} pPNET of the ovary in some reported cases was associated with teratomas, and the cases were therefore considered to be PNETs of the central nervous system arising as components of such teratomas.^{13,14}

In our case, initial frozen pathology revealed small round cells with prominent necrosis, suggesting a diagnosis of granulosa cell tumor.¹⁵ The permanent histological report was pPNET of the ovary, and this was validated by immunostaining, reverse transcriptase polymerase chain reaction, and karyotyping. The differential diagnosis of small round cell tumors of the ovary includes pPNET/ES, granulosa cell tumor, small cell tumor of a hypercalcemic type, and intra-abdominal desmoplastic small cell tumor.¹⁶

Immunohistochemistry can be used to detect FLI-1 in the gene fusion product of pPNET/ES. The expression of the MIC2 gene produces an antigen, MIC2, which consistently identifies both ES and pPNETs. By contrast, central nervous system PNETs and neuroblastomas uniformly lack expression of MIC2. Furthermore, pPNETs typically coexpress CD99 and vimentin. Other nonspecific markers include S-100, neuron-specific enolase, CD75, and synaptophysin.^{9,17} Granulosa cell tumors are constantly positive with α -inhibin and calretinin and partially reactive with CD56, CD99, CD2-40, and low-molecular-weight keratin. Melan-A, CD10, and EMA are negative.¹⁸

Ovarian small cell carcinomas of the hypercalcemic type are positive for EMA, cytokeratin antibodies, N terminus of Wilms' tumor suppressor protein 1 (WT1), calretinin, and CD1. Parathyroid hormone-related protein is partially reactive and may be the explanation for the hypercalcemia in these cases. Desmin, S100, and α -inhibin are constantly negative.¹⁶ Ovarian small cell tumors of a pulmonary type are positive for cytokeratin antibodies, EMA, and neuroendocrine markers.¹⁹

Intra-abdominal desmoplastic small round cell tumors are characterized by immunoreactivity with a variety of epithelial neural and mesenchymal markers. Desmin positivity is especially common, usually with a globular paranuclear pattern, and many cases exhibit nuclear positivity with the C terminus of WT1, in contrast to ovarian small cell tumors of the hypercalcemic type, which exhibit nuclear positivity with antibodies against the N terminus. Intra-abdominal desmoplastic small round cell tumors are usually positive for cytokeratin antibodies; other markers that are commonly positive include EMA, vimentin, neuron-specific enolase, CD57 (B3GAT1 (CD57) beta-1,3-glucuronyltransferase 1 (glucuronosyltransferase P), CD15 (FUT4 (CD15) fucosyltransferase 4 (alpha (1,3) fucosyltransferase, myeloid-specific), MOC-31 (a cell-membrane glycoprotein present on the surface of epithelial cells), and Ber-EP4 (a Mr 34,000 human epithelium-specific surface glycoprotein: a

Table 1

Peripheral primitive neuroectodermal tumor of the ovary.

| Authors | Age (y) | FIGO stage | Treatment | C/T regimen | Complications | Follow-up |
|-------------------------------|---------|-----------------|--|-------------------------------|---|---|
| Kawauchi et al ⁹ | 29 | II ^a | TAH + BSO + omentectomy + PALA | NDA ^b | NDA | 11 mo DOD |
| Chow et al ¹⁰ | 13 | IV | Debulking C/T 2 nd debulking surgery | BEP VIP EPDC | NDA | 17 mo DOD |
| Demirtas et al ^{8,c} | 25 | IC | LSO + omentectomy + PLA 2 nd look laparotomy | BEP VIP | Pelvic abscess after 2 nd look laparotomy + VIP | 2 y NED 2 successive pregnancies |
| Kim et al ¹¹ | 18 | IIIC | RSO + omentectomy + PLA + PALA R/T | TP VACA | Bowel obstruction | 10 mo DOD |
| Ateser et al ¹² | 28 | IV | TAH + LSO + omentectomy R/T | VDC at GA 30 wk DAC EIP | Neutropenia, placental metastasis | 13 mo DOD |
| Huang et al ^d | 28 | IA | LSO + omentectomy + left PLA + appendectomy) | VDC | | 28 mo NED |

A = actinomycin-D; B = bleomycin; BEP = bleomycin, etoposide, cisplatin; BSO = bilateral salpingo-oophorectomy; C = cyclophosphamide; C/T = chemotherapy; D = doxorubicin; DAC = doxorubicin, cyclophosphamide, docetaxel; DOD = died of disease; E = etoposide; EIP = ifosfamide, vinblastine, cisplatin; EPDC = etoposide, cisplatin, doxorubicin, cyclophosphamide; FIGO = International Federation of Obstetrics and Gynecology; GA = gestational age; I = ifosfamide; IC = in FIGO stage IC; LSO = left salpingo-oophorectomy; NDA = no data available; NED = no evidence of disease; P = cisplatin; PALA = para-aortic lymphadenectomy; PLA = pelvic lymphadenectomy; RSO = right salpingo-oophorectomy; R/T = radiotherapy; T = paclitaxel; TAH = total abdominal hysterectomy; TP = paclitaxel, cisplatin; V = vinblastine; VACA = vincristine, actinomycin, cyclophosphamide, doxorubicin; VDC = vincristine, doxorubicin, cyclophosphamide; VIP = vincristine, ifosfamide, cisplatin.

^a Tumor nodules on pelvic floor.

^b Regimens for common ovarian carcinoma, malignant germ cell tumor, or small cell carcinoma.

^c No available immunostaining or karyotype report.

^d Current case: ovarian tumor with torsion.

monoclonal antibody that recognizes 34-kDa and 39-kDa non-covalently linked glycopolypeptides expressed by most human epithelial cells and carcinomas).²⁰

In addition to their cytogenetic and immunohistochemical similarities, the pPNET/ESs share important clinical features and should be treated similarly.²¹ Fewer than 25% of patients have overt metastasis at the time of diagnosis, therefore, the relapse rate could be 80–90% in patients undergoing local therapy alone. It is suggested that the majority of patients have subclinical metastatic disease at the time of diagnosis, even in the absence of overt metastases.

pPNET/ESs are characterized by rapid growth and a high potential to recur, most commonly in the lungs, bones, and bone marrow.²² Despite multimodal treatment involving surgery, chemotherapy, or radiotherapy, patients with advanced disease show rapid dissemination (Table 1). Out of concern for the future fertility of our patient, fertility-sparing surgery was performed and adjuvant chemotherapy given, which has been accepted in the

management of many kinds of gynecological tract neoplasms and cancers.^{23–26} Demirtas et al⁸ have reported a patient that had two successive pregnancies after treatment of International Federation of Obstetrics and Gynecology (FIGO) stage IC pPNET of the ovary; the patient's reproductive function was preserved after fertility-sparing surgery and adjuvant chemotherapy. However, the follow-up time after treatment in these patients is short (only 2–3 years), including our current patient; therefore, the feasibility of fertility-sparing surgery in these pPNET/ES survivors needs confirmation, because this situation is similar to other conservative treatment for other gynecological tract cancers.^{24,27} Current standard chemotherapy for nonmetastatic pPNET/ES includes vincristine, doxorubicin, and cyclophosphamide alternating with ifosfamide and etoposide.²⁸ Some chemotherapeutic agents, including trabectedin (ecteinascidin 743, or ET-743) and palifosfamide (ZIO-201) for the treatment of sarcoma²⁹ might also be useful in cases of pPNET/ES; especially for those patients who have failed or are not candidates for anthracycline-based or ifosfamide-based chemotherapy.³⁰ Trabectedin, a chemotherapeutic agent originally derived from a marine tunicate, binds to the minor groove of DNA affecting transcription and inducing the formation of DNA double-strand breaks, and cells in the G1 phase of the cell cycle are particularly sensitive to trabectedin.²⁹ Trabectedin is generally well tolerated, but some patients after treatment may develop severe myelosuppression, with prolonged and severe neutropenia and thrombocytopenia, and hepatic toxicity.²⁹ Palifosfamide is a stabilized formation of isophosphoramide mustard (the active metabolite of ifosfamide) that appears to be active in sarcomas and better tolerated than ifosfamide, because palifosfamide has antitumor activity comparable or superior to that of ifosfamide, and does not display the nephrotoxic effects associated with ifosfamide.³¹

Adjuvant radiotherapy is indicated for patients undergoing surgery if the surgical margins are inadequate, although effective chemotherapy also reduces the risk of local failure in such patients.³²

Although the majority of pPNET/ES survivors have some late effects of therapy, in terms of employment, marital status, fertility, and functional status, secondary myelodysplasia and



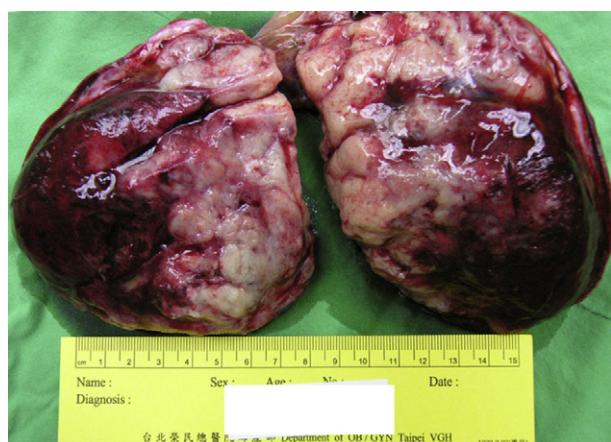

Fig. 3. The ovarian tumor was well demarcated and well encapsulated. The cut surface was solid with focal necrosis, hemorrhage, and cystic change.

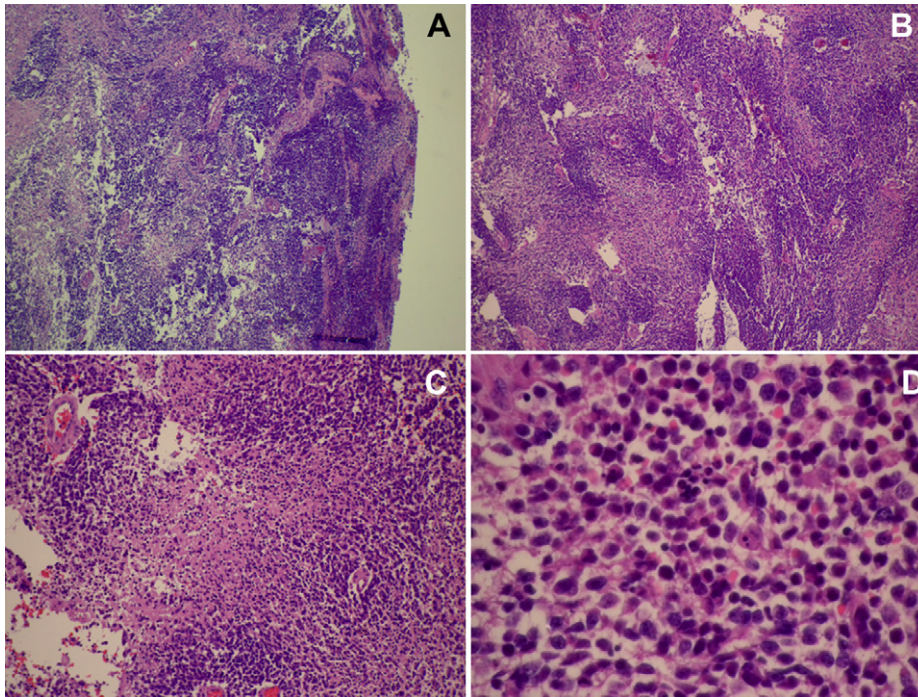

Fig. 4. Tumor cells grew in a solid sheet pattern with intervening edematous stroma and showed vascular invasion and focal necrosis (A–C). Tumor cells were small, round and with less cytoplasm with indistinct cell boundaries; rosettoïd features are present (D). (A, 100 \times ; B and C, 200 \times ; D, 400 \times ; hematoxylin and eosin stain).

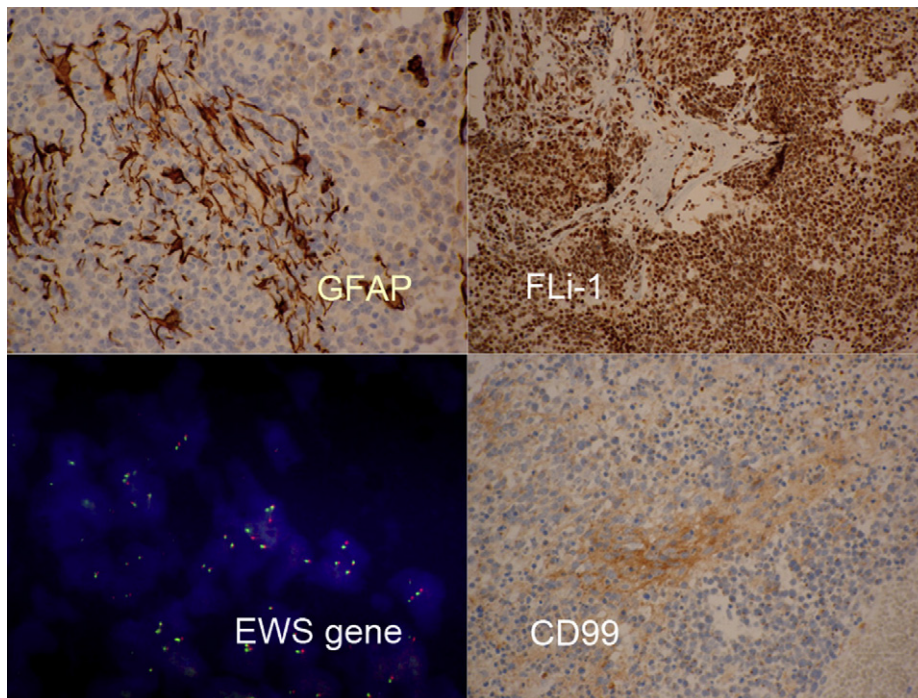

Fig. 5. Immunohistochemical staining. Positive glial fibrillary acidic protein expression revealed more differentiation from small primitive cells. Positive CD-99 (MIC-2) was expressed in the cytoplasm. Friend leukemia integration (FLI)-1 is expressed within the nuclei of the tumor cells. EWS gene translocation was demonstrated by fluorescence *in situ* hybridization, but not frequently.

acute myeloblastic leukemia occur in only 1–2% of survivors.^{33,34} Furthermore, Kuttusch et al³⁵ have reported that 20% of patients who received radiotherapy doses >60 Gy developed secondary malignancies, compared with only 5% of those who received 48–60 Gy. Those treated with <48 Gy had no additional risk of second malignancies. Although the appropriate duration of follow-up is unknown, the vast majority of recurrences are observed within 10 years. It is suggested that positron emission

tomography/CT may have great utility in monitoring the response to chemotherapy and/or radiotherapy, and in the postoperative evaluation of recurrence.³⁶

Acknowledgments

This work was supported in part by grants from Taipei Veterans General Hospital (V99C1-085, V100C-054, V101C1-128, V101E4-

004, V101E5-006), the TVGH-NTUH Joint Research Program (96VN-008, 97VN-012, 98VN-015), Veterans General Hospitals University System of Taiwan Joint Research Program (VGHUST99-G4), and the National Science Council (NSC 99-2314-B-010-009-MY3), Taiwan.

References

- Grier HE. The Ewing family of tumors. Ewing's sarcoma and primitive neuroectodermal tumors. *Ped Clin North Am.* 1997;44:991–1004.
- Askin FB, Rosai J, Sibley RK, Dehner LP, McAlister WH. Malignant small cell tumor of the thoracopulmonary region in childhood: a distinctive clinicopathologic entity of uncertain histogenesis. *Cancer.* 1979;43:2438–2451.
- Dehner LP. Primitive neuroectodermal tumor and Ewing's sarcoma. *Am J Surg Pathol.* 1993;17:1–13.
- Delattre O, Zucman J, Plougastel B, et al. Gene fusion with an ETS DNA-binding domain caused by chromosome translocation in human tumours. *Nature.* 1992;359:162–165.
- Zucman J, Delattre O, Desmazes C, et al. Cloning and characterization of the Ewing's sarcoma and peripheral neuroepithelioma t(11;22) translocation breakpoints. *Genes Chromosomes Cancer.* 1992;5:271–277.
- Applebaum MA, Worch J, Matthay KK, et al. Clinical features and outcomes in patients with extraskeletal Ewing sarcoma. *Cancer.* 2011;117:3027–3032.
- Li X, Zhang W, Song T, Sun C, Shen Y. Primitive neuroectodermal tumor arising in the abdominopelvic region: CT features and pathology characteristics. *Abd Imag.* 2011;36:590–595.
- Demirtas E, Guven S, Guven ES, Baykal C, Ayhan A. Two successful spontaneous pregnancies in a patient with a primary primitive neuroectodermal tumor of the ovary. *Fertil Steril.* 2004;81:679–681.
- Kawauchi S, Fukuda T, Miyamoto S, et al. Peripheral primitive neuroectodermal tumor of the ovary confirmed by CD99 immunostaining, karyotypic analysis, and RT-PCR for EWS/FLI-1 chimeric mRNA. *Am J Surg Pathol.* 1998;22:1417–1422.
- Chow SN, Lin MC, Shen J, Wang S, Jong YJ, Chien CH. Analysis of chromosome abnormalities by comparative genomic hybridization in malignant peripheral primitive neuroectodermal tumor of the ovary. *Gynecol Oncol.* 2004;92:752–760.
- Kim KJ, Jang BW, Lee SK, Kim BK, Nam SL. A case of peripheral primitive neuroectodermal tumor of the ovary. *Int J Gynaecol Cancer.* 2004;14:370–372.
- Ateser G, Yildiz O, Leblebici C, et al. Metastatic primitive neuroectodermal tumor of the ovary in pregnancy. *Int J Gynaecol Cancer.* 2007;17:266–269.
- Dehner LP. Peripheral and central primitive neuroectodermal tumors. A nosologic concept seeking a consensus. *Arch Path Lab Med.* 1986;110:997–1005.
- Kleinman GM, Young RH, Scully RE. Primary neuroectodermal tumors of the ovary. A report of 25 cases. *Am J Surg Pathol.* 1993;17:764–778.
- Lee WL, Yuan CC, Lai CR, Wang PH. Hemoperitoneum is an initial presentation of recurrent granulosa cell tumors of the ovary. *Jpn J Clin Oncol.* 1999;29:509–512.
- McCluggage WG, Oliva E, Connolly LE, McBride HA, Young RH. An immunohistochemical analysis of ovarian small cell carcinoma of hypercalcemic type. *Int J Gynecol Pathol.* 2004;23:330–336.
- Folpe AL, Hill CE, Parham DM, O'Shea PA, Weiss SW. Immunohistochemical detection of FLI-1 protein expression: a study of 132 round cell tumors with emphasis on CD99-positive mimics of Ewing's sarcoma/primitive neuroectodermal tumor. *Am J Surg Pathol.* 2000;24:1657–1662.
- Nofech-Mozes S, Ismail N, Dube V, et al. Immunohistochemical characterization of primary and recurrent adult granulosa cell tumors. *Int J Gynecol Pathol.* 2012;31:80–90.
- Eichhorn JH, Young RH, Scully RE. Primary ovarian small cell carcinoma of pulmonary type. A clinicopathologic, immunohistologic, and flow cytometric analysis of 11 cases. *Am J Surg Pathol.* 1992;16:926–938.
- Ordóñez NG. Desmoplastic small round cell tumor: II: an ultrastructural and immunohistochemical study with emphasis on new immunohistochemical markers. *Am J Surg Pathol.* 1998;22:1314–1327.
- Castex MP, Rubie H, Stevens MC, et al. Extrasosseous localized ewing tumors: improved outcome with anthracyclines – the French society of pediatric oncology and international society of pediatric oncology. *J Clin Oncol.* 2007;25:1176–1182.
- Iwamoto Y. Diagnosis and treatment of Ewing's sarcoma. *Jpn J Clin Oncol.* 2007;37:79–89.
- Chang YW, Chao KC, Sung PL, Li WH, Wang PH. Fertility preservation with treatment of endodermal sinus tumor of the ovary. *J Chin Med Assoc.* 2013;76:112–114.
- Lee WL, Lee FK, Su WH, et al. Hormone therapy for younger patients with endometrial cancer. *Taiwan J Obstet Gynecol.* 2012;51:495–505.
- Huang BS, Seow KM, Tsui KH, Huang CY, Lu YF, Wang PH. Fertility outcome of infertile women with adenomyosis treated with the combination of a conservative microsurgical technique and GnRH-agonist: long-term follow-up in a series of nine patients. *Taiwan J Obstet Gynecol.* 2012;51:212–216.
- Tsui KH, Wang PH. Borderline ovarian tumor and future fertility. *J Chin Med Assoc.* 2011;74:241–242.
- Wang PH, Horng HC, Chen YJ. Is it possible to use laparoscopy to finish cystectomy for big ovarian cysts? *Gynecol Minimal Invas Ther.* 2013;2:1–2.
- Grier HE, Krailo MD, Tarbell NJ, et al. Addition of ifosfamide and etoposide to standard chemotherapy for Ewing's sarcoma and primitive neuroectodermal tumor of bone. *New Engl J Med.* 2003;348:694–701.
- D'Adamo DR. Appraising the current role of chemotherapy for the treatment of sarcoma. *Semin Oncol.* 2011;38:S19–S29.
- Casali PG, Sanfilippo R, D'Incalci G. Trabectedin therapy for sarcomas. *Curr Opin Oncol.* 2010;22:342–346.
- Jung S, Kasper B. Palifosfamide, a bifunctional alkylator for the treatment of sarcoma. *IDrug.* 2012;13:38–48.
- Nesbit Jr ME, Gehan EA, Burgert Jr EO, et al. Multimodal therapy for the management of primary, nonmetastatic Ewing's sarcoma of bone: a long-term follow-up of the First Intergroup study. *J Clin Oncol.* 1990;8:1664–1674.
- Novakovic B, Fears TR, Horowitz ME, Tucker MA, Wexler LH. Late effects of therapy in survivors of Ewing's sarcoma family tumors. *J Ped Hematol Oncol.* 1997;19:220–225.
- Bhatia S, Krailo MD, Chen Z, et al. Therapy-related myelodysplasia and acute myeloid leukemia after Ewing sarcoma and primitive neuroectodermal tumor of bone: a report from the Children's Oncology Group. *Blood.* 2007;109:46–51.
- Kuttesch Jr JF, Wexler LH, Marcus RB, et al. Second malignancies after Ewing's sarcoma: radiation dose-dependency of secondary sarcomas. *J Clin Oncol.* 1996;14:2818–2825.
- Hawkins DS, Schuetze SM, Butrynski JE, et al. [18F]Fluorodeoxyglucose positron emission tomography predicts outcome for Ewing sarcoma family of tumors. *J Clin Oncol.* 2005;23:8828–8834.