

A cyst in a stone?

K-L Liu¹, K-H Huang² and W-C Lin³

¹Department of Medical Imaging, National Taiwan University Hospital and National Taiwan University College of Medicine, Taipei, Taiwan;

²Department of Urology, National Taiwan University Hospital and National Taiwan University College of Medicine, Taipei, Taiwan; and ³Department of Pathology, National Taiwan University Hospital and National Taiwan University College of Medicine, Taipei, Taiwan

Correspondence: K-L Liu, Department of Medical Imaging, National Taiwan University Hospital, No. 7 Chung-Shan South Road, Taipei 100, Taiwan. E-mail: wgl@ntumc.org

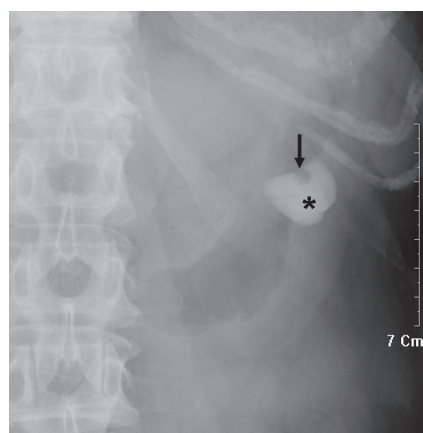

Figure 1 | Radiopacity at the lateral aspect of the left renal shadow (asterisk) containing a round, negative filling defect (arrow).

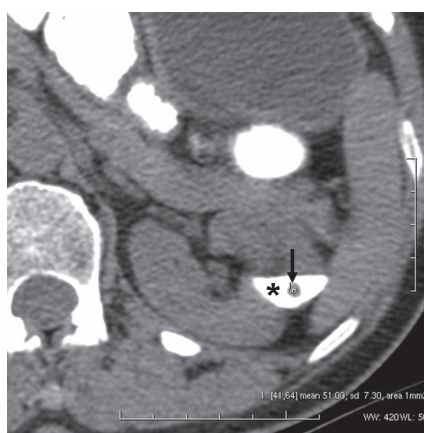

Figure 2 | Non-enhanced abdominal computed tomography scan revealing a polypoid nodule (arrow) (the filling defect seen on the radiograph) embedded in the milk of calcium (asterisk) within a sealed calyceal diverticulum.



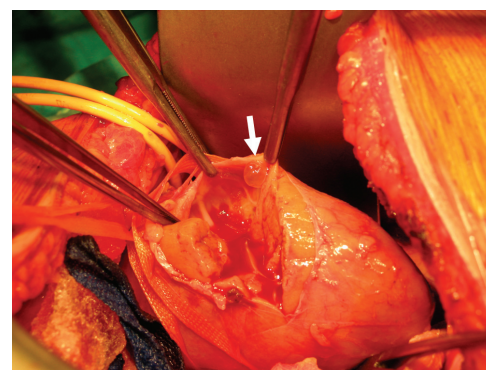

Figure 3 | Intraoperative photograph reveals a small cyst (arrow) at the wall of the calyceal diverticulum.

An abdominal radiography of a 58-year-old woman for the lumbar spine revealed a large calcified structure in the left renal area, containing a small, round filling defect at the superior aspect (Figure 1). The stone did not communicate with the renal calyces in a subsequent intravenous urography study. A calyceal diverticulum with stone impaction was considered. For further evaluation of the filling defect, non-enhanced abdominal computed tomography scanning showed a 2.6 cm calyceal diverticulum in the lateral aspect of the left kidney with a fluid-fluid level due to the milk of calcium. A small polypoid nodule (the filling defect seen on plain films) embedded in the milk of cal-

cium was discernible and was clearest in the wide window level (Figure 2). Partial nephrectomy was planned, given the clinical impression of cystic renal-cell carcinoma due to enhancement of this intramural nodule after contrast-medium administration. During surgery, toothpaste-like milk of calcium in a sealed calyceal diverticulum was confirmed. Further, the filling defect turned out to be a small cyst at the lateral wall of the diverticulum (Figure 3). The pathology confirmed a simple cyst without evidence of malignancy. The finding of gas-containing calculi is usually associated with infection. A cyst in a calyceal diverticulum filled with milk of calcium has a similar appearance.