



Disponible en ligne sur [www.sciencedirect.com](http://www.sciencedirect.com)



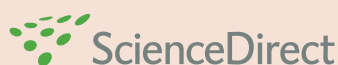

## IMAGE

# Unusual cause of acute coronary syndrome

Une cause inhabituelle de syndrome coronaire aigu

David Montaigne<sup>a</sup>, Georges Fayad<sup>a</sup>,  
Pierre Vladimir Ennezat<sup>b,\*</sup>

<sup>a</sup> Intensive Care Unit and Department of cardiac surgery, centre hospitalier régional et universitaire de Lille, boulevard Pr-Leclercq, 59037 Lille cedex, France

<sup>b</sup> Pathology laboratory (DA), EA 2693, faculté de médecine, université de Lille-II, Lille, France

Received 19 April 2008; received in revised form 19 May 2008; accepted 28 May 2008

Available online 20 August 2008

### KEYWORDS

Spondylarthropathy;  
Acute coronary  
syndrome

### MOTS CLÉS

Spondylarthropathie ;  
Syndrome coronaire  
aigu ;  
Insuffisance aortique

A 55-year-old man with a history of cutaneous psoriasis was admitted to the intensive care unit for chest pain. He had no history of cardiovascular disease. His blood pressure was 135/45 mmHg and his heart rate was 75 beats/min. Physical examination revealed diastolic murmur but normal body temperature.

An electrocardiogram showed type one atrioventricular block associated with T-wave inversion in the anterior leads (Fig. 1). Bedside transthoracic echocardiography showed anterior wall akinesis and severe aortic valve regurgitation. The aortic root and annulus were dilated and the three cusps were slightly thickened and retracted, forming a central regurgitant jet. Cardiac troponin I concentration was increased, at 10 ng/mL. Other laboratory tests were normal. Computed tomography (CT) scan showed no sign of aortic dissection but a 50 mm aneurysm of the sinus of Valsalva with increased vascular wall thickness (Fig. 2). No significant coronary stenosis was detected on angiography or CT scan.

During Bentall aortic reconstruction, coronary bypass graft was performed because of the macroscopic narrowing and inflammatory aspect of the left coronary ostium. Pathology confirmed aortitis showing adventitial nodular lymphoid infiltration (arrows on Fig. 3) and diffuse lymphocytes in the media. A complementary diagnostic procedure showed HLA-B27 gene and radiographic sacroiliitis (Fig. 4).

## Comment

If atrioventricular block is common, acute coronary syndrome is an exceedingly rare presentation of spondylarthropathy. Multiple factors could account for the features of myocardial ischaemia including aortic regurgitation, inflammatory narrowing of the coronary ostia and eventual microvascular dysfunction.

\* Corresponding author.

E-mail address: [ennezat@yahoo.com](mailto:ennezat@yahoo.com) (P.V. Ennezat).



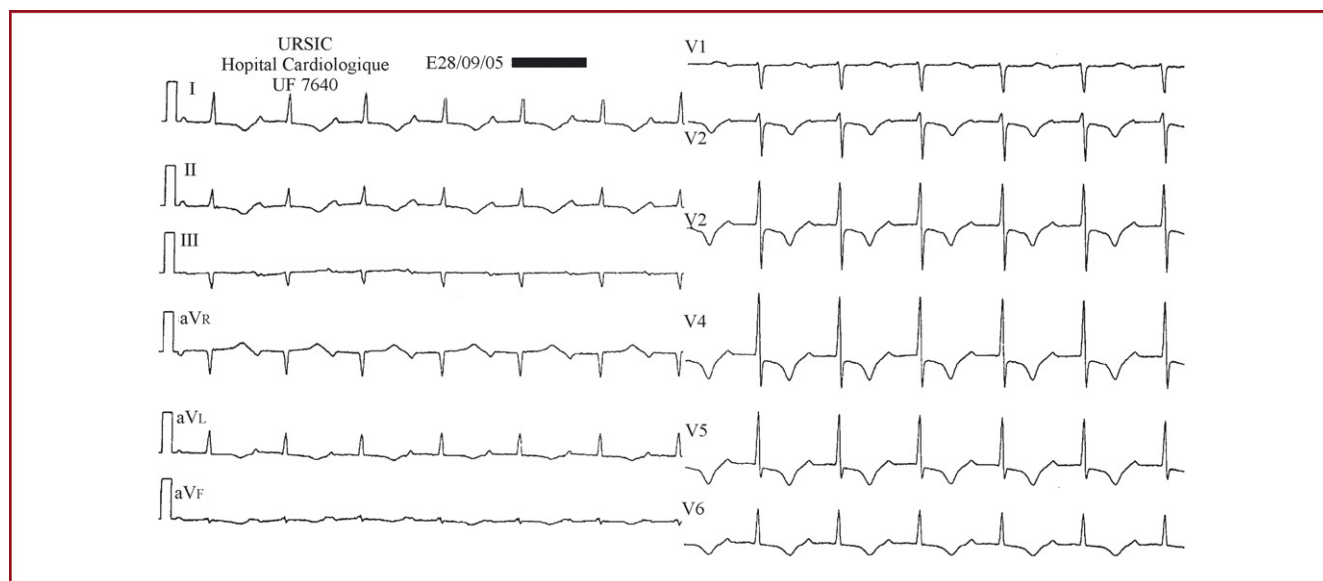

**Figure 1.** Electrocardiogram showing type-1 atrioventricular block associated with T-wave inversion in the anterior leads.



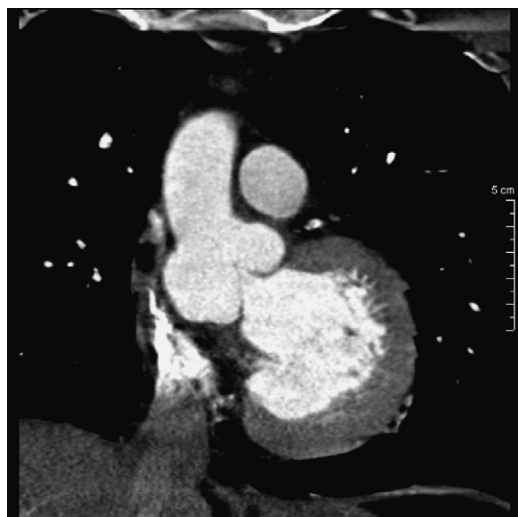

**Figure 2.** CT scan showing a 50mm aneurysm of the sinus of Valsalva with increased vascular wall thickness.



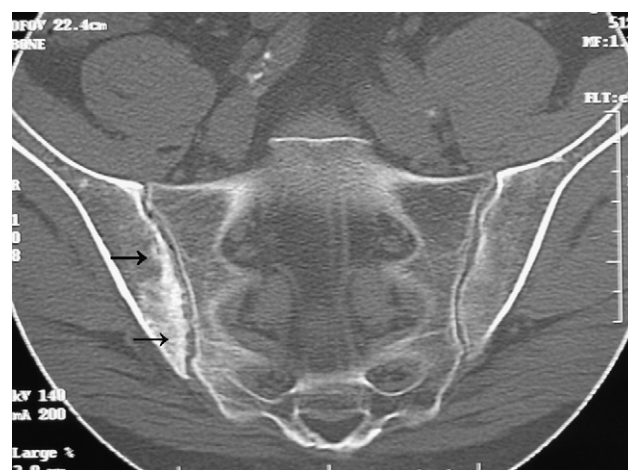

**Figure 4.** A complementary diagnostic procedure showed HLA-B27 gene and radiographic sacroiliitis.



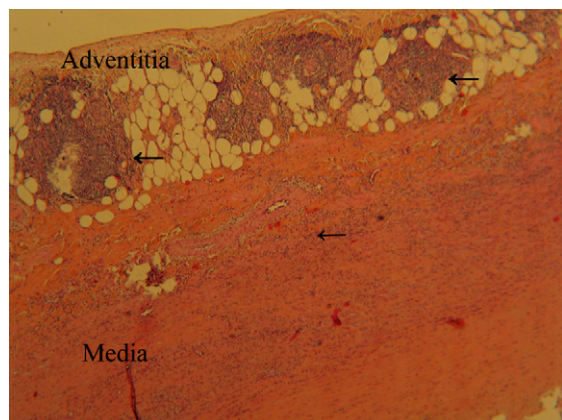

**Figure 3.** Histology showing aortitis with adventitial nodular lymphoid infiltration (arrows) and diffuse lymphocytes. Hemalun-Eosin-Safran stain ( $\times 25$ ).