



# Combined in situ hypothermic liver preservation and cardioplegia for resection of hepatoblastoma with intra-atrial extension in a 3 year old child



Julian Thalhammer<sup>a</sup>, Martina Fanna<sup>a</sup>, Régis Gaudin<sup>b</sup>, Claire Martinon-Siringo<sup>c</sup>, Laureline Berteloot<sup>d</sup>, Louise Galmiche-Rolland<sup>e</sup>, Isabelle Aerts<sup>f</sup>, Daniel Orbach<sup>f</sup>, Carmen Capito<sup>a</sup>, Christophe Chardot<sup>a,\*</sup>

<sup>a</sup> Pediatric Surgery, Hôpital Necker – enfants malades, 149 rue de Sèvres, 75015 Paris, France

<sup>b</sup> Cardiac Surgery, Hôpital Necker – enfants malades, 149 rue de Sèvres, 75015 Paris, France

<sup>c</sup> Anesthesiology, Hôpital Necker – enfants malades, 149 rue de Sèvres, 75015 Paris, France

<sup>d</sup> Radiology, Hôpital Necker – enfants malades, 149 rue de Sèvres, 75015 Paris, France

<sup>e</sup> Pathology, Hôpital Necker – enfants malades, 149 rue de Sèvres, 75015 Paris, France

<sup>f</sup> Pediatric Adolescent Young Adult Oncology Department, Institut Curie, 26 rue d'Ulm, 75005 Paris, France

## ARTICLE INFO

### Article history:

Received 29 April 2016

Received in revised form

29 June 2016

Accepted 2 July 2016

### Key words:

Hepatoblastoma

Intra-atrial tumor extension

In situ hypothermic liver preservation

## ABSTRACT

Cure of hepatoblastoma requires complete macro- and microscopic resection of the tumor, without tumor rupture. In case of hepatoblastoma with intra-atrial tumor extension (ITE), “en bloc” resection of the hepatic tumor and ITE, with minimal risk of postoperative liver failure, constitutes a surgical challenge. We report on a 3 year old child with hepatoblastoma of the right liver lobe, and ITE through the upper Inferior Vena Cava. Initial chemotherapy (SIOPEL IV HR) induced good response, but tumor persisted inside the right atrium with tight adhesions to the cardiac wall. “En bloc” right extended hepatectomy and removal of the ITE with reconstruction of the atrial and caval wall with autologous pericardial patch was performed under normothermic extracorporeal circulation and cardioplegia, combined with in situ hypothermic liver preservation of the remaining left liver. Complete tumor resection was achieved without tumor rupture. Postoperative liver function was immediately good and adjuvant chemotherapy was resumed per protocol. Eleven months after the end of treatment the child is in complete tumor remission. In children with hepatic tumor and ITE, combination of normothermic extracorporeal circulation with cardioplegia and in situ hypothermic liver preservation allows “en bloc” extended hepatectomy and removal of ITE, with limited risk of postoperative liver failure.

© 2016 The Authors. Published by Elsevier Inc. This is an open access article under the CC BY-NC-ND license (<http://creativecommons.org/licenses/by-nc-nd/4.0/>).

The aim of surgery for hepatoblastoma (HB) is complete resection of the tumor without rupture. If the tumor has an intra-atrial tumor extension (ITE), combination of hepatobiliary and cardiac surgical techniques is needed. In case of extended hepatectomy leaving a small liver remnant, normothermic vascular exclusion exposes the patient to the risk of postoperative acute liver failure, which may lead to urgent liver transplantation (LT). To reduce this

risk and allow complex liver resections, three techniques of hypothermic liver preservation (HLP) have been described: in situ, ante situm and ex situ HLP.

The aim of this article is to report on our experience of “en bloc” resection of a large HB of the right liver with ITE in a 3-year-old child combining in situ HLP and cardioplegia under normothermic extracorporeal circulation (ECC).

## 1. Case report

### 1.1. Case presentation

A 32-month-old male was presented with abdominal pain and vomiting. Physical examination revealed a large abdominal mass. Imaging with Ultrasound-Doppler (US) and computed tomography

**Abbreviations:** AA, Ascending Aorta; CT, computed tomography; ECC, extracorporeal circulation; HB, hepatoblastoma; HLP, hypothermic liver preservation; ITE, intra-atrial tumor extension; IVC, Inferior Vena Cava; LT, liver transplantation; SIOPEL, International Childhood Liver Tumors Strategy Group of the SIOP; Société Internationale d'Oncologie Pédiatrique; SVC, Superior Vena Cava; US, ultrasound.

\* Corresponding author.

E-mail address: [christophe.chardot@aphp.fr](mailto:christophe.chardot@aphp.fr) (C. Chardot).

(CT) showed a large hepatic tumor of the right liver located in segments V, VI, VII and I measuring  $9.4 \times 9.0 \times 12.8$  cm, and a small satellite lesion of 1.2 cm diameter in segment V (Fig. 1). The main tumor extended into the right hepatic vein, the Inferior Vena Cava (IVC) and the right atrium, where its size was  $3.5 \times 3$  cm. Its left edge touched the median hepatic vein. Portal branches were free of tumor. There was no intraperitoneal rupture and no distant metastasis. Alpha-fetoprotein level was  $384\,000\ \mu\text{g/L}$ . Percutaneous ultrasound guided needle core biopsy confirmed the diagnosis of HB. Neither portal, nor central venous emboli were observed. The radiological staging was PRETEXT II V3 according to the International Childhood Liver Tumors Strategy Group (SIOPEL) staging [1]. The patient was treated according to the SIOPEL IV high risk protocol, using cisplatin and doxorubicin [2]. Due to good tumor response and poor tolerance to chemotherapy, the third preoperative cycle was skipped.

### 1.2. Situation at surgery and description of intervention

Eleven weeks after diagnosis CT showed a significant reduction of the main tumor with an estimated volumetric reduction of 90% (Fig. 1). Nevertheless, tumor persisted in the right atrium with tight contact and possible invasion of its posterior wall. Alpha-fetoprotein markedly decreased ( $168\ \mu\text{g/L}$  at day of surgery). The remaining liver free of tumor included segments II, III, left  $\frac{2}{3}$  of IV and left half of I, with left vessels. Its mass was estimated by CT volumetry between 200 and 250 g, representing 1.5–1.8% of the child's body mass.

The operation took place 13 weeks after diagnosis at the age of 35 months (weight 13.35 kg) and can be watched in Video 1. It was carried out through a median sternotomy, prolonged by an inverted T laparotomy. In situ HLP was prepared as follows (Fig. 2): 1) the inferior mesenteric vein was cannulated up to the splenomesenteric confluence; 2) the lower IVC was cannulated up to the renal veins; 3) the right branch of the portal vein was cut and a cannula was inserted in its proximal segment toward the left portal vein; 4) the infrahepatic IVC and the suprahepatic IVC were isolated. The hepatectomy started without vascular exclusion of the liver at the right border of the common trunk of the median and left hepatic veins, preserving the left  $\frac{2}{3}$  of segment IV, and progressed toward

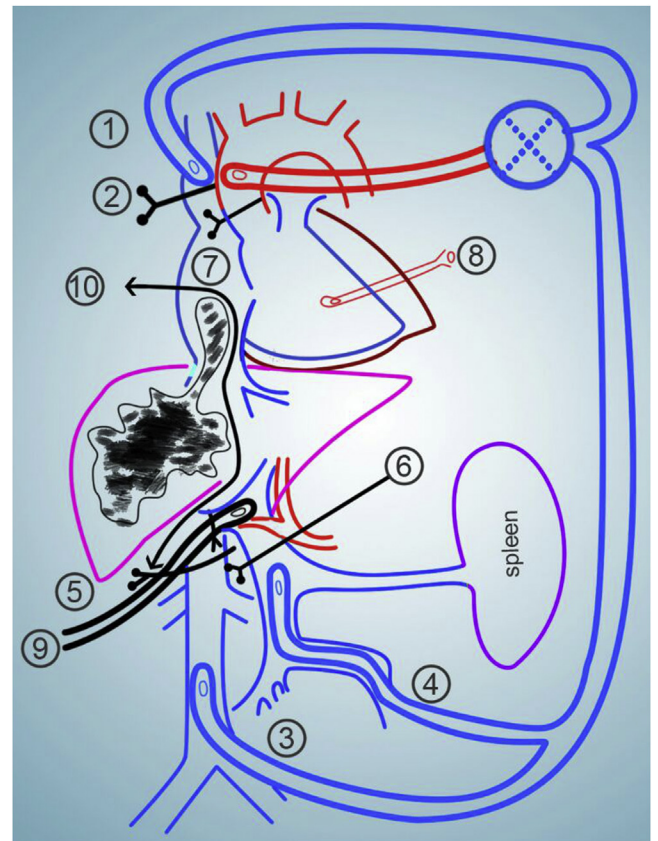

**Fig. 2.** Operation scheme. 1. SVC cannula, 2. SVC clamp, 3. IVC cannula, 4. Portomesenteric cannula, 5. Infra-hepatic suprarenal IVC clamp, 6. Hepatic pedicle clamp (Pringle's maneuver), 7. Right atrium opening for heart and liver remnant drainage, 8. Left atrium drainage cannula, 9. Portal cannula (through right portal stump) for in situ liver remnant perfusion of  $4^\circ\text{C}$  preservation solution, 10. "En bloc" hepatectomy and ITE resection line.

the origin of the right portal pedicle. The lower retrohepatic IVC was freed from the right liver, which remained attached only by the right hepatic vein and the ITE (Fig. 3). The superior vena cava (SVC)



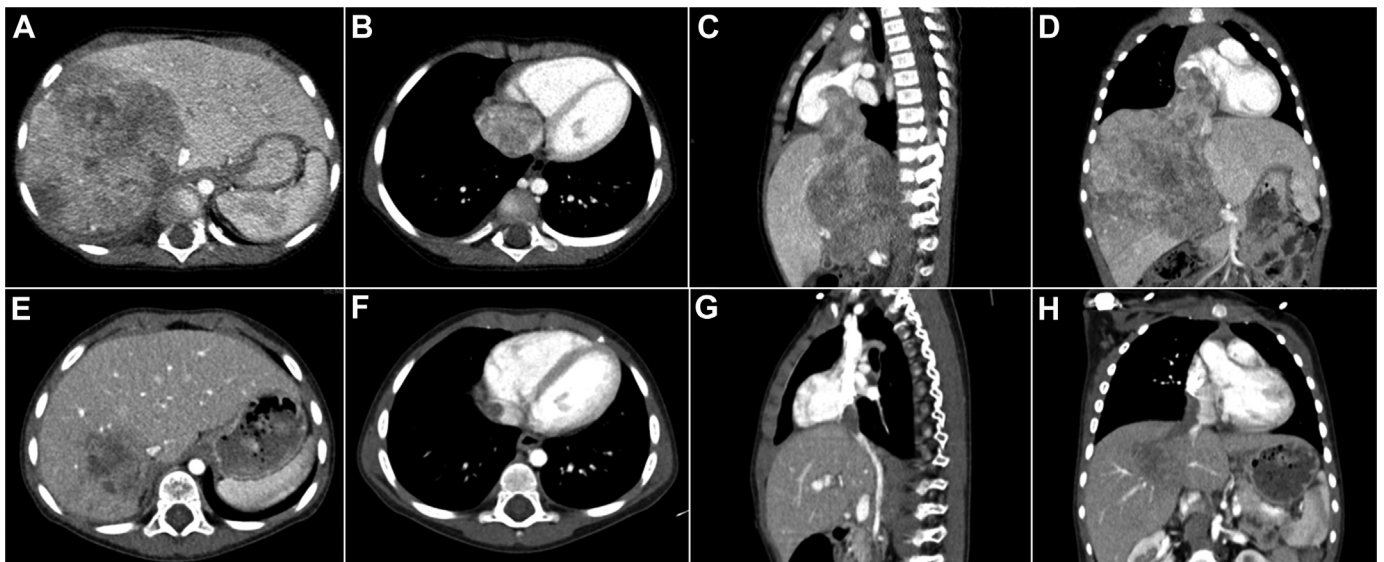

**Fig. 1.** Radiological presentation on injected CT of the tumor at diagnosis (A–D) and after 2 courses of chemotherapy (SIOPEL IV HR) at the time of surgery (E–H). Size at diagnosis was  $94 \times 90 \times 128$  mm for the main liver tumor and  $36 \times 28$  mm for the tumor in the right atrium; pre-operatively the main tumor was reduced to  $48 \times 40 \times 49$  mm and the tumoral extension to the IVC and the right atrium to  $11 \times 11 \times 27$  mm.



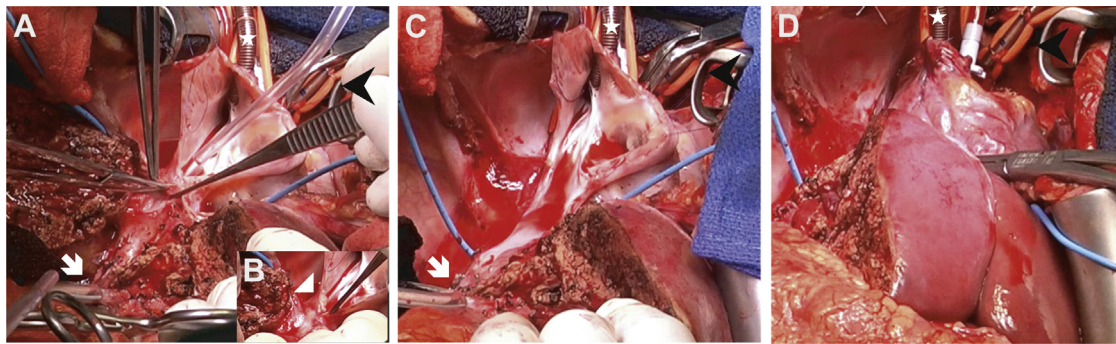

**Fig. 3.** Intraoperative views. A) The hepatectomy has been started without vascular exclusion, and the tumoral right liver remains attached only by the right hepatic vein and ITE. The heart was then arrested under cardioplegia and normothermic ECC: SVC cannula (star) and aortic cannula (black arrowhead). HLP was achieved by clamping the hepatic pedicle and infusion of 4 °C preservation solution through a cannula inserted in the right portal vein stump (white arrow). The atrium is opened for both cardiac and hepatic outflow drainage. B) Magnification of the intra-atrial tumor extension (white triangle) on a different view. C) The tumor has been resected “en bloc” with the ITE and the IVC and atrial vascular wall. D) The right atrium has been reconstructed with an autologous pericardial patch. The heart has been restarted, while the liver remains excluded with the newly reconstructed suprahepatic IVC clamped.

and the ascending aorta (AA) were cannulated to complete the installation for ECC. After insertion of a cannula in the AA for cardioplegia, the AA and the SVC were clamped, a cannula was inserted in the left atrium for drainage and cardioplegia was started. After cardiac arrest the diaphragm was opened longitudinally and total vascular exclusion of the liver was immediately carried out by: 1) clamping of the hepatic pedicle, 2) clamping of the suprarenal, infrahepatic IVC, 3) opening of the right atrium for drainage and 4) infusion of cold (4 °C) preservation solution (Custodiol®, EUSA Pharma, Germany) in the left liver via the right portal cannula. The drained fluid from the right atrium was not reused. As the ITE was tightly adherent to the posterior wall of the right atrium, it was resected “en bloc” with the IVC and ITE, and the hepatectomy was finalized (Fig. 3). There was no tumor rupture during the procedure and the margins were macroscopically free of tumor. An autologous pericardial patch was used to reconstruct the right atrium and the IVC (Fig. 3). The cold perfusion of the liver was stopped and the remaining left liver was flushed with 300 mL of cold (4 °C) 5% albumin. The newly reconstructed IVC was clamped below the diaphragm, and the heart was restarted, with the liver remnant still being under total vascular exclusion. The cardiac function was immediately good. The HLP perfusion cannula was removed of the right portal vein stump, and the liver remnant was reperfused by declamping the infrahepatic IVC, suprahepatic IVC and the hepatic pedicle. Reperfusion of the liver remnant was immediate and homogenous and the child was hemodynamically stable: the ECC was stopped and the remaining cannulas were removed. Heparin was antagonized with protamine. Two pericardial drains and a left thoracic drain were placed. Two pairs of electrodes were inserted on the right atrium and on the left ventricle for further stimulation, if needed. An immediate postoperative US showed normal vascular flows in the liver remnant.

Duration of ECC was 110 min, cardioplegia 53 min and liver remnant cold ischemia time was 66 min. Intraoperative blood products (including albumin) transfused represented 4.3 times patient's total blood volume. Additional fluids administered during the procedure represented 1.4 times patient's total blood volume. No vasopressors were needed.

### 1.3. Postoperative course

The postoperative (po) course was almost uneventful, apart from one recurrent episode of clostridium difficile colitis, and the child was discharged home on po day 20. Histological examination of the resected specimen showed complete macro- and microscopic

resection (R0). Forty percent of the tumor remnant was viable HB, whose histology was 95% fetal type, 4% embryonic and 1% of small undifferentiated cells. The ITE was sterilized by chemotherapy. One month after surgery chemotherapy was resumed as per SIOPEL IV high risk protocol [2]. Overall tolerance was good. Currently, 11 months after the end of treatment, and 14 months after surgery, the child is alive and well in complete tumor remission with normal liver function tests.

## 2. Discussion

### 2.1. Surgical challenges posed by hepatic tumors with ITE

HB is a malignant tumor whose cure needs surgery aiming at complete resection without tumor rupture [3–6]. As ITE of HB is rare, there is no consensus on surgical techniques to remove it. Goals of surgery must be “en bloc” resection of both tumoral liver and ITE without tumor rupture, and prevention of postoperative liver failure. In favorable cases, the ITE is not adherent to the vascular wall, and shrinks after pre-op chemotherapy: in such cases, the lower part of the right atrium can be clamped through the abdominal incision, and the intravascular tumor remnant can be extracted together with the main hepatic tumor after opening the IVC. In cases where the intra-atrial tumor remnant is large and/or adhesion or invasion of the atrial wall is suspected, opening the right atrium ± resection of the vascular wall seems to be the most cautious option to avoid tumor rupture and spillage, and allow complete (R0) resection: in such cases cardioplegia is needed.

### 2.2. Techniques used for hepatic tumors with ITE

In adults, Hepatocellular Carcinoma (HCC) can present with intravascular extension to the IVC and the right atrium [7]. Tumors with extension in the IVC can be safely resected with good long term results using varying degrees of vascular exclusion [8–10]. “En bloc” resection provides a clear survival benefit for adults with HCC [11,12]. In cases of ITE current recommendation is to start with hepatectomy and proceed as far as possible before cardiac surgery, in order to reduce the time of cardioplegia [11]. Since the upper IVC needs to be opened for such “en bloc” resection, the perfusion of the liver remnant needs to be interrupted temporarily, leading to the risk of ischemia-reperfusion injury. To reduce the risk of normothermic ischemic injury, a standard approach was cardioplegia combined with general hypothermia [13,14]. The general hypothermia can be as deep as 18 °C and combined with a



**Table 1**

Reported cases of hepatoblastoma with intra-atrial extension.

Study	Age, gender	Liver extension	Intraportal and/or extrahepatic tumor apart from ITE	Pre-op chemo	Type of resection	En bloc	Cold liver preservation	Follow up
<b>Patients who underwent hepatectomy with atrial resection or thrombectomy</b>								
Mestres et al., 1991 [32]	36, M	VI to VIII	No	3 cycles	Right hepatectomy with atrial resection	Yes	General hypothermia (20 °C) with circulatory arrest	Death po day 21 (probably pulmonary embolism)
Murakami et al., 1995 [33]	36, M	Local recurrence after right hepatectomy	No	Yes	Complementary resection with atrial resection	No	Cardiopulmonary bypass without liver preservation	Death 12 M post op, intracranial bleeding due to metastasis
Oldhafer et al., 2000 [16]	31, ?	I + IV to VIII	IVC, right renal vein, portal vein	3 cycles	Extended right hepatectomy with atrial resection	Presumably no: caval thrombectomy separately from the main tumor	General hypothermia (20 °C) with low-flow perfusion	Local recurrence; A&W, free of tumor, 10 months after second line treatment <sup>a</sup>
Wang et al., 2002 [34]	27, M	Right lobe	Lung Portal vein	yes	Not specified	?	?	Alive 24 M post op; no details available
Wang et al., 2002 [34]	17, M	Right + left multifocal	Lung portal vein	yes	Not specified	?	?	Death 28 M post op
Freely et al., 2010 [35]	11, F	I to IV	No	2 cycles	Left hepatectomy with atrial resection	Yes	Hypothermia (32 °C) with cardiopulmonary bypass	No follow up data available
Guérin et al., 2010 [36]	?	All	Lung	7 cycles	Liver transplant vascular thrombectomy without atrial resection <sup>b</sup>	Yes R1 resection <sup>b</sup>	Primary LT ECC without cardioplegia <sup>b</sup>	Lung recurrence; A & W, free of tumor, 8 years after second line treatment <sup>b</sup>
Lautz et al., 2011 [37]	8, F	PRETEXT IV P2V3 (central), POST-TEXT III P1V3 (central)	No	Yes	Non anatomical resection + atrial thrombectomy	Not specified R1 resection	Cardiopulmonary bypass without liver preservation	Liver ischemia Rescue LT (living donor); A&W, free of tumor, 11 M after LT
<b>Other cases of intra-atrial HB mentioned in literature</b>								
Sarper et al., 2006 [38]	10, ?	All segments multifocal	Portal vein	8 cycles	No resection	—	—	Alive 43 M post diagnosis with residual disease
Pepelassis et al., 2007 [39]	25, M	?	No	Yes	?	?	?	No follow-up data available; Shrinkage of ITE + reopening of IVC under chemotherapy
Kesik et al., 2009 [40]	18, M	Bifocal: right lobe + IV B PRETEXT IV	No	6 cycles	Only right hepatectomy as thrombus resolved	—	No	A&W, free of tumor 11 M after diagnosis
Huang et al., 2010 [41]	48, M	V to VIII (± IV ?)	Lung	2 cycles	—	—	—	Death by fungal meningitis related to Chemotherapy

? : unspecified

<sup>a</sup> Local tumor recurrence 6 and 11 months after initial surgery, above the right kidney and below the right diaphragm, treated by 2 further surgical resections, high dose chemotherapy with autologous stem cell transplantation, and local radiotherapy.<sup>b</sup> Personal communication with Dr. Florent Guérin: recurrent pulmonary metastasis resected 5 months after LT.

low-flow perfusion [15]. This technique was implemented by Oldhafer et al., in children [16]. Although general hypothermia is commonly used in children for surgery of congenital heart defects, it increases the risk of bleeding due to coagulopathy [17]. In case of hepatectomy with liver cut surface, bleeding may be a life threatening risk after unclamping the liver remnant. To circumvent both risks of normothermic liver ischemia and bleeding due to general hypothermia, in situ HLP has been described in adults [18,19].

### 2.3. Techniques to reduce the risk of postoperative liver failure

Postoperative liver failure may be due to: 1) insufficient mass of the liver remnant, 2) preexisting dysfunction of the liver parenchyma (for instance in cirrhotic patients), 3) ischemia-reperfusion injury during the surgical procedure. The “small for size syndrome” is a well-known complication after LT, when the graft/patient weight ratio is below 1% [20,21]. After in situ HLP, the liver remnant is in a similar situation to a liver graft after LT. In our patient the estimated liver remnant/patient weight ratio was 1.5–1–8%, which was considered to be adequate after in situ HLP, but dangerous after prolonged normothermic liver exclusion. Standard warm ischemia is normally achieved by hepatic pedicle clamping (Pringle's maneuver), which significantly reduces intraoperative hemorrhage [22]. However, in our patient cardiac surgery could have exceeded the standard maximum of 60 min, and thus putting the cardiac surgeon under pressure. For prolonged liver ischemia, Azoulay et al., showed better tolerance to ischemia by using in situ HLP compared to normothermic vascular exclusion [23].

### 2.4. Techniques for hypothermic liver preservation

Selective hypothermic perfusion of the liver has been described early in the history of liver surgery [24]. There are three main techniques of isolated (as opposed to systemic) hypothermic preservation of the liver: ex situ, ante situm and in situ techniques [25]. Pichlmayer described the method of ex vivo liver surgery, including total hepatectomy, ex situ preservation of the liver (as for a liver graft), complex partial hepatectomy, and re-implantation of the autograft [26]. This technique allows a maximal comfort for liver surgery (3D mobilization of the liver, no bleeding and reduced time pressure), but may have severe complications due to vascular and biliary reconstructions, especially the risk of hepatic artery thrombosis of the liver remnant [27,28]. Moreover, this technique is inappropriate, if the whole tumor cannot be removed by total hepatectomy alone: in case of ITE, the total hepatectomy would lead to transection of the tumor, which for HB would be equivalent to tumor rupture. In order to minimize complications of the ex situ technique, the “ante situm” approach was proposed, in which the hepatic pedicle is not transected and the liver is perfused with hypothermic solution in situ via the portal or arterial branch of the lobe that is resected in direction of the remaining liver, and drainage via the suprahepatic IVC, which is transected allowing high organ mobility [29]. However, this technique requires clamping of the suprahepatic IVC, and therefore cannot be used in case of atrial tumor extension. The third option is in situ hypothermic perfusion, in which there is no vascular transection, but only clamping of the supra- and infra-hepatic IVC. The liver is perfused as described in the ante situm technique and drained via an incision of the retrohepatic IVC. This technique can be combined with cardioplegia and atrial opening, which obviates the need of suprahepatic IVC clamping and allows “en bloc” resection of the hepatic tumor and its ITE. Based on their own experience and review of the literature Hoti et al., and Azoulay et al., favor in situ and ante situm

techniques, rather than ex situ surgery: in a review of their experience and published cases, 23/205 (11.2%) patients died after in situ and ante situm HLP and none was transplanted; after ex situ HLP 17/62 (27.4%) patients died, and 8 needed salvage LTs of whom 7 eventually died [30,31].

### 2.5. Review of literature for hepatoblastoma with ITE

The prognosis of HB with intra-atrial extension is dismal in our review of 12 published cases over the last 25 years, as shown in Table 1 [16,32–41]. Three patients did not undergo surgery: one died, two were alive with tumor at last follow-up and presumably died. Nine patients underwent surgery, four died and five (42% of the 12 reported cases) are alive in complete remission with a follow-up ranging from 10 months to 8 years: one after rescue LT for liver ischemia, two after local or metastatic recurrence requiring second line treatment, one after right hepatectomy alone (as ITE resolved under chemotherapy), and one with limited details available. These results compare poorly with current results of High Risk HBs: in the SIOPEL-4 trial [2] high risk patients had a 83% overall 3-year survival, and complete remission could be achieved in 46/62 patients (74%). This discrepancy between our reviews of published cases of HBs with ITE may be related to the continuous progress in the overall management of HB patients in the last decades, especially the improvement of risk-adapted chemotherapy regimens [2]. Noteworthy, however, in our review of the published HBs with ITE, complete resection without tumor rupture was reported in only 3/12 patients, including 1 whose ITE had resolved under chemotherapy.

## 3. Conclusion

In situ HLP combined with cardioplegia and normothermic ECC is a safe technique for surgery of hepatic tumors with ITE in children, enabling complete “en bloc” resection of the tumoral liver and the ITE, and reducing the risk of postoperative liver failure. It diminishes time pressure on both cardiac and hepatic surgical teams, and avoids the risks of general hypothermia.

### Conflict of interest statement

None declared.

### Funding

This research did not receive any specific grant from funding agencies in the public, commercial, or not-for-profit sectors.

### Acknowledgements

The authors thank Smail Beldjelalia for graphic design of Fig. 2.

### Appendix. Supplementary data

Supplementary data related to this article can be found at <http://dx.doi.org/10.1016/j.epsc.2016.07.001>.

## References

- [1] Roebuck DJ, Aronson D, Clapuyt P, Czauderna P, de Ville de Goyet J, Gauthier F, et al. 2005 PRETEXT: a revised staging system for primary malignant liver tumours of childhood developed by the SIOPEL group. *Pediatr Radiol* 2007; 37(2):123–32. quiz 249–50.
- [2] Zsiros J, Brugieres L, Brock P, Roebuck D, Maibach R, Zimmermann A, et al. Dose-dense cisplatin-based chemotherapy and surgery for children with high-risk hepatoblastoma (SIOPEL-4): a prospective, single-arm, feasibility study. *Lancet Oncol* 2013;14(9):834–42.

- [3] Meyers RL, Tiao G, de Ville de Goyet J, Superina R, Aronson DC. Hepatoblastoma state of the art: pre-treatment extent of disease, surgical resection guidelines and the role of liver transplantation. *Curr Opin Pediatr* 2014;26(1): 29–36.
- [4] Fuchs J, Seitz G, Handgretinger R, Warmann SW. Extended hepatic resection in advanced hepatoblastoma. *Front Biosci (Elite Ed)* 2012;4:462–9.
- [5] Tannuri ACA, Tannuri U, Gibelli NEM, Romão RLP. Surgical treatment of hepatic tumors in children: lessons learned from liver transplantation. *J Pediatr Surg* 2009;44(11):2083–7.
- [6] Czauderna P, Otte JB, Aronson DC, Gauthier F, Mackinlay G, Roebuck D, et al. Guidelines for surgical treatment of hepatoblastoma in the modern era – recommendations from the childhood liver tumour Strategy Group of the International Society of Paediatric Oncology (SIOPEL). *Eur J Cancer (Oxford, England: 1990)* 2005;41(7):1031–6.
- [7] Kato Y, Tanaka N, Kobayashi K, Ikeda T, Hattori N, Nonomura A. Growth of hepatocellular carcinoma into the right atrium. Report of five cases. *Ann Intern Med* 1983;99(4):472–4.
- [8] Hemming AW, Mekeel KL, Zendejas I, Kim RD, Sicklick JK, Reed AI. Resection of the liver and inferior vena cava for hepatic malignancy. *J Am Coll Surg* 2013; 217(1):115–24. discussion 24–5.
- [9] Mehrabi A, Fonouni H, Golriz M, Hofer S, Hafezi M, Rahbari NN, et al. Hypothermic ante situm resection in tumors of the hepatocaval confluence. *Digest Surg* 2011;28(2):100–8.
- [10] Nuzzo G, Giordano M, Giuliani F, Lopez-Ben S, Albiol M, Figueras J. Complex liver resection for hepatic tumours involving the inferior vena cava. *Eur J Surg Oncol J Eur Soc Surg Oncol Br Assoc Surg Oncol* 2011;37(11):921–7.
- [11] Wang Y, Yuan L, Ge R-I, Sun Y, Wei G. Survival benefit of surgical treatment for hepatocellular carcinoma with inferior vena cava/right atrium tumor thrombus: results of a retrospective cohort study. *Ann Surg Oncol* 2013;20(3): 914–22.
- [12] Inoue Y, Hayashi M, Katsumata T, Shibayama Y, Tanigawa N. Hepatocellular carcinoma with right atrial tumor thrombus: report of a case. *Surg Today* 2011;41(8):1122–9.
- [13] Wu CC, Hsieh S, Ho WM, Tang JS, Liu TJ, P'Eng FK. Surgical treatment for recurrent hepatocellular carcinoma with tumor thrombi in right atrium: using cardiopulmonary bypass and deep hypothermic circulatory arrest. *J Surg Oncol* 2000;74(3):227–31.
- [14] Sener SF, Winchester DJ, Votapka TV, McGuire MS, O'Connor B, Szokol JW. Continuing experience with liver resection and vena cava reconstruction using cardiopulmonary bypass and hypothermic circulatory arrest. *Am Surg* 2002;68(4):359–63. discussion 64.
- [15] Fabiani J-N, Raux M, Alsac J-M, Du Puymontbrun L, Bel A, Jouan J, et al. Deep hypothermia and low flow for surgery for abdominal or extraperitoneal tumors with cavoatrial extension. *Ann Thoracic Surg* 2013;95(6):2036–41.
- [16] Oldhafer KJ, Fuchs J, Steinhoff G, Mildenberger H. [Extended liver resection in small children under circulatory arrest and “low-flow” cardiopulmonary bypass]. *Der Chirurg; Zeitschrift für alle Gebiete der operativen Medizin* 2000; 71(6):692–5.
- [17] Mossad EB, Machado S, Apostolakis J. Bleeding following deep hypothermia and circulatory arrest in children. *Semin Cardiothoracic Vasc Anesth* 2007; 11(1):34–46.
- [18] Lin CC, Lin KH, Hung YJ, Chen YL. A novel technique for resection of huge right lobe hepatocellular carcinoma extending to the right atrium: in-situ cold perfusion of liver. *Hepato-gastroenterology* 2014;61(134):1677–9.
- [19] Miles LF, Hu R, Jones RM, Carson S, McCall PR. Inferior vena cava resection and hemihepatectomy for leiomyosarcoma, utilizing cardiopulmonary bypass, in situ hepatic perfusion, and distal hypothermic circulatory arrest. *J Cardiothoracic Vasc Anesth* 2016;30(1):169–75.
- [20] Tucker ON, Heaton N. The ‘small for size’ liver syndrome. *Curr Opin Crit Care* 2005;11(2):150–5.
- [21] Golriz M, Majlesara A, El Sakka S, Ashrafi M, Arwin J, Fard N, et al. Small for size and flow (SFSF) syndrome: an alternative description for post-hepatectomy liver failure. *Clin Res Hepatol Gastroenterol* 2016;40(3):267–75.
- [22] Pringle JHV. Notes on the arrest of hepatic hemorrhage due to trauma. *Ann Surg* 1908;48(4):541–9.
- [23] Azoulay D, Eshkenazy R, Andreani P, Castaing D, Adam R, Ichai P, et al. In situ hypothermic perfusion of the liver versus standard total vascular exclusion for complex liver resection. *Ann Surg* 2005;241(2):277–85.
- [24] Fortner JG, Shiu MH, Kinne DW, Kim DK, Castro EB, Watson RC, et al. Major hepatic resection using vascular isolation and hypothermic perfusion. *Ann Surg* 1974;180(4):644–52.
- [25] Raab R, Schlitt HJ, Oldhafer KJ, Bornscheuer A, Lang H, Pichlmayr R. Ex-vivo resection techniques in tissue-preserving surgery for liver malignancies. *Langenbeck's Arch Surg/Deutsche Gesellschaft für Chirurgie* 2000;385(3): 179–84.
- [26] Pichlmayr R, Grosse H, Hauss J, Gubernatis G, Lamesch P, Bretschneider HJ. Technique and preliminary results of extracorporeal liver surgery (bench procedure) and of surgery on the in situ perfused liver. *Br J Surg* 1990;77(1): 21–6.
- [27] Oldhafer KJ, Lang H, Schlitt HJ, Hauss J, Raab R, Klempnauer J, et al. Long-term experience after ex situ liver surgery. *Surgery* 2000;127(5):520–7.
- [28] Oldhafer KJ, Lang H, Malago M, Testa G, Broelsch CE. [Ex situ resection and resection of the in situ perfused liver: are there still indications?]. *Der Chirurg; Zeitschrift für alle Gebiete der operativen Medizin* 2001;72(2):131–7.
- [29] Hannoun T, Borie D, Balladur P, Delva E, Masini JP, Levy E, et al. [Ex situ-in vivo hepatic resection. Technique and initial results]. *Chirurgie; memoires de l'Academie de chirurgie* 1992;118(5):292–6. discussion 6–7.
- [30] Hoti E, Salloum C, Azoulay D. Hepatic resection with in situ hypothermic perfusion is superior to other resection techniques. *Digest Surg* 2011;28(2): 94–9.
- [31] Azoulay D, Lim C, Salloum C, Andreani P, Maggi U, Bartelmaos T, et al. Complex liver resection using standard total vascular exclusion, venovenous bypass, and in situ hypothermic portal perfusion: an audit of 77 consecutive cases. *Ann Surg* 2015;262(1):93–104.
- [32] Mestres CA, Prabhakaran K, Adebo OA, Kum CK, Lee CN. Combined resection of hepatoblastoma and intracaval right atrial extension with profound hypothermia and circulatory arrest. *Eur J Cardio-thoracic Surg Off J Eur Assoc Cardio-thoracic Surg* 1991;5(12):657–9.
- [33] Murakami T, Myojin K, Matano J, Kamikubo Y, Hatta E, Matsuzaki K. Resection of hepatoblastoma with right atrial extension using cardiopulmonary bypass. *J Cardiovasc Surg* 1995;36(5):455–7.
- [34] Wang JN, Chen JS, Chuang HY, Yang YJ, Chang KC, Wu JM. Invasion of the cardiovascular system in childhood malignant hepatic tumors. *J Pediatr Hematol/Oncology* 2002;24(6):436–9.
- [35] Freely J, Hardy C, Uejima T. Combined Resection of hepatoblastoma with intracaval right atrial extension with cardiopulmonary bypass. *SPA/AAP PEDIATRIC ANESTHESIOLOGY 2010-Winter Meeting April 15–18, 2010; San Antonio, TX*; 2010.
- [36] Guérin F, Gauthier F, Martelli H, Fabre M, Baujard C, Franchi S, et al. Outcome of central hepatectomy for hepatoblastomas. *J Pediatr Surg* 2010;45(3): 555–63.
- [37] Lautz TB, Ben-Ami T, Tantemsapya N, Gosiengfiao Y, Superina RA. Successful nontransplant resection of POST-TEXT III and IV hepatoblastoma. *Cancer* 2011;117(9):1976–83.
- [38] Sarper N, Corapcioglu F, Anik Y, Ural D, Yildiz K, Tugay M. Unresectable multifocal hepatoblastoma with cardiac extension: excellent response with HB-94 chemotherapy protocol. *J Pediatr Hematol/Oncology* 2006;28(6): 386–90.
- [39] Pepelassis D, Leaker M, Sequeira IB. Right atrial invasion by hepatic tumour. *Cardiol Young* 2007;17(6):688.
- [40] Kesik V, Yozgat Y, Sari E, Kocaoglu M, Kismet E, Koseoglu V. Hepatoblastoma metastatic to the right atrium responding to chemotherapy alone. *Pediatr Hematol Oncol* 2009;26(8):583–8.
- [41] Huang YL, Shih SL, Liu HC, Yeh TC. Hepatoblastoma with tumor extension through the inferior vena cava into the right atrium. *J Pediatr Gastroenterol Nutr* 2010;50(6):577.