Ain Shams University

The Egyptian Journal of Medical Human Genetics

www.ejmhg.eg.net  
www.sciencedirect.com



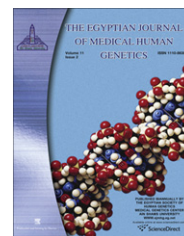

## CASE REPORT

# Ellis–van Creveld syndrome with facial dysmorphic features in an Egyptian child

Rabah M. Shawky <sup>a,\*</sup>, Doaa I. Sadik <sup>b</sup>, Neveen S. Seifeldin <sup>c</sup>

<sup>a</sup> Pediatrics Department, Faculty of Medicine, Ain Shams University, Egypt

<sup>b</sup> Medical Genetic Centre, Ain Shams University, Egypt

<sup>c</sup> Dermatology Department, Ain Shams University, Egypt

Received 3 February 2010; accepted 30 May 2010

### KEYWORDS

Ellis–van Creveld syndrome;  
Chondroectodermal  
dysplasia;  
Polydactyly;  
Cardiovascular  
malformations

**Abstract** Ellis–van Creveld syndrome (EVC) is a chondroectodermal dysplasia. The tetrad of cardinal features includes disproportionate dwarfism, bilateral postaxial polydactyl of hands, hidrotic ectodermal dysplasia, and congenital cardiac malformations. This rare condition is inherited as an autosomal recessive trait with variable expression. Mutations of the *EVC1* and *EVC2* genes, located in a head to head configuration on chromosome 4p16, have been identified as causative. We report a patient with the typical features of the syndrome but with facial dysmorphic features (upward slant of eyes, megalocornea and high forehead), for the first time in the literature.

© 2010 Ain Shams University. Production and hosting by Elsevier B.V. All rights reserved.

## 1. Introduction

Ellis–van Creveld syndrome (EvC syndrome, OMIM #225500), also known as chondroectodermal dysplasia, or mesoectodermal dysplasia is an autosomal recessive skeletal dysplasia that results in short-limbed disproportionate dwarf-

ism. The disorder was first described in 1940 by Ellis and van Creveld [1]. The term chondroectodermal is used to describe the types of tissues involved in the disorder, mainly the involvement of long bones of the skeleton, nails and teeth. The term mesoectodermal dysplasia was once proposed to include the 60% incidence of congenital heart disease that occurs in association with the disorder [2,3]. The incidence being approximately in 1/5000 live births [4–6]. Other features include oral manifestations (multiple oral frenula, neonatal teeth, delayed teeth eruption, and hypodontia). Several inconstant additional clinical findings are described, including strabismus, epi- and hypospadias, cryptorchidism [3], and thoracic wall and pulmonary malformations [7]. Renal abnormalities are found in very rare cases with agenesis, dysplasia, megaureter and nephrocalcinosis. Lethal nephronophthisis has been reported only once, in a patient with short limbs, short ribs, abnormal teeth and polydactyly (considered as EvC) [8], but this diagnosis may be discussed. Hematologic abnormalities have also been rarely reported: one case with

\* Corresponding author. Address: 2 Tomanbay St., Hammamat Elkobba, Cairo, Egypt. Tel./fax: +20 2 22585577.  
E-mail address: shawkyrabah@yahoo.com (R.M. Shawky).



dyserythropoiesis [9] and another associated with perinatal myeloblastic leukemia [10]. Head circumference and mental development in EvC are normal.

Family-based genetic studies identified human mutations in two genes, *EVC* and *LBN* (*EVC2*), which are located head-to-head on chromosome 4p16.2 [11–13]. Disruption of either of these non-homologous genes results in an indistinguishable heart–hand phenotype, but the role of *EVC* and *LBN* in development and disease pathogenesis remains largely unknown.

However, EvC syndrome is considered part of an emerging class of diseases called ciliopathies. The underlying cause may be a dysfunctional molecular mechanism in the primary cilia structures of the cell, organelles which are present in many cellular types throughout the human body. The cilia defects adversely affect “numerous critical developmental signaling pathways” essential to cellular development and thus offer a plausible hypothesis for the often multi-symptom nature of a large set of syndromes and diseases. Known ciliopathies include primary ciliary dyskinesia, Bardet–Biedl syndrome, polycystic kidney and liver disease, nephronophthisis, Alstrom syndrome, Meckel–Gruber syndrome and some forms of retinal degeneration [14].

We present here a clinical analysis of a male child manifesting many of the specific features of EvC, but with facial dysmorphic features for the first time in the literature.

## 2. Case report

A 2.5 year old male was referred to hospital because of recurrent attacks of bronchopneumonia, and heart failure. The mother suffered oligohydrominias during pregnancy and the child was delivered prematurely. He is the product of consanguineous second cousin parents, a 44 year old healthy father and 37 year old healthy mother. The mother had had two spontaneous abortions, but no information was available on the phenotype of these abortions. There was no history of duplicate digits in either parent.

On physical examination, the patient had disproportionate short stature (his height, and weight were below the 3rd centile). The limbs were short (acromesomelic) with three limbs postaxial polydactyly in both hands (Fig. 1) and left foot. Other striking features included shortening of middle and distal phalanges, left cutaneous syndactyly between 4th and 5th toes, wide space between hallux and the rest of the toes, and short 2nd and 4th toes on left foot (Fig. 2). There were bilateral simian crease in both hands and medial deviation of right foot with overlap of the fourth toe over the third toe. His nails



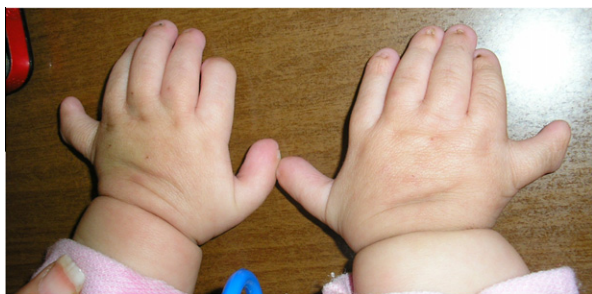

**Figure 1** Bilateral postaxial polydactyly with short fingers and dysplastic fingernails.



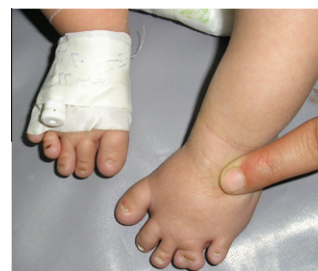

**Figure 2** Left postaxial polysyndactyly.

were dystrophic, friable, markedly hypoplastic, and thin. The remaining physical examination revealed a high forehead, sparse thin hair; particularly on eyebrows, hypertelorism, large low set ears, megalocornea, upward slant of palpebral fissures, broad depressed nasal bridge, short bulbous nose, thin upper lip and long philtrum (Fig. 3). Oral examination revealed two upper neonatal teeth, delayed teeth eruption, fusion of the upper lip to the maxillary gingival margin and absence of mucobuccal fold, and multiple small alveolar notches on the crest of the thin alveolar ridge giving a serrated appearance, with absence of teeth (Fig. 4). Pectus carinatum with short sternum, narrow long thorax compared to the height of lower limbs, and umbilical hernia, were also detected in our patient (Fig. 5). Intelligence was in the normal range. His skeletal survey revealed radiological findings of chondroectodermal dysplasia (shortened global long bone), short metacarpals and phalanges, polydactyly, narrow chest, and cardiac enlargement. The pelvis had spiking up acetabular fossa. An echocardiogram revealed congenital heart in the form of a single atrium with mild tricuspid regurgitation and pulmonary artery hypertrophy. The findings of routine blood investigations were within normal limits. Fundus examination and MRI of the brain were normal. Karyotype was also normal.

## 3. Discussion

EvC syndrome is a genetic disorder with autosomal recessive transmission most often described in families with a history of consanguinity [15]. However Mostafa et al. [16] observed an unusual pattern of inheritance from father to son or to daughter in two Egyptian consanguineous families, thus demonstrating pseudodominant inheritance. In our case this has not been verified. The phenotype of our case shared many features with the description of EvC [11,17,18]. The features in



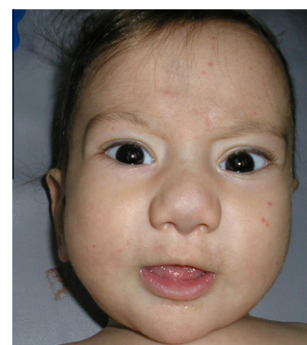

**Figure 3** Facial features of the patient.



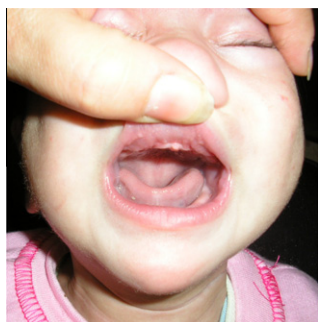

**Figure 4** Anterior view of the mouth of EVC patient showing two upper neonatal teeth, absence of mucobuccal folds and normal tongue.



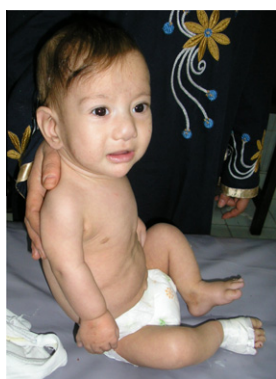

**Figure 5** Long narrow chest and shortness of the limbs.

common with EvC include disproportionate short stature, delayed teeth eruption, and postaxial polydactyly of the hands and feet. The patient reported here manifested mesomelic and acromelic shortening of limbs that is typical for EvC. In our patient there was polydactyly in both hands and left foot. Polydactyly of the feet is present in only 10% of the patients [19].

Oral manifestations of the syndrome include the fusion of the upper lip to the maxillary gingival margin, absence of mucobuccal fold or the sulcus anteriorly, notching of the alveolar ridge, congenitally missing teeth in the mandibular anterior region, erupted teeth having small crowns and irregular spaces between teeth [20]. The absence of mucobuccal fold, which is the most striking and consistent oral manifestation of the disease was present. Neonatal teeth were also reported in our patient. Also he presented with the features of congenitally missing teeth in the mandibular anterior region, notching of the alveolar ridge, and fusion of the upper lip to the maxillary gingival margin. Mostafa et al. [16] reported a new consistent orodental anomaly (bifid tip of the tongue) in six Egyptian cases of EvC syndrome. However, this anomaly was not reported in our patient.

In our case there was short stature due to shortness of lower legs. Mitchell et al. reported that shortness in EvC is present at birth and becomes more apparent with subsequent growth [21,22]. Baujat and Le Merrer have demonstrated that growth hormone treatment of these patients is not effective [23]. However, it is important to highlight that there is one case pub-

lished in the literature in which a favorable result in growth is described following hormonal treatment [24].

A major feature of EvC is a narrow thorax [3]. The patient reported here had narrow thorax with pectus carinatum. The nails were short, and hypoplastic as reported for EvC. None of the characteristic genital abnormalities were observed in our patient. Additional clinical findings affecting other organs (lungs, kidneys, liver, pancreas and central nervous system, genitourinary anomalies) may occasionally be observed [15,25], although these were not present in our case.

In our case cardiac evaluation revealed presence of a single atrium. Congenital heart malformations occur in about 50–60% of cases and comprise of single atrium, defects of the mitral and tricuspid valves, patent ductus, ventricular septal defect, atrial septal defect and hypoplastic left heart syndrome. The presence of congenital heart disease may support the diagnosis of the EVC syndrome and appears to be the main determinant of longevity [6].

As for craniofacial morphology of this syndrome, many authors have described the face as normal [26–30]. On the other hand, there are several reports of a small cranial base, hypoplastic maxilla, mandibular prognathism and large gonial angle. Ellis-van Creveld [1] described some enlargement of the skull, depression of nasal bridge and a pointed chin. Eidelman and Rosenzweig [31] reported mandibular protrusion with an angle class III skeletal relationship and a large gonial angle. Probhu and Prabhu [32] described mandibular prognathism, and an underdevelopment of middle third of the face. The face was longer anteriorly and shorter posteriorly than normal. Thus the craniofacial morphology of this syndrome is a point of controversy. What was striking in our patient were the facial features, which were not reported previously especially upward slant, meglocornea and high forehead. Bhat, et al. [33] reported the EvC syndrome in an Indian child with facial hemiatrophy for the first time in medical literature.

It is almost impossible to radiographically differentiate Ellis-van Creveld syndrome from similar chondrodystrophies such as asphyxiating thoracic dystrophy, achondroplasias, chondroplasia punctata and Morquio's syndrome. Patients may have identical features in hands, pelvis and long bones, and differential diagnosis is made with the following clinical changes such as cardiac anomalies, nail hypoplasias, fusion of upper lip and gingiva, oligodontia and neonatal teeth, if present [34].

EvC belongs to the short rib-polydactyly group (SRP). These SRPs are all autosomal recessive disorders that have been classified into types (Saldino-Noonan syndrome, type I; Majewski syndrome, type II; Verma-Naumoff syndrome, type III; Beemer-Langer syndrome, type IV; and Jeune Dystrophy). They are characterized by hypoplastic thorax due to short ribs, short limbs, frequent polydactyly and visceral abnormalities. Radiographically and histologically, SRP III (Verma-Naumoff syndrome, OMIM 263510) mostly resembles some forms of EVC [35,36]. The question of SRP being due to mutation in the *EVCI* gene was excluded by Takamine et al. [37].

Postnatally, the essential differential diagnoses include Jeune dystrophy, McKusick-Kaufman syndrome and Weyers syndrome. Jeune dystrophy (MIM 208500) is characterized by thoracic dystrophy, shortening of the extremities and generalized bone dysplasia. Similarities and differences of patients with EvC and Jeune dystrophy have been stressed [38,39].



There are no specific constant features to confirm the diagnosis of presumptive EvC but some features, including congenital heart disease, supernumerary digits and ectodermal dysplasia will mostly support the diagnosis of EvC syndrome than Jeune dystrophy. EvC and McKusick–Kaufman syndrome (MKK, MIM 236700), both recessively inherited disorders, share post-axial polydactyly and congenital heart defect. Distinguishing characteristics are the osteochondrodysplasia and ectodermal anomalies in EvC syndrome, and hydrometrocolpos in MKK syndrome. MKK is caused by mutations in a gene on chromosome 20p12, encoding a protein similar to members of the chaperonin family. Mutation in the same gene causes Bardet–Biedl syndrome-6 [40]. Weyers acrodermal dysostosis (OMIM 193530) with the same phenotype of EvC but in a milder form is the heterozygous manifestation of the *EVC* gene. Disproportionate dwarfism, heart defect and thoracic dysplasia are not present in this autosomal dominant condition [41,42].

In conclusion, Ellis–van Creveld syndrome is a rare autosomal disorder. A third of these patients die of cardiac or respiratory distress in infancy. Prenatal diagnosis in regard to intrauterine growth retardation, skeletal malformations and cardiac defects can be depicted on ultrasound images. Diagnosis is also positive using chorionic villi or amniotic fluid using linked-microsatellite markers if a previously affected sibling has been identified. A multidisciplinary approach is advocated involving a clinical geneticist, cardiologist, pulmonologist, orthopedician, urologist, physical and occupational therapist, dentist, psychologist, developmental pediatrician and pediatric neurologist for proper management and rehabilitation of such cases.

The authors declare that there is no conflict of interest. Informed consent was obtained from the parents of the child.

## References

- [1] Ellis RWB, van Creveld S. A syndrome characterized by ectodermal dysplasia, polydactyly, chondro-dysplasia and congenital morbus cordis: report of three cases. *Arch Dis Child* 1940;15:65–84.
- [2] McKusick VA, Egeland JA, Eldridge R, Krusen DE. Dwarfism in the Amish I. The Ellis–van Creveld syndrome. *Bull Johns Hopkins Hosp* 1964;115:306–36.
- [3] McKusick VA. Ellis–van Creveld syndrome and the Amish. *Nat Genet* 2000;24:203–4.
- [4] Stoll C, Dott B, Roth MP, Alembik Y. Birth prevalence rates of skeletal dysplasias. *Clin Genet* 1989;35:88–92.
- [5] Dugoff L, Thieme G, Hobbins JC. First trimester prenatal diagnosis of chondroectodermal dysplasia (Ellis–van Creveld syndrome) with ultrasound. *Ultrasound Obstet Gynecol* 2001;17:86.
- [6] Digilio MC, Marino B, Ammirati A, Borzaga U, Giannotti A, Dallapiccola B. Cardiac malformations in patients with oral–facial–skeletal syndromes: clinical similarities with heterotaxia. *Am J Med Genet* 1999;84:350–6.
- [7] Moore T. Chondroectodermal dysplasia (Ellis–van Creveld syndrome) with bronchial malformation and neonatal tension lobar emphysema. *J Thoracic Cardiovasc Surg* 1963;46:1–10.
- [8] Moudgil A, Bagga A, Kamil ES, Rimoin DL, Lachman RS, Cohen AH, Jordan SC. Nephronophthisis associated with Ellis–van Creveld syndrome. *Pediatr Nephrol* 1998;12:20–2.
- [9] Scurlock D, Ostler D, Nguyen A, Wahed A. Ellis–van Creveld syndrome and dyserythropoiesis. *Arch Pathol Lab Med* 2005;129:680–2.
- [10] Miller D, Newstead G, Young L. Perinatal leukemia with a possible variant of the Ellis–van Creveld syndrome. *J Pediatr* 1969;74:300–3.
- [11] Ruiz-Perez VL, Ide SE, Strom TM, Lorenz B, Wilson D, Woods K, King L, Francomano C, Freisinger P, Spranger S, et al. Mutations in a new gene in Ellis–van Creveld syndrome and Weyers acrodermal dysostosis. *Nat Genet* 2000;24:283–6.
- [12] Galdzicka M, Patnala S, Hirshman MG, Cai JF, Nitowsky H, Egeland JA, Ginns EI. A new gene, *EVC2*, is mutated in Ellis–van Creveld syndrome. *Mol Genet Metab* 2002;77:291–5.
- [13] Ruiz-Perez VL, Thompson SW, Blair HJ, Espinoza-Valdez C, Lapunzina P, Silva EO, Hamel B, Gibbs JL, Young ID, Wright MJ. Mutations in two nonhomologous genes in a head-to-head configuration cause Ellis–van Creveld syndrome. *Am J Hum Genet* 2003;72:728–32.
- [14] Badano Jose L, Mitsuma Norimasa, Beales Phil L, Katsanis Nicholas. The ciliopathies: an emerging class of human genetic disorders. *Annu Rev Genomics Hum Genet* 2006;7:125–48.
- [15] Arya L, Mendiratta V, Sharma RC, Solanki RS. Ellis–van Creveld Syndrome: a report of two cases. *Pediatr Dermatol* 2001;18:485–9.
- [16] Mostafa MI, Temtamy SA, el-Gammal MA, Mazen IM. Unusual pattern of inheritance and orodental changes in the Ellis–van Creveld syndrome. *Genet Couns* 2005;16(1):75–83.
- [17] Gorlin Jr RJCM, Hennekam RCM. Syndromes of the head and neck. 4th ed. Oxford: Oxford University Press; 2001.
- [18] Thompson SW, Ruiz-Perez VL, Blair HJ, Barton S, Navarro V, Robson JL, Wright MJ, Goodship JA. Sequencing *EVC* and *EVC2* identifies mutations in two-thirds of Ellis–van Creveld syndrome patients. *Hum Genet* 2007;120(5):663–70.
- [19] Al-Khenaizan S, Al-Sannaa N, Teebi AS. What syndrome is this? chondroectodermal dysplasia – The Ellis–van Creveld syndrome. *Pediatr Dermatol* 2001;18:68–70.
- [20] Rober JG, Cohen Jr MM, Raoul CM. Syndromes of the head and neck. 4th ed. Oxford University Press; 2001, p. 239–42.
- [21] Mitchell FN, Waddell Jr WW. Ellis–van Creveld Syndrome: report of two cases in siblings. *Acta Paediatr* 1958;47:142–51.
- [22] Christian JC, Dexter RN, Palmer CG, Muller J. A family with three recessive traits and homozygosity for a long 9qh+ chromosome segment. *Am J Med Genet* 1989;35:88–92.
- [23] Baujat G, Le Merrer M. Ellis–van Creveld syndrome. *Orphanet J Rare Dis* 2007;2:27.
- [24] Versteegh FG, Buma SA, Costin G, De Jong WC, Hennekam RCEvC Working Party. Growth hormone analysis and treatment in Ellis–van Creveld syndrome. *Am J Med Genet A* 2007;143A:2113–21.
- [25] Black D, Reutter J, Johnson M, Fair J, Woosley J, Gerber D. Liver transplantation in Ellis–van Creveld syndrome: a case report. *Pediatr Transplant* 2002;6:255–9.
- [26] Sarnat H, Amir E. Developmental anomalies in chondroectodermal dysplasia (Ellis–van Creveld Syndrome). *J Dent Child* 1980;47:28–31.
- [27] Jones KI. Smith's recognizable patterns of human malformations. 4th ed. Philadelphia: WB Saunders; 1988.
- [28] Himelhoch DA, Mostofi R. Oral abnormalities in the Ellis–van Creveld syndrome, case report. *Paediatr Dent* 1988;10:309–13.
- [29] Gorlin RJ, Cohen Jr MM, Levin LS. Syndromes of the head and neck. 3rd ed. New York: Oxford Univ. Press; 1990.
- [30] Varela M, Ramos C. Chondroectodermal dysplasia (Ellis–van Creveld syndrome): a case report. *Eur J Orthod* 1996;18:313–8.
- [31] Eidelman E, Rosenzweig KA. Ellis–van Creveld syndrome. *Oral Surg Oral Med Oral Path* 1965;20:174–9.
- [32] Prabhu SR, Daftary DK, Dholakia HM. Chondroectodermal dysplasia (Ellis–van Creveld syndrome): report of two cases. *J Oral Surg* 1978;36:631–7.
- [33] Bhat YJ, Baba AN, Manzoor S, Qayoom S. Ellis–van Creveld syndrome with facial hemiatrophy. *Indian J Dermatol* 2010;76(3):266–9.

- [34] Kurian K, Shanmugam S, Harshvardhan T, Gupta Siddharth. Chondroectodermal dysplasia (Ellis-van Creveld syndrome): a report of three cases with review of literature. *Indian J Dental Res* 2007;18(1):31–4.
- [35] Yang S, Langer L, Cacciarelli A, Dahms B, Unger E, Roskamp J. Three conditions in neonatal asphyxiating thoracic dysplasia (Jeune) and short rib-polydactyly syndrome spectrum: a clinico-pathologic study. *Am J Med Genet* 1987;3:191–207.
- [36] Elcioglu N, Hall C. Diagnostic dilemmas in the short rib-polydactyly syndrome group. *Am J Med Genet* 2002;111:392–400.
- [37] Takamine Y, Krejci P, Wilcox W. Mutations in the EVC1 gene are not a common finding in the Ellis-van Creveld and Short-Rib-polydactyly type III syndromes. *Am J Med Genet* 2004;130A:96–7.
- [38] Maroteaux P, Savart P. La dystrophie thoracique asphyxiante. Etude radiologique et rapports avec le syndrome d'Ellis-van Creveld. *Ann Radiol* 1964;7:332–8.
- [39] Kolowski K, Szmgieł C, Barylak A, Stopyrowa M. Difficulties in differentiation between chondroectodermal dysplasia (Ellis-van Creveld syndrome) and asphyxiating thoracic dystrophy. *Aust Radiol* 1972;16:401–10.
- [40] Stone D, Slavotinek A, Bouffard G, Banerjee-Basu S, Baxevasis A, Barr M, Biesecker L. Mutation of a gene encoding a putative chaperonin causes McKusick-Kaufman syndrome. *Nat Genet* 2000;25:79–82.
- [41] Ye Xiaoqian, Song Guangtai, Shi Mingwen Fan Lisong, Jabs Ethylin Wang, Guo Shangzhi, Huang Ruiqiang, Bian Zhuan. A novel heterozygous deletion in the EVC2 gene causes Weyers acrofacial dysostosis. *Hum Genet* 2006;119: 199–205.
- [42] Ye X, Song G, Fan M, Shi L, Jabs EW, Huang S. A novel heterozygous deletion in the EVC2 gene causes Weyers acrofacial dysostosis. *Hum Genet* 2006;119(1–2):199–205.