Contents lists available at [ScienceDirect](http://ScienceDirect.com)

International Journal of Infectious Diseases

journal homepage: www.elsevier.com/locate/ijid

Medical Imagery

A massive cavitory lesion invading the chest wall



Description

A 39-year-old woman with a history of myelodysplastic syndrome presented to our hospital with pancytopenia and fever. She had undergone an allogeneic bone marrow transplantation 2 years before; therefore, combination antimicrobial therapy was

initiated for her febrile neutropenia. Chest computed tomography revealed infiltrates in the right upper lobe (Figure 1A), and the patient subsequently complained of worsening chest pain. Sequential computed tomography images revealed the invasion of the lesion into her chest wall and the eventual formation of a cavity, with rib fractures (Figure 1B–F). The decision was made to

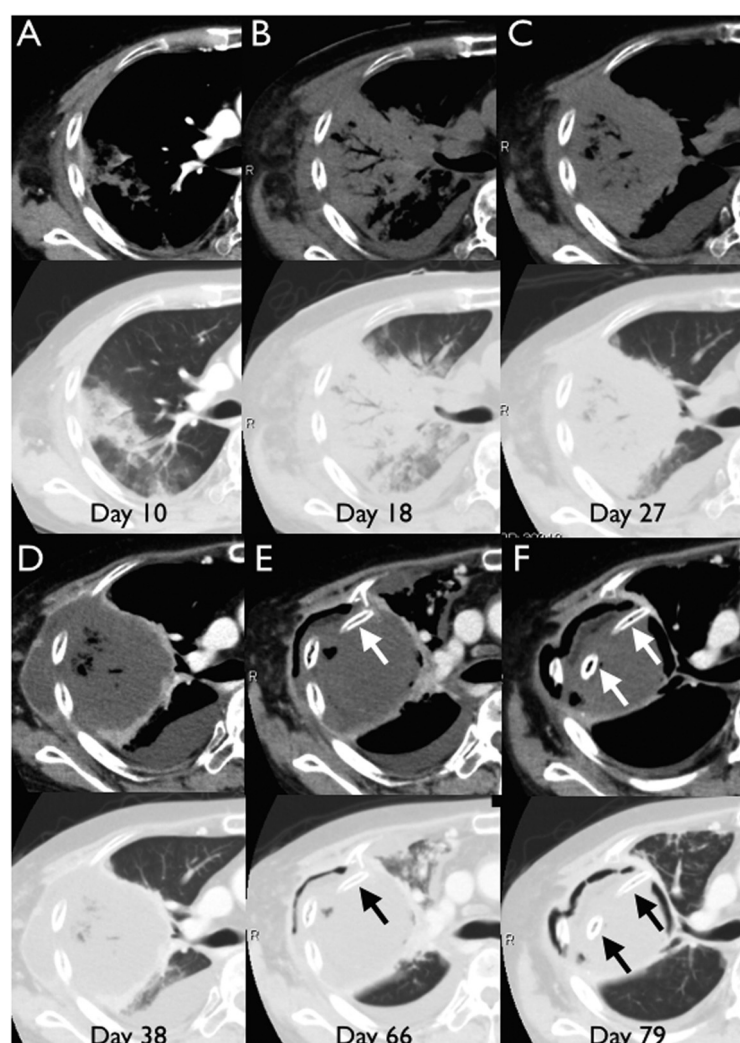

Figure 1. Chest computed tomography initially revealed infiltrates in the right upper lobe (A). The lesion subsequently invaded the chest wall (B, C) and eventually formed a cavity (D) with rib fractures (arrows) (E, F).

<http://dx.doi.org/10.1016/j.ijid.2015.03.023>

1201-9712/© 2015 The Authors. Published by Elsevier Ltd on behalf of International Society for Infectious Diseases. This is an open access article under the CC BY-NC-ND license (<http://creativecommons.org/licenses/by-nc-nd/4.0/>).

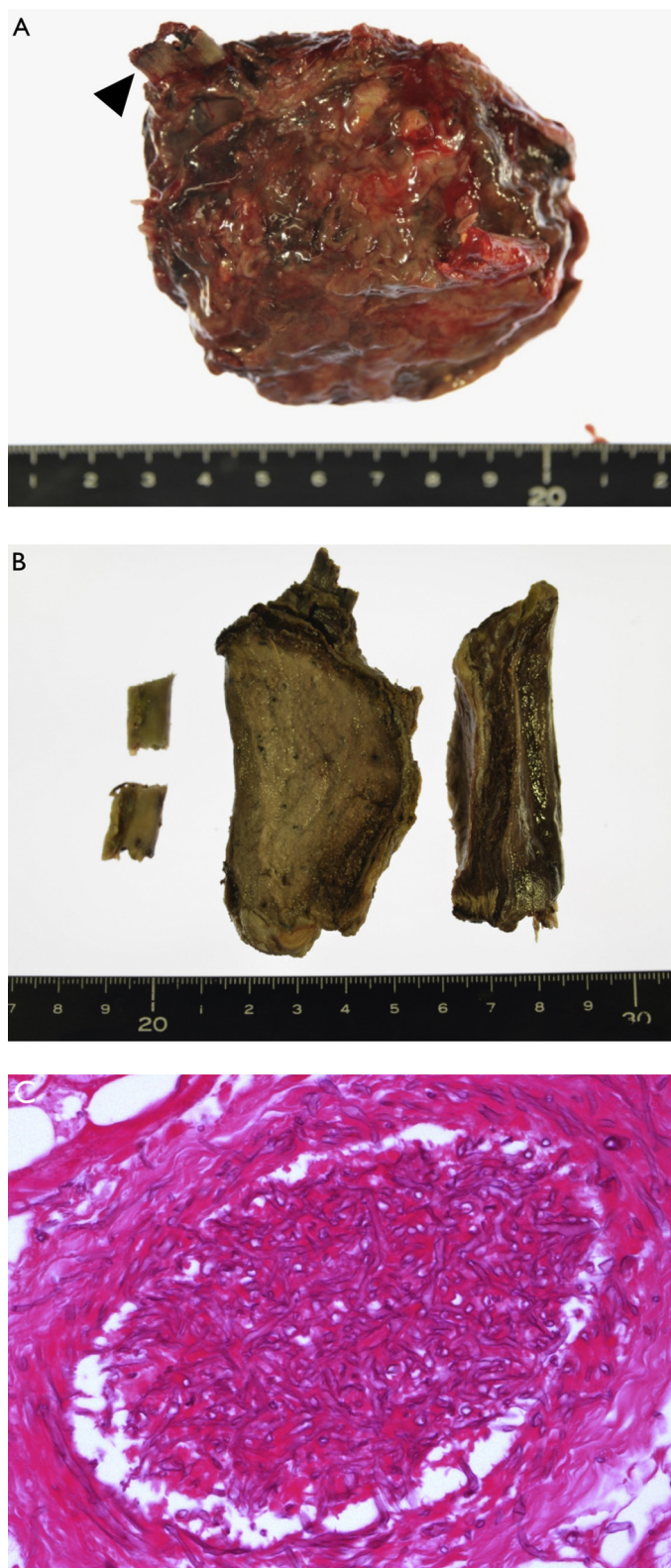

Figure 2. (A) Photograph of the resected specimen from the cavity showing necrotic tissues with a fractured rib (arrowhead). (B) Cross-sectional view of the fractured rib. (C) Blood vessels containing a conglomerate of filamentous fungi (×40; hematoxylin–eosin stain).

resect the right upper lobe and fractured ribs. The blood vessels in the resected necrotic tissue were filled with a conglomerate of filamentous fungi (Figure 2), which were subsequently identified as belonging to the *Rhizopus* genus using in situ hybridization of the 18s rRNA.

A few reports have described pulmonary mucormycosis invading the bronchial or chest walls.¹ However, in previous reports of similar cases, the differential diagnoses were tuberculosis,² *Aspergillus*,³ *Nocardia*,⁴ and *Actinomyces*,⁵ while *Rhizopus* was involved in the present case. Pulmonary mucormycosis should be considered in cases with a massive cavitory lesion invading the chest wall, as early antifungal therapy along with surgical resection can improve the patient's prognosis.

Acknowledgements

We thank Dr Kazutoshi Shibuya and Dr Megumi Wakayama of Toho University for their assistance with the pathological and genetic diagnoses.

Conflict of interest: The authors declare that there are no conflicts of interest to disclose.

References

- McAdams HP, Rosado de Christenson M, Strollo DC, Patz Jr EF. Pulmonary mucormycosis: radiologic findings in 32 cases. *AJR Am J Roentgenol* 1997;**168**: 1541–8.
- Jeung MY, Gangi A, Gasser B, Vasilescu C, Massard G, Wihlm JM, et al. Imaging of chest wall disorders. *Radiographics* 1999;**19**:617–37.
- Kawashima A, Kuhlman JE, Fishman EK, Tempany CM, Magid D, Lederman HM, et al. Pulmonary *Aspergillus* chest wall involvement in chronic granulomatous disease: CT and MRI findings. *Skeletal Radiol* 1991;**20**:487–93.
- Sorrell TC, Mitchell DH, Iredell JR, Chen SA. *Nocardia* species. In: Mandell GL, Bennett JE, Dolin R, editors. 8th ed., *Mandell Douglas and Bennett's principles and practice of infectious diseases*, Vol. 2, 8th ed. Philadelphia: Churchill Livingstone; 2015. p. 2853–63.
- Cheon JE, Im JG, Kim MY, Lee JS, Choi GM, Yeon KM. Thoracic actinomycosis: CT findings. *Radiology* 1998;**209**:229–33.

Takanori Asakura^{a,b,*}
Yohei Funatsu^a
Takahiko Oyama^a
Katsutaka Mineura^a
Arafumi Maeshima^c
Takashi Okabe^d
Hironori Ueno^d
Takahiro Yano^d
Yoshitaka Oyamada^a
Ryoichi Kato^a

^aDepartment of Respiratory Medicine, National Hospital Organization Tokyo Medical Center, Meguro, Tokyo, Japan

^bDepartment of Pulmonary Medicine, School of Medicine, Keio University, 35 Shinanomachi, Shinjuku, Tokyo 160-8582, Japan

^cDepartment of Pathology, National Hospital Organization Tokyo Medical Center, Meguro, Tokyo, Japan

^dDepartment of Hematology, National Hospital Organization Tokyo Medical Center, Meguro, Tokyo, Japan

*Corresponding author. Tel.: +81-3-3353-1211; fax: +81-3-3353-2502