

9:12 a.m.

Methods: Gradually occluding coronary stent was placed in the LAD to produce CDM in 49 pigs. Weekly 2D-echo studies postimplantation confirmed the progressive reduction in function in area "at-risk". At 4-5 weeks pre-sacrifice, the potential viability in "at-risk" segments was determined with DSE, followed by histomorphometric evaluation of the heart. Six animals served as controls.

Results: Of the 98 analyzed "at-risk" segments, 54 showed sustained improvement (SI), 18 biphasic (BR), 12 worsening (W) and 14 no change (NC) response.

	2D-Echo		Morphometry	Histomorphometry	
	Wall Thickening (%)	DSE Score	Coronary stenosis (%)	Tm-fib (%)	Tm-gly (%)
Control	46±4	1.0±0	-	0±0	0.8±1.9
SI	25±7	2.8±0.5	70±15	2.8±4.4	18.5±13.8†
BR	20±7	3.7±0.4	78±12	8.7±15.7	21.8±21.1†
W	11±8	3.9±0.2	88±9	35.8±25.3*	10.5±10.4
NC	4±5	4.9±0.2	95±4	50.9±15.5*	5.5±5.9

*p<0.05 vs Control, SI and BR. †p<0.05 vs Control and NC.

In area "at-risk" with increasing coronary stenosis severity stepwise histological changes were observed, from minimal increase in transmural (Tm) fibrosis, showing SI with DSE, to high degree of Tm-fibrosis, showing NC with DSE. A significant increase of myolysis with increased Tm-glycogen was observed in "at-risk" segments showing SI and BR with DSE.

Conclusions: Stepwise "functional dedifferentiation" (CDM and gradual loss of contractile reserve) was associated with histological "dedifferentiation" (increasing degree of interstitial fibrosis and myolysis).

MODERATED POSTER SESSION

1165MP Moderated Poster Session...New Echocardiographic Methods of Assessing Left Ventricular Function: Tissue Tracking Strain and Strain Rate Imaging

Tuesday, March 19, 2002, 9:00 a.m.-11:00 a.m.
Georgia World Congress Center, Hall G

9:00 a.m.

1165MP-121 Dobutamine Stress Echo May Not Always Accurately Predict Segment Viability in Chronic Global LV Ischemia: An Experimental Study

Monika Szilard, Frank Weidemann, Xiaoshun Liu, Yanming Huang, Alex Maes, Jan D'Hooge, Bart Bijns, Erik Verbeke, Luc Mortelmans, Frans Van De Werf, Ivan De Scheerder, George Sutherland, *University Hospital Gasthuisberg, KU Leuven, Leuven, Belgium.*

Provocative stress testing is a standard method used to detect potential segment viability in patients with chronic ischemic LV dysfunction. To quantify Dobutamine (DOB) induced changes in global ischemia and to determine whether a lack of response always means a segment is non-viable the following study was undertaken using ultrasonic strain rate (SR) and strain (S) imaging. **Methods:** Two occluding stents were placed in the Cx and LAD coronary arteries in a pig model (n=19) to produce chronic global LV ischemia. Weekly ultrasound studies postimplantation confirmed a progressive global reduction in LV function. At 4-5 weeks, a pre-sacrifice DSE was carried out. Maximal radial systolic SR and S were calculated off-line from posterior wall. Animals were divided in 3 groups: group I (n=6) controls, group II (n=7) with a Cx stenosis <75%, group III (n=12) with a Cx stenosis >75%. PET (n=9) and histology (n=19) was used to identify segment viability. **Results:** In both diseased groups, after 4 weeks of follow-up, SR and S values were significantly lower than control values at rest. During incremental DOB, SR increased in controls and Gr II but not in Gr III. Conversely, S increased only in the normal animals.



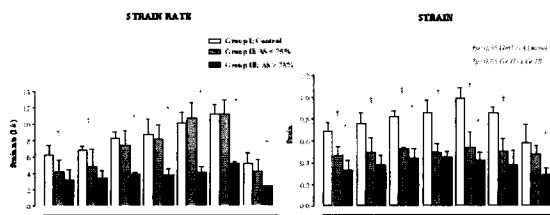

The "at-risk" segment was viable using PET and histology. **Conclusions:** In severe chronic global ischemia there was neither SR or S response to DOB in the viable "at-risk" segment. This would suggest that the lack of response to DOB may not predict segment viability in clinical situations where global ischemia exists.

1165MP-122

Reproducibility of New Tissue Doppler Parameters, Tissue Tracking and Strain, in Normals and in Patients With Acute Coronary Syndrome

Xiao-Fang Xu, Marcelo Cameiro, Jing Ping Sun, Lucia Coleman, Jill Odabashian, Zoran Popovic, Allan L. Klein, Neil Greenberg, James D. Thomas, *Department of Cardiovascular Medicine, Cleveland Clinic Foundation, Cleveland, Ohio.*

Background: Tissue tracking (TT) and strain (ϵ), derived from tissue Doppler, are parameters for quantitative assessment of regional myocardial function. However, limited data is available on reproducibility in normal and ischemic myocardium. **Methods:** 2D color DTI echocardiography (GE/Vingmed Vivid Five) were performed on 11 normal volunteers (41 ± 14 years old; 7 males) and 15 patients (71 ± 10 years old; 10 males) with unstable angina and non-Q myocardial infarction. Two independent observers (A and B) measured TT and systolic ϵ from the same apical four-chamber tissue Doppler images. Both inter- and intra-observer variability were analyzed and expressed as true difference ((A - B)/2(A+B), %, mean ± SD) and correlation coefficient (r). **Results:** Both bias and especially scatter (p<0.0001) were higher for ϵ vs TT. Median r was 0.99 (0.97 - 0.99) for TT, 0.74 (0.31 - 0.98) for ϵ (p = 0.0005). There was no systematic under/over estimation by one observer. The results is shown in table for basal septal and basal lateral segment.

		Inter-observer Variability		Intra-observer Variability	
		Tracking % (mean±SD)	Strain % (mean±SD)	Tracking % (mean±SD)	Strain % (mean±SD)
Normal (n=11)	Basal Septum	+0.3±2.3	+11.0±12.5	-0.9±3.5	+1.3±23.5
	Basal Lateral	-1.6±3.0	+5.2±22.9	-0.1±3.5	+5.6±21.8
USA/non-Q MI (n=15)	Basal Septum	-3.4±6.2	-8.4±32.2	+0.2±5.7	-3.2±66.3
	Basal Lateral	+3.3±8.2	-2.9±69.2	+2.3±11.1	+12.5±61.7

Conclusions: TT demonstrated excellent reproducibility for both normal and ischemic myocardium. However, significant inter- and intra-observer variability occurred in measurement of systolic strain, particularly in ischemic myocardium. Strategies to standardize size and location of region of interest may help to lower this variability.

9:24 a.m.

1165MP-123

Contribution of Myocardial Abnormalities, Loading, and Hypertrophy to LV Dysfunction in Hypertensive Patients: A Study of Ultrasound Tissue Characterization and Strain

Satoshi Yuda, Leanne Short, Rodol Leano, Thomas Marwick, *University of Queensland, Brisbane, QLD, Australia.*

Background: Abnormal LV filling is common but not universal in hypertensive left ventricular hypertrophy (LVH). We sought to elucidate the relative contribution of myocardial structural changes, loading and hypertrophy to LV dysfunction. **Methods:** We studied 113 patients; 85 (36 men, 58 ± 13 years) with hypertensive LVH (LV mass index >131 g/m² in men and >100 g/m² in women), and 28 controls (12 men, 55 ± 8 years) without LVH and with normal filling. Pts with normal dobutamine echocardiography and no history of coronary artery disease were selected in order to exclude a contribution from ischemia or scar. All pts underwent gray scale and color tissue Doppler imaging from 3 apical views, which were stored and analyzed off line. Integrated backscatter (IB) and strain rate (SR) imaging were used to detect changes in structure and function; average cyclic variation (CV) of IB, SR and peak systolic strain were calculated by averaging each segment. Calibrated IB intensity, corrected for pericardial IB intensity, was measured in the septum and posterior wall from the parasternal long axis view. **Results:** Abnormal LV filling (identified if the E wave deceleration time was >240 ms and/or ratio of early to late peak mitral annulus velocities <1.0) was present in 65 LVH patients. Pts with LVH significantly differed from controls with respect to all IB and strain parameters, irrespective of the presence or absence of abnormal LV filling. LVH pts with and without abnormal LV filling showed significant differences in CV (6.4 ± 1.0 vs 7.3 ± 1.1 dB; p < 0.01) and SR (-1.33 ± 0.20 vs -1.48 ± 0.27 1/s; p < 0.01). Pts had similar blood pressure, heart rate and LV systolic function, but pts with abnormal LV filling had greater LV mass index (174 ± 46 versus 135 ± 27 g/m²; p < 0.01).

Conclusions: Structural and functional abnormalities can be detected in hypertensive LVH patients with and without abnormal LV filling. In addition to LVH, these myocardial abnormalities are likely to contribute to abnormal LV filling, and may be an early sign of LV damage.

9:36 a.m.

1165MP-124

Assessment of Systolic Function in Left Ventricular Aneurysms by Strain Rate Imaging: Studies at Baseline and With Alteration of Function in a Chronic Animal Model

Rosemary A. Rusk, Julia C. Swanson-Birchill, Crispin H. Davies, Sebastian T. Schindera, Michael Jones, Antoinette Kenny, Xiaokui Li, David J. Sahn, *Oregon Health & Science University, Portland, Oregon, Freeman Hospital, Newcastle upon Tyne, United Kingdom.*

Background: Assessment of regional systolic function is an important determinant in the management of patients with coronary artery disease. This study compared strain rates (SR) in normal segments and those encompassed by the ischemic aneurysm in a chronic animal model with LAD occlusion. **Methods:** The left anterior descending coronary artery was occluded in 8 sheep (weight 35 - 47kg) 19-27 weeks prior to the ultrasound session. At follow up, color tissue Doppler imaging was performed using a 2.5MHz transducer epi-

cardially on a GE/VingMed Vivid Five® scanner. Hemodynamic conditions were altered by administration of blood, dobutamine and metoprolol for a total of 29 steady hemodynamic states. Myocardial longitudinal peak SR during systole was measured off-line in the basal, mid and aneurysmal segments. **Results:** Peak systolic SRs in the basal segments (longitudinal shortening) were negative as expected (baseline -1.06 ± 0.31 , range of all stages -0.44 to -3.92). These were significantly different from the aneurysm segment results which were either near zero or positive (baseline 0.11 ± 0.11 , range of all stages -0.03 to 1.6 , $p < 0.001$). Administration of blood and dobutamine tended to increase and metoprolol decrease the negative (contraction) SR values in the basal segments but not in the aneurysmal segments. There was separability by SR between the basal and akinetic aneurysm segments at all stages, defining an area with close correlation ($r = 0.93$) to the size of the aneurysm measured post-mortem.



(18-29 years, 22 persons; 30-39,22; 40-49,22; 50-59, 18; ≥ 60 , 16). **Results:** Systolic strain and strain rate tended to decrease after age 50 years ($p = 0.08$ and 0.03 respectively), with a more significant fall in diastolic E/A ratio of strain and strain rate after age 50 year ($p \leq 0.003$). Ventricular septal wall data are shown in the figure.

Conclusion: Myocardial strain and strain rate may present a new, noninvasive method for quantifying regional myocardial function. Like Doppler mitral inflow velocity, strain and strain rate show age-related changes. These normal values should assist in bringing strain and strain rate imaging into more widespread clinical use.

10:12 a.m.

1165MP-127

Angle-Corrected Color Strain Imaging and Its Application to Quantitative Assessment of Regional Contraction

Satoshi Nakatani, Jiyoung Kim, Akihisa Hanatani, Yoshio Yasumura, Masakazu Yamagishi, Masafumi Kitakaze, Kunio Miyatake, *National Cardiovascular Center, Suita, Japan.*

Background: Myocardial strain rate, defined as the spatial differentiation of local velocity, is determined by tissue Doppler imaging. Although strain rate can reflect regional wall function independent of heart translation, it is susceptible to noise and only motion parallel to the ultrasound beam can be determined. Integration of strain rate by time yields myocardial strain that is more robust to noise. Therefore, it is expected that application of strain and calculation of the velocity component toward a contraction center can solve the above problems. We thus developed prototype 2-dimensional angle-corrected tissue strain imaging system capable of displaying color-coded strain (Apliq, Toshiba Corp., Japan) and quantitatively assessed wall motion by myocardial strain.

Methods: 16 patients with various cardiac diseases (14 men, mean age 49 ± 14 years) were studied using tissue Doppler imaging. Parasternal long-axis view was obtained and septal 2 segments and posterior 2 segments were analyzed. To correct the Doppler incident angle, a contraction center was set at the apical 1/3 in the left ventricular cavity. Then, tissue velocity and myocardial strain rate toward the center were calculated. Angle-corrected myocardial strain was obtained by integrating strain rate using 2-dimensional tissue Doppler tracking technique, and color-coded strain imaging was displayed (red = lengthening, blue = shortening).

Results: Angle-corrected color strain imaging could show strain map on 2-dimensional image, which well reflected wall motion. 62 segments were quantitatively analyzable (28 = normokinesis, 19 = hypokinesis, 15 = akinesis). Myocardial strain of normokinetic, hypokinetic and akinetic segments were significantly different each other ($118 \pm 46\%$ for normokinesis, $38 \pm 27\%$ for hypokinesis, $p < 0.0001$ vs. normokinesis, and $-3 \pm 15\%$ for akinesis, $p < 0.0001$ vs. normokinesis and $p < 0.005$ vs. hypokinesis).

Conclusion: The newly developed angle-corrected myocardial strain imaging could show the color map of regional strain. Myocardial strain determined by the present system was useful to assess wall function quantitatively.

10:24 a.m.

1165MP-128

Should Both Regional Deformation and Velocity of Deformation Be Measured to Characterize Changes in Myocardial Deformation Induced by Alterations in Inotropic States and Heart Rate?

Frank Weidemann, Fadi Jamal, Piet Claus, Miroslaw Kowalski, Liv Hatle, Ivan De Scheerder, Frank Rademakers, Bart Bijnens, George R. Sutherland, *University Hospital Gasthuisberg - Cardiology Department, Leuven, Belgium.*

Background: We sought to investigate in a closed-chest pig model how the two regional deformation parameters peak systolic strain rate (maximal velocity of deformation in systole) and systolic strain (magnitude of deformation in systole) are related to stroke volume and contractility in the presence of a wide range of heart rates (HR) and positive or negative sympathetic pharmacological stimulation.

Methods: In 20 closed chest pigs regional radial deformation of the posterior wall was quantified by ultrasound derived peak systolic strain rate and systolic strain measurements. A Contractility index was measured as the ratio of end-systolic strain / end-systolic wall-stress. HR and contractility were varied by atrial pacing (AP=100-80/min, n=7), incremental dobutamine infusion (DI=2.5-20 mg/kg/min, n=7) or continuous esmolol infusion (0.5 mg/kg/min) + subsequent pacing (100-180/min) (EI group, n=6).

Results: Baseline peak systolic strain rate and systolic strain averaged 5.0 ± 0.4 1/s and $60 \pm 4\%$. Peak systolic strain rate and the contractility index increased linearly with DI ($20 \mu\text{g/kg/min}$: strain rate $= 9.9 \pm 0.7$ 1/s, $p < 0.0001$ vs baseline) and decreased with EI (strain rate $= 3.4 \pm 0.1$ 1/s, $p < 0.01$). During pacing, peak systolic strain rate and the contractility

1165MP-125

Strain Rate Imaging or Doppler Myocardial Imaging for the Detection of Regional Myocardial Ischemia During Stress Echocardiography: Which Method Is Superior?

Jens-Uwe Voigt, Bert Exner, Kristin Schmiedehausen, Andrej Schmidt, Dierk Werner, Uwe Nixdorff, Frank A. Flachskampf, Werner G. Daniel, *University Erlangen, Erlangen, Germany.*

Background: In the past, many attempts have been made to use Doppler myocardial imaging (DMI) to make the interpretation of stress echo studies less subjective. However, high interindividual differences in wall motion velocities as well as translation artefacts and particular velocity summation effects complicate the reading of such data. Strain Rate Imaging (SRI) is a new tissue Doppler based technique to identify literally regional myocardial dysfunction independent of translation and summation artefacts and therefore may be superior to DMI.

Methods: 13 patients with suspected coronary artery disease but normal regional myocardial function at rest underwent a standard dobutamine stress echo (DSE) examination. Tc-Sestamibi (MIBI) was administered simultaneously at peak stress for the comparison with scintigraphy. Myocardial colour Doppler and grey scale loops were acquired from an apical window with a System Five scanner (GE Vingmed, Norway). Curved M-Mode (CMM) still images of longitudinal velocity (VEL) and strain rate (SR) of 2 or 3 heart cycles were reconstructed from the digitally stored data for each left ventricular wall. According to literature, a delayed or reduced systolic deformation (SRI) or delayed or reduced peak systolic VEL (TVI), and the occurrence of post systolic shortening (PSS, SRI) or prominent positive post systolic VEL peaks (TVI) were chosen as markers of ischaemia. Readings were compared segmentwise to MIBI.

Results: A total of 234 myocardial segments (SEG) was analysed. According to MIBI, 35 SEG became ischaemic at peak stress. In SRI CMM still images, those SEG were recognised with a sensitivity (SEN) of 78% and a specificity (SPEC) of 95%, which was not significantly different from conventional grey-scale quad screen readings. For TVI CMM, however, the segmentwise comparison to MIBI showed a SEN of 44% and a SPEC of 90% ($p < 0.01$).

Conclusion: Besides some VEL pattern changes in basal segments, TVI was not able to reliably detect stress induced ischaemia during DSE in this study. SRI, however, allowed to more accurately describe myocardial ischaemia. We conclude, that SRI may have the potential to objectify stress echocardiography.

10:00 a.m.

1165MP-126

Regional Myocardial Strain and Strain Rate Measurements by Tissue Doppler Echocardiography in 100 Normal Volunteers

Jing Ping Sun, Neil L. Greenberg, Graig R. Asher, Mario J. Garcia, William J. Stewart, James D. Thomas, *The Cleveland Clinic Foundation, Cleveland, Ohio.*

Background: Evaluation of regional myocardial function is an important goal in clinical cardiology. A new echocardiographic method of quantifying regional deformation has been introduced based on the principles of 'strain' and 'strain rate' imaging. This method has been validated in animal experiments and early clinical use. However, there are limited measurements in normal populations to use as data reference. **Methods:** In 100 (52 male, 42 ± 15 years old) normal volunteers, strain and strain rate were measured by tissue Doppler imaging (GE-Vingmed Vivid Five, Milwaukee, WI) on apical 4 and 2 chamber views. Each wall of the LV was divided into base, middle and apex and all measurements were averaged from three cardiac cycles. The study population was divided by age group