

CASE REPORT

Angiolymphoid Hyperplasia Presenting as a Radial Artery Aneurysm

H. S. Khaira*, N. S. Deshmukh¹ and R. K. Vohra

Department of Vascular Surgery and ¹Pathology, University Hospital Birmingham NHS Trust, Raddlebarn Road, Selly Oak, Birmingham B29 6JD, U.K.

Introduction

Angiolymphoid hyperplasia (ALH) with eosinophilia is an unusual vascular proliferation with stromal inflammation occurring predominantly in the dermis and subcutaneous tissue of the head and neck in women.¹ We report a case presenting as a radial artery aneurysm.

Case Report

A 28-year-old left-handed Muslim waiter presented with a painless swelling on the volar aspect of his left wrist. A "pyogenic granuloma" had been excised from this site 5 years previously. Since then the swelling had gradually increased in size.

On examination he had a 3 cm × 2 cm pulsatile swelling in the region of the left radial artery. There were no other problems with the cardiovascular system. Duplex scanning suggested this to be an aneurysm of the radial artery. He had a mild eosinophilia ($1.0 \times 10^9/L$).

At operation, a tumour surrounding the radial artery was found (Fig. 1) and excised. The defect was repaired with a reversed cephalic vein interposition graft. Histology showed a lobular tumour containing a mixture of eosinophils, lymphocytes, plasma cells and proliferated vessels lined by epithelioid endothelial cells in a myxoid stroma. Figure 2 shows a blood vessel with prominent large pleomorphic endothelial cells and an inflammatory infiltrate rich in eosinophils, lymphocytes, histiocytes and plasma cells.

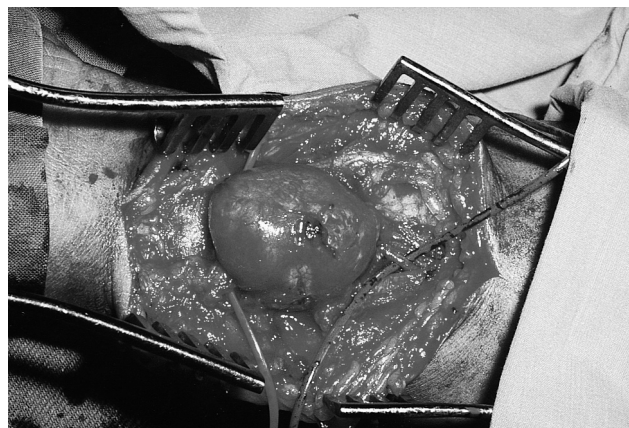

Fig. 1. Operative photograph showing the tumour arising from the radial artery.

On review 2 months postoperation the graft was working well.

Discussion

ALH was first described by Wells and Whimster.² ALH is a benign vascular lesion that is characterised by well-formed, capillary-sized vessels lined by histiocytoid or epithelioid endothelial cells and often accompanied by a secondary inflammatory infiltrate.³ It is debated whether these lesions are reactive or neoplastic – this is reflected by the various names given to the condition including epithelioid hemangioma, pseudopyogenic granuloma,¹ and inflammatory angiomatous nodules.³ There has been considerable controversy about whether Kimura's disease and ALH are related.^{4,5} Recent evidence⁴ shows that these are separate disease entities. Kimura's disease shows typical lymphoid follicles, is associated with lymphadenopathy and is always accompanied by peripheral eosinophilia. ALH

* Please address all correspondence to: H. S. Khaira, 26 Midgley Drive, Four Oaks, Sutton Coldfield, West Midlands, B74 2TW, U.K.

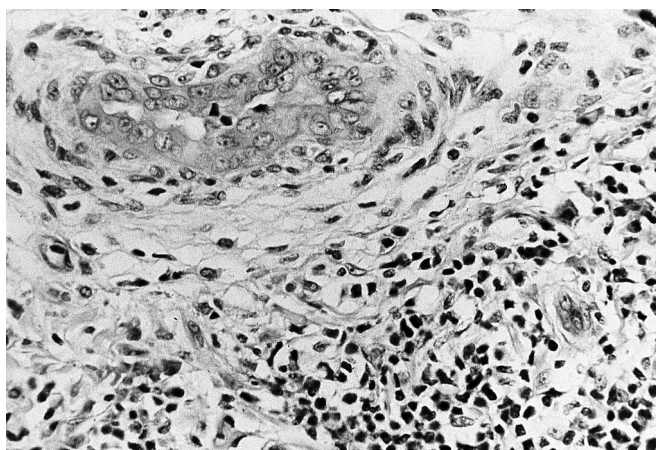

Fig. 2. Blood vessels with prominent endothelial cells and inflammatory infiltrate rich in eosinophils.

shows typical changes in endothelial cells, is characterised by superficial papules or nodules without lymphadenopathy and is frequently accompanied by peripheral eosinophilia.

This tumour has been previously reported twice arising from the radial artery.^{5,6} It has also been reported in the heart.⁷ The series reported by Fetsch and Weiss³ showed that in 63% of cases an artery or vein was associated with the mass and in the majority of cases the vessel was damaged.

Previous reports⁶ have shown a weak association with local trauma. Morton⁶ suggests that trauma may

be an initiating factor or may alter the disease process. Although there is no history of trauma in our case, the surgery performed 5 years previously may be implicated.

This rare tumour behaves in an indolent manner with occasional local recurrence.^{1,6} The tumour reported in this case may represent local recurrence or the effect of trauma from the initial operation. There have been no reports of metastases.¹⁻⁷

References

- 1 ENZINGER FM, WEISS SW. Chapter 16: Benign tumours and tumour-like lesions of the blood vessels. In: Enzinger FM, Weiss SW (Eds). *Soft tissue tumours*. St Louis: CV Mosby, 1983: 379-421.
- 2 WELLS GC, WHIMSTER IW. Subcutaneous angiolymphoid hyperplasia with eosinophilia. *Br J Dermatol* 1969; **81**: 1-15.
- 3 FETSCH JF, WEISS SW. Observations concerning the pathogenesis of epithelioid hemangioma (angiolymphoid hyperplasia). *Modern Pathology* 1991; **4**: 449-455.
- 4 CHUN SI, JI HG. Kimura's disease and angiolymphoid hyperplasia with eosinophilia: clinical and histopathological differences. *J Am Acad Dermatol* 1992; **27**: 954-958.
- 5 REED RJ, TERAZAKIS N. Subcutaneous angioblastic lymphoid hyperplasia with eosinophilia (Kimura's disease). *Cancer* 1972; **29**: 489-497.
- 6 MORTON K, ROBERTSON AJ, HADDEN W. Angiolymphoid hyperplasia with eosinophilia: report of a case arising from the radial artery. *Histopathology* 1987; **11**: 963-969.
- 7 DE NICTOLIS M, BRANCOSINI D, GOTERI G, PRAT J. Epithelioid haemangioma of the heart. *Virchows Arch* 1996; **428**: 119-123.

Accepted 29 April 1998