

IMAGES IN CARDIOLOGY

A Long-Kept Secret in the Heart



Muhammad Rizwan Sardar, MD,^{*†} Steven A. Goldstein, MD,[‡] Wajeeha Saeed, MD,[§]
 Gaby Weissman, MD[‡]

Wynnewood and Philadelphia, Pennsylvania; Washington, DC; and Bronx, New York



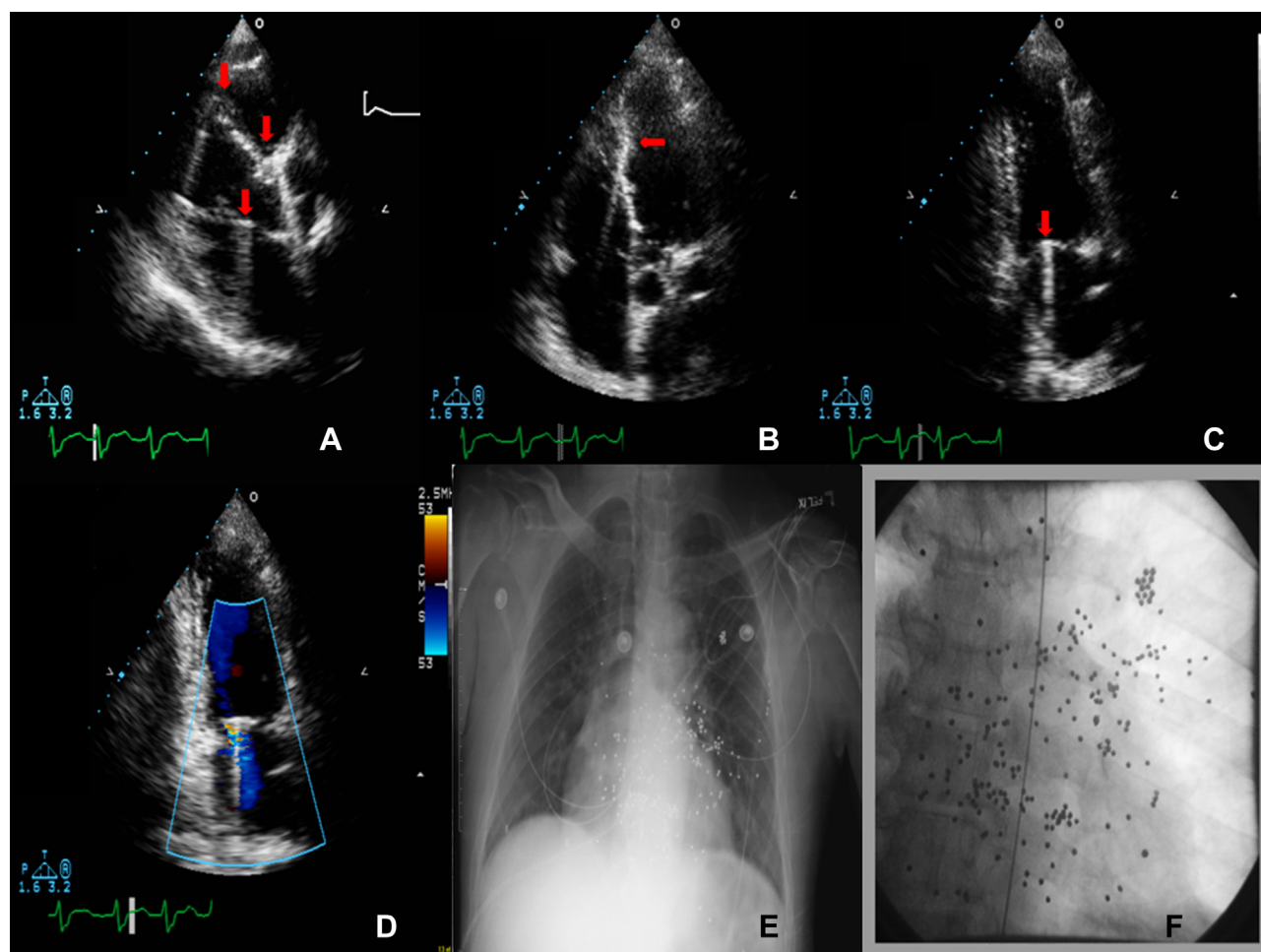

From the ^{*}Department of Cardiology, Lankenau Medical Center, Wynnewood, Pennsylvania; [†]Thomas Jefferson University, Philadelphia, Pennsylvania; [‡]Medstar Heart Institute, Washington Hospital Center, Washington, DC; and the [§]Department of Medicine, Albert Einstein College of Medicine, Bronx, New York. Manuscript received October 17, 2013; accepted November 5, 2013.

A 61-year-old man with a known history of chronic hepatitis C was evaluated for chest pain due to non-ST-segment elevation myocardial infarction. On chest x-ray and angiography, many small radio-opaque foreign objects were scattered throughout the precordium. The patient stated that he had been shot by a shotgun 25 to 30 years ago during a fight. He had a prolonged hospitalization at that time, but had been asymptomatic ever since. The patient's echocardiogram revealed echo shadows (**arrows**) consistent with shotgun pellets in the interventricular septum, anterior mitral valve leaflet, and right ventricular outflow tract (**A to C**, [Online Video 1](#)). There was no significant valvular regurgitation (**D**, [Online Video 2](#)). Chest x-ray revealed multiple pellets (**E**), and the fluoroscopic image showed pellets moving consonant with cardiac motion (**E and F**, [Online Video 3](#)). The patient was discharged after an uneventful recovery from his non-ST-segment elevation myocardial infarction.