



Late follow-up of patients submitted to subtotal splenectomy

Andy Petroianu*, Vivian Resende, Rodrigo Gomes Da Silva

Alfa Institute of Gastroenterology, Hospital of Clinics, Federal University of Minas Gerais, Belo Horizonte, Brazil

KEYWORDS

Partial splenectomy;
Subtotal splenectomy;
Spleen;
Splenic preservation;
Postoperative

Abstract *Background:* Over the past 21 years, we have performed more than 200 subtotal splenectomies, in which the upper splenic pole vascularized only by the gastrosplenic pole vascularized only by the gastrosplenic vessels is preserved, to treat different pathologic conditions. A meticulous follow-up of the postoperative results of this procedure is of fundamental importance.

Methods: All patients undergoing subtotal splenectomy were invited to be reviewed. A total of 86 patients who had undergone surgery 1–20 years ago were gathered; the surgical procedure was performed for one of the following conditions: portal hypertension due to schistosomiasis ($n = 43$), trauma ($n = 31$), Gaucher's disease ($n = 4$), myeloid hepatosplenomegaly due to myelofibrosis ($n = 3$), splenomegaly retarded growth and sexual development ($n = 2$), severe pain due to splenic ischemia ($n = 2$) and pancreatic cystadenoma ($n = 1$). Patients underwent a hematological examination, an immunological assessment, abdominal ultrasonography, computed tomography, scintigraphy and endoscopy.

Results: Increased white blood cell count and platelets were the only hematological abnormalities. No immunological deficit was found. Esophageal varices were still present in patients who underwent surgery because of portal hypertension although without rebleeding. The ultrasound, tomography and scintigraphy examinations confirmed the presence of functional splenic remnants without significant size alteration.

Conclusions: Subtotal splenectomy seems to be a safe procedure that can be useful in treating conditions involving the spleen. The functions of the splenic remnants are preserved during long periods of time.

© 2006 Surgical Associates Ltd. Published by Elsevier Ltd. All rights reserved.

Introduction

Our studies relating to subtotal splenectomy preserving the upper pole vascularized by the spleno-gastric vessels began in 1979. After 5 years of

* Corresponding author. Avenida Afonso Pena, 1626-apto. 1901, Belo Horizonte, MG 30130-005, Brazil. Tel./fax: +55 31 3274 7744.

E-mail address: petroian@medicina.ufmg.br (A. Petroianu).

experimental investigations in mice, rats, rabbits, cats, dogs and pigs, we were authorized by our Institution to operate on patients with portal hypertension due to schistosomiasis and previous variceal bleeding, and later extending to other diseases.^{1–9}

In an attempt to preserve the splenic function, we maintained the upper splenic pole (subtotal splenectomy). Previously we had combined this procedure with a splenorenal shunt.^{10–13} In the presence of hepatic failure, cardiopulmonary congestive dysfunction or encephalopathy, especially in patients over 40 years of age, we combine the subtotal splenectomy with external portal variceal disconnection and suture gastric and esophageal varices, through an anterior gastrotomy.¹⁴ We find this option better than a portal systemic shunt.

Subtotal splenectomy was also performed in patients with Gaucher's disease in which giant splenomegaly caused abdominal discomfort, respiratory distress and walking difficulties.^{15,16} A total splenectomy in this disease frequently causes liver enlargement and bone fractures due to deposition of glucocerebroside.^{17–20} Lethal infection is another complication that may follow total splenectomy.²⁰ To avoid this complication, partial splenectomy, preserving the splenic pedicle, has been proposed.^{17,18} However, several reports have described splenic remnant enlargement, leading to recurrent hypersplenism.^{19,20} The maintenance of the upper pole vascularized by the splenogastric vessels potentially avoids some of those complications and does not result in spleen enlargement.^{15,21,22}

Myeloid hepatosplenomegaly due to myelofibrosis is another disease that may induce an extraordinary enlargement of the spleen.²³ The giant spleen leads not only leads to the same discomfort similar to that described in Gaucher's disease, but also to severe hematological complications.^{24–26} Even though total splenectomy may be helpful in myeloid hepatosplenomegaly this procedure results in great morbidity and mortality.^{23,24,26–28} Postoperative massive liver enlargement and rupture due to myeloid hepatomegaly, infections and bleeding are the most frequent complications of total splenectomy.^{24,26–30} Splenic artery ligation and partial splenectomy with preservation of the splenic pedicle are only palliative, since symptoms and splenic enlargement usually recur.^{29–33} Preservation of the uppermost part of the spleen vascularized only by the splenogastric vessels maintains splenic function without enlargement of the organ.^{21,34}

In trauma, the spleen is almost always normal and there is no reason to remove this important organ. The multiple complications of the asplenic condition, including severe sepsis and precocious death, are well established in the literature.^{35,36} In

order to prevent such adverse events, non-operative management and surgical procedures that preserve the spleen are routinely performed at most of advanced emergency services.^{37–39} Injuries to the splenic pedicle have challenged both non-operative management and conservative operations. In these cases, we have successfully performed subtotal splenectomy, preserving the upper splenic pole supplied only by the splenogastric vessels.

Traditionally, distal pancreatectomy has included total splenectomy.^{40,41} Preservation of the spleen after ligation of its pedicle and maintenance of its main branches have been proposed in the literature.^{40–44} However, when it is not possible to preserve the splenic pedicle or its major branches, the surgeon may still preserve the upper pole supplied by the splenogastric vessels.⁴⁵

According to published reports, the presence of splenomegaly in children and teenagers leads to retarded of growth and late sexual development, and therefore total splenectomy is frequently indicated.⁴⁶ However, in our experience subtotal splenectomy is sufficient to induce normal growth.⁴⁷ Patients who were operated by us using this procedure reached normal somatic and sexual development in less than 2 years.

Another indication for total splenectomy is leukemia and lymphomas that are difficult to control with chemotherapeutic drugs. Even in these cases, subtotal splenectomy is a better option due to the maintenance of the splenic defense capabilities without the adversities of splenomegaly.⁴⁸

Vascular thrombosis and splenic malformations may provoke severe pain that does not respond to regular analgesic drugs. In these cases, removal of the spleen is indicated. To avoid the complications of the asplenic condition, we have performed laparoscopic subtotal splenectomy. This operation preserves the upper splenic pole with its proper vessels that prevent the effects of vascular pedicle thrombosis.^{49,50}

The present paper describes the late follow-up of 86 patients that are a subpopulation of the more than 200 patients who underwent subtotal splenectomy during the past 22 years at our institution.

Methods

We assessed 86 patients who had undergone subtotal splenectomy (Fig. 1) from 1 to 21 years previously for one of the following conditions: portal hypertension due to schistosomiasis with previous variceal bleedings ($n = 43$), trauma ($n = 31$; 24 patients with grade III severe splenic parenchyma trauma and 7 with grade IV, splenic parenchyma and vascular pedicle damage), Gaucher's disease



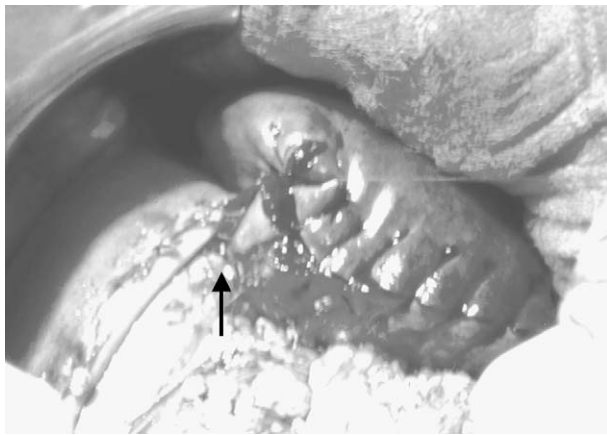

Figure 1 Surgical aspect of subtotal splenectomy performed in a patient with portal hypertension. Observe the splenogastric vessels (arrow).

($n = 4$), myeloid hepatosplenomegaly due to myelofibrosis ($n = 3$), splenomegalic retarded growth and sexual development ($n = 2$), severe pain caused by splenic ischemia ($n = 2$) and cystadenoma of the pancreatic tail ($n = 1$). Other patients who had undergone the procedure refused to undergo the examinations or did not return and were excluded from the present investigation. There were 55 men and 31 women in this study group. Their ages at the time of this study ranged from 17 to 81 (44.4 ± 18.8) years at the time of the present study.

In addition to answering questions related to their disease, operation and postoperative period the patients underwent complete physical examination. Complementary examinations included laboratory hematological and immunological (IgM, IgA, IgG, and active B and T lymphocytes) evaluation, upper GI endoscopy, abdominal ultrasonography, abdominal CT scan and splenic scintigraphy with ^{99m}Tc sulfur colloid.

Results

All patients were satisfied with the results of the operation. They had no severe complications in the postoperative period. According to pathologic condition, specific postoperative findings were recorded as follows.

Portal hypertension due to schistosomiasis

Episodes of fever (higher than 37.5°C) not related to signs of infection occurred in 26 patients, but one patient was diagnosed with pneumonia in the postoperative period successfully treated with antibiotics. At physical examination following surgery, discrete ($n = 8$) or moderate ($n = 2$) ascites was

found in 10 patients with portal hypertension who underwent external portal variceal disconnection. There was no evidence of hepatic or renal disturbances among these patients. Six patients had supraumbilical median incisional hernias. Postoperative prothrombin times were 64% and 100% of reference values. However, in the preoperative period, the prothrombin time in patients with portal hypertension was 41–79% of reference time without clinical manifestations. Endoscopy revealed esophageal varices in 33 patients and gastric varices in 12 patients who had undergone the treatment for portal hypertension. These varices were of smaller size than those found in the preoperative period. No signs suggesting bleeding risk were found in any of these patients.

Trauma

Fever not related to signs of infection occurred in eight patients, five with grade III severe splenic parenchyma trauma and three with parenchyma and vascular pedicle grade IV splenic trauma.

Gaucher's disease

All of these patients had a palpable liver at 3–5 cm below the rib cage.

Myeloid hepatosplenomegaly due to myelofibrosis

One patient had pneumonia in the postoperative period treated with antibiotics. All patients presented hepatomegaly at the level of the right rib frame.

The hematological examination of patients in all groups revealed a red cell count ranging from 4.0 to $5.6 \times 10^6/\mu\text{l}$. The white cell count ranged between 3400 and $47,000/\mu\text{l}$, even without septic manifestations. In the preoperative period, the white cell count ranged from 1100 to $9400/\mu\text{l}$, with lower values in patients with portal hypertension. Howell–Jolly bodies, characteristic of asplenia, were not found in this series.

Platelet levels ranged from 135×10^3 to $430 \times 10^3/\mu\text{l}$ except for two patients, one with portal hypertension (2055×10^6) and the other with myeloid hepatosplenomegaly (2.142×10^6). Neither patient presented signs of coagulopathy in the postoperative period. Before the operation, the number of platelets ranged between 18 and $191 \times 10^3/\mu\text{l}$, with no clinical abnormalities.

The immunological pattern showed normal level of immunoglobulins in all patients. IgM ranged between 82 and 235 mg/100 ml, IgA from 141 to

604 mg/100 ml, and IgG from 1000 to 2314 mg/100 ml. The levels of lymphocytes were normal in all patients. Active B lymphocyte levels ranged from 11 to 19/mm³, and T lymphocyte levels from 23 to 52/mm³.

The ultrasound examination showed splenic remnant ranging from 2.9 to 18.1 cm in 30 patients. The portal vein revealed thrombosis of the left branch in 10 patients, with no clinical manifestations. CT scans showed the splenic upper pole stump supplied by the splenogastric vessels (Fig. 2). Scintigraphic images of the splenic remnants were positive in 54 cases (Fig. 3). Twelve of the patients did not present for the splenic scintigraphic image and 20 patients did not receive authorization for this examination.

Discussion

All patients who underwent subtotal splenectomy are registered in our hospital, but unfortunately we could not contact more than 40% of them. This difficulty is very common in Brazil because of widespread population migration. On the other hand, when the patients develop complications following the surgical procedure, they do return to the hospital of origin.

The subtotal splenectomy was performed in trauma only in thermodynamically unstable cases with splenic trauma grades III and IV. Even in these cases, during the operation we try to preserve all organs by suturing the parenchyma or bleeding vessels if patient is not in shock. In our experience, many patients with splenic trauma, even with grades III and IV, are clinically stable and do not require operative procedure. In grade V splenic



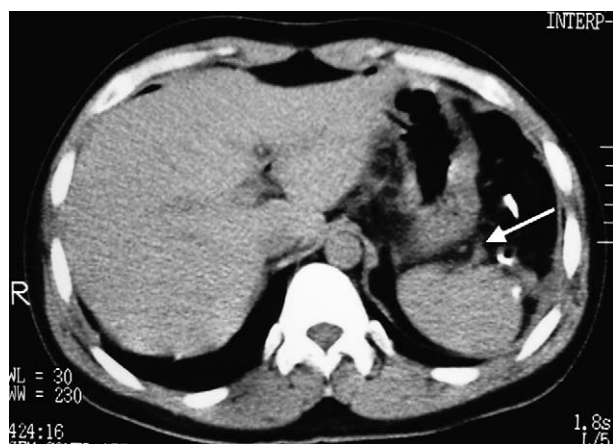

Figure 2 Tomographic image of splenic remnant during the late postoperative period following subtotal splenectomy for splenic ischemia. Observe the splenogastric vessels (arrow).

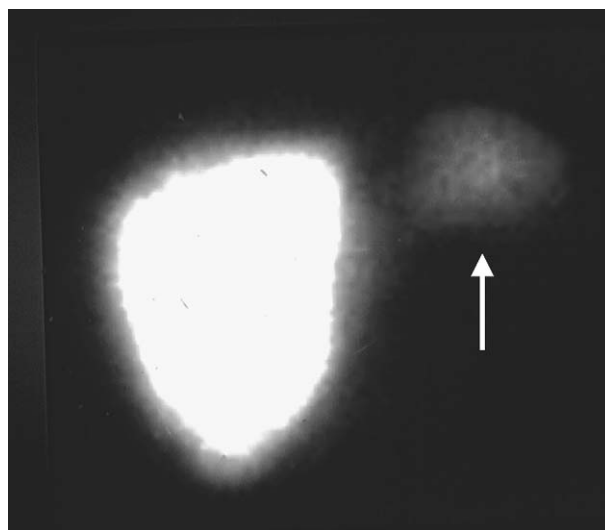

Figure 3 Scintigraphic image (using ^{99m}Tc sulfur colloid) of a splenic remnant (arrow) after subtotal splenectomy for portal hypertension.

trauma or in shock, total splenectomy and splenic autotransplants are our surgical choice.

The outcome for patients who underwent subtotal splenectomy in the present study was favorable in various aspects. Previously, we verified that postsplenectomy infection is very rare in adults undergoing surgery for portal hypertension due to schistosomiasis, even without vaccination^{13,51}. In fact the efficacy of vaccination is complete only in presence of spleen and when splenic tissue is present, no specific vaccination is necessary. However some patients presented with fever episodes without immune deficiency.¹³ Even though post-splenectomy fever is frequently reported in the literature, the exact mechanism is not completely understood.^{52,53} Some of our patients presented such episodes of fever until the late postoperative period. Episodes of fever were not considered to be a problem for the patients in the present study. Pneumonia was the only severe postoperative infection and had a benign course.

Ascites is a frequent finding in the early postoperative period of patients with portal hypertension due to schistosomiasis.¹³ Some patients may persist with this complication for longer periods of time. Control with diuretics is the therapeutic regimen of choice and was employed with our patients; this complication did not represent a major problem.

In this study we describe incisional hernias due to failure of the supraumbilical median incision closure. The level of care taken not to damage the veins of the hepatic round ligament played an important role in the development of this

complication. The development of these hernias led us to change the operative approach to a left medial paramedian incision. During the last 14 years, using this approach, we have not had major incisional complications.

All patients with myeloid hepatosplenomegaly had enlargement of the liver during the early postoperative period. However, after 6 months this organ reduced in size. Reportedly, the enlargement of the liver is one of the most severe complications after total splenectomy in patients with this disorder.^{27–30} Lethal hemorrhages and extreme discomfort may occur in such circumstances. We did not find reports in the literature of a significant hepatic reduction. In our patients, livers that increased in size by 12 and 14 cm immediately after the subtotal splenectomy are now palpable at the level of the rib cage. We believe that partial preservation of the spleen may be involved in this observation, therefore the finding should be better evaluated.

Leukocytosis and thrombocytosis of splenectomized patients have not been well explained in the literature. The absence of clinical manifestations indicates that this is a benign condition that should not be called hypersplenism, which refers to a severe disorder of the spleen.⁵⁴ We have no data to explain thrombocytosis in patients with subtotal splenectomy. We believe it may be worth supposing that after the major trauma of subtotal splenectomy, the splenic tissue does not work adequately during the early postoperative period. After its recovery in a few weeks, the control of platelets by the spleen is re-established and the number of these elements decreases to normal values.

A frequent complication for patients with Gaucher's disease undergoing total splenectomy is severe bone pain and frequent fractures.^{16,19,20} Hepatic enlargement with functional compromise may also occur. Our patients presented no bone complaints and their liver enlargement was moderate.

In portal hypertension due to schistosomiasis, the prothrombin time is almost always under 70% of the reference time. This is not well understood, but it does not mean coagulopathy.⁵⁴ After subtotal splenectomy, prothrombin time increased in all patients, even in the presence of remnant splenic tissue.

Esophageal and gastric varices of patients with portal hypertension rarely disappear after surgical treatment. It is of the utmost importance to relieve internal variceal pressure. The complete absence of late postoperative bleedings confirms the efficacy of our procedures. Partial splenectomy with preservation of the splenic pedicle for the treatment of portal hypertension due to schistosomiasis has been

published previously.^{55,56} However, the reported results were not as good as those obtained in our study, probably due to the adverse effects induced by the maintenance of the splenic vascular pedicle.

Partial splenectomy with preservation of the splenic pedicle usually results in splenic remnant enlargement, provoking abdominal discomfort especially in patients with portal hypertension, Gaucher's disease or myeloid hepatosplenomegaly.^{20,31,32,55} This symptom by itself was an indication for surgery in the present study. The splenogastric vessels maintain the vitality of the upper pole. However, these vessels are incapable of inducing enlargement of the organ or blood supply to an enlarged spleen.⁴⁹ Nevertheless, the splenic stump maintains the functions of the organ.

Clinical, laboratory and scintigraphic studies showed preserved function of all splenic remnants. Further improvement of splenic function over time was observed both experimentally and clinically in the present investigation. The absence of splenic images in some scintigraphies may be explained by failures of the method, since hematological and immunological examinations did not show signs of asplenic process. Reportedly, inadequate tomographic and scintigraphic images may occur in 5–30% of these tests.^{57–59} The factors that produce this failure in imaging have not yet been established. The great variation to the spleen remnant size is due to the total amount of spleen left at the operation depending on the extension of the splenic trauma or number of splenogastric vessels. When there are only one or two splenogastric vessels, it is possible to preserve lesser amount of splenic tissue than when there are more splenogastric vessels.

In conclusion, the 20 years of follow-up of patients undergoing subtotal splenectomy have shown that this procedure should be considered for the treatment of trauma, portal hypertension, myeloid hepatosplenomegaly, Gaucher's disease, splenomegalic retarded growth and sexual development due to splenomegaly, severe pain due to splenic ischemia, chronic leukemia, lymphomas and surgical disorders of the distal part of the pancreas. This procedure may be performed by laparotomy or laparoscopy and seems to be a safe treatment option for conditions involving the spleen. The functions of the splenic remnants are preserved during long periods of time. Further studies with larger numbers of cases should be performed to further evaluate this therapeutic alternative.

Acknowledgments

The authors thank Professor Dr. Dulmar Garcia de Carvalho for endoscopic procedures, Professor

Dr. Carlos Jorge Rodrigues Simal for the scintigraphies, and Dr. Rogério Augusto Pinto da Silva for the ultrasonographic studies. The authors are grateful to Conselho Nacional de Desenvolvimento Científico e Tecnológico (CNPq) and to Fundação de Assistência à Pesquisa de Minas Gerais (FAPEMIG) and for the financial support.

References

- Petroianu A. Esplenectomia subtotal e anastomose esplenorenal proximal para tratamento da hipertensão portal. *Rev Bras Cir* 1983;73:101–4.
- Petroianu A, Ferreira VLM, Barbosa AJA. Morphology and viability of the spleen after subtotal splenectomy. *Braz J Med Biol Res* 1989;22:491–5.
- Petroianu A, Barbosa AJA. Quantitative studies on the macrophage phagocytosis in whole spleen and in the remnant of subtotal splenectomy. *Med Sci Res* 1991;19:373–5.
- Petroianu A, Simal CJR, Barbosa AJA. Splenic macrophage phagocytic function after subtotal splenectomy in dog. *Med Sci Res* 1992;20:127–8.
- Petroianu A, Simal CJR, Barbosa AJA. Impairment of phagocytosis by mammalian splenic macrophages by ^{99m}Tc sulphur colloid. *Med Sci Res* 1992;20:847–9.
- Petroianu A. Splenic viability after segmental devascularization. *Rev Paul Med* 1992;110:39–41.
- Petroianu A, Simal CJR. Shifts of the reticuloendothelial system uptake pattern induced by carbon colloid. *Med Sci Res* 1993;21:311–2.
- Petroianu A, Simal CJR, Barbosa AJA. Assessment of phagocytic function in remnants of subtotal splenectomy and in autologous spleen implantation. *Med Sci Res* 1993;21:715–7.
- Petroianu A, Berindoague RN. Laparoscopic subtotal splenectomy. *Minerva Chir* 2004;59:501–5.
- Petroianu A. Treatment of portal hypertension by subtotal splenectomy and central splenorenal shunt. *Postgrad Med J* 1988;64:38–41.
- Petroianu A, Petroianu LPG. A twelve-year-follow-up of subtotal splenectomy and central splenorenal shunt for treatment of schistosomatic portal hypertension. *Folha Méd* 1998;116:107–9.
- Petroianu A. Avaliação imagiológica da esplenectomia subtotal e anastomose esplenorenal centralizada para o tratamento da hipertensão portal esquistossomática. *Rev Méd Minas Gerais* 1993;3:106–8.
- Araujo ID, Pinto PMM, Diniz GV, Petroianu A. Evolução pós-operatória tardia de pacientes esplenectomizados e portadores de derivação portossistêmica. *Rev Bras Med* 1991;48:271–4.
- Petroianu A. Subtotal splenectomy and portal-variceal disconnection in the treatment of portal hypertension. *Can J Surg* 1993;36:251–4.
- Petroianu A. Subtotal splenectomy in Gaucher's disease. *Eur J Surg* 1996;162:511–3.
- Fleshner PR, Aston DJ, Ludman MD. Gaucher disease. *J Pediatr Surg* 1989;24:610–2.
- Govrin-Yehudain J, Bar-Maor JA. Partial splenectomy in Gaucher's disease. *Israel Med Sci* 1980;16:665–8.
- Morgenstern L, Phillips EH, Fermelia D, Winstein IM. Near-total splenectomy for massive splenomegaly due to Gaucher disease. *Mount Sinai J Med* 1986;53:501–5.
- Kyllerman M, Conradi N, Mansson JE. Rapidly progressive type III Gaucher disease. *Acta Paediatr Scand* 1990;79:448–53.
- Fleshner PR, Aufses AHJR, Grabowski GA. A 27-year experience with splenectomy for Gaucher's disease. *Am J Surg* 1991;161:69–75.
- Petroianu A, Silva RG, Simal CJR. Late postoperative follow-up of patients submitted to subtotal splenectomy. *Am Surg* 1997;63:735–40.
- Petroianu A. Esplenectomia subtotal preservando o pólo superior suprido pelos vasos esplenogástricos. *Rev Col Bras Cir* 1994;21:21–6.
- Smith RE, Chelmoswiski MK, Szabo EJ. Myelofibrosis. *Am J Hematol* 1988;29:174–80.
- Järvinen H, Kivilaakso E, Ikkala E. Splenectomy for myelofibrosis. *Ann Clin Res* 1982;14:66–71.
- Saad GMP, Almeida TV. Mielofibrose idiopática. *Rev Paul Med* 1991;109:47–50.
- López-Guillermo A, Cervantes F, Bruguera M, Pereira A, Feliu E, Rozman C. Liver dysfunction following splenectomy in idiopathic myelofibrosis. *Acta Haematol* 1991;85:184–8.
- Jacobs P. Splenectomy and myelofibrosis. *South Afr Med J* 1976;50:550–1.
- Benbassat J, Penchas S, Ligumski M. Splenectomy in patients with agnogenic myeloid metaplasia. *Br J Haematol* 1979;42:207–14.
- Cabot EB, Brennan MF, Rosenthal DS. Splenectomy in myeloid metaplasia. *Ann Surg* 1978;187:24–30.
- Towell BL, Levine SP. Massive hepatomegaly following splenectomy for myeloid metaplasia. *Am J Med* 1987;82:371–5.
- Morgenstern L, Kahn FH, Weinstein IM. Subtotal splenectomy in myelofibrosis. *Surgery* 1966;60:336–9.
- Campos-Christo M. Partial splenectomies in hematologic diseases. *Chir Gastroenterol* 1993;9(Suppl. 2):23–9.
- Campos Christo MB, Didio JLA. Anatomical and surgical aspects of splenic segmentectomies. *Ann Anat* 1997;179:461–74.
- Petroianu A. Subtotal splenectomy for treatment of patients with myelofibrosis and myeloid metaplasia. *Int Surg* 1996;81:177–9.
- Offenbartl K. Postsplenectomy sepsis. *Bull Lund Univ* 1985;56:4–65.
- Pimpl W, Dapunt O, Kaindl H. Incidence of septic and thromboembolic-related deaths after splenectomy in adults. *Br J Surg* 1989;76:517–21.
- Upadhyaya P. Conservative management of splenic trauma. *Pediatr Surg Int* 2003;19:617–27.
- Poulin EC, Thibault C, Côtéaux JG, Côté G. Partial laparoscopic splenectomy for trauma. *Surg Laparosc Endosc* 1995;5:306–10.
- Resende V, Petroianu A. Subtotal splenectomy for treatment of severe splenic injuries. *J Trauma* 1998;44:933–5.
- Cooper MJ, Williamson RCN. Conservative pancreatectomy. *Br J Surg* 1985;72:801–3.
- Richardson DQ, Scott-Conner CEH. Distal pancreatectomy with and without splenectomy. *Am Surg* 1989;55:21–5.
- Dawson DL, Scott-Conner CEH. Distal pancreatectomy with splenic preservation. *J Trauma* 1986;26:1142–5.
- Warshaw AL. Conservation of the spleen with distal pancreatectomy. *Arch Surg* 1988;123:550–3.
- Schein M, Freinkel W, D'Egidio A. Splenic conservation in distal pancreatic injury. *J Trauma* 1991;31:431.
- Petroianu A. Treatment of cystadenoma of the pancreatic tail by distal pancreatectomy and subtotal splenectomy. *Dig Surg* 1995;12:259–61.
- Chen Y, Dabovic B, Colarossi C. Growth retardation as spleen and thymus involution. *J Cell Physiol* 2003;196:319–25.

47. Petroianu A. Subtotal splenectomy for treatment of retarded growth and sexual development. *Minerva Chir* 2003;**58**:413–4.
48. Petroianu A. Subtotal splenectomy for the treatment of chronic lymphocytic leukemia. *Ann Hematol* 2003;**82**:708–9.
49. Petroianu A, Petroianu S. Anatomy of splenogastric vessels in patients with schistosomal portal hypertension. *Clin Anat* 1994;**7**:80–3.
50. Petroianu A, Andrade MAC, Neto RB. Laparoscopic subtotal splenectomy. *Aust New Zeal J Surg* 2006.
51. Petroianu A, Antunes LJ. Immune profiles in hepatosplenic Schistosomiasis mansoni after surgical treatments. *J Int Med Res* 1998;**26**:43–9.
52. Cooper MJ, Williamson RCN. Splenectomy. *Br J Surg* 1984;**71**:173–80.
53. Alves CAP, Rebouças G. Esplenectomia na esquistossomose hepato-esplênica. *Hospital* 1964;**66**:899–905.
54. Petroianu A, Oliveira AE, Alberti LR. “Hypersplenism” in schistosomatic portal hypertension. *Arch Med Res* 2005;**36**:496–501.
55. Kamel R, Dunn MA. Segmental splenectomy in schistosomiasis. *Br J Surg* 1982;**69**:311–3.
56. Cleve R, Saad WA, Herman P, Pugliese V, Zilberstein B, Laudanna AA, Rodrigues JJG. Portal hyperflow in patients with hepatosplenic mansonic schistosomiasis. *Rev Hosp Clin Fac Med S Paulo* 2004;**59**:10–4.
57. Hermann HJ, Winkel K. Scintigraphy of the spleen. *Lymphology* 1977;**10**:115–9.
58. Sapucahy MV, Faintuch J, Bresciani CJC, Bertevello PL, Habr-Gama A, Gama-Rodrigues JJ. Laparoscopic versus open splenectomy in the management of hematologic diseases. *Rev Hosp Clin Fac Med S Paulo* 2003;**58**:243–9.
59. Corazza GR, Tarozzi C, Vaira D, Frisoni M, Gasbarrini G. Return of splenic function after splenectomy. *Br Med J* 1984;**289**:861–6.

Available online at www.sciencedirect.com

