



ELSEVIER

CASE REPORT

JOURNAL of  
CARDIOLOGY

Official Journal of the Japanese College of Cardiology

www.elsevier.com/locate/jjcc

## Disopyramide for transient high-degree atrioventricular block in a young patient with a history of syncope

Yukoh Hirai (MD)<sup>a,\*</sup>, Hideya Yamamoto (PhD, FJCC)<sup>a</sup>,  
Yukiko Nakano (PhD)<sup>b</sup>, Hiroshi Ogi (MD)<sup>b</sup>,  
Shinji Kajiwarra (MD)<sup>c</sup>, Nobuoki Kohno (MD)<sup>a</sup>

<sup>a</sup> Department of Molecular and Internal Medicine, Hiroshima University Graduate School of Biomedical Sciences, 1-2-3 Kasumi, Minami-ku, Hiroshima 734-8551, Japan

<sup>b</sup> Department of Medicine and Molecular Science, Hiroshima University Graduate School of Biomedical Sciences, Hiroshima, Japan

<sup>c</sup> Division of Cardiology, Mazda Hospital, Hiroshima, Japan

Received 26 November 2007; received in revised form 29 February 2008; accepted 14 March 2008  
Available online 19 June 2008

### KEYWORDS

Atrioventricular block;  
Syncope;  
Therapy

**Summary** Although high-degree atrioventricular (AV) block in patients with a history of syncope usually requires pacemaker implantation, therapeutic strategies should also be considered. A 35-year-old man presented with complaints of palpitations, nausea and dysgeusia. Since aged 30, the patient had experienced three episodes of syncope. Holter monitoring showed transient high-degree AV block (up to 5:4 block) associated with nausea, eructation and dysgeusia irrelevant to posture as well as ventricular ectopic beats with palpitation. A head-up tilt test revealed neurally mediated vasodepression but electrophysiological study showed no abnormalities. These results indicated that his transient high-degree AV block was functional, and syncope would have been because of neurally mediated vasodepression, not bradycardia. After administration of disopyramide at 300 mg daily, the symptoms subsided and ventricular ectopic beats and AV block disappeared. He has been well for 20 months.

© 2008 Japanese College of Cardiology. Published by Elsevier Ireland Ltd. All rights reserved.

### Case report

A 35-year-old man presented with complaints of palpitations, nausea and dysgeusia. Since aged 30, he had experienced three episodes of syncope that had followed discomfort during his day-time work in

\* Corresponding author. Tel.: +81 82 257 5198;  
fax: +81 82 255 7360.  
E-mail address: [sesekys@hotmail.com](mailto:sesekys@hotmail.com) (Y. Hirai).



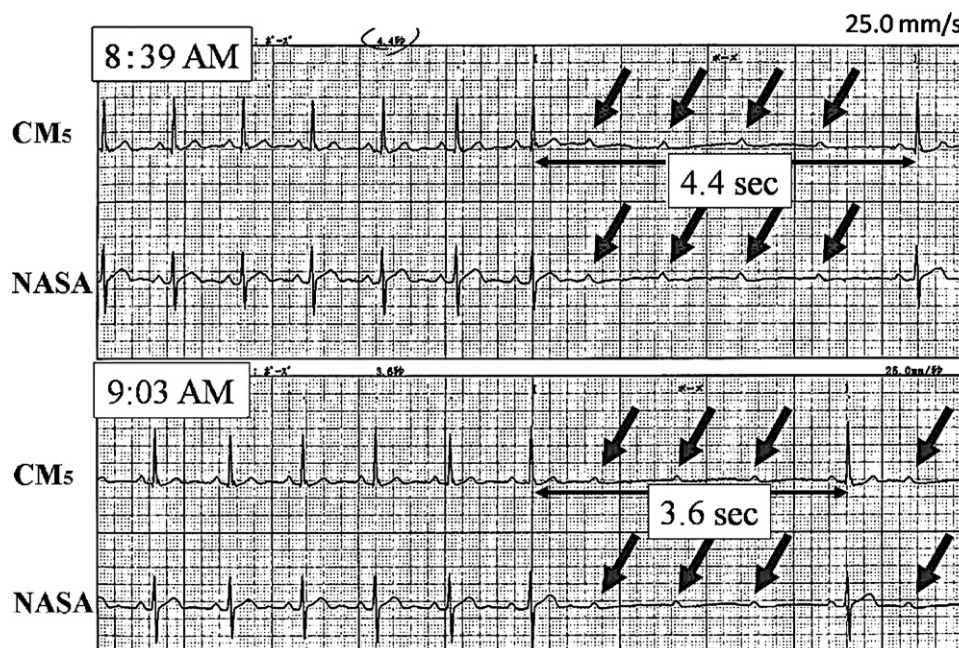

**Figure 1** Strips of Holter monitoring showing high-degree AV block.

a standing position. Physical examinations, chest X-ray, 12-lead electrocardiogram, echocardiography and exercise test were all normal, while Holter monitoring showed several occurrences of transient high-degree AV block (up to 5:4 block) mostly in the morning (Fig. 1). The longest ventricular pause was 4.4 s; associated symptoms were nausea, eructation and dysgeusia. His sinus rate was not slow and no Wenckebach-type AV block was seen. He also complained of palpitations, but only when ectopic ventricular beats occurred. During a head-up tilt test after a 3-min loading of isoproterenol, he felt presyncope developing with a sudden 33 mmHg drop of systolic blood pressure (121/49 to 88/29 mmHg) and a moderate decrease of heart rate but without AV block (116–91 bpm). Carotid massage test was negative. Electrophysiological study showed no abnormalities in his conduction system (Table 1). These results indicated that his transient high-degree AV block was functional, and syncope would have been because of neurally mediated vasodepression, not AV block. After administration of disopyramide at 300 mg daily, his symptoms disappeared and the frequency and degree of AV block decreased. Holter ECG repeated 5 months after discharge showed neither AV block nor ventricular ectopic beats. He has been well for 20 months.

## Discussion

We reported a case of a patient with transient high-degree AV block, palpitation, nausea and a history

of syncope successfully treated by disopyramide, a class I anti-arrhythmic drug. The chief complaints were palpitation and nausea. The former was related to ventricular premature contraction. The most important aspect of this case is whether the AV block was related to his episodes of syncope. Although the high-degree AV block might be considered as linked to syncope, prudent evaluation should be taken to decide a suitable strategy. In the present case, head-up tilting test provoked vasodepressive presyncope (strictly, mixed type), the symptom resembling that of his clinical syncope. As well, he complained of nausea, eructation and dysgeusia around the time when AV block occurred. However, the electrophysiological study findings showed no abnormalities in his conduction

**Table 1** Electrophysiological findings

Parameters	Baseline	After PAB
AA interval	772	625
AH interval	106	80
HV interval	56	54
Maximal SNRT (ms)	1085	—
1:1 AV conduction (ppm)	170	—
Wenckebach rate (ppm)	160	—
ERP of AV node (ms)	<290 (BCL 600 ms)	—
VA conduction	none	—

AA, atrio-atrio; AH, atrio-His; HV, His-ventricular; SNRT, sinus node recovery time; AV, atrio-ventricular; ERP, effective refractory period; VA, ventriculo-atrial; PAB, pharmacologic autonomic block; ppm, pacing per minute; BCL, basic cycle length.

system. Thus his syncope would have been related to neurally mediated vasodepression, not AV block. Even if his syncope were the result of a mixed type of neurally mediated syncope, pacemaker therapy is unlikely to have been helpful [1]. Although little is known about the mechanism and treatment of transient AV block, several case reports have illustrated the relationship between transient AV block and vagal hypersensitivity. According to these reports, such functional AV block can cause the sudden onset of syncope, but an anti-cholinergic agent precludes such a functional AV block [2–5]. Disopyramide has a strong anti-cholinergic effect and after its administration, not only ventricular ectopic beats but also AV block and associated symptoms disappeared. These findings also support that the transient AV block was related to vagal nerve activity. However, his heart rate was not significantly slow and there was no Wenckebach-type of AV block around the time when he had several episodes of transient AV block. These findings suggest that the transient AV block was because of vagal hypersensitivity rather than general vagal surge. With regard to the syncope, it is unknown if disopyramide precluded any recurrence of syncope because we did not perform a head-up tilting test after disopyramide administration and the follow-up period was relatively short. For medication of neurally mediated syncope, midodrine, an  $\alpha$ -1 adrenergic agonist, may be recommended rather than disopyramide [6–8]. However, midodrine can increase ectopic beats causing palpitations; as well, the usefulness of  $\alpha$ -1 adrenergic agonists has not been clearly established [9]. In the present case, disopyramide resolved palpitations involving ventricular ectopic beats, transient AV block and associated symptoms. Fortunately there has been no recurrence of syncope at this time. Although co-morbidity of syncope and high-degree AV block usually predisposes a patient to pacemaker implan-

tation, a prudent strategy should be ascertained for each case by careful analysis of a patient's history, and after appropriate examinations and evaluations have been completed.

## References

- [1] Connolly SJ, Sheldon R, Thorpe KE, Roberts RS, Ellenbogen KA, Wilkoff BL, et al. Pacemaker therapy for prevention of syncope in patients with recurrent severe vasovagal syncope: second Vasovagal Pacemaker Study (VPS II): a randomized trial. *JAMA* 2003;289:2224–9.
- [2] Hmouda H, Jemni L, Jeridi G, Ernez-Hajri S, Ammar H. Unusual presentation of gastric dilatation. Dramatic complete atrioventricular block. *Chest* 1994; 106:634–6.
- [3] Strasberg B, Lam W, Swiryn S, Bauernfeind R, Scagliotti D, Palileo E, et al. Symptomatic spontaneous paroxysmal AV nodal block due to localized hyperresponsiveness of the AV node to vagotonic reflexes. *Am Heart J* 1982; 103:795–801.
- [4] Kadish AH, Wechsler L, Marchlinski FE. Swallowing syncope: observations in the absence of conduction system or esophageal disease. *Am J Med* 1986;81:1098–100.
- [5] Talwar KK, Edvardsson N, Varnauskas E. Paroxysmal vagally mediated AV block with recurrent syncope. *Clin Cardiol* 1985;8:337–40.
- [6] Morillo CA, Leitch JW, Yee R, Klein GJ. A placebo-controlled trial of intravenous and oral disopyramide for prevention of neurally mediated syncope induced by head-up tilt. *J Am Coll Cardiol* 1993;22:1843–8.
- [7] Perez-Lugones A, Schweikert R, Pavia S, Sra J, Akhtar M, Jaeger F, et al. Usefulness of midodrine in patients with severely symptomatic neurocardiogenic syncope: a randomized control study. *J Cardiovasc Electrophysiol* 2001;12:935–8.
- [8] Kaufmann H, Saadia D, Voustianiouk A. Midodrine in neurally mediated syncope: a double-blind, randomized, crossover study. *Ann Neurol* 2002;342–5.
- [9] Raviele A, Brignole M, Sutton R, Alboni P, Giani P, Menozzi C, et al. Effect of etilefrine in preventing syncopal recurrence in patients with vasovagal syncope: a double-blind, randomized, placebo-controlled trial. The Vasovagal Syncope International Study. *Circulation* 1999;99: 1452–7.

Available online at [www.sciencedirect.com](http://www.sciencedirect.com)



ScienceDirect