

Radiology Case Reports

Volume 10, Issue 2, 2015

Bisphosphonate-induced bilateral acute renal cortical necrosis

Sema Aksoy, MD; Elif Hocaoglu, MD; Aylin Karahasanoglu, MD; Behlul Igus, MD; Mehtap Beker Acay, MD; and Ercan Inci, MD

Renal cortical necrosis (RCN), a rare cause of renal failure in which there is death of the renal cortex but sparing of the medulla, is a catastrophic entity with high mortality. Its incidence and severity are higher in developing countries, mostly due to pregnancy-related complications. This paper presents a rare case of bilateral RCN in a 65-year-old woman, caused by bisphosphonate and diagnosed by a CT scan during the acute initial phase of the disease.

Background

Renal cortical necrosis (RCN) is a rare cause of acute renal failure in which there is death of the renal cortex and sparing of the medulla. This is a catastrophic entity with high mortality (1). The pathophysiology of the necrosis may be related to ischemia due to constriction of small intracortical blood vessels, whether related to toxins, circulating hormones, or neural stimuli. Its incidence and severity are higher in developing countries, mostly due to pregnancy-related complications. Nonobstetric causes of RCN include extensive burns, snake bites, sepsis, hemolytic uremic syndrome, pancreatitis, dehydration in infancy or childhood, organophosphorous poisoning, and the use of nonsteroidal anti-inflammatory drugs (2-6). Sepsis with septic shock is the most common (30-40%) nonobstetric cause of RCN (7, 8). A rare case of bilateral RCN diagnosed by the specific findings of a computed tomography (CT) scan during the acute initial phase of the disease is presented in this paper. Renal impairment associated with

acute RCN caused by bisphosphonate has not previously been recorded in the literature.

Case report

A 65-year-old woman with no significant medical history was admitted to the hospital complaining of worsening respiratory distress and low back pain. Several hours later, she was transferred to the intensive care unit of our hospital. She took a drug containing bisphosphonate for the treatment of osteoporosis one day before admittance to the hospital.

Her blood pressure was 132/85 mmHg, and pulse rate was 145/min. The initial laboratory data included a hematocrit of 39%, white-cell count of 10,300/mm³, serum urea nitrogen of 58 mg/dl, creatinine 1.85 mg/dl, serum sodium 128 mEq/L, potassium 5 mEq/L, and chloride 101 mEq/L. Lactate dehydrogenase (LDH) was 345, serum glutamic oxaloacetic transaminase (SGOT) 90 U/L, creatine kinase (CK) was 422 U/L, and bilirubin was 3.07 mg/dl. The abnormal coagulation profile was compatible with disseminated intravascular coagulation (DIC). Contrast-enhanced CT of the abdomen was performed. In addition, CT showed a hypodense zone of the renal cortex and hyperdense medulla, suggestive of further collateral circulation to the subcapsular area and congestion in the medulla. There was no excretion of contrast media into the collecting system (Figs. 1 and 2).

Despite hemodialysis, anticoagulation, and other supportive measures, her condition deteriorated and she died one week later.

Citation: Aksoy S, Hocaoglu E, Karahasanoglu A, Igus B, Acay MB, Inci E. Bisphosphonate-induced bilateral acute renal cortical necrosis. *Radiology Case Reports*. (Online) 2015;10(2):992

Copyright: © 2015 The Authors. This is an open-access article distributed under the terms of the Creative Commons Attribution-NonCommercial-NoDerivs 2.5 License, which permits reproduction and distribution, provided the original work is properly cited. Commercial use and derivative works are not permitted.

Drs. Aksoy, Hocaoglu, Karahasanoglu, Igus, and Inci are in the Department of Radiology, Bakirkoy Dr. Sadi Konuk Research and Training Hospital, Istanbul, Turkey. Dr. Acay is in the Department of Radiology at Afyon Kocatepe University, Afyon, Turkey. Contact Dr. Hocaoglu at drelifhocaoglu@hotmail.com.

Competing Interests: The author has declared that no competing interests exist.

DOI: 10.2484/rcr.v10i2.992

Bisphosphonate-induced bilateral acute renal cortical necrosis

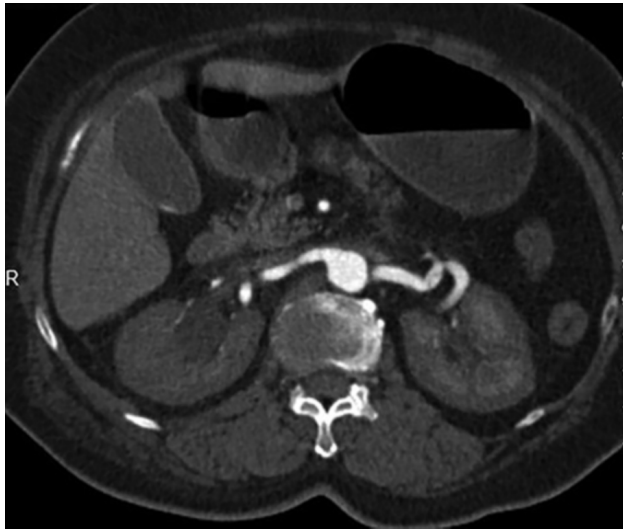

Fig. 1. 65-year-old woman with bilateral renal cortical necrosis. The bilateral renal cortex was not enhanced despite the fact that the renal arteries would normally be enhanced in the arterial phase of the CT scan (Axial CT, 140 mAs, 120 kV, 3mm slice thickness, 100ml IV contrast material).



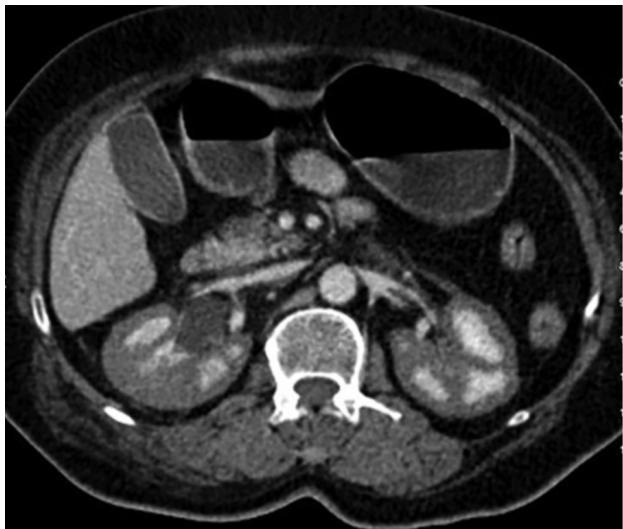

Fig. 2. 65-year-old woman with bilateral renal cortical necrosis. The bilateral renal medulla was well enhanced in the parenchymal phase of the CT scan. However, the bilateral renal cortex was still not enhanced (Axial CT, 140 mAs, 120 kV, 3mm slice thickness, 100ml IV contrast material).

Discussion

Diffuse acute bilateral RCN is a rare but a catastrophic and irreversible form of acute renal failure. Cortical necrosis generally results from decreased blood supply within the microcirculation of the renal cortex following septic shock or volume depletion. This is characterized by necrosis of

the entire cortex apart from a thin rim of viable tissue in the subcapsular, juxtaglomerular areas, and in the medulla (Table 1).

The isolated necrosis of the renal cortex is thought to be due to intravascular thrombosis of the interlobular and afferent arterioles (1). The corticomedullary junction nephrons are supplied by the arcuate arteries, while the subcapsular nephrons derive their vascular supply from a rich and extensive anastomotic network and extrarenal vascular supply. Both of these latter two regions are usually spared from infarction in acute cortical necrosis (1, 9). However, a generally accepted mechanism has not been produced yet. In one theory, RCN can be thought of as an event precipitated by underlying causes such as abruptio placentae, sepsis, toxins, burns, trauma, or hemorrhagic pancreatitis, which then interact with various physiologic determinants (involving mainly vascular and coagulation components) and result in severe renal parenchymal damage (ascribed to the release of vasoactive or cytotoxic substances) (1). The other theory explains RCN as a permanent occlusion of afferent arterioles and interlobular arteries in the cortical vasculature, either by prolonged vasospasm, with secondary thrombosis, primary vascular damage with thrombosis, or some combination of both. However, neither the vasospastic nor vascular injury theory fully explains the localization of the process to the renal cortex.

Table 1. Summary of renal cortical necrosis

Category	Description
Etiology	Pregnancy, sepsis, trauma, toxins, pancreatitis, snakebites, drug-induced toxicity
Incidence	Rare
Gender	Predominantly female (mostly pregnancy-related cases)
Age predilection	Second and third decade
Risk factors	Hypotension, advanced age
Treatment	Dialysis, intensive care
Prognosis	High mortality and morbidity
Imaging findings	CT: characteristic finding is the lack of renal cortical enhancement apart from a thin rim of viable tissue in the subcapsular, juxtamedullary areas, and in the medulla

Bisphosphonate-induced bilateral acute renal cortical necrosis

Acute RCN must be differentiated from acute tubular necrosis and renal arterial thromboembolism or occlusion. See Table 2 for details on each condition.

Renal biopsy has been considered the gold standard for diagnosis. However, percutaneous renal biopsy is occasionally not possible due to a patient's unstable condition or persistent abnormal clotting. The diagnosis is best made by CT scan, especially during the initial phase of the disease.

No specific therapy has been shown to be effective in acute RCN. Patients require intensive care and dialysis to compensate for the function of their kidneys. Although these medications help, the prognosis for patients with RCN is poor.

Table 2. Differential diagnosis considerations for renal cortical necrosis

Diagnosis	Notes
Renal cortical necrosis	CT scans show the lack of renal cortical enhancement apart from a thin rim of viable tissue in the sub-capsular, juxtamedullary areas, and in the medulla. Renal arteries are patent.
Renal arterial occlusion	CT scan in the arterial phase shows occlusion of renal arteries and nephrographic defects in the peripheral renal cortex.
Renal arterial thromboembolism	CT scan shows wedge-shaped defects in the renal cortex.
Renal tubular necrosis	Kidneys have a mottled appearance containing multiple areas of high-density striations ("striated nephrogram").

References

1. Matlin RA, Gary NE. Acute cortical necrosis: case report and review of the literature. *Am J Med* 1974 (56): 110-118. [\[PubMed\]](#)
2. Oram S, Ross G, Pell L, Winteler J. Renal cortical calcification after snake bite. *Br Med J* 1963 (1): 1647-1648. [\[PubMed\]](#)
3. Van Geet C, Proesmans W, Arnout J, Vermeylen J, Declercq PJ. Activation of both coagulation and fibrinolysis in childhood hemolytic uremic syndrome. *Kidney Int* 1998 (54): 1324-1330. [\[PubMed\]](#)
4. Campbell AC, Henderson JL. Symmetrical cortical necrosis of kidneys in infancy and childhood. *Arch Dis Childhood* 1949 (24): 269-285. [\[PubMed\]](#)
5. Groshong TD, Taylor AA, Nolph KD, Esterly J, Maher JF. Renal function following cortical necrosis in childhood. *J Pediatr* 1971 (79): 267-275. [\[PubMed\]](#)
6. Palapattu GS, Barbaric Z, Rajfer J. Acute bilateral cortical necrosis as a cause of post operative renal failure. *Urology* 2001 (58): 281-282. [\[PubMed\]](#)
7. Prakash J, Tripathi K, Pandey LK, Gadela SR, Usha. Renal cortical necrosis in pregnancy-related acute renal failure. *J Indian Med Assoc* 1996 (94): 227-229. [\[PubMed\]](#)
8. Chugh KS, Singhal PC, Sharma BK, Pal Y, Mathew MT, Dhall K et al. Acute renal failure of obstetric origin. *Obstet Gynecol* 1976 (48): 642-646. [\[PubMed\]](#)
9. Madias NE, Harrington JT: Postischemic acute renal failure, in *Acute renal failure*, edited by Brenner FM, Lazarus JM, Philadelphia, W.B. Saunders, 1983, pp. 235-251.

Bisphosphonate-induced bilateral acute renal cortical necrosis

	Symptoms and findings
Renal cortical necrosis	CT scans show the lack of renal cortical enhancement apart from a thin rim of viable tissue in the subcapsular, juxtamedullary areas, and in the medulla. Renal arteries are patent.
Renal arterial occlusion	CT scan in the arterial phase shows occlusion of renal arteries and nephrographic defects in the peripheral renal cortex.
Renal arterial thromboembolism	CT scan shows wedge-shaped defects in the renal cortex.
Renal tubular necrosis	Kidneys have a mottled appearance containing multiple areas of high-density striations ("striated nephrogram").