



Available online at  
**ScienceDirect**  
[www.sciencedirect.com](http://www.sciencedirect.com)

Elsevier Masson France  
**EM|consulte**  
[www.em-consulte.com/en](http://www.em-consulte.com/en)



## VISCERAL SURGERY VIDEOS

# Laparoscopic spleen-preserving distal pancreatectomy for IPMN (with video)



M. Alharthi<sup>a</sup>, L. Genser<sup>a</sup>, R. Caiazzo<sup>a,\*,b,c</sup>,  
F. Pattou<sup>a,b,c</sup>

<sup>a</sup> Service de chirurgie générale et endocrinienne, CHRU de Lille, 59000 Lille, France

<sup>b</sup> UMR 859, thérapies cellulaires du diabète, 59000 Lille, France

<sup>c</sup> Université de Lille Nord, faculté de médecine, 59000 Lille, France

Available online 18 March 2015

### KEYWORDS

IPMN;  
Left pancreatectomy;  
Laparoscopic

Intraductal papillary mucinous neoplasms (IPMN's) are cystic tumors of the pancreas with clear malignant potential [1–3]. We present in this video the case of a 60-year-old man with a personal history of hemochromatosis. An abdominal computed tomography performed during the follow-up led to incidental finding of a cystic tumor of the left pancreas. Pancreatic MRI and endoscopic ultrasonography confirmed an aspect of IPMN of the Wirsung duct (main duct type) localized in left pancreas and measuring 15 × 18 mm. No sign of degeneration was observed with serum tumoral biomarkers within normal ranges. According to the potential risk of degeneration of those tumors, a surgical resection was decided. This surgical procedure was performed in a dorsal decubitus position. A laparoscopic spleen-preserving distal pancreatectomy was performed. The patient's recovery was uneventful and he was discharged at the 7th postoperative day. The histological analysis revealed an IPMN with mild dysplasia.

This video (Figs. 1–4) clearly shows the different steps necessary to be performed during a laparoscopic spleen-preserving distal pancreatectomy for benign or borderline pancreatic tumors.

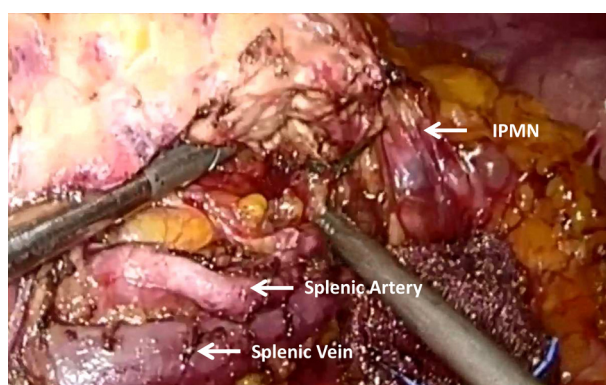

Figure 1. Video extract.

\* Corresponding author.

E-mail address: [robert.caiazzo@chru-lille.fr](mailto:robert.caiazzo@chru-lille.fr) (R. Caiazzo).



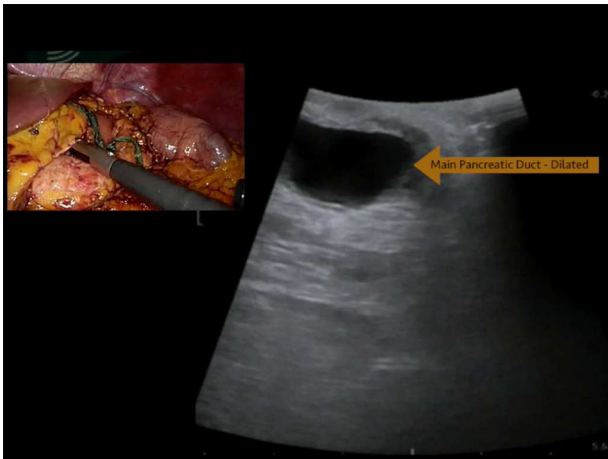

**Figure 2.** Video extract.



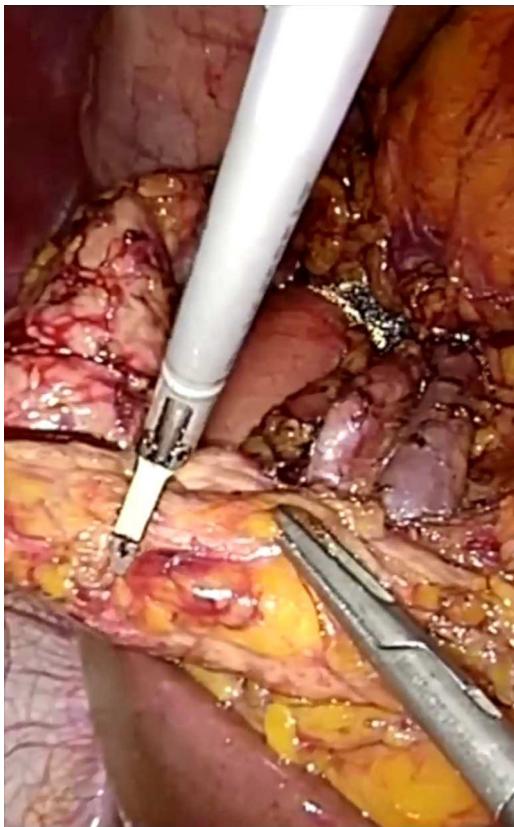

**Figure 3.** Video extract.



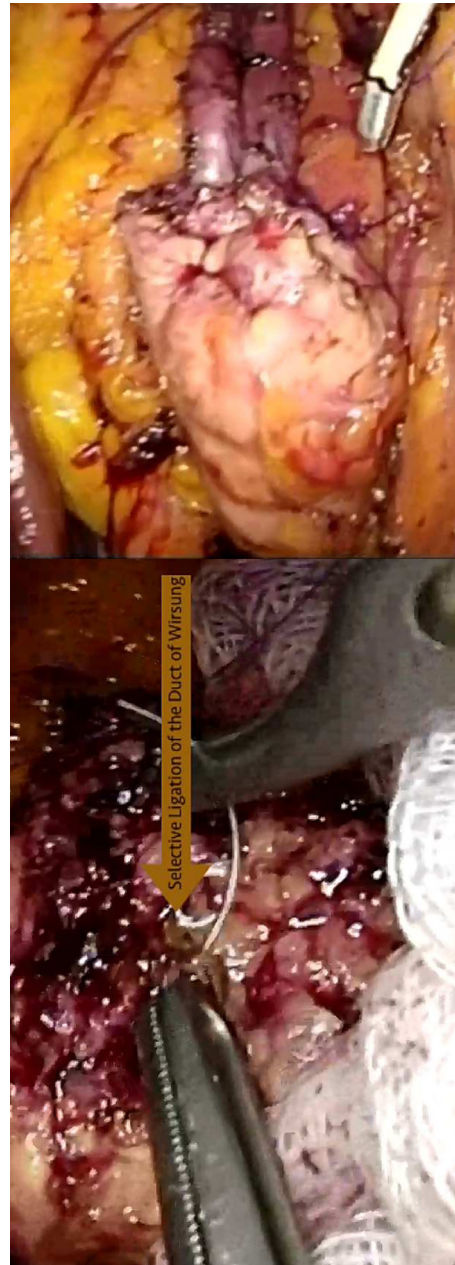

**Figure 4.** Video extract.

## Appendix A. Supplementary data

Supplementary data associated with this article can be found, in the online version, at <http://dx.doi.org/10.1016/j.jviscsurg.2015.02.008>.

## Disclosure of interest

The authors declare that they have no conflicts of interest concerning this article.

## References

- [1] Iacobone M, Citton M, Nitti D. Laparoscopic distal pancreatectomy: up-to-date and literature review. *World J Gastroenterol* 2012;18:5329–37, <http://dx.doi.org/10.3748/wjg.v18.i38.5329>.
- [2] Nau P, Melvin WS, Narula VK, Bloomston PM, Ellison EC, Muscarella P. Laparoscopic distal pancreatectomy with splenic conservation: an operation without increased morbidity. *Gastroenterol Res Pract* 2009;2009:846340, <http://dx.doi.org/10.1155/2009/846340>.
- [3] Han H-S, Min SK, Lee HK, Kim S-W, Park Y-H. Laparoscopic distal pancreatectomy with preservation of the spleen and splenic vessels for benign pancreas neoplasm. *Surg Endosc* 2005;19:1367–9, <http://dx.doi.org/10.1007/s00464-004-8158-9>.