

Case Summary. The methods of neuro salvage for iatrogenic embolization in our hospital is previously reported, including intra-arterial pharmacotherapy and mechanical emboli manipulation. The procedural details are divided into 3 steps. In this case, we used intra-arterial heparinization, microcatheter rotation and balloon angioplasty (step 2) for thrombi fragmentation. The clinical result improved dramatically with limited neurological sequelae remained. The patient was admitted again for 2nd try of RFCA for the PSVT with success. Familiarity with procedure of neurosalvage is important and we are glad to share our experience with everybody.

TCTAP C-070

Staged Endovascular Revascularization of the Brachiocephalic Arteries

David G. Iosseliani,¹ Oleg Sukhorukov,¹ Ilya Alexandrovich Kovalchuk,¹ Dzhamil Arif Asadov¹

¹Moscow City Center of Interventional Cardioangiography, Russian Federation

[CLINICAL INFORMATION]

Patient initials or identifier number. Igna-01

Relevant clinical history and physical exam. Atherosclerosis. 75% stenosis of the left ICA, 85% stenosis of the right ICA. Sub occlusion of the left subclavian artery, subclavian steal syndrome. Chronic cerebrovascular insufficiency, 1st degree. Arterial hypertension, 2nd degree.

Relevant test results prior to catheterization. Long-standing arterial hypertension (max. 180/100 mm Hg). Absence of retrosternal pain. In September 2013, after physical exercise, the patient experienced a blackout, an episode of sudden weakness and vertigo, which resolved spontaneously within several minutes.

Relevant catheterization findings. Angiography of the brachiocephalic arteries showed 75% stenosis of the left ICA, 85% stenosis of the right ICA, subocclusion of the first segment of the left subclavian artery.



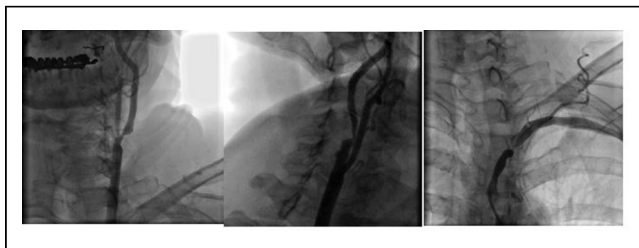

[INTERVENTIONAL MANAGEMENT]

Procedural step. The first stage of the intervention consisted in the stenting of the left subclavian and the left internal carotid arteries. Was proceed mechanical recanalization, balloon angioplasty and stenting of the left subclavian artery from transfemoral access (stent Express Vascular 8 × 27 mm). Then was done stenting of the left ICA (self-expandable stent system Acculink 6 × 30 mm). In 2 months we performed second stage - stenting of the right ICA from trans femoral access (self-expandable stent system Acculink 7 × 32 mm).



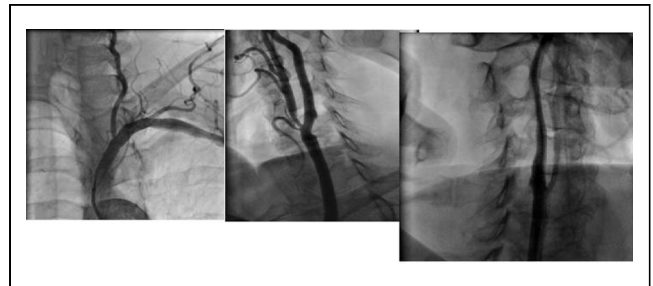

Case Summary. In all cases was obtained optimal angiographic results. Endovascular management of multifocal lesion of the brachiocephalic arteries is effective, less traumatic and should be performed in a staged way.

TCTAP C-071

Rescue of Iatrogenic Vertebral Artery Cannulation - Endovascular Treatment for Misplaced Central Venous Catheter in the Vertebral Artery

Huai-Wen Liang¹

¹National Taiwan University Hospital, Taiwan

[CLINICAL INFORMATION]

Patient initials or identifier number. Mrs. L

Relevant clinical history and physical exam. A 70-year-old woman, with HCC, DM and ESRD, was admitted to our ICU due to septic shock. A 7 Fr. 3-lumen CVC (Arrow-Howes multi-lumen CVC 30cm, Arrow International, USA) was attempt to be inserted into her left "internal jugular vein" without echo guidance. However, regurgitation of blood was noted on CVC line, and arterial waveform was detected when using pressure transducer for CVP level.....

Relevant test results prior to catheterization. Blood sampled from CVC demonstrated typical arterial rather than venous blood gas reading. Post cannulation chest plain film revealed that the CVC did not enter the heart through the superior vena cava which was outline by dialysis catheter in the right internal jugular vein. Computed tomography angiography of neck showed that the CVC was inserted into left vertebral artery, at the level between C5 and C6 transverse processes, passing through C6 transverse foramen, and terminated at ascending aorta.

