



# Subserosal appendicular stripping

R.T. Sebastian<sup>a</sup>, J. Philip<sup>b,\*</sup>, S. Dutta Roy<sup>c</sup>, V.J. Sebastian<sup>a</sup>

<sup>a</sup> Department of Surgery, Fatima Mata Mission Hospital, Kalpetta, Kerala, India

<sup>b</sup> Department of Urology, Arrowe Park Hospital, Wirral, UK

<sup>c</sup> Department of Surgery, Royal Liverpool University Hospital, Liverpool, UK

## KEYWORDS

Recurrent  
appendicitis;  
Subserosal  
appendicectomy;  
Appendicular stripping

**Abstract** Appendicectomy in patients with recurrent appendicitis can be difficult due to an adherent and inflamed appendix. We describe the technique and results of subserosal appendicular stripping (SAA).

Over a four-year period, 49 patients who were diagnosed with recurrent appendicitis required SAA. They had prior admission for acute appendicitis which resolved with antibiotic treatment. Persistent symptoms necessitated surgery.

SAA was necessary in these patients due to an inflamed, adherent appendix with extensive serosal adhesions. The appendix was delivered out from the serosa following retrograde ligation of the appendicular base. The adherent serosa was left intact.

Average patient age was 23 years. All had persistent symptoms for more than one week with a history of one or more previous attacks. No surgical complications were observed except transient serosal bleeding in the first case managed by gentle diathermy.

We advocate SAA as a modification of appendicectomy in patients with recurrent appendicitis where the appendix is inflamed and adherent.

© 2006 Surgical Associates Ltd. Published by Elsevier Ltd. All rights reserved.

## Introduction

Acute appendicitis is the most common emergency in surgical practice. Diagnosis is often difficult with only about 40% of patients undergoing surgery for appendicitis. Management in the acute phase is controversial<sup>1–3</sup> with most patients treated conservatively with antibiotics. A sub-group of these

patients develop recurrent episodes of abdominal pain after initial resolution. Diagnosis of recurrent appendicitis is difficult and surgery is considered in those with persistent symptoms. Delayed appendicectomy becomes a challenging and technically demanding procedure. The adhesion of the serosa with the appendix ensheathed in an inflammatory mass with a false capsule necessitates extension of the incision, elaborate serosal dissection and even mobilisation of the caecum. This results in increased patient morbidity and post-operative ileus.<sup>4</sup>

\* Corresponding author. 1 Catkin Road, Halewood Village, Liverpool L26 7XJ, UK. Tel.: +44 7816081684; fax: +44 151 488 6006.  
E-mail address: indianajoe@gmail.com (J. Philip).

In our institution, we have developed a novel technique in this subset of patients resulting in minimal morbidity and early discharge. We describe the technique of subserosal appendicular stripping (SAA) and our results in patients with recurrent appendicitis where the appendix is inflamed and adherent.

## Patients and methods

Over four years, 49 patients who had undergone SAA were identified. All patients had persistent symptoms for 7–14 days with localised McBurney's point abdominal tenderness on presentation. These patients gave a previous history of at least one acute episode of right iliac fossa pain consistent with a clinical picture of mild acute appendicitis which had been treated conservatively with antibiotics and resolved. A clinical diagnosis of recurrent appendicitis was made. None of them had an appendix mass. Surgery was considered as a definitive management because they had recurrent symptoms with persistent pain and localised tenderness. SAA is advocated for delayed appendicectomy in the presence of adherent, friable appendicular serosa but in absence of perforation or frank peritonitis.

The procedure involves a right transverse or modified Lanz incision. Approach is as in routine appendicectomy.

The procedure is modified due to the inflamed and adherent appendix with extensive serosal adhesions. The caecum is identified and the base of the appendix exposed and tightly ligated to obliterate the lumen about 0.5 cm distal to the caecum. The serosa is incised circumferentially 0.5 cm distal to the base with a no. 15 blade (Fig. 1). A non-toothed forceps is used to strip the serosa towards the apex with the artery forceps on the cut base providing gentle traction on the appendix (Fig. 2). The adherent serosa is left intact. The mesoappendix does not need to be ligated as the attachment with the serosa is left intact. Bleeding from the appendicular artery and serosa is a possibility and haemostasis should be carefully observed. The mesoappendix needs to be ligated only when there is avulsion or tearing of the serosa as in the first case. We have not had to tie the mesoappendix in the remaining patients. The stripped appendix specimen is examined for completeness before sending for histology.

## Results

Forty-nine patients (30 women and 19 men) with an average age of 23 years (range: 14–35 years) had



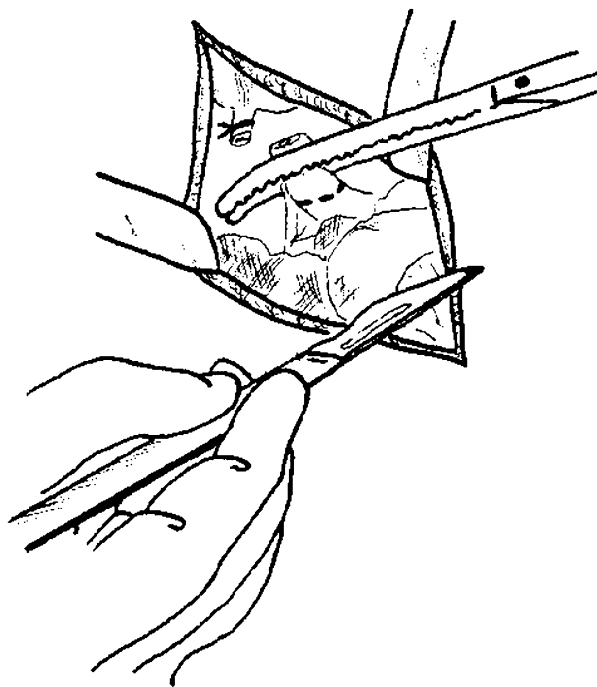

**Figure 1** Retrograde approach with incision of the serosa about 0.5 cm distal to the caecum. The base of the appendix has been ligated and divided primarily, to be followed by stripping thereafter.

undergone SAA. No surgical complications were observed except transient serosal bleeding in the first case managed by gentle diathermy. Post-operative antibiotics were not used. All were discharged within 48 h after surgery. Five patients had wound infections requiring oral antibiotics. Histological analysis of the appendix specimen confirmed acute inflammation in all patients. The histopathologist also reported lymphocytic infiltrate and



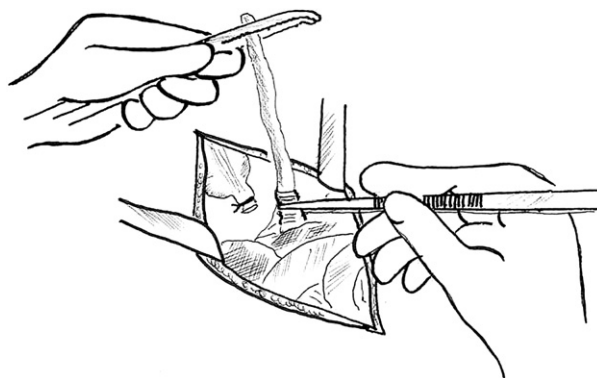

**Figure 2** Subserosal appendicular stripping with serosa left inside, adherent to surrounding structures. Minute point bleeding is generally adequately controlled with mono-polar diathermy forceps.

fibrosis in 16 patients. Routine follow-up at three months was uneventful in all patients.

## Discussion

The existence of recurrent appendicitis is controversial.<sup>5–8</sup> However, Paterson-Brown<sup>9</sup> comments on this, albeit as a chronic entity whereby he identifies two groups of patients; those who suffer from recurrent appendicitis and others who suffer less-acute episodes of pain after an acute attack. Barber et al.<sup>10</sup> report on this separate entity with patients having multiple admissions with resolution of symptoms after appendicectomy. The debate on the clinical entity of chronic and recurrent appendicitis continues.<sup>7,10–12</sup> However, recurrent right lower abdominal pain leading to appendicectomy is termed recurrent appendicitis only, especially if there is histopathological evidence of acute inflammation<sup>13</sup> along with features suggestive of recurrent inflammation like lymphohistiocytic infiltration on a background of preponderant fibrosis.<sup>13,14</sup> The differentiation between chronic and recurrent appendicitis can be clarified often only by histopathological analysis.<sup>14</sup> Surgeons agree that a significant proportion of these patients have symptom resolution after an appendicectomy.

Appendicectomy in the presence of an inflamed and adherent appendix is a technically challenging procedure with an increased incidence of complications compared with routine appendicectomy. Extension of the incision, increased blood loss and inadvertent damage to the bowel wall are among the recognised complications resulting in increased morbidity. Therefore, antegrade appendicectomy remains the prime option in surgery for adherent and inflamed appendices when the appendicular tip is accessible and free.<sup>15</sup>

Retrograde approach becomes a necessity when the distal appendix is inaccessible. In patients with serosal adherence and matting, retrograde subserosal appendicular stripping is a superior technique. This is technically less challenging (reduces operating time) and safe. Extending the incision is unnecessary. As the caecum need not be delivered out with the adherent serosa, there is minimal visceral handling with no serosal dissection. Haemostasis is also easier to maintain with ligation of the mesoappendix necessary only when tearing or avulsion of the serosa occurs.

## Conclusions

Surgery in patients with recurrent appendicitis is a challenging prospect with extensive serosal adhesions requiring extension of the incision, elaborate serosal dissection and often mobilisation of the caecum. Subserosal appendicular stripping overcomes these shortcomings with minimal morbidity and almost no complications. We advocate SAA as a simple modification of appendicectomy for patients with recurrent appendicitis.

## References

1. Yardeni D, Hirschi RB, Drongowski RA, Teitelbaum DH, Geiger JD, Coran AG. Delayed versus immediate surgery in acute appendicitis: do we need to operate during the night? *J Pediatr Surg* 2004;**39**:464–9.
2. Murao Y, Ueda S, Miyamoto S. Preoperative administration of antibiotics in patients with suspected acute appendicitis. *Surg Today* 1996;**26**:314–22.
3. Cobben L, de Van Otterloo A, Puylaert J. Spontaneously resolving appendicitis: frequency and natural history in 60 patients. *Radiology* 2000;**215**:349–52.
4. Moneer MM. Avoiding muscle cutting while extending McBurney's incision: a new surgical concept. *Surg Today* 1998;**28**:235–9.
5. Savrin RA, Clausen K, Martin Jr EW, Cooperman M. Chronic and recurrent appendicitis. *Am J Surg* 1979;**137**:355–7.
6. Crabbe MM, Norwood SH, Robertson HD, Silva JS. Recurrent and chronic appendicitis. *Surg Gynecol Obstet* 1986;**163**:11–3.
7. Seidman JD, Andersen DK, Ulrich S, Hoy GR, Chun B. Recurrent abdominal pain due to chronic appendiceal disease. *South Med J* 1991;**84**:913–6.
8. Mattei P, Sola JE, Yeo CJ. Chronic and recurrent appendicitis are uncommon entities often misdiagnosed. *J Am Coll Surg* 1994;**178**:385–9.
9. Paterson-Brown S. Acute conditions of the small bowel & appendix. Ch. 9. In: Garden OJ, Paterson-Brown S, editors. *A companion to specialist surgical practice: core topics in general & emergency surgery*. 3rd ed. Philadelphia: Elsevier Saunders; 2005. p. 178.
10. Barber MD, McLaren J, Rainey JB. Recurrent appendicitis. *Br J Surg* 1997;**84**:110–2.
11. Carnett JB, Boles RS. Fallacies concerning chronic appendicitis. *JAMA* 1928;**91**:1679–82.
12. Grossmann EB. Chronic appendicitis. *Surg Gynecol Obstet* 1978;**146**:596–8.
13. Andiran F, Dayi S, Caydere M, Ustun H. Chronic recurrent appendicitis in children: an insidious and neglected cause of surgical abdomen. *Turk J Med Sci* 2002;**32**:251–354.
14. Leardi S, Delmonaco S, Ventura T, Chiominto A, De Rubeis G, Simi M. Recurrent abdominal pain and "chronic appendicitis". *Minerva Chir* 2000;**55**:39–44.
15. Ellis BW. Acute appendicitis. In: Ellis BW, Paterson-Brown S, editors. *Hamilton Bailey's emergency surgery*. 12th ed. Oxford: Butterworth-Heinemann; 1995. p. 411–23.