

influence the genotype-phenotype relationship (Covello *et al.*, 1998; Leachman *et al.*, 2005). No patients have been reported with K6b mutations and pure steatocystoma multiplex (McLean *et al.*, 2005), but our patient does have multiple flesh-colored papules which extrude greasy contents, consistent with steatocystomas.

Treatment for pachyonychia congenita is limited and fairly unsuccessful by current standards. The most debilitating feature as reported by patients is plantar pain, with the most promising treatments thus far consisting of activities to reduce friction and botulinum toxin to decrease sweating (Leachman *et al.*, 2005; Milstone *et al.*, 2005). Other features, such as hyperkeratosis of the nails, cysts, and mucous membrane lesions are managed by symptomatic treatment ranging from use of humectants and mechanical removal of keratin in thick nails to excision or incision and drainage of cysts. Fortunately, newer and better gene-based treatments are on the horizon. Exciting options being considered include triplex-forming oligonucleotides or zinc-finger nucleases to inactivate or induce correction of the mutant allele and most promising to date, the use of targeted small inhibitory RNAs to silence gene expression of the mutant allele (Lewin *et al.*, 2005; Hickerson

*et al.*, 2006). Hopefully, with continued research into the genetics of pachyonychia congenita, the goal of gene-based therapy will become attainable.

#### CONFLICT OF INTEREST

The authors state no conflict of interest.

#### ACKNOWLEDGMENTS

We thank the patient for her participation in this report. We also thank Gene Dx, Incorporated (Gaithersburg, MD) for DNA sequencing and the discovery of this novel mutation.

**Vishakha M. Sharma<sup>1</sup> and Sarah L. Stein<sup>2</sup>**

<sup>1</sup>Department of Medicine, Section of Dermatology, University of Chicago, Chicago, Illinois, USA and <sup>2</sup>Department of Medicine and Pediatrics, Section of Dermatology, University of Chicago, Chicago, Illinois, USA  
E-mail: Vishakha.sharma@uchospitals.edu

#### REFERENCES

- Covello SP, Smith FJD, Smitt JHS, Paller AS, Munro CS, Jonkman MF *et al.* (1998) Keratin 17 mutations cause either steatocystoma multiplex or pachyonychia congenita type 2. *Br J Dermatol* 139:475–80
- Hashiguchi T, Yotsumoto S, Shimada H, Terasaki K, Setoyama M, Kobayashi K *et al.* (2002) A novel point mutation in the keratin 17 gene in a Japanese case of pachyonychia congenita type 2. *J Invest Dermatol* 118:545–547
- Hickerson RP, Smith FJD, McLean WHI, Landthaler M, Leube RE, Kaspar RL (2006) siRNA-mediated selective inhibition of mutant keratin mRNAs responsible for the skin disorder pachyonychia congenita. *Ann NY Acad Sci* 1082:56–61
- Kaspar RL (2005) Challenges in developing therapies for rare diseases including pachyonychia congenita. *J Invest Dermatol Symp Proc* 10:62–6
- Leachman SA, Kaspar RL, Fleckman P, Florell SR, Smith FJD, McLean WHI *et al.* (2005) Clinical and pathological features of pachyonychia congenita. *J Invest Dermatol Symp Proc* 10:3–17
- Lewin AS, Glazer PM, Milstone LM (2005) Gene therapy for autosomal dominant disorders of keratin. *J Invest Dermatol Symp Proc* 10:47–61
- McLean WHI, Smith FJD, Cassidy AJ (2005) Insights into genotype-phenotype correlation in pachyonychia congenita from the human intermediate filament mutation database. *J Invest Dermatol Symp Proc* 10:31–6
- Milstone LM, Fleckman P, Leachman SA, Leigh IM, Paller AS, van Steensel MAM *et al.* (2005) Treatment of pachyonychia congenita. *J Invest Dermatol Symp Proc* 10:18–20
- Munro CS (2001) Pachyonychia congenita: mutations and clinical presentations. *Br J Dermatol* 144:929–30
- Oh SW, Kim MY, Lee JS, Kim SC (2006) Keratin 17 mutation in pachyonychia congenita type 2 patient with early onset steatocystoma multiplex and Hutchinson-like tooth deformity. *J Dermatol* 33:161–4
- Smith FJD, Jonkman MF, van Goor H, Coleman CM, Covello SP, Uitto J *et al.* (1998) A mutation in human keratin K6b produces a phenocopy of the K17 disorder pachyonychia congenita type 2. *Hum Mol Genet* 7:1143–8
- Smith FJD, Liao H, Cassidy AJ, Steward A, Hamill KJ, Wood P *et al.* (2005) The genetic basis of pachyonychia congenita. *J Invest Dermatol Symp Proc* 10:21–30

## P75 Plays a Key Role in the Induction of the Sprouting of Sensory Nerve Fibers in Inflamed Skin

*Journal of Investigative Dermatology* (2007) **127**, 2062–2065; doi:10.1038/sj.jid.5700806; published online 12 April 2007

#### TO THE EDITOR

In hyperkeratosis and acanthosis, peripheral branches of sensory nerves increase remarkably in number, particularly in the epidermis of inflamed skin (Mihm *et al.*, 1976; Pincelli *et al.*, 1990; Tobin *et al.*, 1992; Ostler *et al.*, 1995). It has been supposed that nerve growth factor (NGF)

secreted from keratinocytes in inflamed skin may induce the sprouting of the neurites of sensory fibers (Dou *et al.*, 2006) because of an increase in both NGF expression in the keratinocytes (Kinkelin *et al.*, 2000; Takano *et al.*, 2005; Tanaka and Matsuda, 2005) and cutaneous innervation in the epidermis

in the inflamed skin (Horiuchi *et al.*, 2005). The NGF effect may occur via low-affinity receptors (p75) and high-affinity receptors (TrkA), although direct evidence for this is lacking. This study clearly demonstrates, by using p75 knockout mice, that sprouting of sensory fibers in the epidermis and hyperkeratosis and acanthosis of the inflamed skin are induced by an NGF-p75 pathway.

Abbreviations: NGF, nerve growth factor; PC, picryl chloride (2,4,6-trinitrochlorobenzene)

Five female mice with a C57BL/6j background and *p75* gene mutation (Lee *et al.*, 1992) (Jackson Laboratory, Maine) were used in this study. The anterior abdominal skin was painted with 100  $\mu$ l of a 5% picryl chloride (PC) solution (Tokyo Kasei Kogyo, Tokyo, Japan) for the initial sensitization. The cutaneous reaction in the sensitized C57BL/6j and *p75* knockout mice was evoked by repeated paintings of both ears with 15  $\mu$ l of 1% PC solution. Controls received repeated paintings of the ears with 15  $\mu$ l of solvent without the PC. The PC challenge was repeated once a week for 4 weeks, followed by three times per week, 10 times in total, from 7 days after the initial sensitization. Histochemistry for substance P, protein gene product 9.5, NGF, and p75 was then performed. The specificity of the immunoreaction for substance P and NGF was confirmed by the absorption test. Specificity for p75 immunoreaction was checked in *p75* knockout mice (Figures 1g, h and 2h, i). As a preliminary experiment, PC treatment was found to cause inflammation of the skin of two male NC/Nga Tnd Cr1j mice. All animal experiments were carried out in accordance with a protocol approved by the institutional Animal Care and Use Committee of Osaka University.

PC treatment on the C57BL/6 mouse skin resulted in a remarkable hyperkeratosis and acanthosis (Figure 1). Figure 1a–d shows the changes of the localization of substance P fibers and protein gene product 9.5 fibers in the epidermis of C57BL/6 mice after PC treatment, which caused sprouting of sensory fibers in the epidermis of the inflamed skin (Figure 1b and d). Figure 1e–h shows the alteration of NGF and p75-like immunoreactivity in the PC treatment C57BL/6 mice. NGF was weakly expressed in the keratinocytes of C57BL/6 mice without the PC treatment (Figure 1e). In the PC-treated mice, immunoreactivity in the keratinocytes increased in number in the epidermis (Figure 1f). No NGF-positive fibers were seen in the normal or inflamed skin. The alteration of p75 expression in the keratinocytes was similar to that found with NGF (Figure 1g and h). The most remarkable

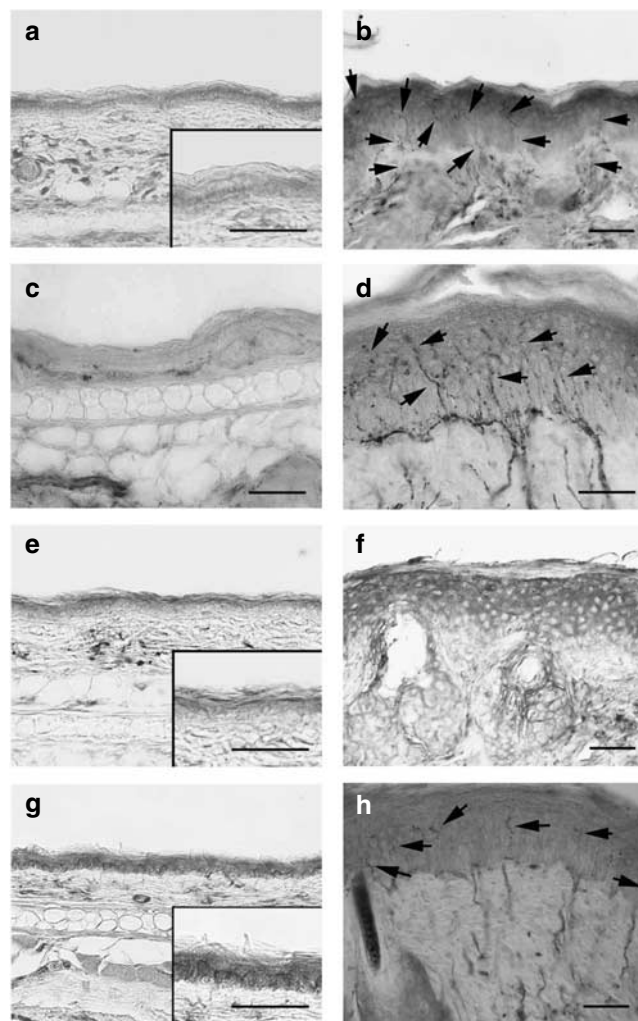

**Figure 1. The histological analysis of the epidermis in C57BL/6 mice following PC treatment.** (a and b) Changes in the immunoreactivity for substance P, (c and d) protein gene product 9.5, (e and f) NGF, and (g and h) p75 in the epidermis (auricle) of C57BL/6 mice (a, c, e, and g) without PC treatment and (b, d, f, and h) with PC treatment are shown. (a–d) The sprouting of sensory nerve fibers containing substance P and protein gene product 9.5 in the epidermis (auricle). In the control mice, as shown in inset of (a and c), a few substance P and protein gene product 9.5 fibers were seen in the epidermis. (b and d) In the PC-treated mice, substance P and protein gene product 9.5-positive fibers (arrows) were seen in the epidermis. (e and g) In the control mice, keratinocytes were weakly immunoreactive for NGF and p75 in the epidermis. (f and h) In the PC-treated mice, hyperkeratosis and acanthosis were identified and strong immunoreactivity for NGF and p75 was observed in the epidermis. Only a few P75-immunostained cells were seen in the basal layer of the epidermis (inset of g). As for the p75 expression, in the control mice, few P75 fibers were seen in epidermis, whereas many P75-positive nerve fibers (arrows) were seen in the epidermis of the (h) PC-treated mice. Bar = 50  $\mu$ m.

change found in the expression of p75 in the inflamed skin was the presence of a number of p75-positive fibers in the epidermis (Figure 1h), where no p75-labeled fibers were seen in the normal epidermis (Figure 1g inset).

In contrast to C57BL/6 mice, in the *p75* knockout mice, hyperkeratosis and acanthosis were inhibited remarkably

after PC treatment (Figure 2a–c). In addition, no sprouting of substance P fibers was identified in the epidermis in *p75* knockout mice, both with and without PC treatment (Figure 2d and e). PC treatment of *p75* knockout mice failed to increase the number of NGF-expressing keratinocytes compared with the PC-treated wild-type mice (Figure 2f and g). In the epidermis of *p75* knock-



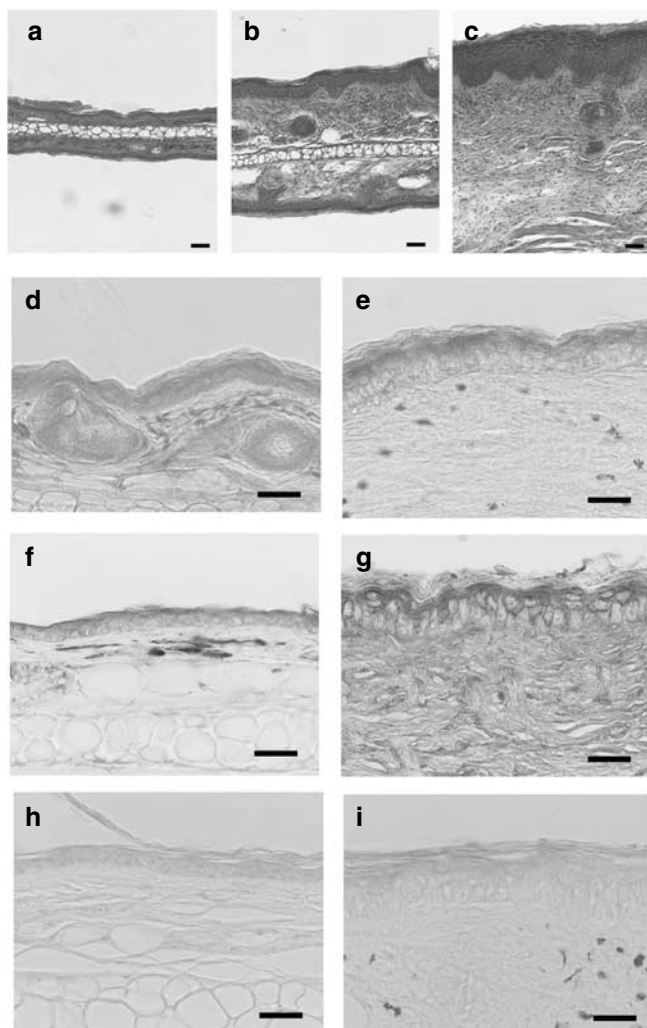

**Figure 2. The histological analysis of the epidermis in p75 knockout mice following PC treatment.**

(a and b) The histological change of the epidermis (auricle) of p75 knockout mice (a) without PC treatment and (b) with PC treatment, stained by hematoxylin. (c) A marked hyperkeratosis and acanthosis was identified in the epidermis of C57BL/6 mice with the PC treatment. (b) However, in the p75 knockout mice with PC treatment, hyperkeratosis and acanthosis was remarkably inhibited. Bar = 50  $\mu$ m. Changes in the immunoreactivity for (d and e) substance P, (f and g) NGF, and (h and i) p75 in the epidermis (auricle) of the p75 knockout mice (d, f, and h) without PC treatment and (e, g, and i) with PC treatment are shown. (d and e) No substance P fibers were found in either the epidermis or dermis of either PC-treated or non-treated mice. In the epidermis of p75 knockout mice, immunoreactivity for NGF was seen in the keratinocytes of the epidermis (f) without PC treatment and (g) with PC treatment. Expression of NGF in the epidermis was stronger in the PC-treated mice than in non-PC-treated mice. Similarly, in the p75 knockout mice, no immunoreactivity for p75 was seen in the keratinocytes or sensory nerve fibers (h) without PC treatment or (i) with PC treatment. Bar = 20  $\mu$ m.

out mice with and without PC treatment, p75 expression was not seen in the skin, including the keratinocytes and sensory fibers (Figure 2h and i).

Inflammation causes hyperkeratosis, acanthosis, and sprouting of sensory nerve fibers. This study revealed the upregulation of NGF and p75 in the keratinocytes and the existence of p75-positive sprouting nerve fibers in the

epidermis of the inflamed skin. These findings strongly suggest that hyperkeratosis, acanthosis, and sprouting of the sensory fibers in the epidermis are attributable to the NGF-p75 pathway. In fact, we demonstrated that in the p75 knockout mice, even under the PC treatment, sprouting of sensory fibers could not be identified and hyperkeratosis and acanthosis were inhibited

remarkably. These findings indicate that hyperkeratosis, acanthosis, and sprouting of the sensory fibers in the epidermis in the inflamed skin are induced mainly by the NGF-p75 pathway in the epidermis.

In inflamed skin, both NGF and TrkA are expressed in the increased keratinocytes (Dou *et al.*, 2006). In addition, a significant increase of keratinocytes was seen in the p75 knockout mice (Figure 2a and b). Accordingly, it is possible that the NGF-TrkA pathway is partly involved in hyperkeratosis and acanthosis in the inflamed skin (Raychaudhuri *et al.*, 2004). In any case, TrkA knockout mice may help to resolve this problem.

The findings concerning the expression of p75 in epidermis, not only in normal skin but also in skin with cutaneous inflammation, are controversial. Previous studies reported that basal keratinocytes are immunoreactive for p75 in normal human skin, decreasing the expression under inflammation (Johansson *et al.*, 2002; Dou *et al.*, 2006). However, this study showed that the p75 expression in keratinocytes increased after PC treatment (Figure 1g and h). On the other hand, as to sensory fibers, Dou *et al.* (2006) and Johansson *et al.* (2002) found an increase of p75 fibers in the dermis but failed to demonstrate them in the epidermis, although other authors confirmed the presence of sprouting sensory fibers in the epidermis (Ostlere *et al.*, 1995; Chan *et al.*, 1997). In contrast, Bull *et al.* (1998) described a decrease of p75 fibers in the inflamed dermis. We have detected the sprouting of p75 fibers in the epidermis together with an increase in the number of p75 fibers in the dermis during inflammation. The discrepancy among these studies might be attributed to the different species or fixation methods used.

#### CONFLICT OF INTEREST

The authors state no conflict of interest.

#### ACKNOWLEDGMENTS

We thank A. Arakawa, Y. Ohashi, and E. Moriya for technical assistance. This work was supported by the 21st Century COE project and Health Science Research Grants from the Ministry of Health, Welfare and Labour of Japan.



**Manabu Taniguchi<sup>1</sup>, Shinsuke Matsuzaki<sup>1,2</sup> and Masaya Tohyama<sup>1,2</sup>**

<sup>1</sup>Department of Anatomy and Neuroscience, Osaka University Graduate School of Medicine, Osaka, Japan and <sup>2</sup>The Osaka-Hamamatsu Joint Research Center for Child Mental Development, Graduate School of Medicine, Osaka University, 2-2 Yamadaoka, Suita, Osaka, Japan.  
E-mails: tmanabu@anat2.med.osaka-u.ac.jp or s-matsuzaki@anat2.med.osaka-u.ac.jp

## REFERENCES

- Bull HA, Leslie TA, Chopra S, Dowd PM (1998) Expression of nerve growth factor receptors in cutaneous inflammation. *Br J Dermatol* 139:776-83
- Chan J, Smoller BR, Raychaudhuri SP, Jiang WY, Farber EM (1997) Intraepidermal nerve fiber expression of calcitonin gene-related peptide, vasoactive intestinal peptide and substance P in psoriasis. *Arch Dermatol Res* 289:611-6
- Dou YC, Hagströmer L, Emtestam L, Johansson O (2006) Increased nerve growth factor and its receptors in atopic dermatitis: an immunohistochemical study. *Arch Dermatol Res* 298:31-7
- Horiuchi Y, Bae S, Katayama I (2005) Nerve growth factor (NGF) and epidermal nerve fibers in atopic dermatitis model NC/Nga mice. *J Dermatol Sci* 39:56-8
- Johansson O, Liang Y, Emtestam L (2002) Increased nerve growth factor and tyrosine kinase A-like immunoreactivities in prurigo nodularis skin – an exploration of the cause of neurohyperplasia. *Arch Dermatol Res* 293:614-9
- Kinkelin I, Motzing S, Koltenzenburg M, Bocker EB (2000) Increase in NGF content and nerve fiber sprouting in human allergic contact eczema. *Cell Tissue Res* 302:31-7
- Lee KF, Li E, Huber LJ, Landis SC, Sharpe AH, Chao MV, Jaenisch R (1992) Targeted mutation of the gene encoding the low affinity NGF receptor p75 leads to deficits in the peripheral sensory nervous system. *Cell* 69:737-49
- Mihm MC Jr, Soter NA, Dvorak HF, Austen KF (1976) The structure of normal skin and the morphology of atopic eczema. *J Invest Dermatol* 67:305-12
- Ostlere LS, Cowen T, Rustin MHA (1995) Neuropeptides in the skin of patients with atopic dermatitis. *Clin Exp Dermatol* 20:462-7
- Pincelli C, Fantani F, Massimi P, Girolomoni G, Seidenari S, Giannetti A (1990) Neuropeptides in skin from patients with atopic dermatitis: an immunohistochemical study. *Br J Dermatol* 122:745-50
- Raychaudhuri SP, Mrinmoy S, Helena W, Smriti K-R (2004) K252a, a high-affinity nerve growth factor receptor blocker, improves psoriasis: an *in vivo* study using the severe combined immunodeficient mouse-human skin model. *J Invest Dermatol* 122:812-9
- Takano N, Sakurai T, Kurachi M (2005) Effects of anti-nerve growth factor antibody on symptoms in the NC/Nga mouse, atopic dermatitis model. *J Pharmacol Sci* 99:277-86
- Tanaka A, Matsuda H (2005) Expression of nerve growth factor in itchy skins of atopic NC/NgaTnd mice. *J Vet Med Sci* 67:915-9
- Tobin D, Nabarro G, de la Faille HB, van Vloten WA, Schuurman H-J (1992) Increased number of immuno-reactive nerve fibres in atopic dermatitis. *J Allergy Clin Immunol* 90:613-22