



## International Journal of Surgery Case Reports

journal homepage: [www.casereports.com](http://www.casereports.com)

## Synchronous male breast and colon cancer presenting with ileus: A case report

Aziz Ari, Cihad Tatar\*, Kenan Buyukasik, Ozgur Segmen, Coskun Cakir, Soykan Arikan

Istanbul Training and Research Hospital, Department of General Surgery, Istanbul, Turkey

## ARTICLE INFO

## Article history:

Received 21 June 2016

Received in revised form 5 September 2016

Accepted 5 September 2016

Available online 22 September 2016

## Keywords:

Breast

Case report

Colon

Ileus

Male

Synchronous

## ABSTRACT

**INTRODUCTION:** Cancer developing from more than one origin is called multiple primary cancer (MPC) and is a rare situation. In this article, we report a case presenting to the Emergency Clinic with symptoms of ileus who was diagnosed with synchronous colon and breast cancer.

**PRESENTATION OF CASE:** A 57 year old male patient presented to the Emergency Clinic with abdominal pain, vomiting, constipation and lack of flatulence. The patient was taken to the operating room for emergency surgery with the diagnosis of intestinal obstruction. While still hospitalized, breast ultrasound was performed, revealing a mass lesion in the right breast measuring 2 cm. The core biopsy result was suggestive of invasive ductal adenocarcinoma. Right modified radical mastectomy with removal of the level 2 axillary lymph nodes was performed. The result of the histopathological investigation of the right hemicolectomy specimen was reported as moderately differentiated adenocarcinoma, while that of the mastectomy material was invasive ductal adenocarcinoma.

**DISCUSSION:** Synchronous colorectal cancer is recognized as an important clinical entity, its clinical and pathological properties as well as prognosis are still undetermined. A family history of cancer might be a significant factor in synchronous cancers. Many of the theories about the etiology of multiple primary malignant neoplasia suggest the role of genetic, hormonal, environmental and immunological factors as well as iatrogenic causes.

**CONCLUSION:** Especially for patients whose treatment begins in the emergency settings, meticulous systemic physical examination is recommended to initiate treatment of a possible synchronous tumor at an earlier stage.

© 2016 The Author(s). Published by Elsevier Ltd on behalf of IJS Publishing Group Ltd. This is an open access article under the CC BY-NC-ND license (<http://creativecommons.org/licenses/by-nc-nd/4.0/>).

## 1. Introduction

Cancer is a serious health problem worldwide, being responsible from ¼ of all deaths. Among newly diagnosed cancer cases in males, the most common are the cancers of the prostate (25%), lung (15%), colon and rectum (10%) and bladder (7%). Breast cancer in males is a rare disease accounting for less than 1% of all organ cancers in males. Its proportion among all cases of breast cancer is equally minuscule [1]. Cancer developing from more than one origin is called multiple primary cancer (MPC) and is a rare situation. MPC can be classified as synchronous and metachronous. Two or more primary tumors diagnosed simultaneously or within six months to each other are called “synchronous”, whereas tumors developing more than six months after the detection of a primary tumor are called “secondary” or “metachronous” cancer [2]. The frequency of

multiple primary malignant neoplasia (MPMN) is reported as 0.73% to 11.7% [3,4].

In this article, we report a case presenting to the Emergency Clinic with symptoms of ileus who was diagnosed with synchronous colon and breast cancer.

## 2. Presentation of case

A 57 year old male patient presented to the Emergency Clinic with abdominal pain, vomiting, constipation and lack of flatulence. Physical examination revealed distension and widespread tenderness of the abdomen. Rectal ampulla was empty. A palpable mass was detected in the right breast. Systemic examination yielded no other pathological findings. Of the laboratory results, the white blood cell count was 1500/mm<sup>3</sup>, urea 92 mg/dL, creatinine 1.15 mg/dL, alpha-fetoprotein 3.1, carcinoembryonic antigen (CEA) 1.28, CA 125 15.4, CA 15-3 12.2, CA 19-9 13.1. An abdomen plain X-ray showed multiple air-fluid levels (Fig. 1). A contrast-enhanced computed tomography (oral and IV contrast) of the abdomen revealed a sigmoid colon mass with proximal dilatation and air-fluid levels (Fig. 2)

The patient was taken to the operating room for emergency surgery with the diagnosis of intestinal obstruction. Intraoperative

\* Corresponding author at: Istanbul Training and Research Hospital, Department of General Surgery, Istanbul, 34098 Turkey.

E-mail addresses: [azizari02@hotmail.com](mailto:azizari02@hotmail.com) (A. Ari), [tatarcihad@gmail.com](mailto:tatarcihad@gmail.com) (C. Tatar), [op.dr.kenan@hotmail.com](mailto:op.dr.kenan@hotmail.com) (K. Buyukasik), [ozgursegmen@gmail.com](mailto:ozgursegmen@gmail.com) (O. Segmen), [c.cakir@hotmail.com](mailto:c.cakir@hotmail.com) (C. Cakir), [soykanarikan@yahoo.com](mailto:soykanarikan@yahoo.com) (S. Arikan).



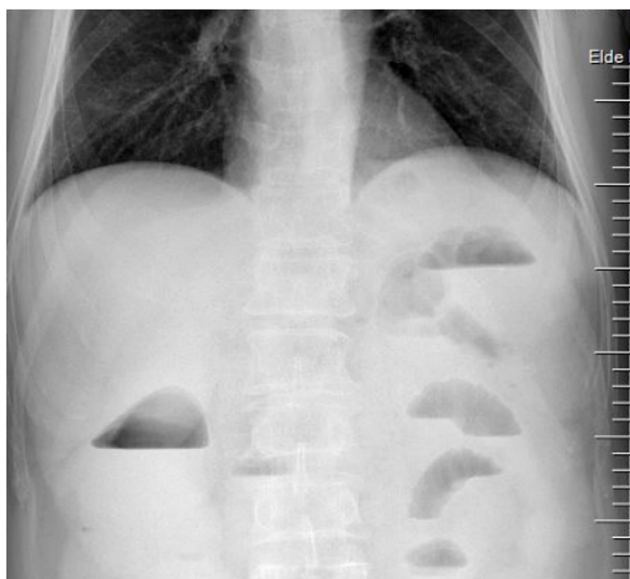

**Fig. 1.** Abdomen plan X-ray.



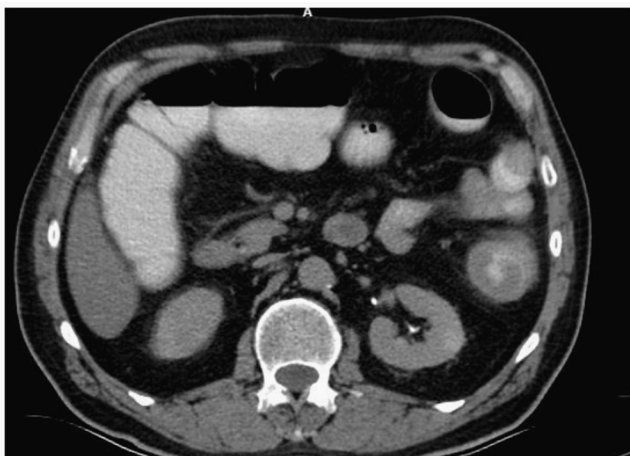

**Fig. 2.** A contrast-enhanced computed tomography (oral and IV contrast) of the abdomen.

exploration revealed a mass lesion with a diameter of 5 cm at the level of the splenic flexure. No sign of metastasis was observed on other intraabdominal organs. Left sided hemicolectomy with Hartmann's procedure was performed. The patient was transferred to the ward after the operation. On the first postoperative day, the patient had flatulence and fecal discharge from the colostomy. Oral intake was allowed.

While still hospitalized, breast ultrasound was performed, revealing a mass lesion in the right breast measuring 2 cm. Magnetic resonance imaging demonstrated a mass lesion not invading the pectoralis muscle with a 2.5 cm diameter and a BI-RADS score of 5 (Fig. 3). The core biopsy result was suggestive of invasive ductal adenocarcinoma. Right modified radical mastectomy with removal of the level 2 axillary lymph nodes was performed before discharge. On the third postoperative day after the breast surgery the patient was discharged as clinically stable.

The result of the histopathological investigation of the right hemicolectomy specimen was reported as moderately differentiated adenocarcinoma, while that of the mastectomy material was invasive ductal adenocarcinoma (Figs. 4 and 5). Estrogen receptor (ER) was 100% ++, progesterone receptor (PR) 95% ++, *cerb2* was negative and the Ki 67 index was 40% +++. The patient was referred to the Medical Oncology clinic.



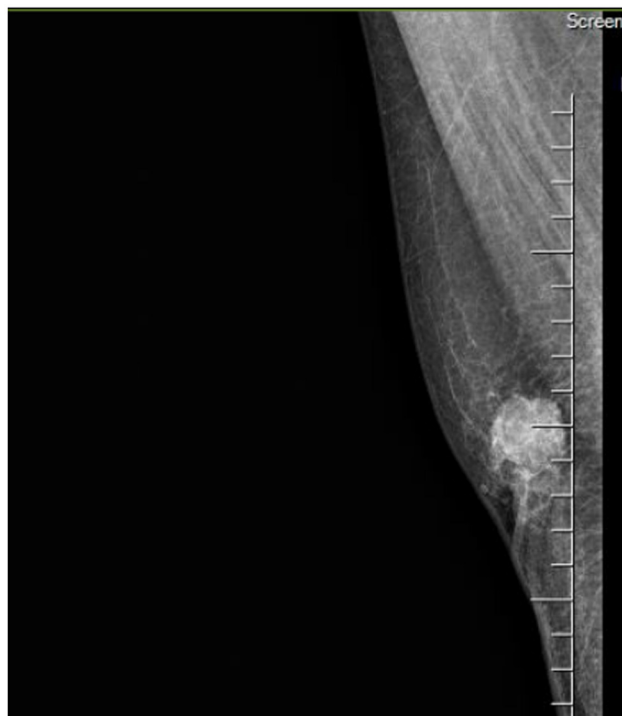

**Fig. 3.** Magnetic resonance imaging of the left breast.

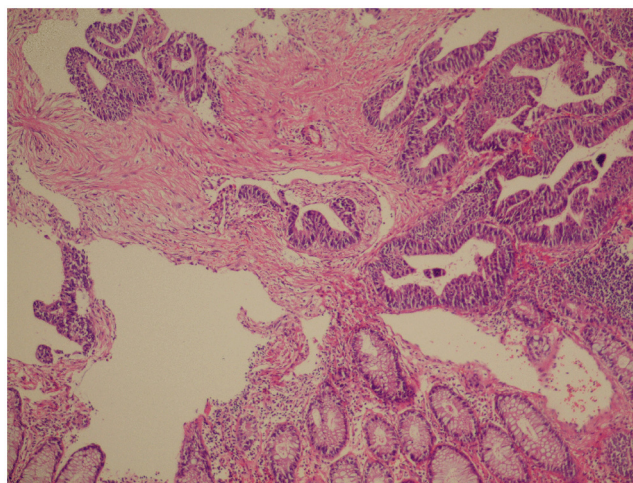

**Fig. 4.** Colonic type malignant invasive glandular structures (Hematoxylin and eosin  $\times 200$ ).

### 3. Discussion

The incidence of breast cancer in men is 1 in 100,000; mostly presenting as ER and PR positive invasive ductal carcinomas [5,6]. Our patient too had ER+, PR+ invasive ductal carcinoma. Synchronous colorectal cancer for patients with primary colorectal cancer is reported between 2.3% and 12.4%, whereas synchronous breast cancer in men is less than 2% [7,8]. Data regarding the incidence of coexisting breast and colon tumors in men is scarce.

Although synchronous colorectal cancer is recognized as an important clinical entity, its clinical and pathological properties as well as prognosis are still undetermined. A family history of cancer might be a significant factor in synchronous cancers. Kimura et al. [9] have demonstrated a positive correlation between the frequency of synchronous cancer and family history. Based on a series of 42 cases, Oya et al. [10], reported that synchronous colon can-



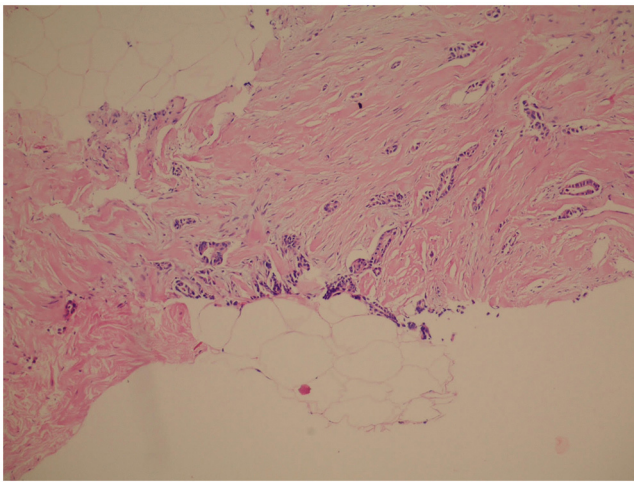

**Fig. 5.** Malignant breast invasive ductal carcinoma glandular structures (hematoxylin and eosin  $\times 200$ ).

cer is more often located in the left colon and that synchronous tumors are smaller in size than solitary tumors. In the same study, they found the male to female ratio for synchronous colon cancer as 3.67:1 and concluded that distant metastases were more frequent in synchronous cancer cases than for solitary tumors.

Of the hereditary colorectal cancer syndromes, Lynch syndrome is associated with colon, endometrium, stomach, ovary, hepatobiliary, urinary tract, pancreas, small bowel cancers and glioblastoma. However, an increase in the risk of breast cancer has not been demonstrated for this syndrome. Familial adenomatous polyposis carries increased risk for the malignancies of the pancreas, thyroid and liver in addition to the gastrointestinal tract. Peutz – Jeghers syndrome is associated with both breast and colon cancer, but the diagnosis requires multiple characteristic hamartomatous polyps in the small bowel, mucocutaneous hyperpigmentation and a family history of the syndrome. [11]. None of the diagnostic criteria for Peutz – Jeghers syndrome was applicable to our patient. Many of the theories about the etiology of MPMN suggest the role of genetic, hormonal, environmental and immunological factors as well as iatrogenic causes [12]. An increased risk in colorectal, urinary bladder, lung and breast cancer has been associated with endometrial cancer [13]. One study has determined a specific genetic mutation in synchronous breast and colon cancer. The CHECK2\*1100delC mutation was proposed as a tool to detect synchronous tumors [14]. Our patient had no family history of cancer and no genetic tests were performed.

#### 4. Conclusion

As a conclusion, for any patient with a newly diagnosed colon tumor, the possibility of a synchronous tumor should be remembered. Especially for patients whose treatment begins in the emergency settings, meticulous systemic physical examination is recommended to initiate treatment of a possible synchronous tumor at an earlier stage.

#### Conflict of interest

None.

#### Funding

No.

#### Open Access

This article is published Open Access at [scimedirect.com](http://scimedirect.com). It is distributed under the [IJSCR Supplemental terms and conditions](#), which permits unrestricted non commercial use, distribution, and reproduction in any medium, provided the original authors and source are credited.

#### Ethical approval

None.

#### Consent

Written informed consent was obtained from the patient's and his first degree relatives for publication of this case and involving images.

#### Author contribution

AA, KB, SA, contributed in the study concept, data acquisition and data analysis. CT and CC contributed in the data analysis. CT, AA, OS wrote the paper. All authors read and approved the final version of the submitted manuscript.

#### Registration of research studies

None.

#### Guarantor

Cihad Tatar.

#### Disclaimer

The case report is compliant and has been reported in line with the CARE Guidelines [15].

#### References

- [1] W.J. Gradishar, Male breast cancer, in: J.R. Harris, M.E. Lippman, M. Morrow, C.K. Osborn (Eds.), *Disease of the Breast*, Lippincott Williams and Wilkins, Philadelphia, 2000, pp. 661–667.
- [2] N. Martini, M.R. Melamed, Multiple primary lung cancers, *J. Thorac. Cardiovasc. Surg.* 70 (1975) 606–612.
- [3] J.S. Spratt, M.G. Hoag, Incidence of multiple primary cancers per man – year of followup: 20-year review from the Ellis Fischel State Cancer Hospital, *Ann Surg* 164 (1966) 775–784.
- [4] A. Aydinler, A. Karadeniz, K. Uygur, Multiple primary neoplasms at a single institution: differences between synchronous and metachronous neoplasms, *Am. J. Clin. Oncol.* 23 (2000) 364–370.
- [5] P.E. Goss, C. Reid, M. Pintilie, Male breast carcinoma: a review of 229 patients who presented to the Princess Margaret Hospital during 40 years: 1995–1996, *Cancer* 85 (1999) 629–639.
- [6] C. Tatar, F. Erözgen, M. Akinci, S. Benek, C. Kizilkaya, Erkek Meme Kanseri Prevalans ve Klinik Deneyimlerimiz, *Med. Bull. Haseki* 51 (2013) 99–101.
- [7] J.P. Welch, Multiple colorectal tumors: an appraisal of natural history and therapeutic options, *Am. J. Surg.* 142 (1981) 274–280.
- [8] A. Agrawal, A.A. Ayantunde, R. Rampaul, J.F. Robertson, Male breast cancer: a review of clinical management, *Breast Cancer Res. Treat.* 103 (2007) 11–21.
- [9] T. Kimura, H. Iwagaki, S. Fuchimoto, Synchronous colorectal carcinomas, *Hepatogastroenterology* 41 (1994) 409–412.
- [10] M. Oya, S. Takahashi, T. Okuyama, Synchronous colorectal carcinoma: clinico-pathological features and prognosis, *Jpn. J. Clin. Oncol.* 33 (2003) 38–43.
- [11] K.W. Jaspersion, T.M. Tuohy, D.W. Neklason, R.W. Burt, Hereditary and familial colon cancer, *Gastroenterology* 138 (6) (2010) 2044–2058.
- [12] P. Ray, R. Sharifi, V. Ortolano, Involvement of the genitourinary system in multiple primary malignant neoplasms: a review, *J. Clin. Oncol.* 1 (1983) 574–581.
- [13] C. Markakis, A. Marinis, P. Dikeakos, et al., Multiple synchronous primary neoplasms of the breast, colon and rectum after surgery for endometrial cancer: a case report, *Int. J. Surg. Case Rep.* 4 (5) (2013) 493–495.
- [14] H. Meijers-Heijboer, J. Wijnen, H. Vasen, The CHECH 1100C mutation identifies families with a hereditary breast and colorectal cancer phenotype, *Am. J. Hum. Genet.* 72 (2003) 1304–1308.
- [15] J. Gagnier, G. Kienle, D.G. Altman, D. Moher, H. Sox, D.S. Riley, the CARE group, The CARE guidelines: consensus-based clinical case report guideline development, *J. Clin. Epidemiol.* 67 (1) (2014) 46–51.