



**CIRUGIA Y CIRUJANOS**  
Órgano de difusión científica de la Academia Mexicana de Cirugía  
Fundada en 1933

[www.amc.org.mx](http://www.amc.org.mx) [www.elsevier.es/circir](http://www.elsevier.es/circir)



## CLINICAL CASE

# Acute urinary retention secondary to giant prolapsed ureterocele in a young adult woman. Case report<sup>☆</sup>



Roberto Villagómez-Camargo<sup>a</sup>, Marco Chopin-Gazga<sup>a</sup>,  
Jonathan Saucedo-Bravo<sup>a</sup>, Eugenio García-Cano<sup>b</sup>, Álvaro Montiel-Jarquín<sup>b,c,\*</sup>

<sup>a</sup> Servicio de Urología, Hospital General Regional No. 36, Instituto Mexicano del Seguro Social, Puebla, Mexico

<sup>b</sup> Jefatura de División de Investigación en Salud, Unidad Médica de Alta Especialidad, Hospital de Traumatología y Ortopedia Instituto Mexicano del Seguro Social, Puebla, Mexico

<sup>c</sup> Academia Nacional de Educación Médica de México, Mexico

Received 15 January 2015; accepted 20 April 2015

Available online 8 July 2016

### KEYWORDS

Ureterocele;  
Prolapse;  
Vulvar tumour;  
Adult;  
Woman

### Abstract

**Background:** Ureterocele is a cystic dilation of the distal ureteral segment. The incidence in women ranges from 1/5000 to 1/12,000. In adults, they are poorly diagnosed and are asymptomatic. Prolapse through the urethra is uncommon, and involves acute urine retention and a reducible vulvar tumour.

**Clinical case:** Woman of 24 years old, two previous caesarean and two abortions. She had incomplete bladder emptying, intermittent voiding, bladder straining and tenesmus, three months before admission. After the voiding effort she presented with acute urine retention with sudden onset of tumour in the vulva. The tumour was manually reduced under regional anaesthesia. A cystoscopy was performed, finding an ischaemic de-roofing of the anterior wall of the ureterocele, causing vesicoureteral reflux grade IV. Surgical correction was performed with Cohen re-implantation and insertion of a double-J catheter. The catheter was removed 30 days later, with a successful post-operative course.

**Discussion:** Its aetiology is unclear, and most are diagnosed by ultrasound in the prenatal period. The clinical presentation is variable, from urinary tract infection to prolapse. Despite its size, it may cause complications such as ischaemic de-roofing, which if diagnosed soon may be resolved successfully, as with this patient.

<sup>☆</sup> Please cite this article as: Villagómez-Camargo R, Chopin-Gazga M, Saucedo-Bravo J, García-Cano E, Montiel-Jarquín Á. Retención aguda de orina secundaria a prolapso de ureterocele gigante en una mujer adulta joven. Informe de un caso. Cir Cir. 2016;84:336–339.

\* Corresponding author at: Diagonal Defensores de la República esquina 6 Poniente, s/n, Col. Amor, Puebla, Puebla C.P. 72140, Mexico. Tel.: +52 222 2493099 ext. 208.

E-mail addresses: [dralmoja@hotmail.com](mailto:dralmoja@hotmail.com), [alvaro.montielj@imss.gob.mx](mailto:alvaro.montielj@imss.gob.mx) (Á. Montiel-Jarquín).

**PALABRAS CLAVE**

Ureterocele;  
Prolapso;  
Tumor vulvar;  
Adulto;  
Mujer

**Conclusion:** The results and treatment may be favourable when no renal impact or concomitant anatomical changes are present, as is the case of this patient.

© 2015 Academia Mexicana de Cirugía A.C. Published by Masson Doyma México S.A. This is an open access article under the CC BY-NC-ND license (<http://creativecommons.org/licenses/by-nc-nd/4.0/>).

## Retención aguda de orina secundaria a prolapso de ureterocele gigante en una mujer adulta joven. Informe de un caso

**Resumen**

**Antecedentes:** Ureterocele es la dilatación quística de la porción distal del segmento ureteral. La incidencia en mujeres varía entre 1/5,000 a 1/12,000. En adultos, son poco diagnosticados, permanecen asintomáticos y su prolapso a través de la uretra es poco común, condicionando en la mujer retención aguda de orina y un tumor vulvar reducible.

**Caso clínico:** Mujer de 24 años, con 2 cesáreas y 2 abortos. Presenta, 3 meses antes de su ingreso, sintomatología urinaria baja, vaciamiento vesical incompleto, intermitencia miccional, pujo y tenesmo vesical; posterior al esfuerzo miccional cursó con retención aguda de orina y aparición súbita de tumoración vulvar. Acude a la unidad médica que le corresponde, donde se le reduce manualmente dicha tumoración bajo anestesia regional, se regional, así mismo se le realizó cistoscopia encontrando destechamiento isquémico de la pared anterior de ureterocele lo cual condicionó reflujo vesicoureteral derecho grado IV, por lo que se le realizó reimplante ureteral tipo Cohen y colocación de catéter doble-J ipsilateral; a los 30 días se retira el catéter doble-J y la evolución fue satisfactoria.

**Discusión:** Su etiología no es clara, la mayoría son diagnosticados a través de ultrasonido prenatal. Los cuadros de presentación son muy variables, desde infección de vías urinarias de repetición hasta el prolapso, que a pesar de su reducción puede ocasionar complicaciones como reflujo vesicoureteral secundario al destechamiento isquémico, que de ser diagnosticado y manejado oportunamente no altera la función renal de los pacientes.

**Conclusión:** El tratamiento y los resultados son favorables cuando no hay repercusión renal, ni alteraciones anatómicas concomitantes, como en el caso de esta paciente.

© 2015 Academia Mexicana de Cirugía A.C. Publicado por Masson Doyma México S.A. Este es un artículo Open Access bajo la licencia CC BY-NC-ND (<http://creativecommons.org/licenses/by-nc-nd/4.0/>).

**Background**

Ureterocele is a cystic dilation of the distal ureteral segment. The majority of ureteroceles are ectopic and are associated with duplicated collecting systems. The incidence of ureterocele in women ranges from 1/5000 to 1/12,000, and there is a rising tendency due to the generalised use of ultrasound in prenatal screening.<sup>1</sup> Ureteroceles in adults are rarely diagnosed and generally asymptomatic. Prolapse through the urethra is uncommon and involves acute urine retention and a reducible vulvar tumour in women.<sup>2</sup>

We are reporting a case of ureterocele in a young adult woman: its evolution, complication and treatment.

**Clinical case**

A 24 year old woman, from Puebla, Mexico. She was single, educated to a low level, and was a housewife. She had previously had 2 caesarean sections and 2 abortions, the reasons for which were unknown. She started having periods at the

age of 12, with irregular menstrual cycles and the date of her last menstruation had been a month prior to admittance. The contraceptive method she was using was a copper type T intrauterine device.

She presented with lower urinary tract symptoms 90 days prior to admittance, characterised by symptoms of incomplete bladder emptying, intermittent voiding, bladder straining and tenesmus. After the voiding effort she presented with acute urine retention with sudden onset of tumour in the vulva, which persisted for 20h, and was the reason why she decided to go to the emergency services. Physical examination revealed: patient with painful facies, low abdominal pain with palpable vesical globe, and a tumour 5 × 7 × 3 cm diameter at vulvar level which was dark red in colour, ischaemic in appearance, painful when moved, of rubbery, renitent consistency and which protruded from the urethra. The tumour was manually reduced under regional anaesthesia and a Foley No. 16Fr catheter was inserted, which led to the obtaining of cloudy, residual, concentrated and foetid urine (Fig. 1).

The patient was admitted to hospital for medical attention with antibiotic, antispasmodic and anticholinergic drugs

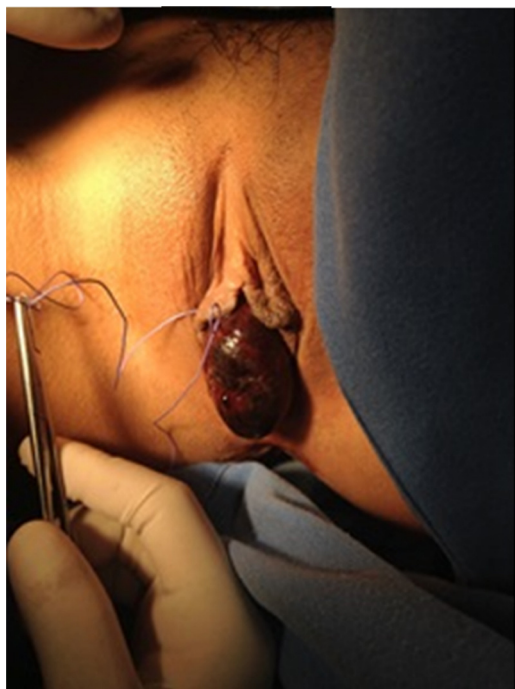

**Figure 1** Review of the vulvar tumour with the patient under sedation. The tumour was reddish in colour, ischaemic, with manual reduction to the bladder.

and so that a urotomography could be performed. The latter showed a giant right ureterocele with no additional anatomic changes. The patient evolved satisfactorily, and was therefore discharged with her Foley catheter, and 8 days later a cystoscopy was performed which showed ischaemic detachment of the anterior wall of the right ureterocele (Fig. 2), a normal contralateral ureter (Fig. 3) and right vesicoureteral reflux grade IV which was confirmed by cystourethrogram (Figs. 4 and 5). Surgical correction was performed with Cohen re-implantation and insertion of a double-j catheter. The catheter was removed one month



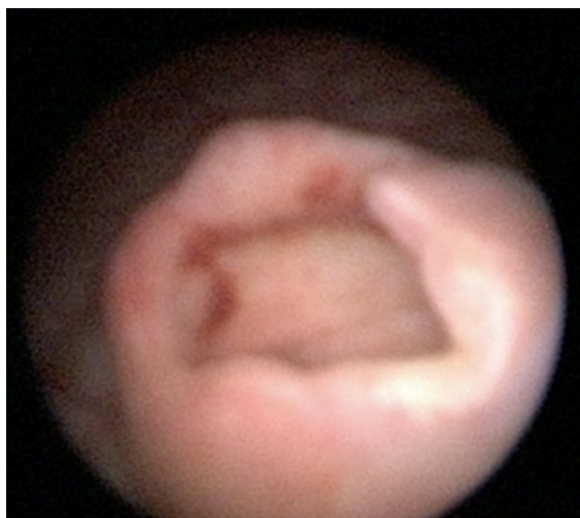

**Figure 2** Ischaemic de-roofing of the simple right intravesical ureterocele.



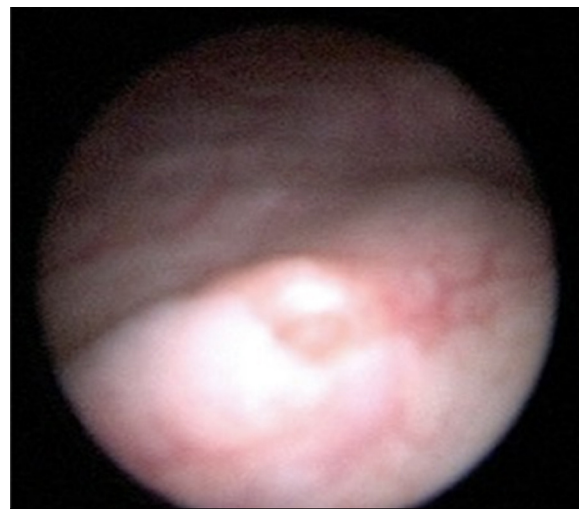

**Figure 3** Left ureteral meatus of normal appearance.



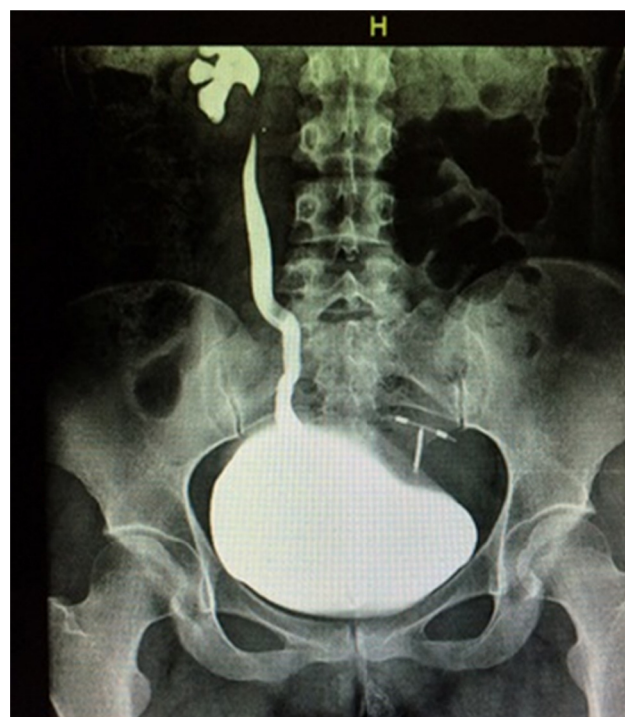

**Figure 4** Cystography filled with vesicoureteral reflux grade IV.

later. After 3 months the patient was asymptomatic and urine culture and general examination tested normal.

## Discussion

There are many classifications for ureteroceles, but the most useful one for clinical practice is to divide them into intravesical and extravesical. The intravesical ones are found completely inside the bladder and above the vesical neck, as in the case presented. Aetiology is unclear, but there is a relationship of ectopic ureter pathogenesis with or without ureterocele, the development of the trigonal ureteral and renal residues. The majority of ureteroceles



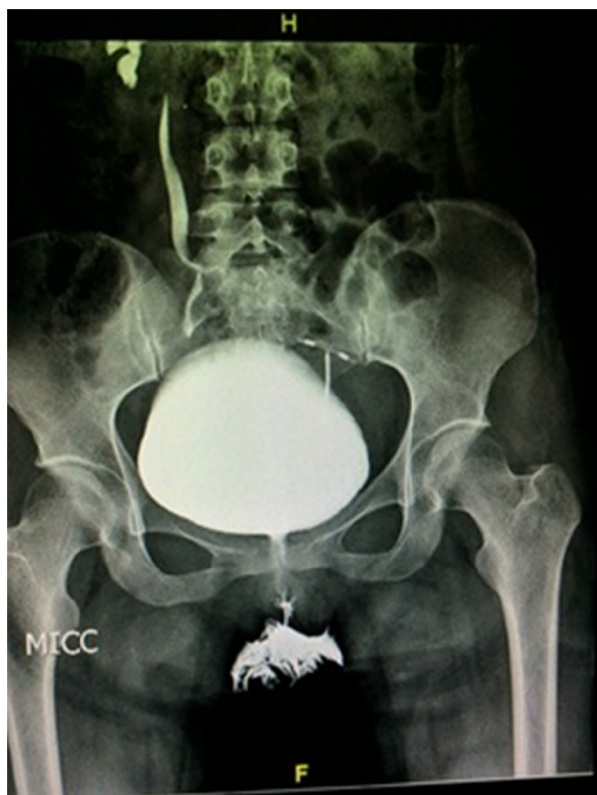

**Figure 5** Contrast voiding X-ray cystography, which shows vesicoureteral reflux grade IV.

and ectopic ureter are diagnosed through prenatal ultrasound. Presentation may be very varied, from urinary tract infection, urinary incontinence, tenesmus, bladder straining, incomplete bladder emptying, supra-pubic pain, up to the prolapsed of the ureterocele, similar to that reported in this case. Diagnosis by imaging may be made with ultrasound, multislice axial tomography and nuclear magnetic resonance.<sup>3-6</sup>

The secondary ischaemic de-roofing which presented in our patient at the time of evolution conditioned the vesicoureteral reflux grade IV as a complication. This did not permanently affect kidney function, since surgical treatment (right ureteral reimplantation) was successfully performed.

## Conclusion

The outcome and appropriate treatment of the ureterocele may be favourable when no renal impact or concomitant anatomical changes are present, as was the case of this patient. She was able to maintain renal function and there were no signs of urinary tract infection.

## Conflict of interests

The authors have no conflict of interests to declare.

## References

1. Vijay MK, Vijay P, Dutta A, Gupta A, Tiwari P, Kumar S, et al. The safety and efficacy of endoscopic incision of orthotopic ureterocele in adult. *Saudi J Kidney Dis Transpl.* 2011;22: 1169-74.
2. Miller MA, Cornaby AJ, Nathan MS, Pope A, Morgan RJ. Prolapsed ureterocele: a rare vulval mass. *Br J Urol.* 1994;73:109-10.
3. Chowdhary SK, Kandpal DK, Sibal A, Srivastava RN. Management of complicated ureteroceles: different modalities of treatment and long-term outcome. *J Indian Assoc Pediatr Surg.* 2014;19:156-61.
4. Sen I, Onaran M, Tokgoz H, Tan MO, Biri H, Bozkirli I. Prolapse of a simple ureterocele presenting as a vulval mass in a woman. *Int J Urol.* 2006;13:447-8.
5. Yokonishi T, Ito Y, Matsumoto T, Osaka K, Umemoto S, Komiya A, et al. Ureterocele prolapse through the urethra: a case report. *Hinyokika Kiyo.* 2010;56:385-7.
6. Sozubir S, Lorenzo AJ, Twickler DM, Baker LA, Ewalt DH. Prenatal diagnosis of prolapsed ureterocele with magnetic resonance imaging. *Urology.* 2003;62:144.