

Prevention of Intimal Hyperplasia With Recombinant Soluble P-Selectin Glycoprotein Ligand-Immunoglobulin in the Porcine Coronary Artery Balloon Injury Model

Kai Wang, MD, PhD, Zhongmin Zhou, MD, Xiaorong Zhou, MD, Khaldoun Tarakji, MD, Eric J. Topol, MD, FACC, A. Michael Lincoff, MD, FACC

Cleveland, Ohio

OBJECTIVES	The role of P-selectin in the process of restenosis was evaluated using a recombinant immunoglobulin (Ig) chimera form of its ligand, soluble P-selectin glycoprotein ligand-Ig (rPSGL-Ig), as a competitive inhibitor for the natural ligand on leukocytes.
BACKGROUND	Inflammation and coagulation activation after vascular injury may be an important factor in the development of restenosis. P-selectin has been shown to mediate leukocyte-endothelium and leukocyte-platelet interaction. These interactions are mediated through binding of P-selectin to P-selectin glycoprotein ligand-1 (PSGL-1) located on the surface of leukocytes.
METHODS	Balloon injury was induced in the left anterior descending and right coronary arteries of 16 pigs at a balloon/artery diameter ratio of 1.5:1. Either rPSGL-Ig (1 mg/kg) or saline was randomly administered 15 min before balloon injury as an intravenous bolus. Four weeks after injury, morphometric analysis, immunohistochemistry and histological evaluation were performed on injured arterial segments.
RESULTS	Increased luminal area was found in the rPSGL-Ig group compared with the placebo group ($1.63 \pm 0.57 \text{ mm}^2$ vs. $1.26 \pm 0.32 \text{ mm}^2$, $p = 0.044$) owing to significantly reduced neointimal hyperplasia (cross-sectional area, $0.46 \pm 0.45 \text{ mm}^2$ vs. $0.13 \pm 0.11 \text{ mm}^2$, $p = 0.013$). Immunohistochemistry and histological evaluation showed a significant decrease in the presence of tumor necrosis factor- α , interleukin-1 β , and infiltration of macrophages in the injured vessel segments in the rPSGL-Ig group.
CONCLUSIONS	P-selectin antagonism using rPSGL-Ig decreases neointimal hyperplasia following balloon injury, by inhibiting the inflammatory and thrombotic responses at the site of balloon injury, which appears to play a pivotal role in the pathogenesis of restenosis. (J Am Coll Cardiol 2001;38:577-82) © 2001 by the American College of Cardiology

Restenosis remains the major limitation of percutaneous transluminal intervention. Recently, it has been recognized that local inflammatory and thrombotic reactions including platelet/leukocyte and leukocyte/endothelial cell complex formation induced by vessel injury due to balloon angioplasty play an important role in this complex process (1-5). This recruitment of inflammatory cells results in the release of growth factors and cytokines, which induce smooth muscle cell (SMC) migration and proliferation. This local leukocyte/platelet response is mediated by a group of complementary cell adhesion molecules, which consists of three families: the selectins, the integrins, and the immunoglobulin supergene family. Selectins, a family of calcium-dependent lectins including P-, L- and E-selectins, are known to be very important in leukocyte and platelet adhesion to the endothelium, with P-selectin mediating the initial response. P-selectin is stored in α granules of platelets and Weibel-Palade bodies of endothelial cells and is rapidly translocated to the platelet and endothelial cell surface after cell activation. P-selectin promotes rolling of circulating leukocytes on the

endothelium and positions them for activation. In addition, P-selectin induces leukocyte-leukocyte and leukocyte-platelet interaction. These interactions are mediated through the binding of P-selectin to P-selectin glycoprotein ligand-1 (PSGL-1) located on the surface of leukocytes.

The rPSGL-Ig is a recombinant immunoglobulin chimera form of PSGL-1; it inhibits P-selectin-mediated platelet-neutrophil adhesion by acting as a competitive inhibitor for PSGL-1 on leukocytes. It has been recently shown that antagonism of P-selectin reduced the thrombotic and inflammatory response and resulted in increased luminal diameter after balloon injury in the rat and porcine carotid artery models (6-8). In a recent study (9), our group demonstrated that administration of rPSGL-Ig competitively binds P-selectin, decreases the degree of inflammatory response and attenuates the selectin-mediated endothelial dysfunction and myocardial injury following reperfusion of ischemic myocardium. In the current study, the effect of rPSGL-Ig on neointimal hyperplasia after balloon injury in the porcine coronary artery model was assessed.

METHODS

rPSGL-Ig. PSGL-1 is the natural ligand for P-selectin and binds P-selectin via an anionic amino-terminal peptide

From the Department of Cardiology, The Cleveland Clinic Foundation, Cleveland, Ohio. This study was supported by a grant from Wyeth/Genetics Institute, Andover, Massachusetts.

Manuscript received December 22, 2000; revised manuscript received April 5, 2001, accepted April 11, 2001.

Abbreviations and Acronyms

BSA	= bovine serum albumin
FL	= fracture length
IA/FL	= ratio of neointimal area/fracture length of the internal elastic lamina
IEL	= internal elastic lamina
IL-1 beta	= interleukin-1 beta
IV	= intravenous
LAD	= left anterior descending coronary artery
NO	= nitric oxide
PBS	= phosphate-buffered saline
PCNA	= proliferating cell nuclear antigen
PSGL-1	= P-selectin glycoprotein ligand-1
RCA	= right coronary artery
rPSGL-Ig	= recombinant P-selectin glycoprotein ligand-immunoglobulin
SMC	= smooth muscle cell
TNF-alpha	= tumor necrosis factor-alpha

sequence. Also, PSGL-1 appears to account for all of the high-affinity P-selectin binding sites on neutrophils (10,11). rPSGL-Ig, a recombinant immunoglobulin chimera form of PSGL-1, is produced in Chinese hamster ovary cells, which have been engineered to co-express the critical carbohydrate-modifying enzymes fucosyltransferase VII and core2 GlcNAc transferase. It consists of the first 47 amino acids from the N-terminal end of the extracellular domain of mature PSGL-1, fused at the "hinge" region to human IgG1. Two "hinge-proximal" amino acids at positions 234 and 237 within the IgGFc portion are mutated to alanine to reduce both complement activation and Fc receptor binding. This manipulation of the compound gives it a long half-life, ≈ 11 days in pigs (unpublished data) and also maintains the bivalent presentation of the native molecule as well as high P-selectin affinity and reduced L-selectin and E-selectin binding.

Animal preparation. Juvenile domestic farm pigs weighing 22 to 25 kg were treated with 325 mg of aspirin orally one day before surgery through 28 days follow-up. General anesthesia was induced by intramuscular injection of ketamine 22 mg/kg and maintained with inhaled isoflurane. The carotid artery and jugular vein were dissected from surrounding tissue through a midline cervical incision. An 8F sheath was introduced into the carotid artery over a guide wire, and a heparin bolus of 300 IU/kg was administered. Either rPSGL-Ig (1 mg/kg) or saline was randomly administered 15 min before balloon injury as an intravenous (IV) bolus.

Following baseline coronary angiography, balloon injury was performed to one segment each of the right coronary artery (RCA) and left anterior descending coronary artery (LAD) of each animal, based on the angiographic estimation of vessel diameter and a balloon/artery ratio of 1.5:1. Three inflations were made at a pressure of 8 atm for 30 s at 1-min intervals. Following arterial injury, coronary angiography was repeated to confirm vessel patency. The carotid artery was repaired or ligated. The wound was closed

with layered interrupted sutures. Animals were treated with prophylactic antibiotics and acetaminophen for postoperative pain. Throughout the study period all animals were fed a standard laboratory diet.

After 28 days, follow-up angiography was performed using the same method as described above. Following angiography, animals were euthanized with an overdose of IV sodium pentobarbital and potassium chloride. All experiments conformed to the position of the American Heart Association on research animal use and care and were conducted with the approval of the Animal Research Committee of the Cleveland Clinic Foundation.

Histological analysis and morphometry. The animal heart was removed immediately after death and perfusion-fixed with HistoCHOICE™ (AMRESKO Inc., Solon, Ohio) at 70 mm Hg for 4 h. Injured arterial segments were located based on their angiographic relationship to side branches and then removed. These segments were sectioned at 2-mm intervals perpendicular to the vessel long axis. Each segment was embedded in paraffin blocks, sectioned and stained with hematoxylin-eosin and Movat pentachrome. Quantitative measurements were performed by an observer blinded to the treatment regimen, using computerized digital microscopic planimetry software (Image-Pro Plus, Version 4.0 for Windows, Media Cybernetics, Silver Spring, Maryland). Morphometric parameters were measured in four to six sections of injured arterial segments per vessel and averaged. The fracture length (FL) of internal elastic lamina (IEL) was measured. The ratio of neointimal area/fracture length of IEL (IA/FL) was applied to provide the normalized value of intimal area related to the extent of vessel injury.

Immunohistochemical assay. Immunohistochemical analysis was performed to determine the extent of inflammation and SMC proliferation and to assess for the presence of the cytokines interleukin-1 beta (IL-1 beta) and tumor necrosis factor-alpha (TNF-alpha). The following antibodies were used in this study; anti-proliferating cell nuclear antigen (PCNA) (Dako, Carpinteria, California), anti-fibronectin (Dako, California), anti-IL-1 beta (R&D System, Minneapolis, Minnesota), and anti-TNF-alpha (R&D System). As described before (4), the amount of each antigen in the samples was assessed semiquantitatively by an independent observer. Immunohistochemical staining was performed using a Jung Histostainer (Leica, Chicago, Illinois), with processing occurring at 30°C. A 1% hydrogen peroxide solution in methanol for 5 min was used to remove any endogenous peroxidase present in the tissue section.

For mouse monoclonal primary antibodies, a blocking solution comprising a 1:10 dilution of normal rabbit serum (Dako) in phosphate-buffered saline (PBS) was added for 10 min before application of the primary antibody. The required dilutions of antibody were prepared using 1% bovine serum albumin (BSA) in PBS. Incubation occurred at 30°C for 60 min, and a 1:200 dilution of biotinylated rabbit anti-mouse polyclonal antibody (Dako) was added for

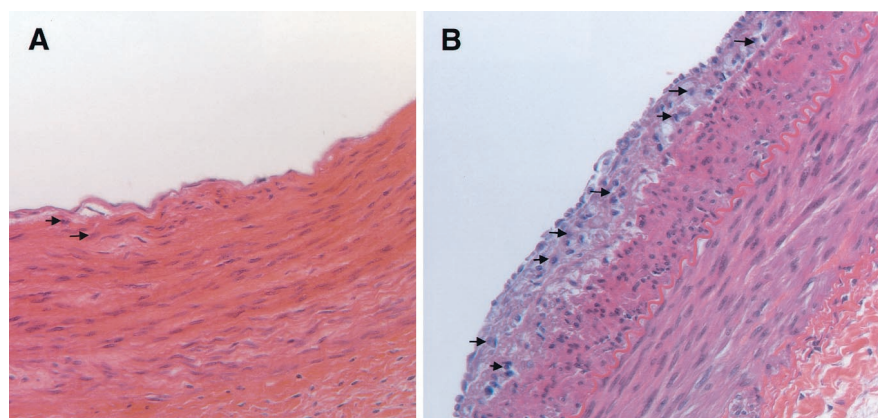

Figure 1. Photomicrographs of cross sections of porcine coronary arteries 28 days after injury (hematoxylin and eosin staining, 20 \times). **(A)** Representative light microscopy cross section of injured coronary artery from recombinant P-selectin glycoprotein ligand-immunoglobulin group, showing mild macrophage infiltration. **(B)** Representative light microscopy cross section of injured coronary artery from the placebo group, showing extensive macrophage infiltration.

a further 30 min. The antibody was labeled using an Elite avidin/biotin/peroxidase complex (Vector Laboratories, Burlingame, California) applied for 30 min. Then 3,3'-diaminobenzidine was added as a chromogen (DAB Kit, Vector Laboratories).

For polyclonal antibodies, a similar procedure was followed, except that normal swine serum instead of rabbit serum was used as a blocking agent and biotinylated swine anti-rabbit polyclonal antibody was used as the link. Following staining, the sections were counterstained with hematoxylin, dehydrated and cleared in xylene. The negative control sections were treated in an identical manner to the test tissue, except that 1% BSA in PBS was added instead of primary antibody.

Statistical analysis. Statistical analysis was performed using SPSS software (Version 7.0 for Windows, SPSS, Chicago, Illinois). Data are presented as mean \pm SD. Continuous variables were compared using unpaired *t* tests. A value of $p \leq 0.05$ is considered to be statistically significant.

RESULTS

A total of 19 animals underwent balloon injury (9 in the rPSGL-Ig group, 10 in the control group). Two of them died during the procedure due to ventricular fibrillation (one in the control group, the other in the rPSGL-Ig group), and one additional death occurred one day after balloon injury in the control group. The surviving 16 animals (control group = 8; rPSGL-Ig group = 8) finished the study without complications, providing 15 lesions for analysis in the control group (7 in RCA; 8 in LAD) and 15 lesions in the rPSGL-Ig group (7 in RCA; 8 in LAD).

Histological analysis and morphometry. Qualitative histological examination 28 days after balloon injury showed that less macrophage infiltration occurred in the rPSGL-Ig group compared with the placebo group (Fig. 1). Quantitative morphometric measurements are summarized in the Table 1. There were no differences with regard to the extent

of vessel injury (as measured by the extent of FL), IEL and external elastic lamina areas between treatment arms. However, treatment with rPSGL-Ig significantly reduced neointimal area by over 70% (0.46 ± 0.45 mm² vs. 0.13 ± 0.11 mm², $p = 0.013$), resulting in increased luminal area in the rPSGL-Ig group compared with the placebo group (1.63 ± 0.57 mm² vs. 1.26 ± 0.32 mm², $p = 0.044$) (Fig. 2). This difference still existed when intimal area was normalized to the extent of injury (IA/FL, 0.53 ± 0.53 vs. 0.16 ± 0.13 ; $p = 0.014$).

Immunohistochemistry assay. No qualitative differences were seen in the appearance of fibronectin staining between the two groups. In contrast, staining for TNF-alpha, IL-1 beta and PCNA was more evident among animals receiving placebo instead of rPSGL-Ig (Fig. 3). Only 3 of 15 lesions from the rPSGL-Ig group showed mild staining for TNF-alpha, whereas 13 of 15 lesions from the placebo group had mild-to-moderate degrees of staining (5/15 mild; 8/15 moderate). Similarly, only 5 of 15 lesions from the rPSGL-Ig group had positive staining for IL-1 beta (4/15 mild; 1/15 moderate), whereas 12 of 15 showed mild-to-moderate staining (5/15 mild; 7/15 moderate). None of 15 lesions from the rPSGL-Ig group showed the positive staining of PCNA, whereas 9 of 15 lesions from the placebo group had mild-to-moderate staining (4/15 mild; 5/15 moderate).

Table 1. Morphometric Results

Group	Placebo (n = 15)	rPSGL-Ig (n = 15)
Luminal area (mm ²)	1.26 ± 0.32	$1.63 \pm 0.57^*$
IA (mm ²)	0.46 ± 0.45	$0.13 \pm 0.11^*$
IEL area (mm ²)	1.72 ± 0.48	1.77 ± 0.55
Fracture IEL length (mm)	0.86 ± 0.12	0.84 ± 0.11
Medial area (mm ²)	0.72 ± 0.21	0.83 ± 0.26
EEL area (mm ²)	2.44 ± 0.59	2.59 ± 0.67
IA/FL	0.52 ± 0.46	$0.16 \pm 0.13^*$

* $p < 0.05$.

EEL = external elastic lamina; IA = neointimal area; IEL = internal elastic lamina; rPSGL-Ig = recombinant P-selectin glycoprotein ligand-immunoglobulin.

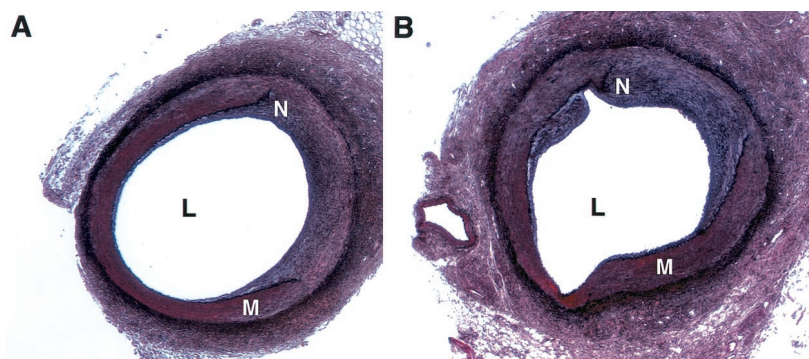

Figure 2. Photomicrographs of porcine coronary arteries 28 days after injury (Movat staining, 2.5 \times). **(A)** Representative light microscopy cross section of injured coronary artery from recombinant P-selectin glycoprotein ligand-immunoglobulin group, showing reduced neointimal hyperplasia with larger luminal area. **(B)** Representative light microscopy cross section of injured coronary artery from the placebo group, showing extensive neointimal hyperplasia with smaller luminal area. L = lumen, N = neointima, M = media.

DISCUSSION

We investigated the efficacy of rPSGL-Ig in reducing restenosis in a porcine coronary artery balloon injury model. The findings demonstrate that rPSGL-Ig, when used by a single preprocedural IV bolus, significantly reduces the extent of neointimal hyperplasia and results in increased luminal area. Therapy with rPSGL-Ig was also associated with reduced immunostaining for inflammatory markers and inflammatory cellular infiltration. The results of this study highlight the important role of inflammation in the pathogenesis of restenosis following percutaneous coronary recanalization in this experimental model.

In the past decade, extensive research has aimed at reducing restenosis after percutaneous revascularization procedures. Although the mechanism of restenosis remains incompletely defined, the role of inflammation and throm-

bosis induced by vessel injury has recently been recognized (12). These inflammatory reactions following percutaneous revascularization procedures are characterized by damage to endothelial, subendothelial structures, and medial regions, with rupture of the IEL followed by the recruitment of inflammatory cells. Inflammatory cells induce release of growth factors and cytokines, which are potent mitogens for SMC migration and proliferation, possibly leading to restenosis. It has been shown that TNF- α and interleukin-1 (IL-1) are actively involved in the process of inflammation and that neointimal formation is associated with increased endothelial and SMC fibronectin synthesis induced by TNF- α and IL-1 after an immune inflammatory reaction (13-16). All of these processes are mediated by adhesion molecules, including P-selectin, which is the initial stimulus to leukocyte recruitment to the endothelium.

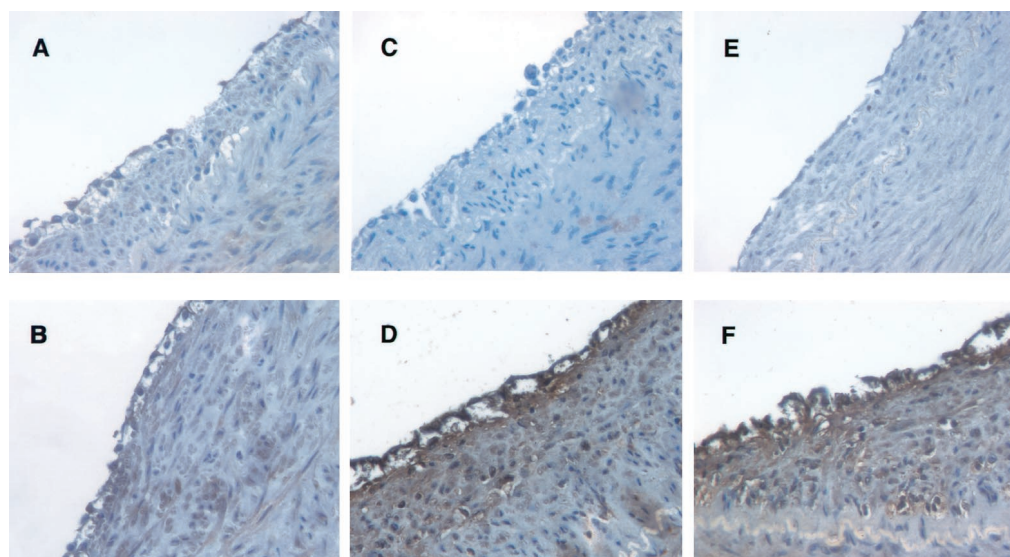

Figure 3. Immunohistochemical photomicrographs of porcine coronary arteries 28 days after injury (40 \times). Brown stain denotes presence of tumor necrosis factor- α (TNF- α), interleukin (IL)-1 β , and proliferating cell nuclear antigen (PCNA). **(A)** TNF- α immunostaining of injured coronary artery from recombinant P-selectin glycoprotein ligand-immunoglobulin (rPSGL-Ig) group. **(B)** TNF- α immunostaining of injured coronary artery from the placebo group. **(C)** IL-1 β immunostaining of injured coronary artery from rPSGL-Ig group. **(D)** IL-1 β immunostaining of injured coronary artery from the placebo group. **(E)** PCNA immunostaining of injured coronary artery from rPSGL-Ig group. **(F)** PCNA immunostaining of injured coronary artery from the placebo group.

The physiological ligand for P-selectin is PSGL-1, and it serves as the only high-affinity counter-receptor for P-selectin (17). It has been demonstrated that P-selectin expression on the endothelial surface is markedly upregulated following vessel injury and is associated with increased inflammatory cell adherence to coronary artery endothelium (18). Administration of a monoclonal antibody to P-selectin significantly attenuated inflammatory cell accumulation and endothelial dysfunction (18). Ikeda et al. (19) reported that treatment with sialyl Lewis^x-containing oligosaccharide (Sle^x-OS) suppressed P-selectin expression and inhibited the recruitment and accumulation of platelets and leukocytes on the damaged endothelium in a canine thrombosis model. This finding was supported by the study from Kumar et al. (20), which demonstrated that administration of rPSGL-Ig in a porcine thrombosis model leads to faster thrombolysis and reduced reocclusion, probably by preventing interaction of leukocytes with platelets and the injured arterial wall.

One explanation, therefore, for the findings of reduced neointimal hyperplasia in the current study is that rPSGL-Ig administration abolished the activation of inflammatory cells after vessel injury, thus decreasing the release of inflammatory cytokines. In our study, local tissue level of the inflammatory mediators TNF- α and IL-1 β as well as macrophage infiltration, were decreased by rPSGL-Ig treatment. Both TNF- α and IL-1 β appear to play a pivotal role in the development of vascular stenosis following vessel injury (21,22). It has been reported that neutralization of TNF- α activity in a rabbit model reduced the severity of coronary artery lesions, which was associated with less inflammation and decreased accumulation of fibronectin in the vessel wall (13).

The inflammatory response induced by percutaneous transluminal revascularization is characterized by disruption of endothelial and subendothelial structures. Dysfunctional coronary endothelial cells will exhibit decreased basal nitric oxide (NO) release and promote further adhesion of leukocytes through the CD11b/CD18 mechanism. The restoration of NO release through adenovirus-mediated NO synthase transfer and NO donors has been demonstrated to significantly reduce neointimal formation after vessel injury in different animal models (23-27). It has been shown that restored NO production inhibited cytokine-induced endothelial expression of vascular selectins, decreased adhesion, migration, and activation of inflammatory cells, and reduced vascular SMC migration and proliferation (27-32). rPSGL-Ig has been shown to preserve the morphological integrity and function of the endothelium through the inhibition of leukocyte-endothelial cell interaction (33), thus potentially maintaining NO release. Gries et al. (34) recently reported that NO inhibits P-selectin expression and platelet aggregation both *in vitro* and *in vivo*. Thus, reduced neointimal formation found in the rPSGL-Ig group of the current study may relate in part to preserved endothelial integrity due to antagonism of P-selectin and maintained

NO release. This mechanism is supported by recent kidney ischemia/reperfusion injury studies by Takada et al. (35,36). In these studies, a P-selectin inhibition-mediated decrease in leukocyte accumulation of reperfused ischemic rat kidneys resulted in a reduction of inflammatory cytokine message and in suppression of the elevated endothelin message found in nontreated control animals.

Study limitations. This study has several limitations. First, the most appropriate control for rPSGL-Ig is somewhat problematic. The "ideal" control would be a nonactive (nonfucosylated) chimera. This reagent has proven to be very difficult to produce because the activity of the "control" material is quite variable from batch to batch, with some batches as active as the rPSGL-Ig. The sponsor is unable to produce sufficient quantities of inactive reagent for large animal studies. Moreover, studies with the low-activity form of rPSGL-Ig have demonstrated results similar to those with saline control (33,37-39). A IgG1 isotype control would be even less suitable because it would not reflect the mutations in the rPSGL-Ig chimera that prevent it from binding the Fc receptor or fixing complement, nor would it represent the rPSGL portion of the molecule. Therefore, we believe that the overall interpretation of the data and the value of our observations are not severely limited by the use of the saline control group.

Second, we did not directly assess the effect of rPSGL-Ig in the injured vessel segments. However, other investigators have demonstrated (8) that P-selectin was upregulated in rat carotid arteries after balloon injury. Third, we observed abundant PCNA staining in control vessels 28 days after injury, whereas some prior studies have suggested that cellular proliferation is no longer apparent 14 days after injury. The explanation for this variation between ours and others is unknown, but we did use appropriate positive and negative controls for PCNA staining, and the results were reproducible in our laboratory.

Fourth, another limitation of this study was the use of injury to a normal porcine coronary artery rather than balloon dilation of a pre-existing coronary lesion, which more accurately resembles the human scenario with regard to the coronary disease process of inflammatory cell infiltration and cytokine expression. However, it should be noted that the post-injury response of this model did result in both infiltration of inflammatory cells and cytokine expression with distinct histopathological similarities to human restenosis, including a prominent inflammatory and cytokine response. The extrapolation of the findings of a restenotic study from any animal models should be made with caution because no single model has yet been shown to reliably predict restenosis in humans. Animals studies may, however, help to further the understanding of the pathophysiology of the human disease process.

Conclusions. Antagonism of P-selectin using rPSGL-Ig decreases the intimal hyperplasia and results in increased vessel luminal diameter after balloon injury in the porcine coronary model. The findings of this study suggest a pivotal

role of P-selectin-mediated inflammation in the pathogenesis of restenosis.

Acknowledgment

This study was supported by a grant from Wyeth/Genetics Institute.

Reprint requests and correspondence: Dr. A. Michael Lincoff, Cardiology Department, The Cleveland Clinic Foundation, 9500 Euclid Ave., F25, Cleveland, Ohio 44195. E-mail: lincoffa@ccf.org.

REFERENCES

- Valente AJ, Rozek MM, Sprague EA, Schwartz CJ. Mechanisms in intimal monocyte-macrophage recruitment: a special role of monocyte chemotactic protein-1. *Circulation* 1992;86 Suppl III:III20-5.
- Ross R. The pathogenesis of atherosclerosis: a perspective for the 1990s. *Nature* 1993;362:801-9.
- Forrester JS, Fishbein M, Helfant R, Fagin J. A paradigm for restenosis based on cell biology: clues for the development of new preventive therapies. *J Am Coll Cardiol* 1991;17:758-69.
- Clausell N, de Lima VC, Molossi S, et al. Expression of tumour necrosis factor- α and accumulation of fibronectin in coronary artery restenotic lesions retrieved by atherectomy. *Br Heart J* 1995;73:534-9.
- Ross R. Atherosclerosis: an inflammatory disease. *N Engl J Med* 1999;340:115-26.
- Hayashi S, Watanabe N, Nakazawa K, et al. Roles of P-selectin in inflammation, neointimal formation, and vascular remodeling in balloon-injured rat carotid arteries. *Circulation* 2000;102:1710-7.
- Bienvenu JG, Tanguay JF, Theoret JF, Kumar A, Schaub RG, Merhi Y. Effect of a recombinant soluble P-selectin glycoprotein ligand-1 chimera on restenosis following arterial injury by repeat angioplasty in pigs (abstr). *J Am Coll Cardiol* 2000;35:16A.
- Kumar A, Hoover JL, Simmons CA, Linder V, Shebuski RJ. Remodeling and neointimal formation in the carotid artery of normal and P-selectin-deficient mice. *Circulation* 1997;96:4333-42.
- Wang K, Zhou XR, Zhou ZM, Forudi F, Lincoff AM. Recombinant soluble glycoprotein ligand-1 attenuates P-selectin-mediated inflammation and reperfusion injury in the canine model (abstr). *Circulation* 1999;100 Suppl 1:1-614.
- Sako D, Chang XJ, Barone KM, et al. Expression cloning of a functional glycoprotein ligand for P-selectin. *Cell* 1993;75:1179-86.
- Sako D, Comess KM, Barone KM, Camphausen RT, Cumming DA. A sulfated peptide segment at the amino terminus of PSGL-1 critical for P-selectin binding. *Cell* 1995;83:323-31.
- Merhi Y, Provost P, Chauvet P, et al. Selectin blockade reduces neutrophil interaction with platelets at the site of deep arterial injury by angioplasty in pigs. *Arterioscler Thromb Vasc Biol* 1999;19:372-7.
- Clausell N, Molossi S, Sett S, Rabinovitch M. In vivo blockade of tumor necrosis factor- α in cholesterol-fed rabbits following cardiac transplant inhibits acute coronary artery neointimal formation. *Circulation* 1994;89:2768-79.
- Molossi S, Clausell N, Rabinovitch M. Reciprocal induction of tumor necrosis factor- α and interleukin-1 β activity mediates fibronectin synthesis in coronary artery smooth muscle cells. *J Cell Physiol* 1995;163:19-29.
- Molossi S, Elices M, Rabinovitch M. Blockade of interleukin-1 β -induced fibronectin/lymphocyte interaction in vitro inhibits lymphocyte transendothelial migration. *FASEB J* 1994;8:A10-8.
- Le J, Vilcek J. Tumor necrosis factor and interleukin 1: cytokines with overlapping biological activities. *Lab Invest* 1987;56:234-56.
- Sako D, Comess KM, Barone KM, Camphausen RT, Cumming DA. A sulfated peptide segment at the amino terminus of PSGL-1 critical for P-selectin binding. *Cell* 1995;83:323-31.
- Weyrich AS, Ma XL, Lefer DJ, Albertine KH, Lefer AM. In vivo neutralization of P-selectin protects feline heart and endothelium in myocardium ischemia and reperfusion injury. *J Clin Invest* 1993;91:2620-9.
- Ikeda H, Ueyama T, Murohara T, et al. Adhesive interaction between P-selectin and sialyl Lewis^x plays an important role in recurrent coronary arterial thrombosis in dogs. *Arterioscler Thromb Vasc Biol* 1999;19:1083-90.
- Kumar A, Villani MP, Patel UK, Keith JC Jr., Schaub RG. Recombinant soluble form of PSGL-1 accelerates thrombolysis and prevents reocclusion in a porcine model. *Circulation* 1999;99:1363-9.
- Libby P, Hansson G. Involvement of the immune system in human atherogenesis: current knowledge and unanswered questions. *Lab Invest* 1991;64:5-15.
- Jaattela M. Biologic activities and mechanisms of action of tumour necrosis factor- α /cachectin. *Lab Invest* 1991;64:724-42.
- von der Leyen HE, Gibbons GH, Morishita R, et al. Gene therapy inhibiting neointimal vascular lesion: in vivo transfer of endothelial cell nitric oxide synthase gene. *Proc Natl Acad Sci U S A* 1995;92:1137-41.
- Sheats LL II, Kibbe MR, Murdock AD, et al. Efficient inhibition of intimal hyperplasia by adenovirus-mediated inducible nitric oxide synthase gene transfer to rats and pigs in vivo. *J Am Coll Surg* 1998;187:295-306.
- Janssens S, Flaherty D, Nong Z, et al. Human endothelial nitric oxide synthase gene transfer inhibits vascular smooth muscle cell proliferation and neointimal formation after balloon injury in rats. *Circulation* 1998;97:1274-81.
- Varenne O, Pislaru S, Gillijns H, et al. Local adenovirus-mediated transfer of human endothelial nitric oxide synthase reduces luminal narrowing after coronary angioplasty in pigs. *Circulation* 1998;98:919-26.
- Sarkar R, Meinberg EG, Stanley JC, Gordon D, Webb RC. Nitric oxide reversibly inhibits the migration of cultured vascular smooth muscle cells. *Circ Res* 1996;78:225-30.
- Qian HS, Neplioueva V, Shetty GA, Channon KM, George SE. Nitric oxide synthase gene therapy rapidly reduces adhesion molecule expression and inflammatory cell infiltration in carotid arteries of cholesterol-fed rabbits. *Circulation* 1999;99:2979-82.
- De Caterina R, Libby P, Peng H-B, et al. Nitric oxide decreases cytokine-induced endothelial activation: nitric oxide selectively reduces endothelial expression of adhesion molecules and proinflammatory cytokines. *J Clin Invest* 1995;96:60-8.
- Zeihner AM, Fisslthaler B, Schray-Utz B, Busse R. Nitric oxide modulates the expression of monocyte chemoattractant protein-1 in cultured human endothelial cells. *Circ Res* 1995;76:980-6.
- Garg UC, Hassid A. Nitric oxide-generating vasodilators and 8-bromo-cyclic guanosine monophosphate inhibit mitogenesis and proliferation of cultured rat vascular smooth muscle cells. *J Clin Invest* 1989;83:1774-7.
- Bath PM. The effect of nitric oxide-donating vasodilators on monocyte chemotaxis and intracellular cGMP concentration in vitro. *Eur J Clin Pharmacol* 1993;45:53-8.
- Hayward R, Campbell B, Shin YK, Scalia R, Lefer AM. Recombinant soluble P-selectin glycoprotein ligand-1 protects against myocardial ischemic reperfusion injury in cats. *Cardiovasc Res* 1999;41:65-76.
- Gries A, Bode C, Peter K, et al. Inhaled nitric oxide inhibits human platelet aggregation, P-selectin expression, and fibrinogen binding in vitro and in vivo. *Circulation* 1998;97:1481-7.
- Takada M, Nadeau KC, Shaw GD, Tilney NL. Prevention of late renal changes after initial ischemic/reperfusion injury by blocking early selectin binding. *Transplantation* 1997;11:1520-5.
- Takada M, Nadeau KC, Shaw GD, Marquette KA, Tilney NL. The cytokine-adhesion molecule cascade in ischemia/reperfusion injury of the rat kidney. Inhibition by a soluble P-selectin ligand. *J Clin Invest* 1997;99:2682-90.
- Lefer AM, Campbell B, Scalia R, Lefer DJ. Synergism between platelets and neutrophils in provoking cardiac dysfunction after ischemia and reperfusion. Role of selectins. *Circulation* 1998;98:1322-8.
- Wakefield TW, Strieter RM, Schaub R, et al. Venous thrombosis prophylaxis by inflammatory inhibition without anticoagulation therapy. *J Vasc Surg* 2000;31:309-24.
- Scalia R, Hayward R, Armstead VE, Minchenko AG, Lefer AM. Effect of recombinant soluble P-selectin glycoprotein ligand-1 on leukocyte-endothelium interaction in vivo. Role in rat traumatic shock. *Circ Res* 1999;84:93-102.