

## CASE REPORT

# Dissecting cellulitis (DSC) after interferon beta-1a treatment and scalp trauma

Jeff Donovan, MD, PhD, FRCPC  
Toronto, Ontario, Canada

**Key words:** alopecia; cicatricial; dissecting cellulitis; interferon; trauma.

**D**issecting cellulitis (DSC) is a chronic inflammatory disease of hair follicles. Affected patients develop painful scalp nodules and sinus tracts. Although the precise cause is unknown, it is proposed that collapse of the hair follicle wall secondary to defective follicular support plays a role not only in DSC but also in conditions that make up the so-called follicular occlusion tetrad: DSC, hidradenitis suppurativa (HS), acne conglobata, and pilonidal cysts.<sup>1</sup>

Altered innate and adaptive immune responses may also be involved in the pathogenesis of DSC and HS.<sup>2</sup> In HS, increased levels of tumor necrosis factor (TNF)- $\alpha$ , interleukin (IL)-10, IL-1 $\beta$ , and IL-17a have been documented. Treatments that inhibit the action of TNF- $\alpha$ , such as infliximab and adalimumab, are helpful for many patients with DSC and HS.<sup>3-5</sup> How other immune mediators affect these diseases is not well understood.

Here we present a case of DSC developing at site of trauma in a patient receiving interferon beta-1a therapy for multiple sclerosis. This case provides further insight into the possible pathogenesis of DSC.

## CASE REPORT

A 25-year-old man of Middle Eastern descent presented with a 7-month history of scalp nodules, abscesses, and sinus tracts with purulent discharge. Affected areas were predominantly left-sided and the area of involvement had slowly increased in size over time (Fig 1). Biopsy specimen confirmed the diagnosis of DSC.

Further history revealed that the scalp papules and papulonodules first developed at the site of a previous traumatic injury to the scalp. The patient

### Abbreviations used:

DSC: dissecting cellulitis  
HS: hidradenitis suppurativa  
IFN: interferon  
IL: interleukin  
TNF: tumor necrosis factor



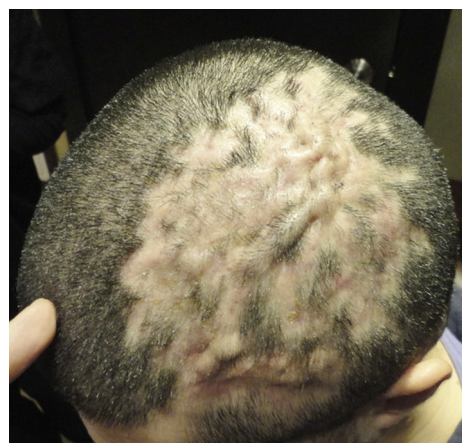

**Fig 1.** Dissecting cellulitis at the site of previous scalp injury in a patient receiving interferon beta-1a treatment.

was in a car accident 7 years prior and at that time required scalp stitches. The area, however, healed completely with no residual pain, itching, redness, discharge, or obvious hair loss. Medical history included a 3-year history of multiple sclerosis. Interferon beta-1a (Rebif, EMD Serono, Mississauga, ON) subcutaneous injections were started 6 months before the development of DSC. The patient was also a smoker.

Scalp swabs were negative for bacteria. The patient partially responded to treatment with

From the University of Toronto Hair Clinic, Women's College Hospital, and Cleveland Clinic Canada.

Funding sources: None.

Conflicts of interest: None declared.

Correspondence to: Jeff Donovan, MD, PhD, FRCPC, University of Toronto Hair Clinic, Women's College Hospital, 76 Grenville St, Toronto, Ontario, Canada M5S 1B1. E-mail: [jeffrey.donovan@utoronto.ca](mailto:jeffrey.donovan@utoronto.ca).

JAAD Case Reports 2015;1:303-4.

2352-5126

© 2015 by the American Academy of Dermatology, Inc. Published by Elsevier, Inc. This is an open access article under the CC BY-NC-ND license (<http://creativecommons.org/licenses/by-nc-nd/4.0/>).

<http://dx.doi.org/10.1016/j.jidcr.2015.07.003>

isotretinoin 1 mg/kg. Further reduction and flattening of the lesions was achieved with an 8-week tapering course of prednisone (40 mg to 0 mg, reducing 5 mg per week) and cephalexin.

## DISCUSSION

DSC is an uncommon suppurative scarring alopecia that typically affects young men. Although the precise pathogenesis of DSC is unknown, it is hypothesized to be related to follicular occlusion, secondary infection, and deep-seated inflammation. Of all the cytokines and chemokines studied in HS and DSC, the best understood role is for TNF- $\alpha$ ; TNF-inhibitory medications are helpful in both DSC and HS.<sup>3,4</sup>

The short duration between initiation of interferon beta-1a therapy and the development of DSC supports a possible association. Interferon (IFN) beta plays an important role in the innate immune system. It functions as a counter-regulatory cytokine and opposes the production of proinflammatory cytokines. For example, IFN beta inhibits TNF- $\alpha$  secretion and this would likely be beneficial to inhibit the development or progression of DSC. However, IFN also enhances IL-10 production, which would theoretically be detrimental and promote development of DSC-type lesions.<sup>5</sup> IFN may also impair neutrophils, which would be significant given that impaired neutrophilic function may be contributory to the pathogenesis.<sup>6</sup> There have been anecdotal reports submitted to the US Food and Drug Administration of HS-type conditions developing in patients using various types of interferon beta-1a therapy<sup>7,8</sup>; however the strength of these associations is not clear, nor are the precise details of each of the cases. DSC has not been previously reported with interferon beta-1a therapy to our knowledge.

Further study is needed to determine if alterations in the immune system induced by interferon beta-1a are associated with follicular occlusion in predisposed patients. It appears that the specific immune system changes that occur in patients with multiple sclerosis are not commonly associated with the entities of the follicular occlusion tetrad. To the author's knowledge, DSC has not been reported with MS. However, HS has been reported in association with multiple sclerosis in 1 report.<sup>9</sup>

The development of DSC precisely at the site of the patient's traumatic injury suggests a role for trauma. However, the role of trauma in the

pathogenesis of DSC is unknown. It appears, at least for HS, that reducing trauma is important in preventing new lesions. For the other entities in the follicular occlusion tetrad, trauma does not appear to be a major mechanism in the pathogenesis of these conditions.

The patient's smoking may also play a role in his susceptibility to DSC. Nicotine may inhibit normal glandular duct secretion and promote epithelial hyperplasia and is hypothesized to play a role in DSC and HS.<sup>10</sup>

Taken together, it is possible that interplay between interferon beta-1a therapy and smoking on a background of multiple sclerosis favored the development of DSC at the site of trauma. As we gain more experience with the use of interferon beta-1a, it will be important to evaluate if any of the entities that comprise the follicular occlusion tetrad become increasingly reported.

## REFERENCES

1. Danby FW, Jemec GB, Marsch WCh, von Laffert M. Preliminary findings suggest hidradenitis suppurativa may be due to defective follicular support. *Br J Dermatol*. 2013;168:1034-1039.
2. Giamarellos-Bourboulis EJ. Altered innate and adaptive immune responses in patients with hidradenitis suppurativa. *Br J Dermatol*. 2007;156:51-56.
3. Sukhatme SV, Lenzy YM, Gottlieb AB. Refractory dissecting cellulitis of the scalp treated with adalimumab. *J Drugs Dermatol*. 2008;7:981-983.
4. Wollina U, Gemmeke A, Koch A. Dissecting cellulitis of the scalp responding to intravenous tumor necrosis factor- $\alpha$  antagonist. *J Clin Aesthet Dermatol*. 2012;5:36-39.
5. van der Zee HH, de Ruiter L, van den Broecke DG, Dik WA, Laman JD, Prens EP. Elevated levels of tumor necrosis factor (TNF)- $\alpha$ , interleukin (IL)-1 $\beta$  and IL-10 in hidradenitis suppurativa skin: a rationale for targeting TNF- $\alpha$ , and IL-1 $\beta$ . *Br J Dermatol*. 2011;164:1292-1298.
6. Lapins J, Asman B, Gustafsson A, Bergström K, Emtestam L. Neutrophil-related host response in hidradenitis suppurativa: a pilot study in patients with inactive disease. *Acta Derm Venereol*. 2001;81:96-99.
7. Study of possible correlation between hidradenitis and rebif. Available at: <http://factmed.com/study-REBIF-causing-HIDRADENITIS.php>. Accessed January 7, 2015.
8. Study of possible correlation between hidradenitis and avonex. Available at: <http://factmed.com/study-AVONEX-causing-HIDRADENITIS.php>. Accessed January 7, 2015.
9. Pironi D, Caruso F, Panarese A, et al. Chronic hidradenitis suppurativa in the inguinal, perineal and scrotal regions. A case report and review of the literature. *Ann Ital Chir*. 2010;81:465-470.
10. Hana A, Bookin D, Henrich C, et al. Functional significance of non-neuronal acetylcholine in skin epithelia. *Life Sci*. 2007;30(80):2214-2220.