

# Mutations of the Selenoprotein N Gene, Which Is Implicated in Rigid Spine Muscular Dystrophy, Cause the Classical Phenotype of Multiminicore Disease: Reassessing the Nosology of Early-Onset Myopathies

Ana Ferreira,<sup>1</sup> Susana Quijano-Roy,<sup>3</sup> Claire Pichereau,<sup>2</sup> Behzad Moghadaszadeh,<sup>1</sup> Nathalie Goemans,<sup>4</sup> Carsten Bönnemann,<sup>5,6</sup> Heinz Jungbluth,<sup>7</sup> Volker Straub,<sup>8</sup> Marcello Villanova,<sup>9</sup> Jean-Paul Leroy,<sup>10</sup> Norma B. Romero,<sup>1</sup> Jean-Jacques Martin,<sup>11,12</sup> Francesco Muntoni,<sup>7</sup> Thomas Voit,<sup>8</sup> Brigitte Estournet,<sup>3</sup> Pascale Richard,<sup>2</sup> Michel Fardeau,<sup>1</sup> and Pascale Guicheney<sup>1</sup>

<sup>1</sup>INSERM U523, Institut de Myologie, Institut Fédératif de Recherche 14 (Cœur, Muscle et Vaisseaux), and <sup>2</sup>Service de Biochimie B, Groupe Hospitalier Pitié-Salpêtrière, Paris; <sup>3</sup>Service de Neuropédiatrie et Réanimation Infantile, Hôpital R. Poincaré, Garches, France; <sup>4</sup>Department of Paediatrics, University Hospital Gasthuisberg, Leuven, Belgium; <sup>5</sup>The Children's Hospital of Philadelphia, Philadelphia; <sup>6</sup>Kinderklinik and Poliklinik, Georg August Universität Göttingen, Göttingen, Germany; <sup>7</sup>Department of Paediatrics and Neonatal Medicine, Hammersmith Hospital, Imperial College Faculty of Medicine, University of London, London; <sup>8</sup>Department of Pediatrics, University of Essen, Essen, Germany; <sup>9</sup>Institute of Neurological Sciences, University of Siena, Siena, Italy; <sup>10</sup>Service d'Anatomie Pathologique, Centre Hospitalier Universitaire Brest, Brest, France; <sup>11</sup>Laboratory of Neuropathology, Born-Bunge Foundation, Antwerp, and <sup>12</sup>Department of Neurology, University Hospital Antwerp, Edegem, Belgium

Multiminicore disease (MmD) is an autosomal recessive congenital myopathy characterized by the presence of multiple, short core lesions (known as “minicores”) in most muscle fibers. MmD is a clinically heterogeneous condition, in which four subgroups have been distinguished. Homozygous *RYR1* mutations have been recently identified in the moderate form of MmD with hand involvement. The genes responsible for the three other forms (including the most prevalent phenotype, termed the “classical” phenotype) remained, so far, unknown. To further characterize the genetic basis of MmD, we analyzed a series of 62 patients through a combined positional/candidate-gene approach. On the basis of clinical and morphological data, we suspected a relationship between classical MmD and the selenoprotein N gene (*SEPN1*), which is located on chromosome 1p36 (*RSMD1* locus) and is responsible for the congenital muscular dystrophy with rigid spine syndrome (RSMD). A genomewide screening, followed by the analysis of 1p36 microsatellite markers in 27 informative families with MmD, demonstrated linkage to *RSMD1* in eight families. All showed an axial myopathy with scoliosis and respiratory failure, consistent with the most severe end of the classical MmD spectrum; spinal rigidity was evident in some, but not all, patients. We excluded linkage to *RSMD1* in 19 families with MmD, including 9 with classical MmD. Screening of *SEPN1* in the 8 families that showed linkage and in 14 patients with classical sporadic disease disclosed 9 mutations affecting 17 patients (12 families); 6 were novel mutations, and 3 had been described in patients with RSMD. Analysis of three deltoid biopsy specimens from patients with typical RSMD revealed a wide myopathological variability, ranging from a dystrophic to a congenital myopathy pattern. A variable proportion of minicores was found in all the samples. The present study represents the first identification of a gene responsible for classical MmD, demonstrates its genetic heterogeneity, and reassesses the nosological boundaries between MmD and RSMD.

## Introduction

MmD is an early-onset, autosomal recessive congenital myopathy characterized by the presence of multiple,

poorly circumscribed, short areas of sarcomere disorganization and mitochondria depletion (areas that are termed “minicores”) in most muscle fibers (Engel et al. 1971). Typically, no dystrophic signs, such as muscle fiber necrosis or regeneration or significant endomysial fibrosis, are present in MmD. The most common clinical presentations are neonatal hypotonia, delayed motor development, and generalized muscle weakness and amyotrophy, which may progress slowly or remain stable. Nevertheless, MmD is a clinically heterogeneous condition in which four subgroups have been distinguished (Ferreiro et al. 2000; Jungbluth et al. 2000; Ferreiro and

Received May 2, 2002; accepted for publication June 25, 2002; electronically published August 21, 2002.

Address for correspondence and reprints: Dr. Ana Ferreira, INSERM U523, Institut de Myologie, Groupe Hospitalier Pitié-Salpêtrière, 47 Boulevard de l'Hôpital, 75651 Paris, France. E-mail: a.ferreiro@myologie.chups.jussieu.fr

© 2002 by The American Society of Human Genetics. All rights reserved. 0002-9297/2002/7104-0005\$15.00

Fardeau 2002). The phenotype of the classical form, which is the most prevalent, is characterized by the predominance of axial muscle weakness that leads, in two-thirds of patients, to the development of severe, life-threatening respiratory insufficiency and scoliosis. The moderate form of MmD with hand involvement consists of generalized muscle weakness that affects predominantly the pelvic girdle, and includes hand weakness, amyotrophy, and hyperlaxity; scoliosis and respiratory involvement are mild or absent (Ferreiro et al. 2002). Of the two other forms of the disease, one is characterized by a clinical picture similar to that of the classical form but includes ophthalmoplegia (MIM 255320) (Jungbluth et al. 2000), and the second is characterized by antenatal onset with arthrogryposis (Ferreiro et al. 2000). Because of this wide clinical spectrum, genetic heterogeneity of MmD was long suspected, and it has been recently proved by the identification of homozygous mutations of the skeletal muscle ryanodine receptor gene (*RYR1* [MIM 180901]), which are responsible for the moderate form with hand involvement (Ferreiro et al. 2002). The genetic basis of the three remaining MmD forms was, so far, unknown.

We describe here the identification, in 17 patients with classical MmD, of nine different mutations in the selenoprotein N gene (*SEPN1* [MIM 606210]), the gene recently recognized as responsible for congenital muscular dystrophy with rigid spine (RSMD [MIM #602771]) (Moghadasszadeh et al. 2001). Interestingly, three of these mutations are identical to those described elsewhere in patients with RSMD; six of them, including a mutation of the first base in the translation start codon ATG (1A→G), are novel changes. Linkage of MmD to the *RSMD1* locus was excluded in 19 informative families with MmD, including 9 with the classical form of the disease; this observation demonstrates the existence of genetic heterogeneity, even within the classical group. The present report is the first description of a gene responsible for the classical MmD phenotype, and it indicates the need to reassess the nosological boundaries between MmD and RSMD, which, until now, have been considered two distinct entities.

## Subjects and Methods

### Patients

Sixty-two patients with MmD, who belonged to 41 families, were included in this study; 27 families were informative, and, of these, 14 were thought to include consanguineous parents (consanguinity documented in 12 and possible in 2), and 13 included  $\geq 2$  affected children. This informative group comprised 48 patients with an initial diagnosis of classical (16 families), ophthalmoplegia (2 families), arthrogryposis-kyphosis (2 fami-

lies), or atypical (7 families) MmD. Each of the remaining 14 families included a single patient with classical MmD. All parents appeared to be normal during clinical examination. Families F2, F6, F10, and F11 have been described elsewhere (as families F6, F13, F5, and F2, respectively, in the publication by Ferreiro et al. [2000]).

In all patients, the diagnosis of MmD was established after analysis, by light and electron microscopy, of a muscle biopsy specimen from at least one patient per family. Our selection criteria have been described in detail elsewhere (Ferreiro et al. 2002). They included a clinical picture highly suggestive of a congenital myopathy, evidence of autosomal recessive transmission, and the presence of multiple minicores in both type 1 and type 2 muscle fibers as the main morphological abnormality. The presence of any morphological sign of muscular dystrophy, such as a necrosis-regeneration pattern or significant endomysial fibrosis, was an exclusionary criterion. The typical myopathological features of MmD are shown in figure 1.

Clinical evaluation, muscle biopsies, and drawing of blood samples were performed after written informed consent was obtained, in accordance with the protocol approved by the local ethics committees.

### Morphological Methods

Specimens obtained during open muscle biopsies were immediately frozen or fixed and were processed for light microscopy and ultrastructural studies as described elsewhere (Ferreiro et al. 2000).

### Genotyping

Genomic DNA was extracted from blood samples or lymphoblastoid cell lines, using standard procedures. A whole-genome screening was performed in 13 informative families, using a 400-microsatellite marker set (Applied Biosystems) with an average spacing of 10 cM. These fluorescently labeled markers were coamplified (an average of four markers per reaction) in a total reaction volume of 10  $\mu$ l, using *Taq*Gold polymerase (0.4 U) (Perkin-Elmer) and the GeneAmp 9700 PCR system (Applied Biosystems). After automated purification, the PCR products were separated using a MegaBace 1000 sequencer (Amersham Biosciences), and the allele values were defined using MegaBace Collection software and Genetic Profiler software, v. 1.1 (Amersham Biosciences).

Additional polymorphic markers were used for fine mapping of potential loci. Markers D1S3766, D1S3767, D1S2885, D1S3768, and D1S3769 (Moghadasszadeh et al. 1998) were amplified using forward primers labeled with 6-FAM, HEX, or NED fluorochromes and were placed on gels in an ABI 377 automated sequencer (Applied Biosystems). Results were analyzed using GENOTYPER software, v. 2.0 (Applied Biosystems).



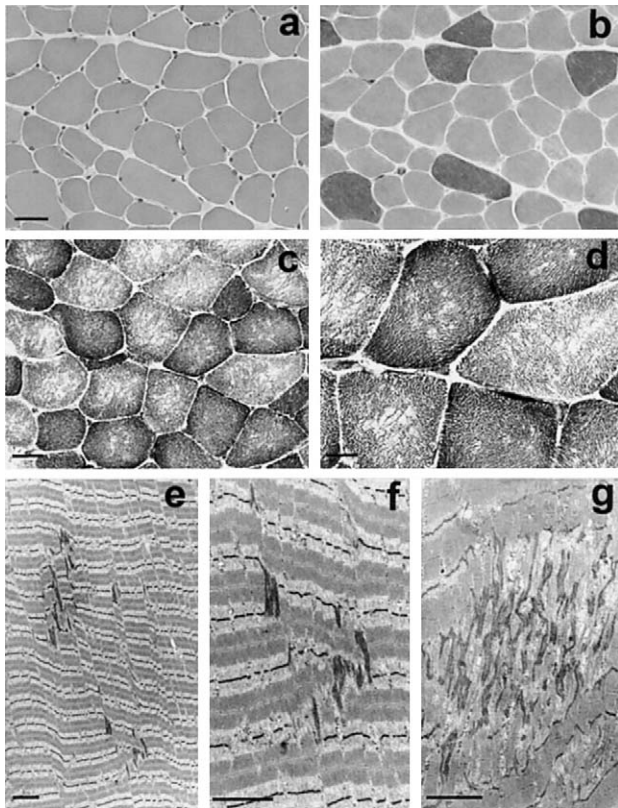

**Figure 1** Histochemical and ultrastructural features of MmD. *a-d*, Serial transverse cryostat sections. *a* and *b*, Patient 16 at 5 years of age, left deltoid, stained with hematoxylin-eosin (HE) (*a*) and myosin adenosine triphosphatase, pH 9.4 (*b*). Note variability of fiber size and predominance of type 1 (lighter) fibers. Although all the type 2 fibers show large diameters, both large and small type 1 fibers are observed, which produces a smaller mean diameter (“type 1 relative hypotrophy”). *c* and *d*, Patient 2 at 14 years of age, right deltoid; nicotinamide adenine dinucleotide-tetrazolium reductase (NADH-TR) (*c*) and succinate dehydrogenase (*d*). Multiple focal areas lacking oxidative activity are present in most type 1 (darker) and type 2 fibers. As shown here in two different biopsy specimens, there was no significant increase in endomysial connective tissue. *e-g*, Longitudinal electron micrograph sections from patients 8 (*e*, *f*) and 16 (*g*); left quadriceps and left deltoid at 23 and 5 years of age, respectively. *e* and *f*, Mild, early-stage minicore lesions; the sarcomeres appear out of register, Z-line streaming is limited to one sarcomere in length and 3–4 myofibrils in width, and the longitudinal myofilament array is still recognizable. *g*, Electron-dense material of Z-line origin, forming irregular zones, with severe focal disorganization of the myofibrillar structure. Bar = 40  $\mu$ m in *a* and *b*, 25  $\mu$ m in *c*, 12.5  $\mu$ m in *d*, and 2.5  $\mu$ m in *e-g*.

### Linkage Analysis

Linkage analysis was performed using the LINKAGE package, v. 5.2, under the assumptions of autosomal recessive inheritance, an equal recombination frequency for female and male subjects, a disease-gene frequency of 0.0001, one liability class, and a penetrance of 0.95. Two-point LOD scores were calculated for equal allele

frequencies, using the MLINK program. Results were analyzed globally, family by family, and by groups of families with the same phenotype. Haplotypes were constructed under the assumption of the minimum number of recombinations.

### SEPN1 Screening

All 13 *SEPN1* exons and the selenocysteine insertion sequence (SECIS) element, a secondary structure located in the 3' UTR of the transcript that allows selenocysteine incorporation at a UGA codon (Moghadaszadeh et al. 2001), were screened for mutations by PCR-SSCP and sequencing, using primers defined to amplify each exon and exon/intron boundary (Moghadaszadeh et al. 2001). We used the touchdown PCR method, with annealing temperature decreasing from 70°C to 60°C in the first 10 cycles and being fixed at 60°C in the final 20 cycles, except for exon 3 and SECIS, for which the touchdown 60°C–50°C method was used. All PCRs were performed using Platinum *Taq* polymerase (Gibco BRL/Life Technology), except for exon 1, which required the GC-rich PCR system kit (Roche) for amplification. SSCP analyses were performed on 10% acrylamide/bisacrylamide 37.5:1 gels at 7°C and 25°C. PCR products were sequenced on an ABI 3100 automated sequencer, using a BigDye terminator kit (Applied Biosystems).

Exons 5, 7, 8, 10, and 11 were analyzed by denaturing high-performance liquid chromatography (DHPLC) in 200 control chromosomes, as described elsewhere (Xiao et al. 2001).

### Results

#### Identification of a Potential Linkage to Chromosome 1p36

A genomewide screening was undertaken in 13 informative families with classical MmD. Linkage to the locus on chromosome 19q13.1 that contains the *RYR1* gene, which was recently identified as responsible for the moderate form of MmD with hand involvement, was excluded in all the families. We found multiple markers potentially linked to the disease in this set of families, but none of them gave a cumulative LOD score >3.

We then chose a combined positional/candidate-gene approach. A possible relationship between classical MmD and RSMD linked to chromosome 1p36 (*RSMD1* locus) was suspected on the basis of the following data: both patients with RSMD and patients with classical MmD share a predominantly axial myopathy, with particular involvement of the respiratory function; four of the patients in our series, two of them siblings (F10), showed spinal rigidity (Ferreiro et al. 2000); the endomysial fibrosis seen in the biopsy specimens of most of the patients with RSMD is very mild, with a general absence

of necrosis and regeneration. Marker D1S234, which had been included in the genome screening and is contiguous to *RSMD1*, was analyzed family by family, because of the suspicion of genetic heterogeneity. We found a potential linkage of this marker to the disease in 5 of the 13 families, including family F10, with a cumulative LOD score of 2.3 at recombination fraction ( $\theta$ ) = 0.0.

We then analyzed contiguous microsatellite markers defining the *RSMD1* locus in all 27 informative families in our series. We confirmed linkage to these markers in a total of eight families, including seven with classical MmD and one that showed some atypical findings. The maximum cumulative LOD score in the linked subgroup was 5.55 for D1S3769 at  $\theta$  = 0.0 (table 1).

Linkage to 1p36 was excluded in the remaining 19 families, including 9 classical ones, all the families presenting with arthrogryposis (2 families) or definite ophthalmoplegia (2 families), and 6 of the 7 families showing atypical features, such as congenital ptosis, swallowing problems, or later onset of the disease.

#### Identification of *SEPN1* Mutations

The coding sequence and the SECIS element (Moghadaszadeh et al. 2001) of the *SEPN1* gene were analyzed in the eight families showing linkage to 1p36 and in 14 additional patients with classical, sporadic disease. We identified nine different significant sequence alterations in 17 patients belonging to 12 families. The geographic origin of these families is summarized in table 2, and their clinical phenotype is summarized in table 3. We failed to find any mutation in one of the eight families with potential linkage to *RSMD1*.

The identified *SEPN1* mutations are distributed throughout the entire gene (table 2). Surprisingly, a homozygous mutation of the start codon (1A→G), which changed the initiator methionine codon to a valine codon, was identified in three unrelated families of Italian, Belgian, and German origin (F2, F3, and F4, respectively), thus representing the most frequent mutation in this series.

A homozygous insertion/duplication of 10 bp in exon 1, which was described elsewhere in North African patients with RSMD (Moghadaszadeh et al. 2001), was identified in a German consanguineous family (F1). We found a novel insertion of 1 bp in exon 5 (713-714insA) in two unrelated French patients, one of them homozygous and the other compound heterozygous. These insertions cause a frameshift at Q8 and N238, respectively, and thus, theoretically, should lead to a truncated protein.

We identified six missense mutations in 11 patients. Two of them (1397G→A and 878A→G), which were described elsewhere in homozygous patients with RSMD (Moghadaszadeh et al. 2001), were found in the hetero-

**Table 1**

**Pairwise Cumulative LOD Scores for Linkage between the Disease Phenotype and Markers on Chromosome 1p36 in the Eight Families Showing Linkage**

MARKER	LOD SCORE AT $\theta$ =						
	.0	.01	.05	.1	.2	.3	.4
D1S3766	4.80	4.65	4.06	3.34	2.02	.97	.29
D1S3767	5.08	4.92	4.31	3.55	2.13	1.00	.28
D1S2885	4.34	4.21	3.69	3.05	1.84	.87	.25
D1S3768	3.96	3.84	3.37	2.78	1.71	.85	.27
D1S3769	5.55	5.39	4.74	3.95	2.45	1.22	.38

zygous state in four families with MmD (three French and one German); 1397G→A changes arginine 466 to glutamine, and 878A→G leads to replacement of histidine 293 by arginine. The remaining four were novel missense mutations. Homozygous 943G→A, changing glycine codon 315 to a serine codon (G315S), was identified in exon 7 in two unrelated families from Belgium and the United Kingdom that share identical *RSMD1* haplotypes, thus suggesting a founder effect. A German patient with sporadic disease presented the same mutation in a heterozygous state. Interestingly, one homozygous mutation that transformed the selenocysteine codon in exon 10 into a glycine codon (U462G) was found in a Portuguese family. Two other heterozygous missense mutations, 1019A→T (N340I) and 1358G→C (W453S), were identified in two French families; one mutation changed an asparagine to an isoleucine, and the other changed a tryptophan to a serine. All these missense mutations changed evolutionarily conserved amino acids and were absent from 200 control chromosomes.

Segregation analysis showed that all the sequence changes were transmitted by the heterozygous parents; no de novo mutation was found.

#### Clinical Features

All the patients with MmD and *SEPN1* mutations showed quite homogeneous clinical features, consistent with the severe end of the classical MmD spectrum and marked by congenital and severe axial weakness with early scoliosis and respiratory failure, which contrasted with a fairly well-preserved strength of limb muscles.

In all 17 patients (9 male and 8 female), the first signs of the disease were evident during the first year of life; in 8 of them, hypotonia, scoliosis, and/or respiratory failure were noticed at birth. Poor or no head control, revealing a predominantly axial hypotonia and weakness, was invariably an early sign. In contrast, the remaining milestones of motor development were only moderately delayed; 13 patients were able to walk independently at a normal age, and all acquired ambulation at the mean age of 17.7 mo. Because of this relatively good walking ability, a myopathy was not sus-

**Table 2*****SEPN1* Mutations in Patients with MmD**

Family	No. of Affected Children	Origin	Known Consanguinity	Exon	Nucleotide Change	Homozygous	Amino Acid Change <sup>a</sup>
F1	1	Germany	Yes	1	22dup10bp <sup>b</sup>	Yes	Frameshift at Q8
F2	2	Italy	No	1	1A→G	Yes	Unknown
F3	1	Belgium	No	1	1A→G	Yes	Unknown
F4	1	Germany	Yes	1	1A→G	Yes	Unknown
F5	1	France	No	5	713-714insA	Yes	Frameshift at N238
F6	1	France	No	5	713-714insA	No	Frameshift at N238
				11	1397G→A	No	R466Q
F7	2	Belgium	No	7	943G→A	Yes	G315S
F8	2	United Kingdom	No	7	943G→A	Yes	G315S
F9	1	Germany	No	7	943G→A	No	G315S
				11	1397G→A	No	R466Q
F10	2	France	No	7	878A→G	No	H293R
				8	1019A→T	No	N340I
F11	2	Portugal	No	10	1384T→G	Yes	U462G
F12	1	France	No	10	1358G→C	No	W453S
				11	1397G→A	No	R466Q

<sup>a</sup> U = selenocysteine.

<sup>b</sup> The insertion/duplication found in F1 (22dup10bp), causing a frameshift at Q8, has been reported elsewhere as G7fs in North African patients with RSMD (Moghadaszadeh et al. 2001).

pected in some patients until their late teens. Nevertheless, most patients have never been able to run and have always had difficulties climbing stairs or walking long distances, showing a certain degree of fatigability.

Although a variable degree of weakness and slenderness was present in most muscles, they were always more marked in axial muscle groups. Muscle weakness was extreme for neck flexion (0 to 2–, according to the Medical Research Council scale) and rotation; sternocleidomastoideus bulk was often particularly reduced. Cervical and dorsal spinal extensors (1 to 2+), trunk flexors (1+ to 2+), and scalene muscles and intercostal muscles were also severely affected. In contrast, limb muscles were relatively preserved, globally scoring between 3 and 4. Quadriceps power was often particularly good. Amyotrophy of the inner thigh led to a particular leg aspect that is shown in figure 2. Most patients had a nasal, high-pitched voice and a variable degree of facial weakness.

No limb contractures were observed in any patient who was <3 years of age. Indeed, most patients showed a moderate degree of distal hyperextensibility, which especially affected the metacarpal-phalangeal joints. In contrast, retractions of the pectoralis and intercostal muscles and of the costodiaphragmatic space were early, common, and severe findings, leading to a poorly developed, flat thoracic cage. Except in patient 16, who presented with congenital cervical scoliosis, cervical contractures were never early findings. In fact, the head dropped forward in some patients—either permanently or when walking—throughout infancy and childhood. In most patients, neck extensor retractions and a variable degree of spinal

rigidity developed later; in some instances (seven patients) this was noticed by the clinician referring the patient, whereas in other patients (six) this information could be retrospectively retrieved from the family. Spinal rigidity was never detected in four patients. Hip flexor contractures were common, and, in one instance (patient 4), they resulted in a hyperlordosis that preceded the development of scoliosis by several years. Approximately half of the patients also developed late, mild-to-moderate knee and elbow retractions.

The most striking findings in these patients were early and severe respiratory failure and scoliosis. Scoliosis, present from a mean age of 8.5 years, was generally cervicodorsal, associated with dorsal lordosis and a lateral trunk deviation, and progressive, even in those patients who showed stable weakness or improving motor performance. In spite of early intensive orthopedic treatment, an extensive arthrodesis was required in nine patients, and the procedure resulted in stabilization of scoliosis and improvement of orthopedic and respiratory symptoms. Restrictive respiratory insufficiency (vital capacity 13%–47% of expected values) was the abnormality that led to referral of patients 15 and 17, and it required early respiratory assistance in all but the two youngest patients, who are now aged 10 and 5 years. Six patients underwent tracheotomy. The degree of hypercapnic respiratory insufficiency was always disproportionate to the severity of scoliosis and to the degree of general weakness; all the patients requiring ventilation were still ambulatory. The major determinants of this respiratory involvement were the involvement of accessory respiratory muscles, the presence of dia-

Table 3

## Clinical Features of Patients with MmD

FAMILY AND PATIENT (SEX)	PRESENT AGE (years)	FIRST SIGNS <sup>a</sup>	WALKED AT AGE (mo)	FACIAL WEAKNESS <sup>b</sup>	RIGID SPINE PREVIOUSLY REMARKED	AGE AT ONSET OF SCOLIOSIS (AGE AT SPINAL FUSION)		RESPIRATORY FAILURE <sup>c</sup>			PROGRESSION OF WEAKNESS <sup>d</sup>	
								Age at Onset (years)	% VC at Age (years)	Type of Ventilation (Age at Start) (years)		Night Apnea
F1:												
1 (M)	18	NH, poor HC	20	++	Yes	12	14	32 (14)	Nasal NV (14)	Yes	Stable, AG	
F2:												
2 (M)	29 <sup>e</sup>	NH, resp failure at birth	13	++	No	10	Birth	NA	Tracheo and NV (14)	NA	Stable	
3 (F)	30	NH, resp failure at birth	15	++	No	10	Birth	NA	Tracheo and NV (12)	NA	Stable	
F3:												
4 (F)	26	DMM, feeding difficulties	18	+++	Yes	7 (11)	10	28 (22)	Negative P NV (11), nasal NV (14)	Yes	Stable, AG	
F4:												
5 (M)	15	Lack of HC, DMM	18	+++	No	10 (13)	7	13 (14)	Nasal permanent V (7), tracheo (8)	Yes	Slowly progressive, wheelchair after age 9 years	
F5:												
6 (F)	17	NH, weak suckling, lack of HC	15	+	No	1.33 (12)	11	28 (13)	Nasal NV (12)	Yes	Stable, AG	
F6:												
7 (M)	30	Poor HC, DMM, failure to thrive	15	–	No	15	8	28 (22)	Nasal NV (15), tracheo (16)	NA	Stable, unlimited gait at age 23 years	
F7:												
8 (M)	24	Lack of HC, PMP, frequent falls	18	+	Yes	14 (17)	17	39 (17)	Nasal NV (17)	Yes	Stable, AG	
9 (M)	21	Lack of HC, PMP, frequent falls	20	+	Yes	14	15	47 (17)	Nasal NV (16)	Yes	Stable, AG	
F8:												
10 (F)	17	Failure to thrive	18	+	Yes	12	13	30 (17)	Nasal NV (13)	No	Stable, AG	
11 (M)	10	Failure to thrive	13	+	No	Absent	NA	40 (9)	None	No	Stable, AG	
F9:												
12 (F)	6	NH, weak suckling, lack of HC	16	++	No	5	Absent	NA	None	No	Stable, AG	
F10:												
13 (F)	23	NH, poor HC	14	++	Yes	7 (13)	7	37 (22)	Nasal NV (8)	Yes	Stable, AG	
14 (M)	19	NH, poor HC	14	+++	Yes	10 (14)	6	38 (18)	Nasal NV (8)	Yes	Stable, AG	
F11:												
15 (F)	37	Poor HC, DMM, resp insufficiency	24	+	No	7 (13)	9	23 (33)	Tracheo and NV (10)	NA	Slowly progressive, walks 50 meters	
16 (F)	24	Congenital cervical scoliosis	14	–	No	Birth (13)	11	27 (19)	Nasal NV (12)	Yes	Stable, walks indoors	
F12:												
17 (M)	41	DMM, thorax deformity	36	++	No	3 (10)	18	25 (20)	Tracheo and NV (20)	Yes	Slowly progressive after age 18 years	

<sup>a</sup> HC = head control; NH = neonatal hypotonia; DMM = delayed motor milestones; PMP = poor motor performance; resp = respiratory.<sup>b</sup> +++ = severe; ++ = moderate; + = mild; – = absent.<sup>c</sup> NA = not available; NV = night ventilation; P = pressure; tracheo = tracheotomy; V = ventilation; VC = vital capacity in the sitting position (percentage of the expected values).<sup>d</sup> AG = autonomous gait.<sup>e</sup> Died at age 29 years.



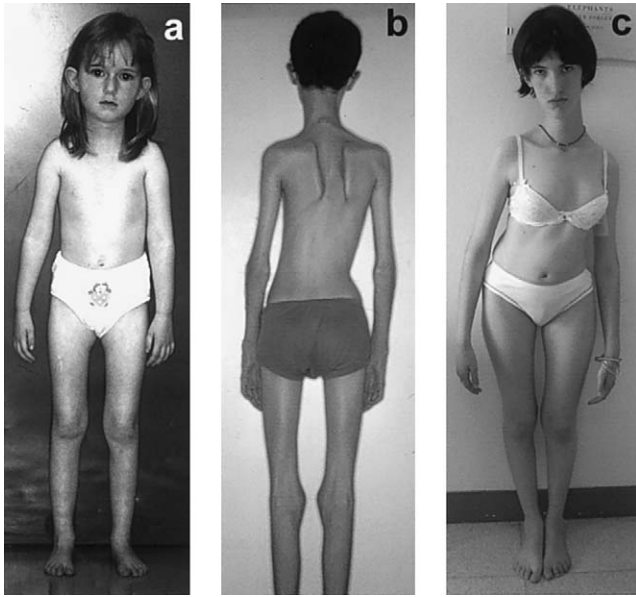

**Figure 2** Clinical features. *a*, Patient 12 at age 5.5 years. Slender neck with absent sternocleidomastoideus bulk, flat thorax, and moderate deltoid atrophy are present from early stages of the disease, as is an unusual appearance of the lower limbs, characterized by amyotrophic inner thighs, straight calves, and flat feet. Scoliosis also follows a particular pattern, with associated dorsal lordosis (“hollow back”) and a lateral trunk deviation and frequently requires an extensive arthrodesis (*b* and *c*). *b*, Patient 7 at age 15 years, immediately before surgical correction. *c*, Stabilization of the spinal deformity in patient 6 at age 17 years, 4 years after arthrodesis.

phragm dysfunction, and the severity of thorax deformities. In each case, the value of vital capacity measured in dorsal decubitus was significantly reduced, by 14%–46% of the value obtained when the same patient was sitting or standing, which clearly indicates diaphragmatic involvement. Diaphragm paralysis was radiologically demonstrated in five instances (patients 5, 10, 11, 15, and 17). Remarkably, episodes of nocturnal desaturation and a high frequency of short apneic periods were detected in 10 of the 13 patients in whom polysomnographic studies were performed, even at early stages of the disease with fairly well-preserved vital capacity (e.g., patient 9, with a vital capacity of 47%).

Failure to thrive, short stature, and low body weight were present in all but one patient and constituted the first referral sign in patients 7, 10, and 11. In early adulthood, the mean body weight was 36.25 kg, and the mean height was 1.54 m. Heart function tests, such as echocardiography, electrocardiography, and/or Holter recordings were routinely performed, and they disclosed no, or only minor, cardiac abnormalities. Intelligence was always normal. Serum creatine kinase levels were, in general, normal and were never more than four times as high as the upper limit of the normal range.

Muscle weakness remained stable in 13 (76%) patients and was slowly progressive in 4. Most patients remain able to walk, at least for short distances (as far as 1.5 km); eight of them lead entirely independent, active lives in adulthood. An exception is patient 5, who was initially considered to have an atypical, particularly severe form of MmD, because of early and marked ankle retraction (which required surgical correction), major hyperlordosis from the age of 1 year, absence of scoliosis before the age of 10 years, steady progression of limb weakness, and obesity. He lost the ability to walk at 8 years of age and is capable of only partial antigravity movements of hands and forearms at age 15 years. He has a facial diplegia and requires permanent ventilation through a tracheotomy, his vital capacity being reduced to 6% in the lying position.

The severity of the disease was defined by its effects on the respiratory function. One patient (patient 2) had severe respiratory insufficiency and died at 29 years of age. Symptoms of the remaining patients are well controlled, after scoliosis stabilization, with intermittent, positive-pressure, mainly nocturnal ventilation.

#### *Morphological Findings and Reevaluation*

In a specific search for the presence of dystrophic lesions, we performed a second analysis of the muscle biopsy specimens from eight patients with MmD presenting different mutations. The samples originated from the deltoid (five samples), quadriceps (one sample), or unspecified muscles (two samples). Ages at the time of the diagnostic biopsy were 5–20 years (mean 10.3 years). In patients 1, 4, and 12–15, a previous muscle biopsy had been considered normal or nondiagnostic.

Increased variability of fiber size, predominance and relative hypotrophy of type 1 fiber, and a variable percentage of centrally located nuclei ( $\leq 6\%$  of the fibers) were consistent findings. Typical oxidative-negative lesions affected both fiber types. Only a mild degree of endomysial fibrosis was present in the various samples, and it was entirely equivalent to that observed in any other congenital myopathy. No necrotic fibers were observed; in contrast, we found some sparse, isolated basophilic fibers, probably representing a regeneration process, in the samples from patients 7, 13, and 16 (maximum three regenerating fibers per transverse section of biopsy specimen).

In view of the genetic and clinical overlap, we analyzed, by light and electron microscopy, the muscle biopsy specimens from three patients who were previously diagnosed as having typical RSMD and who had known mutations in *SEPN1* (patients RSMD1–RSMD3). Our objective was to reassess the morphological signs of congenital muscular dystrophy (CMD) and to look for the presence of core lesions. Analysis of these specimens, all



taken from the deltoid muscle at similar ages, showed an unexpectedly wide myopathological spectrum (fig. 3). Patients RSMD1 and RSMD3 (of Turkish and Iranian origin, respectively) share the same homozygous mutation (G273R) and have been reported elsewhere (Moghadaszadeh et al. 2001). The biopsy from patient RSMD1 is consistent with typical MmD, because of the presence of multiple minicores in most type 1 and type 2 fibers in the absence of any dystrophic feature. In contrast, the sample from patient RSMD3 shows a clearly dystrophic pattern, with severe endomysial fibrosis, some regenerating fibers, and occasional small zones of Z-line streaming. French patient RSMD2 shows a homozygous insertion, 713-174insA, that was also found in some patients with MmD. Her biopsy specimen reveals an intermediate pattern, with abundant minicores, mild endomysial fibrosis, and sparse regenerating fibers.

## Discussion

Congenital myopathies, such as MmD, are early-onset hereditary muscle disorders defined, on morphological grounds, by particular changes in the architecture of muscle fibers (Fardeau and Tomé 1994) that occur in the absence of necrosis, regeneration, or significant endomysial fibrosis. These last myopathological features are generally referred to as “dystrophic signs,” and, when they coexist with infantile-onset hypotonia and weakness, they are considered typical of another heterogeneous group of congenital muscle disorders, the CMDs (Dubowitz 1995). On the other hand, the presence of a variable degree of spinal rigidity is known to be a nonspecific manifestation of multiple myopathies (Merlini et al. 1989; Topaloglu et al. 1994; Fadic et al. 1997; Kubo et al. 1998). The term “rigid spine syn-



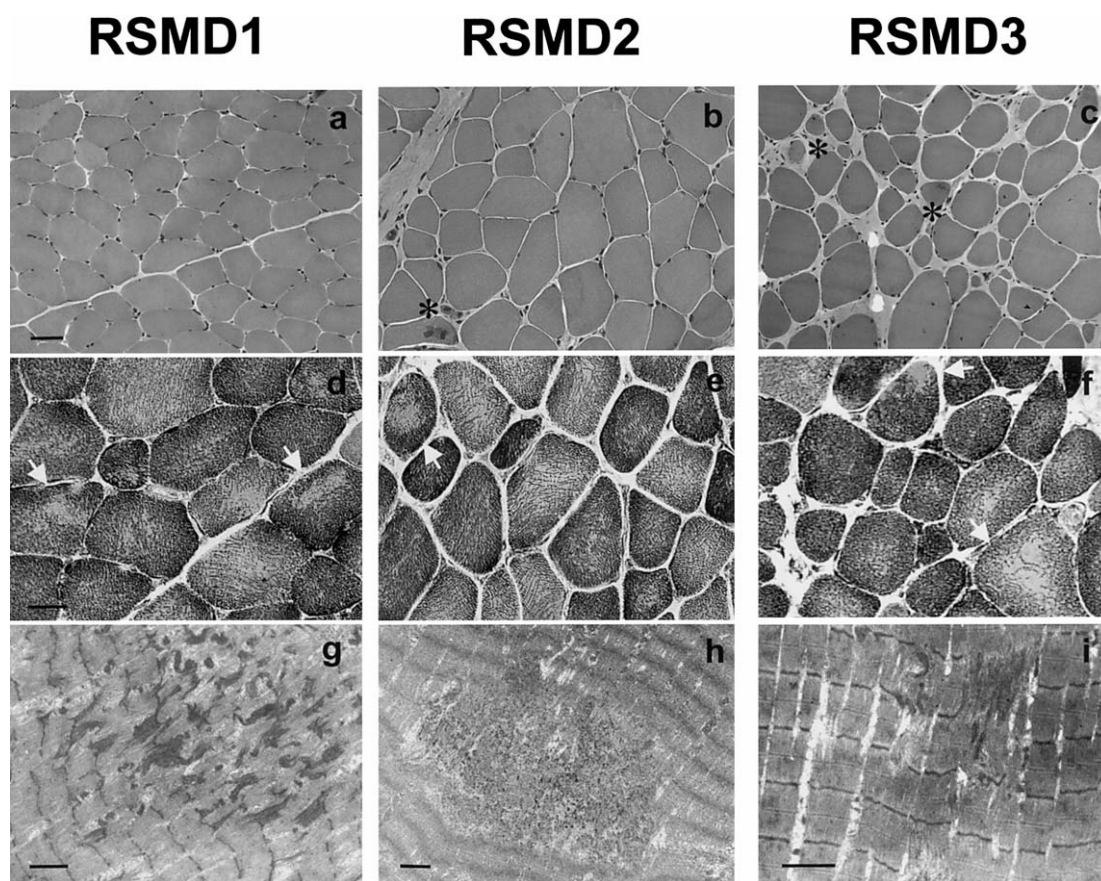

**Figure 3** Histochemical and ultrastructural analysis of deltoid muscle biopsies taken from patients with RSMD at the ages of 11 (RSMD1 and RSMD2) and 14 years (RSMD3). *a–f*, Transverse cryostat sections; *g–i*, longitudinal electron micrograph sections. All samples show fiber size variability (*a–c*, HE) and focal oxidative-negative areas (arrows; *d–f*, NADH-TR) corresponding, at the ultrastructural level, to short regions of Z-line streaming and sarcomere disarray (*g–i*). The myopathological pattern in RSMD1 is equivalent to that in patients with typical MmD; absence of necrosis, regeneration, and endomysial fibrosis coexists with the presence of short core lesions in most fibers. In contrast, in RSMD3, there is a predominance of dystrophic features, such as regenerative fibers (asterisks) and marked increase of endomysial connective tissue, while small zones of Z-line streaming were present in less than half of the fibers. Sample RSMD2 presented an intermediate pattern, with some rare regenerative fibers (asterisk), no significant fibrosis, and multiple minicores in approximately two-thirds of the fibers. Bar = 40  $\mu$ m in *a–c*, 25  $\mu$ m in *d–f*, and 2.5  $\mu$ m in *g–i*.



drome" (RSS) was first proposed by Dubowitz to describe the condition in a subset of patients affected by myopathy with early spinal contractures as a prominent feature (Dubowitz 1973). He referred to it as a nonprogressive "muscle syndrome in search of a name" and stressed the difficulties of classifying it, which made it, for some time, a myopathy of uncertain nosological position (Poewe et al. 1985). Only recently, a subgroup of patients presenting early-onset RSS, together with axial and proximal muscle weakness and severe respiratory failure, have been classified as having a form of CMD, RSMD (Echenne et al. 1983; Banker 1994; Muntoni and Guicheney 2002). A group of these families is linked to the *RSMD1* locus, located on chromosome 1p36 (Moghadaszadeh et al. 1998); the gene causing the disease in these patients has recently been identified as *SEPN1*, which codes for selenoprotein N (Moghadaszadeh et al. 2001).

After independent analysis of a series of patients with MmD, through a combined positional/candidate-gene approach, we found nine *SEPN1* mutations in 17 patients from 12 families. All of the patients showed an axial myopathy, with scoliosis and respiratory failure in all but the two youngest; a varying degree of spinal rigidity was a frequent, but not universal, feature. These findings provide definitive evidence that *SEPN1* mutations are responsible for a proportion of cases of the classical form of MmD. Some of our patients have mutations previously found in patients with RSMD. In addition, after morphological reevaluation, we found typical minicore lesions in two of three patients with RSMD. Taken together with the clinical similarity, these data support the idea that RSMD and the most severe form of classical MmD are not only allelic disorders but the same entity.

Whether this entity must be considered a CMD or a congenital myopathy is, however, difficult to establish. In most patients with RSMD, both in the literature and in our series, no signs of necrosis or regeneration were observed; and endomysial fibrosis, considered the hallmark of CMD, was absent or mild (Muntoni and Guicheney 2002). Furthermore, minicores have been occasionally described in RSS (Serratrice et al. 1984; Ben Hamida et al. 1987), although the lack of details concerning oxidative staining and electron microscopy in most of the reported cases make the frequency of core lesions difficult to establish. Because minicores are non-specific lesions verifiable only after extensive histochemical and ultrastructural analysis, which are not routinely performed in patients with CMD, their frequency may have been underestimated. We analyzed the biopsy specimens of the three patients with RSMD available for study in our laboratory and found typical minicore lesions in two of them and small regions of Z-line streaming in the third. Taken together, these data suggest that

this entity constitutes a congenital myopathy with minicores, rather than a form of CMD. Nevertheless, the presence of some rare regenerating fibers in the morphological reanalysis of some patients with MmD, as well as the finding of a clearly dystrophic pattern in one of the patients with RSMD and *SEPN1* mutations, is not consistent with the classical criteria of congenital myopathies. The patient's age at the time of the muscle biopsy and the type of muscle sampled might play a role in this morphological variability, because axial muscles tend to be more severely affected than those of the limbs. However, these factors cannot explain the differences we found in comparable deltoid samples taken at similar ages, which suggests that the structural changes in muscle probably do not represent a primary developmental abnormality. The nosological situation of this group of patients thus needs further discussion, but it is now clear that *SEPN1* mutations are associated with a wide morphological spectrum. We propose that this entity could be tentatively referred to as *SEPN*-related myopathy.

In contrast with the morphological variability, the clinical features are remarkably homogeneous in all patients. The hallmark of their phenotype is the predominantly axial muscle impairment, leading to life-threatening respiratory involvement and scoliosis, which, if adequately treated, tend to remain stable after the growth spurt. A variable degree of spinal rigidity is evident in many, but not all, patients. The fact that limb-muscle strength remains relatively preserved—and that most patients are ambulatory—deferred the diagnosis of myopathy in some patients until they were in their late teens, when arthrodesis or respiratory assistance became necessary. In some patients, failure to thrive and diffuse amyotrophy, disproportional to weakness, were the referral signs. In fact, most patients in our series had a short stature and, as reported elsewhere (Seay et al. 1977; Goto et al. 1979, 1981; Mussini et al. 1982; Vogel et al. 1982; van Munster et al. 1986), hardly any subcutaneous fat.

The coding and genomic sequences of *SEPN1* (GenBank accession numbers AJ306399 and AJ306398) have been recently established. The *SEPN1* gene contains 13 exons and encodes a 590-amino acid protein whose function and subcellular localization are unknown. On the basis of the protein structure and analogies with other selenoproteins with known function, an enzymatic activity has been hypothesized (Lescure et al. 1999; Fagegaltier et al. 2000). With the exception of selenophosphate synthetase-2, the selenoproteins whose function has been identified so far are catalysts in redox processes (by using thiols as electron donors) or in thyroid hormone processing (Behne and Kyriakopoulos 2001). In humans, selenium deficiency has been related to the cardiomyopathy known as "Keshan" dis-

ease (Xu et al. 1997) and to a parenteral nutrition-associated myopathy (Brown et al. 1986; Osaki et al. 1998). In animals, selenium-deficiency diseases include livestock growth depression (“ill-thrift”) and white-muscle disease, a selenium-responsive myopathy of heart and skeletal muscle, principally affecting lambs and calves (Rayman 2000). Although there is not necessarily a strict correlation between selenium deficiency and SEPN abnormalities, some of these entities provide interesting data that, together with the morphological lesions present in SEPN-related myopathy, could provide some clues about the physiopathological mechanisms potentially implicated in this disease.

One of the primary lesions in white-muscle disease is calcification of skeletal and cardiac muscle (Schubert et al. 1961), and it has been demonstrated that the sarcoplasmic reticulum membranes from muscle of affected animals have lost their ability to sequester calcium (Tripp et al. 1993). It is thus interesting to note that the only genetic defect related so far to a minicore myopathy consists of mutations of *RYR1*, a gene encoding a calcium-release channel of the skeletal muscle sarcoplasmic reticulum (Ferreiro et al. 2002; Jungbluth et al. 2002). On the other hand, SEPN contains a motif that strongly resembles calcium-binding domains found in calcium-binding proteins, such as calmodulin (Moghadaszadeh et al. 2001). Furthermore, mitochondria have been suggested to respond to spatially confined  $\text{Ca}^{2+}$  release from sarcoendoplasmic reticulum  $\text{Ca}^{2+}$  stores (Rizzuto et al. 1998; Pacher et al. 2002). It is thus attractive to speculate that the focal areas of mitochondria depletion observed in both *RYR1*- and *SEPN1*-related myopathies might reflect abnormalities in the calcium-mediated localized interaction between the sarcoplasmic reticulum and the mitochondria. Further studies are necessary to confirm this hypothesis.

In conclusion, mutations in *SEPN1* account for a considerable proportion of patients with predominantly axial myopathy, severe scoliosis, and early respiratory failure, whose morphological features range from typical MmD to typical CMD but almost always include minicore lesions. These findings open the way to a conceptual change in the nosological classification of early-onset myopathies, of which SEPN-related myopathy probably represents a much larger proportion than was expected.

## Acknowledgments

We thank the patients and their families, for their participation in this study, and all the members of the European Neuromuscular Center MmD Consortium. We thank, as well, the Centre National de Genotypage (France) for technical assistance with the linkage analysis, to which Dr. N. Petit also contributed. Prof. H. Goebel (Germany), Prof. L. Heytens (Bel-

gium), Dr. S. Castedo (Portugal), and Dr. D. Leclaire-Richard (France) contributed to the morphological analysis of muscle samples. Prof. A. Barois and Dr. I. Pagonari (France) helped to collect valuable clinical information. We also thank Prof. F. Hangfeld and Dr. G. Schreiber (Germany) for help with the clinical and pathological examination. This work was supported by funds from INSERM, the Association Française contre les Myopathies, the Fondation Electricité-Santé (to A.F.), EU grant Myo-Cluster QLG1-1999-00870, and the Muscular Dystrophy Campaign of Great Britain and Northern Ireland.

## Electronic-Database Information

Accession numbers and URLs for data presented herein are as follows:

Online Mendelian Inheritance in Man (OMIM), <http://www.ncbi.nlm.nih.gov/Omim/> (for RSMD1 [MIM 602771], *SEPN1* [MIM 606210], minicore myopathy with external ophthalmoplegia [MIM 255320], and *RYR1* [MIM 180901]) GenBank, <http://www.ncbi.nlm.nih.gov/Genbank/> (for *SEPN1* genomic sequence [accession number AJ306398] and *SEPN1* cDNA sequence [accession number AJ306399])

## References

- Banker BQ (1994) The congenital muscular dystrophies. In: Engel AG, Franzini-Amstrong C (eds) *Myology*. Vol 2. McGraw-Hill, New York, pp 1275–1289
- Behne D, Kyriakopoulos A (2001) Mammalian selenium-containing proteins. *Annu Rev Nutr* 21:453–473
- Ben Hamida M, Hentati F, Ben Hamida C (1987) Maladie à multiminicores au cours d'un syndrome de la colonne raide. *Rev Neurol (Paris)* 143:284–289
- Brown MR, Cohen HJ, Lyons JM, Curtis TW, Thunberg B, Cochran WJ, Klish WJ (1986) Proximal muscle weakness and selenium deficiency associated with long term parenteral nutrition. *Am J Clin Nutr* 43:549–554
- Dubowitz V (1973) Rigid spine syndrome: a muscle syndrome in search of a name. *Proc R Soc Med* 66:219–220
- (1995) Congenital muscular dystrophy. In: *Muscle disorders in childhood*. W B Saunders, London, pp 93–105
- Echenne B, Astruc J, Brunel D, Pages M, Baldet P, Martinazzo G (1983) Congenital muscular dystrophy and rigid spine syndrome. *Neuropediatrics* 14:97–101
- Engel AG, Gomez MR, Groover RV (1971) Multicore disease: a recently recognized congenital myopathy associated with multifocal degeneration of muscle fibers. *Mayo Clin Proc* 46:666–681
- Fadic R, Waclawik AJ, Brooks BR, Lotz BP (1997) The rigid spine syndrome due to acid maltase deficiency. *Muscle Nerve* 20:364–366
- Fagegaltier D, Lescure A, Walczak R, Carbon P, Krol A (2000) Structural analysis of new local features in SECIS RNA hairpins. *Nucleic Acids Res* 28:2679–2689
- Fardeau M, Tomé F (1994) Congenital myopathies. In: Engel AG, Franzini-Armstrong C (eds) *Myology*. Vol 2. McGraw-Hill, New York, pp 1487–1532
- Ferreiro A, Estournet B, Chateau D, Romero NB, Laroche C, Odent S, Toutain A, Cabello A, Fontan D, dos Santos

- HG, Haenggeli CA, Bertini E, Urtizberea JA, Guicheney P, Fardeau M (2000) Multi-minicore disease—searching for boundaries: phenotype analysis of 38 cases. *Ann Neurol* 48:745–757
- Ferreiro A, Fardeau M (2002) 80th ENMC International Workshop on Multi-Minicore Disease: 1st International MmD Workshop, May 12–13, 2000, Soestduinen, The Netherlands. *Neuromuscul Disord* 12:60–68
- Ferreiro A, Monnier N, Romero NB, Leroy J-P, Bönnemann C, Straub V, Haenggeli C-A, Voss WD, Nivoche Y, Jungbluth H, Lemaître A, Voit T, Lunardi J, Fardeau M, Guicheney P (2002) A recessive form of central core disease, transiently presenting as multi-minicore disease, is associated with a homozygous mutation in the ryanodine receptor type 1 gene. *Ann Neurol* 51:750–759
- Goto I, Muraoka S, Fujii N, Ohta M, Kuroiwa Y (1981) Rigid spine syndrome: clinical and histological problems. *J Neurol* 226:143–148
- Goto I, Nagasaka S, Nagara H, Kuroiwa Y (1979) Rigid spine syndrome. *J Neurol Neurosurg Psychiatry* 42:276–279
- Jungbluth H, Müller C, Brockington M, Brown S, Feng L, Chattopadhyay A, Mercuri E, Manzur A, Ferreiro A, Laing N, Davis M, Dubowitz V, Bydder G, Sewry C, Muntoni F (2002) Autosomal-recessive inheritance of RYR1 mutations in a congenital myopathy with cores. *Neurology* 59:284–287
- Jungbluth H, Sewry C, Brown SC, Manzur AY, Mercuri E, Bushby K, Rowe P, Johnson MA, Hughes I, Kelsey A, Dubowitz V, Muntoni F (2000) Minicore myopathy in children: a clinical and histopathological study of 19 cases. *Neuromuscul Disord* 10:264–273
- Kubo S, Tsukahara T, Takemitsu M, Yoon KB, Utsumi H, Nonaka I, Arahata K (1998) Presence of emerinopathy in cases of rigid spine syndrome. *Neuromuscul Disord* 8:502–507
- Lescure A, Gautheret D, Carbon P, Krol A (1999) Novel selenoproteins identified in silico and in vivo by using a conserved RNA structural motif. *J Biol Chem* 274:38147–38154
- Merlini L, Granata C, Ballestrazzi A, Marini ML (1989) Rigid spine syndrome and rigid spine sign in myopathies. *J Child Neurol* 4:274–282
- Moghadaszadeh B, Desguerre I, Topaloglu H, Muntoni F, Pavlek S, Sewry C, Mayer M, Fardeau M, Tomé FM, Guicheney P (1998) Identification of a new locus for a peculiar form of congenital muscular dystrophy with early rigidity of the spine, on chromosome 1p35-36. *Am J Hum Genet* 62:1439–1445
- Moghadaszadeh B, Petit N, Jaillard C, Brockington M, Roy SQ, Merlini L, Romero N, Estournet B, Desguerre I, Chaigne D, Muntoni F, Topaloglu H, Guicheney P (2001) Mutations in *SEPN1* cause congenital muscular dystrophy with spinal rigidity and restrictive respiratory syndrome. *Nat Genet* 29:17–18
- Muntoni F, Guicheney P (2002) 85th ENMC International Workshop on Congenital Muscular Dystrophy. 6th International CMD Workshop. 1st Workshop of the Myo-Cluster Project “GENRE,” October 27–28, 2000, Naarden, The Netherlands. *Neuromuscul Disord* 12:69–78
- Mussini JM, Mathe JF, Prost A, Gray F, Labat JJ, Fève JR (1982) Rigid-spine syndrome in a female patient [French]. *Rev Neurol* 138:25–37
- Osaki Y, Nishino I, Murakami N, Matsubayashi K, Tsuda K, Yokoyama YI, Morita M, Onishi S, Goto YI, Nonaka I (1998) Mitochondrial abnormalities in selenium-deficient myopathy. *Muscle Nerve* 21:637–639
- Pacher P, Thomas AP, Hajnóczky G (2002)  $\text{Ca}^{2+}$  marks: miniature calcium signals in single mitochondria driven by ryanodine receptors. *Proc Natl Acad Sci USA* 99:2380–2385
- Poewe W, Willeit H, Sluga E, Mayr U (1985) The rigid spine syndrome: a myopathy of uncertain nosological position. *J Neurol Neurosurg Psychiatry* 48:887–893
- Rayman MP (2000) The importance of selenium to human health. *Lancet* 356:233–241
- Rizzuto R, Pinton P, Carrington W, Fay FS, Fogarty KE, Lifshitz LM, Tuft RA, Pozzan T (1998) Close contacts with the endoplasmic reticulum as determinants of mitochondrial  $\text{Ca}^{2+}$  responses. *Science* 280:1763–1766
- Schubert J, Muth O, Oldfield J, Remmert L (1961) Experimental results with selenium in white muscle disease of lambs and calves. *Fed Proc* 20:689–692
- Seay A, Ziter F, Petajan J (1977) Rigid spine syndrome: a type I fiber myopathy. *Arch Neurol* 34:119–122
- Serratrice G, Pellissier JF, Pouget J, Gastaut JL (1984) Rigid spine syndrome and its nosological borders: 2 cases. *Presse Med* 13:1129–1132
- Topaloglu H, Gogus S, Yalaz K, Kucukali T, Serdaroglu A (1994) Two siblings with nemaline myopathy presenting with rigid spine syndrome. *Neuromuscul Disord* 4:263–267
- Tripp MJ, Whanger PD, Schmitz JA (1993) Calcium uptake and ATPase activity of sarcoplasmic reticulum vesicles isolated from control and selenium deficient lambs. *J Trace Elem Electrolytes Health Dis* 7:75–82
- van Munster ET, Joosten EM, van Munster-Uijtdehaage MA, Kruls HJ, ter Laak HJ (1986) The rigid spine syndrome. *J Neurol Neurosurg Psychiatry* 49:1292–1297
- Vogel P, Goebel HH, Seitz D (1982) Rigid spine syndrome in a girl. *J Neurol* 228:259–265
- Xiao W, Stern D, Jain M, Huber CG, Oefner PJ (2001) Multiplex capillary denaturing high-performance liquid chromatography with laser-induced fluorescence detection. *Bio-techniques* 30:1332–1338
- Xu GL, Wang SC, Gu BQ, Yang YX, Song HB, Xue WL, Liang WS, Zhang PY (1997) Further investigation on the role of selenium deficiency in the aetiology and pathogenesis of Keshan disease. *Biomed Environ Sci* 10:316–326