

Immunohistochemical study of α 1-5 chains of type IV collagen in hereditary nephritis

KOICHI NAKANISHI, NORISHIGE YOSHIKAWA, KAZUMOTO IJIMA, KOSAKU KITAGAWA, HAJIME NAKAMURA, HIROSHI ITO, KAZUO YOSHIOKA, MEGUMI KAGAWA, and YOSHIKAZU SADO

Departments of Pediatrics and Pathology, Kobe University School of Medicine, Kobe, Department of Pediatrics, Kinki University School of Medicine, Osaka, and Shigei Medical Research Institute, Okayama, Japan

Immunohistochemical study of α 1-5 chains of type IV collagen in hereditary nephritis. The distribution of α 1-5 chains of type IV collagen [α 1-5(IV)] in the glomerular basement membrane (GBM) and epidermal basement membrane (EBM) of 23 families with hereditary nephritis was examined by indirect immunofluorescence. These families were divided into three clinicopathological groups. Group I (10 families) patients showed a widespread “basket weave” pattern of the GBM and a family history of nephritis was present. Group II (6 families) patients showed a widespread “basket weave” change without a family history of nephritis. Group III (7 families) patients showed a widespread attenuation of the GBM but no “basket weave” change, and had a family history of nephritis and chronic renal failure. α 1(IV) and α 2(IV) were present in all affected and unaffected family members and controls. All normal family members and controls expressed α 3(IV), α 4(IV) and α 5(IV) in the GBM and α 5(IV) in the EBM in a diffuse pattern. All group I families and three of the group II families exhibited complete loss of the α 5(IV) antigen from the GBM and EBM in male patients, and segmental loss of the α 5(IV) antigen in female patients. In these families the α 3(IV) and α 4(IV) antigens were completely lost from the GBM in male patients with severe nephritis, whereas α 3(IV) and α 4(IV) were present but diminished in male patients with mild nephritis. Three group II and all group III families expressed the α 3-5(IV) antigens in an identical manner to that of normal controls. These findings indicate that the heterogeneity of hereditary nephritis reflects a variety of aberrant expression patterns of α 3-5(IV) and that immunohistochemical examination of α 5(IV) in the EBM is a useful method for the diagnosis of X-linked Alport syndrome.

Hereditary nephritis is a familial disorder which generally has a progressive course. It is usually present with hematuria in childhood, and when associated with neurosensory deafness it is known as Alport syndrome [1]. Characteristic alterations of the glomerular basement membrane (GBM) are observed on electron microscopy [2–4]. There is irregular thickening of the GBM with replication of the lamina densa, forming a “basket weave” pattern, and enclosing electron-lucent lacunae which frequently contain small dense particles. When diffuse, these changes are diagnostic of Alport syndrome [5]. A widespread basket weave pattern of the GBM has also been reported in patients with hematuria but no family history of nephritis, and it has been suggested that such GBM changes in patients with nonfamilial

hematuria may represent new mutations of Alport syndrome [6–8]. However, a widespread basket weave GBM pattern is not present in all patients with hereditary nephritis; some patients show a widespread attenuation of the GBM instead [9].

Alport syndrome is a genetically heterogeneous renal disease. X-linked dominant, autosomal dominant and autosomal recessive modes of inheritance have been reported [10–12]. However, the majority of Alport pedigrees published show X-linked dominant inheritance [11].

The characteristic GBM alterations in patients with Alport syndrome suggest that the defect is expressed in one of the structural components of the GBM. Abnormalities in the type IV collagen of the GBM have been heavily implicated in the pathogenesis of Alport syndrome. The type IV collagen molecule has a triple-helical structure composed of 3 α chains [13]. There are five isoforms of these chains in the GBM: α 1(IV), α 2(IV), α 3(IV), α 4(IV) and α 5(IV). Recently the gene for a sixth chain, α 6(IV), has been identified [14]. These triple-helical type IV collagen molecules comprise the GBM network [15]. Alterations of the Goodpasture antigen and the Alport antigen in the GBM have been reported in Alport patients [10, 16–21], as have alterations of the Alport antigen in the epidermal basement membrane (EBM) [22, 23]. Goodpasture antigen is localized to the NC1 domain of α 3(IV) [24, 25], while the Alport antigen and the NC1 domain of α 5(IV) may be the same or homologous molecules [26]. The α 3(IV) gene maps to chromosome 2 [27] and the α 5(IV) gene maps to the long arm of the X chromosome [28]. Mutations in the α 5(IV) gene have been reported in X-linked Alport syndrome [29, 30], and recently mutations in the α 3(IV) and α 4(IV) genes have been identified in autosomal recessive Alport syndrome [31].

Since very little data about the proteins are available for α chains of type IV collagen in hereditary nephritis, in the present study we examined the distribution of α 1(IV), α 2(IV), α 3(IV), α 4(IV) and α 5(IV) in the GBM and EBM of patients with hereditary nephritis using indirect immunofluorescence, and here we discuss the relationship of the distribution of these chains to the clinical and pathological features.

Methods

Families

Forty-four members from 23 families with familial nephritis were examined after obtaining their informed consent. These families were divided into three clinicopathological groups.

Received for publication February 18, 1994
and in revised form May 27, 1994

Accepted for publication June 1, 1994

© 1994 by the International Society of Nephrology

Group I (families OK, OG, KA, IN, TO, HO, KO, YA, SA, and MA). Patients showed a widespread "basket weave" pattern of the GBM, and a family history of nephritis was present.

Group II (families SI, OA, YO, SM, TE and SB). Patients showed a widespread "basket weave" pattern of the GBM, but a family history of nephritis was absent.

Group III (families UM, NI, MR, YG, NO, MK and OO). Patients showed a widespread attenuation of the GBM but no "basket weave" pattern. Attenuation of the GBM was defined as a thickness of less than 250 nm [32]. A family history of nephritis and chronic renal failure was present.

The clinical and electron microscopic features are summarized in Table 1.

In group I, each family exhibited an inheritance pattern compatible with X-linked transmission; there was mother-to-son or mother-to-daughter transmission, absence of father-to-son transmission, and nephritis was more severe in male patients than in females. However, it was often difficult to exclude the possibility of an autosomal inheritance mode from the family history as the families were small. In four families, neurosensory deafness was present in male patients with nephritis. Cataract was found in male patients in two families, but no other ocular anomalies were found in group I patients with nephritis. In six families, progression to renal failure was observed in male patients and a male patient in family OG received a kidney transplant from his father. He has not developed post-transplant anti-GBM nephritis. The age at onset of end-stage renal disease (ESRD) was less than 20 years in five families, but more than 30 years in one family. In families KA, TO and YA there was only one male patient in each family and nephritis appeared severe in these male patients. In families SA and MA nephritis appeared milder in male patients. First renal biopsy of a male patient in family MA at the age of seven years showed widespread attenuation of the GBM without a basket weave change, but his second biopsy at the age of 15 years showed a widespread "basket weave" pattern.

In group II only a single subject was affected in each family. No family exhibited consanguinity. There were two male and four female patients with nephritis. Four patients showed neurosensory deafness. One male patient from family SI had a cataract, but no other ocular anomalies were found in group II patients. Two patients developed ESRD before the age of 20 years and received kidney transplants from their parents. They have not developed post-transplant anti-GBM nephritis.

In group III, neurosensory deafness was present in three families. No ocular anomalies were found in group III patients with nephritis. The age at onset of ESRD was more than 30 years in all families. Figure 1 shows pedigrees of group III families.

Tissue

Kidney tissues were obtained by percutaneous renal biopsy, using a Tru-Cut needle under X-ray control or ultrasonic guide, from 25 patients belonging to 22 families. Renal tissues from normal subjects in families OG, SI and SM were obtained from transplanted kidneys at the time of renal transplantation. Five other normal renal biopsy specimens obtained at the time of renal transplantation were used as normal controls.

Skin specimens (4 mm in diameter) were obtained by punch biopsy from the volar aspect of the forearm from 37 members of 18 families. Skin biopsy specimens obtained from one healthy volunteer and two patients with other renal diseases, and histo-

logically normal specimens of skin obtained from four individuals were used as normal controls. Both kidney and skin were studied in 17 families, kidney alone in five, and skin alone in one.

Antibodies

Polyclonal antibodies anti- $\alpha 1(IV)$, anti- $\alpha 2(IV)$, and anti- $\alpha 3(IV)$, and mouse monoclonal antibody to anti- $\alpha 3(IV)$ NC1 (MAb17) [33–35] were provided by Dr. J. Wieslander (Statens Seruminstitut, Copenhagen, Denmark). The polyclonal antibodies were obtained from rabbits immunized with bovine NC1 domain [33, 36]. Monoclonal anti- $\alpha 4(IV)$ NC1 antibody (MAb85) obtained from mice was provided by Dr. R.J. Butkowski (University of Minnesota, Minnesota, USA) [36]. Another monoclonal anti- $\alpha 4(IV)$ NC1 peptide antibody (MK4) was also used. This was made by immunizing mice with a rat NC1 fraction [37] and reacted with a derived non-consensus amino acid sequence (PAP-DTLKESQ) [38]. Monoclonal anti- $\alpha 5(IV)$ NC1 peptide antibody (H51) was also made by immunizing rats with a derived non-consensus amino acid sequence (VDVSDMFSKPQSE) [39]. MAb85 was diluted to 1:20 with PBS for the use of immunohistochemical study. The other antibodies were not diluted for the use of immunohistochemical study.

Indirect immunofluorescence

Kidney and skin tissues were snap-frozen in a dry ice and acetone bath. They were cut into 4 μ m sections, air dried, fixed in 95% ethanol at 4°C for five minutes, and rinsed three times with PBS at room temperature. Kidney and skin tissue sections for immunostaining with primary antibodies against $\alpha 3(IV)$, $\alpha 4(IV)$ and $\alpha 5(IV)$ were denatured in 6 M urea, 0.1 M glycine HC1 buffer, pH 3.5, at 4°C for one hour [40], and then washed three times with PBS prior to reacting with primary antibodies. The sections were stained by an indirect method using the primary antibodies against $\alpha 1(IV)$, $\alpha 2(IV)$, $\alpha 3(IV)$, $\alpha 4(IV)$ and $\alpha 5(IV)$. After reaction for 45 minutes at room temperature, secondary antibodies, fluorescein isothiocyanate (FITC)-conjugated goat [F(ab')₂] anti-rat IgG, FITC-conjugated goat [F(ab')₂] anti-mouse IgG and FITC-conjugated goat [F(ab')₂] anti-rabbit IgG (Organon Teknika-Cappel, Durham, North Carolina, USA) were added. Secondary antibodies were diluted to 1:60 with PBS before the use. The sections were viewed with an Olympus BH2-RFCA reflecting microscope (Olympus Optical Co., Tokyo, Japan).

To demonstrate the relationship between glomerular $\alpha 3(IV)$ or $\alpha 4(IV)$ and $\alpha 5(IV)$ distribution in a group I female patient, dual fluorochrome immunofluorescence was carried out. Renal tissue was first stained with anti- $\alpha 5(IV)$ antibody, which was detected with FITC-conjugated goat [F(ab')₂] anti-rat IgG, and then stained with anti- $\alpha 3(IV)$ or anti- $\alpha 4(IV)$ antibody which was detected with rhodamine-conjugated goat [F(ab')₂] anti-rabbit IgG or rhodamine-conjugated goat [F(ab')₂] anti-mouse IgG, respectively (Organon Teknika-Cappel).

Results

In glomeruli from normal control kidney tissues $\alpha 1(IV)$ and $\alpha 2(IV)$ were distributed in a diffuse pattern through the GBM and mesangium, while $\alpha 3(IV)$, $\alpha 4(IV)$ and $\alpha 5(IV)$ were confined to the GBM. In normal control skin tissues $\alpha 1(IV)$, $\alpha 2(IV)$ and $\alpha 5(IV)$ were diffusely distributed in the EBM, but $\alpha 3(IV)$ and $\alpha 4(IV)$ were absent in the EBM (Fig. 6).

Table 1. Clinicopathological findings and distribution of $\alpha 3$, 4 and 5 chains of type IV collagen in the glomerular basement membrane and epidermal basement membrane

Family	Family history of nephritis	Deafness	Cataract	End-stage renal disease (onset age)	GBM changes	Number of subjects examined	Affected males				Affected females				
							$\alpha 3$	$\alpha 4$	$\alpha 5$		Number of subjects examined	$\alpha 3$	$\alpha 4$	$\alpha 5$	
Group I															
OK	+	+	+	+	basket weave	2	-	-	-	GBM,EBM	1			+s	EBM
OG	+	+	+	+	basket weave	2	-	-	-	GBM,EBM					
KA	+	+		+	basket weave	1	-	-	-	GBM,EBM	1			+s	EBM
IN	+	+		+	basket weave						2	+s	+s	+s	GBM,EBM
TO	+			+	basket weave	1	-	-	-	GBM					
HO	+			+	basket weave						3	+s	+s	+s	GBM,EBM
KO	+			+	basket weave						3			+s	EBM
YA	+			+	basket weave	1	-	-	-	GBM,EBM	1			+s	EBM
SA	+			+	basket weave	1	$\pm d$	$\pm d$	-	GBM,EBM	1			+s	EBM
MA	+			+	basket weave	1	$\pm d$	$\pm d$	-	GBM,EBM	1			+s	EBM
				(>30 years)											
Group II															
SI		+	+	+	basket weave	1	-	-	-	GBM,EBM					
				(<20 years)											
OA		+		+	basket weave	1	-	-	-	GBM,EBM					
YO				+	basket weave						1	+s	+s	+s	GBM,EBM
SM		+		+	basket weave						1			+d	EBM
				(<20 years)											
TE		+		+	basket weave						1	+d	+d	+d	GBM,EBM
SB				+	basket weave						1	+d	+d	+d	GBM
Group III															
UM	+	+		+	attenuation	1	+d	+d	+d	GBM	1	+d	+d	+d	GBM
				(>30 years)											
NI	+	+		+	attenuation	1	+d	+d	+d	GBM					
				(>30 years)											
MR	+	+		+	attenuation	1	+d	+d	+d	GBM,EBM					
				(>30 years)											
YG	+			+	attenuation	1	+d	+d	+d	GBM,EBM	1			+d	EBM
				(>30 years)											
NO	+			+	attenuation						1	+d	+d	+d	GBM,EBM
				(>30 years)											
MK	+			+	attenuation						1	+d	+d	+d	GBM
				(>30 years)											
OO	+			+	attenuation	1	+d	+d	+d	GBM					
				(>30 years)											
Normal males															
Family	Number of subjects examined		$\alpha 3$	$\alpha 4$	$\alpha 5$		Number of subjects examined		$\alpha 3$	$\alpha 4$	$\alpha 5$				
Group I															
OK															
OG	1		+d	+d	+d	GBM,EBM									
KA															
IN															
TO															
HO															
KO	1				+d	EBM									
YA															
SA															
MA															
Group II															
SI	1		+d	+d	+d	GBM	1					+d			EBM
OA							1					+d			EBM
YO							1					+d			EBM
SM							1		+d	+d		+d			GBM,EBM
TE															
SB															

Abbreviations are: +, strongly positive staining; \pm , slightly positive staining; -, negative staining; d, diffuse distribution; s, segmental distribution; GBM, glomerular basement membrane; EBM, epidermal basement membrane.

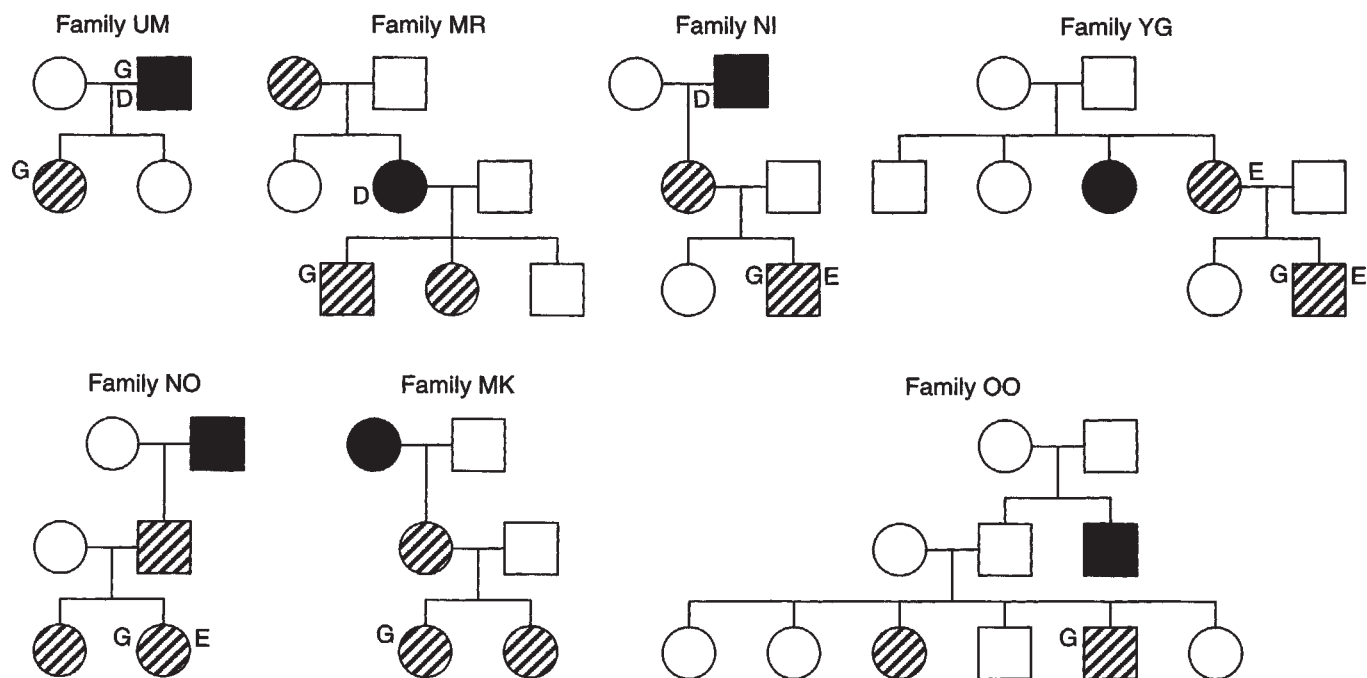

Fig. 1. Pedigrees in group III families. Squares (\square) and circles (\circ) denote males and females, respectively. Solid symbols (\blacksquare , \bullet) denote individuals with end-stage renal disease and white cross-hatched symbols (\boxtimes , \circ) indicate individuals with hematuria. G indicates subjects who had renal biopsy and E indicates subjects who had skin biopsy. D indicates subject with deafness.

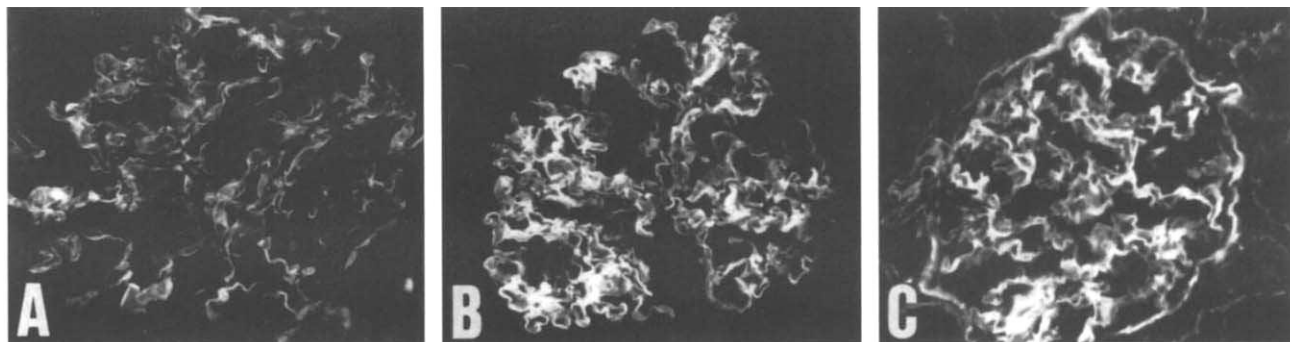

Fig. 2. Normal glomeruli stained with anti- $\alpha 3(\text{IV})$ (A), anti- $\alpha 4(\text{IV})$ (B) and anti- $\alpha 5(\text{IV})$ (C) antibodies. There is diffuse linear binding of anti- $\alpha 3(\text{IV})$, anti- $\alpha 4(\text{IV})$ and anti- $\alpha 5(\text{IV})$ antibodies to the GBM ($\times 270$).

$\alpha 1(\text{IV})$ and $\alpha 2(\text{IV})$ were clearly detected along the GBM and EBM in all family members examined.

The results of the indirect immunofluorescence studies of $\alpha 3(\text{IV})$, $\alpha 4(\text{IV})$ and $\alpha 5(\text{IV})$ in the GBM and EBM are presented in Table 1. A diffuse pattern of $\alpha 3(\text{IV})$, $\alpha 4(\text{IV})$ and $\alpha 5(\text{IV})$ was observed in the GBM of all normal family members examined (Fig. 2), and diffusely distributed $\alpha 5(\text{IV})$ was also present in the EBM of all normal family members examined (Fig. 6C).

In group I all male patients showed complete absence of the $\alpha 5(\text{IV})$ antigen from the GBM (Figs. 3C and 4C) and EBM (Fig. 7A). A segmental distribution of the $\alpha 5(\text{IV})$ antigen was observed in the GBM (Fig. 5C) and EBM (Fig. 7B) of all female patients. The male patients from families OK, OG, KA, TO and YA showed complete absence of the $\alpha 3(\text{IV})$ and $\alpha 4(\text{IV})$ antigens from the GBM (Fig. 3A and B), whereas diminished but diffuse staining of the GBM with anti- $\alpha 3(\text{IV})$ and $\alpha 4(\text{IV})$ antibodies was demon-

strated in male patients from families SA and MA, in which nephritis appeared milder (Fig. 4A and B). Female patients from families IN and HO exhibited a segmental distribution of $\alpha 3(\text{IV})$ and $\alpha 4(\text{IV})$ in the GBM (Fig. 5A and B). Dual label immunofluorescence in a female patient from family HO demonstrated that $\alpha 3(\text{IV})$ and $\alpha 5(\text{IV})$ were similarly distributed in her GBM, as were $\alpha 4(\text{IV})$ and $\alpha 5(\text{IV})$ (Fig. 8). Thus, $\alpha 5(\text{IV})$ was codistributed with $\alpha 3(\text{IV})$ and $\alpha 4(\text{IV})$ in this patient's GBM.

In group II, $\alpha 5(\text{IV})$ expression in both the GBM and EBM was completely absent in male patients from families SI and OA, and a segmental $\alpha 5(\text{IV})$ distribution was observed in the GBM and EBM of the female patient from family YO. The male patients from families SI and OA also showed a complete absence of the $\alpha 3(\text{IV})$ and $\alpha 4(\text{IV})$ antigens from the GBM, while the female patient from family YO showed a segmental distribution of $\alpha 3(\text{IV})$ and $\alpha 4(\text{IV})$. The expression pattern of the $\alpha 3(\text{IV})$, $\alpha 4(\text{IV})$



Fig. 3. Glomeruli of a group I male patient with severe nephritis (family OK) stained with anti- $\alpha 3$ (IV) (A), anti- $\alpha 4$ (IV) (B) and anti- $\alpha 5$ (IV) (C) antibodies. No binding of anti- $\alpha 3$ (IV), anti- $\alpha 4$ (IV) or anti- $\alpha 5$ (IV) antibodies to the GBM was observed ($\times 270$).

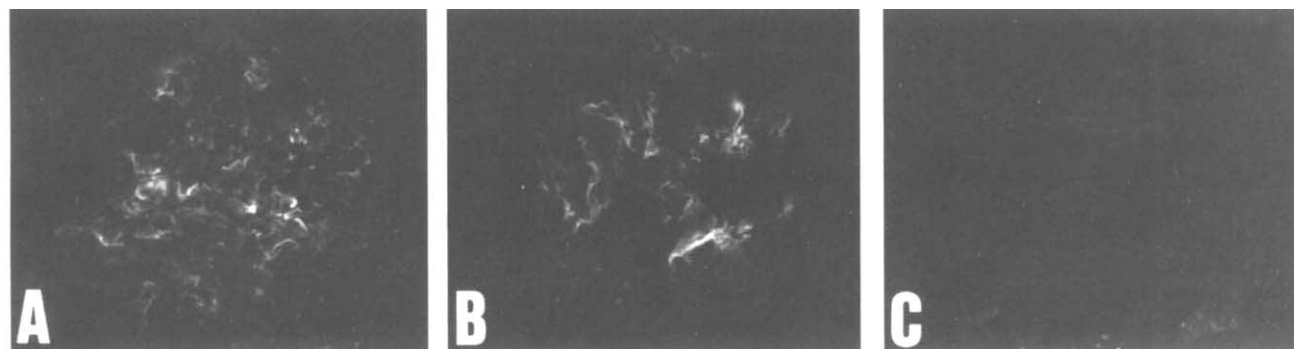

Fig. 4. Glomeruli of a group I male patient with mild nephritis (family SA) stained with anti- $\alpha 3$ (IV) (A), anti- $\alpha 4$ (IV) (B) and anti- $\alpha 5$ (IV) (C) antibodies. There was diminished binding of anti- $\alpha 3$ (IV) and anti- $\alpha 4$ (IV) to the GBM, but no binding of anti- $\alpha 5$ (IV) antibody ($\times 270$).



Fig. 5. Glomeruli of a group I female patient (family HO) stained with anti- $\alpha 3$ (IV) (A), anti- $\alpha 4$ (IV) (B) and anti- $\alpha 5$ (IV) (C) antibodies. There was segmental linear binding of anti- $\alpha 3$ (IV), anti- $\alpha 4$ (IV) and anti- $\alpha 5$ (IV) antibodies to the GBM ($\times 270$).

and $\alpha 5$ (IV) antigens in these three patients from group II was therefore identical to that in the group I patients. The mothers of the three group II patients with abnormal $\alpha 5$ (IV) expression showed normal expression of $\alpha 5$ (IV) in the EBM. The female patients from the other three families in group II demonstrated normal $\alpha 5$ (IV) expression in both the GBM and EBM. These female patients also showed normal expression of $\alpha 3$ (IV) and $\alpha 4$ (IV) as well as $\alpha 5$ (IV) in the GBM.

Families in group III expressed $\alpha 5$ (IV) in the GBM and EBM, and $\alpha 3$ (IV) and $\alpha 4$ (IV) in the GBM, in an identical pattern to that of normal controls.

$\alpha 1$ (IV) and $\alpha 2$ (IV) were also localized in Bowman's capsule, the tubular basement membrane and the vascular basement

membrane of kidney tissues from normal controls and all affected and unaffected individuals examined. $\alpha 3$ (IV) and $\alpha 4$ (IV) were also distributed occasionally in the tubular basement membrane and segments of Bowman's capsule of normal control kidney tissues. $\alpha 5$ (IV) was also detected in Bowman's capsule and the basement membranes of some tubules of normal control kidney tissues. The expression patterns of $\alpha 3$ (IV), $\alpha 4$ (IV) and $\alpha 5$ (IV) in Bowman's capsule and the tubular basement membrane, and the GBM were always identical in affected and unaffected individuals examined.

Skin tissues of four male and two female patients from families OK, OG, IN, HO, MA and SI, and two normal controls were examined by electron microscopy. These six patients showed

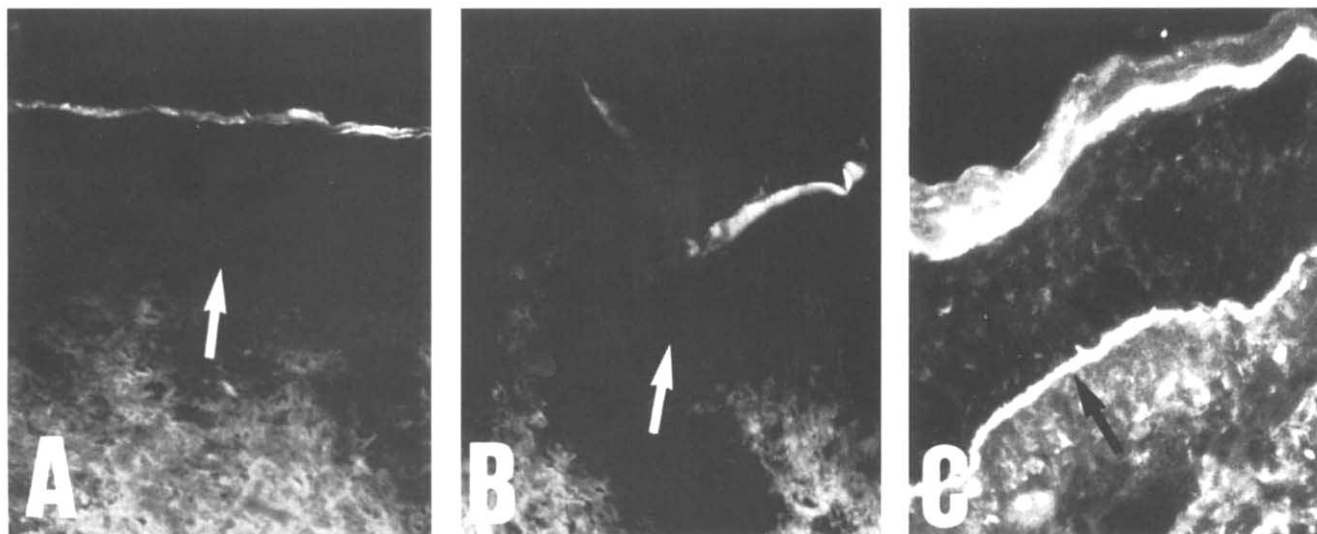

Fig. 6. Normal skin biopsy specimens stained with anti- $\alpha 3(\text{IV})$ (A), anti- $\alpha 4(\text{IV})$ (B) and anti- $\alpha 5(\text{IV})$ (C) antibodies. There is diffuse linear binding of anti- $\alpha 5(\text{IV})$ antibody to the epidermal basement membrane (EBM) (black arrow), but no binding of anti- $\alpha 3(\text{IV})$ and anti- $\alpha 4(\text{IV})$ antibodies to the EBM is observed (white arrow) ($\times 410$).

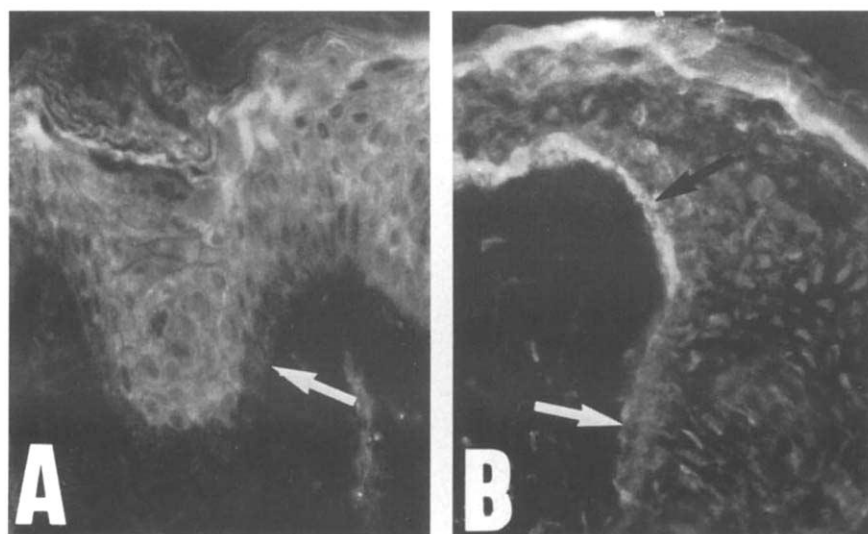

Fig. 7. Skin biopsy specimens from a group I male patient (family OK) (A) and a group I female patient (family OK) (B) stained with anti- $\alpha 5(\text{IV})$ antibody. No binding of anti- $\alpha 5(\text{IV})$ antibody to the EBM (white arrow) was observed in the male patient's skin (A) ($\times 410$). There was segmental binding of anti- $\alpha 5(\text{IV})$ antibody to the EBM in the female patient's skin (B) ($\times 410$). Note normal binding areas (black arrow) and no binding areas (white arrow) of the EBM.

abnormal expression of $\alpha 5(\text{IV})$ in the GBM and EBM and a widespread "basket weave" pattern of the GBM. The EBM was not different among these specimens (Fig. 9). The "basket weave" changes in the EBM were not observed.

Discussion

Alterations in antigenicity of the GBM have been previously reported in Alport syndrome [10, 16–23, 39, 41, 42]. After renal transplantation, some patients with Alport syndrome have developed anti-GBM nephritis in their renal allografts [17, 19, 21]. The patients' anti-GBM sera reacted with control kidneys, but not with the native kidney or the kidneys of other patients with Alport syndrome [17]. IgG in sera from patients with Goodpasture syndrome binds to normal GBM, but not to the GBM of some patients with Alport syndrome [16–18, 20]. These findings suggest the absence of GBM antigens, Alport and Goodpasture antigens

in some patients with Alport syndrome. The Goodpasture antigen is located in the NC1 domain of $\alpha 3(\text{IV})$ [24, 25], while the Alport antigen and the NC1 domain of $\alpha 5(\text{IV})$ are possibly the same or homologous molecules [26].

Families in group I are typical examples of Alport syndrome since a widespread basket weave pattern is present in the GBM of the patients, and nephritis is present in at least two members of each family. Four families (families OK, OG, KA and IN), in which neurosensory deafness is also present, are classical examples of Alport syndrome. All group I families showed an abnormal expression of $\alpha 5(\text{IV})$. Unaffected family members showed diffuse linear expression of $\alpha 5(\text{IV})$ in the GBM and EBM, however, male patients showed no reactivity of the GBM and EBM with anti- $\alpha 5(\text{IV})$ antibody and female patients exhibited segmental reactivity. The distribution of this $\alpha 5(\text{IV})$ defect is consistent with X-linked dominant transmission of an abnormal gene, and the

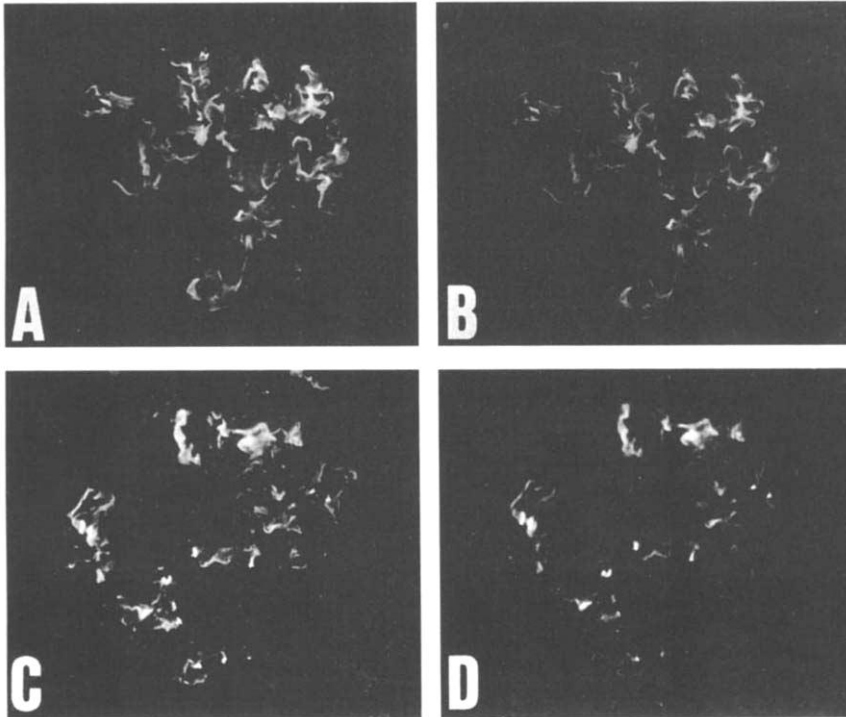

Fig. 8. Dual label immunofluorescence in a group I female patient (family HO) stained with anti- $\alpha 3(IV)$ (A) and anti- $\alpha 5(IV)$ (B) antibodies, and anti- $\alpha 4(IV)$ (C) and anti- $\alpha 5(IV)$ (D) antibodies. $\alpha 3(IV)$ and $\alpha 5(IV)$ were similarly distributed in the GBM, as were $\alpha 4(IV)$ and $\alpha 5(IV)$ ($\times 270$).

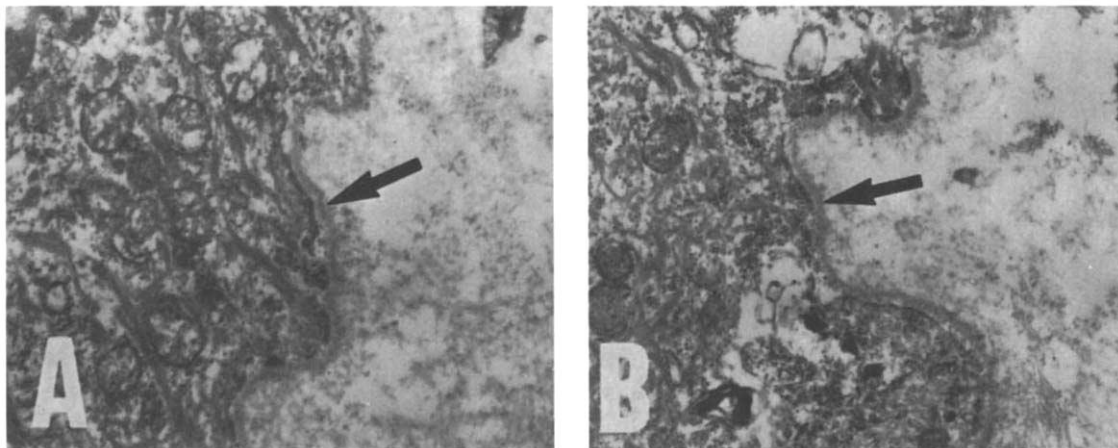

Fig. 9. Electron micrographs of normal skin (A) and skin of a group I male patients (family OK) (B). The "basket weave" changes were not observed in the epidermal basement membrane (EBM) (black arrows). There was no apparent abnormalities of the EBM ($\times 16,000$).

$\alpha 5(IV)$ gene is known to be located on the X-chromosome. Male patients, who only possess the abnormal $\alpha 5(IV)$ gene, produce only abnormal $\alpha 5(IV)$ which is not detected by anti- $\alpha 5(IV)$ monoclonal antibody. The $\alpha 5(IV)$ -producing cell in female patients may have either an active normal $\alpha 5(IV)$ gene or an active abnormal gene, depending on which X chromosome is randomly inactivated [22]. As a result, female patients have a mixture of normal and abnormal $\alpha 5(IV)$. Furthermore, a number of mutations have been found in the $\alpha 5(IV)$ gene in families with Alport syndrome [29, 30]. Therefore all the families in group I were considered to have an X-linked type inheritance mode. Autosomal dominant and autosomal recessive modes of inheritance have been reported [10–12], and recently mutations in the $\alpha 3(IV)$ and $\alpha 4(IV)$ genes have been identified in autosomal recessive Alport

syndrome [31]. However, the present findings indicate that a majority of families with Alport syndrome show an abnormal expression of $\alpha 5(IV)$ and an X-linked type of inheritance mode.

Patients in group II did not appear to have hereditary nephritis, because nephritis was lacking in their families. However, in our previous study, children with a widespread basket weave pattern of the GBM, with or without a family history of nephritis, showed a tendency to show a progressive disease course, more frequent occurrence of neurosensory deafness, and a more severe prognosis in boys [8]. We were not able to identify any other clinical or pathological features that distinguish such nonfamilial patients from Alport patients. Three patients in group II showed abnormal expression of $\alpha 5(IV)$ identical with the abnormal expression observed in group I. Their mothers showed normal $\alpha 5(IV)$

expression. We suspect that these three patients may represent new mutations in X-linked Alport syndrome. Analysis of the $\alpha 5(\text{IV})$ gene revealed a mutation in a female patient from family YO. This girl patient showed a segmental $\alpha 5(\text{IV})$ distribution in the GBM and EBM.

In the present study, abnormal expression of the $\alpha 5(\text{IV})$ antigen was always associated with abnormal expression of the $\alpha 3(\text{IV})$ and $\alpha 4(\text{IV})$ antigens in the GBM. Male patients showed complete loss of the $\alpha 3(\text{IV})$ and $\alpha 4(\text{IV})$ antigens in the families with severe disease and diminished expression in the families with mild disease. Female patients showed segmental expression of the $\alpha 3(\text{IV})$ and $\alpha 4(\text{IV})$ antigens. Dual-label immunofluorescence demonstrated that the $\alpha 3(\text{IV})$, $\alpha 4(\text{IV})$ and $\alpha 5(\text{IV})$ antigens were codistributed in the GBM. Abnormal expression of the $\alpha 5(\text{IV})$ antigen in the skin, where $\alpha 3(\text{IV})$ and $\alpha 4(\text{IV})$ are normally absent, and the presence of $\alpha 3(\text{IV})$ and $\alpha 4(\text{IV})$ in the glomeruli of some male patients without $\alpha 5(\text{IV})$ antigen suggest that a defect of $\alpha 5(\text{IV})$ leads to defect of $\alpha 3(\text{IV})$ and $\alpha 4(\text{IV})$ in the GBM. The mechanism of the abnormal $\alpha 3(\text{IV})$ and $\alpha 4(\text{IV})$ expression in patients with abnormal $\alpha 5(\text{IV})$ has been discussed by Kashtan et al [43] and Reeders [44], but remains to be established. Although primary abnormalities may be present in the $\alpha 5(\text{IV})$ gene, the severity of the disease is associated with the expression of $\alpha 3(\text{IV})$ and $\alpha 4(\text{IV})$. Gubler, Antignac and Knebelmann [45] recently reported that absence of $\alpha 3(\text{IV})$ antigen was a marker of severe juvenile forms of Alport syndrome.

In contrast to group I patients, all patients in group III showed normal expression of the $\alpha 3(\text{IV})$, $\alpha 4(\text{IV})$ and $\alpha 5(\text{IV})$ antigens. Group III patients were characterized by a thin GBM. The relationship between thin GBM disease and Alport syndrome is unknown. Progression may be evident from thinning of the GBM to basket weave changes in the GBM in some patients, as in our male patient of family MA in group I. His first biopsy at the age of seven years showed widespread attenuation of the GBM without a basket weave change, but his second biopsy at the age of 15 years showed a widespread basket weave change. Therefore, it is possible that thin GBM disease and Alport syndrome may be variants of the same disease [44]. However, the present study showed that thin GBM disease and Alport syndrome are different diseases in the majority of patients.

The expression patterns of $\alpha 5(\text{IV})$ in the GBM and EBM were always identical. Therefore immunohistochemical examination of skin biopsy specimens could be of diagnostic value. A diagnosis of X-linked Alport syndrome can be made by means of skin biopsy using anti- $\alpha 5(\text{IV})$ antibody in male patients. However, the use of skin biopsy for X-linked Alport syndrome should be cautious in female patients with hematuria. Because of mosaicism a normal result does not unequivocally exclude heterozygosity. The basket weave changes in the EBM were not observed in patients with a widespread basket weave pattern of the GBM. Our observations agree with the observations of Kashtan et al [46], who also found no apparent abnormalities in the EBM of Alport patients.

In conclusion, the heterogeneity of hereditary nephritis reflects the variety of aberrant expression of $\alpha 3(\text{IV})$, $\alpha 4(\text{IV})$ and $\alpha 5(\text{IV})$, and immunohistochemical examination of $\alpha 5(\text{IV})$ in the EBM is useful for diagnosis of X-linked Alport syndrome.

Acknowledgments

The authors are grateful to Dr. J. Wieslander (Statens Seruminstitut, Copenhagen, Denmark) for kindly providing anti- $\alpha 1(\text{IV})$, anti- $\alpha 2(\text{IV})$,

anti- $\alpha 3(\text{IV})$ and MAb17 antibodies, and Dr. R.J. Butkowski (University of Minnesota, Minnesota, USA) for kindly providing anti- $\alpha 4(\text{IV})$ antibody (MAb85). This work was supported by a grant for "Progressive Renal Disease" from the Ministry of Health and Welfare research project for "Specially selected diseases."

Reprint requests to Dr. Norishige Yoshikawa, Department of Pediatrics, Kobe University School of Medicine, 5-1 Kusunoki-cho 7 chome, Chuo-ku, Kobe, 650 Japan.

References

- ALPORT AC: Hereditary familial congenital haemorrhagic nephritis. *Br Med J* 1:504-506, 1927
- HINGLAIS N, GRÜNFELD JP, BOIS E: Characteristic ultrastructural lesion of the glomerular basement membrane in progressive hereditary nephritis (Alport's syndrome). *Lab Invest* 27:473-487, 1972
- SPEAR GS, SLUSSER RJ: Alport's syndrome. Emphasizing electron microscopic studies of the glomerulus. *Am J Pathol* 69:213-224, 1972
- CHURG J, SHERMAN RL: Pathologic characteristics of hereditary nephritis. *Arch Pathol* 95:374-379, 1973
- YOSHIKAWA N, CAMERON AH, WHITE RH: The glomerular basal lamina in hereditary nephritis. *J Pathol* 135:199-209, 1981
- YOSHIKAWA N, WHITE RH, CAMERON AH: Familial hematuria; clinico-pathological correlations. *Clin Nephrol* 17:172-182, 1982
- HABIB R, GUBLER MC, HINGLAIS N, NOEL LH, DROZ D, LEVY M, MAHIEU P, FOIDART JM, PERRIN D, BOIS E, GRÜNFELD JP: Alport's syndrome: Experience at Hôpital Necker. *Kidney Int* 21 (Suppl 11):S20-S28, 1982
- YOSHIKAWA N, MATSUYAMA S, ITO H, HAJIKANO H, MATSUO T: Nonfamilial hematuria associated with glomerular basement membrane alterations characteristic of hereditary nephritis: Comparison with hereditary nephritis. *J Pediatr* 111:519-524, 1987
- YOSHIKAWA N, ITO H, MATSUYAMA S, HAJIKANO H, OKADA S, MATSUO T: Hereditary nephritis in children with and without characteristic glomerular basement membrane alterations. *Clin Nephrol* 30:122-127, 1988
- GRÜNFELD JP: The clinical spectrum of hereditary nephritis [clinical conference]. *Kidney Int* 27:83-92, 1985
- FEINGOLD J, BOIS E, CHOMPRET A, BROYER M, GUBLER MC, GRÜNFELD JP: Genetic heterogeneity of Alport syndrome. *Kidney Int* 27:672-677, 1985
- ATKIN CL, GREGORY MC, BORDER WA: Alport syndrome (chapt 19), in *Diseases of the Kidney* (4th ed), edited by SCHRIER RW, GOTTSCHALK CW, Boston, Little, Brown, 1988, pp 617-641
- JOHANSSON C, BUTKOWSKI RJ, WIESLANDER J: The structural organization of type IV collagen. Identification of three NC1 populations in the glomerular basement membrane. *J Biol Chem* 267:24533-24537, 1992
- ZHOU J, MOCHIZUKI T, SMEETS H, ANTIGNAC C, LAURILA P, PAAPE AD, TRYGGVASON K, REEDERS ST: Deletion of the paired $\alpha 5(\text{IV})$ and $\alpha 6(\text{IV})$ collagen genes in inherited smooth muscle tumors. *Science* 261:1167-1169, 1993
- TIMPL R, WIEDEMANN H, VAN DELDEN V, FURTHMAYR H, KUHN K: A network model for the organization of type IV collagen molecules in basement membranes. *Eur J Biochem* 120:203-211, 1981
- OLSON DL, ANAND SK, LANDING BH, HEUSER E, GRUSHKIN CM, LIEBERMAN E: Diagnosis of hereditary nephritis by failure of glomeruli to bind anti-glomerular basement membrane antibodies. *J Pediatr* 96:697-699, 1980
- MCCOY RC, JOHNSON HK, STONE WJ, WILSON CB: Absence of nephritogenic GBM antigen(s) in some patients with hereditary nephritis. *Kidney Int* 21:642-652, 1982
- JENIS EH, VALESKI JE, CALCAGNO PL: Variability of anti-GBM binding in hereditary nephritis. *Clin Nephrol* 15:111-114, 1981
- MILLNER DS, PIERIDES AM, HOLLEY KE: Renal transplantation in Alport's syndrome: Anti-glomerular basement membrane glomerulonephritis in the allograft. *Mayo Clin Proc* 57:35-43, 1982
- JERAJ K, KIM Y, VERNIER RL, FISH AJ, MICHAEL AF: Absence of Goodpasture's antigen in male patients with familial nephritis. *Am J Kidney Dis* 2:626-629, 1983
- JERAJ K, FISH AJ, YOSHIKAWA N, MICHAEL AF: Development and heterogeneity of antigens in the immature nephron. Reactivity with

- human anti-glomerular basement membrane autoantibodies. *Am J Pathol* 117:180-183, 1984
22. KASHTAN CE, FISH AJ, KLEPPEL MM, YOSHIOKA K, MICHAEL AF: Nephritogenic antigen determinants in epidermal and renal basement membranes of kindreds with Alport-type familial nephritis. *J Clin Invest* 78:1035-1044, 1986
 23. KASHTAN CE, ATKIN CL, GREGORY MC, MICHAEL AF: Identification of variant Alport phenotypes using an Alport-specific antibody probe. *Kidney Int* 36:669-674, 1989
 24. SAUS J, WIESLANDER J, LANGEVELD JP, QUINONES S, HUDSON BG: Identification of the Goodpasture antigen as the $\alpha 3(\text{IV})$ chain of collagen IV. *J Biol Chem* 263:13374-13380, 1988
 25. TURNER N, MASON PJ, BROWN R, FOX M, POVEY S, REES A, PUSEY CD: Molecular cloning of the human Goodpasture antigen demonstrates it to be the $\alpha 3$ chain of type IV collagen. *J Clin Invest* 89:592-601, 1992
 26. KLEPPEL MM, FAN WW, CHEONG HI, KASHTAN CE, MICHAEL AF: Immunochemical studies of the Alport antigen. *Kidney Int* 41:1629-1637, 1992
 27. MORRISON KE, MARIYAMA M, YANG FT, REEDERS ST: Sequence and localization of a partial cDNA encoding the human $\alpha 3$ chain of type IV collagen. *Am J Hum Genet* 49:545-554, 1991
 28. HOSTIKKA SL, EDDY RL, BYERS MG, HOYHTYA M, SHOWS TB, TRYGGVASON K: Identification of a distinct type IV collagen α chain with restricted kidney distribution and assignment of its gene to the locus of X chromosome-linked Alport syndrome. *Proc Natl Acad Sci USA* 87:1606-1610, 1990
 29. BARKER DF, HOSTIKKA SL, ZHOU J, CHOW LT, OLIPHANT AR, GERKEN SC, GREGORY MC, SKOLNICK MH, ATKIN CL, TRYGGVASON K: Identification of mutations in the COL4A5 collagen gene in Alport syndrome. *Science* 248:1224-1227, 1990
 30. TRYGGVASON K, ZHOU J, HOSTIKKA SL, SHOWS TB: Molecular genetics of Alport syndrome. *Kidney Int* 43:38-44, 1993
 31. MOCHIZUKI T, MARIYAMA M, SMEETS HJM, LEMMINK HH, PIRSON Y, VERELLEN C, ANTIGNAC C, GUBLER MC, REEDERS ST: Identification of mutations in the $\alpha 3$ and $\alpha 4$ type IV collagen genes in autosomal recessive Alport syndrome. (abstract) *J Am Soc Nephrol* 4:819, 1993
 32. YOSHIKAWA N, HASHIMOTO H, KATAYAMA Y, YAMADA Y, MATSUO T: The thin glomerular basement membrane in children with haematuria. *J Pathol* 142:253-257, 1984
 33. BUTKOWSKI RJ, WIESLANDER J, KLEPPEL MM, MICHAEL AF, FISH AJ: Basement membrane collagen in the kidney: Regional localization of novel chains related to collagen IV. *Kidney Int* 35:1195-1202, 1989
 34. JOHANSSON C, BUTKOWSKI RJ, WIESLANDER J: Characterization of monoclonal antibodies to the globular domain of collagen IV. *Connect Tissue Res* 25:229-241, 1991
 35. KLEPPEL MM, MICHAEL AF: Expression of novel basement membrane components in the developing human kidney and eye. *Am J Anat* 187:165-174, 1990
 36. KLEPPEL MM, SANTI PA, CAMERON JD, WIESLANDER J, MICHAEL AF: Human tissue distribution of novel basement membrane collagen. *Am J Pathol* 134:813-825, 1989
 37. SADO Y, KAGAWA M, RAUF S, NAITO I, MORITOH C, OKIGAKI T: Isologous monoclonal antibodies can induce anti-GBM glomerulonephritis in rats. *J Pathol* 168:221-227, 1992
 38. MATSUKURA H, INABA S, OKADA T, NAITO I, KAGAWA M, SADO Y: Monoclonal anti- $\alpha 4$ chain of type IV collagen in Alport syndrome. (abstract) *Proceeding of the 36th Annual Meeting of Japanese Society of Nephrology*, 1993 p 367
 39. YOSHIOKA K, HINO S, TAKEMURA T, MAKI S, WIESLANDER J, TAKEKOSHI Y, MAKINO H, KAGAWA M, SADO Y, KASHTAN CE: Type IV collagen $\alpha 5$ chain: Normal distribution and abnormalities in X-linked Alport syndrome revealed by monoclonal antibody. *Am J Pathol* 144:986-996, 1994
 40. YOSHIOKA K, MICHAEL AF, VELOSA J, FISH AJ: Detection of hidden nephritogenic antigen determinants in human renal and nonrenal basement membranes. *Am J Pathol* 121:156-165, 1985
 41. SAVAGE CO, PUSEY CD, KERSHAW MJ, CASHMAN SJ, HARRISON P, HARTLEY B, TURNER DR, CAMERON JS, EVANS DJ, LOCKWOOD CM: The Goodpasture antigen in Alport's syndrome: Studies with a monoclonal antibody. *Kidney Int* 30:107-112, 1986
 42. SAVAGE CO, REED A, KERSHAW M, PINCOTT J, PUSEY CD, DILLON MJ, BARRATT TM, LOCKWOOD CM: Use of a monoclonal antibody in differential diagnosis of children with haematuria and hereditary nephritis. *Lancet* 1:1459-1461, 1986
 43. KASHTAN CE, KLEPPEL MM, BUTKOWSKI RJ, MICHAEL AF, FISH AJ: Alport syndrome, basement membranes and collagen. *Pediatr Nephrol* 4:523-532, 1990
 44. REEDERS ST: Molecular genetics of hereditary nephritis [clinical conference]. *Kidney Int* 42:783-792, 1992
 45. GUBLER MC, ANTIGNAC C, KNEBELMANN B: Inherited glomerular disease (chapt 28), in *Pediatric Nephrology* (3rd ed), edited by HOLLI-DAY MA, BARRATT TM, AVNER ED, Baltimore, Williams & Wilkins, 1994, pp 515-536
 46. KASHTAN CE, TOCHIMARU H, SIBLEY RK, MICHAEL AF, VERNIER RL: Hereditary nephritis (Alport's syndrome) and benign recurrent hematuria (thin glomerular basement membrane disease) (chapt 38), in *Renal Pathology with Clinical and Functional Correlations*, edited by TISHER CC, BRENNER BM, Philadelphia, J.B. Lippincott Company, 1989, pp 1164-1190