

Available online at www.sciencedirect.com

ScienceDirect

journal homepage: www.e-fjs.com

CASE REPORT

Looping of a central venous catheter during pediatric cardiac surgery



Shih-Yu Huang^a, Chi-Hsiang Huang^b, Yih-Giun Cherng^{a,c},
Hung-Chi Chang^{a,*}

^a Department of Anesthesiology, Shuang Ho Hospital, Taipei Medical University, New Taipei City, Taiwan, ROC

^b Department of Anesthesiology, National Taiwan University Hospital, Taipei, Taiwan, ROC

^c Department of Anesthesiology, School of Medicine, College of Medicine, Taipei Medical University, Taipei, Taiwan, ROC

Received 27 March 2013; received in revised form 1 May 2013; accepted 18 June 2013

Available online 27 August 2013

KEYWORDS

central venous catheter;
looping;
pediatric cardiac surgery

Summary Although several complications with central venous catheters have been discussed extensively, intravascular migration is uncommon and often goes unrecognized during surgery. We present a case of central venous catheter looping into the left innominate vein after cardiopulmonary bypass during pediatric cardiac surgery. The clinical signs of a lack of backflow from the central venous catheter and different catheter tip positions on transesophageal echocardiography should alert clinicians to the possibility of intravascular migration. Copyright © 2013, Taiwan Surgical Association. Published by Elsevier Taiwan LLC. All rights reserved.

1. Introduction

Central venous catheter (CVC) placement is an essential monitoring procedure during pediatric cardiac surgery. It is often used to provide hemodynamic information and drug

delivery to the central circulation. Although several complications of CVC have been discussed extensively, intravascular migration is uncommon and often goes unrecognized during surgery. We present a case of CVC looping into the left innominate vein after cardiopulmonary bypass (CPB) during pediatric cardiac surgery, and describe the warning signs that must alert clinicians.

2. Case report

A 10-year-old girl, 28 kg in weight and 142 cm in height, was scheduled for surgical excision of a left atrial mass

* Corresponding author. Department of Anesthesiology, Shuang Ho Hospital, Taipei Medical University, Number 291, Zhongzheng Road, Zhonghe District, New Taipei City, Taiwan, ROC.

E-mail address: geniusgigi@gmail.com (H.-C. Chang).

diagnosed by transthoracic echocardiography. Her physical examination was unremarkable. A written preoperative consent for anesthesia including CVC and transesophageal echocardiography (TEE) placement was obtained. After induction of general anesthesia and endotracheal intubation, a 5.5F triple-lumen central venous catheter (Arrow International, Inc, Reading, PA, USA) was inserted via the right internal jugular vein using the Seldinger technique. Cannulation of the vein was completed in one attempt, and the free flow of blood was confirmed by aspiration from all of the lumens. The monitor displayed a normal central venous pressure waveform. A pediatric TEE probe was placed easily into the esophagus, and a TEE examination was performed to confirm the presence of a large left atrial mass with a stalk attached to the inferior part of the interatrial septum. The midesophageal bicaval view was obtained to locate the catheter tip 1.0 cm below the superior vena cava-right atrial (SVC-RA) junction (Fig. 1). CPB was established through aortic and bicaval cannulation with both cavae encircled and snared. After the surgeon excised the left atrial mass by using the transseptal approach technique, weaning from the CPB was achieved by dopamine administration. A repeat TEE was performed and the catheter tip could not be visualized in the bicaval view. There was no aspiration of blood through the proximal lumen of the CVC, however, fluid and drug infusions were still feasible. Later, looping of the CVC into the distal portion of the left innominate vein was discovered via a chest radiograph in the intensive care unit (Fig. 2). The central line remained *in situ* for 4 days until dopamine therapy was discontinued. The patient had an uneventful recovery and left the hospital in 8 days.

3. Discussion

Central vein cannulation is standard practice during cardiac surgical procedures. Although intravascular migra-

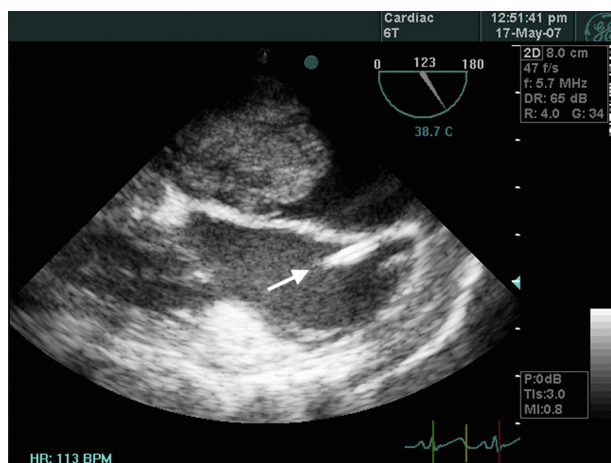

Figure 1 In the midesophageal bicaval view, the catheter tip (arrow) is visible 1.0 cm below the superior vena cava–right atrial junction.

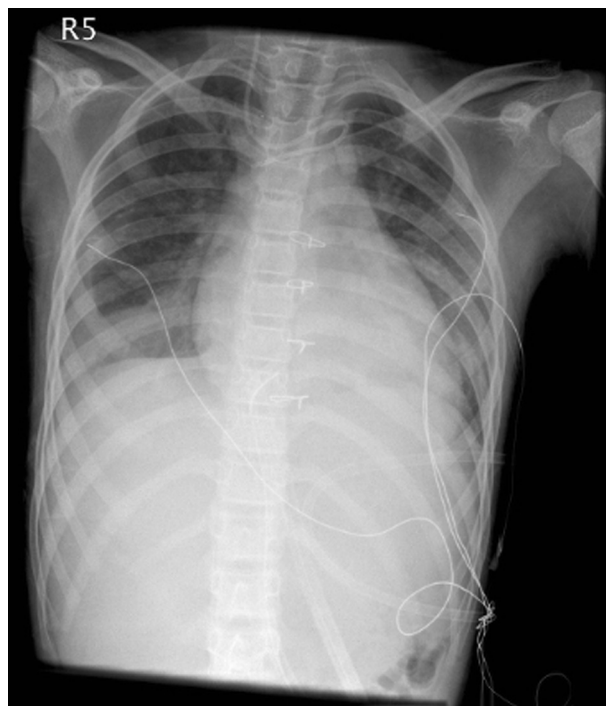

Figure 2 Chest radiograph showing looping of the central venous catheter into the distal portion of the left innominate vein.

tion of the central vein cannula, including catheter looping or knotting, has been described, it has mostly been observed during pulmonary artery catheterization or right-sided subclavian vein catheterization.^{1–3} In pediatric cardiac surgery, insertion of a CVC via the internal jugular vein is often used instead of pulmonary artery catheterization. Therefore, CVC migration is an unusual intraoperative complication that conveys erroneous hemodynamic information and causes difficulty in the transfusion of drugs and fluid. The exact cause of this migration is uncertain. Previous research has suggested that a physical force acting on the catheter might displace the catheter backwards and upwards. Misra et al⁴ reported a case of CVC looping caused by the SVC cannula pushing the CVC upward during cardiac surgery. In this case, we also hypothesize that the CPB with bicaval cannulation might have contributed to the complication. The SVC cannula passing through the right atrial appendage might have pushed the CVC upward, resulting in the looping of the catheter. In addition, the insertion length of the CVC was too great, and could have been a factor. Andropoulos et al⁵ reported that TEE can be used to guide CVC positioning in pediatric cardiac surgery. The clinical signs of a lack of backflow from the CVC and different catheter tip positions on TEE should alert clinicians to the possibility of intravascular migration after CPB during pediatric cardiac surgery. However, the use of fluoroscopy is the most appropriate way to prove that the CVC is properly positioned when encountering signs of migration. It was fortunate that the CVC looping in this case did not cause any significant harm to the patient.

References

1. Juneja R, Mehta Y. Looping of a subclavian catheter: an unusual presentation. *J Cardiothorac Vasc Anesth*. 1994;8: 255–257.
2. Bagul NB, Menon NJ, Pathak R, Platts A, Hamilton G. Knot in the cava—An unusual complication of swan-ganz catheters. *Eur J Vasc Endovasc Surg*. 2005;29:651–653.
3. Karapinar B, Cura A. Complications of central venous catheterization in critically ill children. *Pediatr Int*. 2007;49:593–599.
4. Misra S, Sinha PK. An unusual case of looping of the central venous catheter: who is the culprit? *J Cardiothorac Vasc Anesth*. 2008;22:336–337.
5. Andropoulos DB, Stayer SA, Bent ST, et al. A controlled study of transesophageal echocardiography to guide central venous catheter placement in congenital heart surgery patients. *Anesth Analg*. 1999;89:65–70.