

Longwave Ultraviolet Radiation (UVA, 320–400 nm)-Induced Tan Protects Human Skin Against Further UVA Injury

Randall J. Margolis, M.D., Margaret Sherwood, Dan J. Maytum, Richard D. Granstein, M.D., Martin A. Weinstock, M.D., Ph.D., John A. Parrish, M.D., and Richard W. Gange, M.D.

Wellman Laboratories of Photomedicine, Department of Dermatology, Massachusetts General Hospital and Harvard Medical School, Boston, Massachusetts (RJM, MS, DJM, RDG, JAP, RWG), and Departments of Medicine (Dermatology), Veterans Administration Medical Center, Roger Williams General Hospital and Brown University, Providence, Rhode Island, U.S.A. (MAW)

The protective effect of a UVA (320–400 nm) induced tan against cutaneous injury by further UVA-irradiation was studied by evaluating the histopathologic changes in tanned and untanned normal human buttock skin 24 h after exposure to 2 and 4 minimal erythema doses of UVA.

In each subject there were fewer polymorphonuclear leukocytes and less endothelial cell prominence and vessel wall necrosis in the UVA tanned skin than in the untanned UVA-irradiated skin. In the tanned control and tanned UVA-irradiated skin there was a prominent mononuclear cell inflam-

matory infiltrate that was much greater than in untanned skin. In immunoperoxidase stained tissue sections, the mononuclear cells were predominantly T cells, and in all of the specimens the number of phenotypic helper/inducer cells exceeded the phenotypic cytotoxic/suppressor cells.

This demonstrates that a UVA tan provides photoprotection against acute UVA exposure. In addition, tanning, with or without further UVA-irradiation, was associated with a mononuclear cell inflammatory infiltrate. *J Invest Dermatol* 93:713–718, 1989

Human exposure to UVA (320–400 nm) radiation is increasing because of growing use of UVA "sun" tanning parlors, and the increased effectiveness of UVB (280–320 nm) sunscreens, which allow for more prolonged sun exposure and increased selective exposure to UVA.

Although UVA is about 1000 times less erythemogenic than UVB, there is about 100 times more UVA than UVB in sunlight, and there is evidence to suggest that chronic UVA exposure not only contributes to the carcinogenic effects of sunlight but also has a role in aging of the skin [1–4].

UVA predominantly affects the dermis, while UVC (200–280 nm) and UVB primarily affect the epidermis when, given in equally erythemogenic doses [5]. Miescher first observed that suberythemogenic doses of UVA to the skin caused endothelial cell necrosis with minimal injury to the epidermis [6]. Since then other investigators have observed endothelial cell damage in UVA- but not UVC- or UVB-irradiated specimens [5,7–9].

Although UVA effectively induces a tan, the resulting pigment is poorly protective against UVB induced erythema when compared to a visually similar UVB-induced tan [10]. This finding may be accounted for by the fact that there is no epidermal thickening in a UVA tan, and the increased melanin is predominantly in the basal layer, whereas in a UVB tan the epidermis is thickened and the pigment is distributed throughout the epidermis and stratum corneum, thereby affording better optical protection [11].

We have undertaken this study to determine if a UVA tan protects against acute dermal injury induced by further UVA-radiation using vascular damage and inflammation as our end-points.

MATERIALS AND METHODS

Subjects Seven healthy Caucasians (six male and one female, 26 to 46 years of age) were enrolled in the study after giving informed consent. Three volunteers had skin type I or II and four had skin type III or IV [12]. None of the volunteers was on any medication, and none had a history of an abnormal reaction to sun exposure. The initial UVA tanning and the subsequent acute UVA irradiation were performed on normal buttock skin.

UVA Source A high intensity UVA-radiation source (UVASUN 2000, Mutzhas Co., Munich, West Germany) that emits predominantly between 340–450 nm was used. An Optronics 742 spectroradiometer (Optronics Laboratories, Inc., Orlando, FL) showed that visible light (400–800 nm) made up approximately 25% of the total radiant energy, and no radiation below 340 nm was detected. The

Manuscript received January 24, 1989; accepted for publication July 28, 1989.

This work was supported by NIH grant 5R29AR35296 (RWG), NIH Clinical Investigation Award AR01425-04 (RDG), and by the Arthur O. and Gullan M. Wellman Foundation.

Abstract previously published: Margolis RJ, Maytum DJ, Granstein RD, Parrish JA, Gange RW: Photochem Photobiol 43:865 (A), 1986.

Reprint requests to: Randall J. Margolis, M.D., Boston University School of Medicine, Department of Dermatology, 80 East Concord Street, Boston, MA 02118-2394.

Abbreviations:

- CD: cluster of differentiation
- H&E: hematoxylin and eosin
- IL-1: interleukin-1
- MED: minimal erythema dose
- MNC: mononuclear inflammatory cells
- PBS: phosphate-buffered saline
- PMN: polymorphonuclear leukocytes
- TNF: tumor necrosis factor
- UVA: long ultraviolet
- UVB: middle ultraviolet
- UVC: short ultraviolet

UVA-irradiance averaged 36 mW/cm² over a 12 × 10 cm square field, with a uniformity of ± 10%.

Radiometry was performed before each exposure using an International Light (International Light, Newburyport, MA) broadband UVA detector with a peak sensitivity at 360 nm and an International Light 1700 radiometer.

Experimental Protocol The minimal erythema dose (MED) of UVA-radiation was determined by exposing buttock skin to increasing doses of UVA radiation, beginning at 20 J/cm², with 10 J/cm² increments. Erythema was assessed 24 h later, and the lowest dose of irradiation that resulted in erythema filling the exposure site was considered to be the MED. The MED of the seven volunteers varied between 30–50 J/cm², depending on their skin type. The UVA tan was induced on three 2 × 3 cm sites on the buttock of each volunteer by exposure to 1 MED of UVA-radiation on days 1, 3, 5, and 8. In each subject with type III or IV skin, the tanning exposures resulted in moderate uniform pigmentation with well-defined margins. In skin type I or II subjects, the tan was not as dark, but was uniform and had well-defined margins. One week after the last tanning exposure, 1 × 1 cm sites on tanned and untanned skin were exposed to 2 and 4 MED of UVA.

Tissue Preparation Twenty-four hours after acute UVA exposure, six 4-mm trephine biopsies were obtained from each of the seven patients, using 2% xylocaine without epinephrine for intra-dermal anesthesia. Four specimens were from tanned and untanned sites acutely exposed to 2 and 4 MED of UVA. The other two specimens came from tanned and untanned control skin. Each biopsy specimen was bisected. One-half of the specimen was fixed in 10% buffered formalin. It was then routinely processed, and the hematoxylin and eosin (H&E) stained tissue sections were examined by light microscopy. The other half of the tissue specimen was immediately frozen in OCT compound (Ames Co., Division of Miles Laboratories, Inc., Elkhart, IN), and stored at -70°C. Four-micrometer cryostat tissue sections were air-dried, fixed in acetone for 10 min, then rinsed with phosphate-buffered saline (PBS). Tissue sections were then stained with monoclonal antibodies using a three-step avidin-biotin immunoperoxidase technique [13]. The sections were preincubated in normal horse serum for 20 min and then incubated for 1 h with optimal concentrations of the murine-derived monoclonal antibodies listed below. This was followed by incubation with biotinylated horse anti-mouse immunoglobulin for 30 min and an avidin-biotinylated peroxidase complex (Vector Laboratories, Inc., Burlingame, CA) for 45 min. Sections were then stained by incubation with 3-amino-9-ethylcarbazole (Aldrich Chemical Co., Milwaukee, WI) and hydrogen peroxide until a visible reaction product developed. They were then counter-stained with Gill's triple strength hematoxylin and examined by light microscopy [14].

The primary antibodies used were OKT6, OKM1, OKT8 (Ortho Diagnostic Systems, Raritan, NJ), anti-HLA-DR, Leu-3a, Leu 4, and Leu 10 (Becton-Dickinson Monoclonal Center, Inc., Mountain View, CA) (Table I) [15].

Evaluation of Specimens and Analysis of Data Both the H&E and immunoperoxidase stained tissue sections were viewed in a coded manner. Each H&E stained tissue section was evaluated for epidermal thickness, dyskeratotic "sunburn" cells, maturation disorder, melanocyte shape and prominence of dendrites, and pigmentation of keratinocytes. The dermal inflammatory cell infiltrate in all of the tissue specimens was quantified using an ocular grid at 40× magnification, and counting the number of polymorphonuclear leukocytes (PMN) and mononuclear inflammatory cells (MNC) in four 0.0313 mm² fields in both the upper and lower dermis. Cell numbers were expressed as cells per mm² [16]. In the immunoperoxidase stained tissue sections, the number of epidermal Langerhans cells, as stained by CD1a and anti-HLA-DR antibodies, were counted per linear mm of epidermis. The dermal MNC infiltrate was evaluated in a semiquantitative manner by comparing immunoperoxidase stained to unstained cells. The stained cells were graded

Table I. Monoclonal Antibodies

Monoclonal antibody	Class	Cluster of differentiation	Reactivity with mononuclear cells
Anti-Leu-4	IgG1	CD3	Pan T cells
Anti-Leu-3a	IgG1	CD4	Helper/inducer T cells (T cells reactive with class II MHC antigens)
			monocytes/macrophages
Anti-T8 (OKT8)	IgG2a	CD8	Cytotoxic/suppressor T cells
Anti-T6 (OKT6)	IgG1	CD1a	Langerhans cells (cortical thymocytes)
Anti-M1 (OKM1)	IgG2b	CD11	Monocytes, NK cells, granulocytes
Anti-HLA-DR (BD1a)	IgG2a	—	Pan B cells (not in tissue plasma cells), activated T cells, Langerhans cells and interdigitating reticulum cells, monocytes/macrophages, endothelial cells; certain epithelial cells
Anti-HLA-DQ (Leu10)	IgG1	—	B cells, monocytes/macrophages, T cell blasts, dendritic cells

on a scale of 1–4+. (1+ = 0–25%, 2+ = 26–50%, 3+ = 51–75%, 4+ = 76–100% stained cells). The immunoperoxidase studies were done on six of seven subjects; one of the anti-HLA-DR stained specimens was inadequate. The effects of a UVA tan and the dose of acute UVA irradiation on quantitative cell counts were assessed by three-way mixed effects analysis of variance. This statistical technique evaluates the effect of the independent variable of interest (i.e., UVA tan or dose of acute UVA-irradiation) after adjusting for the effect of the other independent variable and the variation among subjects. Paired t-tests were used for the comparisons between tanned and untanned control specimens. Unpaired t-tests were used for univariate comparisons between subjects of different skin types [17].

RESULTS

In the untanned control skin, the epidermis was 4–10 cell layers thick, and melanin granules were seen in the cytoplasm of some of the keratinocytes in the lower half of the epidermis. The melanocytes had small round or crescent shaped nuclei, with very scant cytoplasm and no visible pigment.

In the tanned control specimens, the epidermis was 4–12 cell layers thick with scant intra- and intercellular edema, and there was more keratinocytic pigmentation in the lower half of the epidermis than seen in untanned controls. The melanocytes were enlarged. They had round to oval pale nuclei with uniformly dispersed chromatin and increased cytoplasm with elongated dendrites which contained some fine melanin pigment. In the dermis there was scant perivascular edema and vasodilation, with some thickening of the vessel walls in the superficial dermis. A perivascular MNC infiltrate was present in the upper and mid dermis.

In the acutely irradiated untanned skin, the most striking findings were in the dermis. There was infarctive necrosis and loss of endothelial cells in some of the superficial capillary venules and vessels in the superficial venular plexus. Other vascular changes included vasodilation and endothelial cell prominence extending into the mid dermis. There was a prominent infiltrate of PMN, along with some MNC in the upper and mid dermis. These changes were most prominent after exposure to 4 MED of UVA-radiation. The epi-

dermis was 4–11 cell layers thick, and there was intra- and intercellular edema with a loss of normal maturation from the basal to the granular cell layer. There was no evidence of dyskeratotic "sunburn" cells, and the pigmentation of keratinocytes was similar to that seen in untanned control specimens. The melanocytes had more uniformly oval to round nuclei with more cytoplasm than in normal controls. Although this was similar to that seen in tanned controls, the nuclear chromatin was more hyperchromatic in the untanned UVA-irradiated specimens (Fig 1). There was also an occasional binucleated melanocyte.

Acute UVA irradiation in previously tanned skin resulted in less severe alterations. In the dermis there was a prominent MNC infiltrate in the upper and mid dermis. PMN were present, but were less numerous than in untanned UVA-irradiated sites. In addition to vessel wall thickening, similar to that seen in tanned control specimens, there was some vasodilatation and endothelial cell prominence, without any vessel wall or endothelial cell necrosis. The epidermis was similar to that seen in tanned controls, although there was more intra- and intercellular edema, basal layer vacuolization, and vertical elongation of keratinocytes. While melanocyte size, shape, and pigmentation were similar, the nuclear chromatin was somewhat more hyperchromatic than that seen in tanned control specimens (Fig 2).

In the acutely irradiated skin there were significantly fewer PMN in the tanned sites than in the untanned sites ($p = 0.001$). In addition, there was a significant correlation between the dose of acute UVA irradiation and the number of PMN ($p = 0.002$) (Fig 3). In contrast to PMN, there were far more MNC in tanned skin than in untanned skin. This difference was significant when tanned and untanned irradiated specimens were compared ($p = 0.006$), but there was no significant association between the dose of acute UVA irradiation and the number of MNC ($p = 0.10$). A similar difference in the MNC was seen in the tanned and untanned control

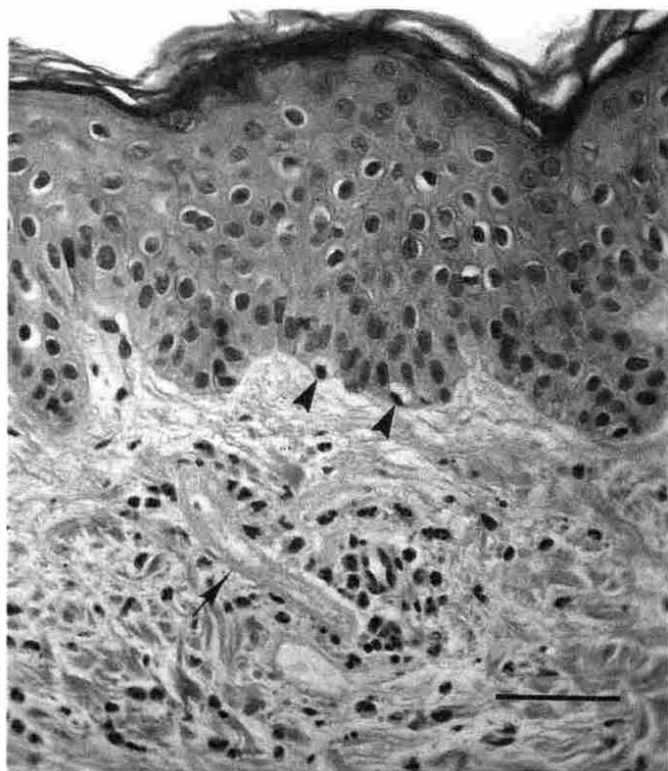

Figure 1. Untanned skin after 4 MED of acute UVA-irradiation. In the dermis there is a remnant of a necrotic blood vessel wall devoid of endothelial cells (arrow) adjacent to a blood vessel with prominent endothelial cells. PMN surround the blood vessels. In the epidermis there is scant intercellular edema, and the melanocytes have hyperchromatic round to oval nuclei (arrowheads). (H&E stain; $\times 313$; bar: 50 μm).

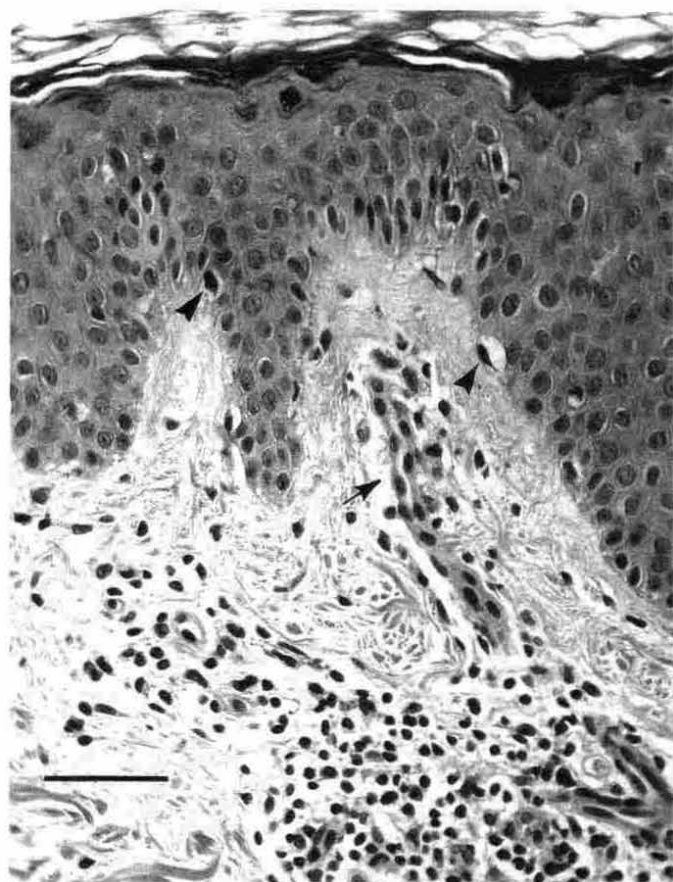

Figure 2. Tanned skin after 4 MED of acute UVA-irradiation. In the dermis there is a MNC infiltrate. The blood vessel wall is thicker than normal and has prominent endothelial cells (arrow). In the epidermis there is scant intercellular edema, and the melanocytes have enlarged round to oval nuclei (arrowheads). (H&E stain; $\times 313$; bar: 50 μm).

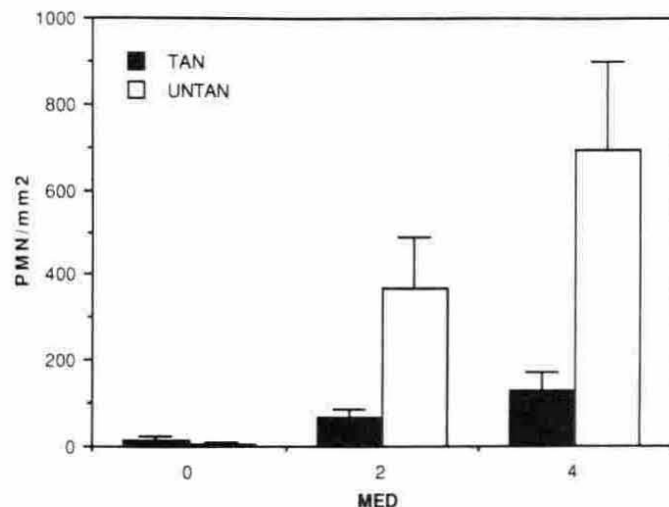

Figure 3. PMNs/mm² \pm SEM in tanned and untanned skin after 0, 2, and 4 MED of acute UVA-irradiation. After acute UVA-irradiation there were significantly fewer PMN in the tanned than in the untanned skin ($p = 0.001$), and there was a significant correlation between the dose of acute UVA irradiation and the number of PMN ($p = 0.002$).

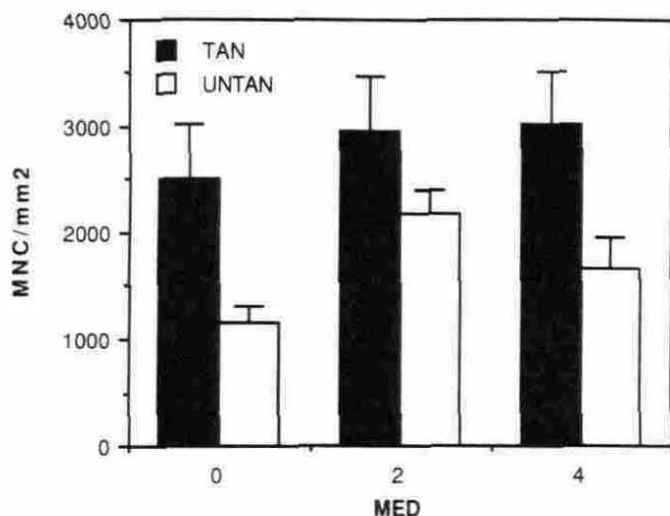

Figure 4. MNCs/mm² ± SEM in tanned and untanned skin after 0, 2, and 4 MED of acute UVA-irradiation. There were more MNC in tanned than in untanned skin. This difference was statistically significant when the tanned and untanned irradiated specimens were compared ($p = 0.006$), but was not significant in the control specimens ($p = 0.08$).

specimens. However, in this small sample, it was not statistically significant ($p = 0.08$) (Fig 4). The effects of tanning on PMN and MNC counts in subjects with types I and II skin were similar to those seen in subjects with types III and IV skin in this small sample. Although the mean difference of MNC between tanned and untanned skin was greater in the four subjects with types III and IV skin (1635 ± 518 ; mean ± SEM) than in the three subjects with types I and II skin (526 ± 643), the two mean differences were not significantly different from each other ($p = 0.2$) because of the large variation in the MNC counts among individuals within each group.

In the immunoperoxidase stained tissue sections, many more intraepidermal Langerhans cells stained with CD1a (OKT6) than with anti-HLA-DR antibodies (Table II). In both cases there were fewer stained cells in the tanned control than in untanned control skin, although these differences were not significant ($p = 0.10$ and 0.5 , respectively). In addition, the number of cells in tanned sites was similar to the number in untanned sites after 2 and 4 MED of acute UVA-irradiation ($p = 0.6$ for both CD1a and anti-HLA-DR). Increasing doses of acute UVA-irradiation were associated with decreasing counts of CD1a ($p = 0.001$) but not anti-HLA-DR stained cells ($p = 0.2$). In the dermis, the majority of the MNC were CD3 positive T cells. Most of these were CD4 positive cells, and a smaller number were CD8 positive cells. Although the absolute number of cells differed in the various specimens, the ratio of CD4/CD8 positive cells was similar in tanned and untanned skin regardless of the amount of acute UVA irradiation (Fig 5). Occasional CD8 positive cells were seen in the epidermis in the untanned acute UVA irradiated specimens. There were also anti-HLA-DR, CD11, and anti-HLA-DQ positive mononuclear cells in the dermis along

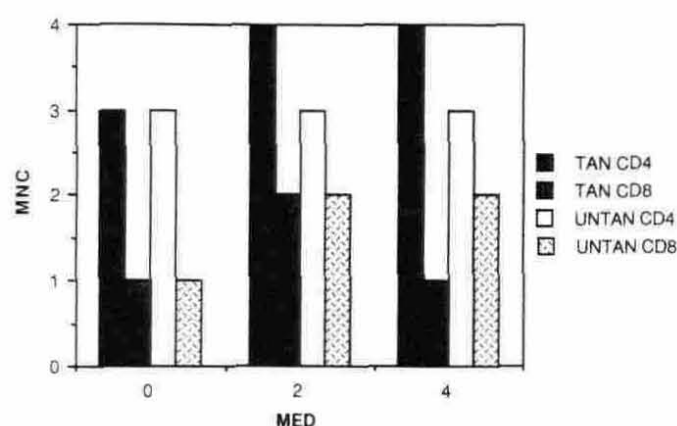

Figure 5. Semi-quantitative analysis of immunoperoxidase stained dermal MNC after 0, 2, and 4 MED of acute UVA-irradiation. In each case the number of CD4 positive cells exceeded the number of CD8 positive cells.

with perivascular CD1a positive dendritic cells. These were greater in the tanned than in the untanned skin, regardless of the amount of acute UVA-irradiation.

DISCUSSION

In this study we evaluated the effect of a UVA tan on acute dermal injury after further UVA irradiation in order to determine whether or not UVA-induced pigmentation had a physiologic role in protection of dermal structures, particularly blood vessels, and inhibition of acute inflammation. By histologic criteria, we observed that a UVA tan provided significant protection against acute UVA-irradiation. Not only was the acute inflammatory cell infiltrate significantly less, but there was also no vascular necrosis and much less endothelial cell enlargement in the tanned than in the untanned skin after acute UVA-irradiation.

Endothelial cell enlargement and necrosis have previously been observed after acute UVA irradiation, and it has been speculated that the endothelial cell is the primary target for UVA induced injury [5–8]. After UVC and UVB irradiation the inflammatory cell infiltrates are similar, but endothelial cell injury has not been seen [5,9]. Preliminary studies, using an antibody that reacts with activated endothelial cells (monoclonal antibody H4/18), have shown the presence of H4/18 binding antigen in acutely irradiated tanned and untanned specimens as well as in control tanned skin, but there was no endothelial cell staining in unirradiated control skin (unpublished observation in collaboration with R. Cotran) [18]. Although it has not been shown whether UVA increases interleukin-1 (IL-1) or tumor necrosis factor (TNF), two cytokines that induce this antigen, it has been shown that UVB radiation results in increased IL-1 production by keratinocytes in vitro and increased serum or plasma levels in mice, rabbits, and humans in vivo [19–25]. UVA irradiation does result in increases in arachidonic acid, prostaglandins, and histamine in human skin in vivo, and UV-irradiation of cultured keratinocytes results in the release of a leukotriene-B₄-like material [8,26,27]. However, the relationship between these molecules and activation of endothelial cells is not known.

The long-term effects of UVA-radiation have been studied in mice, and they include elastosis and increases in glycosaminoglycans [4,28]. Our finding of a MNC infiltrate 7 d after the last tanning exposure suggests that the chronic photodamage induced by UVA irradiation may in part be mediated by the persistent MNC infiltrate. This may result from the fact that lymphocytes and other cells may release cytokines that alter collagen homeostasis. For example, γ -interferon, which is produced by activated T lymphocytes, inhibits collagen production, while IL-1, which is produced by a number of different cells, increases collagen production [29,30]. It is then possible that UVA-induced photodamage may, in part, result

Table II. Epidermal Langerhans Cells/Linear mm of Epidermis in Immunoperoxidase Stained Tissue Sections (Mean ± SEM)

	CD1a (OKT6)		
	Control	2 MED	4 MED
Tanned	21.85 ± 2.62	22.64 ± 3.01	17.18 ± 3.90
Untanned	30.56 ± 3.38	23.60 ± 3.63	17.58 ± 2.42
	anti-HLA-DR		
	Control	2 MED	4 MED
Tanned	8.89 ± 2.82	13.74 ± 2.73	10.49 ± 3.00
Untanned	11.00 ± 3.49	13.32 ± 2.08	12.71 ± 2.51

from a net decrease in collagen and other dermal components because of the cytokines released by the MNC.

In addition, in this study, as in others, UVA-irradiation diminished surface markers on the intraepidermal Langerhans cells [8,31]. However, the functional consequence is not clear. Prior irradiation of skin with UVB-radiation has been shown to result in a decreased ability to be sensitized to chemical haptens, whereas exposure to doses of UVA radiation that alter Langerhans cell morphology has resulted in an enhanced contact hypersensitivity response [32,33]. Furthermore, tanning and acute UVA irradiation had more of an effect on the CD1a staining than anti-HLA-DR staining of Langerhans cells. Although it is unclear why this would occur, CD1a is superior to HLA-DR as a marker for Langerhans cells because many of these cells are CD1a but not HLA-DR positive [34]. In view of this, the changes in CD1a staining may more accurately reflect the changes in Langerhans cells after UVA-irradiation.

These findings demonstrate that a UVA-induced tan is photoprotective, limits the acute response to further UVA-irradiation, and that repeated exposure to UVA results in a persistent MNC infiltrate and vessel wall thickening. These findings suggest that while a UVA-induced tan protects against the acute UVA effects in the dermis, repeated exposure to UVA results in a persistent MNC infiltrate. While direct correlation of these findings with the clinically deleterious effects of chronic UVA exposure is not possible at this time, the inflammation that results from both acute and chronic exposure to UVA supports the notion that it is desirable to limit exposure to UVA radiation.

In the future, the histologic techniques used to quantify the inflammatory infiltrates may be used as a model to evaluate the efficacy of UVA sunscreens, while other techniques will be needed to determine the pathogenesis of endothelial cell injury, the recruitment of inflammatory cells, and the duration and long-term effects of the MNC infiltrate.

We wish to thank Ramzi S. Cotran, M.D. (Department of Pathology, Brigham and Women's Hospital and Harvard Medical School, Boston, MA) for the application of the monoclonal antibody H4/18 to tissue sections and for his support in the preparation of this manuscript.

REFERENCES

- Ying CY, Parrish JA, Pathak MA: Additive erythemogenic effects of middle (280–320 nm) and long-(320–400 nm) wave ultraviolet light. *J Invest Dermatol* 63:273–278, 1974
- Parrish JA, Anderson RR, Urbach F, Pitts D: UVA: Biological effects of ultraviolet radiation with emphasis on human responses to long-wave ultraviolet. Plenum Publishing Corp., New York, 1978, pp 7–14 and 65–73
- Staberg BL, Wulf HC, Klemp P, Poulsen T, Brodthagen H: The carcinogenic effect of UVA irradiation. *J Invest Dermatol* 81:517–519, 1983
- Kligman LH, Akin FJ, Kligman AM: The contributions of UVA and UVB to connective tissue damage in hairless mice. *J Invest Dermatol* 84:272–276, 1985
- Rosario R, Mark GJ, Parrish JA, Mihm MC Jr: Histological changes produced in skin by equally erythemogenic doses of UV-A, UV-B, UV-C and UV-A with psoralens. *Br J Dermatol* 101:299–308, 1979
- Miescher G: Histology of skin reactions to light. *Dermatologica* 115:345–357, 1957
- Willis I, Cylus L: UVA erythema in skin. Is it a sunburn? *J Invest Dermatol* 68:128–129, 1977
- Gilchrist BA, Soter NA, Hawk JLM, Barr RM, Black AK, Hensby CN, Mallet AI, Greaves MW, Parrish JA: Histologic changes associated with ultraviolet A-induced erythema in normal human skin. *J Am Acad Dermatol* 9:213–219, 1983
- Hawk JLM, Murphy GM, Holden CA: The presence of neutrophils in human cutaneous ultraviolet-B inflammation. *Br J Dermatol* 118:27–30, 1988
- Gange RW, Blackett AD, Matzinger EA, Sutherland BM, Kochevar IE: Comparative protection efficiency of UVA- and UVB-induced tans against erythema and formation of endonuclease-sensitive sites in DNA by UVB in human skin. *J Invest Dermatol* 85:362–364, 1985
- Gange RW: Tanning. In: DeLeo VA (eds.). *Dermatologic Clinics*, Vol 4, No. 2. W. S. Saunders Co., Philadelphia, 1986, p 192
- Fitzpatrick TB: Soleil et peau. *J de Med Esthetique* 2:33–34, 1975
- Bhan AK, Mihm MC Jr, Dvorak HF: T cell subsets in allograft rejection: In situ characterization of T cell subsets in human skin allografts by the use of monoclonal antibodies. *J Immunol* 129:1578–1583, 1982
- Bhan AK, Reinherz EL, Poppema S, McCluskey RT, Schlossman SF: Location of T cell and major histocompatibility complex antigens in the human thymus. *J Exp Med* 152:771–782, 1980
- Latina M, Flotte T, Crean E, Sherwood ME, Granstein RD: Immunohistochemical staining of the human anterior segment. *Arch Ophthalmol* 106:95–99, 1988
- Granstein RD, Margolis RJ, Mizel SB, Sauder DN: In vivo inflammatory activity of epidermal cell-derived thymocyte activating factor and recombinant interleukin-1 in the mouse. *J Clin Invest* 77:1020–1027, 1986
- Zar JH: *Biostatistical Analysis*, 2nd Ed. Prentice-Hall Inc., Englewood Cliffs, 1984
- Cotran RS, Gimbrone MA Jr, Bevilacqua MP, Mendrick DL, Pober JS: Induction and detection of a human endothelial activation antigen in vivo. *J Exp Med* 164:661–666, 1986
- Pober JS, Bevilacqua MP, Mendrick DL, Lapiere LA, Fiers W, Gimbrone MA Jr: Two distinct monokines, interleukin 1 and tumor necrosis factor, each independently induce biosynthesis and transient expression of the same antigen on the surface of cultured human vascular endothelial cells. *J Immunol* 136:1680–1687, 1986
- Schleimer RP, Rutledge BK: Cultured human vascular endothelial cells acquire adhesiveness for neutrophils after stimulation with interleukin 1, endotoxin, and tumor-promoting phorbol diesters. *J Immunol* 136:649–654, 1986
- Bevilacqua MP, Pober JS, Wheeler MC, Cotran RS, Gimbrone MA Jr: Interleukin-1 acts on cultured human vascular endothelium to increase adhesion of polymorphonuclear leukocytes, monocytes, and related leukocyte cell lines. *J Clin Invest* 76:2003–2011, 1985
- Ansel JC, Luger TA, Green I: The effect of in vitro and in vivo UV irradiation on the production of ETAF activity by human and murine keratinocytes. *J Invest Dermatol* 81:519–523, 1983
- Gahring L, Baltz M, Pepys MB, Daynes R: Effect of ultraviolet radiation on production of epidermal cell thymocyte-activating factor/interleukin 1 in vivo and in vitro. *Proc Natl Acad Sci USA* 81:1198–1202, 1984
- Ansel JC, Luger TA, Green I: Fever and increased serum IL-1 activity as a systemic manifestation of acute phototoxicity in New Zealand white rabbits. *J Invest Dermatol* 89:32–37, 1987
- Granstein RD, Sauder DN: Whole body exposure to ultraviolet radiation results in increased serum interleukin 1 activity in humans. *Lymphokine Res* 6:187–193, 1987
- Hawk JLM, Black AK, Jaenicke KF, Barr RM, Soter NA, Mallett AI, Gilchrist BA, Hensby CN, Parrish JA, Greaves MN: Increased concentrations of arachidonic acid, prostoglandins E₂, D₂, 6-OXO-F₁α, and histamine in human skin following UVA irradiation. *J Invest Dermatol* 80:496–499, 1983
- Brain SD, Camp RDR, Leigh IM, Ford-Hutchinson AW: The synthesis of leukotriene B₄-like material by cultured human keratinocytes (abstr). *J Invest Dermatol* 78:328, 1982
- Berger H, Tsambaos D, Kaase H: Experimentelle aktinische elastose durch chronische exposition mit gefilterter UVA-strahlung. *Z Hautkr* 55:1510–1527, 1980
- Duncan MR, Berman B: γ interferon is the lymphokine and β interferon the monokine responsible for inhibition of fibroblast collagen production and late but not early fibroblast proliferation. *J Exp Med* 162:516–527, 1985
- Krane SM, Dayer J-M, Simon LS, Bryne MS: Mononuclear cell-conditioned medium containing mononuclear cell factor (MCF), homologous with interleukin 1, stimulates collagen and fibronectin synthesis by adherent synovial cells: effects of prostaglandin E₂ and indomethacin. *Collagen Relat Res* 5:99–117, 1985

31. Aberer W, Schuler G, Stingl G, Hönigsmann H, Wolff K: Ultraviolet light depletes surface markers of Langerhans cells. *J Invest Dermatol* 76:202–210, 1981
32. Elmetts CA, Bergstresser PR, Tigelaar RE, Wood PJ, Streilein JW: Analysis of the mechanism of unresponsiveness produced by haptens painted on skin exposed to low dose ultraviolet radiation. *J Exp Med* 158:781–794, 1983
33. Morison WL, Pike RA, Kripke ML: Effect of sunlight and its component wavebands on contact hypersensitivity in mice and guinea pigs. *Photodermatol* 2:195–204, 1985
34. Harrist TJ, Muhlbauer JE, Murphy GF, Mihm MC Jr, Bhan AK: T6 is superior to Ia (HLA-DR) as a marker for Langerhans cells and indeterminate cells in normal epidermis: a monoclonal antibody study. *J Invest Dermatol* 80:100–103, 1983

ERRATUM

In the article by Peter M. Ross and D. Martin Carter entitled "Actinic DNA Damage and the Pathogenesis of Cutaneous Malignant Melanoma" (*JID* 92:293S–296S, 1989), one publication was omitted from the list of references at the end of the paper. Reference 57 should be: Ross PM: Apparent absence of a benign precursor lesion: Implications for the pathogenesis of malignant melanoma. *J Am Acad Dermatol* (in press). The original Refs 57 and 58, in the reference list, should be renumbered as 58 and 59, respectively.