

Troglitazone Reduces Neointimal Tissue Proliferation After Coronary Stent Implantation in Patients With Non-Insulin Dependent Diabetes Mellitus

A Serial Intravascular Ultrasound Study

Tsutomu Takagi, MD, Takashi Akasaka, MD, Atsushi Yamamuro, MD, Yasuhiro Honda, MD, Takeshi Hozumi, MD, Shigefumi Morioka, MD, Kiyoshi Yoshida, MD, FACC

Kobe and Kurashiki, Japan

-
- OBJECTIVES** The aim of the present study was to determine whether troglitazone reduces neointimal tissue proliferation after coronary stent implantation in patients with non-insulin dependent diabetes mellitus (NIDDM).
- BACKGROUND** Increased in-stent restenosis in patients with diabetes mellitus is due to accelerated neointimal tissue proliferation after coronary stent implantation. Troglitazone inhibits intimal hyperplasia in experimental animal models.
- METHODS** We studied 62 stented lesions in 52 patients with plasma glucose levels (PG) ≥ 11.1 mmol/liter at 2 h after 75 g oral glucose load. The study patients were randomized into two groups: the troglitazone group of 25 patients with 29 stents, who were treated with 400 mg of troglitazone, and the control group of 27 patients with 33 stents. All patients underwent oral glucose tolerance tests before and after their six-month treatment period. The sum of PG (Σ PG) and the sum of insulin levels (Σ IRI) were measured. Serial (postintervention and at six-month follow-up) intravascular ultrasound studies were performed. Cross-sectional images within stents were taken at every 1 mm, using an automatic pullback. Stent areas (SA), lumen areas (LA), and intimal areas (IA = SA - LA) were measured and averaged over a number of selected image slices. The intimal index was calculated as intimal index = averaged IA/averaged SA \times 100%.
- RESULTS** There were no differences between the two groups before treatment in Σ PG (31.35 ± 3.07 mmol/liter vs. 32.89 ± 4.87 mmol/liter, respectively, $p = 0.2998$) and Σ IRI (219.6 ± 106.2 mU/liter vs. 209.2 ± 91.6 mU/liter, respectively, $p = 0.8934$). However, reductions in Σ PG at the six-month follow-up in the troglitazone group were significantly greater than those in the control group ($-21.4 \pm 8.8\%$ vs. $-4.5 \pm 7.4\%$, respectively, $p < 0.0001$). Likewise, decreases in Σ IRI were greater in the troglitazone-treated group ($-31.4 \pm 17.9\%$ vs. $-1.9 \pm 15.1\%$, respectively, $p < 0.0001$). Although, there were no differences between the two groups in SA at postintervention (7.4 ± 2.2 mm² vs. 7.3 ± 1.7 mm², respectively, $p = 0.9482$) and at follow-up (7.3 ± 2.3 mm² vs. 7.3 ± 1.8 mm², respectively, $p = 0.2307$), the LA at follow-up in the troglitazone group was significantly greater than that in the control group (5.3 ± 1.7 mm² vs. 3.7 ± 1.7 mm², respectively, $p = 0.0002$). The IA at follow-up in the troglitazone group was significantly smaller than that in the control group (2.0 ± 0.9 mm² vs. 3.5 ± 1.8 mm², respectively, $p < 0.0001$). This was also true for intimal index ($27.1 \pm 11.5\%$ vs. $49.0 \pm 14.4\%$, respectively, $p < 0.0001$).
- CONCLUSIONS** Serial intravascular ultrasound assessment shows that administration of troglitazone reduces neointimal tissue proliferation after coronary stent implantation in patients with NIDDM. (J Am Coll Cardiol 2000;36:1529-35) © 2000 by the American College of Cardiology
-

Although coronary stent implantation has been shown to reduce restenosis rates compared with balloon angioplasty, in-stent restenosis remains a significant clinical problem, especially in patients with diabetes mellitus (DM) (1-4). A recent study using serial intravascular ultrasound (IVUS) showed that increased restenosis in DM is due to exaggerated neointimal tissue proliferation after coronary stent implantation (5). It has been reported that troglitazone, a novel insulin-sensitizing agent, inhibits vascular smooth

muscle cell growth in experimental models (6-9). However, the effect of troglitazone on neointimal tissue proliferation after coronary stent implantation was unclear. Therefore, we attempted to determine by means of serial IVUS studies whether troglitazone reduces neointimal tissue proliferation after coronary stent implantation in patients with non-insulin dependent diabetes mellitus (NIDDM).

METHODS

Study patients. From September 1997 through February 1999, a total of 187 patients with 244 lesions underwent coronary stent implantation using Palmaz-Schatz coronary stents (Johnson & Johnson) and MultiLink stents (Ad-

From the Division of Cardiology, Kobe General Hospital, Minatojima Nakamachi 4-6, Chuo-Ku, Kobe, Japan, and Division of Cardiology, Department of Internal Medicine, Kawasaki Medical University, Kurashiki, Japan.

Manuscript received October 25, 1999; revised manuscript received April 24, 2000, accepted June 21, 2000.

Abbreviations and Acronyms

DM	= diabetes mellitus
HDL	= high-density lipoprotein
IA	= intimal areas
IGT	= impaired glucose tolerance
IRI	= immunoreactive insulin level
IVUS	= intravascular ultrasound
LA	= cross-sectional lumen areas
LDL	= low-density lipoprotein
MLD	= minimal lumen diameter
NIDDM	= non-insulin dependent diabetes mellitus
OGTT	= oral glucose tolerance test
PDGF	= platelet-derived growth factor
PG	= plasma glucose level
SA	= cross-sectional stent areas
VSMC	= vascular smooth muscle cell

vanced Cardiovascular System, Temecula, California) in Kobe General Hospital. Sixty-eight lesions from 55 patients with NIDDM were studied. Inclusion into the study was based on the World Health Organization criteria (10): a plasma glucose level (PG) ≥ 11.1 mmol/liter (200 mg/dl) at 2 h after 75 g oral glucose load. Exclusions in this study included: 1) patients with previously treated DM (oral hypoglycemic agents or insulin); 2) patients with fasting PG ≥ 7.77 mmol/liter (140 mg/dL); 3) patients with liver or renal dysfunction; 4) ostial lesions or bifurcational lesions; 5) lesions with reference vessel diameter < 2.5 mm; 6) lesions treated with more than two stents; and 7) lesions with average stent area < 5 mm² as measured by postinterventional IVUS.

Beginning two days before scheduled angioplasty, patients were randomly assigned to two treatment groups: the troglitazone group of 28 patients with 35 stents, treated with 400 mg of troglitazone and dietary stabilization, and the control group of 27 patients with 33 stents, treated with dietary stabilization only. All patients were seen and examined monthly to monitor their general well-being and to identify potential adverse reactions, including liver dysfunction. At each visit, body weight, blood pressure, fasting PG, and serum chemical and hematological profiles, including liver enzyme levels, were determined. Our institutional ethics committee approved the protocol, and patients gave written, informed consent before randomization.

Baseline and final investigation. All patients underwent a 75-g oral glucose tolerance test (OGTT) 4 ± 1 days before coronary stent implantation and 2 ± 1 days before follow-up angiography. After fasting overnight, blood samples were obtained from each patient at baseline and at 1 h and 2 h after the glucose load. The PGs were measured by the enzymatic method using a Glucose Analyzer 1140 (Kyoto Daiichi Kagaku, Kyoto, Japan), and immunoreactive insulin levels (IRIs) were measured by radioimmunoassay with the use of insulin Riabead II (Dainabot, Tokyo, Japan). The sum of plasma glucose (Σ PG = fasting PG + 1 h

PG + 2 h PG) and the sum of insulin levels (Σ IRI = fasting IRI + 1 h IRI + 2 h IRI) were calculated.

Blood chemistry analyses, including glycosylated hemoglobin A1c levels and lipid levels, were performed at the same time. Glycosylated hemoglobin A1c was measured with the use of Hi-Auto A1c HA-8121 (Kyoto Daiichi Kagaku). Total cholesterol and triglyceride levels were measured by the enzymatic method. High-density lipoprotein (HDL) cholesterol levels were measured in plasma after precipitation of low-density lipoprotein (LDL) and very-low-density lipoprotein. The LDL cholesterol concentrations were calculated using the following formula: LDL cholesterol = total cholesterol – HDL cholesterol – (triglyceride/5) (11).

Stent implantation. Palmaz-Schatz stents and MultiLink stents were implanted according to standard protocols. The IVUS was used to guide high-pressure adjunctive balloon inflation to achieve targeted stent expansion. The targeted expansion was a minimal stent area of $\geq 80\%$ of the average of the proximal and distal reference lumen cross-sectional areas, by IVUS as well as complete stent-vessel wall apposition. All patients received 160 mg of aspirin and 200 mg of ticlopidine. The duration of ticlopidine treatment was four weeks.

Quantitative angiographic analysis. Quantitative coronary angiography was performed, using an automated edge detection system CMS (Medis Medical Imaging Systems), by a single individual who was unaware of the patients' treatment assignments. A contrast-filled nontapered catheter tip was used for calibration. Minimal lumen diameter (MLD), reference diameter, percent diameter stenosis, and the diameter of the maximally inflated balloon were measured. Measurements from multiple projections were performed, and results from the "worst" views were recorded. A balloon-vessel ratio was calculated as the diameter of an inflated balloon divided by the coronary reference diameter.

Intravascular ultrasound imaging. The IVUS images were performed after intervention (following the final balloon inflation) and at follow-up (six months' post-stent implantation). After administration of 1 to 2 mg of intracoronary isosorbide dinitrate, the 30-MHz, 3.2F IVUS catheter (Cardiovascular Imaging System) was advanced to the distal site in the coronary artery beyond the target lesion. Continuous images of the coronary artery, from beyond the target lesion to the aorto-ostial junction, were obtained as the ultrasound catheter was slowly withdrawn at 0.5 mm/s using a motorized pullback device. The IVUS images were recorded on a 0.5-inch VHS videotape for off-line analysis. The IVUS examinations were considered suitable for analysis if images were free from apparent ultrasound artifacts, such as oblique catheter positioning or nonuniform rotational distortion.

Quantitative IVUS measurements. With the use of computer-assisted planimetry (Tape-Measure, Indec System), quantitative IVUS measurements were performed by a single individual who was blinded to the patients' treatment

Table 1. Clinical, Angiographic and Procedural Characteristics at Baseline

Variable	Troglitazone Group (n = 29 stents)	Control Group (n = 33 stents)	p Value
Age (yr)	61 ± 11	60 ± 10	0.9887
Gender: male/female	23/6	27/6	>0.9999
Body mass index (kg/m ²)	24.6 ± 2.5	25.1 ± 3.5	0.7941
Systolic blood pressure (mm Hg)	134 ± 21	126 ± 22	0.1604
Diastolic blood pressure (mm Hg)	67 ± 10	69 ± 12	0.6066
Risk factors: no. (%)			
Hypertension	13 (45)	13 (39)	0.7974
Hyperlipidemia	20 (69)	23 (70)	>0.9999
Current smoking	5 (17)	6 (18)	>0.9999
Treatments: no. (%)			
HMG-CoA reductase inhibitors	20 (69)	21 (64)	0.7895
Probuco	1 (3)	1 (3)	>0.9999
Fibrates	1 (3)	1 (3)	>0.9999
ACE inhibitors	24 (83)	29 (88)	0.7221
Ca Antagonists	5 (17)	6 (18)	>0.9999
β-Blockers	24 (83)	29 (88)	0.7221
α-Blockers	1 (3)	0 (0)	>0.9999
Cilostazol	3 (10)	3 (9)	>0.9999
Angiographic and procedural factors			
Target vessel (LAD/RCA)	22/7	25/8	>0.9999
Reference diameter (mm)	3.0 ± 0.4	3.0 ± 0.4	0.8600
Minimal lumen diameter (mm)	1.0 ± 0.1	1.0 ± 0.1	0.2502
Diameter stenosis (%)	66.1 ± 5.8	67.7 ± 5.0	0.3420
Lesion length (mm)	10.5 ± 1.2	10.1 ± 1.3	0.2042
PS stents/ML stents	12/17	11/22	0.2144
Balloon-artery ratio	1.07 ± 0.02	1.07 ± 0.03	0.6019
Final balloon pressure (atm)	12.5 ± 1.9	12.8 ± 2.1	0.7085

assignments. The IVUS recordings after stent implantation and at follow-up were replayed on a video screen, and cross-sectional images within stents were selected at every 1 mm (with a pullback speed of 0.5 mm/s, each 2 s of video playback corresponds to 1 mm of axial length). Individual image slices were digitized and cross-sectional stent areas (SA), cross-sectional lumen areas (LA), and intimal areas (IA = SA – LA) were measured and averaged over a number of selected slices. When the tissue encompassed the catheter, the lumen was assumed to be the physical size of the imaging catheter. Therefore, 1.0 mm was the smallest MLD, and 0.8 mm² was the smallest cross-sectional LA that could be measured before intervention (12). Because it was difficult to measure SA accurately in image slices at central articulation, the image slice at central articulation was excluded from the analysis. An intimal index was calculated as intimal index = averaged IA/averaged SA × 100%. Reproducibility of the IVUS measurements have been previously reported (13).

Statistical analysis. Quantitative data are presented as mean ± SD. Treatment groups were compared by analysis of covariance of change from baseline value, with baseline as a covariate. Differences in categorical variables were analyzed by the Fisher exact probability test, and differences in continuous variables were compared between the two groups using the Mann-Whitney *U* test. Clinical, angiographic, and procedural characteristics and IVUS measurements were determined using a lesion-based assessment. Previous studies have shown that stented lesions behave

independently with regard to restenosis when multiple lesions are treated in the same patient (14). A two-side value of *p* < 0.05 was considered statistically significant. Patients who discontinued the assigned treatment were excluded from the final analysis. Thus, study groups were compared by per-protocol analysis.

RESULTS

Troglitazone was well tolerated in 25 of the 28 patients in the troglitazone group. Two patients who experienced dizziness and one patient who had skin eruption after the beginning of troglitazone treatment were withdrawn from the study. No patient had persistent abnormalities in laboratory variables, including liver enzyme levels. Finally, 62 stented lesions in 52 patients underwent follow-up IVUS study. All patients underwent follow-up angiography as a part of the study protocol. At the time of follow-up, three patients had recurrent symptoms; however, none of the patients presented with unstable angina or myocardial infarction.

Selected demographic and clinical characteristics of the 52 patients are shown in Table 1. There were no statistically significant baseline differences between the two groups. Angiographic and procedural characteristics are also shown in Table 1. There were no significant differences in target vessels, angiographic reference diameter, MLD, lesion length, stent types, balloon-artery ratio, or final balloon pressure between the two groups.

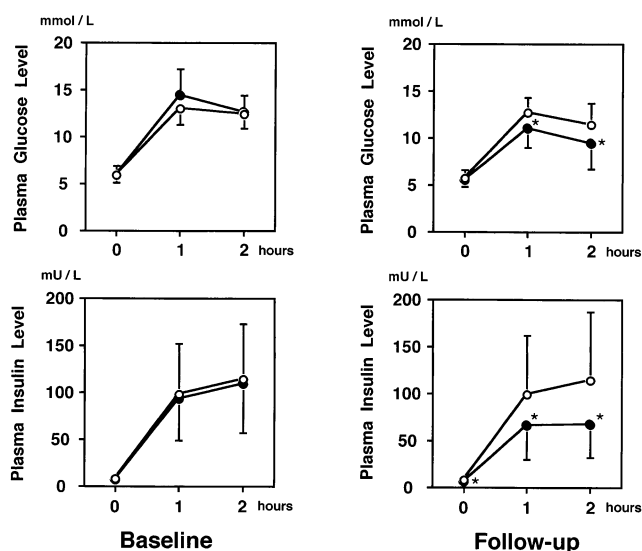

Figure 1. Plasma glucose levels and insulin levels during the OGTT. No significant differences were observed in fasting plasma glucose levels and plasma glucose levels at 1 and 2 h after the glucose load between troglitazone group and control group at baseline (**top, left**). However, plasma glucose levels at 1 and 2 h after the glucose load in troglitazone group were significantly smaller than those in control group at follow-up (**top, right**). No significant differences existed in fasting insulin levels and insulin levels at 1 and 2 h after the glucose load between two groups at baseline (**bottom, left**). However, fasting insulin levels and insulin levels at 1 and 2 h after the glucose load in troglitazone group were significantly smaller than were those in control group at follow-up (**bottom, right**). Closed circle = troglitazone group; open circle = control group. * $p < 0.05$ vs. control group.

Results of the OGTT are shown in Figure 1 and Table 2. There were no significant differences in PGs at baseline between the two groups. At six-month follow-up, however, PGs after the glucose load in the troglitazone group were significantly smaller than those in the control group. Decrease in Σ PG in the troglitazone group was significantly greater than that in the control group. There were no significant differences in insulin levels at baseline between the two groups. At six-month follow-up, however, insulin levels in the troglitazone group were significantly smaller than were those in the control group. The decrease in Σ IRI in the troglitazone group was significantly greater than that in the control group.

Additionally, there were no significant differences in HbA1c levels between the two groups, either at baseline or at follow-up. There were no statistically significant differences in total cholesterol level, triglyceride level, HDL cholesterol level, or LDL cholesterol level at baseline between the two groups. Triglyceride level in the troglitazone group was significantly smaller than that in the control group at six-month follow-up, and the percent decrease in triglyceride levels in the troglitazone group was significantly greater than that in the control group. The LDL cholesterol levels in the troglitazone group were significantly greater than levels in the control group at six-month follow-up. However, there were no significant differences in the percent change in LDL-cholesterol levels between the two

groups. There were no significant differences in total cholesterol levels or HDL cholesterol levels at follow-up between the two groups.

Results of quantitative coronary angiography are shown in Figure 2. There were no significant differences in MLD between the two groups, either at preintervention (1.0 ± 0.1 mm vs. 1.0 ± 0.1 mm, respectively, $p = 0.2502$) or postintervention (2.9 ± 0.3 mm vs. 2.9 ± 0.4 mm, respectively, $p = 0.9438$). However, MLD at follow-up in the troglitazone group was significantly greater than that in the control group (2.2 ± 0.5 mm vs. 1.7 ± 0.5 mm, respectively, $p = 0.0002$).

The results of serial IVUS measurements are shown in Table 3. There were no significant differences in SA between the two groups either at post-intervention or six-month follow-up. However, LA at follow-up in the troglitazone group was significantly greater than that in the control group. Both the IA and intimal index at follow-up in the troglitazone group were significantly smaller than those in the control group.

DISCUSSION

Using serial IVUS assessments, the present study demonstrated that troglitazone reduced neointimal tissue proliferation after coronary stent implantation in patients with NIDDM. These results suggest that troglitazone can be effective in preventing restenosis after coronary stent implantation in patients with NIDDM.

Intravascular ultrasound permits direct measurements of cross-sectional areas of the stent, lumen, and neointimal tissue in vivo. Using the serial IVUS analysis, Hoffmann et al. (15) found that the stent did not recoil, and that in-stent restenosis was the result of neointimal tissue proliferation. Kornowski et al. (5) reported that the main reason for increased restenosis in patients with DM was exaggerated intimal hyperplasia in stented lesions. Diabetes mellitus is associated with hormonal and vascular abnormalities that promote vascular smooth muscle cell (VSMC) proliferation after vascular injury, including injury from catheter-based interventions (16). Increased VSMC proliferation may result from mitogens, such as platelet-derived growth factor (PDGF) and insulin-like growth factor, which stimulate cell growth (17-19). Insulin resistance and hyperinsulinemia have been implicated as possible common risk factors for NIDDM and atherosclerosis (20). Insulin administration has been suggested to promote VSMC growth (21), and although it is a weak mitogen alone, in physiologic concentrations it promotes the effects of PDGF and other growth factors of VSMC (22,23). Therefore, treatment strategies designed to limit cellular proliferation may be efficacious in reducing in-stent restenosis after coronary stent implantation in patients with NIDDM who have insulin resistance and hyperinsulinemia.

Troglitazone is a newly developed anti-diabetic agent from the thiazolidinedione class, which has been shown to

Table 2. Results of 75-G Oral Glucose Tolerance Test, Glycosylated Hemoglobin Levels and Lipid Levels

	Troglitazone Group (n = 29 stents)	Control Group (n = 33 stents)	p Value
Fasting plasma glucose baseline (mmol/liter)	5.91 ± 0.97	5.93 ± 0.80	0.6721
Fasting plasma glucose follow-up (mmol/liter)	5.49 ± 0.70	5.74 ± 0.90	0.2836
Changes in fasting plasma glucose (%)	−5.9 ± 11.5	−3.3 ± 8.1	0.2473
Σ Plasma glucose baseline (mmol/liter)	32.89 ± 9.87	31.35 ± 3.07	0.2998
Σ Plasma glucose follow-up (mmol/liter)	25.82 ± 4.75	29.92 ± 3.71	<0.0001
Change in Σ plasma glucose (%)	−21.4 ± 8.8	−4.5 ± 7.4	<0.0001
Fasting insulin levels baseline (mU/liter)	7.3 ± 3.2	7.7 ± 2.3	0.2868
Fasting insulin levels follow-up (mU/liter)	5.5 ± 2.2	8.3 ± 3.0	0.0003
Change in Σ insulin levels (%)	−17.4 ± 28.2	7.9 ± 31.1	0.0001
Σ Insulin levels baseline (mU/liter)	209.2 ± 91.6	219.6 ± 106.2	0.8934
Σ Insulin levels follow-up (mU/liter)	138.4 ± 67.2	220.5 ± 127.0	0.0021
Change in Σ insulin levels (%)	−31.4 ± 17.9	−1.9 ± 15.1	<0.0001
HbA1c baseline (%)	5.9 ± 1.0	5.8 ± 0.9	0.9045
HbA1c follow-up (%)	5.6 ± 0.7	5.7 ± 1.0	0.3817
Change in HbA1c (%)	−3.6 ± 7.8	−1.4 ± 7.7	0.1312
Total cholesterol baseline (mmol/liter)	5.32 ± 0.58	5.21 ± 0.63	0.2868
Total cholesterol follow-up (mmol/liter)	5.20 ± 0.69	5.21 ± 0.50	0.8656
Change in total cholesterol (%)	−1.4 ± 13.2	1.1 ± 11.1	0.4806
Triglyceride baseline (mmol/liter)	1.85 ± 0.62	1.99 ± 0.91	0.8214
Triglyceride follow-up (mmol/liter)	1.40 ± 0.53	2.02 ± 0.74	0.0003
Change in triglyceride (%)	−20.1 ± 26.8	7.8 ± 30.4	0.0004
HDL cholesterol baseline (mmol/liter)	1.03 ± 0.20	1.02 ± 0.24	0.6115
HDL cholesterol follow-up (mmol/liter)	1.14 ± 0.23	1.12 ± 0.28	0.5919
Change in HDL cholesterol (%)	12.1 ± 16.5	12.4 ± 25.3	0.6315
LDL cholesterol baseline (mmol/liter)	3.44 ± 0.49	3.28 ± 0.58	0.1825
LDL cholesterol follow-up (mmol/liter)	3.42 ± 0.62	3.17 ± 0.42	0.0158
Change in LDL cholesterol (%)	0.6 ± 17.8	−1.9 ± 13.7	0.4850

HbA1c = glycosylated hemoglobin A1c; HDL = high density lipoprotein; LDL = low density lipoprotein.

increase insulin sensitivity. The administration of troglitazone to patients with NIDDM improves both fasting and postprandial hyperglycemia and hyperinsulinemia (24–26). Besides its beneficial effects on the insulin-resistance state, troglitazone inhibits VSMC growth. Several experimental studies have reported that troglitazone inhibits growth-factor-induced proliferation and migration of cultured VSMC in vitro (6–9,27,28) and reduces intimal hyperplasia after balloon-induced vascular injury in vivo (6,8). In vitro

studies have revealed that the anti-proliferative effect of troglitazone stems from its direct action on DNA synthesis rather than on any accompanying metabolic changes (6–9,27,28).

The present study demonstrated that administration of troglitazone benefits patients with NIDDM who have undergone coronary stent implantation, not only in reducing PG and insulin levels but also in reducing in-stent neointimal tissue proliferation. We did not address the question of what mechanism acts mainly to reduce neointimal tissue proliferation in the clinical setting. Further studies are necessary to determine which is the main mechanism of action in reducing neointimal tissue proliferation after coronary stent implantation in patients with NIDDM: 1) direct action on DNA synthesis or 2) improvement of the insulin-resistant state (improvement of hyperglycemia and/or hyperinsulinemia).

It has been reported that neointimal tissue proliferation after coronary stent implantation is also accelerated in patients with impaired glucose tolerance (IGT) (29) and that hyperinsulinemia in patients with IGT is associated with increased in-stent neointimal tissue proliferation (30). Because insulin resistance and hyperinsulinemia are often present in patients with IGT, the question emerges whether troglitazone benefits patients with IGT in reducing neointimal tissue proliferation after coronary stent implantation.

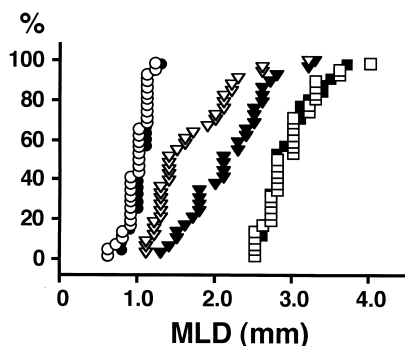

Figure 2. Cumulative distribution curves of minimal lumen diameter (MLD) at preintervention, at postintervention, and at follow-up. **Closed circle, closed square, and closed triangle** demonstrate MLD in troglitazone group at preintervention, at postintervention, and at follow-up, respectively. **Open circle, open square, and open triangle** demonstrate MLD in control group at preintervention, at postintervention, and at follow-up, respectively.

Table 3. Results of IVUS Measurements

	Troglitazone Group (n = 29 stents)	Control Group (n = 33 stents)	p Value
Follow-up interval (months)	6.3 ± 0.8	6.2 ± 0.6	0.9482
Stent area postintervention (mm ²)	7.3 ± 1.7	7.4 ± 2.2	0.8159
Lumen area postintervention (mm ²)	7.3 ± 1.7	7.4 ± 2.2	0.8159
Stent area follow-up (mm ²)	7.3 ± 1.8	7.3 ± 2.3	0.7995
Lumen area follow-up (mm ²)	5.3 ± 1.7	3.7 ± 1.7	0.0002
Intimal area follow-up (mm ²)	2.0 ± 0.9	3.5 ± 1.8	<0.0001
Intimal index follow-up (%)	27.1 ± 11.5	49.0 ± 14.4	<0.0001

Nolan et al. (31) have reported that troglitazone decreases insulin resistance and improves glucose tolerance in patients with IGT and/or obesity. Further studies are warranted to determine whether troglitazone reduces neointimal tissue proliferation after coronary stent implantation in patients with IGT. Because of the possibility of drug-induced hepatocellular injury (32), however, treatment with troglitazone may be limited.

Study limitations. The present study has some intrinsic limitations. The first is that it is a single-center, non-placebo-controlled study with a small number of study patients. A large-scale, multicenter, placebo-controlled study is warranted to determine whether troglitazone reduces angiographic restenosis and/or target lesion revascularization after coronary stent implantation in patients with NIDDM. The second limitation is our exclusion of patients with previously treated DM and patients with fasting glucose levels >7.77 mmol/liter. In these patients, insulin response to a glucose load may be different because of their insulin secretory defect. It has been reported that troglitazone is effective both when given alone (24–26) and when given in combination with either sulfonylurea (33), metformin (34), or insulin (35). However, further study is necessary to determine whether troglitazone alone or combined with other oral hypoglycemic agents or insulin can reduce neointimal tissue proliferation after coronary stent implantation in NIDDM patients with insufficiency of insulin secretion.

The third limitation is that analyses of IVUS images at the central articulation of Palmaz-Schatz stents were excluded. Several angiographic studies and IVUS studies have pointed out that the central articulation is the most frequent site for restenosis in Palmaz-Schatz stents (36,37). However, recent study using serial IVUS showed that the tendency for increased neointimal tissue accumulation at the central articulation was modest in comparison to the otherwise uniform neointimal tissue accumulation over the length of the stent (15).

Finally, we used the intimal index to estimate neointimal tissue accumulation over the length of the stent. This intimal index can underestimate the focal in-stent restenosis in which the neointimal accumulation is localized. However, aggressive neointimal growth in the diffuse in-stent restenosis, which was indicated by a greater intimal index in this study, has been associated with a higher frequency of

recurrent restenosis after angioplasty than that with focal in-stent restenosis.

Other glitazones. Recently, two other glitazones were clinically used. It has been reported that both rosiglitazone (38) and pioglitazone (39) improve glycemic control in patients with NIDDM. To our knowledge, however, there are no reports demonstrating that rosiglitazone reduces VSMC proliferation. It has been reported that pioglitazone inhibits growth-factor-induced proliferation of cultured VSMC in vitro (40) and reduces intimal hyperplasia after balloon-induced vascular injury in vivo (41). Further studies are necessary to determine whether other glitazones can reduce neointimal tissue proliferation after coronary stent implantation in patients with NIDDM.

Conclusions. Serial IVUS assessment has shown that administration of troglitazone reduces neointimal tissue proliferation after coronary stent implantation in patients with NIDDM.

Reprint requests and correspondence: Dr. Tsutomu Takagi, Division of Cardiology, Kobe General Hospital, Minatojima Nakamachi 4-6, Chuo-Ku, Kobe, Japan. E-mail: tx-tkg@ka2.sonnet.ne.jp.

REFERENCES

- Fischman DL, Leon MB, Baim DS, et al. A randomized comparison of coronary-stent placement and balloon angioplasty in the treatment of coronary artery disease. *N Engl J Med* 1994;331:496–501.
- Carrozza JP Jr, Kuntz RE, Fishman RF, Baim DS. Restenosis after arterial injury caused by coronary stenting in patients with diabetes mellitus. *Ann Intern Med* 1993;118:344–9.
- Klugherz BD, DeAngelo DL, Kim BK, Herrmann HC, Hirshfeld JW, Kolansky DM. Three-year clinical follow-up after Palmaz-Schatz stenting. *J Am Coll Cardiol* 1996;27:1185–91.
- Kastrati A, Schomig A, Elezi S, et al. Predictive factors of restenosis after coronary stent placement. *J Am Coll Cardiol* 1997;30:1428–36.
- Kornowski R, Mintz GS, Kent KM, et al. Increased restenosis in diabetes mellitus after coronary interventions is due to exaggerated intimal hyperplasia. A serial intravascular ultrasound study. *Circulation* 1997;95:1366–9.
- Law RE, Meehan WP, Xi XP, et al. Troglitazone inhibits vascular smooth muscle cell growth and intimal hyperplasia. *J Clin Invest* 1996;98:1897–1905.
- Graf K, Xi XP, Hsueh WA, Law RE. Troglitazone inhibits angiotensin II-induced DNA synthesis and migration in vascular smooth muscle cells. *FEBS Lett* 1997;400:119–21.
- Shinohara E, Kihara S, Ouchi N, et al. Troglitazone suppresses intimal formation following balloon injury in insulin-resistant Zucker fatty rats. *Atherosclerosis* 1998;136:275–9.
- Morikang E, Benson SC, Kurtz TW, Pershadsingh HA. Effects of

- thiazolidinediones on growth and differentiation of human aorta and coronary myocytes. *Am J Hypertens* 1997;10:440-6.
10. Report of WHO study group. Definition, diagnosis, and classification: diabetes mellitus. WHO Tech Rep Ser 1985;727:9-25.
11. Friedewald WT, Levy RI, Fredrickson DS. Estimation of the concentration of low-density lipoprotein cholesterol in plasma, without use of the preparative ultracentrifuge. *Clin Chem* 1972;18:499-502.
12. Hoffmann R, Mintz GS, Mehran R, et al. Intravascular ultrasound predictors of angiographic restenosis in lesions treated with Palmaz-Schatz stents. *J Am Coll Cardiol* 1998;31:43-9.
13. Takagi T, Yoshida K, Akasaka T, Hozumi T, Morioka S, Yoshikawa J. Intravascular ultrasound analysis of reduction in progression of coronary narrowing by treatment with pravastatin. *Am J Cardiol* 1997;79:1673-6.
14. Gibson CM, Kuntz RE, Nobuyoshi M, Rosner B, Baim DS. Lesion-to-lesion independence of restenosis after treatment by conventional angioplasty, stenting, or directional atherectomy. Validation of lesion-based restenosis analysis. *Circulation* 1993;87:1123-9.
15. Hoffmann R, Mintz GS, Dussaillant GR, et al. Patterns and mechanisms of in-stent restenosis. A serial intravascular study. *Circulation* 1996;94:1247-54.
16. Aronson D, Bloomgarden Z, Rayfield EJ. Potential mechanisms promoting restenosis in diabetic patients. *J Am Coll Cardiol* 1996;27:528-35.
17. Kawano M, Koshikawa T, Kanzaki T, Morisaki N, Saito Y, Yoshida S. Diabetes mellitus induces accelerated growth of aortic smooth muscle cells: association with overexpression of PDGF beta-receptors. *Eur J Clin Invest* 1993;23:84-90.
18. Bornfeldt KE, Raines EW, Nakano T, Graves LM, Krebs EG, Ross R. Insulin-like growth factors-I and platelet-derived growth factor-BB induces directed migration of human arterial smooth muscle cells via signaling pathways that are distinct from those of proliferation. *J Clin Invest* 1994;93:1266-74.
19. Kanzaki T, Shinomiya M, Ueda S, Morisaki N, Saito Y, Yoshida S. Enhanced arterial intimal thickening after balloon catheter injury in diabetic animals accompanied by PDGF beta-receptor overexpression of aortic media. *Eur J Clin Invest* 1994;24:377-81.
20. Stern MP. Do non-insulin-dependent diabetes mellitus and cardiovascular disease share common antecedents? *Ann Intern Med* 1996;124:110-6.
21. Stout RW. Insulin and atheroma: 20-y perspective. *Diabetes Care* 1990;13:631-4.
22. Banskota NK, Taub R, Zellner K, King GL. Insulin, insulin-like growth factor I and platelet-derived growth factor interact additively in the induction of protooncogene c-myc and cellular proliferation in cultured bovine aortic smooth muscle cells. *Mol Endocrinol* 1989;3:1183-90.
23. Murphy LJ, Ghahary A, Chakrabarti S. Insulin regulation of IGF-I expression in rat aorta. *Diabetes* 1990;39:657-62.
24. Suter SL, Nolan JJ, Wallence P, Gumbiner B, Olefsky JM. Metabolic effects of new oral hypoglycemic agents CS-045 in NIDDM subjects. *Diabetes Care* 1992;15:193-203.
25. Iwamoto Y, Kosaka K, Kuzuya T, Akanuma Y, Shigeta Y, Kaneko T. Effects of troglitazone: a new hypoglycemic agent in patients with NIDDM poorly controlled by diet therapy. *Diabetes Care* 1996;19:151-6.
26. Maggs DG, Buchanan TA, Burant CF, et al. Metabolic effects of troglitazone monotherapy in type 2 diabetes mellitus. A randomized, double-blind, placebo-controlled trial. *Ann Intern Med* 1998;128:176-85.
27. Kihara S, Ouchi N, Funahashi T, et al. Troglitazone enhances glucose uptake and inhibits mitogen-activated protein kinase in human aortic smooth muscle cells. *Atherosclerosis* 1998;136:163-8.
28. Yasunari K, Kohno M, Kano H, Yokokawa K, Minami M, Yoshikawa J. Mechanisms of action of troglitazone in the prevention of high glucose-induced migration and proliferation of cultured coronary smooth muscle cells. *Circ Res* 1997;81:953-62.
29. Takagi T, Yoshida K, Akasaka T, et al. Increased intimal hyperplasia in patients with impaired glucose tolerance after coronary stent implantation: a serial intravascular ultrasound study (abstr). *J Am Coll Cardiol* 1998;31 Suppl A:318A.
30. Takagi T, Akasaka T, Kaji S, Ueda Y, Morioka S. Increased intimal hyperplasia after coronary stent implantation in patients with hyperinsulinemia: a serial intravascular ultrasound study (abstr). *Circulation* 1998;98 Suppl 1:1-229.
31. Nolan JJ, Ludvik B, Beerdson P, Joyce M, Olefsky J. Improvement in glucose tolerance and insulin resistance in obese subjects treated with troglitazone. *N Engl J Med* 1994;331:1188-93.
32. Warkins PB, Whitcomb RW. Hepatic dysfunction associated with troglitazone. *N Engl J Med* 1998;338:916-7.
33. Iwamoto I, Kosaka K, Kuzuya T, Akanuma Y, Shigeta Y, Kaneko T. Effect of combination therapy of troglitazone and sulphonylureas in patients with Type 2 diabetes who were poorly controlled by sulphonylurea therapy alone. *Diabet Med* 1996;13:365-70.
34. Inzucchi SE, Maggs DG, Sollett GR, et al. Efficacy and metabolic effects of metformin and troglitazone in type II diabetes mellitus. *N Engl J Med* 1998;338:867-72.
35. Schwartz S, Raskin P, Fonseca V, Graveline JF, for the Troglitazone and Exogenous Insulin Study Group. Effect of troglitazone in insulin-treated patients with type II diabetes mellitus. *N Engl J Med* 1998;338:861-6.
36. Dussaillant GR, Mintz GS, Pichard AD, et al. Small stent size and intimal hyperplasia contribute to restenosis: a volumetric intravascular ultrasound analysis. *J Am Coll Cardiol* 1995;26:720-4.
37. Ikari Y, Hara K, Tamura T, Saeki F, Yamaguchi T. Luminal loss and site of restenosis after Palmaz-Schatz coronary stent implantation. *Am J Cardiol* 1995;76:117-20.
38. Grunberger G, Weston WN, Patwardhan R, Rappaport EB. Rosiglitazone once or twice daily improves glycemic control in patients with type 2 diabetes (abstr). *Diabetes* 1999;48:A102.
39. Mathisen A, Geerloff J, Houser V, and the Pioglitazone 026 Study Group. The effect of pioglitazone on glucose control and lipid profile in patients with type 2 diabetes (abstr). *Diabetes* 1999;48:A102.
40. Peuler JD, Phare SM, Iannucci AR, Hodorek MJ. Differential inhibitory effects of antidiabetic drugs on arterial smooth muscle cell proliferation. *Am J Hypertens* 1996;9:188-92.
41. Yoshimoto T, Naruse M, Shizume H, et al. Vasculo-protective effects of insulin sensitizing agent pioglitazone in neointimal thickening and hypertensive vascular hypertrophy. *Atherosclerosis* 1999;145:333-40.