

# Contemporary unconventional clinical use of co-trimoxazole

E. Goldberg and J. Bishara

Infectious Diseases Unit, Rabin Medical Centre, Beilinson Hospital, and Sackler Faculty of Medicine, Tel-Aviv University, Tel-Aviv, Petah-Tiqva, Israel

## Abstract

In the late 1960s, the combination of trimethoprim and sulphamethoxazole (co-trimoxazole) was introduced into clinical practice and used to treat many infectious diseases, such as urinary tract infections, respiratory infections, sexually transmitted diseases, Gram-negative sepsis, enteric infections and typhoid fever. Subsequently, co-trimoxazole was reported to be effective against numerous bacterial, fungal and protozoal pathogens, including *Nocardia*, *Listeria monocytogenes*, *Brucella*, *Stenotrophomonas maltophilia*, *Burkholderia*, *Coxiella burnetii*, *Tropheryma whippelii*, atypical mycobacteria, and *Pneumocystis jirovecii*. Among protozoal infections, in addition to toxoplasmosis, co-trimoxazole has been used to treat susceptible *Plasmodium falciparum*, *Cyclospora* and *Isospora* infections. Several retrospective and prospective studies have demonstrated good clinical outcome with co-trimoxazole in treating invasive methicillin-resistant *Staphylococcus aureus* infections. We summarize herein the accumulated evidence in the literature on the new, 'unconventional' clinical use of co-trimoxazole during the last three decades. In the era of widespread antibiotic resistance and shortage of new antibiotic options, large-scale, well-designed studies are needed to explore the tremendous potential concealed in this well-established drug.

**Keywords:** Bactrim, co-trimoxazole, septrin, trimethoprim–sulphamethoxazole

**Article published online:** 24 June 2011

*Clin Microbiol Infect* 2012; **18**: 8–17

**Corresponding author:** J. Bishara, Infectious Diseases Unit, Rabin Medical Centre, Beilinson Hospital, Tel-Aviv, Petah-Tiqva 49100, Israel

**E-mails:** [jihadb@clalit.org.il](mailto:jihadb@clalit.org.il); [bishara@netvision.net.il](mailto:bishara@netvision.net.il)

## Introduction

In the era of rapidly escalating antibiotic resistance, along with stagnation of novel antimicrobial production, better compliance with infection control measures and rational use of new antimicrobial agents has become more crucial than ever. In addition, every older antimicrobial agent in our arsenal should be maximally 'squeezed'.

Trimethoprim–sulphamethoxazole (co-trimoxazole) is a well-established compound that is extensively used for various indications in countries with limited resources, offering an additional option in the battle against many pathogens, owing to its low cost, acceptable toxicity profile, availability by both oral and intravenous routes, and bactericidal activity. In the 1930s, a promising new compound was found to possess antimicrobial qualities, especially in animal models. This compound, Prontosil, was one of the first sulphonamide dyes to demonstrate antistreptococcal activity together with a good

safety profile [1]. Several modified sulphonamide preparations were produced in later years, improving the safety and specific anti-infectious activity in different sites, such as the central nervous system (CNS), respiratory tract and urinary tract [2].

Trimethoprim was first synthesized during the 1950s, and immediately demonstrated antibacterial activity *in vitro* [3]. During the next decade, it was used in different clinical settings, such as chronic bronchitis, staphylococcal pneumonia, Gram-negative bacteraemia and urinary tract infections [4].

Because of the closely related mechanisms of action, the combination of trimethoprim and sulphamethoxazole (Fig. 1) was investigated immediately, and was found to be synergistic [4].

During the first 2 years of clinical experience, co-trimoxazole was reported to be effective in different clinical conditions, such as urinary tract infections, respiratory tract infections, sexually transmitted diseases, Gram-negative sepsis and typhoid fever [5]. However, widespread use of this drug has led to increasing resistance rates among enteric and respiratory pathogens, peaking during the 1990s [6]. Gradu-



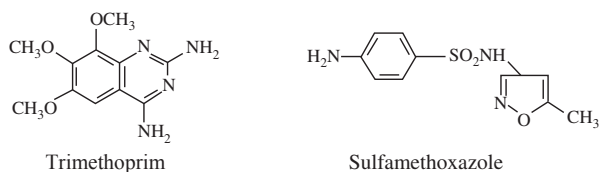

**FIG. 1.** Trimethoprim–sulphamethoxazole molecular structure.

ally, its use in these ‘conventional’ settings diminished, while other clinical uses were being explored.

During the last three decades, co-trimoxazole re-emerged as an effective treatment for numerous pathogens, including bacteria, fungi and parasites. Its effectiveness has been well documented in some studies, whereas in others the data are sparse and of low quality.

In this review, we present updated data regarding the ‘unconventional’ use of this drug, other than for nocardiosis, toxoplasmosis and *Pneumocystis jiroveci* pneumonia. Table 1 summarizes the reported literature on the clinical use of co-trimoxazole during the past three decades.

## Bacterial Pathogens

### *Actinomyces*

Evidence of *in vitro* susceptibility of *Actinomyces* to co-trimoxazole exists in the literature [7]. However, very few clinical data are available. Several case series describe successful treatment of actinomycetoma and skin infections with co-trimoxazole [8,9], usually in combination with other drugs, such as penicillin, ampicillin, gentamicin and doxycycline.

### *Aeromonas hydrophila*

*Aeromonas* spp. have good *in vitro* susceptibility to co-trimoxazole [10], although there is a wide range of susceptibility, depending on the specific species and geographical location. There are sparse clinical data showing successful treatment of mainly gastroenteritis and skin and soft tissue infections with co-trimoxazole used as monotherapy [11,12], but they are derived from case series and case reports only.

### *Achromobacter*

This emerging nosocomial pathogen shows over 75% susceptibility to co-trimoxazole *in vitro*. Clinical data consist of small case series [13,14] and case reports demonstrating good clinical outcome in most patients, especially in bacteraemia and urinary tract infection.

### *Stenotrophomonas maltophilia*

This pathogen is a growing threat to hospitalized patients, especially if they are immunosuppressed. Susceptibility to co-

trimoxazole has been known and reported for a long time. Clinical information has been derived from numerous case reports, including cases of endocarditis and meningitis. Retrospective studies have demonstrated clinical success in cases of bacteraemia or sepsis [15,16]. A systematic review of skin infections with this pathogen in patients with haematological malignancy demonstrated good cure rates [17]. However, resistance is already developing, and may limit the use of co-trimoxazole in this setting [18].

### *Brucella*

This common zoonotic pathogen has been successfully treated with co-trimoxazole since the 1970s. However, owing to a lack of robust evidence, it is considered to be a second-line treatment [19]. The data derive from many case reports and case series dealing mainly with brucella endocarditis or CNS infection, usually in combination with other drugs such as rifampicin, doxycycline and gentamicin. Several retrospective and prospective studies have demonstrated the efficacy of co-trimoxazole in brucellosis, including in children [20] and pregnant women [21]. Two randomized controlled trials (RCTs) evaluated co-trimoxazole in the treatment of brucellosis. However, in one study, co-trimoxazole was included in both treatment arms [22]. The other study compared six different treatment regimens, including co-trimoxazole alone. All treatment arms were comparable, except for streptomycin plus doxycycline. In light of this information, co-trimoxazole can be considered as a treatment option for brucellosis, especially in pregnant women.

### *Burkholderia*

*Burkholderia cepacia*. This Gram-negative pathogen causes severe infections, especially in patients with cystic fibrosis and chronic granulomatous disease. It is highly resistant to many antibiotics, but *in vitro* data show good sensitivity to co-trimoxazole. Clinical data derive from case reports and case series [23,24] only, and show good clinical response. No large-scale trial was found in the literature.

*Burkholderia pseudomallei*. This is the causative agent of melioidosis. It is a Gram-negative pathogen that is common in Southeast Asia, causing serious infections such as pneumonia, sepsis, intra-abdominal abscesses and skin infections, among both locals and returning travellers. Co-trimoxazole plays an important role in the treatment of this pathogen, although not as monotherapy, as most of the case reports and case series describe drug combinations, especially with ceftazidime. Two RCTs compared different regimens that included co-trimoxazole [25,26]. Another randomized trial compared

TABLE 1. Summary of the reported literature on the clinical use of co-trimoxazole in the last three decades

Pathogen	References		Sample size	Presentation	Special population	Comparator	Result
	Type	No.					
Bacterial pathogens							
<i>Actinomyces</i>	Case series	3	16	Actinomycetoma	—	NA	Cure with Cot + Gen + Dox
	Case report	1	7	Actinomycetoma	—	NA	Cure with Cot + Pen, Gen, Amo
<i>Brucella</i>	Case series	6	28	Cutaneous	—	NA	Cure
	Case series	6	28	Epididymo-orchitis	—	NA	75–90% cure with Cot + Rif or Dox
				Endocarditis	—	NA	Cure with Cot + Tet + Strep
				Endocarditis	—	NA	Cure with Cot + Tet + Strep/Gen
				Neurobrucellosis	—	NA	All alive, 8/14 no sequelae with Cot + Rif, Tet, Strep
				Skeletal brucellosis	—	NA	94% improved, 6% relapsed (Cot with Rif)
				Meningitis	—	NA	Cure with Cot + Rif/Dox
				Brucellosis	—	NA	13.8% relapse with Cot + Rif
	Retrospective	2	415	Brucellosis	—	NA	2.5% relapse with Cot + Dox
				Brucellosis	Pregnant	NA	Protective against spontaneous abortion RR 0.14 (95% CI 0.06–0.37; $p < 0.0001$ )
	Case report	4	3	Endocarditis	—	NA	Cure with Rif and/or Dox/Gen
	Meta-analysis	1	415	Breast abscess	—	NA	Cure with Dox
	RCT	2	280	Brucellosis	—	Cot + Rif vs. Cot + Dox	Cot recommended as second line
				Brucellosis	—	Cot + Rif vs. Cot + Dox	Less relapse with Dox than with Rif
				Brucellosis	—	Cot vs. Dox, Dox + Rif, Dox + Strep	Cure in 52/64 with Cot
				Brucellosis	—	Cot vs. Dox, Dox + Rif, Dox + Strep	Comparable to all regimens, inferior to Strep + Dox
<i>Listeria</i>	Prospective	1	16	Brucellosis	Children	NA	100% cure with Cot + Rif
	Case report	11	2	Brain abscess	Multiple myeloma	NA	Success with Cot + Gen
				Meningitis	ITP	NA	Success with Cot
				Meningitis	RA	NA	Success with Cot
				Meningitis	—	NA	Success with Cot
				Vascular graft infection	Aortic graft	NA	Success with Cot + Aug
				Endocarditis	—	NA	Success with Cot + Rif + Tei
				Spinal cord abscess	—	NA	Clinical stabilization with Cot
				Bacteraemia and meningitis	ALL	NA	Improved after Cot was added
				Tenosynovitis	AIDS	NA	Success with Amox + Gen + Cot
				Bacteraemia	Liver transplant	NA	Success with Cot
				Osteomyelitis	CLL	NA	Success with Cot
				Septic arthritis	RA	NA	Success with Cot
				Sepsis	Pregnant	NA	Success with Cot + Amp + Gen
	Case series	1	8	Meningoencephalitis	—	NA	100% cure with Cot alone
	Case-control	1	90	Listeriosis	Solid organ transplantation	NA	OR for listeriosis with Cot prophylaxis 0.07 ( $p = 0.029$ )
	Retrospective	1	22	Meningoencephalitis	Age, alcohol, lymphoma, leukaemia, myeloma	Amp ± Gen vs. Amp + Cot	56% failure
				Meningoencephalitis	Lung transplant	Amp ± Gen vs. Amp + Cot	6.7% failure
				Pneumonia	MSM	NA	Successful treatment in all cases
	Case report	4	1	Colitis	—	NA	—
				Pyomyositis	—	NA	—
				Gastroenteritis	—	NA	—
	Case series	2	5	Foot trauma	—	NA	One received cot as maintenance: successful
				Travellers' diarrhoea	—	NA	Two received Cot: both recovered
	Case report	7	1	VAP	Head injury	NA	Successful treatment but recurrence
				VAP	—	NA	Success
<i>Aeromonas</i>	Case report	4	1	Pneumonia	—	NA	28.5% death
				Colitis	—	NA	6.7% death
				Pyomyositis	—	NA	—
				Gastroenteritis	—	NA	—
	Case series	2	5	Foot trauma	—	NA	—
				Travellers' diarrhoea	—	NA	—
	Case report	7	1	VAP	Head injury	NA	—
<i>Stenotrophomonas</i>	Case report	7	1	VAP	Head injury	NA	—

TABLE 1. Continued

Pathogen	References		Sample size	Presentation	Special population	Comparator	Result
	Type	No.					
<i>Adromabacter</i>			2	Endocarditis	VP shunt	NA	Success with Cot + TC
			2	Meningitis	Preterm baby	NA	Success with Cot + Cip
			1	Sepsis	Neurosurgery	NA	Success with Cot + Cip
			1	Peritonitis	Liver transplant	NA	Success with Cot + Min
Retrospective			1	Osteomyelitis	Dialysis	NA	Success with Cot + Gen
		2	6	Bacteraemia	S/P disectomy	NA	Success with Cot + TC
		33	33	Sepsis	HSCt	NA	Success with Cot + Oflo
	Systematic review	1	13	Skin infections	ICU patients	NA	45.5% mortality with Cot alone or in combination
<i>Adromabacter</i>			4	UTI	Haematological malignancy	NA	9/13 patients recovered with Cot ± Cef, TC, Cip, Az, Moxal
	Case series	2	4	Bacteraemia	—	NA	Two cured, one relapse, one lost to follow-up with Cot
	Case report	1	4	Pulmonary infection	Cancer	NA	All responded to treatment
	Case report	1	1	Neck abscess	—	NA	Success with Cot + Pip
<i>Burkholderia pseudomallei</i>			1	Pericarditis	—	NA	Cure with Cef, Aug
			1	Arthritis	—	NA	Cure with Cef, Dox, Aug
			2	Prostatitis	—	NA	Cure with Cef, Dox, Chlor
			1	Co-infection with <i>Mycobacterium avium</i>	—	NA	Cure with Imi-Cef, Dox, Aug
			1	Osteomyelitis	—	NA	Cure with Cef, Dox
			2	Lung mass	—	NA	Cure with Cef ± Dox
			1	Transverse myelitis	—	NA	Cure with Cef
			1	Adrenal abscess	—	NA	Cure with Cef
Case series		3	5	Cranial melioidosis	—	NA	83% cure with Cef
			2	Liver abscess	—	NA	Two died with Cef
		9	9	Melioidosis	—	NA	All cured with Cef, Mer, Aug
		241	241	Severe melioidosis	—	Cef + Cot vs. Cef	No difference in mortality, more treatment change with Cef alone
RCT		3	180	Melioidosis	—	Cot + Dox vs. Cot + Dox + Chlor	Cot + Dox was as effective and showed more tolerance
		102	102	Severe melioidosis	—	Cef-Sul + cot vs. Cef + Cot	No difference in mortality, success or tolerance
	Case report	2	1	Liver abscess	CGD	NA	Success
	Case series	2	3	Meningitis	Infant	NA	Success
<i>Coxiella burnetii</i>			5	Endocarditis	Children	NA	Success with polymyxin
			2	Acute Q-fever	IVDU	NA	Long-term Cot therapy decreased obstetric complications, chronic Q-fever and placental infection
	Retrospective	2	53	Endocarditis	Pregnancy	NA	Successful treatment in 19/20 with Cot + Tet
			20	Endocarditis	—	NA	Success with Cot + Dox following valve replacement
	Case series	2	3	Endocarditis	—	NA	Success with Cot + Tet
	Case report	1	2	Endocarditis	—	NA	Success with Cot but relapse
	Case series	4	4	Endocarditis	—	NA	Success with Cot + Tet
			2	Classic Whipple's disease	—	NA	Success with Cot maintenance following Cef + Gen
<i>Tropheryma whippelii</i>			18	Endocarditis	—	NA	Success with Cot
			12	Cerebral disease	—	NA	16/18 cured with Cot and Cef, Cip, Dox, Plaq, Van, Gen
			4	Endocarditis	—	NA	7/10 improved or stable with Cot + Cef, Amp, Amox, Strep, Dox, Rif
	Case report	7	2	Endocarditis	—	NA	Success with Cot + Cef, Pen, Gen
			1	Cerebral disease	—	NA	Success with Cot + Dox + Plaq
			1	Ophthalmic	—	NA	Success with Cot + Cef
			1	Whipple's disease	Renal transplant	NA	Success with Cot + Cef + Van
			1	Cerebral disease	—	NA	Failure with Cot, resistance identified.
Prospective cohort		1	14	Classic Whipple's disease	—	NA	Success with Cot + Mer
			1	Whipple's disease	—	NA	Relapse with Cot after 14 months
			1	Whipple's disease	—	NA	5/14 died, 3 did not respond to Cot, 10 improved but 5 failed late and relapsed (Gen, Amox, Cef, PT as induction)
			1	Whipple's disease	—	NA	Cure in 39/40 patients, 1 required change in therapy
RCT		1	40	Whipple's disease	—	Mer vs. Cef with Cot maintenance	Success with 15/16 treated with Cot alone or with Pen + Strep
Retrospective		1	52	Whipple's disease	—	NA	

TABLE 1. Continued

Pathogen	References		Sample size	Presentation	Special population	Comparator	Result
	Type	No.					
Comparative study (retrospective)		1	30	Whipple's disease	—	12 Cot vs. 22 Tet	1/12 dead with Cot 6/22 dead with Tet Success in 12/13 with Cot treatment cycle, and in 13/22 with Tet treatment cycle Success in all patients Success in 100%, recurrence in 2
<i>Klebsiella</i>	Case series	1	10	Donovanosis	—	NA	Success
<i>Granulomatis (donovanosis)</i>	Prospective	1	116	Donovanosis	—	NA	Failure
	Case report	2	1	Sclerosing granuloma inguinale	—	NA	45/76 survived with Van
			1	Penile donovanosis	—	NA	One relapse with Cot, 9 relapses with Van
<i>Staphylococcus aureus</i>	Retrospective	7	38	MRSA bacteraemia	—	38 Cot vs. 76 Van	26% failure with Cot, 25% failure with Clin 97.7% did not return to hospital with Cot 96.5% did not return to hospital with Clin 6/6 cured with Cot + topical antibiotics 14/18 cured with Cot ± Rif 26/27 cured with Cot (one bacteraemia failed)
			54	Skin and soft tissue—CA-MRSA	—	Cot vs. 20 Clin	7/7 cured with cot (5 MSSA and 2 CA-MRSA)
			415	Skin and soft tissue—CA-MRSA	Children	215 Cot	5/6 cured with Benz Pen (5 MSSA and 1 CA-MRSA)
			6	Acute otitis media	Children	200 Clin	17% failure with Cot 26% failure with placebo 9% recurrence with Cot
			18	Skin and soft tissue—CA-MRSA	—	NA	28% recurrence with placebo
			27	MRSA infections—skin (15), bacteraemia (4), renal abscess (3), arthritis (2), endocarditis (1), psoas abscess (1), meningitis (1)	—	NA	4.1% failure with Cot 5.3% failure with placebo 12.9% recurrence with Cot
				Impetigo	Aboriginal children	7 Cot vs. 6 Benz Pen	26.4% recurrence with placebo Success in 24/27 with Cot + Rif Success in 19/21 with Clox
	RCT	7	13	Uncomplicated skin abscess	—	88 Cot vs. 102 placebo (all cases underwent drainage)	Success in 6/8 MRSA with Cot Success in 15/15 MRSA with Dox MRSA pneumonia in 1/21 with Cot, in 7/19 with placebo Success in MSSA: 16/22 with Cot, 31/32 with Van
			190	Uncomplicated skin abscess	Children	73 Cot vs. 76 placebo (all cases underwent drainage)	Success in MRSA: 21/21 with Cot, 26/26 with Van Success only after Cot was added to Van + Rif Failure with Lin, success with Cot + Gen Cure when added to other antibiotics 2/3 survived with Cot + Van 10/17 cured with Cot alone 6/7 cured with implant removal 5/6 cured with Cot
			149	Osteomyelitis	—	28 Cot + Rif 8 weeks vs. 22 Clox 6 weeks	
			48	Skin and soft tissue infection	—	14 (8 MRSA) Cot vs. 20 (15 MRSA) Dox	
			34	Ventilated severe burn patients—prophylaxis for MRSA pneumonia	—	21 Cot 19 placebo	
			40	MRSA + MRSA infections	—	43 Cot	
			101	Endocarditis	IVDU	58 Van	
	Case report	2	2	Endocarditis	Pregnancy, IVDU	NA	
	Case series	1	1	Infected bronchiectasis	—	NA	
	Prospective	2	17	MRSA meningitis	—	NA	
			6	Infected orthopaedic implants	—	NA	
				Osteomyelitis	—	NA	

TABLE 1. Continued

Pathogen	References		Sample size	Presentation	Special population	Comparator	Result
	Type	No.					
<i>Mycobacterium</i>	Case report	4	1	<i>Mycobacterium tuberculosis</i>	Immunocompromised	NA	Clinical improvement with Cot
			1	Line sepsis with <i>Mycobacterium fortuitum</i>	Leukaemia	NA	Cure with Cot + Cip + AmI + Cla
			1	<i>M. fortuitum</i> lung abscess	—	NA	Cure with Cot
			1	<i>M. fortuitum</i> meningitis	—	NA	Cure with Cot + Rif
	Case series	2	2	<i>M. fortuitum</i> skin infection	—	NA	Cure with Cot
			3	Fish tank granuloma— <i>Mycobacterium marinum</i>	—	NA	Cure with Cot
	Retrospective	2	24	<i>M. marinum</i> skin infection	—	NA	13/19 improved with Cot
			69	Prophylaxis for <i>M. avium</i> complex	HIV	NA	5/5 improved with Cot + Min 6/17 developed MAC infection with Cot prophylaxis 34/52 developed MAC infection with no prophylaxis
Protozoa							
<i>Acanthamoeba</i>	Case report	2	1	CNS abscess	Liver transplant	NA	Cure with Cot + Rif
<i>Plasmodium</i>			3	Meningitis	—	NA	2/3 survived with Cot + Rif + Ket
	RCT	8	57	Uncomplicated <i>Plasmodium falciparum</i>	Children	Cot + artesunate vs. Chlo + artesunate	100% cure both groups
			181	Uncomplicated <i>P. falciparum</i>	Children	Cot + artesunate vs. amodiaquine + artesunate	100% cure both groups
			218	Recurrent uncomplicated malaria	Children	Rif + Cot + Iso vs. mefloquine vs. quinine + SP	Clinical failure 0%, parasitological failure 9% Clinical failure 0%, parasitological failure 0% Clinical failure 1%, parasitological failure 3% Clinical and parasitological success 87% Clinical and parasitological success 80%
			205	Malaria pneumonia	Children	Cot vs. SP	Cure rate 88.2%
			98	Uncomplicated <i>P. falciparum</i>	Children	Cot (3 days) vs. Cot (5 days) vs. Chlo	Cure rate 84.8%
			268	Uncomplicated malaria	Children	Cot vs. SP	Cure rate 74.2%
			61	Uncomplicated <i>P. falciparum</i>	Children	Rif + Cot + Iso vs. chloroquine	Cure rate 96.7%
			165	<i>Plasmodium vivax</i> malaria	Children	Cot vs. Chlo	Cure rate 94.5%
<i>Isospora</i>	Case report	6	1	Diarrhoea	HIV	NA	41/41 cured with no recurrence
			1	Diarrhoea	Thymoma	NA	7/20 cured with no recurrence
			1	Diarrhoea	Intestinal transplant	NA	100% cured with both treatments
			1	Diarrhoea	Liver transplant	NA	Faster parasite clearance with Chlor
			1	Diarrhoea	Renal transplant	NA	Death after 1 month
			1	Diarrhoea	Lymphoma	NA	Cure with recurrence
			26	Diarrhoea	HIV	NA	Cure, no recurrence
	Retrospective	2	20	Diarrhoea	HIV	NA	Cure, no recurrence
			22	Diarrhoea	HIV	NA	Cure, no recurrence
	RCT	2	32	Prophylaxis following <i>Isospora</i> diarrhoea	HIV	Cot vs. Cip	All cured, 9 relapsed
<i>Cyclospora</i>	Retrospective	2	6	Travellers' diarrhoea	—	NA	All cured, 47% recurrence, all responded to Cot
			7	Travellers' diarrhoea	—	NA	Cure in 10/10 with Cot
	Case series	1	5	Diarrhoea	—	NA	Cure in 9/12 with Cip, 3 failures cured with Cot
	Case report	1	1	Diarrhoea	—	NA	No recurrence
	RCT	3	20	Diarrhoea	HIV	Cot vs. Cip	No recurrence
			19	Diarrhoea	Children	Cot vs. placebo	50% recurrence
			40	Diarrhoea	—	Cot vs. placebo	All cured
	Prospective	1	8	Travellers' diarrhoea	—	NA	All cured

ALL, acute lymphoblastic leukaemia; AmI, amikacin; Amp, ampicillin; Aug, augmentin; Benz, Pen, benzathine penicillin; CA-MRSA, community-acquired methicillin-resistant *Staphylococcus aureus*; Cef, ceftriaxone; Cefz, cefazidime; CGD, chronic granulomatous disease; Chlor, chloramphenicol; Chlo, chloroquine; CI, confidence interval; Cip, ciprofloxacin; Cla, clindamycin; Clin, clindamycin; CLL, chronic lymphocytic leukaemia; Clox, cefaclor; CNS, central nervous system; Cot, co-trimoxazole; Dox, doxycycline; Gen, gentamicin; HIV, human immunodeficiency virus; HSC, hematopoietic stem cell transplantation; ICU, intensive-care unit; Imi, imipenem; Iso, isoniazid; ITP, idiopathic thrombocytopenic purpura; IVDU, intravenous drug user; Ket, ketoconazole; Lin, linezolid; MAC, *Mycobacterium avium* complex; Mer, meropenem; Min, minocycline; Moxal, moxalactam; MRSA, methicillin-resistant *Staphylococcus aureus*; MSM, men who have sex with men; MSSA, methicillin-sensitive *Staphylococcus aureus*; NA, not assessed; Oflo, ofloxacin; Pen, penicillin; Pip, piperacillin; Plaq, plaquenil; PT, piperacillin-tazobactam; RA, rheumatoid arthritis; Rif, rifampin; RR, relative risk; SP, sulphadoxine-pyrimethamine; S/P, status post; Strep, streptomycin; TC, ticarcillin-clavulanate; Tet, tetracycline; UTI, urinary tract infection; Van, vancomycin; VAP, ventilator associated pneumonia; VP, ventriculoperitoneal.

the combination of co-trimoxazole and ceftazidime with ceftazidime alone, and found no significant difference in efficacy. However, there were fewer treatment changes with co-trimoxazole.

#### ***Listeria monocytogenes***

Since the 1980s, co-trimoxazole has been used successfully in the treatment of *L. monocytogenes*, a Gram-positive bacillus that causes serious infections such as sepsis and meningitis, especially in older and immunosuppressed patients. Case reports and a case series demonstrated efficacy of co-trimoxazole in treating listeriosis, both in combination with other drugs (such as gentamicin, amoxycillin and rifampicin) and as monotherapy. A case-control study in solid organ transplant patients demonstrated that co-trimoxazole prophylaxis was a significant protective factor against listeriosis [27]. A retrospective study in patients with *Listeria* meningoencephalitis demonstrated superiority of co-trimoxazole with ampicillin over gentamicin with ampicillin [28]. Thus, co-trimoxazole is a legitimate option in the treatment of *Listeria* infections.

#### ***Coxiella burnetii***

Very few data are available concerning the use of co-trimoxazole in Q-fever. Case reports showed success of co-trimoxazole alone or in combination with tetracyclines in the treatment of Q-fever endocarditis. A retrospective analysis of Q-fever endocarditis demonstrated good cure rates with co-trimoxazole and tetracycline [29]. Another retrospective study demonstrated the efficacy of prolonged co-trimoxazole therapy in pregnant women with acute Q-fever, preventing obstetric complications, chronic Q-fever and placental infection [30]. More data are required to assess the importance of co-trimoxazole in the treatment of Q-fever.

#### ***Tropheryma whippelii***

This causative agent of Whipple's disease has been treated with different drug combinations, including co-trimoxazole, especially as long-term maintenance therapy. Numerous case reports and case series showed the efficacy of co-trimoxazole in the treatment of CNS disease and classic Whipple's disease, either alone or in combination with ceftriaxone, or doxycycline and others. One RCT compared meropenem with ceftriaxone as initial treatment of Whipple's disease. Both groups received co-trimoxazole maintenance therapy, with excellent results [31]. Two retrospective studies demonstrated good results with co-trimoxazole alone or in combination with penicillin and streptomycin [32,33]. However, one prospective study [34] and some case reports raised the question of resistance to co-trimoxazole in

patients with relapses or failures. Bearing this in mind, co-trimoxazole may still be considered as an important therapeutic option in Whipple's disease.

#### ***Klebsiella granulomatis***

Donovanosis is a sexually transmitted disease caused by *K. granulomatis*, formerly known as *Calymmatobacterium granulomatis*. Donovanosis is a rare condition limited to very few geographical locations, such as Papua New Guinea, South Africa, India and Brazil. Successful treatment with co-trimoxazole was documented in the early 1980s, both in a case series [35] and in a prospective study of 116 patients [36]. Although some recurrences and failures were documented in these studies [37], co-trimoxazole is considered to be a second-line choice in the European guidelines for the treatment of donovanosis [38].

#### **Methicillin-resistant *Staphylococcus aureus* (MRSA)**

*S. aureus*, especially MRSA, is one of the most important and problematic pathogens, both in healthcare-associated and in community-acquired infections. The mortality rate of inpatients with *S. aureus* infection is five times higher than in other patients. One of the factors contributing to the high mortality rate is the scarcity of effective and safe treatments, especially in the case of MRSA [39]. The last decade has revealed a growing incidence of community-acquired MRSA, affecting healthy individuals and spreading quickly across the globe.

Co-trimoxazole has been shown to be active against *S. aureus* (including MRSA) *in vitro*. Its components have synergistic bactericidal activity against *S. aureus* [40]. In our centre, the susceptibility of nosocomial bloodstream MRSA isolates to co-trimoxazole increased from 31% in 1988 to 92% in 1997 [41]. The same trends in susceptibility to co-trimoxazole were observed in the USA [42,43].

However, clinical evidence of co-trimoxazole efficacy against MRSA *in vivo* is very limited. There are a few case reports and case series demonstrating the efficacy of co-trimoxazole in MRSA endocarditis and pulmonary infection when used with other drugs. Surprisingly, we found seven randomized controlled trials, seven retrospective studies and two prospective studies evaluating co-trimoxazole in different staphylococcal infections. One RCT demonstrated the efficacy of co-trimoxazole in preventing MRSA pneumonia in severe burn patients [44]. Two other RCTs demonstrated that co-trimoxazole treatment prevented recurrences after drainage of community-acquired MRSA uncomplicated skin abscesses in adults and children [45,46]. Other skin and soft tissue infections and osteomyelitis caused by *S. aureus* were investigated in three RCTs, which indicated equal efficacy with co-trimoxazole and other antibiotics (penicillin, cloxacil-



lin and doxycycline) [47–49]. The only RCT comparing co-trimoxazole with vancomycin was performed in the 1990s on intravenous drug abusers with *S. aureus* bacteraemia. Vancomycin showed superiority in methicillin-sensitive *S. aureus* infections, but was equal to co-trimoxazole in MRSA infections [50]. Several other small retrospective and prospective studies demonstrated good clinical outcome with co-trimoxazole in skin and soft tissue infections, infected orthopaedic implants, osteomyelitis and otitis media. In a retrospective cohort study comparing co-trimoxazole with vancomycin in the treatment of MRSA bacteraemia, we found similar mortality rates in both groups, and a lower relapse rate in the co-trimoxazole group [39]. Overall, it appears that co-trimoxazole is a promising option in treating MRSA, although well-designed RCTs comparing it with vancomycin are required.

### **Mycobacterium**

*In vitro* susceptibility of different mycobacteria, including *Mycobacterium tuberculosis*, to sulphonamides and subsequently to co-trimoxazole has been investigated for decades, with varying results. However, there are several case reports and case series showing the efficacy of co-trimoxazole in infections with *Mycobacterium fortuitum*, *Mycobacterium marinum* and even *M. tuberculosis* [51]. A retrospective study showed a good clinical response to co-trimoxazole in patients with *M. marinum* skin infections. Another retrospective study demonstrated the efficacy of co-trimoxazole in the prevention of *Mycobacterium avium* complex infections in human immunodeficiency virus (HIV) patients. No prospective trials are available.

## **Protozoa**

### **Malaria**

This common parasite can cause serious infections in adults and children. Evidence of *in vitro* susceptibility to co-trimoxazole, especially for *Plasmodium falciparum*, has existed in the literature for decades. In HIV patients, there is a known relationship between prophylaxis with co-trimoxazole and a decrease in the incidence of malaria [52–54]. Eight RCTs assessed the efficacy of co-trimoxazole in the treatment of malaria, all of them in children, and most of them in uncomplicated *P. falciparum* infections. Two of these studies examined the combination of co-trimoxazole with rifampin and isoniazid in the treatment of uncomplicated malaria. This combination proved to be effective and safe as compared with chloroquine, mefloquine or quinine–sulphadoxine–pyrimethamine [55,56]. Two other studies

compared co-trimoxazole–artesunate with other drug combinations (chloroquine–artesunate and amodiaquine–artesunate) in the treatment of uncomplicated *P. falciparum* infections, and showed excellent results in both groups [57,58]. The remaining studies demonstrated equal or superior efficacy of co-trimoxazole alone as compared with chloroquine or sulphadoxine–pyrimethamine in *P. falciparum* [59–61] and *Plasmodium vivax* [62] infections. Although the data are relevant for a specific population, co-trimoxazole is an excellent and relatively unknown treatment option for malaria.

### **Acanthamoeba**

This parasite can cause devastating CNS infections, with very few effective treatment options. Case reports describing successful treatment usually include combinations of multiple drugs, including co-trimoxazole [63,64].

### **Isospora belli**

Immunosuppressed individuals, specifically HIV patients, are the target of this parasite, which causes gastrointestinal infections. Co-trimoxazole has been used as a treatment for this pathogen since the 1980s, with several case reports and two retrospective studies demonstrating successful treatment. One small RCT compared co-trimoxazole with ciprofloxacin in HIV patients with isosporiasis, and showed excellent results with co-trimoxazole [65]. Another RCT demonstrated the efficacy of co-trimoxazole in the prevention of isosporiasis after the initial episode in HIV patients [66]. These data are reflected in the CDC guidelines, which recommend co-trimoxazole as the treatment of choice for isosporiasis in HIV patients [67].

### **Cyclospora**

Adult travellers to endemic areas are the main targets of this pathogen, which is considered to be a cause of traveller's diarrhoea, as well as diarrhoea in immunocompromised hosts. Numerous case reports and a few retrospective and prospective studies showed success with co-trimoxazole in diarrhoea caused by *Cyclospora*. Three RCTs compared co-trimoxazole with ciprofloxacin or placebo for the treatment of *Cyclospora* infections. Co-trimoxazole was an effective treatment, with a low recurrence rate [65,68,69]. This information makes co-trimoxazole a first-line treatment for *Cyclospora* infections.

## **Conclusions**

Co-trimoxazole is a mixture of trimethoprim and sulphamethoxazole, which act synergistically to produce bacteriostatic



and bactericidal effects against a wide range of Gram-positive and Gram-negative bacteria and some protozoa. Although most information on its efficacy derive from case reports and case series, accumulated data indicate that this old antimicrobial agent has great potential in treating a drug-resistant superbug, MRSA, as well as several other emerging pathogens.

One of the crucial questions is whether the above-mentioned indications will remain anecdotal or whether a real chance exists for the strategic use of this 'forgotten drug'. Large-scale trials are urgently needed to explore the many hidden potentials of this agent.

## Transparency Declaration

Nothing to declare.

## References

- Horlein H. The chemotherapy of infectious diseases caused by protozoa and bacteria (Section of Tropical Diseases and Parasitology). *Proc R Soc Med* 1936; 29: 313–324.
- Sulphonamide treatment. *BMJ* 1943; 2: 204–205.
- Roth B, Falco EA, Hitchings GH, Bushby SR. 5-Benzyl-2,4-diaminopyrimidines as antibacterial agents. I. Synthesis and antibacterial activity in vitro. *J Med Pharm Chem* 1962; 91: 1103–1123.
- Darrell JH, Garrod LP, Waterworth PM. Trimethoprim: laboratory and clinical studies. *J Clin Pathol* 1968; 21: 202–209.
- Reeves DS. Sulphamethoxazole–trimethoprim: the first two years. *J Clin Pathol* 1971; 24: 430–437.
- Huovinen P. Increases in rates of resistance to trimethoprim. *Clin Infect Dis* 1997; 24 (suppl 1): S63–S66.
- Wallace RJ Jr, Septimus EJ, Musher DM, Martin RR. Disk diffusion susceptibility testing of *Nocardia* species. *J Infect Dis* 1977; 135: 568–576.
- Ramam M, Bhat R, Garg T et al. A modified two-step treatment for actinomycetoma. *Indian J Dermatol Venereol Leprol* 2007; 73: 235–239.
- Ramam M, Garg T, D'Souza P et al. A two-step schedule for the treatment of actinomycotic mycetomas. *Acta Derm Venereol* 2000; 80: 378–380.
- Kuijper EJ, Peeters MF, Schoenmakers BS, Zanen HC. Antimicrobial susceptibility of sixty human fecal isolates of *Aeromonas* species. *Eur J Clin Microbiol Infect Dis* 1989; 8: 248–250.
- Vila J, Ruiz J, Gallardo F et al. *Aeromonas* spp. and traveler's diarrhea: clinical features and antimicrobial resistance. *Emerg Infect Dis* 2003; 9: 552–555.
- Larka UB, Ulett D, Garrison T, Rockett MS. *Aeromonas hydrophila* infections after penetrating foot trauma. *J Foot Ankle Surg* 2003; 42: 8–305.
- Tena D, Gonzalez-Praetorius A, Perez-Balsalobre M, Sancho O, Bisquert J. Urinary tract infection due to *Achromobacter xylosoxidans*: report of 9 cases. *Scand J Infect Dis* 2008; 40: 84–87.
- Legrand C, Anaissie E. Bacteremia due to *Achromobacter xylosoxidans* in patients with cancer. *Clin Infect Dis* 1992; 14: 479–484.
- Yeshurun M, Gafer-Gvili A, Thaler M, Keller N, Nagler A, Shimoni A. Clinical characteristics of *Stenotrophomonas maltophilia* infection in hematopoietic stem cell transplantation recipients: a single center experience. *Infection* 2010; 38: 211–215.
- Gopalakrishnan R, Hawley HB, Czachor JS, Markert RJ, Bernstein JM. *Stenotrophomonas maltophilia* infection and colonization in the intensive care units of two community hospitals: a study of 143 patients. *Heart Lung* 1999; 28: 134–141.
- Bin Abdulhak AA, Zimmerman V, Al Beirouti BT, Baddour LM, Tle-yeh IM. *Stenotrophomonas maltophilia* infections of intact skin: a systematic review of the literature. *Diagn Microbiol Infect Dis* 2009; 63: 330–333.
- Al-Jasser AM. *Stenotrophomonas maltophilia* resistant to trimethoprim–sulfamethoxazole: an increasing problem. *Ann Clin Microbiol Antimicrob* 2006; 5: 23–25.
- Skalsky K, Yahav D, Bishara J, Pitlik S, Leibovici L, Paul M. Treatment of human brucellosis: systematic review and meta-analysis of randomised controlled trials. *BMJ* 2008; 336: 701–704.
- Shehabi A, Shakir K, el-Khateeb M, Qubain H, Fararjeh N, Shamat AR. Diagnosis and treatment of 106 cases of human brucellosis. *J Infect* 1990; 20: 5–10.
- Khan MY, Mah MW, Memish ZA. Brucellosis in pregnant women. *Clin Infect Dis* 2001; 32: 1172–1177.
- Roushan MR, Gangi SM, Ahmadi SA. Comparison of the efficacy of two months of treatment with co-trimoxazole plus doxycycline vs. co-trimoxazole plus rifampin in brucellosis. *Swiss Med Wkly* 2004; 134: 564–568.
- Takagi T, Nagai H, Kobayashi M, Shinagawa N. *Pseudomonas cepacia* meningitis: report of 3 cases. *No Shinkei Geka* 1982; 10: 83–88.
- Noriega ER, Rubinstein E, Simberkoff MS, Rahal JJ. Subacute and acute endocarditis due to *Pseudomonas cepacia* in heroin addicts. *Am J Med* 1975; 59: 29–36.
- Chaowagul W, Chierakul W, Simpson AJ et al. Open-label randomized trial of oral trimethoprim–sulfamethoxazole, doxycycline, and chloramphenicol compared with trimethoprim–sulfamethoxazole and doxycycline for maintenance therapy of melioidosis. *Antimicrob Agents Chemother* 2005; 49: 4020–4025.
- Chetchotisakd P, Porramatikul S, Mootsikapun P, Anunnatsiri S, Thinkhamrop B. Randomized, double-blind, controlled study of cefoperazone–sulbactam plus cotrimoxazole versus ceftazidime plus cotrimoxazole for the treatment of severe melioidosis. *Clin Infect Dis* 2001; 33: 29–34.
- Fernandez-Sabe N, Cervera C, Lopez-Medrano F et al. Risk factors, clinical features, and outcomes of listeriosis in solid-organ transplant recipients: a matched case–control study. *Clin Infect Dis* 2009; 49: 1153–1159.
- Merle-Melet M, Dossou-Gbete L, Maurer P et al. Is amoxicillin–cotrimoxazole the most appropriate antibiotic regimen for listeria meningoencephalitis? Review of 22 cases and the literature. *J Infect* 1996; 33: 79–85.
- Coyle PV, Thompson J, Adgey AA et al. Changes in circulating immune complex concentrations and antibody titres during treatment of Q fever endocarditis. *J Clin Pathol* 1985; 38: 743–746.
- Carcopino X, Raoult D, Bretelle F, Boubli L, Stein A. Managing Q fever during pregnancy: the benefits of long-term cotrimoxazole therapy. *Clin Infect Dis* 2007; 45: 548–555.
- Feurle GE, Junga NS, Marth T. Efficacy of ceftriaxone or meropenem as initial therapies in Whipple's disease. *Gastroenterology* 2009; 138: 478–486; quiz 11–12.
- Durand DV, Lecomte C, Cathebras P, Rousset H, Godeau P. Whipple disease. Clinical review of 52 cases. The SNFMI Research Group on Whipple Disease. Societe Nationale Francaise de Medecine Interne. *Medicine (Baltimore)* 1997; 76: 170–184.
- Feurle GE, Marth T. An evaluation of antimicrobial treatment for Whipple's disease. Tetracycline versus trimethoprim–sulfamethoxazole. *Dig Dis Sci* 1994; 39: 1642–1648.
- Lagier JC, Fenollar F, Lepidi H, Raoult D. Failure and relapse after treatment with trimethoprim/sulfamethoxazole in classic Whipple's disease. *J Antimicrob Chemother* 2010; 65: 2005–2012.

35. Garg BR, Lal S, Sivamani S. Efficacy of co-trimoxazole in donovanosis. A preliminary report. *Br J Vener Dis* 1978; 54: 348–349.
36. Lal S, Garg BR. Further evidence of the efficacy of co-trimoxazole in granuloma venereum. *Br J Vener Dis* 1980; 56: 412–413.
37. Birthistle K, Greig J, Hay P. Failure of trimethoprim in the treatment of donovanosis. *Genitourin Med* 1997; 73: 224–225.
38. O'Farrell N, Moi H. European guideline for the management of donovanosis, 2010. *Int J STD AIDS* 2010; 21: 609–610.
39. Goldberg E, Paul M, Talker O *et al.* Co-trimoxazole versus vancomycin for the treatment of methicillin-resistant *Staphylococcus aureus* bacteraemia: a retrospective cohort study. *J Antimicrob Chemother* 2010; 65: 1779–1783.
40. Kaka AS, Rueda AM, Shelburne SA 3rd, Hulten K, Hamill RJ, Musher DM. Bactericidal activity of orally available agents against methicillin-resistant *Staphylococcus aureus*. *J Antimicrob Chemother* 2006; 58: 680–683.
41. Bishara J, Pitlik S, Samra Z, Levy I, Paul M, Leibovici L. Co-trimoxazole-sensitive, methicillin-resistant *Staphylococcus aureus*, Israel, 1988–1997. *Emerg Infect Dis* 2003; 9: 1168–1169.
42. Styers D, Sheehan DJ, Hogan P, Sahn DF. Laboratory-based surveillance of current antimicrobial resistance patterns and trends among *Staphylococcus aureus*: 2005 status in the United States. *Ann Clin Microbiol Antimicrob* 2006; 5: 2–10.
43. Tsuji BT, Rybak MJ, Cheung CM, Amjad M, Kaatz GW. Community- and health care-associated methicillin-resistant *Staphylococcus aureus*: a comparison of molecular epidemiology and antimicrobial activities of various agents. *Diagn Microbiol Infect Dis* 2007; 58: 41–47.
44. Kimura A, Mochizuki T, Nishizawa K, Mashiko K, Yamamoto Y, Otsuka T. Trimethoprim-sulfamethoxazole for the prevention of methicillin-resistant *Staphylococcus aureus* pneumonia in severely burned patients. *J Trauma* 1998; 45: 383–387.
45. Schmitz GR, Bruner D, Pitotti R *et al.* Randomized controlled trial of trimethoprim-sulfamethoxazole for uncomplicated skin abscesses in patients at risk for community-associated methicillin-resistant *Staphylococcus aureus* infection. *Ann Emerg Med* 2010; 56: 283–287.
46. Duong M, Markwell S, Peter J, Barenkamp S. Randomized, controlled trial of antibiotics in the management of community-acquired skin abscesses in the pediatric patient. *Ann Emerg Med* 2009; 55: 401–407.
47. Tong SY, Andrews RM, Kearns T *et al.* Trimethoprim-sulfamethoxazole compared with benzathine penicillin for treatment of impetigo in Aboriginal children: a pilot randomised controlled trial. *J Paediatr Child Health* 2010; 46: 131–133.
48. Euba G, Murillo O, Fernandez-Sabe N *et al.* Long-term follow-up trial of oral rifampin-cotrimoxazole combination versus intravenous cloxacillin in treatment of chronic staphylococcal osteomyelitis. *Antimicrob Agents Chemother* 2009; 53: 2672–2676.
49. Cenizal MJ, Skiest D, Lubner S *et al.* Prospective randomized trial of empiric therapy with trimethoprim-sulfamethoxazole or doxycycline for outpatient skin and soft tissue infections in an area of high prevalence of methicillin-resistant *Staphylococcus aureus*. *Antimicrob Agents Chemother* 2007; 51: 2628–2630.
50. Markowitz N, Quinn EL, Saravolatz LD. Trimethoprim-sulfamethoxazole compared with vancomycin for the treatment of *Staphylococcus aureus* infection. *Ann Intern Med* 1992; 117: 390–398.
51. Forgacs P, Wengenack NL, Hall L, Zimmerman SK, Silverman ML, Roberts GD. Tuberculosis and trimethoprim-sulfamethoxazole. *Antimicrob Agents Chemother* 2009; 53: 4789–4793.
52. Sandison TG, Homsy J, Arinaitwe E *et al.* Protective efficacy of co-trimoxazole prophylaxis against malaria in HIV exposed children in rural Uganda: a randomised clinical trial. *BMJ* 2011; 342: d1617 (1–10).
53. Kapito-Tembo A, Meshnick SR, van Hensbroek MB, Phiri K, Fitzgerald M, Mwapasa V. Marked reduction in prevalence of malaria parasitemia and anemia in HIV-infected pregnant women taking cotrimoxazole with or without sulfadoxine-pyrimethamine intermittent preventive therapy during pregnancy in Malawi. *J Infect Dis* 2011; 203: 464–472.
54. Mermin J, Ekwuru JP, Liechty CA *et al.* Effect of co-trimoxazole prophylaxis, antiretroviral therapy, and insecticide-treated bednets on the frequency of malaria in HIV-1-infected adults in Uganda: a prospective cohort study. *Lancet* 2006; 367: 1256–1261.
55. Genton B, Mueller I, Betuela I *et al.* Rifampicin/cotrimoxazole/isoniazid versus mefloquine or quinine + sulfadoxine-pyrimethamine for malaria: a randomized trial. *PLoS Clin Trials* 2006; 1: e38.
56. Goerg H, Ochola SA, Goerg R. Treatment of malaria tropica with a fixed combination of rifampicin, co-trimoxazole and isoniazid: a clinical study. *Chemotherapy* 1999; 45: 68–76.
57. Fehintola FA, Balogun ST. Comparative study of efficacy of artesunate plus cotrimoxazole and artesunate plus chloroquine in the treatment of malaria in Nigerian children: a preliminary report. *J Vector Borne Dis* 2010; 47: 145–150.
58. Fehintola FA, Adediji AA, Gbotosho GO *et al.* Effects of artesunate-cotrimoxazole and amodiaquine-artesunate against asexual and sexual stages of *Plasmodium falciparum* malaria in Nigerian children. *J Infect Chemother* 2008; 14: 188–194.
59. Hamel MJ, Holtz T, Mkandala C *et al.* Efficacy of trimethoprim-sulfamethoxazole compared with sulfadoxine-pyrimethamine plus erythromycin for the treatment of uncomplicated malaria in children with integrated management of childhood illness dual classifications of malaria and pneumonia. *Am J Trop Med Hyg* 2005; 73: 609–615.
60. Fehintola FA, Adediji AA, Tambo E, Fateye BB, Happi TC, Sowunmi A. Cotrimoxazole in the treatment of acute uncomplicated falciparum malaria in Nigerian children: a controlled clinical trial. *Clin Drug Investig* 2004; 24: 149–155.
61. Omar SA, Bakari A, Owiti A, Adagu IS, Warhurst DC. Co-trimoxazole compared with sulfadoxine-pyrimethamine in the treatment of uncomplicated malaria in Kenyan children. *Trans R Soc Trop Med Hyg* 2001; 95: 657–660.
62. Lal H. A comparative trial of oral chloroquine and oral co-trimoxazole in vivax malaria in children. *Am J Trop Med Hyg* 1982; 31 (3 Pt 1): 438–440.
63. Fung KT, Dhillon AP, McLaughlin JE *et al.* Cure of *Acanthamoeba* cerebral abscess in a liver transplant patient. *Liver Transpl* 2008; 14: 308–312.
64. Singhal T, Bajpai A, Kalra V *et al.* Successful treatment of *Acanthamoeba meningitis* with combination oral antimicrobials. *Pediatr Infect Dis J* 2001; 20: 623–627.
65. Verdier RI, Fitzgerald DW, Johnson WD Jr, Pape JW. Trimethoprim-sulfamethoxazole compared with ciprofloxacin for treatment and prophylaxis of *Isospora belli* and *Cyclospora cayentanensis* infection in HIV-infected patients. A randomized, controlled trial. *Ann Intern Med* 2000; 132: 885–888.
66. Pape JW, Verdier RI, Johnson WD Jr. Treatment and prophylaxis of *Isospora belli* infection in patients with the acquired immunodeficiency syndrome. *N Engl J Med* 1989; 320: 1044–1047.
67. Kaplan JE, Benson C, Holmes KH, Brooks JT, Pau A, Masur H. Guidelines for prevention and treatment of opportunistic infections in HIV-infected adults and adolescents: recommendations from CDC, the National Institutes of Health, and the HIV Medicine Association of the Infectious Diseases Society of America. *MMWR Recomm Rep* 2009; 58: 1–20; 7 quiz CE1–CE4.
68. Madico G, McDonald J, Gilman RH, Cabrera L, Sterling CR. Epidemiology and treatment of *Cyclospora cayentanensis* infection in Peruvian children. *Clin Infect Dis* 1997; 24: 977–981.
69. Hoge CW, Shlim DR, Ghimire M *et al.* Placebo-controlled trial of co-trimoxazole for *Cyclospora* infections among travellers and foreign residents in Nepal. *Lancet* 1995; 345: 691–693.