

Delayed Tension Pneumothorax During Surgery

Ying-Lun Chen*, Chea-Ying Chen, Jen-Kun Cheng

Department of Anesthesiology, Mackay Memorial Hospital, Taipei, Taiwan, R.O.C.

Tension pneumothorax is a life-threatening emergency that rapidly results in cardiopulmonary arrest. It requires prompt diagnosis and treatment. We present 2 cases from our practice, 1 caused by blunt chest trauma and the other resulting from laparoscopic surgery. Both were successfully treated by insertion of a chest tube. The diagnosis and treatment of intraoperative pneumothorax is discussed together with a review of the literature. [*J Chin Med Assoc* 2005;68(10):491–494]

Key Words: barotrauma, cholecystectomy, laparoscopic surgery, pneumothorax

Introduction

Tension pneumothorax occurs when intrapleural pressure exceeds atmospheric pressure. Expansion of the pneumothorax forces the lungs to collapse, resulting in increasing airway pressures. The increasing intrathoracic pressure exceeds venous and cardiac end-diastolic pressures, limiting cardiac filling, stroke volume, and blood pressure, the end result being pulseless electrical activity. Intraoperative tension pneumothorax may occur and must be promptly recognized and treated.^{1,2} We report 2 cases of intraoperative tension pneumothorax.

Case Reports

Case 1

A 40-year-old male, weighing 70 kg, was brought to the operating room for repair of a facial laceration after a traffic accident. A chest tube had been inserted in the emergency department for right hemopneumothorax. The patient's medical history was unremarkable. Physical examination revealed subcutaneous crepitus bilaterally over the anterior chest wall. The patient was mildly dyspneic. A chest X-ray revealed right sixth and seventh rib fractures, right hemopneumothorax with

a chest tube inserted, and bilateral subcutaneous emphysema (Figure 1).

The initial vital signs were blood pressure (BP) of 120/60 mmHg, heart rate of 88 bpm, and oxygen saturation (SpO₂) of 98%. Induction of general anesthesia and endotracheal intubation were uneventful. Peak inspiratory pressure (PIP), as displayed by the anesthesia machine, was 20 cmH₂O. The end-tidal carbon dioxide (EtCO₂) was maintained at about 35–40 mmHg.

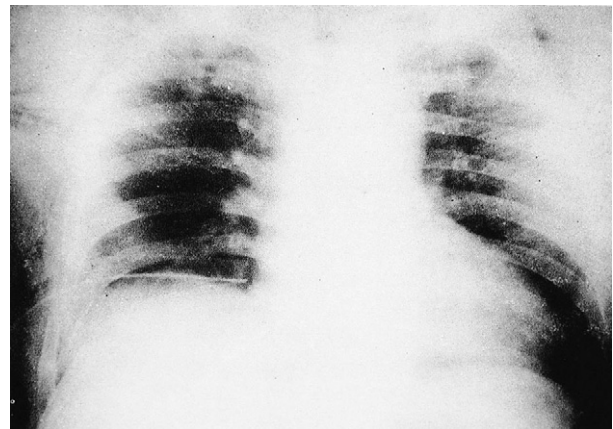

Figure 1. Chest X-ray reveals right hemopneumothorax with a chest tube inserted.

*Correspondence to: Dr. Ying-Lun Chen, Department of Anesthesiology, Mackay Memorial Hospital, 92, Section 2, Chungshan North Road, Taipei 104, Taiwan, R.O.C.

E-mail: alexingchaning@yahoo.com.hk • Received: October 15, 2004 • Accepted: May 25, 2005

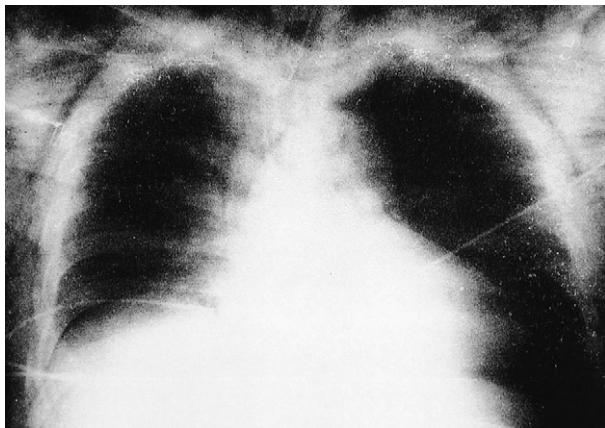

Figure 2. Portable chest X-ray reveals left pneumothorax.

Approximately 1 hour into the operation, the BP decreased to 80/60 mmHg and the heart rate increased to 110 bpm. The SpO₂ decreased progressively from 99% to 90%. The PIP was 28 cmH₂O and the EtCO₂ was 45 mmHg. Emergency chest X-ray revealed a left pneumothorax (Figure 2). A left chest tube was placed, the SpO₂ returned to 99%, and BP and heart rate became normal.

The operation was completed and the patient was transferred to the intensive care unit on mechanical ventilation. His postoperative course was uneventful, and he was extubated on the second postoperative day. He was discharged on the eighth postoperative day without sequelae.

Case 2

A 71-year-old woman with gallstones was scheduled for laparoscopic cholecystectomy. She had a history of hypertension and congestive heart failure. Auscultation revealed bibasilar inspiratory crackles. A preoperative chest X-ray showed cardiomegaly and mild pulmonary congestion (Figure 3). An electrocardiogram showed atrial fibrillation with a ventricular rate of 130–140 bpm. The SpO₂ was 85–89% on room air.

After standard monitoring, anesthesia and relaxation were induced with etomidate 20 mg, fentanyl 100 µg, and atracurium 50 mg. Anesthesia was maintained with desflurane and 100% oxygen. Mechanical ventilation was initiated with a tidal volume of 0.5 L at a rate of 10 breaths/min. The EtCO₂ was 35–40 mmHg, the PIP was 26 cmH₂O, and the SpO₂ increased to 99%.

A pneumoperitoneum was instituted, after which the PIP increased to 33 cmH₂O. The laparoscopic surgery continued for about 10 minutes but was converted to an open procedure because of technical difficulty. The PIP then decreased to 28 cmH₂O. One

hour later, the operation was completed, and the patient resumed spontaneous respiration. Her SpO₂ at that point was 98%.

In the postanesthesia room, she remained intubated on a T-piece with 100% oxygen. Her BP was 150/115 mmHg, heart rate was 100 bpm, and SpO₂ was 95%. Ten minutes later, she was noted to have labored breathing. The SpO₂ decreased to 87%, BP dropped to 75/45 mmHg, and the heart rate increased to 130 bpm. Her abdomen was distended. Internal bleeding was suspected, so she was sent back to the operating room, where she soon became severely cyanotic. Her heart rate was 170 bpm and the BP could not be measured. The EtCO₂ decreased to 6–8 mmHg and the PIP was 50–60 cmH₂O. Breath sounds were absent on the left and a left tension pneumothorax was suspected. A 16-gauge needle was inserted into the left chest, resulting in a rush of air and immediate improvement in the BP and SpO₂. The PIP decreased to 28 cmH₂O and the EtCO₂ increased to 40 mmHg. The abdominal distension also resolved. A left chest tube was then placed. Chest X-ray showed re-expansion of the left lung (Figure 4). The patient's subsequent course was unremarkable, and she had no neurologic damage. The endotracheal tube was removed on the fourth postoperative day. She was eventually discharged without sequelae.

Discussion

Pneumothorax occurring during general anesthesia is a rare event, accounting for less than 3% of anesthesia complications.³ The most common causes are regional blocks (40% of reported cases), airway instrumentation (19%), barotrauma (16%), and placement of central venous lines (7%).⁴ Patients with chronic obstructive pulmonary disease are at increased risk.⁵

Our first patient had rib fractures on the right but not on the left. The initial PIP was not elevated, nor was there any sign of a left pneumothorax on the preoperative chest X-ray. We postulate that the pneumothorax was caused by a previously unrecognized visceral pleural laceration related to the original trauma but which was asymptomatic when the patient was breathing on his own. Positive pressure mechanical ventilation, however, could have caused an air leak from the laceration, resulting in the tension pneumothorax.

Signs of a pneumothorax may be masked during anesthesia. The presenting feature in this case was intraoperative hemodynamic instability. Tachycardia

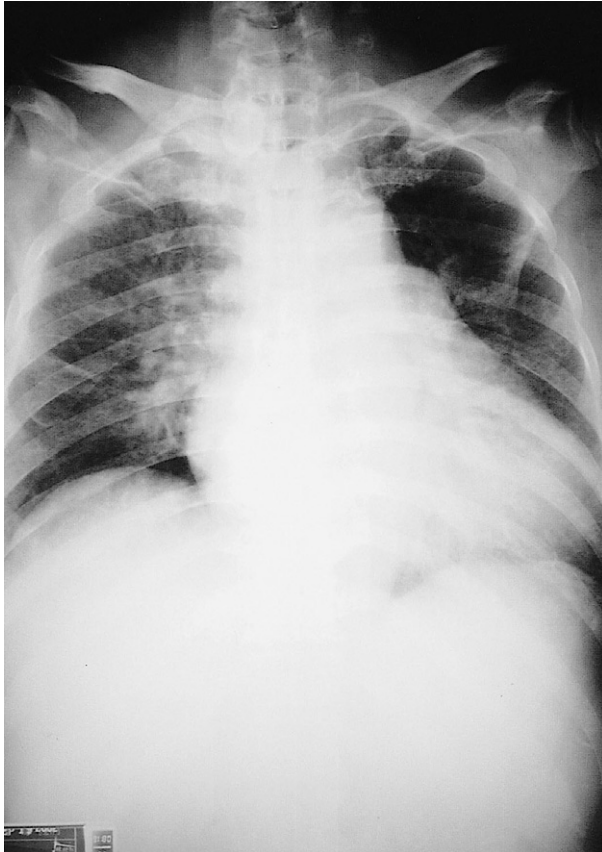

Figure 3. Preoperative chest X-ray shows cardiomegaly and mild pulmonary congestion.

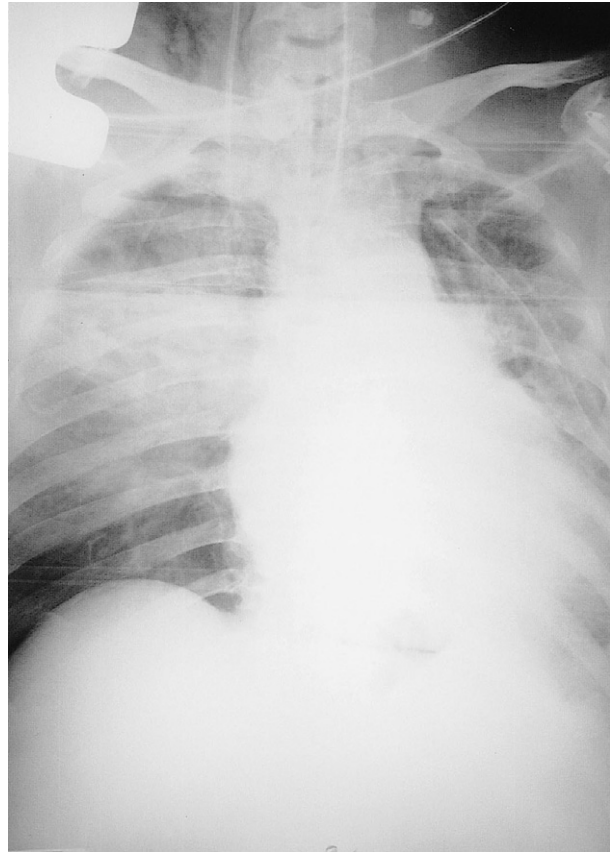

Figure 4. Chest X-ray after insertion of a chest tube on the left side.

and hypotension may initially suggest hypovolemia rather than pneumothorax. When the hemodynamic instability seems to be out of proportion to the fluid and blood loss during surgery, however, other causes should be considered.⁶

Our management of the first patient was suboptimal. If we had had a higher index of suspicion for tension pneumothorax, we could have made a clinical diagnosis and treated the condition immediately. Waiting for radiographic confirmation may be hazardous. Evacuation of air under pressure can be lifesaving.

In the second case, the pneumothorax was mainly due to laparoscopy, even though the procedure lasted only about 10 minutes. Pneumothorax is a rare complication of laparoscopic surgery.^{7,8} It can happen because of gas entering the thorax through a tear in the visceral peritoneum, a breach of the parietal pleura during dissection around the esophagus, or a congenital defect in the diaphragm. Extension of subcutaneous emphysema from the cervical region into the thorax and mediastinum and spontaneous rupture of pre-existing emphysematous bullae can also result in pneumothorax.⁹

Another possible cause of pneumothorax in this case is barotrauma, even though airway pressures monitored on the anesthesia machine during surgery were below 40 cmH₂O. Barotrauma has been estimated to occur in 0.5–38% of critically ill patients.¹⁰ Ventilator-induced barotrauma develops after an over-distended alveolus ruptures and air is introduced into the perivascular adventitia. Air then dissects along perivascular sheaths to the mediastinum, causing pneumomediastinum, and may also vent into the pleural space, causing a pneumothorax. Rupture of a subpleural air cyst may also cause pneumothorax. Risk factors thought to predispose to barotrauma include alveolar distension resulting from high tidal volumes, high inflation and inspiratory airway pressures caused by low lung or chest wall compliance, and positive end-expiratory pressures.¹¹

It is puzzling as to why the second patient's deterioration only appeared postoperatively. Her abdominal distension, initially thought to be due to internal bleeding, was in fact due to depression of the diaphragm by the tension pneumothorax. Her severe cyanosis, increased airway pressure, and absent breath

sounds on the affected side strongly pointed to the correct diagnosis. If signs of a tension pneumothorax are evident, as in the second case, immediate insertion of a large-bore needle into the second intercostal space is indicated, followed by insertion of a chest tube. Treatment should not be delayed by waiting for a chest X-ray.

The diagnosis of tension pneumothorax during or subsequent to anesthesia should be considered whenever a patient presents with an episode of cyanosis and cardiovascular collapse. Prompt treatment with needle thoracostomy and chest tube placement may be lifesaving.

References

1. Gold MI, Joseph SI. Bilateral tension pneumothorax following induction of anesthesia in two patients with chronic obstructive airway disease. *Anesthesiology* 1973;38:93-6.
2. Smith CE, Otworth JR, Kaluszyk P. Bilateral tension pneumothorax due to a defective anesthesia breathing circuit filter. *J Clin Anesth* 1991;3:229-34.
3. Cheney FW, Posner KL, Caplan RA. Adverse respiratory events infrequently leading to malpractice suits: a closed claims analysis. *Anesthesiology* 1991;75:932-9.
4. Ibrahim AE, Stanwood PL, Freund PR. Pneumothorax and systemic air embolism during positive-pressure ventilation. *Anesthesiology* 1999;90:1479-81.
5. Zollinger A, Zaugg M, Weder W, Russi EW, Blumenthal S, Zalunardo MP, Stoehr S, et al. Video-assisted thoracoscopic volume reduction surgery in patients with diffuse pulmonary emphysema: gas exchange and anesthesiological management. *Anesth Analg* 1997;84:845-51.
6. Cronen C, Cronen PW, Arino P, Ellis K. Delayed pneumothorax after subclavian vein catheterization and positive pressure ventilation. *Br J Anaesth* 1991;67:480-2.
7. Seow LT, Khoo ST. Unilateral pneumothorax: an unexpected complication of laparoscopic cholecystectomy. *Can J Anaesth* 1993;40:1000-1.
8. Heddle RM, Platt AJ. Tension pneumothorax during laparoscopic cholecystectomy. *Br J Surg* 1992;79:374.
9. Joshi GP. Complications of laparoscopy. *Anesthesiol Clin North Am* 2001;19:89-105.
10. Petersen GW, Baier H. Incidence of pulmonary barotrauma in a medical ICU. *Crit Care Med* 1983;11:67-9.
11. Hall JB, Schmidt GA, Wood LDH. *Principles of Critical Care*. New York, McGraw-Hill, 1992:590-2.