



CASE REPORT

Non union of a fractured os trigonum

R Anwar^{a,*}, J.E. Nicholl^b^a*Maidstone Hospital, Trauma and Orthopaedics, 77 Standard Road, Bexleyheath DA68DR, UK*^b*Kent and Sussex Hospital, Mount Ephraim, Tunbridge Wells TN48AT Kent, UK*

Accepted 26 November 2004

Introduction

A 21-year-old man was presented with a history of an inversion injury accompanied by an audible crack playing football the previous day.

On examination, tenderness was noted over the postero-medial aspect of the talus. Ankle movements were only slightly restricted and not painful. Radiographs revealed a fracture of the posterior process of talus (Fig. 1).

He was treated with a back slab for 4 days and then ankle support with advice to weight bear according to pain levels. He was re-assessed 3 weeks later and at this stage was pain free, had just slight limitation of inversion and was discharged to physiotherapy.

He represented 1 year later complaining of persisting pain at the same site. Pain was worse on uneven ground, the ankle would swell, and he had been unable to return to football. There were no signs suggestive of peroneal tendonitis and the peripheral neurovascular status was entirely normal.

A radiographic examination raised suspicion that the fracture of the fused os trigonum had not united. He was investigated further by CT (Fig. 2) and a bone scan (Fig. 3a and b), which confirmed a non union.

A trial of conservative treatment with a short-leg cast and physical therapy failed to relieve the pain.

It was, therefore, decided to excise the ununited fragment. The talus was exposed through a postero-lateral approach. There was a typical fibrous non union between the posterior talus and the os trigonum and the latter was, therefore, excised.

Progressive improvement in the symptoms was noted after surgery. On the last follow-up, 3 months following surgery, the patient demonstrated complete recovery with no pain; almost full range of movement and no functional restriction.

Discussion

The os trigonum is an enlargement or elongation of the posterior process of the talus. It is found in almost 50% of feet and can be free or fused to the posterior aspect of talus.⁴ Os trigonum fractures have been repeatedly overlooked with the pain being attributed to peroneal or achilles tendonitis. Injury to the ankle leading to a fracture of the fused os trigonum is extremely rare^{5,7} and may be confused with an unfused ossicle.

Os trigonum, was first described by Rosenmuller in 1804.⁶ It is radiologically detectable between the 8th and 10th years of life.⁸ Kohler and Zimmer³ suggested that the posterior process of the talus is actually made up of two parts, the lateral tubercle and the os trigonum, both often uniting to form one bone. In the past, the free os trigonum has been regarded as a fracture (Shepherd's fracture).⁹ Shep-

* Corresponding author. Tel.: +44 79 3207 3340.
E-mail address: rahijanwar@aol.com (R. Anwar).

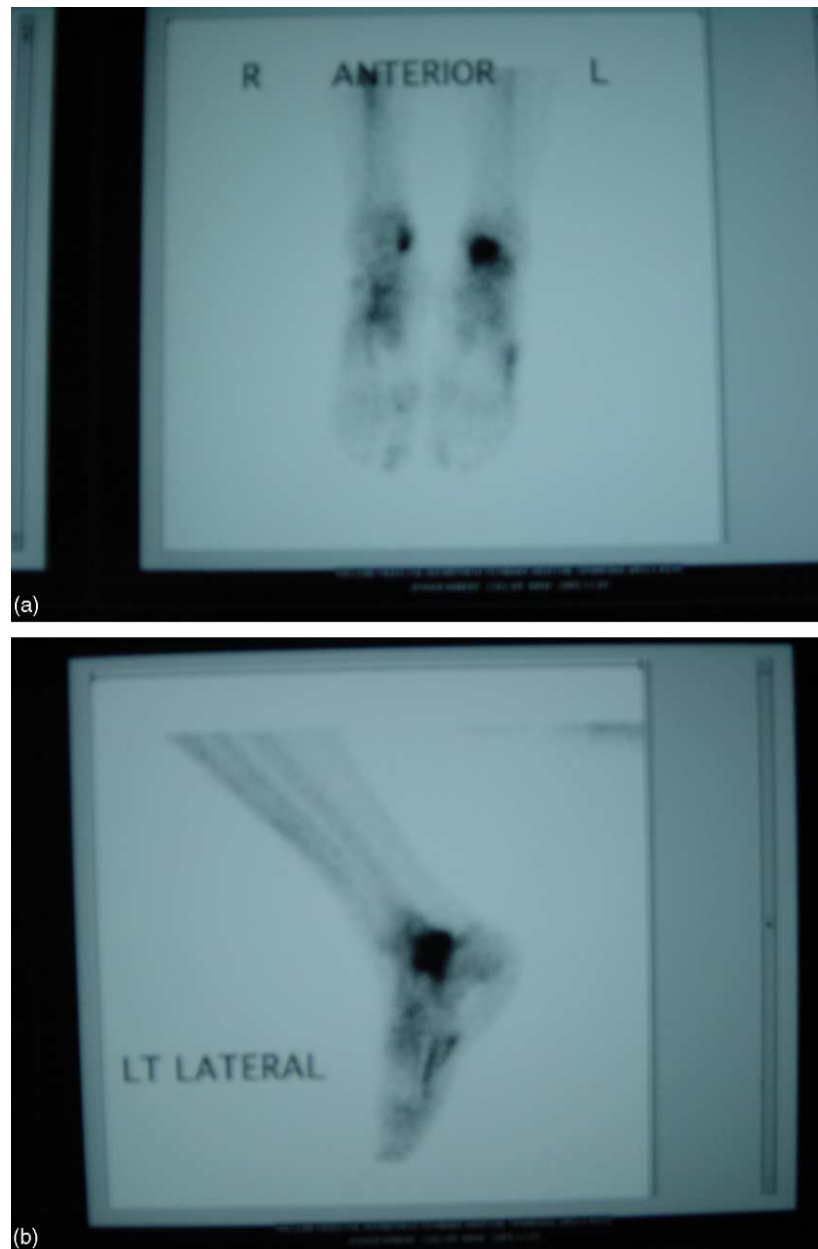

Figure 3 (a,b) Isotope bone scan demonstrating increased uptake in the left os trigonum.

strated. We have only found one other report of a surgical treatment of a fracture of the fused os trigonum² where removal of a fragment 6 months after injury resulted in a full recovery.

Conclusions

A high index of suspicion is necessary for the diagnosis of a fracture of os trigonum, with a severe plantarflexion injury to the ankle. However, being a common cause it should not be confused with the unfused os trigonum. Conservative treatment

should be instituted early, and is usually successful. If symptoms persist, a non union should be considered. If symptomatic non union does occur, it can be successfully treated by excision of the un-united fragment.

References

1. Burman MS, Lapidus PW. The functional disturbances caused by the inconstant bones and sesamoids of the foot. *Arch Surg* 1931;22:936–75.
2. Ihle CL, Cochran RM. Fracture of the fused os trigonum. *Am J Sports Med* 1982;10(1):47–50.

3. Kohler A, Zimmer EA. Borderlands of the normal and early pathologic in skeletal roentgenology, 3rd American ed. New York and London: Grune & Stratton; 1968. p. 473–9.
4. Lapidus PW. A note on the fracture of os trigonum: report of a case. *Bull Hosp Joint Dis* 1975;33:150–4.
5. Meisenbach R. Fracture of the os trigonum: report of two cases. *JAMA* 1927;89:199–200.
6. Rosenmuller JC. On rarer ossifications seen during X-ray examinations. *J Anat* 1921;55:235–48 [quoted in Holland CT].
7. Shands Jr AR, Durham NC. The accessory bones of the foot: an X-ray study of the feet of 1054 patients. *South Med Surg* 1931;326–34.
8. Shands Jr AR, Wentz IJ. Congenital anomalies, accessory bones and osteochondritis in the feet of 850 children. *Surg Clin North Am* 1953;33:1643–66.
9. Shepherd RJ. A hitherto undescribed fracture of the astragalus. *J Anat Physiol* 1882;17:82.