## IMAGES IN CARDIOLOGY

# Snakelike Aortic Right Ventricular Tunnel With Anomalous Origin of Left Main Coronary Artery in an Adult Woman

Athanasios Bratsas, MD,\*† Charalambos Vlachopoulos, MD,\* Grigoris Kotoulas, MD,‡  
 Thomas Makris, MD,† Christodoulos Stefanadis, MD\*

*Athens, Greece*



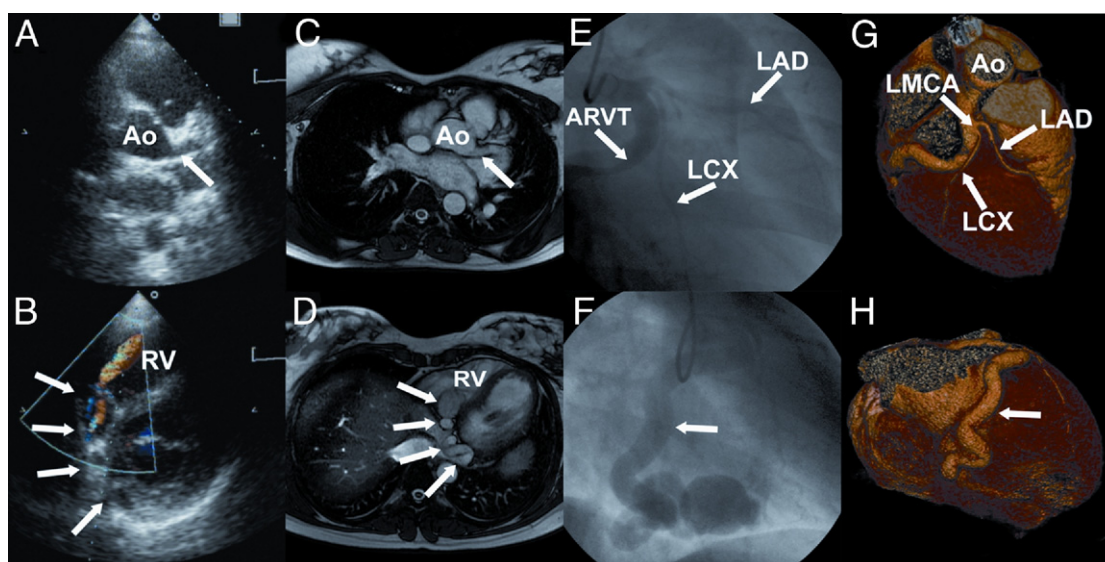

From the \*First Department of Cardiology, Athens Medical School, Hippokraton Hospital, Athens, Greece; †Department of Cardiology, Elena Venizelou General and Maternity Hospital, Athens, Greece; and the ‡Department of Radiology, Kyanous Stauros Hospital, Athens, Greece.  
 Manuscript received September 4, 2009; accepted October 5, 2009.

A previously asymptomatic 31-year-old woman presented with dyspnea on exertion. After findings on transthoracic echocardiography of a dilated artery originating from the left coronary sinus (arrow, A) and an abnormal flow at the base of the right ventricle (RV) (arrows, B, [Online Video 1](#)), cardiac magnetic resonance imaging confirmed the suspected diagnosis of a large aortic right ventricular tunnel (ARVT) arising from the ascending aorta (Ao) (arrow, C), moving along the left atrioventricular and then mid-ventricular grooves, and ending in the base of the RV (arrows, D). Classic coronary angiography showed an anomalous origin of the left anterior descending (LAD) and left circumflex (LCX) arteries (E, [Online Video 2](#)) from the tortuous aneurysmal tunnel that was evident in its entire length with a snakelike appearance (arrow, F, [Online Video 3](#)). Computed tomography coronary angiography confirmed a very short left main coronary artery (LMCA) (G, [Online Video 4](#)) arising from the snakelike ARVT (arrow, H). The aortic right ventricular tunnel is a rare anomalous congenital extracardiac conduit and almost always is a pediatric cardiology condition.