



CASE REPORT

Coccidioidomycosis with cutaneous manifestation of erythema nodosum in Taiwan

Chien-Ming Chen¹, Hua-En Lee^{1*}, Shu-Ying Li²

¹Department of Dermatology, Chang Gung Memorial hospital and Chang Gung University College of Medicine, Tao-Yuan, Taiwan

²Mycotic and Sexually Transmitted Disease Laboratory Research and Diagnostic Center, Centers for Disease Control, Taipei, Taiwan

KEYWORDS

Coccidioidomycosis
Desert rheumatism
Immunodiffusion
complement-fixation test
Immunodiffusion tube precipitation
Valley fever

ABSTRACT

Coccidioidomycosis is a fungal disease endemic to the southwestern USA, northern Mexico, and focal areas in Central and South America, but it is rarely reported in Taiwan. We report a case of coccidioidomycosis of probable pulmonary origin in a young woman, who came back to Taiwan after a 10-month stay in the Central Valley of California. Coccidioidomycosis was suspected by typical constellation of symptoms and signs of Valley fever and subsequent desert rheumatism. The diagnosis was confirmed by positive results of latex agglutination, immunodiffusion tube precipitation and immunodiffusion complement fixation tests. We prescribed symptomatic treatment without any anti-fungal agent according to the Infectious Disease Society of America guidelines, and the clinical symptoms and signs gradually subsided 3 weeks later.

Although coccidioidomycosis is rare in Taiwan, it is believed that the real incidence has been underestimated. Clinicians must be familiar with the typical manifestations and consider the diagnosis of coccidioidomycosis when an individual presents with fever, cough, arthralgia and skin eruptions such as erythema nodosum and/or erythema multiforme with a traveling history to the endemic area.

Copyright © 2010, Taiwanese Dermatological Association.
Published by Elsevier Taiwan LLC. All rights reserved.

Introduction

Coccidioidomycosis (San Joaquin fever, Valley fever) is a fungal disease found mostly in the Western hemisphere.¹ It is caused by two nearly identical fungal species, *Coccidioides immitis*, and *C. posadasii*. Endemic regions include southwestern USA with California (mainly San Joaquin Valley), western Texas, New Mexico and the desert areas of Arizona, and Central and South America. Many tourists and visitors acquire the infection. The classic symptoms of Valley fever include fever, cough, shortness of breath, pleuritic chest pain, fatigue, weight loss and headaches, and it may be followed by a triad of desert rheumatism (fever, erythema nodosum, and arthralgia). We report a case of coccidioidomycosis and it was confirmed by latex agglutination (LA), immunodiffusion

tube precipitation (IDTP) and immunodiffusion complement fixation (IDCF) tests in Taiwan.

Case report

A 29-year-old female Taiwanese copilot had been in the Central Valley of California for flight training since July 2008. Generalized malaise, dry cough, night sweating, and mild fever, appeared half a month before she came back to Taiwan. Intermittent headaches, generalized nonitchy maculopapules, hemorrhagic vesicles within the lip and buccal mucosa and tender swelling over the left ankle were also found. The lesions subsided without treatment. She returned to Taiwan on 2 May, 2009; tender erythematous nodules over bilateral lower extremities, which progressed to her upper extremities, and aggravation of the left ankle swelling (Figure 1) were found.

The patient came to our emergent department because of fever and progressive tender skin lesions on 19 May, 2009.

*Corresponding author. Department of Dermatology, Chang Gung Memorial Hospital and Chang Gung University College of Medicine, No. 123, Dinghu Road, Guishan Township, Taoyuan County 333, Taiwan.

E-mail: sharonrose@adm.cgmh.org.tw

Received: Sep 1, 2009 • Revised: Nov 18, 2009 • Accepted: Dec 3, 2009

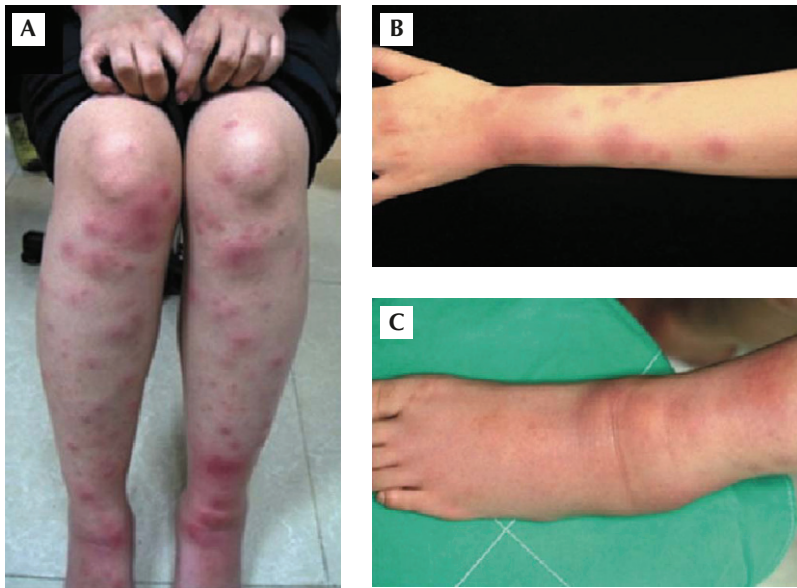

Figure 1 Erythema nodosum-like lesions over (A) bilateral lower extremities and (B) the left upper arm. (C) Erythematous tender swelling over the left ankle.

A physical examination showed mild fever (37.6°C) and tachycardia. Fine bilateral basilar crackles and painless, movable, lymphadenopathy at the right of the base of the neck were also discovered. No photophobia, conjunctivitis, maculopapules, oral lesions, or abdominal discomfort were found. A chest radiograph at our emergent department revealed mild exaggerated lung markings and a suspicious cavitating lesion at the right upper lobe (Figure 2). A lab examination showed leukocytosis with a white blood cell count of $11.2 \times 10^9/L$ (normal range: 3.9×10^9 – $10.6 \times 10^9/L$), atypical lymphocytes were 3.0% and the erythrocyte sedimentation rate was elevated (66 mm/hr) (normal range: 1–20 mm/hr). A basic metabolic panel showed elevation of C-reactive protein levels (1169 nmol/L) (<47.6 nmol/L), but there were no remarkable findings for a liver function test, serum creatinine, antinuclear antibody, C3 and RPR-VPRL (Rapid Plasma Reagin-Venereal Disease Research Laboratory). Urinary analysis showed no pyuria. Blood cultures for bacteria and fungi were collected and showed negative results. Sputum culture was not available because of scanty sputum and the patient refused bronchoalveolar lavage. A skin biopsy was performed. Histopathology of the skin specimen showed septal fibrosis and thickened vessels with mononuclear cells in fat lobules. Focal granulomatous inflammation with occasional multinucleated giant cells was also observed but no remarkable pathogens were found (Figure 3). These findings were consistent with erythema nodosum. We also contacted the Taiwan Centers for Disease Control to submit the patient's serum for LA, IDTP and IDCF because of a high suspicion of coccidioidomycosis. The results of LA (not shown), IDTP and IDCF were all positive (Figure 4) and the diagnosis of coccidioidomycosis was confirmed.

We did not administer antifungal agents because there was no evidence of systemic spread and clinically evanescent disease course. However, we gave symptomatic medication and scheduled regular outpatient visits every 3 months

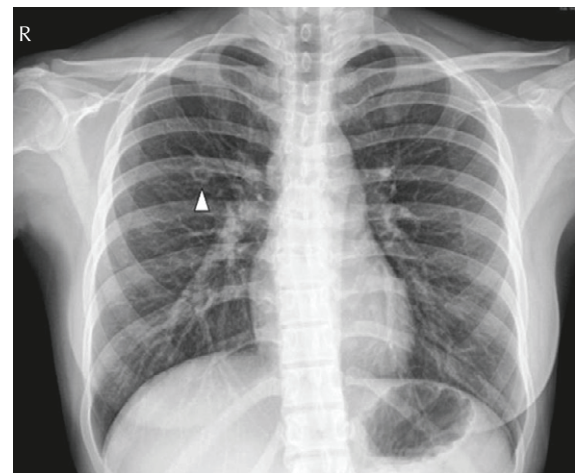

Figure 2 Chest radiograph at the emergency department. The arrow-head indicates a cavitating lesion over the right upper lobe.

for 1–2 years according to the Infectious Disease Society of America guidelines for uncomplicated primary pulmonary infection.

Three weeks later, follow-up chest radiography (Figure 5) and computed tomography (Figure 6) showed that the previous cavitating lesion observed on a chest radiograph over the right upper lobe had eventuated into a pulmonary nodule. Computed tomography revealed multiple reactive lymphadenopathy within bilateral lung fields and the mediastinum. Erythema nodosum had improved with remnant dull-brownish patches. Follow-up laboratory tests showed no leukocytosis and normal C-reactive protein levels. No other noteworthy symptoms and signs were found.

Discussion

Coccidioidomycosis is a fungal infection acquired by inhalation of arthroconidia in the arid desert soil in southwestern

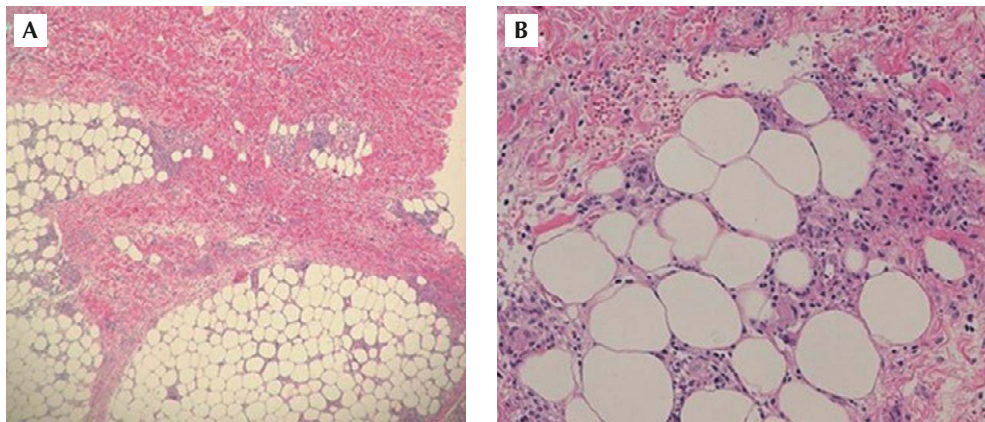

Figure 3 (A) Prominent septal fibrosis and thickened vessels with mononuclear cells in fat lobules (H&E, 40 \times). (B) Focal granulomatous inflammation with occasional multinucleated giant cells is seen but there are no spherules (H&E, 200 \times).

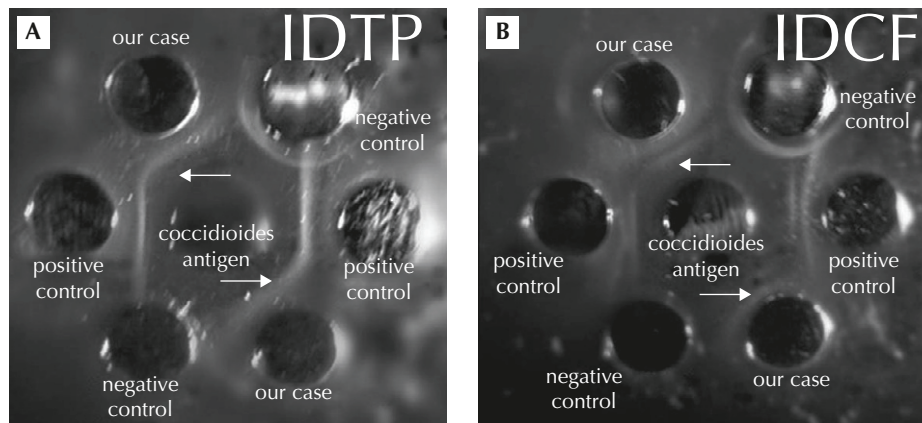

Figure 4 Results of (A) immunodiffusion tube precipitation (IDTP) and (B) immunodiffusion complement fixation (IDCF). White arrows indicate positive results (immune complex deposition). The two wells of each sample represent duplicate tests.

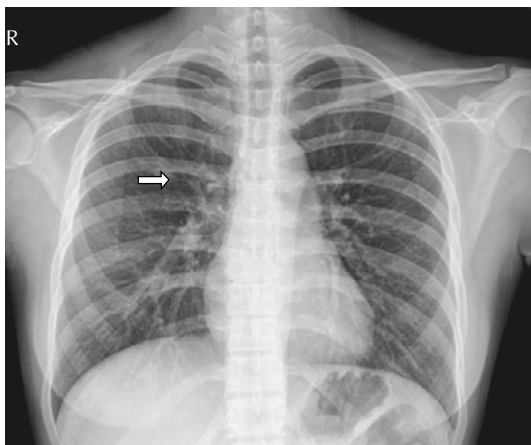

Figure 5 Chest radiograph 3 weeks later. The arrow indicates the previous cavitating lesion that eventually evolved into a nodule.

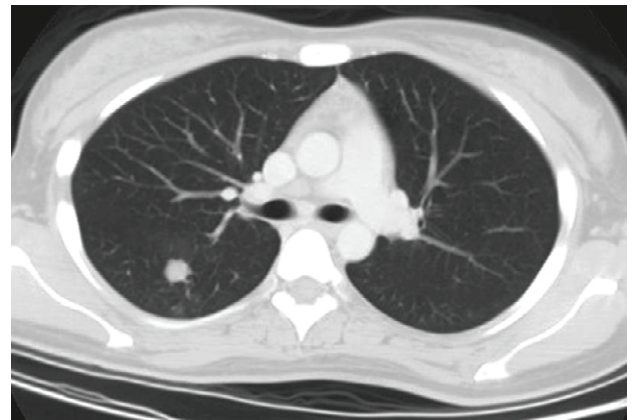

Figure 6 Computed tomography 3 weeks later reveals a nodule in the superior segment of the right lower lobe and other tiny nodules in both lungs.

USA, northern Mexico and several areas of South America.¹ Only two cases have been reported in Taiwan. One case developed disseminated macules on the trunk and four limbs with pulmonary and lymph node involvement,² and the other died from fulminant disseminated coccidioidomycosis without

cutaneous manifestation.³ Our case presented with cutaneous erythema nodosum, arthralgia, and mild pulmonary symptoms, which suggested the diagnosis of coccidioidomycosis.

The fungus grows in a hardy mycelial phase in the soil and can remain viable for months to years. As the soil dries

or nutrients become limiting, the fungus rapidly reproduces asexually by disarticulating the hyphae into small, environmentally resistant arthroconidia (reproductive spores) after rain. Wind disperses these arthroconidia into the air and they are inhaled by animals or humans.⁴ Within the lung, one arthroconidia is able to transform into new, multinucleated spherules, which vary in size from 10 μ m to 80 μ m, with the average size being approximately 40 μ m containing 800–1000 endospores (2–5 μ m), and each endospore grows into a new spherule that causes the disease.⁵

Coccidioidomycosis is seldom contagious in the spherule phase. Human-to-human spread is extremely rare. Primary exposure to contaminated soil or dust is the only risk factor for the acquisition of this disease. Of infected individuals, 60% are asymptomatic and the remaining 40% manifest as self-limited “influenza-like” symptoms after 7–21 days of inhalation of arthroconidia,⁴ and 0.5–1.5% develop dissemination to the skin, bones, joints, or central nervous system.⁶ Disseminated coccidioidomycosis most frequently occurs in African Americans, Filipinos, Hispanics, and Native Americans, the elderly, pregnant women, and those with cellular immunodeficiencies.^{7,8}

The cutaneous manifestations of *C. immitis* are different between acute pulmonary coccidioidal exanthem, the primary cutaneous form and the secondary cutaneous form. During the acute pulmonary coccidioidal exanthem, toxic erythema, erythema nodosum, and/or erythema multiforme are mostly encountered. These are classified as reactive or nonspecific manifestations in which no detectable organisms are found on biopsy⁴ as in our case. A generalized toxic erythema occurs in 12% of patients with symptomatic pulmonary coccidioidomycosis.⁸ Both erythema nodosum and erythema multiforme are more commonly found in females and they are associated with a favorable prognosis (disseminated disease is unlikely).⁶

In the present case, symptoms of Valley fever such as fever, cough, equivocal pleuritic chest pain, fatigue and severe headaches with toxic erythema were initially noted, as well as influenza-like symptoms and prominent left ankle arthralgia. Erythema nodosum was then found over the patient's four limbs. Skin biopsy of the erythema nodosum-like lesion revealed no pathogens within the tissue and this represented a reactive process. Furthermore, this was then followed by the triad of fever, erythema nodosum, and arthralgia, also known as desert rheumatism. The arthralgia seemed to be a reactive process. However, the presence of pathogens in the tissue remains to be elucidated.

Although it is extremely rare, *C. immitis* may directly involve the skin by primary puncture of the organism into the skin after an inoculation period of 2–3 weeks (primary cutaneous coccidioidomycosis) resulting in a protean manifestation such as papules, nonhealing chancriform ulcers, verrucous nodules or granulomatous plaques with local lymphadenopathy.⁹ More commonly, the skin is involved

as a secondary locus after systemic dissemination (secondary cutaneous coccidioidomycosis) a few months after a primary pulmonary infection.¹⁰

Disseminated coccidioidomycosis may be initially difficult to identify, as it is also a great imitator of other diseases¹¹ and secondary cutaneous involvement may occur without historical, physical, or radiographic evidence of prior or co-existing infection.⁵ Dissemination of coccidioidomycosis to the skin may also mimic other diseases including contact dermatitis, tuberculosis, leprosy, sarcoid, acne, basal or squamous cell carcinoma, scars, warts and lupus vulgaris.^{6,7,10–13}

Infections of coccidioidomycosis should be considered in persons who reside or have traveled from endemic areas and present with upper respiratory tract symptoms, arthralgia and skin eruptions. Diagnosis of coccidioidomycosis depends on direct histological identification of the fungus in tissue or respiratory secretions, culture, or serology.¹⁴

Tissue specimens stained with hematoxylin and eosin, periodic acid-Schiff, or Grocott-methenamine silver stain will all show the organism, although silver stain is considered the most sensitive method.⁴ The histopathology may show granulomas, abscess formation with necrosis, and/or vascular proliferation and inflammatory cell reactions, which may resemble vasculitis.¹⁰ In addition, fungal cultures are helpful in confirming the diagnosis. Laboratory personnel, however, should be informed when cultures are submitted, as *C. immitis* is a laboratory biohazard.⁶

Serologic testing is most frequently used to identify coccidioidal infections. Most of the available tests are highly specific for an active infectious process. However, a negative result does not exclude a coccidioidal infection.⁴

The LA test is a sensitive and rapid screening test (sensitivity: 66%, specificity: 93%), but it has at least a 6% false-positive rate.¹⁵ Although tube precipitation and complement fixation assays are traditional methods, few laboratories currently perform these assays.¹⁴ IDTP and IDCF tests are simplified qualitative analyses at least as sensitive as their original counterparts.¹⁵ Since the LA test is not as specific as the IDTP test and a false-positive rate remains, confirmation of results of LA by immunodiffusion is recommended.¹⁵ No single test is adequate for detecting all positive coccidioidal specimens. The LA, IDTP and IDCF tests performed simultaneously can detect 93% of coccidioidomycosis cases.¹⁵

Treatment of coccidioidomycosis (Table 1¹⁶) initially involves recognizing a coccidioidal infection, defining the extent of infection, and identifying host factors that predispose to disease severity, i.e. AIDS, high dose glucocorticoid administration, diabetes mellitus, pregnancy, and antitumor necrosis factor therapy. Patients with localized acute pulmonary infections and no risk factors for complications often require only periodic reassessment to demonstrate resolution of their self-limited process. Nevertheless, patients with extensive involvement or who are at high risk of

Table 1 Clinical presentation of coccidioidomycosis, their frequency, and recommended initial therapy for the immunocompetent host.

Clinical presentation	Frequency, %	Recommended therapy
Asymptomatic	60	None
Primary pneumonia (focal)	40	In most cases, none*
Diffuse pneumonia	<1	Amphotericin B followed by prolonged oral triazole therapy
Pulmonary sequelae	5	
Nodule	–	None
Cavity	–	In most cases, none†
Chronic pneumonia	–	Prolonged triazole therapy
Disseminated disease	≤1	
Skin, bone, joint, soft tissue	–	Prolonged triazole therapy‡
Meningitis	–	Life-long triazole therapy§

*Treatment is indicated for hosts with depressed cellular immunity as well as for those with prolonged symptoms and signs of increased severity, including night sweats for >3 weeks, weight loss of >10%, a complement-fixation titer of >16, and extensive pulmonary involvement on chest radiography; †treatment (usually the oral triazoles fluconazole and itraconazole) is recommended for persistent symptoms; ‡in severe cases, some clinicians use amphotericin B as the initial therapy; §intraventricular or intrathecal amphotericin B is recommended in cases of triazole failure. Hydrocephalus may occur, requiring a cerebrospinal fluid shunt.

complications because of immunosuppression or other preexisting factors require a variety of therapeutic strategies that may include antifungal agents, surgical debridement, or a combination of both. Azole antifungals, primarily fluconazole and itraconazole, have replaced amphotericin B as the initial therapy for most chronic pulmonary or disseminated infections. Amphotericin B is now reserved for patients with respiratory failure due to coccidioidal infection, those with rapidly progressive coccidioidal infections, or women during pregnancy. Therapy often ranges from months to years in duration, and in some patients, lifelong suppressive therapy is needed to prevent relapses.¹⁷

Although coccidioidomycosis is an endemic disease chiefly of the western hemisphere, and one which rarely occurs in Taiwan, it should be considered whenever there is a differential diagnosis of pneumonia resistant to standard medication with small cavitating and/or nodular lesions on a chest radiograph associated with variable skin manifestations such as erythema nodosum and arthralgia, as well as arthralgia and/or arthritis. Inquiring into the traveling history to endemic areas plays a pivotal role in the correct diagnosis of the disease. If there are any problems detecting the infection in an individual, the patient's serum and probable sputum or other tissue fluid can be submitted to the Taiwan Centers for Disease Control. Treatment is not routinely necessary because most infections are self-limited and the therapeutic protocol must be individualized according to the Infectious Disease Society of America guidelines.

References

- Galgiani JN. Coccidioidomycosis: a regional disease of national importance. *Ann Intern Med* 1999;130:293–300.
- Chen CH, Shih JF, Hsu YT, et al. Disseminated coccidioidomycosis with lung, skin and lymph node involvement: report of a case. *J Formos Med Assoc* 1991;90:788–92.
- Wang CY, Jerng JS, Ko JC. Disseminated Coccidioidomycosis. *Emerg Infect Dis* 2005;11:177–8.
- Saubolle MA, McKellar PP, Sussland D. Epidemiologic, clinical, and diagnostic aspects of coccidioidomycosis. *J Clin Micro* 2007; 45:26–30.
- Hinshaw M, Longley BJ. Fungal disease. In: Elder DE, Elenitsas R, Johnson BL, Murphy GF, eds. *Lever's Histopathology of the Skin*, 10th ed. Philadelphia: Lippincott Williams & Wilkins, 2009:608–9.
- Crum NF. Disseminated coccidioidomycosis with cutaneous lesions clinically mimicking mycosis fungoides. *Int J Dermatol* 2005;44:958–60.
- Stevens DA. Coccidioidomycosis. *N Engl J Med* 1995;332:1077–82.
- DiCaudo DJ, Yiannias JA, Laman SD, Warschaw KE. The exanthem of acute pulmonary coccidioidomycosis: clinical and histopathologic features of 3 cases and review of the literature. *Arch Dermatol* 2006;142:744–6.
- Chang A, Tung RC, McGillis TS, et al. Primary cutaneous coccidioidomycosis. *J Am Acad Dermatol* 2003;49:944–9.
- Quimby SR, Connolly SM, Winkelmann RK, et al. Clinicopathologic spectrum of specific cutaneous lesions of disseminated coccidioidomycosis. *J Am Acad Dermatol* 1992;26:79–85.
- Oldfield EC, Olson PE, Bone WD, et al. Coccidioidomycosis presenting as neoplasia: another great imitator disease. *Infect Dis Clin Pract* 1995;4:87–92.
- Kim A, Parker SS. Coccidioidomycosis, case report and update on diagnosis and management. *J Am Acad Dermatol* 2002;46: 743–7.
- Rance BR, Elston DM. Disseminated coccidioidomycosis discovered during routine skin cancer screening. *Cutis* 2002;70:70–2.
- Ampel NM. Coccidioidomycosis: a review of recent advance. *Clin Chest Med* 2009;30:241–51.
- Pappagianis D, Zimmer BL. Serology of coccidioidomycosis. *Clin Microbiol Rev* 1990;3:247–68.
- Neil MA. Coccidioidomycosis. In: Fauci AS, Braunwald E, Kasper DL, et al, eds. *Harrison's Principles of Internal Medicine*, 17th ed. New York: McGraw-Hill, 2008:1247–9.
- Galgiani JN, Ampel NM, Blair JE, et al. Coccidioidomycosis. *Clin Infect Dis* 2005;41:1217–23.